

# Preclinical dentistry I.

Class I. modifications

#### Modifications of the class I.

– Composite

Inlay



### **Preparation for composite**

The cavity is smaller – more narrow depending on the size of the carious lesion. The shape is a box with rounded edges.

Undercuts are not prepared, the Walla are smooth.

In the cas when the lesion is small the cavity could be limited on carious lesion only, fissures going to the lesion are opened and sealed.



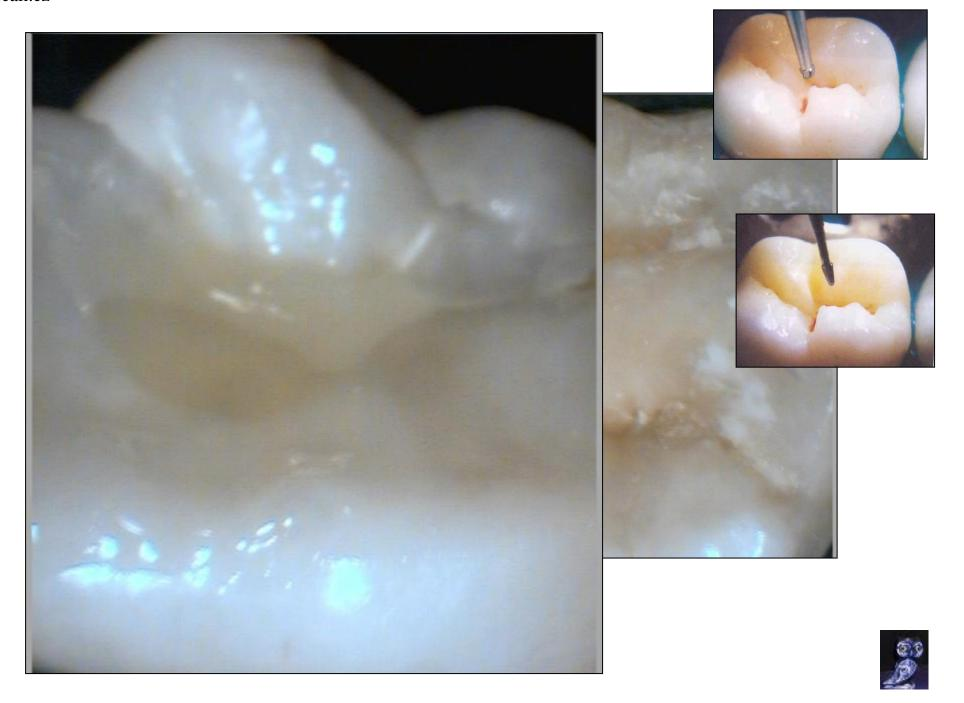

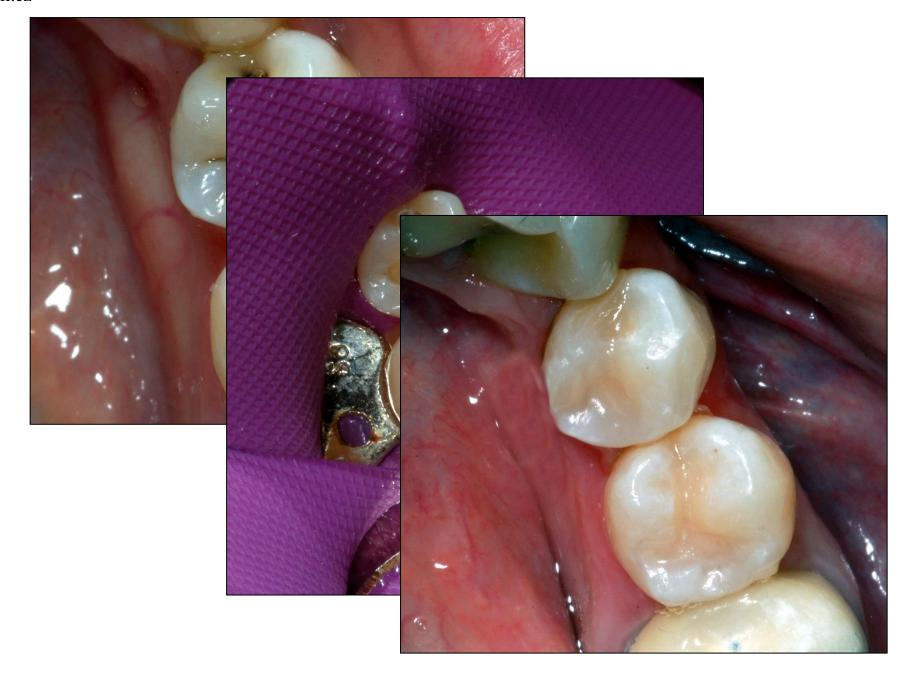

### Sequence of operation

- Preparation
- Acid etching (enamel 30 s, dentin 10 s)
- Washing (10s at least, better as long as the etching lasted in enamel)
- Removal of access of water
- Application of the primer
- Application of the bond
- Layering of the composite material
- Finishing and polishing



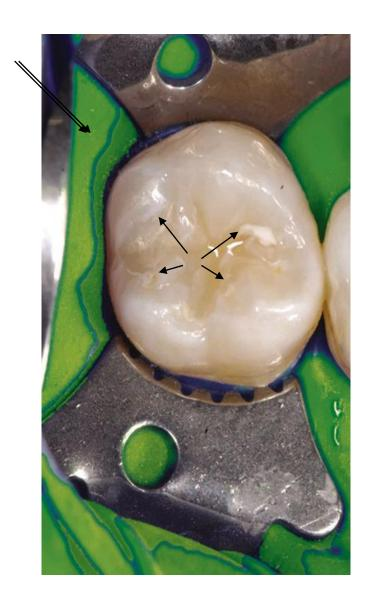

The filling is built cusp by cusp

### **Preparation for inlay**

- Inlay is a rigid filling
- Made out of cavity (dental laboratory) and luted into the tooth
- Preparation is dofferent: box with walls that are slightly divergent
- Preparation is slightly asymetric orientation by application into
  the cavity is then easier



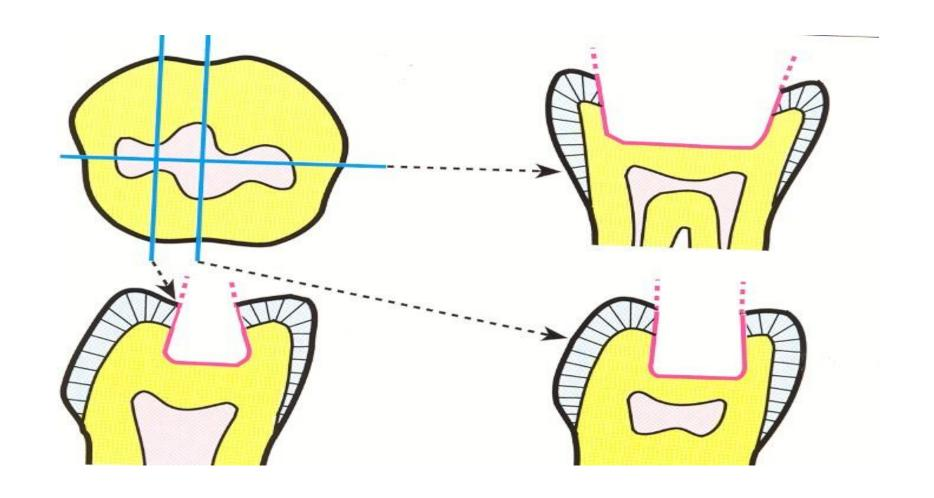

## **Inlay**

Can be made of metal alloy

– or comopsit or ceramics

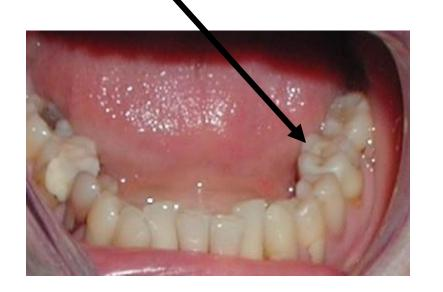

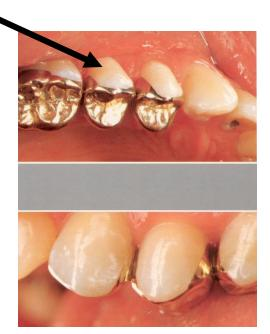



#### Indication

Large defects that can not be restored with plastic fillings



### Inlay - disadvantages

- 1. More hard dental tissues are lost
- 2. The fabrication is more difficult



#### Contraindication

- 1. Small and shallow cavities
- 2. High caries risk.
- 3. Frontal area



### Classification

Inlay

Onlay

Overlay

Inlay Onlay Overlay

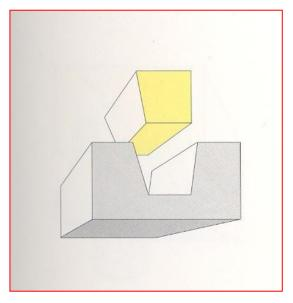



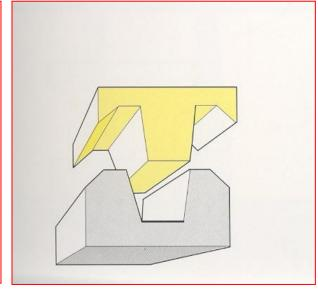

### Basic rules of the preparation

Box

No undercuts

Slight divergency of walls



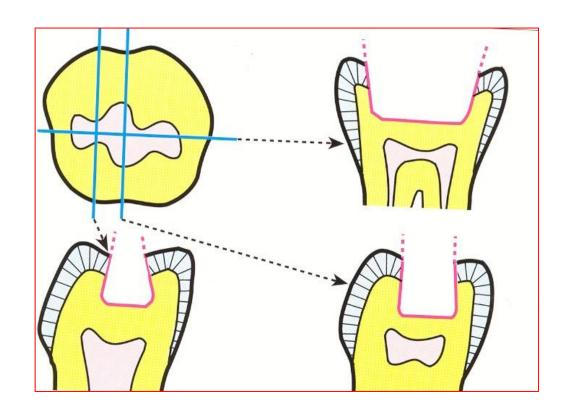

Usnadňující forma

# **Metal inlay - fabrication**

Direct method

Indirect method



#### **Direct method**

Cenral cavities only

Wax pattern is made directly in oral cavity



#### **Direct method**

- 1. Phase in dental office Preparation
- Isolation
- Modellation
- Sprue pin with the reservoir
- Taking from the cavity Phase in ental lab
- Investment
- Casting lost wax methodFinishing, polishing)Phase in dental office

- Trying
- Luting

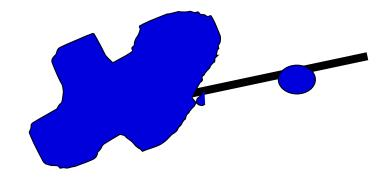



#### **Indirect method**

- 1. Phase in dental office
- Preparation
- Taking impression elastomeric materiál, antagonal impression alginate, registration of intermaxillary relationships wax
- Phase in dental lab
- Investment
- Casting lost wax method
- Finishing, polishing)
- 2. Phase in dental office
- Trying
- Luting

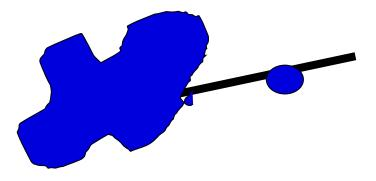



# Impression – elastomeric material

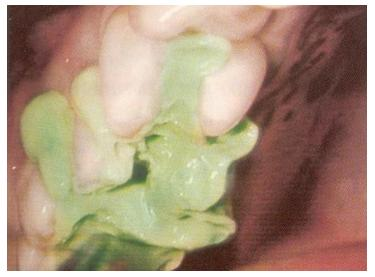

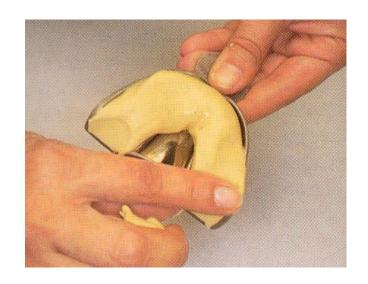

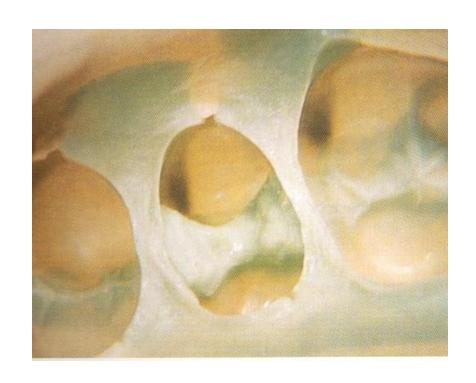



# **Antagonal impression**

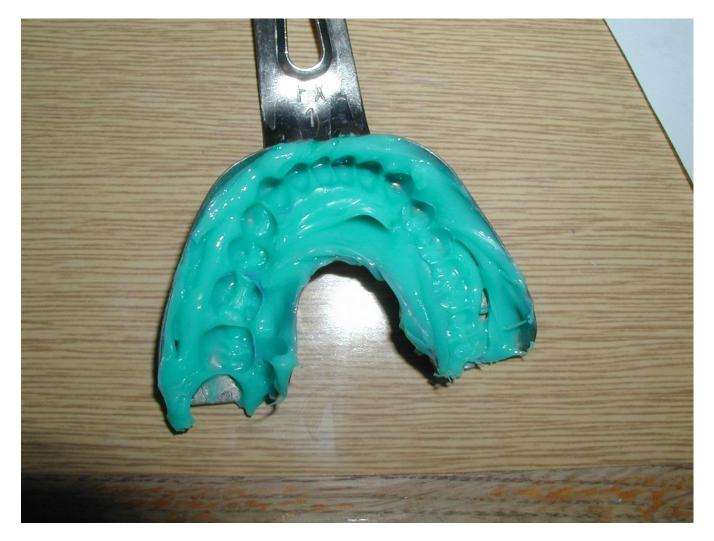



### Registration of in termaxillary relationship - wax





# Wax pattern on the model

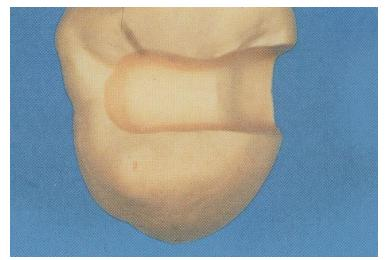

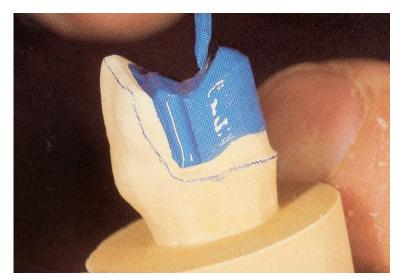

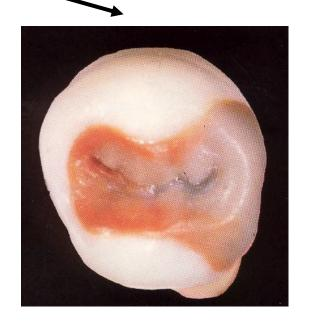





# Inlays made of metal alloy

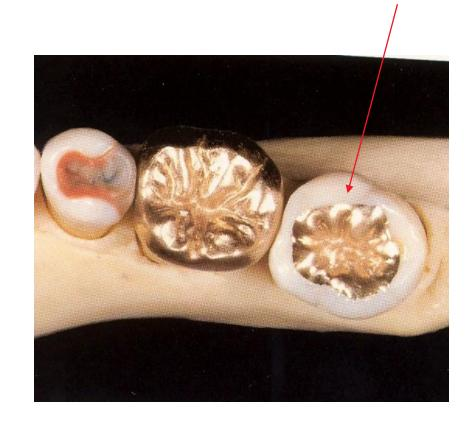

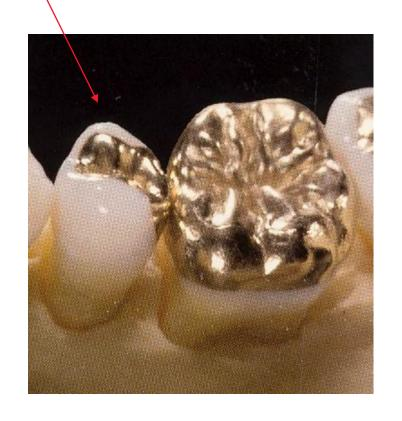



#### Cementation

➤ Trying, checkig

> Polishing of the borders using special instruments

**≻**Cementation



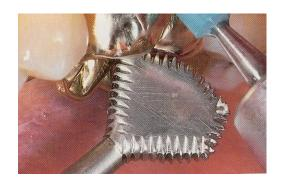

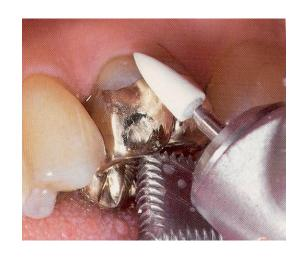



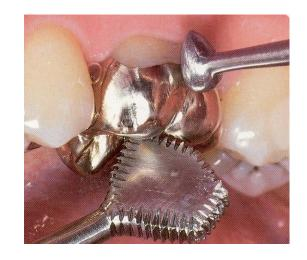

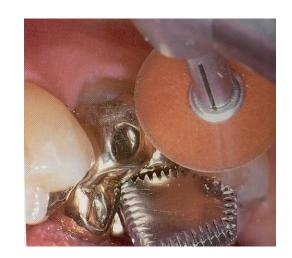

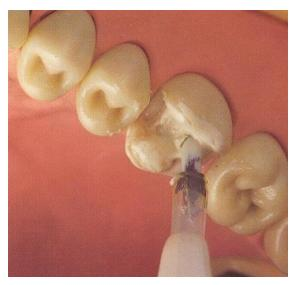

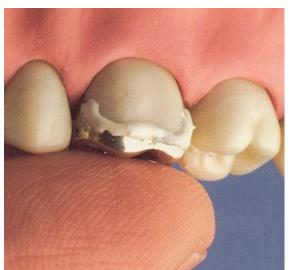

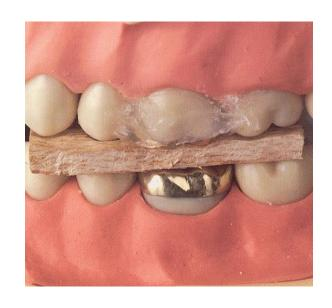

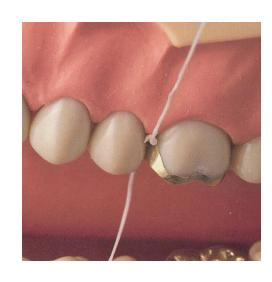

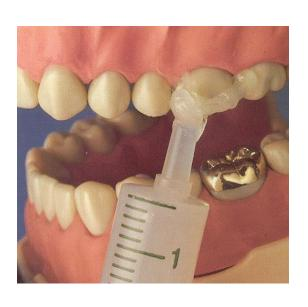

# Non metallic inlays

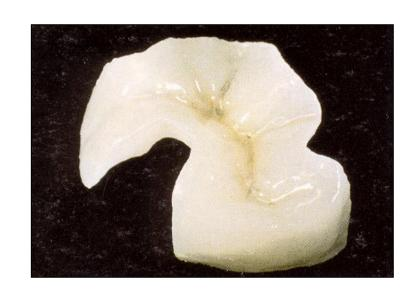

Composite

Ceramics



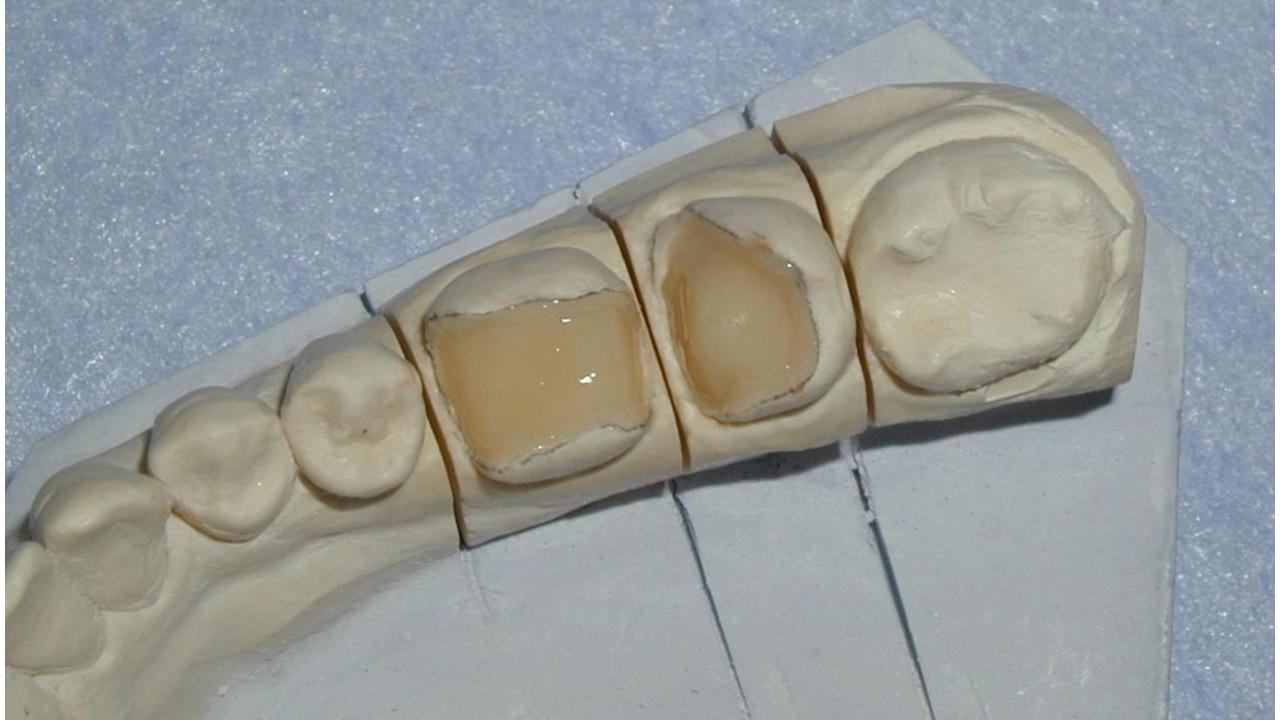

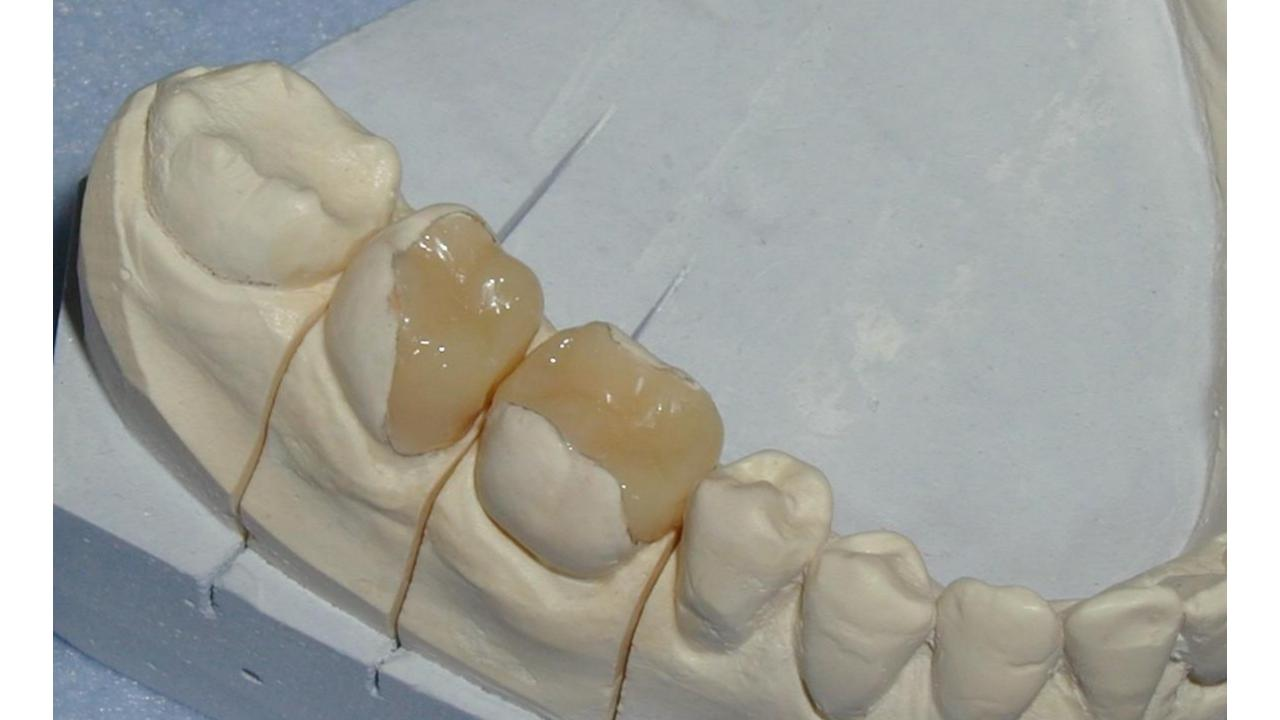

### Non metallic inlays

- Indirect method
- Special procedures
- Cemented using special composite materials composite cements. These materials are usually dual curing.
- This cementation <u>is adhesive cementation</u>: hard dental tissues ase teched, primed and bonded. Restoration are teched (hydrofluoric acid or sandblasted, treated with silane)