Examination methods in rehabilitation, 8.11.2021

Hypermobility

Mgr. Veronika Mrkvicová, Ph.D. Department of Physiotherapy and Rehabilitation – MF MU

Content

- 1. Hypermobility
- 2. Examination of hypermobility

Muscle Function Testing

Vladimír Janda

Assessment and Treatment of Muscle Imbalance

The Janda Approach

Phil Page Clare C. Frank Robert Lardner

Hypermobility - introduction

- the term used to describe <u>the ability</u> to move the joints beyond the normal <u>ROM</u>
- it is not strictly a disease or a clinical entity
- the syndrome is not based exclusively on muscular disorder (however, because it has been assessed in relation to muscle shortening and muscle weakness it should be examined in this context)



Hypermobility - introduction

- It is common in general population.
- It may be present in just a few joints or it may be widespread.
- It is most common in childhood and adolescence, in females, and Asian and Afro-Caribbean races.
- It tends to lessen with age.
- In many people joint hypermobility is of no medical consequence and commonly does not give rise to symptoms.
- Hypermobility can even be considered an advantage, for example athletes, gymnasts, dancers and musicians might specifically be selected because of their extra ROM.

 Most people have hypermobility with <u>no other</u> <u>symptoms</u>

 Approximately 5 % of the healthy population have one or more hypermobile joints

 However, people with <u>"joint</u> <u>hypermobility syndrome"</u> = <u>JHS</u> are those with many difficulties



People with hypermobility syndrome may develop other conditions caused by their unstable joints. These conditions include:

- Joint instability causing frequent <u>sprains</u>, <u>tendinitis</u>, or <u>bursitis</u>
- Joint pain
- <u>Subluxations</u> or <u>dislocations</u>, especially in the <u>shoulder</u> (severe types limit the ability to pull, grasp, reach, etc.)
- Early-onset of <u>osteoarthritis</u>

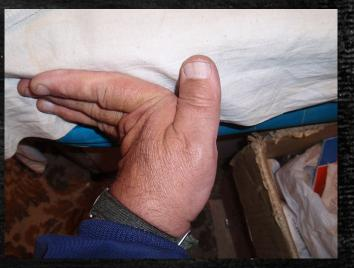



- Back pain, prolapsed discs or spondylolisthesis
- Joint movement may produce <u>clicking sounds</u>
- Susceptibility to <u>whiplash</u>
- Temporomandibular Joint Syndrome also known as TMJ
- Increased nerve compression disorders (e.g. <u>carpal tunnel syndrome</u>)
- The ability of finger locking
- Poor response to anaesthetic or pain medication
- "Growing pains" as described in children in late afternoon or night

- Abnormal joint proprioception (an impaired ability to locate body parts in space and/or monitor an extended joint)
- These abnormalities cause abnormal joint stress, meaning that the joints can wear out, leading to <u>osteoarthritis</u>
- The condition tends to run in families, suggesting a genetic basis for at least some forms of hypermobili

- Symptoms of hypermobility include a dull but intense pain around the knee and ankle joints and the soles of the feet.
- The pain and discomfort affecting these body parts can be alleviated by using custom <u>orthoses</u>.

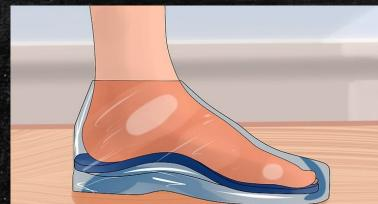

- Hypermobility syndrome can lead to <u>chronic pain</u> or even <u>disability</u> in severe cases
- Musical instrumentalists with hypermobile fingers may have difficulties when fingers collapse into the finger locking position or may display superior abilities due to their increased range of motion for fingering – such as in playing a violin or cello





- Hypermobility has been associated with <u>chronic</u> <u>fatigue syndrome</u> and <u>fibromyalgia</u>.
- Hypermobility causes physical trauma (in the form of joint dislocations, joint <u>subluxations</u>, joint instability, <u>sprains</u>, etc.).
- These conditions often, in turn, cause physical and/or emotional trauma and are possible triggers for

 Hypermobility may be a symptom of a serious medical conditions, such as <u>Stickler Syndrome</u>, <u>Ehlers-Danlos syndrome</u>, <u>Marfan</u> <u>syndrome</u>, <u>Loeys-Dietz syndrome</u>, <u>rheumatoid arthritis</u>, <u>osteogenesis imperfecta</u>, <u>lupus</u>, <u>polio</u>, <u>Down syndrome</u>, <u>morquio syndrome</u>, <u>cleidocranial dysostosis</u> or <u>myotonia congenita</u>.

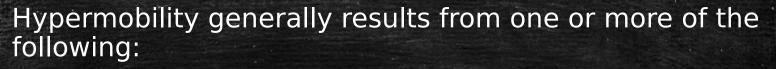

- 1. Misaligned joints
- Abnormally shaped ends of one or more <u>bones</u> at a joint
- 3. Weakened <u>ligaments/ligamentous</u>, <u>muscles</u> and <u>tendons</u> laxicity (resulting from Type 1 collagen or other connective tissues defect (as found in <u>Ehlers-Danlos syndrome</u>, <u>Loeys-Dietz syndrome</u> and <u>Marfan syndrome</u>)

Current thinking suggests four causative factors:

1. The shape of the ends of the bones – if a shallow rather than a deep socket is inherited, a relatively large ROM will be possible. If the socket is particularly shallow, then the joint may dislocate easily.

2. Protein deficiency or hormone problems – ligaments are made up of several types of protein fibre. These proteins include <u>elastin</u>, which gives elasticity and which may be altered in some people. Female sex hormones alter <u>collagen proteins</u>. Women are generally more supple just before a <u>period</u> and even more so in the later stages of pregnancy, because of a hormone called <u>relaxin</u> that allows the <u>pelvis</u> to expand so the head of the baby can pass.

3. Muscle tone – the tone of muscles is controlled by the nervous system, and influences ROM. Special techniques can change muscle tone and increase flexibility. Yoga, for example, can help to relax muscles and make the joints more supple. Gymnasts and athletes can sometimes acquire hypermobility in some joints through activity.

4. Proprioception – compromised ability to detect exact joint/body position with closed eyes, may lead to overstretching of hypermobile joints



- Hypermobility can also be caused by connective tissue disorders, such as <u>Ehlers-Danlos Syndrome</u> (EDS) and <u>Marfan syndrome</u>
- Joint hypermobility is a common symptom for both
- People with EDS-HT suffer from frequent joint <u>dislocations</u> and <u>subluxations</u> (partial/incomplete dislocations), with or without t spontaneously.

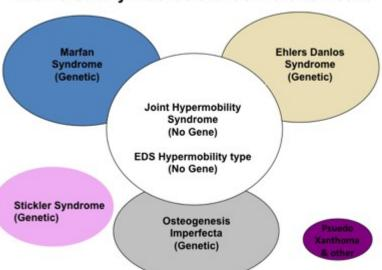

https://www.youtube.com/watch?v=31G69TZ

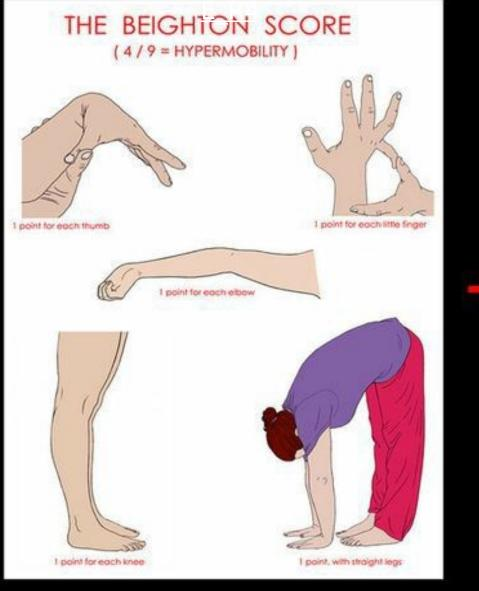

Brighton Criteria

- Major Criteria
- □ Beighton score of ≥4 Figure 4)
- Arthralgia for longer than 3 months in 4 or more joints

Minor Criteria

- □ Beighton score of 1, 2, or 3 (Figure\/s>4)
- Arthralgia (>3-month duration) in one to three joints or back pain (>3-month duration)or spondylosis, spndylolysis/spondylolisthesis
- Dislocation or subluxation in more than one joint, or in one joint on more than one occasion
- Three or more soft tissue lesions (eg, epicondylitis, tenosynovitis, bursitis)
- Marfanoid habitus (tall, slim, span greater than height (>1.03 ratio), upper segment less than lower segment (<0.89 ratio), arachnodactyly)
- Skin striae, hyperextensibility, thin skin, or abnormal scarring
- Ocular signs: drooping eyelids, myopia, antimongoloid slant
- Varicose veins, hernia, or uterine or rectal prolapse
- Mitral valve prolapse

Requirement for Diagnosis

- Any one of the following:
- two major criteria
- one major plus two minor criteria
- four minor criteria
- two minor criteria and unequivocally affected firstdegree relative in family history

BEIGHTON SCORE + BRIGHTON CRITERIA = EHLERS - DANLOS SYNDROME



IF YOU CAN DO MORE THAN A COUPLE OF THESE AND YOU HAVE CHRONIC JOINT PAIN EDUCATE YOURSELF ABOUT JOINT HYPERMOBILITY SYNDROME/EHLERS-DANLOS SYNDROME

Pay extra attention if you have any of these associated conditions: frequent dislocations, tendonitis/tendonosis, POTS, easy bruising, fragile skin, fatigue, poor healing, TMJ, early onset of osteoarthritis/osteoperosis, IBS or other GI issues, flat feet, Chiari malformation, organ rupture, or mitral valve prolapse,

Hypermobility and pregnancy

- During pregnancy, the body releases certain hormones that alter ligament physiology easing the stretching needed to accommodate fetal growth as well as the birthing process.
- For women with hypermobility conditions pregnancy-related pelvic girdle pain during pregnancy can be debilitating due to these two converging factors.
- Pain often inhibits such women from standing up or walking during pregnancy. The pregnant patient may be forced to use a <u>bedpan</u> and/or a <u>wheelchair</u> during pregnancy (possibly associated with permanent disabilities).
- The pregnant woman with hypermobile joints will often be in significant pain as muscles and joints adapt to the pregnancy.

Hypermobility - types

There are four main types of hypermobility:

- 1. Compensatory
- 2. Hypermobility in the neurological disease
- 3. Constitutional
- 4. Local pathological (post-traumatic)



1. Compensatory Hypermobility

- This is a local pathological hypermobility, which is a consequence of <u>compensatory mechanisms</u> in limiting the ROM in another segment or joint
- Local hypermobility can arise in one movement segment of the spine as a compensatory mechanism for another stiff segment.
- Therapy for this type of hypermobility focus on hypomobile segments. After restoring movement of the hypomobile segment there occurs spontaneously normal function of the hypermobile segment.

2. General Hypermobility



- This type of hypermobility (or rather increased passivity) belong to the clinical picture of some <u>neurological</u> <u>diseases</u>, eg. disability of cerebellum, peripheral paresis.
- In this type of hypermobility with hypotonia also classified as part of the syndrome ADHD (attention deficit hyperactivity disorders), with hypermobility and cerebellar dyskinetic cerebral palsy or Down syndrome, and oligophrenia.
- A general pathological hypermobility usually arises in disorders of the afferent nerve fibres, for example in tabes dorsalis, some cases of polyneuritis, and similar diseases.
- It is also seen in <u>disturbances of central muscle tonus</u> regulation such as oligophrenia, and in some cerebellar and extrapyramidal hyperkinetic diseases.

- is a vague nonprogressive clinical syndrome that is characterized by a general laxity of connective tissues, muscles, and ligaments in particular
- involves the whole body, although all parts may not be affected to the same extent or even strictly symmetrically



- It is characterized by increasing joint ROM above the normal standard <u>generalized in all joints.</u>
- Etiology is unclear, but it is assumed an insufficiency of mesenchyme manifested clinically as high ligament laxity and intramuscular supportive stroma. Hormonal changes participate on changes in the quality of mesenchymal tissue
- Constitutional hypermobility is more common in women and affects up to 40 % of the female population. According to V.Janda this type of hypermobility pronounced for young girls decreases with age gradually to its decline (around 40 years).

- Patients with constitutional hypermobility may develop muscle tightness with increased tone as a compensatory mechanism to stabilize the unstable joints, particularly the weight-bearing joints.
- Its estimation is very important not or pathogenetical analysis in some disord but also for the total physiotherapy programme.
- In addition assessment is useful to jud the optimal movement abilities, since hypermobility leads to a decrease in the static weight-bearing tolerance.



- When a muscle is tight, gentle stretches, if necessary, should be conducted.
- Muscles in constitutional hypermobility tend to have a lower muscle tone and in general are weaker. Hence, they are more prone to overuse and more likely to develop TrPs.
- Inhibition and release of these TrPs are imperative.



4. Local pathological (posttraumatic) Hypermobility

- For this type of hypermobility is more often used the term <u>instability</u>.
- It develops as a result of former trauma in which there is a damage of static stabilizers (joint capsule and ligaments) of the motion segment.
- The aim of rehabilitation therapy is to stabilize unstable segment using muscle function.

Assessment of hypermobility

https://www.youtube.com/watch?v=VqtSEV 1LQ1o https://www.youtube.com/watch?v=uKlwObVjY5k

https://www.youtube.com/watch?v=31G69 TZE_R4

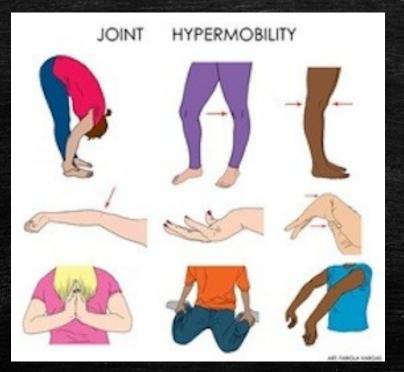

Assessment of Hypermobility

- is the estimation of muscle tone via palpation and ROM.
 However, in the clinic, ROM tests usually are sufficient to provide information about the status of hypermobility in a patient.
- Therefore the measurement of the maximal passive ROM in the joint is also an assessment of hypermobility.
- No detailed tests permitting quantitative grading of hypermobility have yet been evolved.
- Many different tests exist to show hypermobility. Principally one tries with these tests to assess various parts of the body and to differentiate between the upper and the lower parts.
- Quite often the hypermobility is found to be more pronounced in the upper or lower part of the body.
- The differences between the two sides of the body, if present, are slight.

Head rotation

- In standing or in sitting the patient turns the head actively first to one side and then to the other. At the end of the range the patient is tested passively in addition to find out if further movement is possible.
- The <u>normal</u> range is about 80 degrees to each side and the active and the passive movements are almost the same.
- With <u>hypermobility</u> the head may be rotated actively to over 90 degrees and passively to even more.
- The symmetry of the rotation to each side is compared.

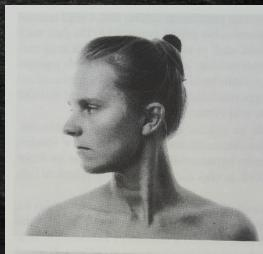

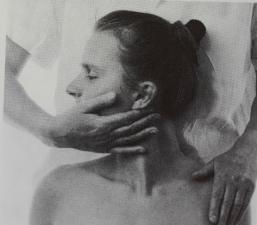

Head rotation

Possible errors

- 1. Extension and flexion are also allowed.
- 2. The increased ROM is not always looked at thoroughly to determine whether the mobility is increased mainly in the cervical cranial part or in the whole cervical spine.

High arm cross

- The patient is sitting or standing and puts her arm around the neck from the front towards the opposite side.
- <u>Normally</u> the elbow almost reaches the median plane of the body and the fingers reach the cervical spine.
- <u>With hypermobility the ROM is much greater</u>.
- The distance the fingers can move across the median plane is measured.
- The ROM of the arms must be compared to both side; the subordinate arm may have a slightly larger range of movement.





High arm cross

Possible errors

Errors are not very common.

Touching the hands behind the back

- In standing or in sitting the patient tries to bring both hands together behind the back, one from above the shoulder and the other from below.
- <u>Normally</u> the tips of the fingers can touch without any increase in ThL lordosis.
- According to the grade of the <u>hypermobility</u> the patient can put the fingers or the hands on top of each other and in some cases even the wrists.
- The test is also performed the other way round so that each arm can be compared.



Touching the hands behind the back

Possible errors

- 1. A large increase in lordosis is allowed.
- 2. The sides are not compared.

Crossing the arms behind the neck

- The patient in sitting or lying puts the arms across the neck with the fingers in the direction of the shoulder blades.
- <u>Normally</u> the tips of the fingers can touch the opposite scapula.
- With <u>hypermobility</u> the patient can reach part of the shoulder blade or even the whole shoulder blade with the hand or hands.

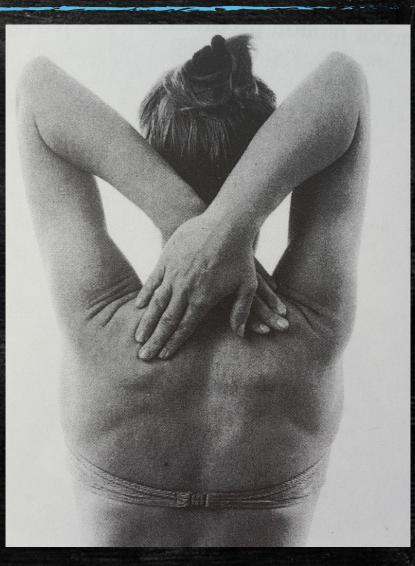

Extension of the elbow

- The patient is standing or, even better, sitting. The elbows, lower arms and hands are pressed against each other with the fingers together and maximal flexion in the elbows. The patient tries to extend the elbows without separating them.
- With a <u>normal</u> ROM the elbows can be extended to 110 degrees but
- With <u>hyperextension</u> this angle is much greater.



Extension of the elbow

- 1. The elbows are not kept against each other, especially at the end of ROM.
- 2. Complicated with obesity.

Movement of the hands

- The patient presses the hands against each other in front of the body and overstretches the wrist through a downward movement without parting the hands.
- <u>Normally</u> it is possible to achieve

 a 90-degree angle between the hands and the forearms. If this is not possible, it is a sign of shortening of the wrist flexors and the ligaments of the hand.
- On the other hand, an increase of the hyperextension angle



Movement of the hands

Possible errors

The hands are not kept pressed against each other.

Movement of the fingers.

- This is in fact the second phase of the previous assessment. The patient pushes the outstretched fingers against each other and the hand is held as a continuation of the forearm. The fingers at the metacarpophalangeal joints are then hyperextended by moving the hands downwards. The hand must stay as a continuation of the forearm throughout the movement.
- <u>Normally</u> the angle between the palms is 80 degrees.
- With <u>hypermobility</u> this angle is much greater.



Movement of the fingers

- 1. The exact position of the hands in the axis of the forearm is not checked.
- 2. The outstretched fingers are not pressed against each other along their whole surface.

Forward flexion of the back

- The patient is in standing and bends forwards with straight legs and the feet together as in the Thomayer (Neri) test. The bending of the back as a whole and the tilting of the pelvis and the curve of the spine are observed. If there is a difference of hypermobility in the upper and lower halves of the body, especially when this is due to shortened hamstrings, the pelvis is tilted just a little. When there is shortening of the paravertebral lumbar muscles, there is a compensatory increase of kyphosis in the thoracic spine and the lumbar spine remains more or less straight.
- <u>Normally</u> the patient can touch the floor with the fingertips.
- The <u>hypermobility</u> is graded depending on how much of the hand touches the floor, for instance the fingertips, the fingers or the whole hand. Minus cm – Thomayer test.



Forward flexion of the back

- 1. Flexion in the knee joint and forward bending are not observed properly.
- 2. The kyphosis and the tilting of the pelvis are not differentiated.

Side flexion of the back

- The patient in standing position with the feet together, bends sideways, at the same time moving the hand downwards against the outside of the thigh. The shoulder must not be lifted in compensation and the pelvis must not be moved sideways.
- <u>Normally</u> a plumb line dropped from the shoulder crease should come to the intergluteal line.
- With <u>hypermobility</u> the side flexion is increased and so the plumb line hangs from the shoulder crease towards the contralateral side.
- In the case of <u>shortening</u>, particularly of the quadratus lumborum the plumb line does not reach the intergluteal line.
- One may also register how far down below the knee joint the patient can reach.
- This test is not very accurate because it also depends on the length of the arms.

Side flexion of the back

- 1. Rotation towards the backward movement of the trunk is allowed.
- 2. There is a shift forward or a backward movement of the pelvis.

Sitting down between the heels

- The patient is kneeling and attempts to sit down between the heels.
- <u>Normally</u> the bottom reaches a line between the heels.
- With <u>hypermobility</u> the patient can sit down on the floor.
- With <u>shortening</u>, especially of the rectus femoris, the <u>bottom</u> stays above the heels.

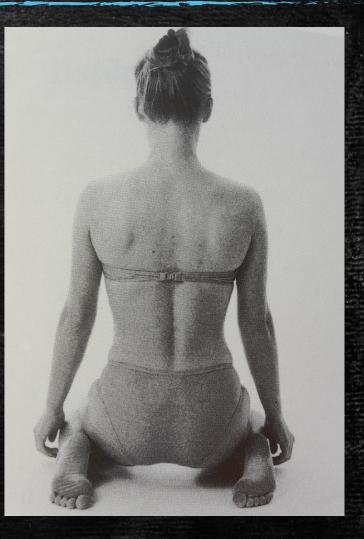

Sitting down between the heels

Possible errors

 Faults are not very common but the trunk must not be bent forwards.

Other tests

- hyperextension of the thumb
- the straight-leg raise test for determining hamstrin length
- ankle dorsiflexion

e-sources, literature

- Janda V. et al.: Muscle functioning test
- Page P.: Assessment and Treatment of Muscle Imbalance
- https://www.youtube.com/watch?v=VqtSEV1LQ1o
- <u>https://en.wikipedia.org/wiki/Hypermobility_(joints)</u>
- <u>http://www.wikiskripta.eu/index.php/Vy%C5%A1et%C5</u> <u>%99en%C3%AD_hypermobility</u>

Thank you for your attention []



Physical Therapy