## Case reports

Five cases – diagnose, differential diagnose?
 Select a case of your choice

 Status localis?
 Questions important for anamnesis
 Further examination?
 Therapy?
 Prognosis?

65 years old, male, otherwise healthy, comes for Melanoma screening. Suspicious leasion under left eye (approx 6 months).

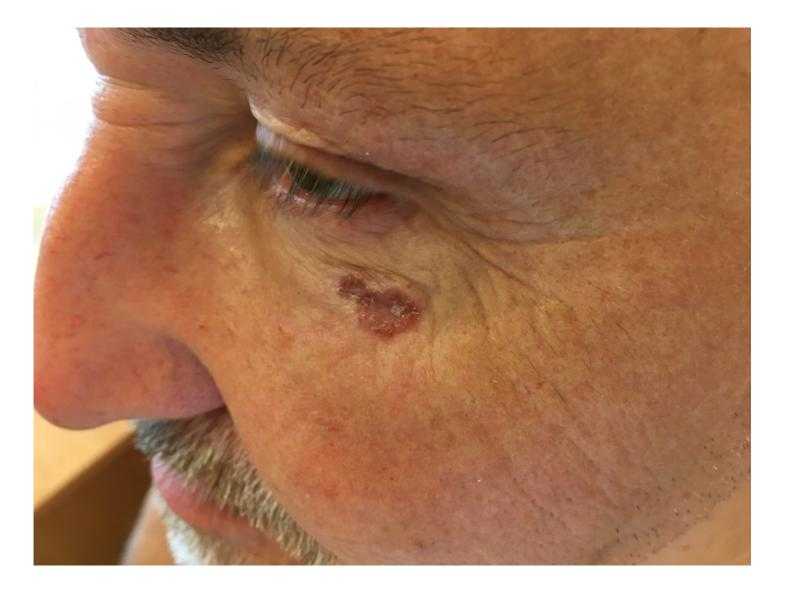

40 y.o., male

Hypertension, heavy smoker

Allergies unknown

Drug treatment: Prestarium neo

Mother being treated for thyreopathy, father died to colorectal ca

10 months treated for stomatitis aftosa

Th: penicilin, after treatment weeping leasions occured within the thoracal area

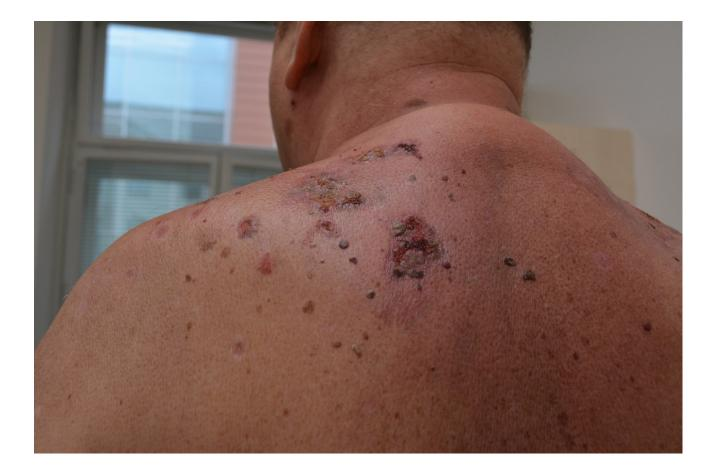

65 y.o., female

Have been treated for over 15 yrs for rheumatic arthritis and fibromyaliga

osteoporosis

Th: predniosn 20mg/ die

Manifest leasions in progress on the lower libs for 2 years now.

Ulcus on the lower limbs after radiotherapy.

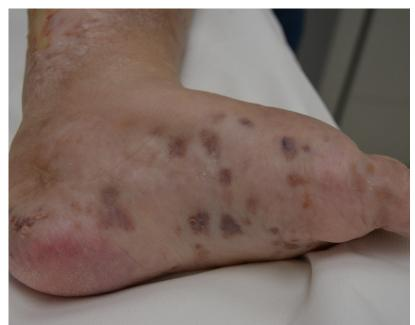

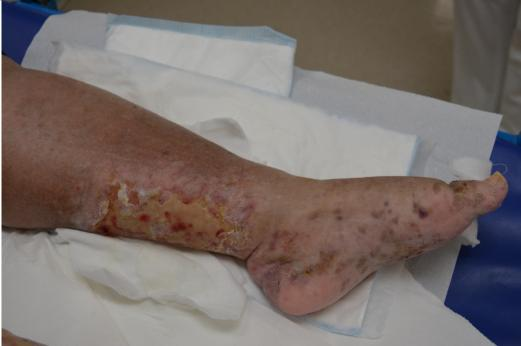

42 y.o., female

Treated for thyreopathy

Mother: rheumatic arthritis

Th: oral hormonal contraception

Comes for finding a painless pale spot on the side of the thoracal area. The spot appears to be firm in the center more than around the edges. A simmilar spot is found in the lower back area.

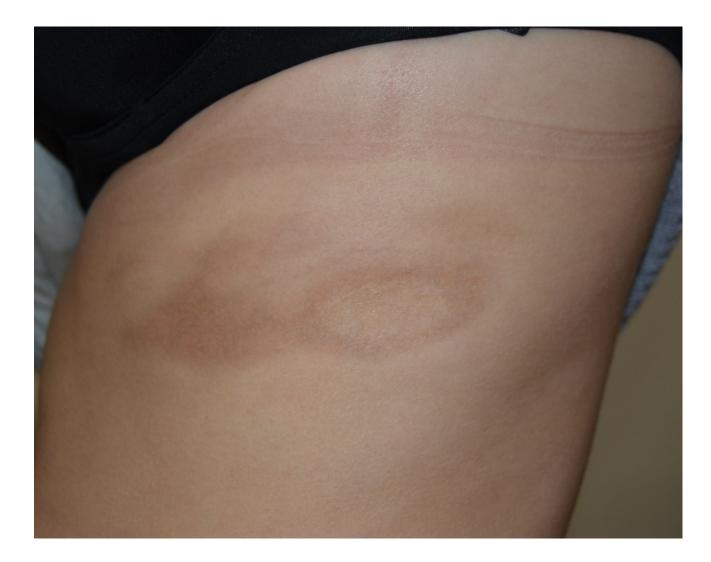

38 y.o., femalie

Treated for *Chlamydia pneumoniae* (1 year ago), very tired since then, unable to work.

Allergies: fish, milk, nuts

#### Th: cetirizin

Comes for itchy skin, since 6 months ago there are several painful nodules appearing on her back and in the scalp. The nodules tend to open up after few days and release unsually looking liquid with "very strange white chunks".

There are more appearing, Th not succesful so far.

