

Cutaneous T-cell lymphoma – combination modalities in treatment

Vašků V.

Ist Dept. of Dermatology and Venereology,
Medical Faculty Masaryk University and
St. Ann's Faculty Hospital, Brno,
Czech Republic

Cutaneous T-cell lymphoma (CTCL)

- **Larger spectrum of diseases with two characteristic features:**
 - **1. Malignant expansion of T- cells clones stopped on the way from bone marrow precursor cells to helper cells**
 - **2. Forming and location of lymphoma in the skin**

CTCL¹: EORTC² Classification

- **Indolent**
 - Mycosis fungoides (MF)
 - Mycosis fungoides plus follicular mucinosis
 - Pagetoid reticulosis
 - Large-cell CTCL, CD30+
 - Lymphomatoid papulosis
- **Aggressive**
 - Sézary syndrome (SS)
 - Large-cell CTCL, CD30-
 - Immunoblastic T-cell lymphoma
 - Pleomorphic T-cell lymphoma
- **Provisional**
 - Granulomatous slack skin
 - CTCL, pleomorphic small/medium-sized T-cell lymphoma
 - Subcutaneous panniculitis-like T-cell lymphoma

¹ CTCL Cutaneous T-Cell Lymphoma, ² EORTC European Organisation for Research and Treatment of Cancer

Cutaneous T-cell lymphoma

- **Three stages of CTCL with epidermotrophism:**
 - **I. Eczematoid stage (premycotic, patch stage)**
 - **II. Infiltrative stage (plaque stage)**
 - **III. Tumor stage**
- **The disease usually proceeds from stage to stage, various alterations of more stages can be present simultaneously as well.**

CTCL: Stage and Prognosis

	<u>IA</u>	<u>IB</u>	<u>IIA</u>	<u>IIB</u>	<u>III</u>	<u>IVA</u>	<u>IVB</u>
5-year DSS (%) *	100	96	68	80	40	0	
10-year DSS (%)	98	83	68	42	20	0	
Median survival (yr)	>32	12.1	10.0	2.9	3.6-4.6	1.1	1.1
ODP (%) [†]	9	20	34				
5-year RFS** (%)	50	36	9				
10-year RFS (%)	31	3					

¹ DSS, disease-specific survival; ² ODP, overall disease progression; ³ RFS, relapse-free survival

Methods used for CTCL treatment in the 1st Dept. of Derm. in Brno

- **Topically**: steroids
tar
- **Phototherapy**: UVB 311 nm
SUP
CUP
PUVA
- **Photodynamic therapy**
- **Systemic treatment**: acitretin
Interferon α 2a
Interferon α 2b
(steroids)
bexarotene
- **Radiotherapy** in co-operation with Dept. of Oncology

Our experience with combination of therapeutical modalities for advanced CTCL

- PUVA / UVB 311nm + retinoids
- PUVA + interferons
- PUVA + retinoids + interferons
- PUVA + retinoids + interferons +
radiotherapy
- PUVA + bexarotene
- Other combinations

Therapy of CTCL patients according to staging



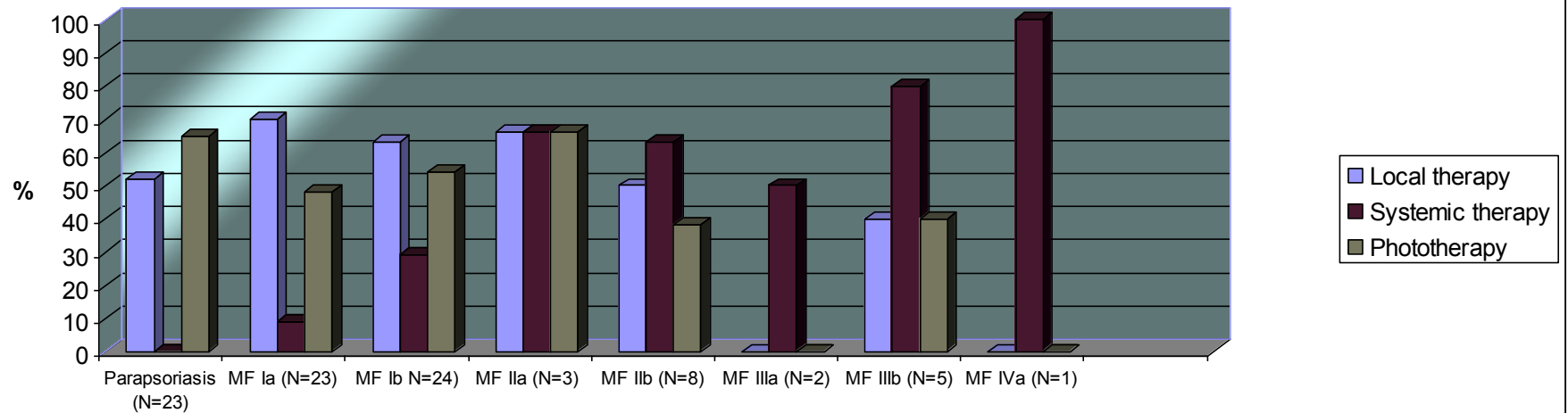

Bexarotene Properties

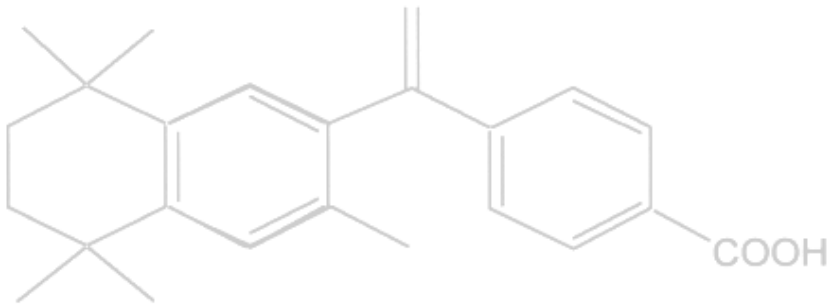

- Novel retinoid rexinoid
- Selective retinoid X receptor (RXR) antagonist
- Modulates expression of genes regulated by retinoid response elements
- Available as topical or systemic treatment
- Mono- or combination therapy

Bexarotene: Adverse Events

Adverse event	Incidence by initial dose (mg/m ² /day)	
	300 (n=84)	> 300 (n=53)
Hyperlipidaemia	79%	79%
Hypercholestaemia	32%	62%
Headache	30%	42%
Hypothyroidism	29%	53%
Pruritus	25%	15%
Asthenia	20%	45%
Leukopenia	17%	47%
Rash	17%	23%
Infection	13%	23%
Exfoliative dermatitis	10%	28%
Diarrhoea	7%	42%
Anaemia	6%	25%
Anorexia	2%	23%



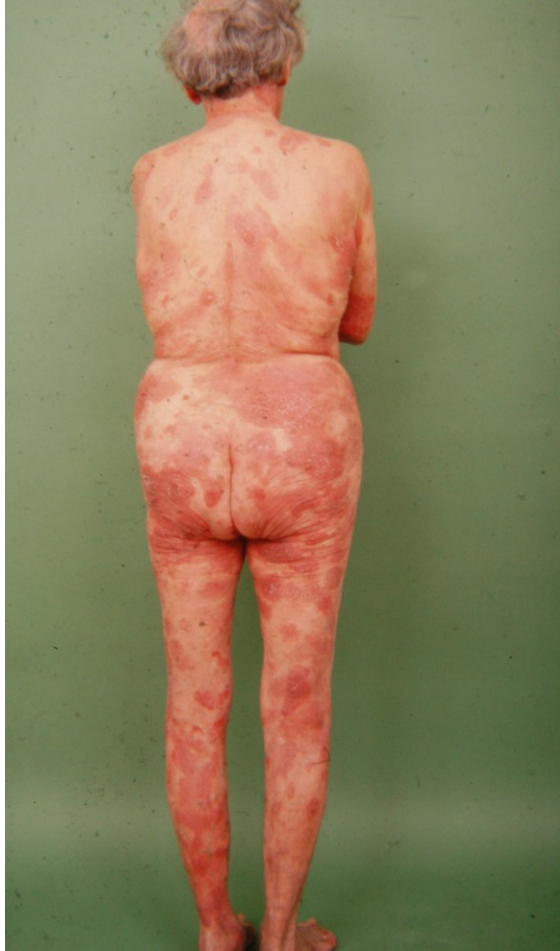

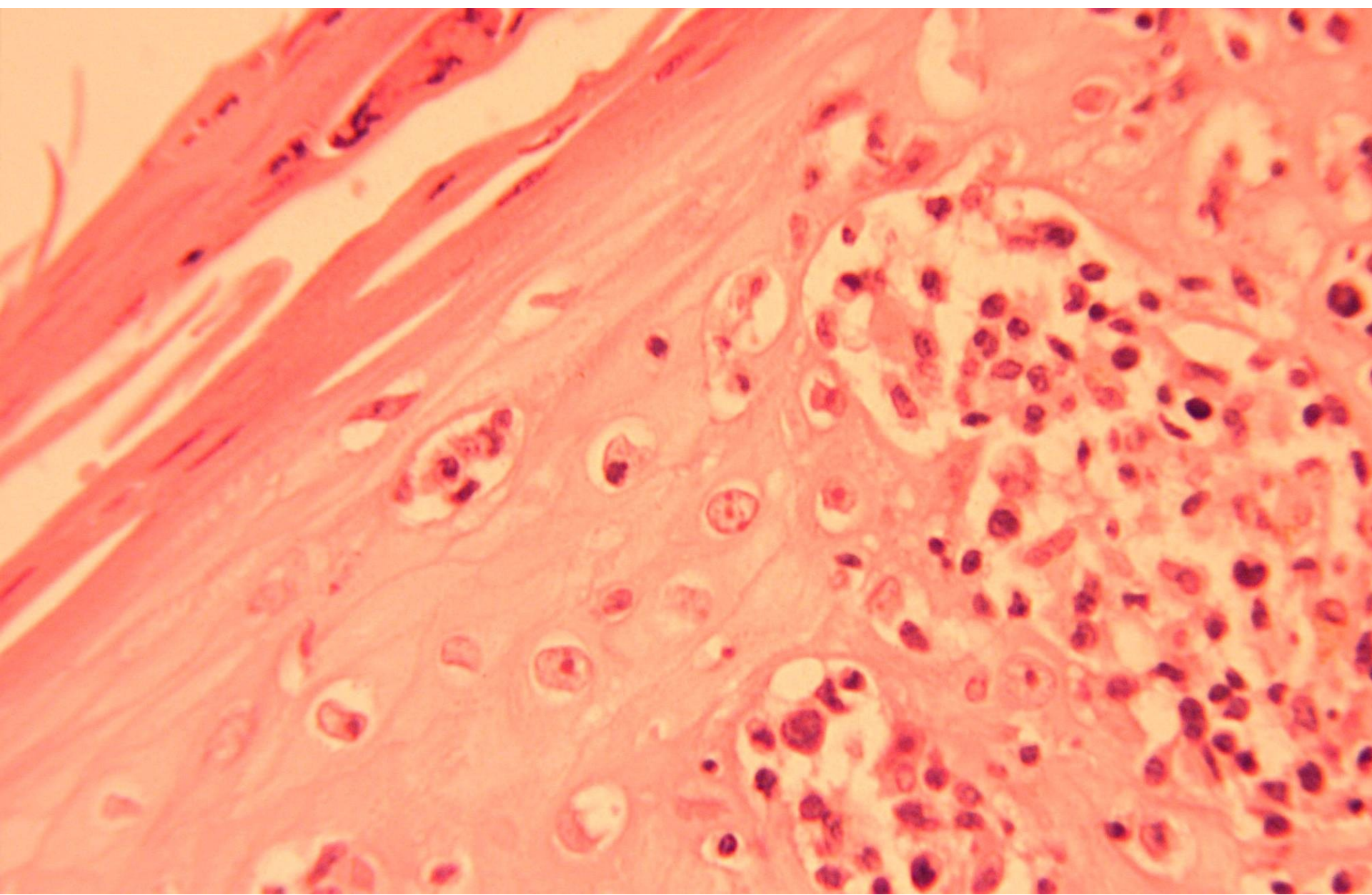

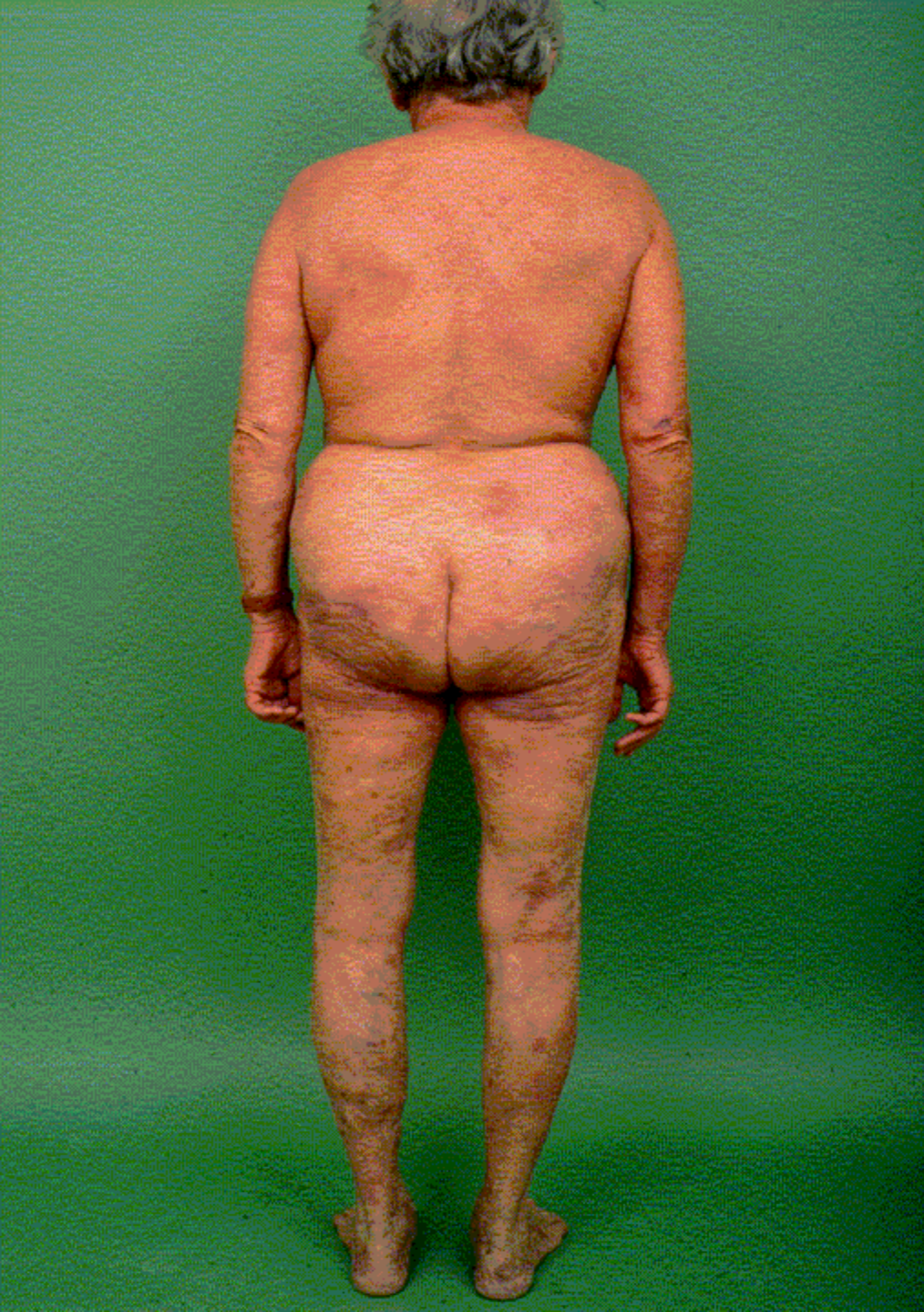

MF, after six month of
PUVA



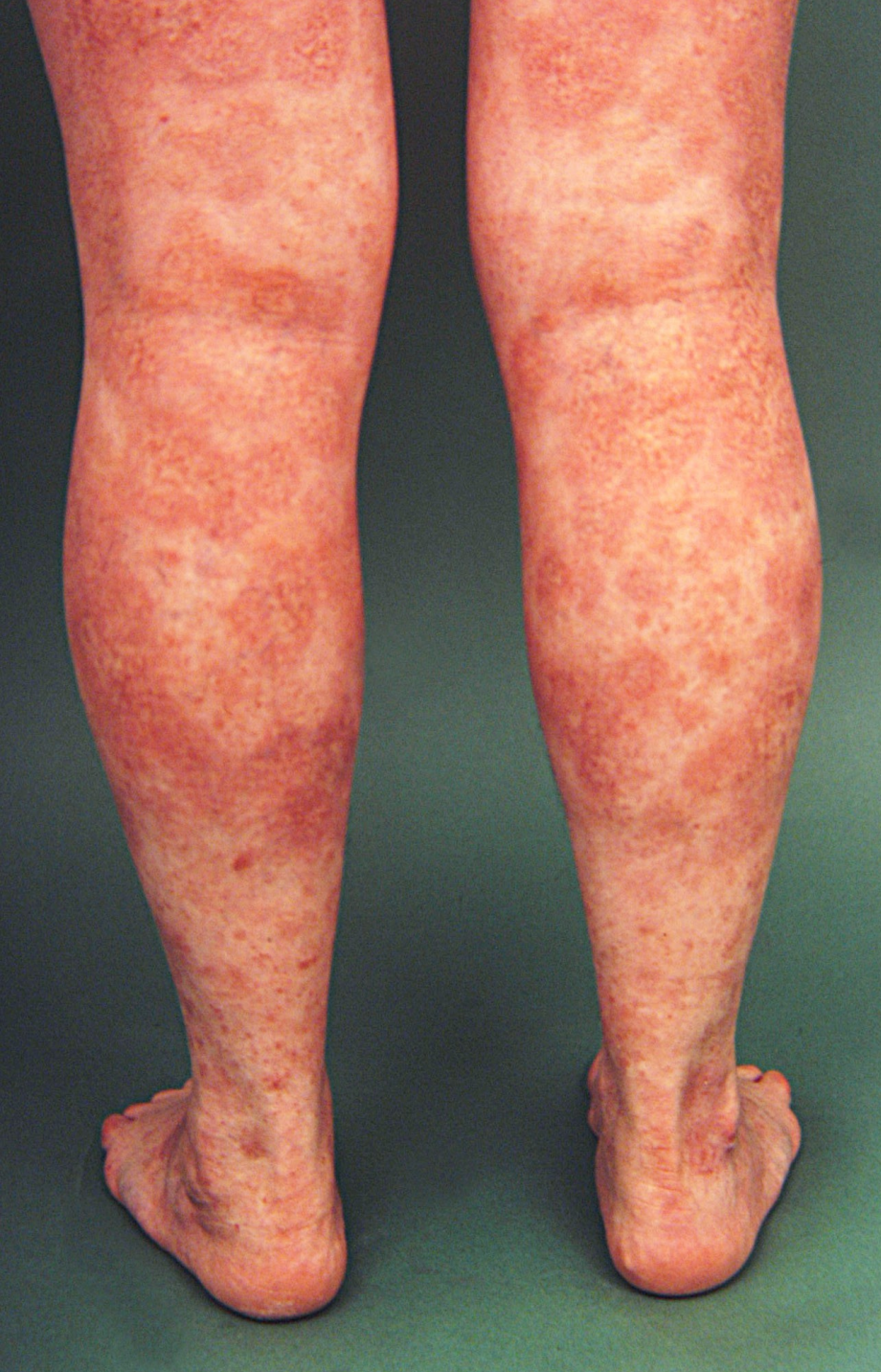

MF, lichenoid form, 1999



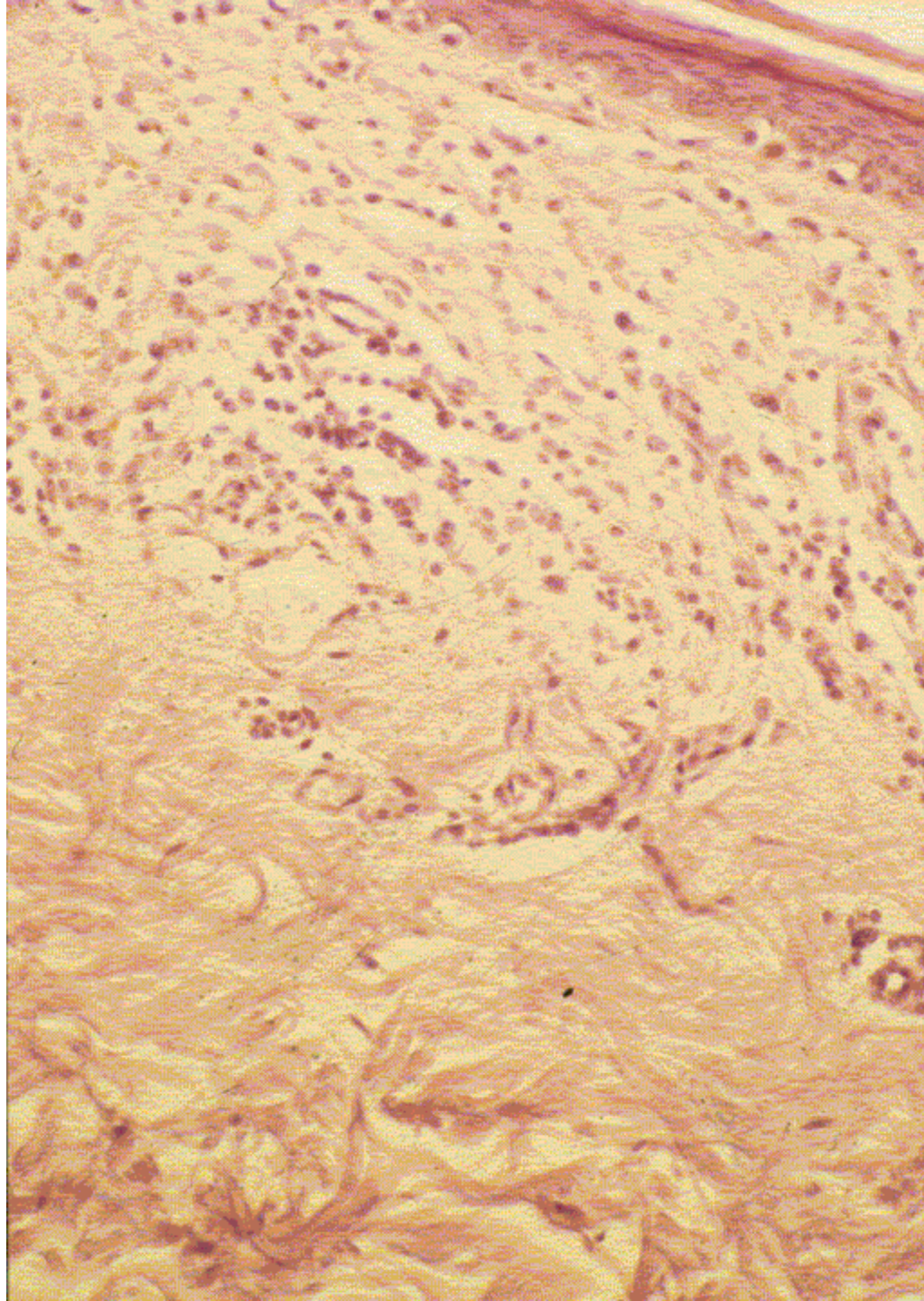

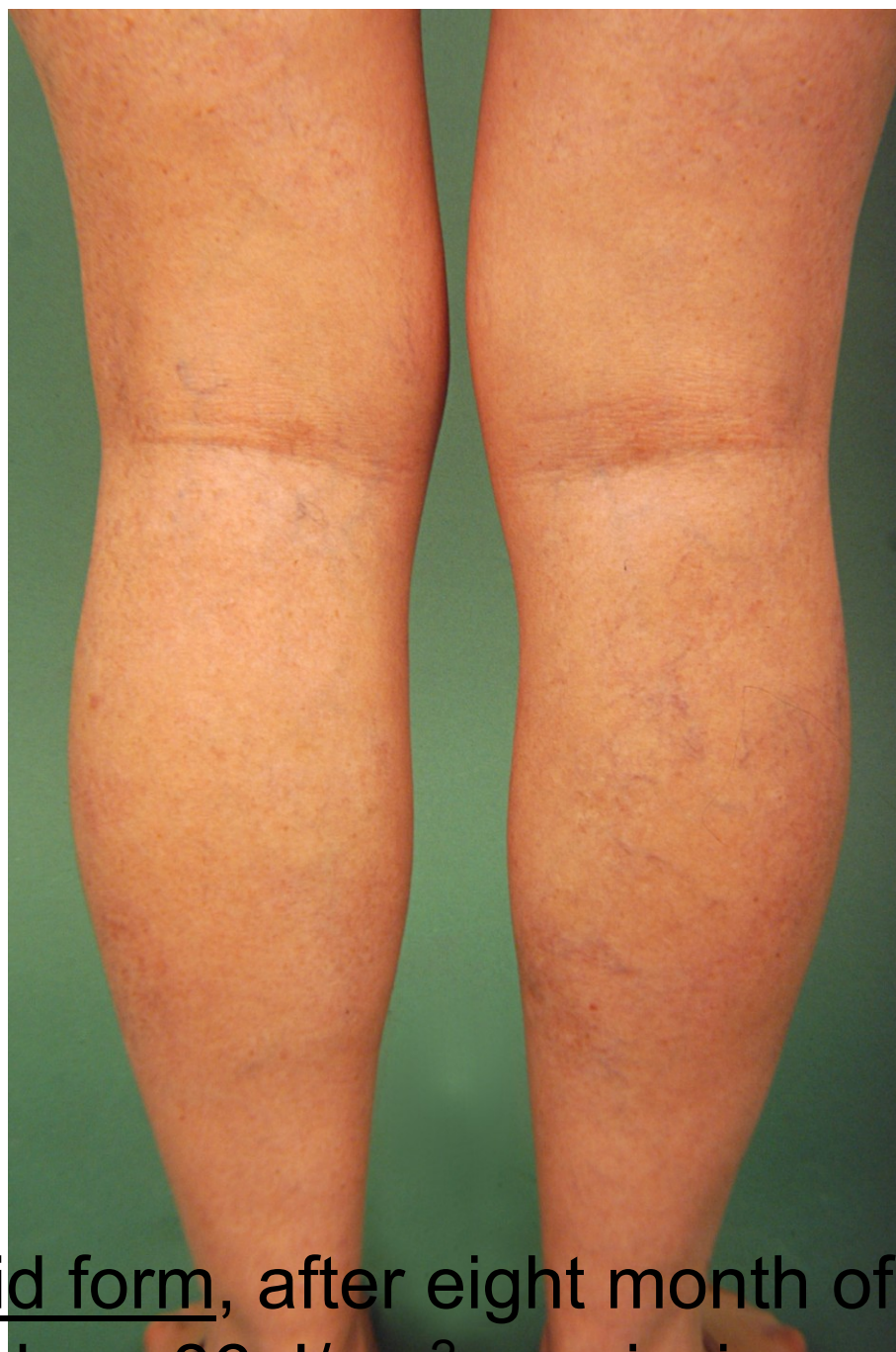

MF, lichenoid form, after eight month of PUVA,
cumulative dose 86 J/cm², remission until now

A close-up photograph of human skin affected by Sézary syndrome. The skin is covered with numerous small, red, scaly patches of varying sizes, some of which are more prominent than others. The overall appearance is that of a widespread, chronic skin condition. The background skin has a normal texture and color, but the patches are clearly visible and distinct.

Sézary syndrome 1998



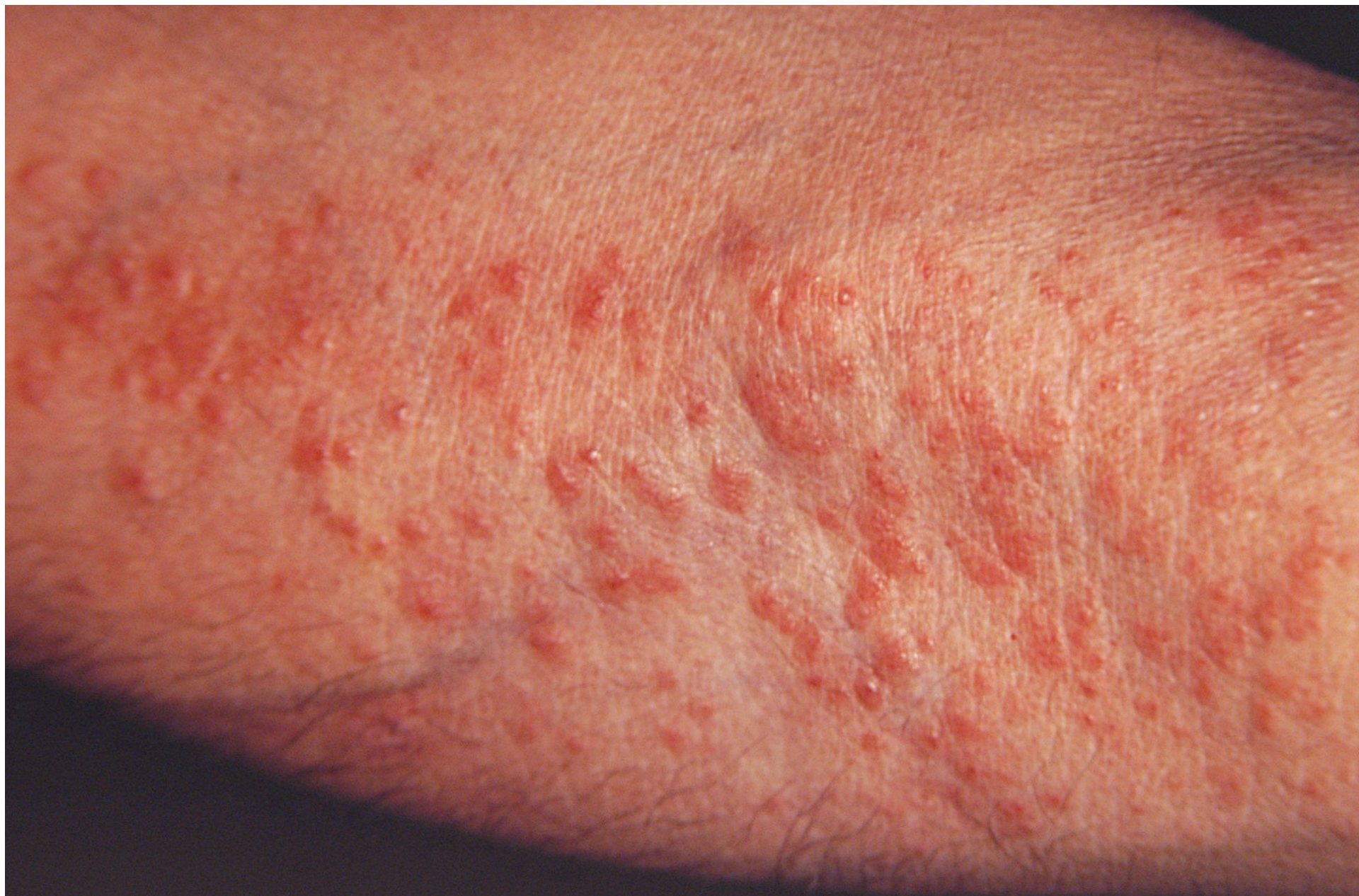

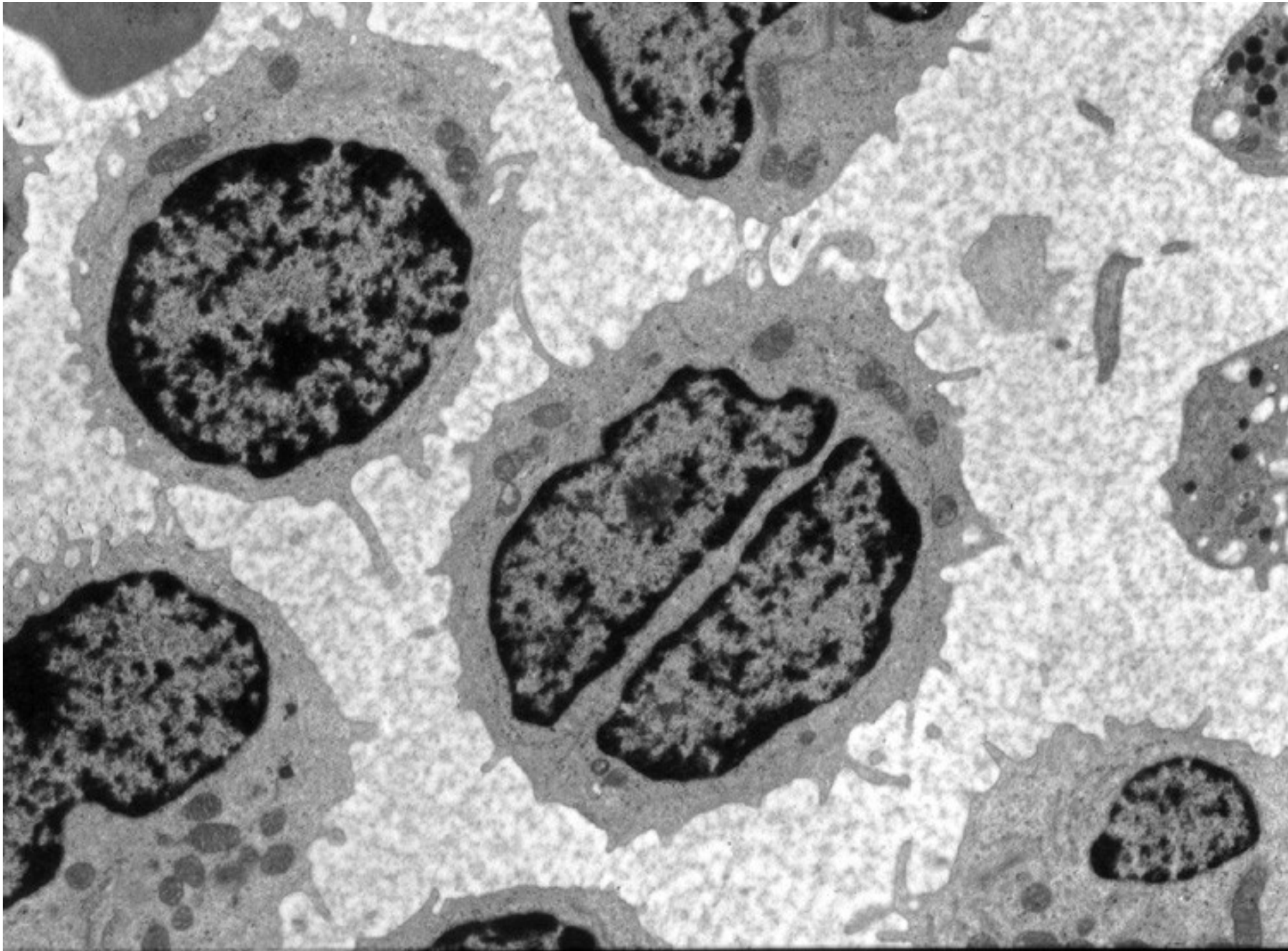

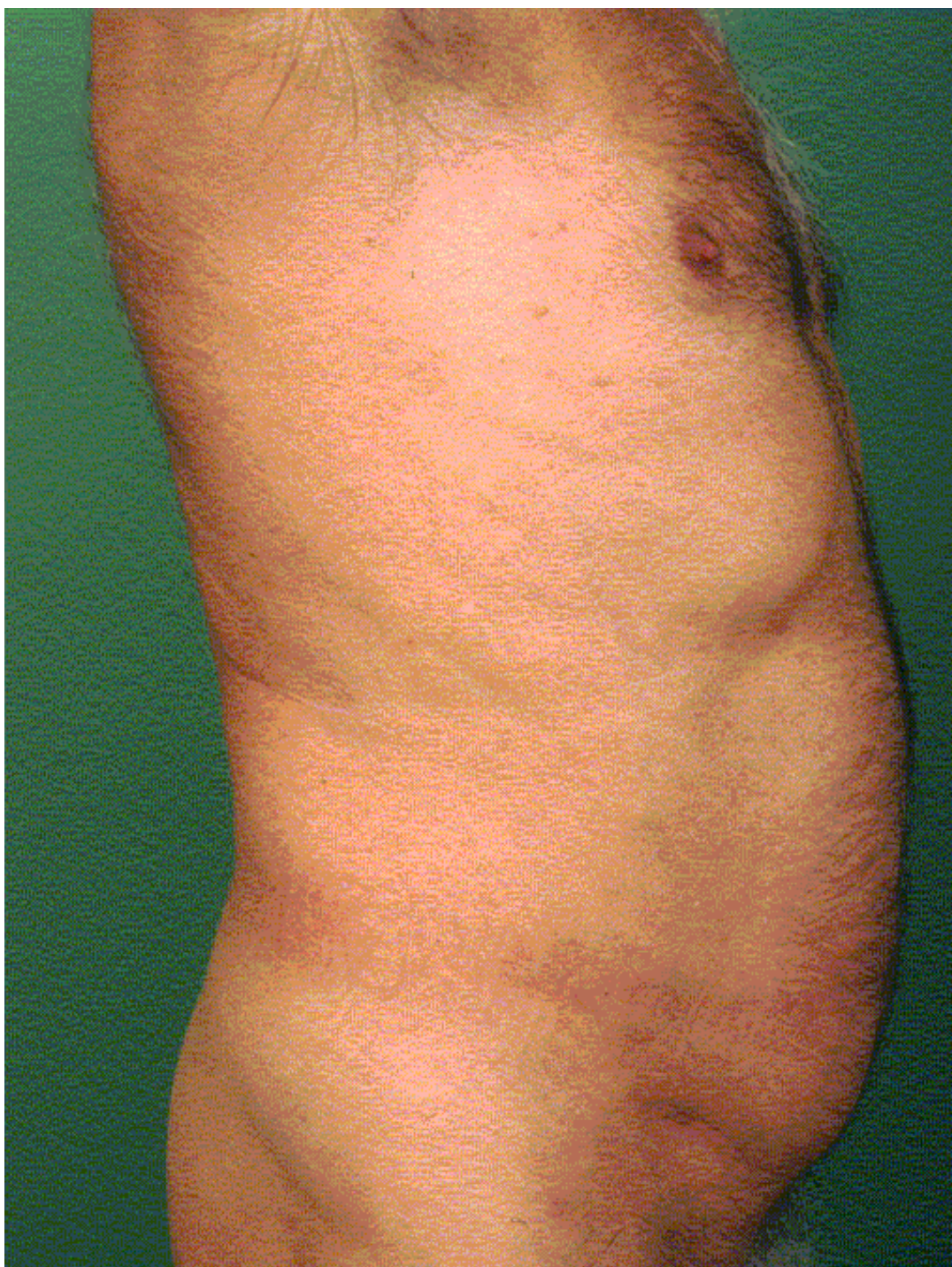

Sézary syndrome,
after rePUVA
1054 J/cm²



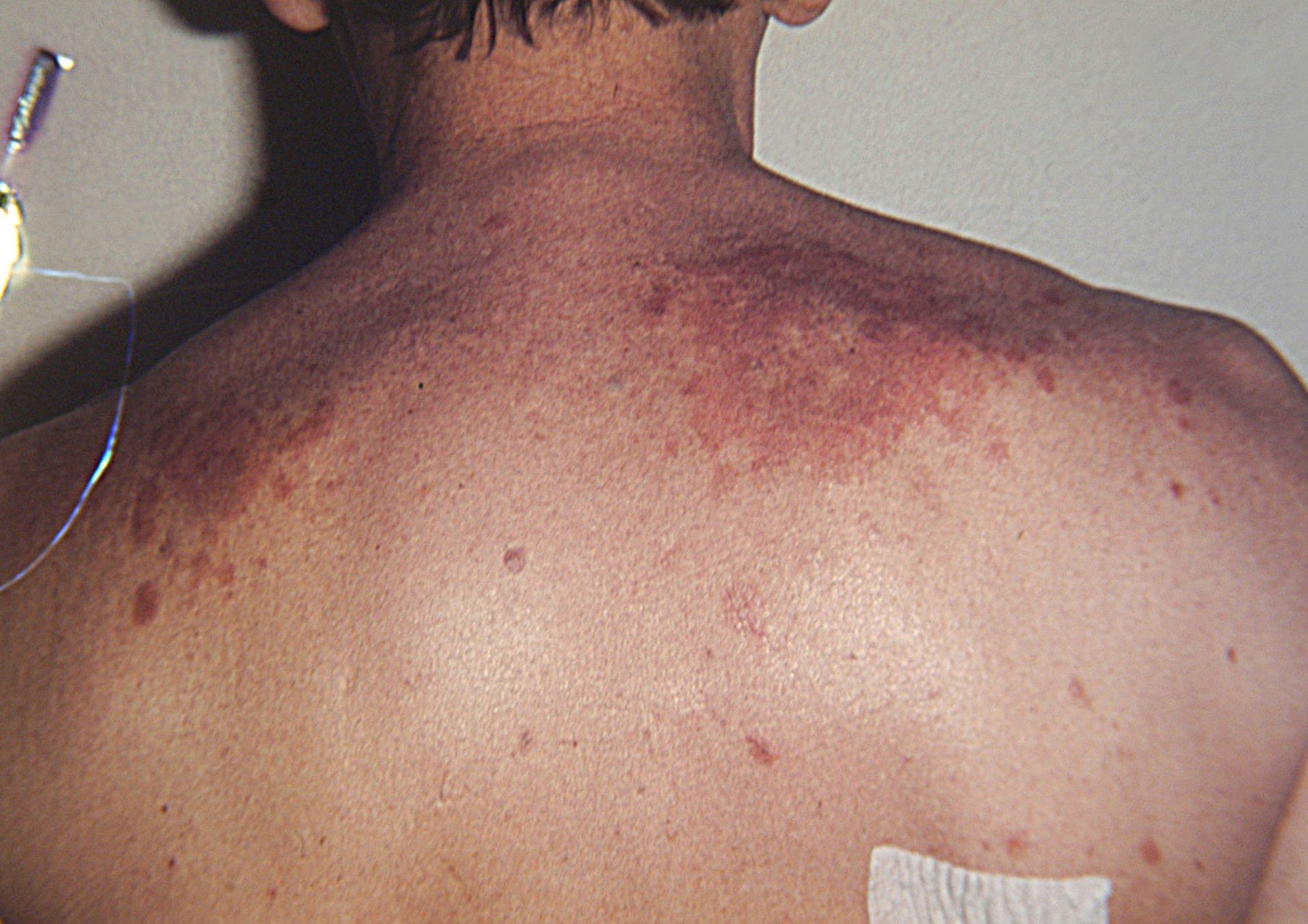

MF 1994





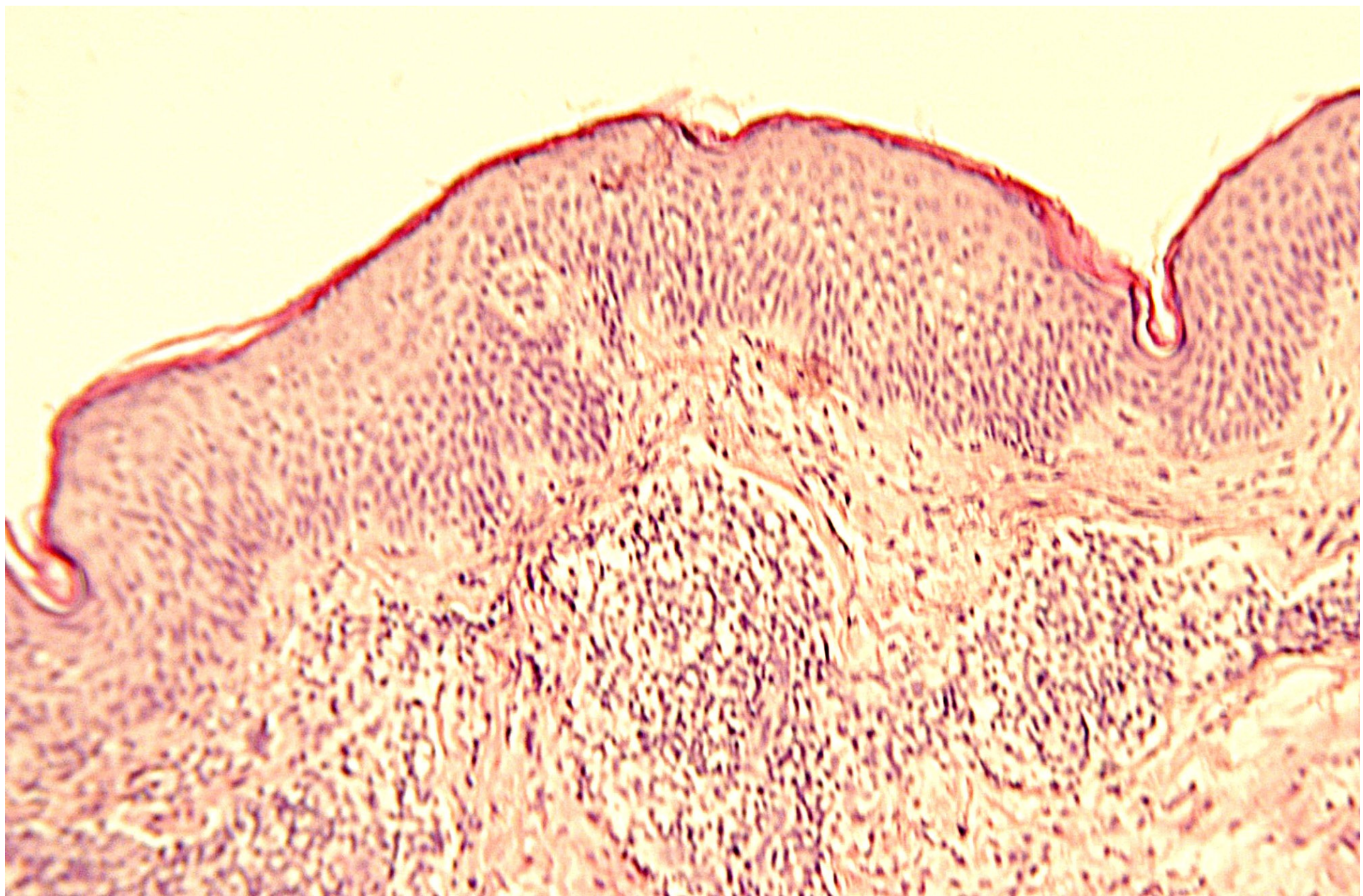

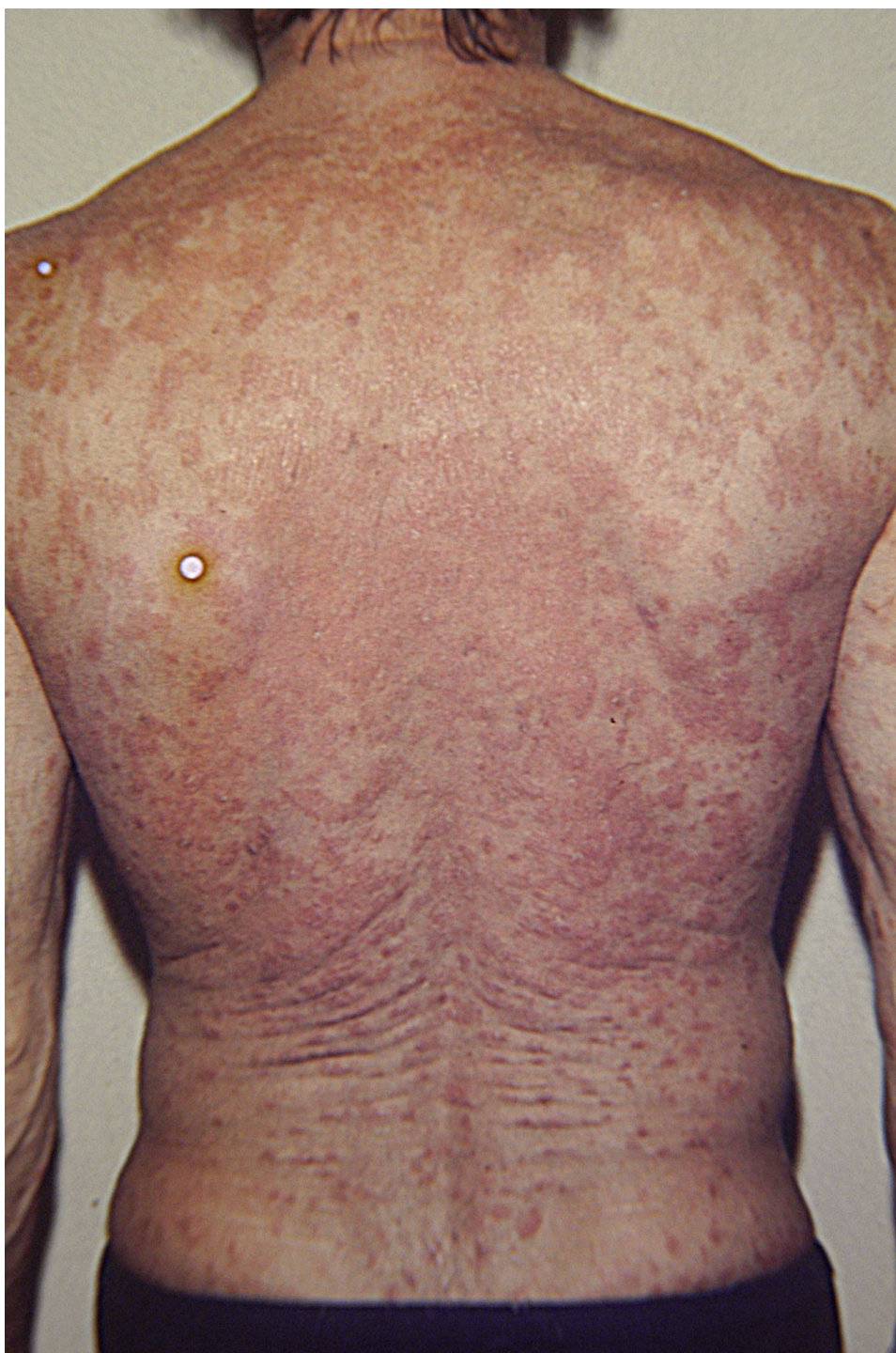

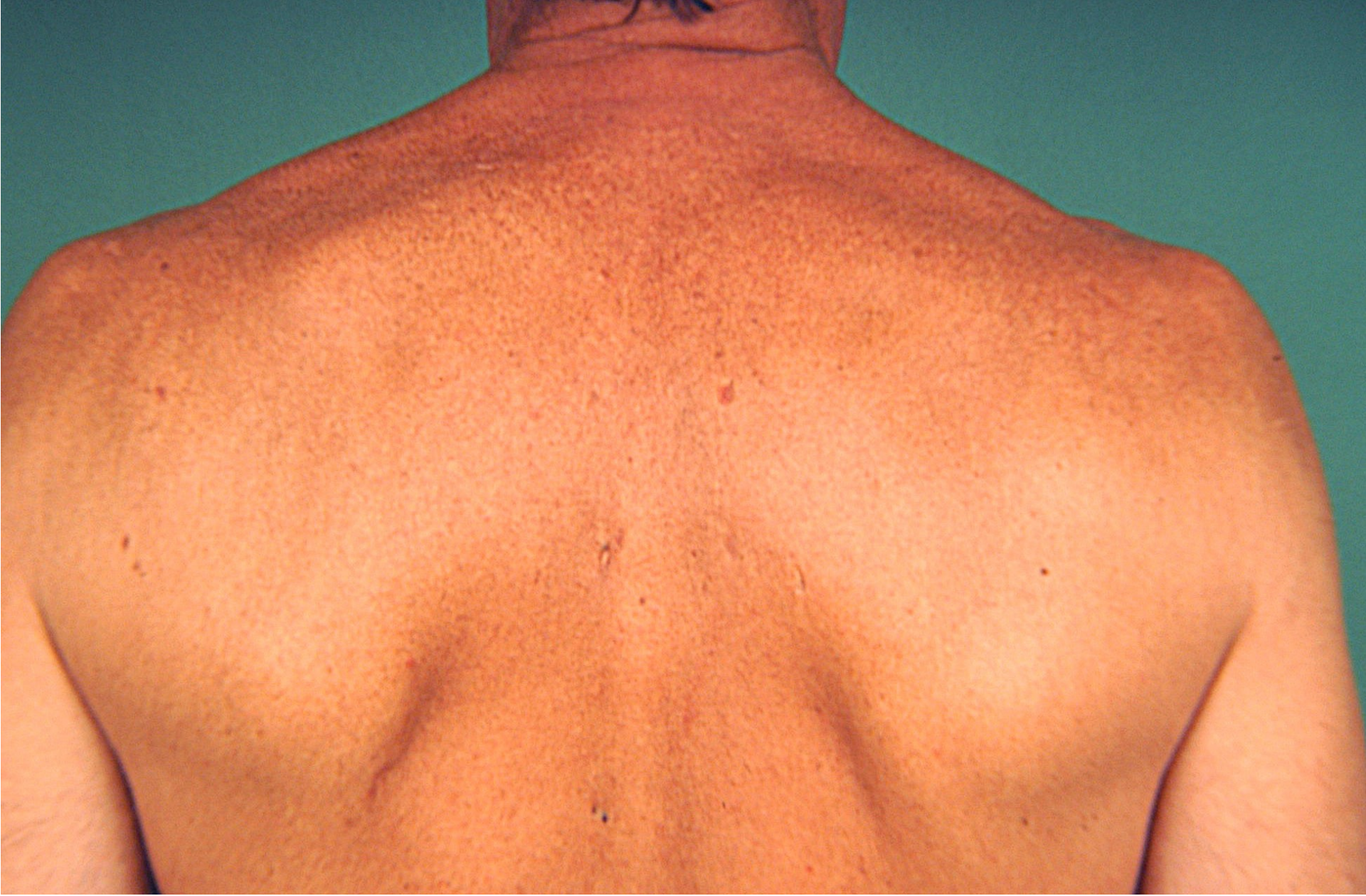

In remission after IFN α + acitretin until 2009



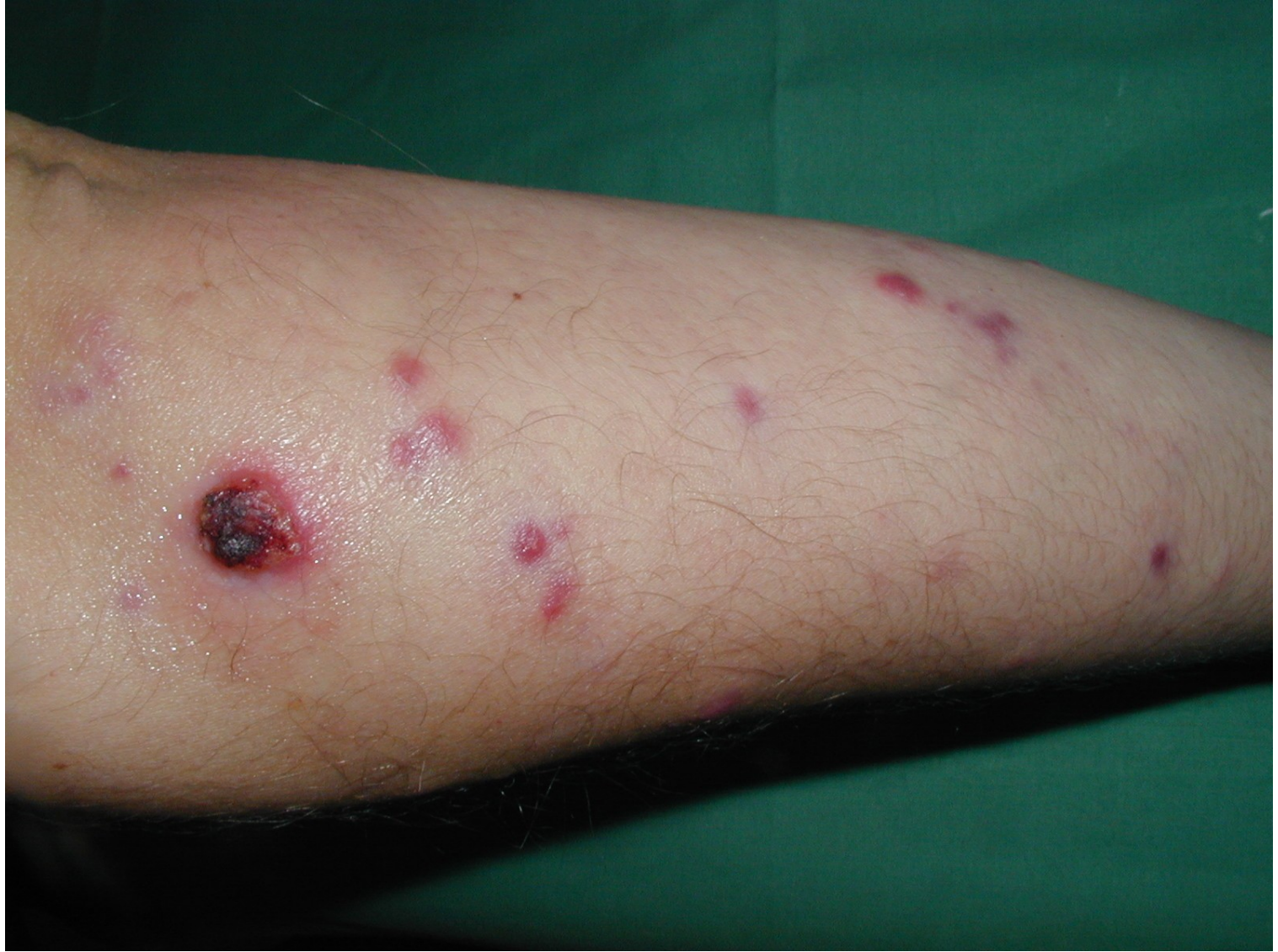

LyP

Immunophenotyping CD 20+

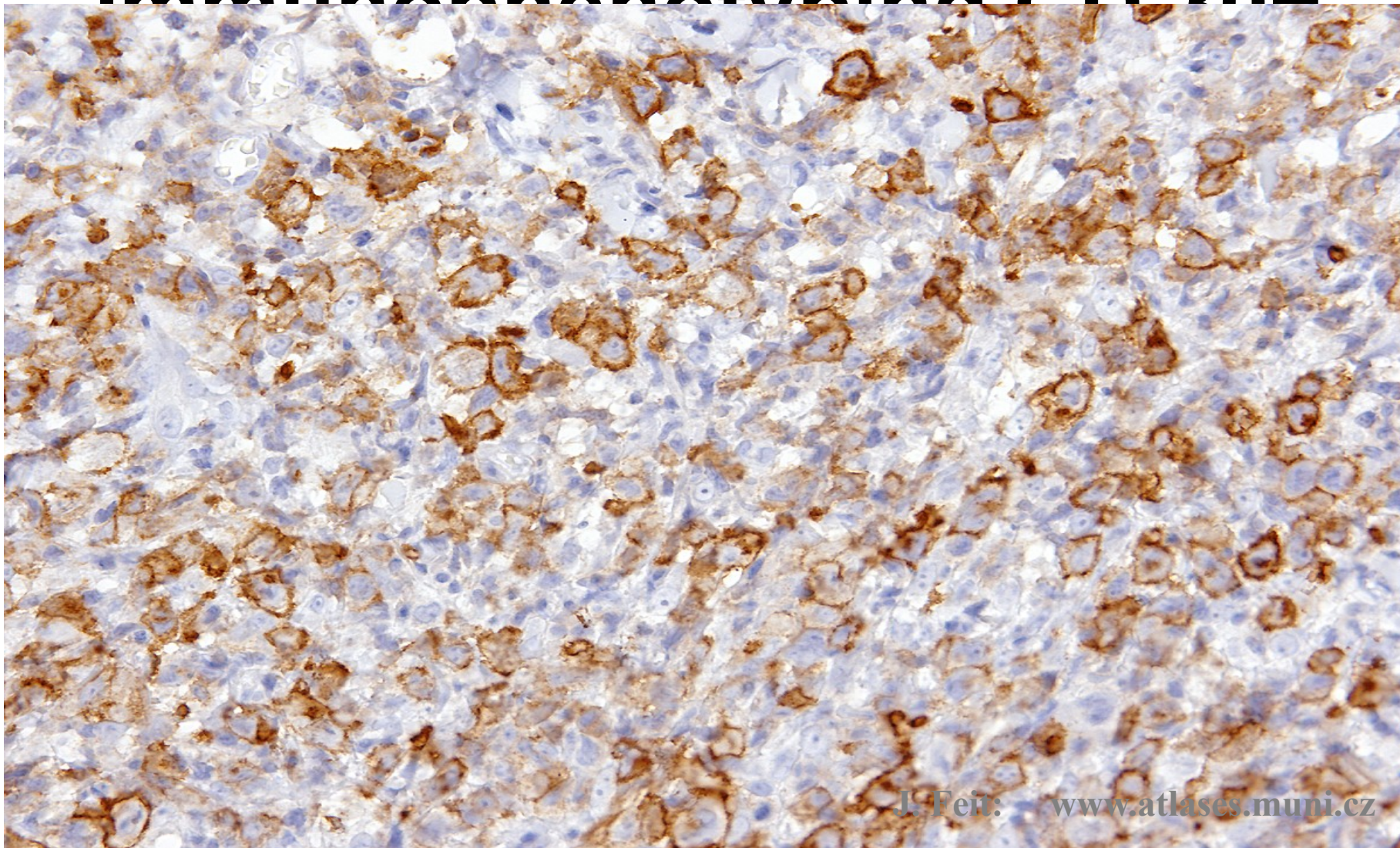

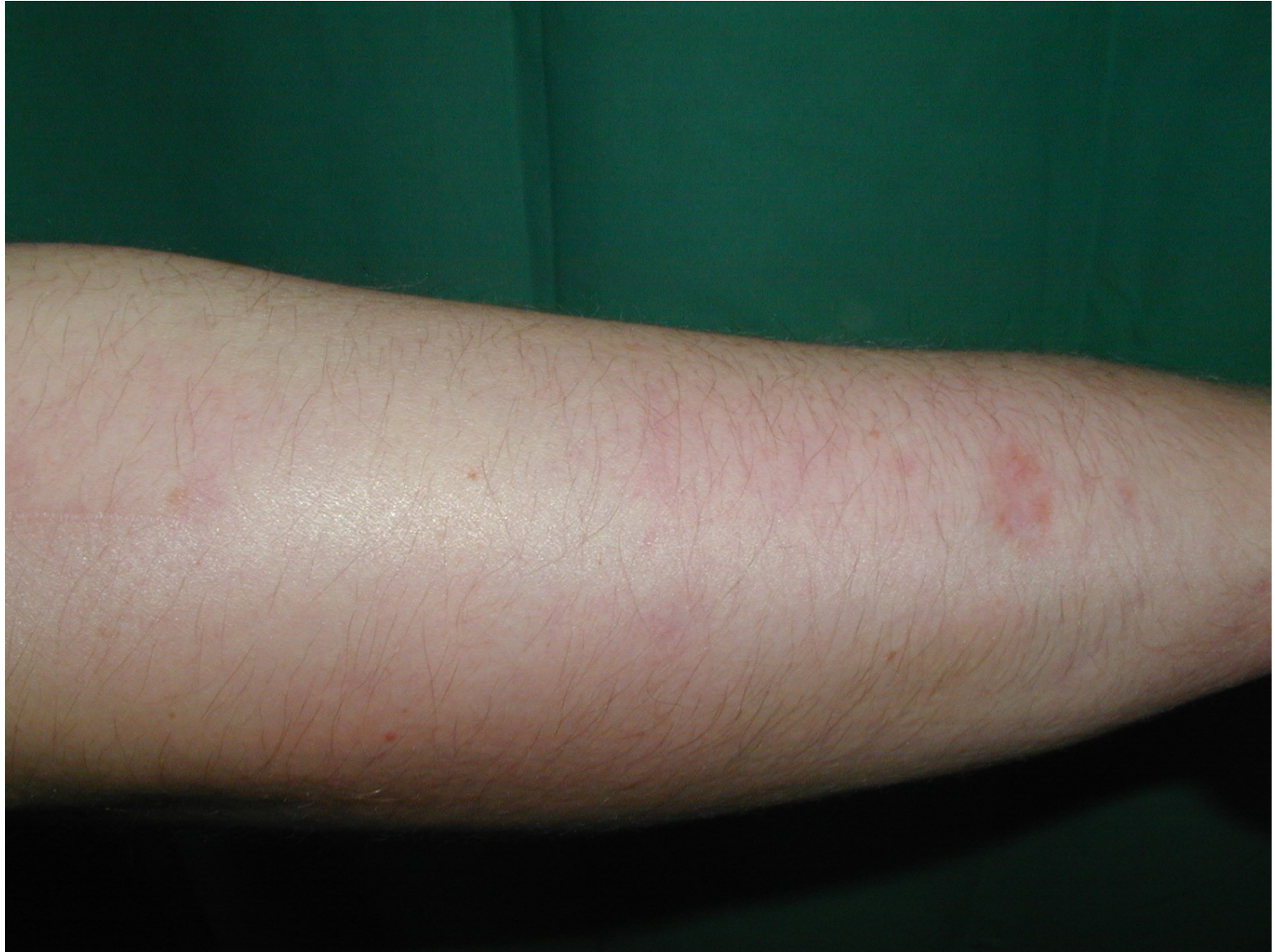

Remission after rePUVA treatment



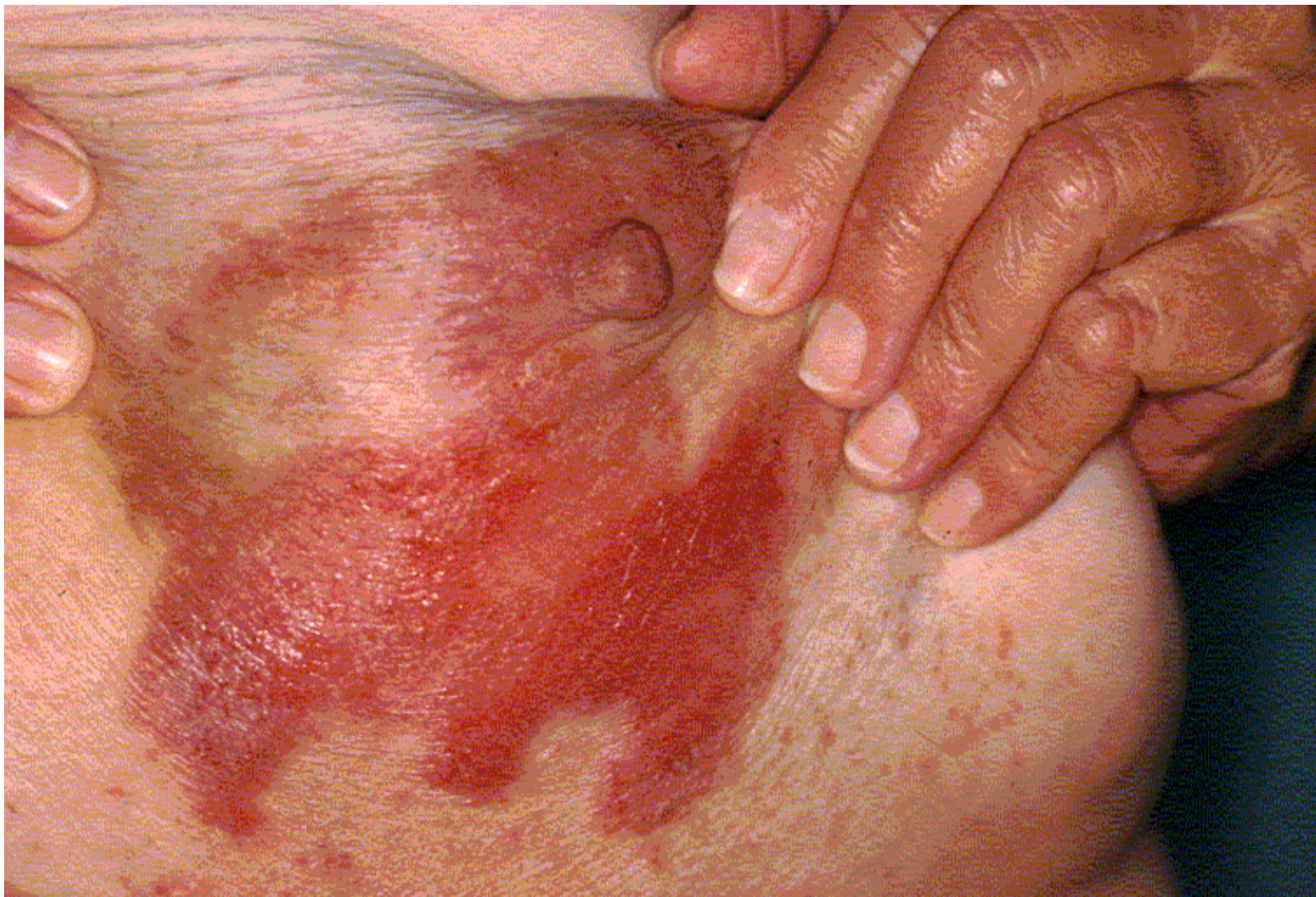

MF 1998

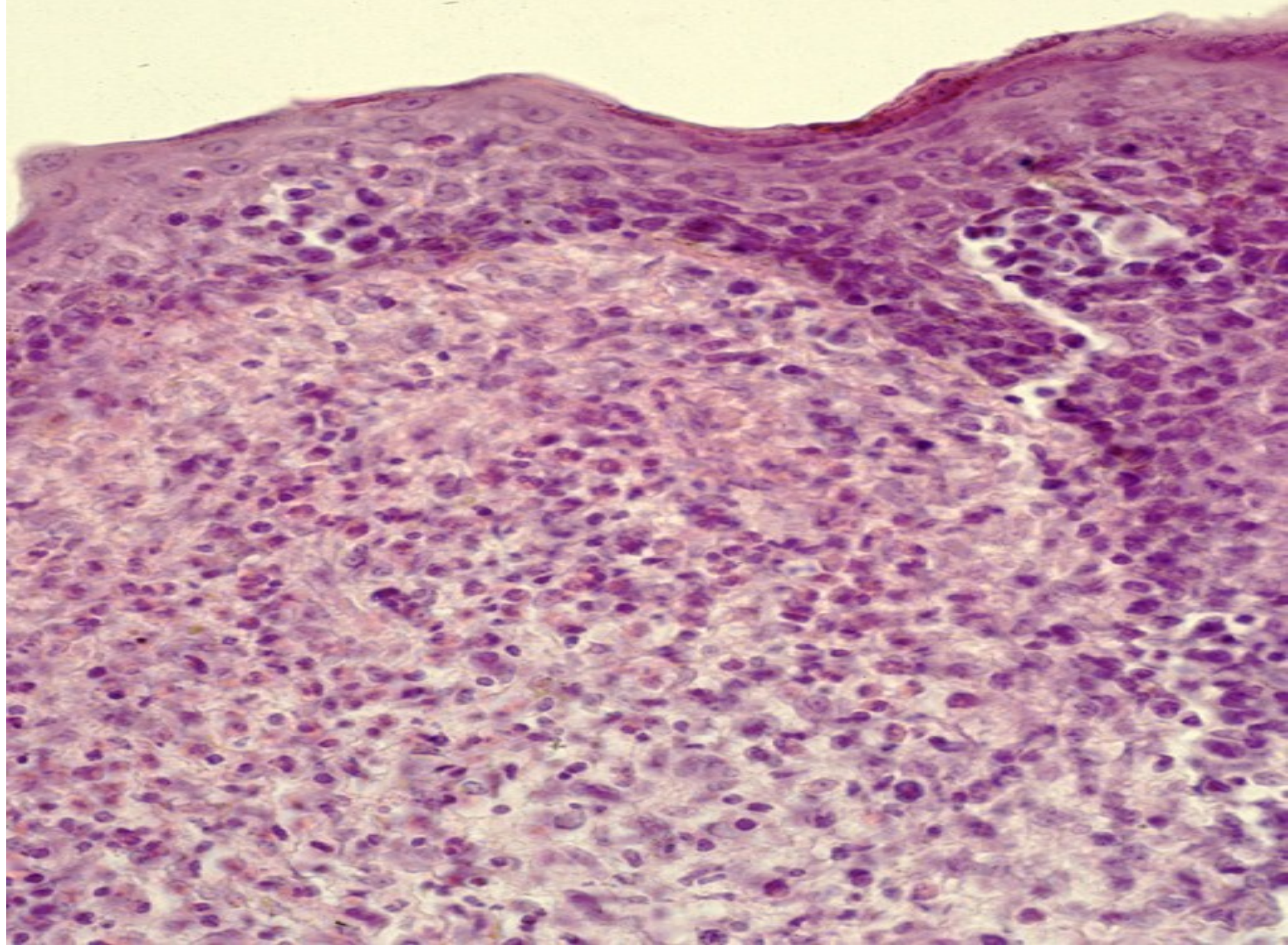

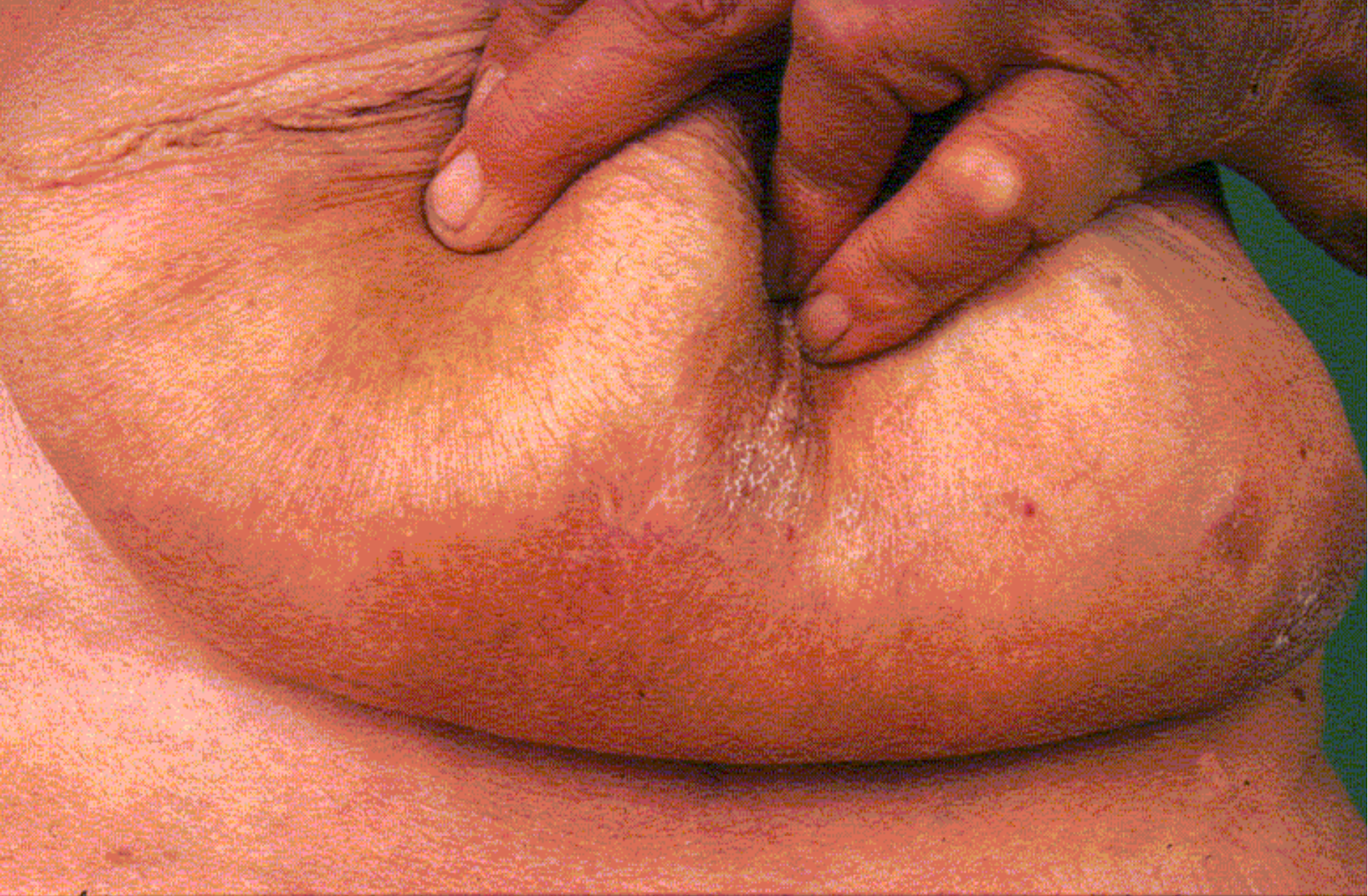

MF after 12 month of PUVA and Intron-A cumulative dose 210 J/cm², in remission with low dose of acitretin until now



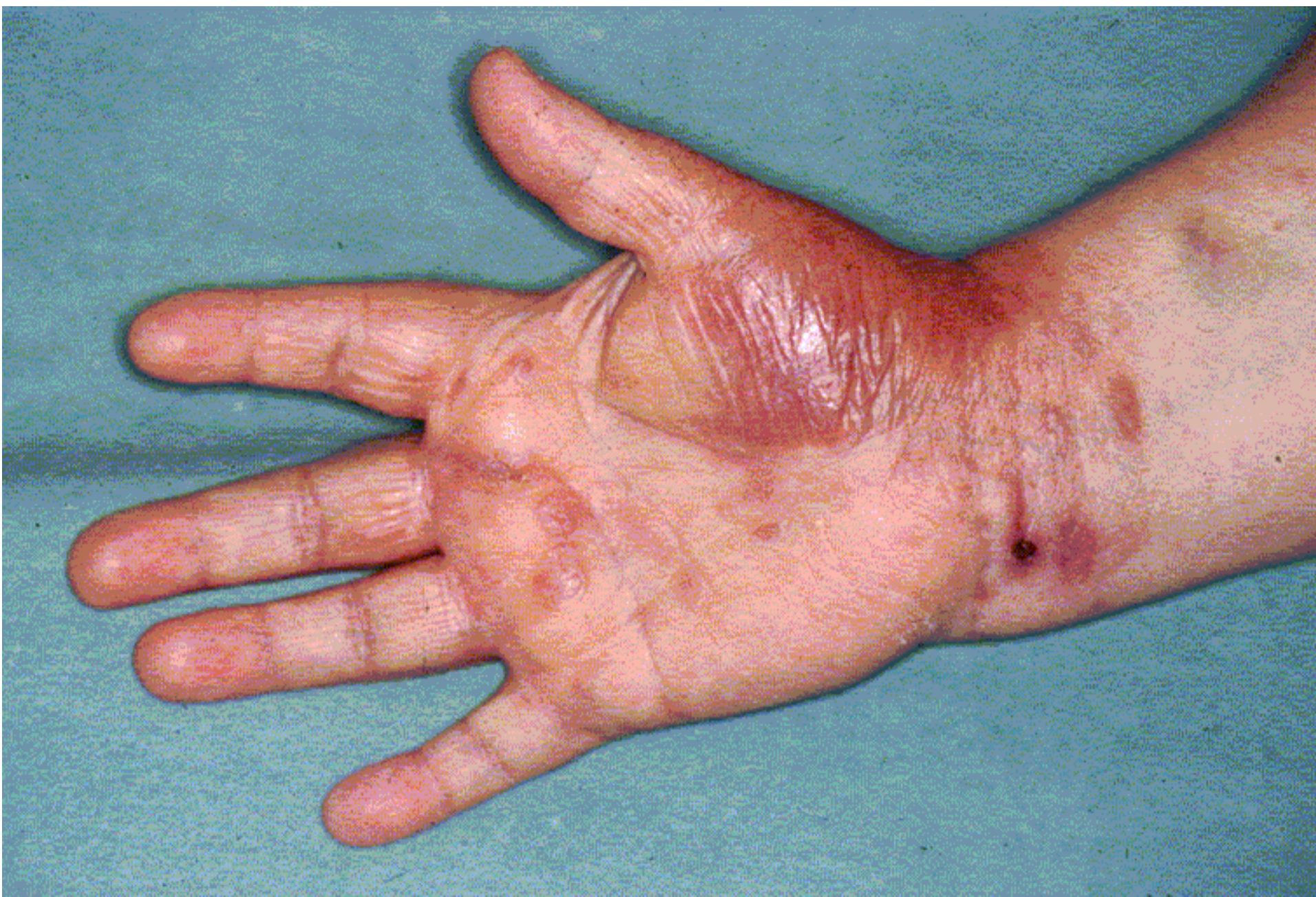

MF 1995





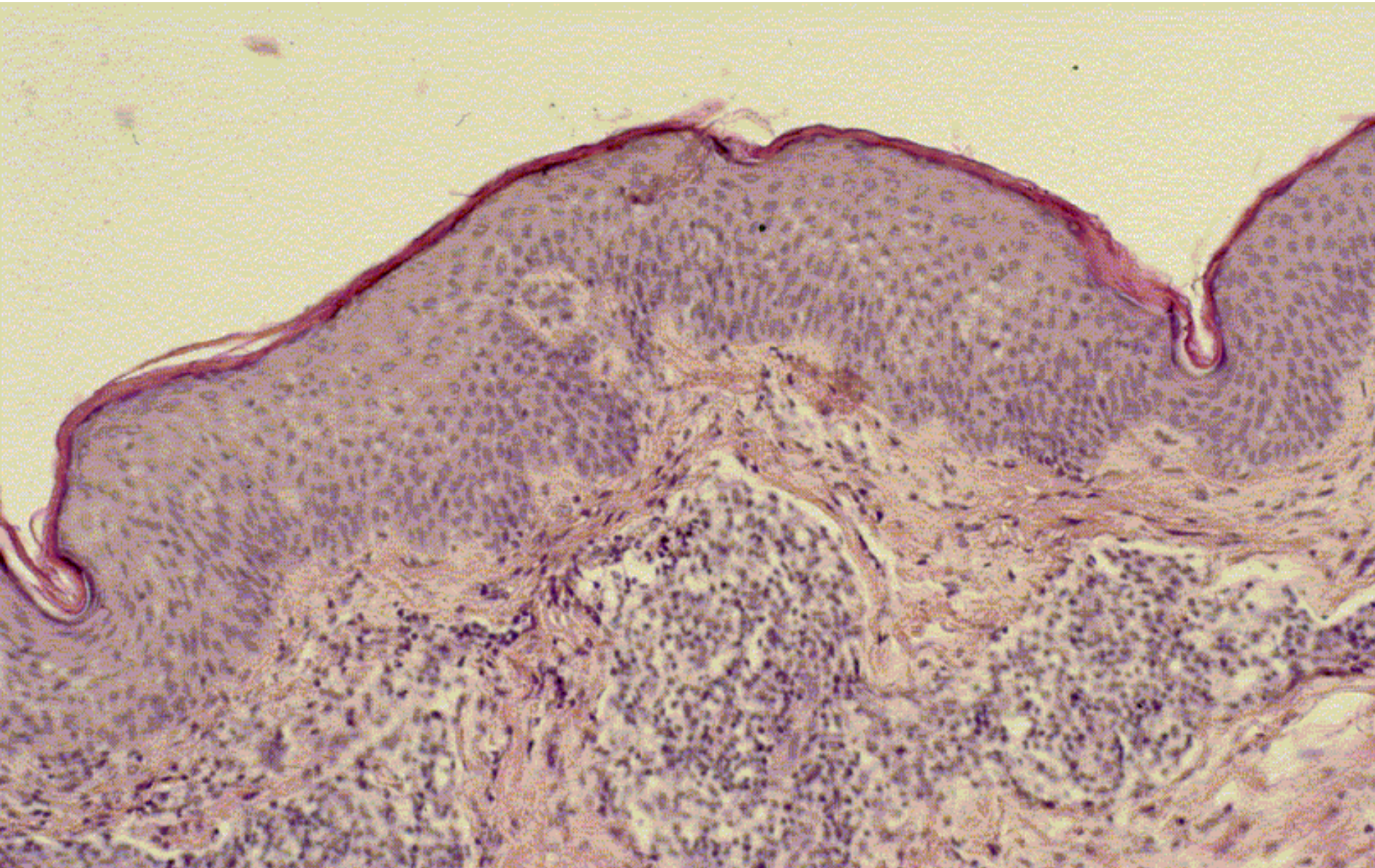

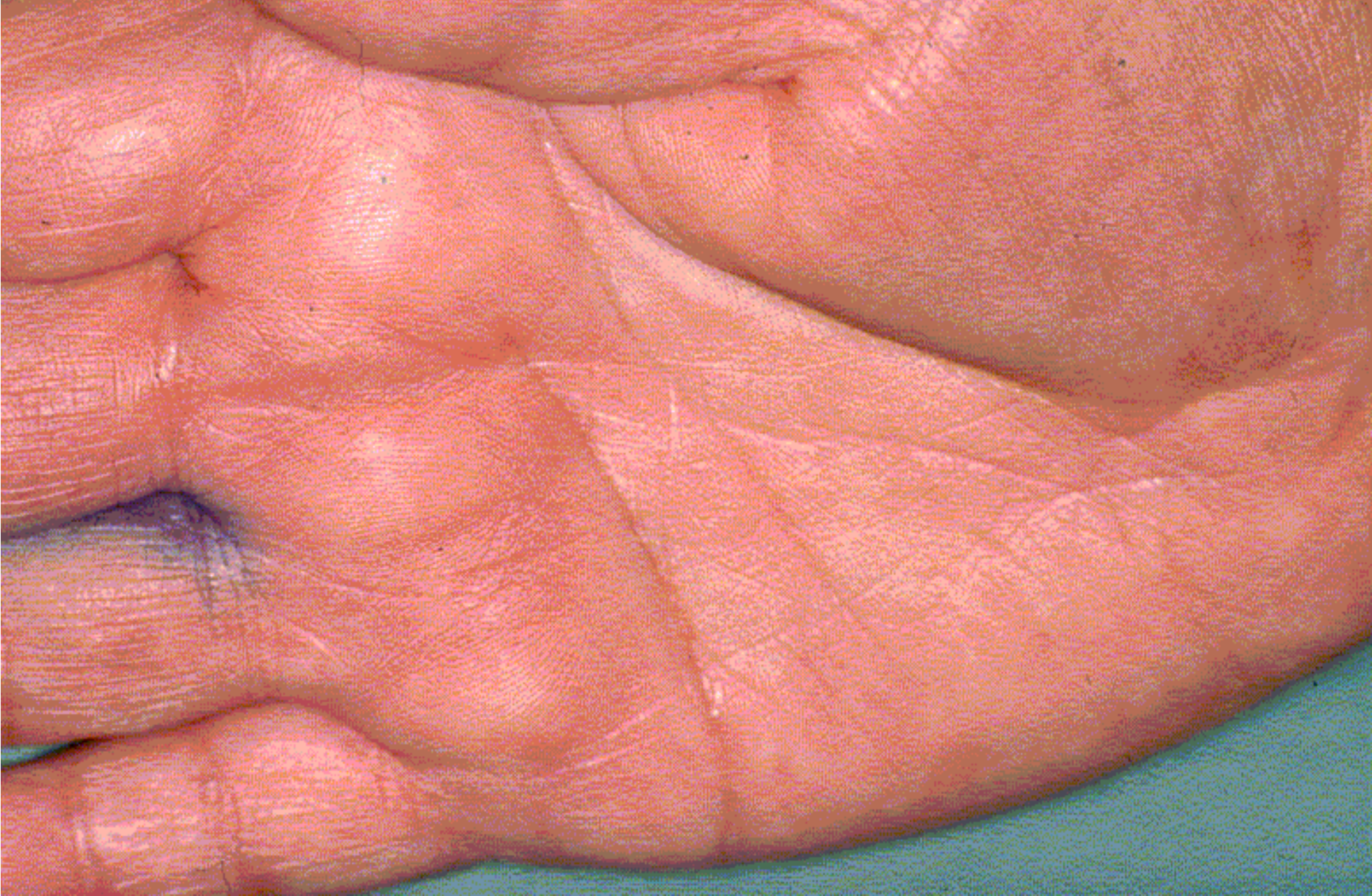

MF 1998,_after rePUVA, cumulative dose 500 J/cm²





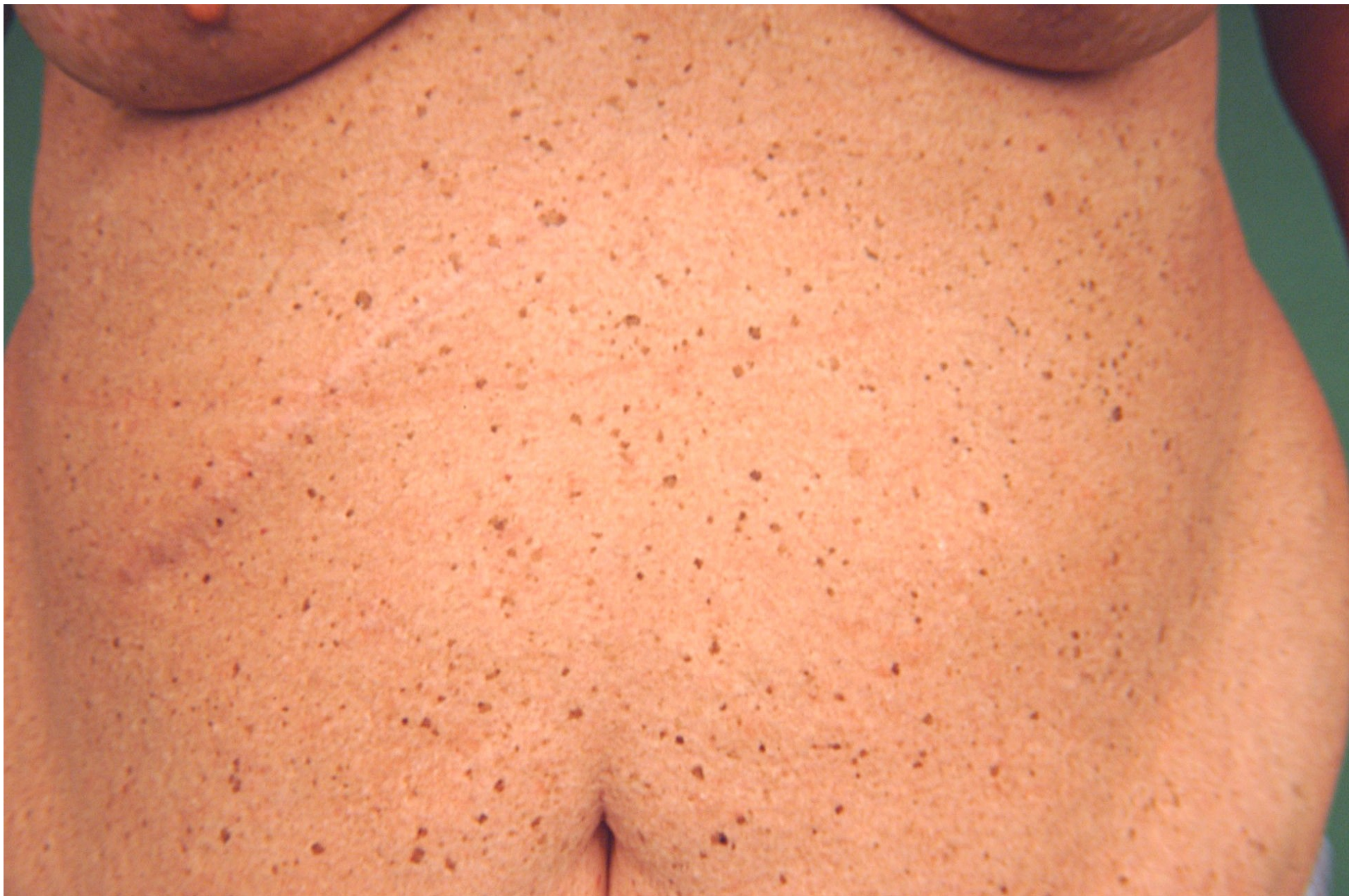

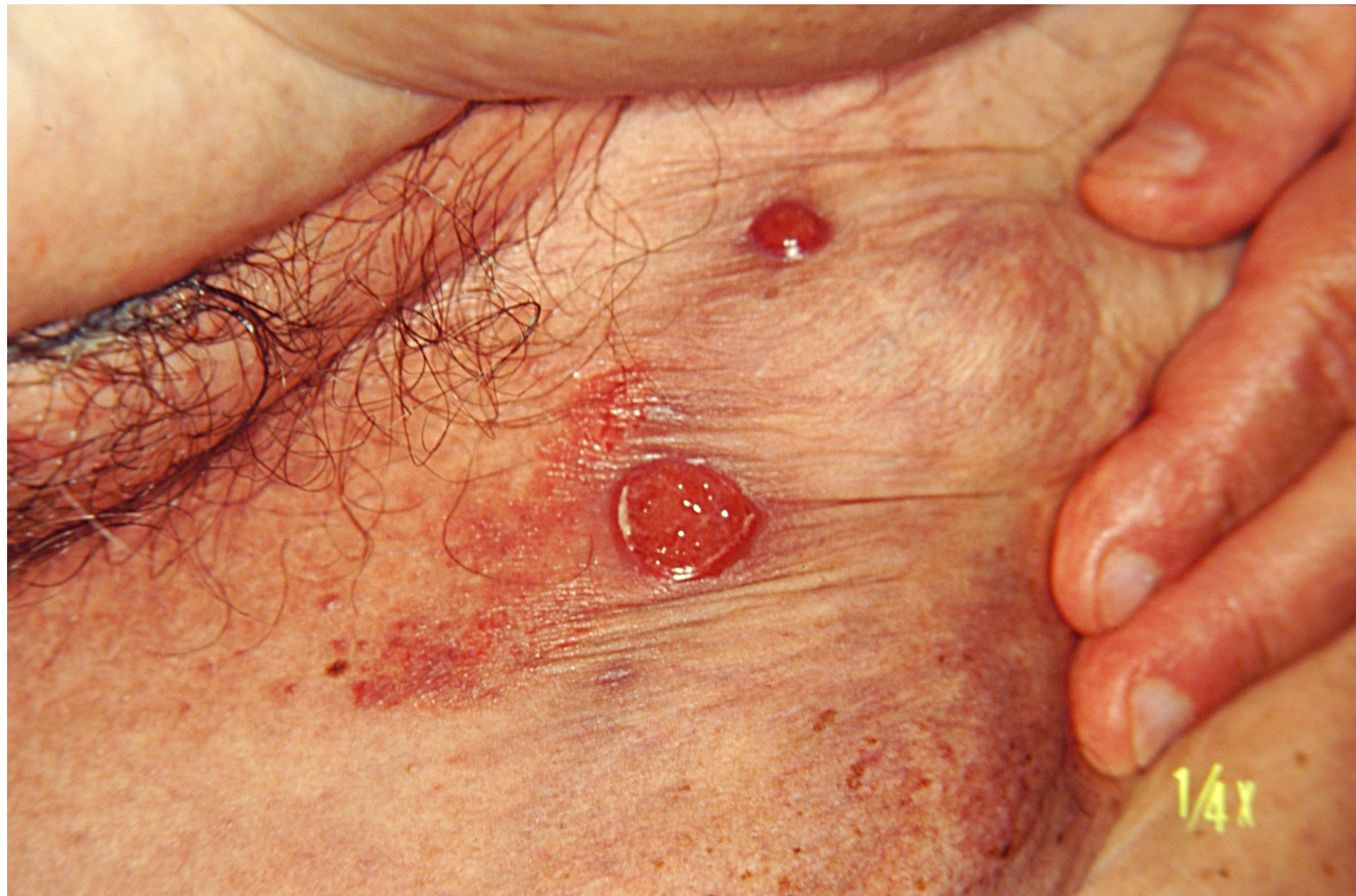

1/4x

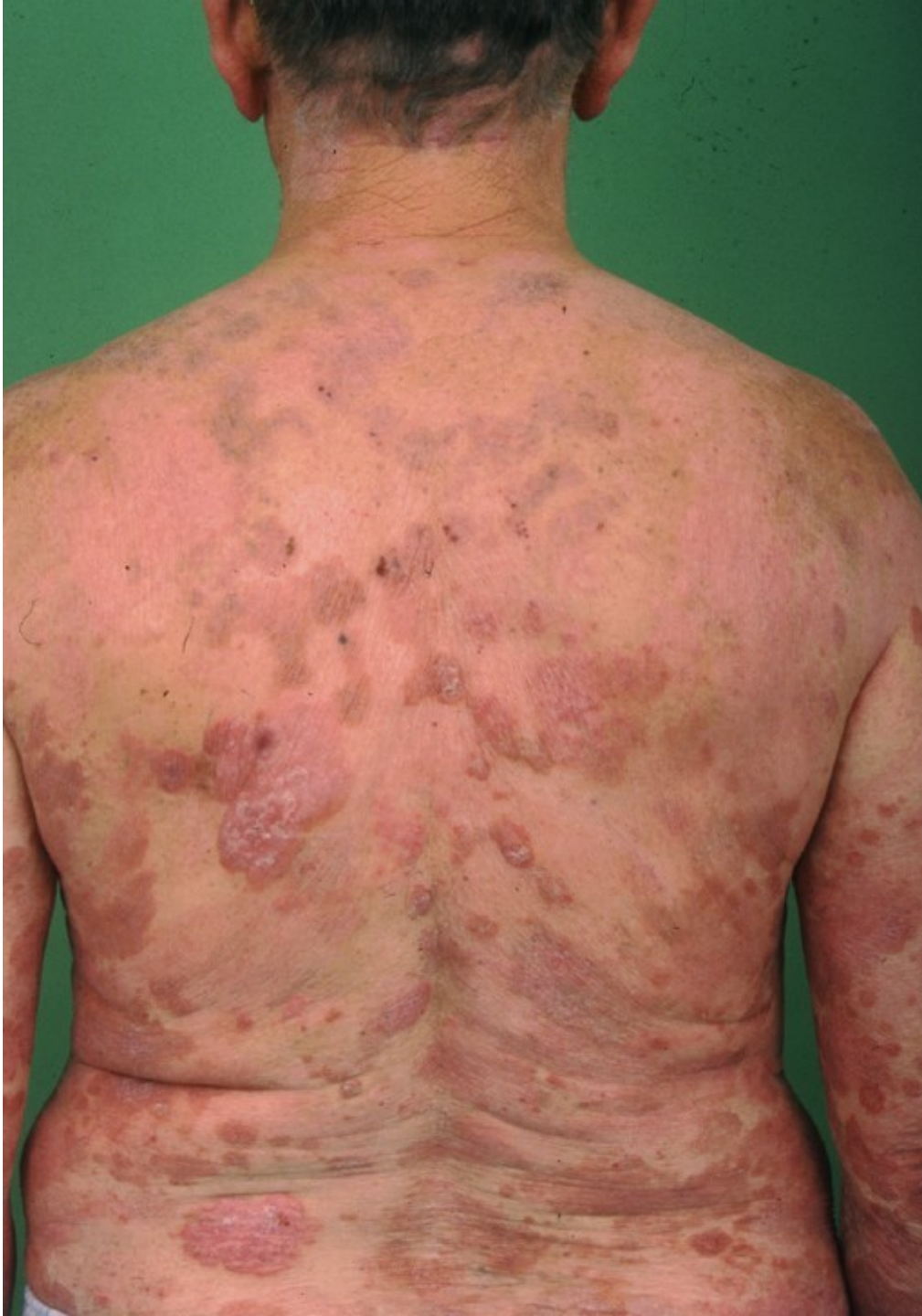

MF - before
therapy











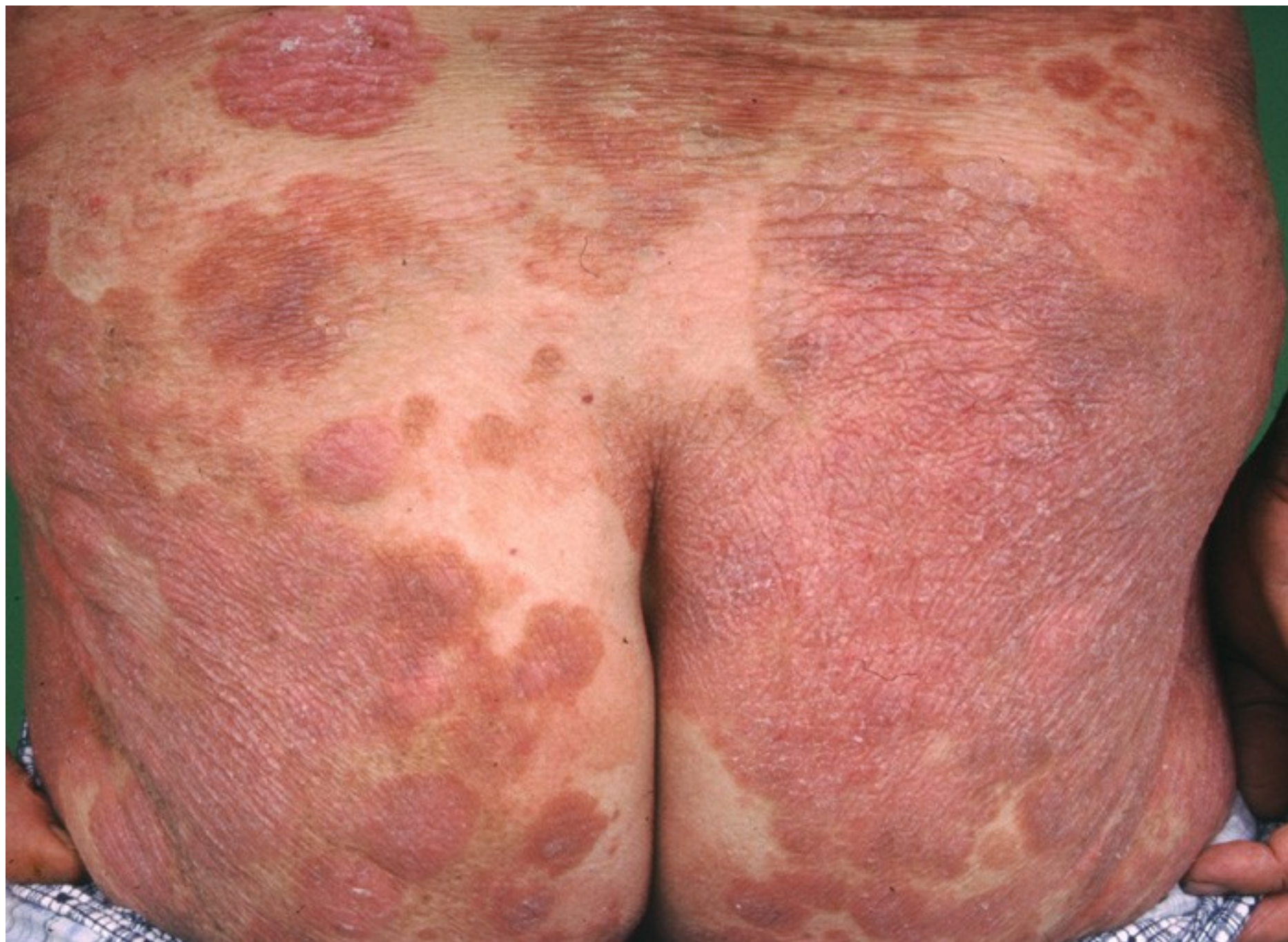

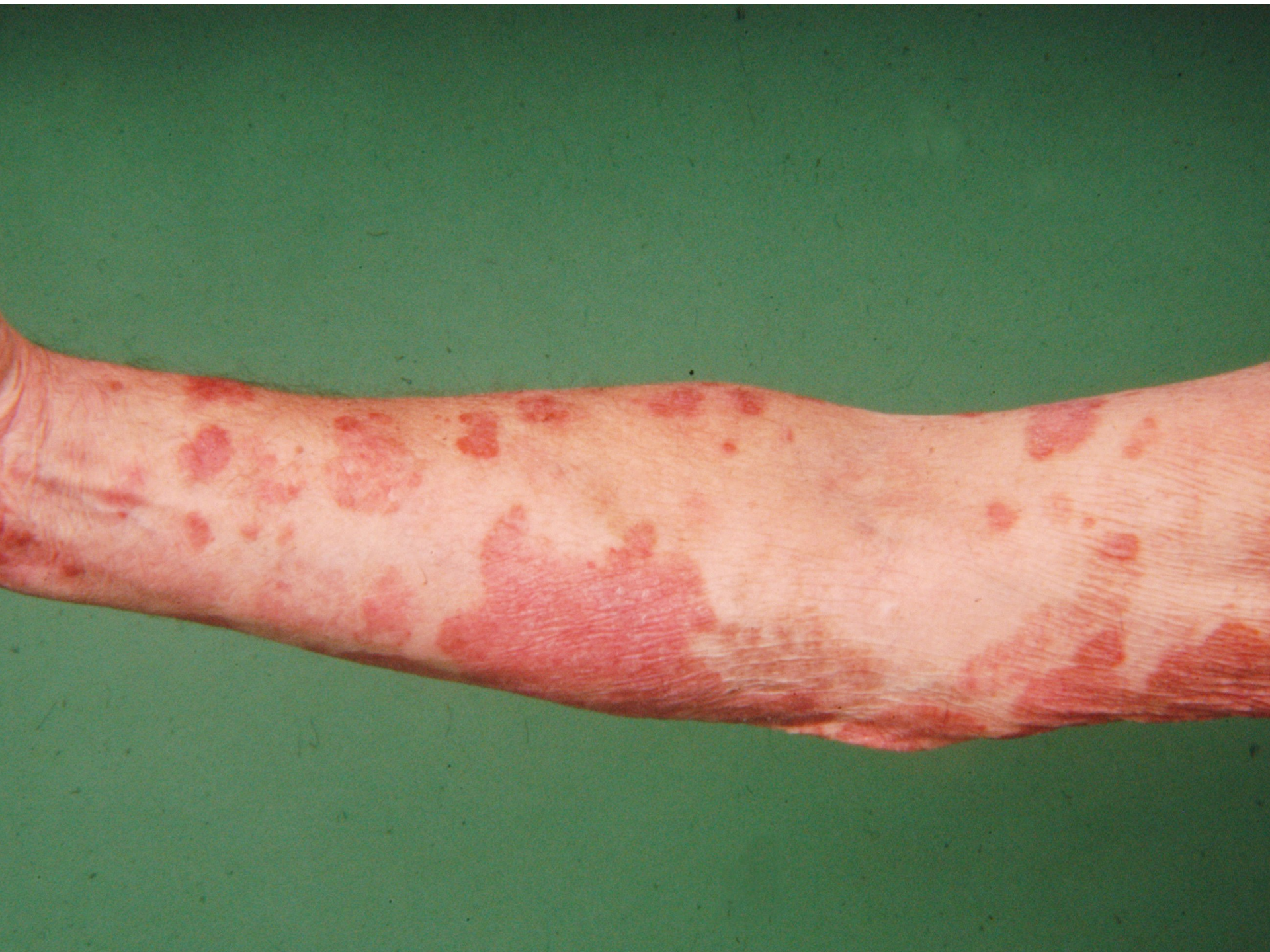

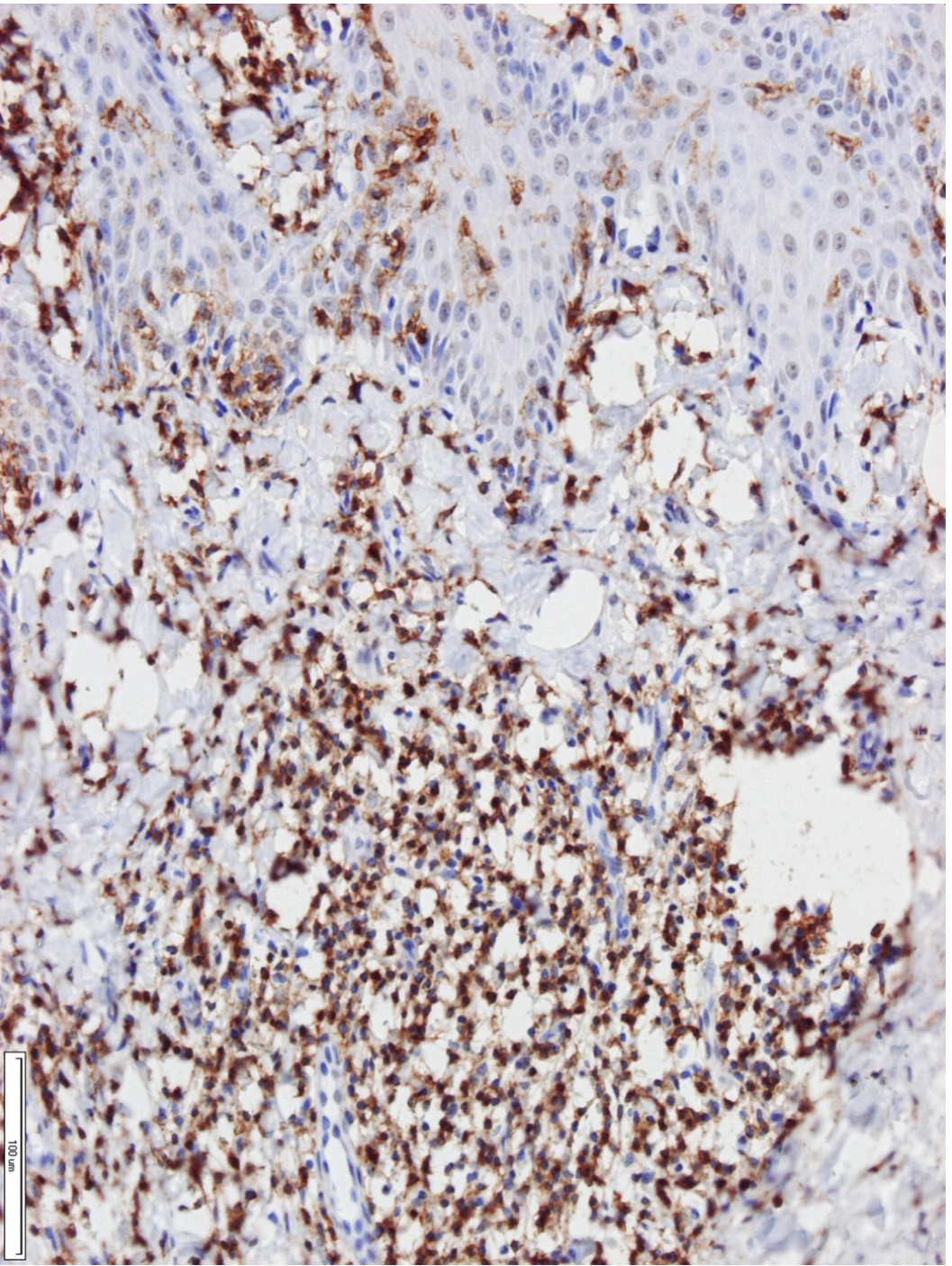

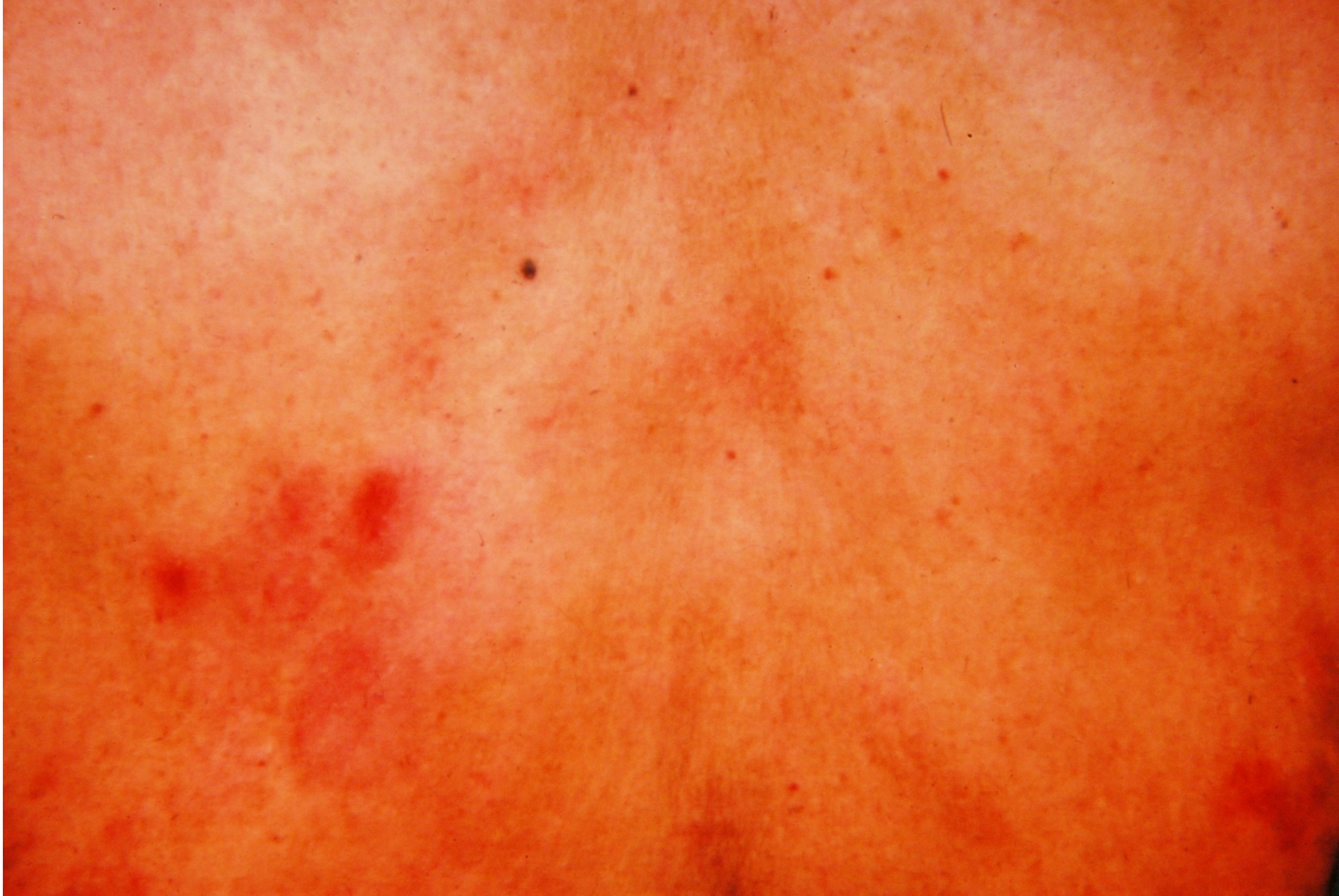

Remission after IFN α + acitretin



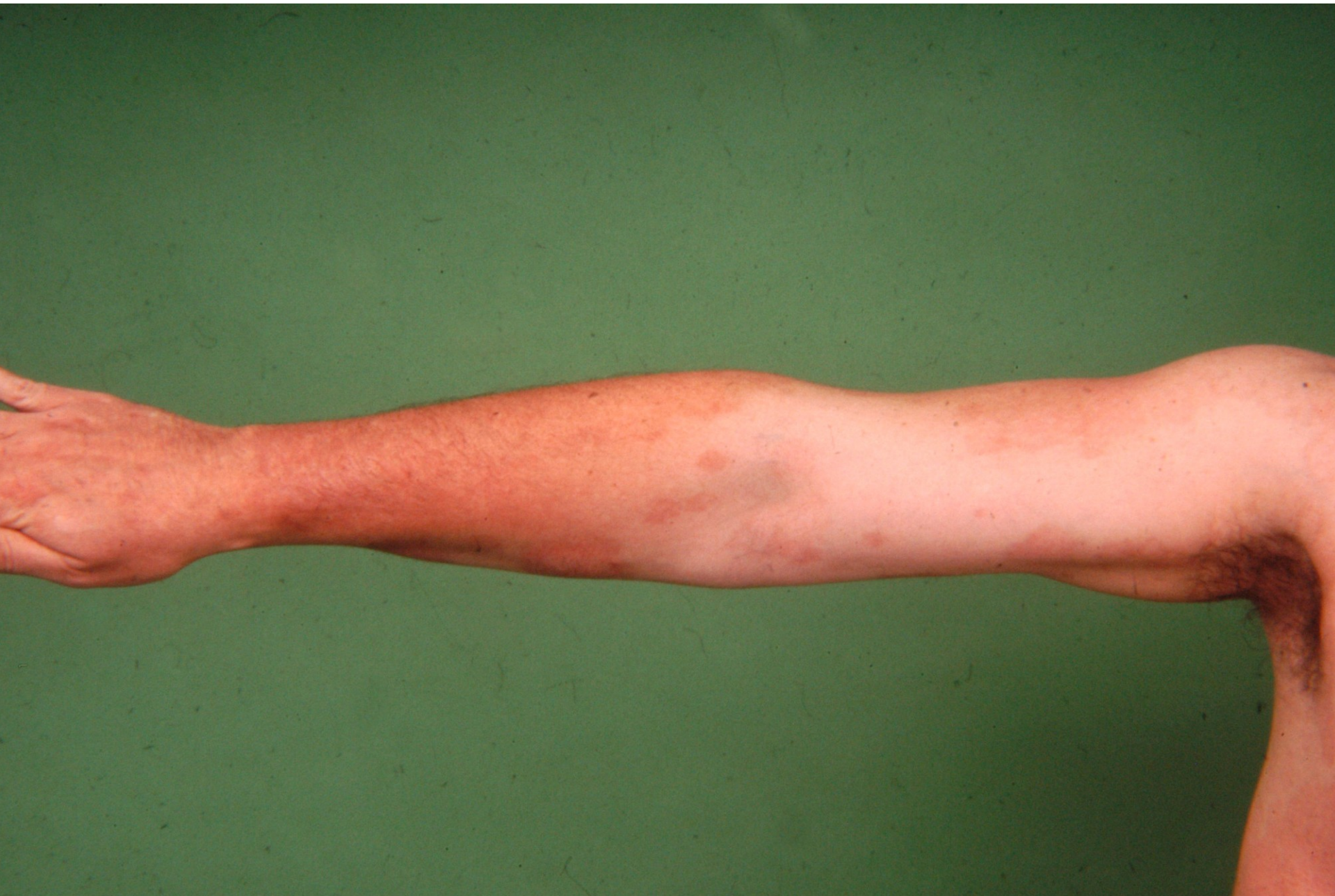

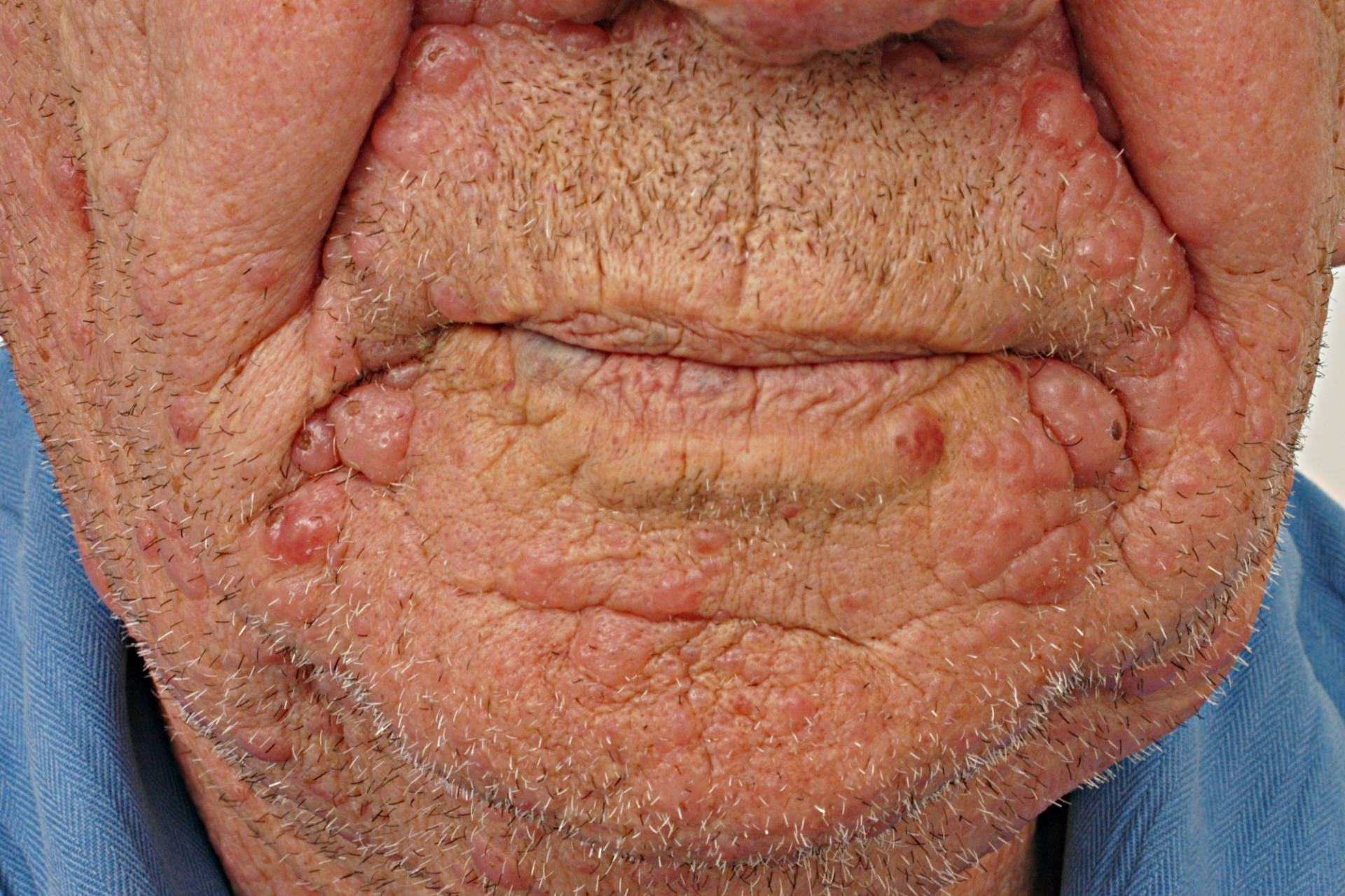

MF - before therapy, 2007











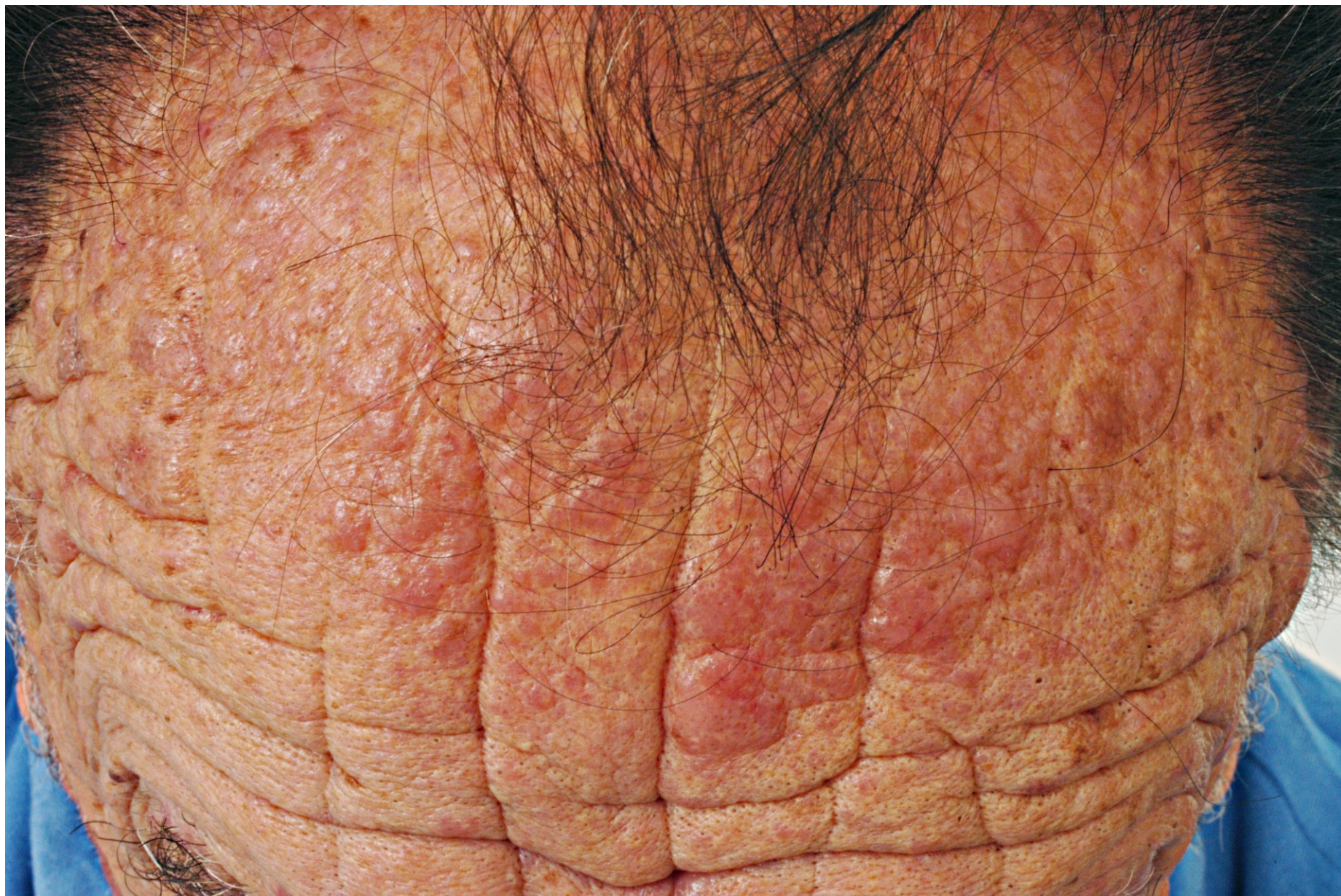

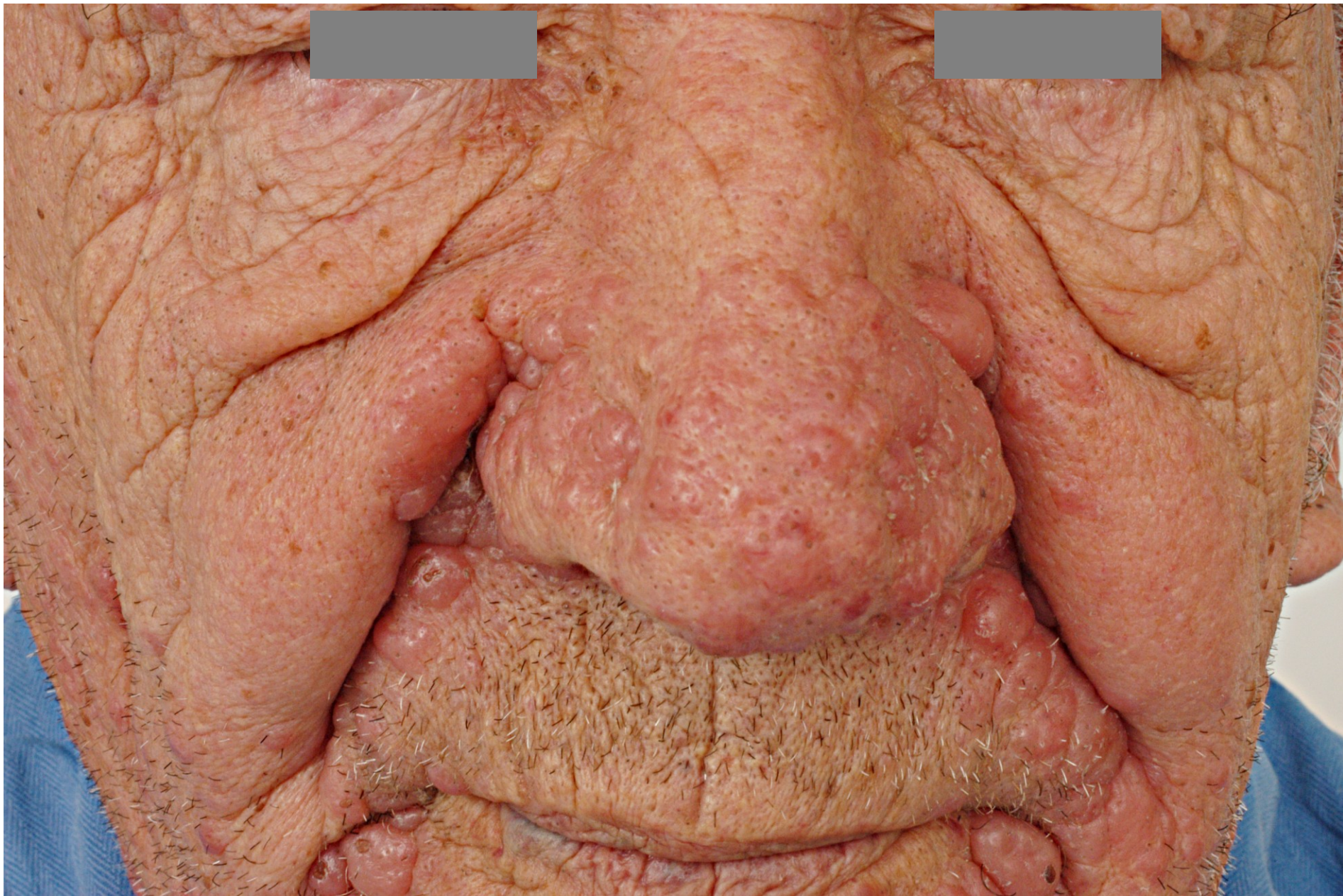

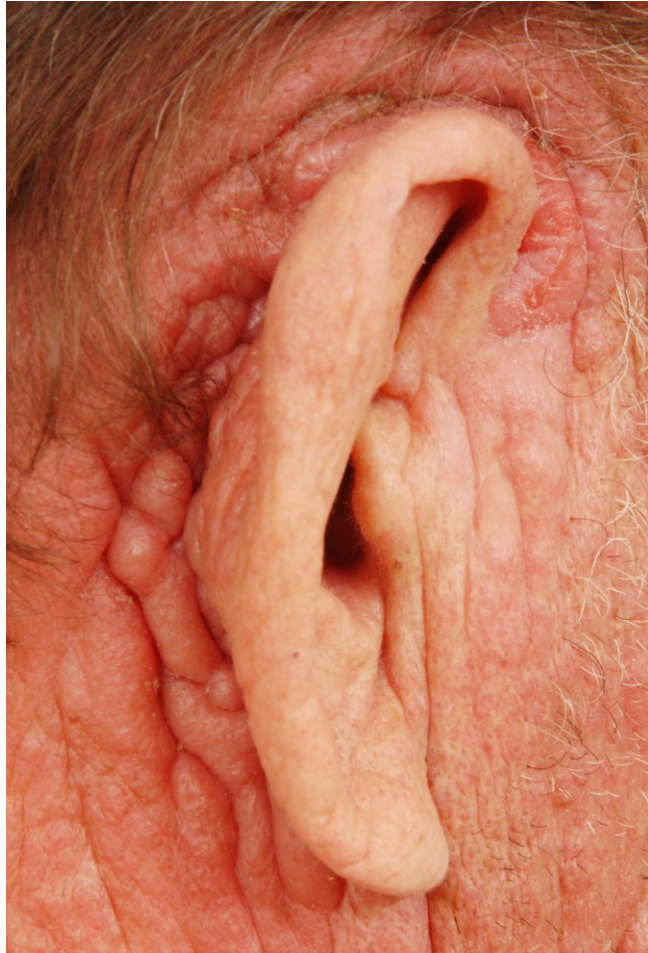

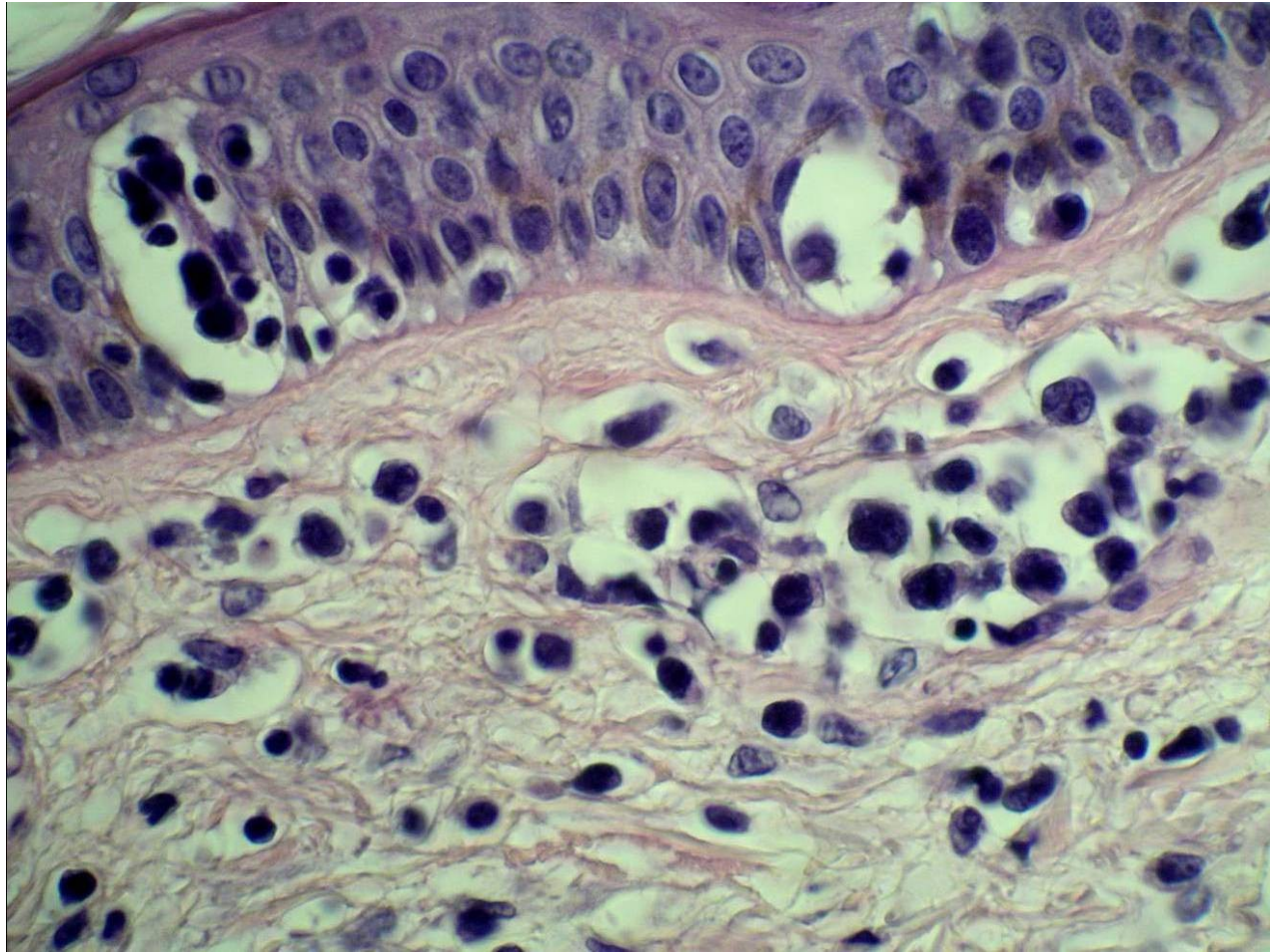

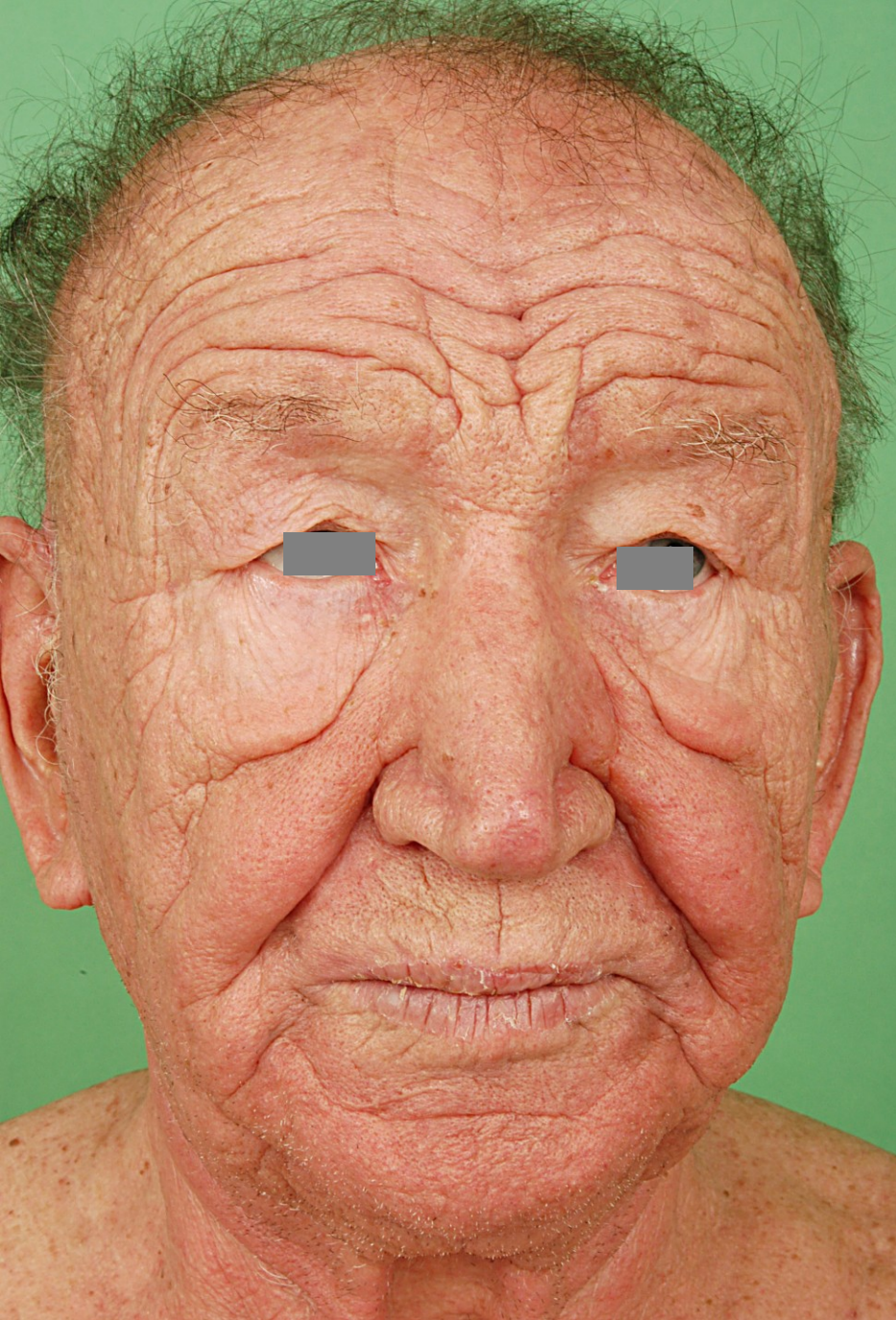

Complete remission after
rePUVA + IFN α until now





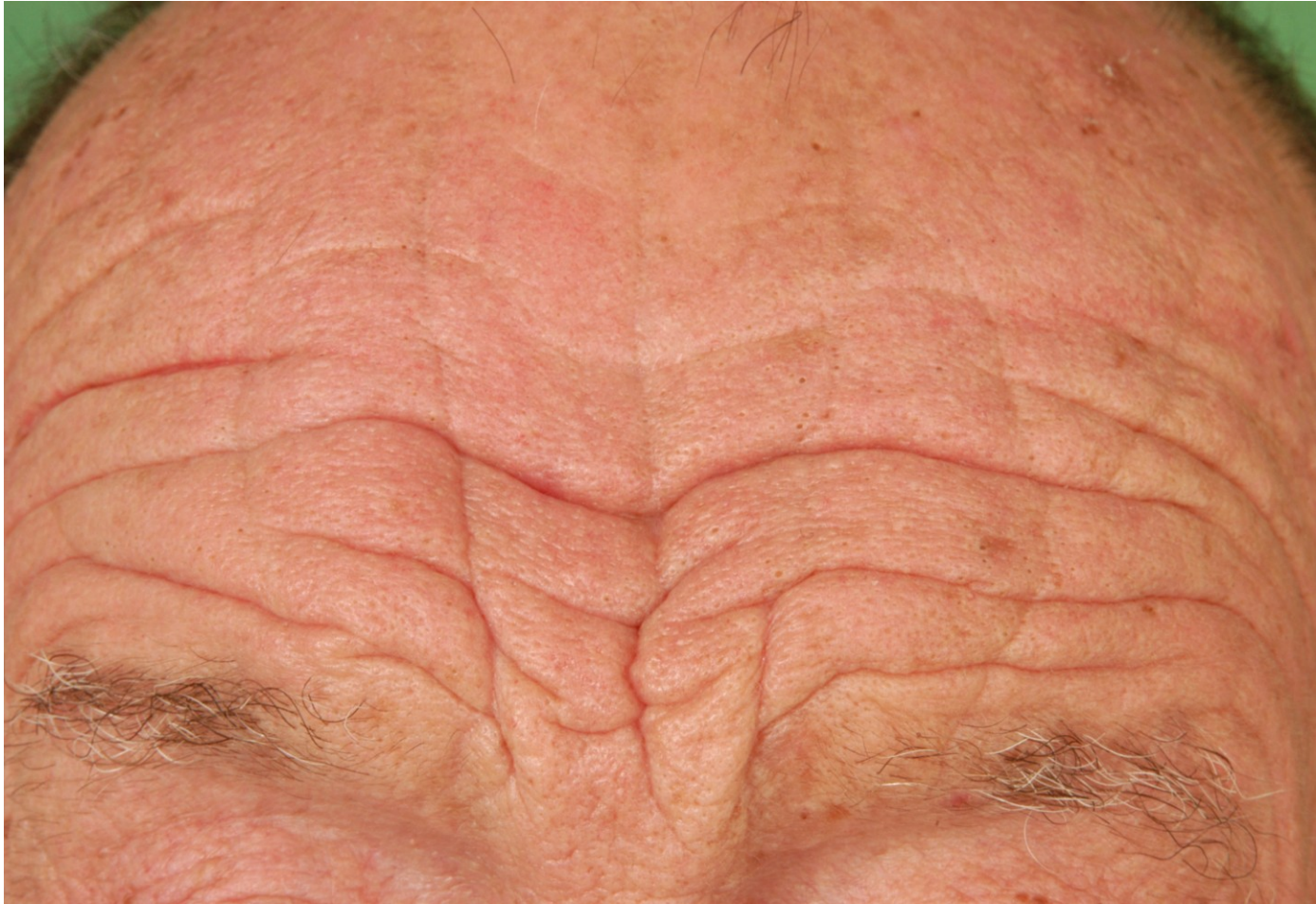

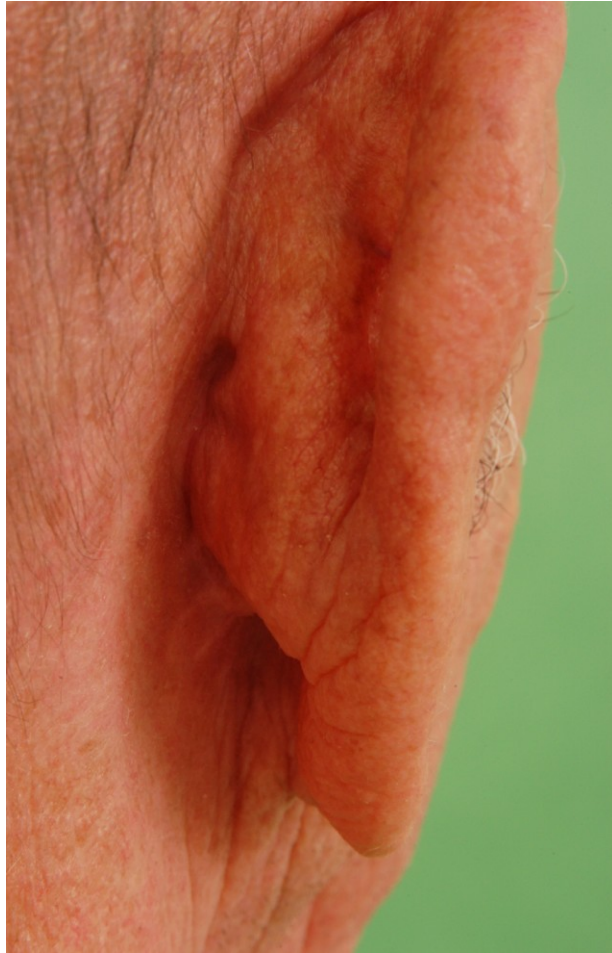

MF – before therapy, 2007









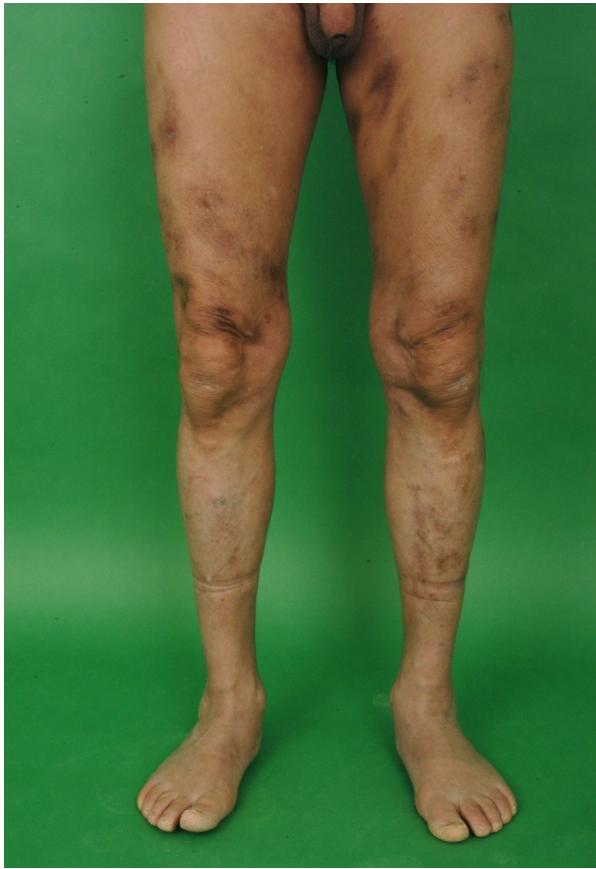

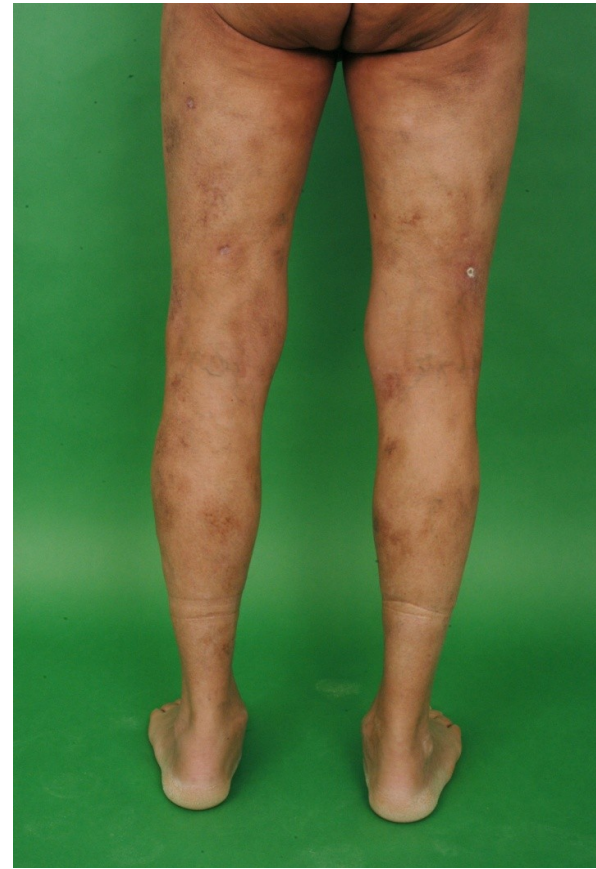

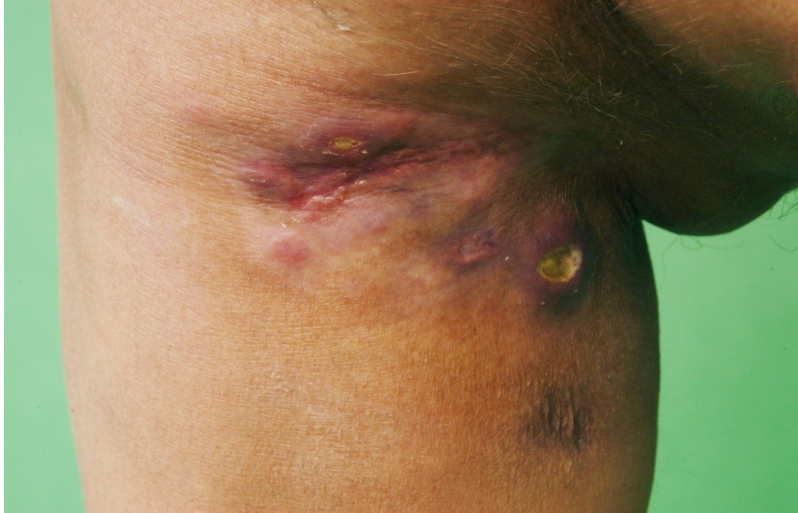

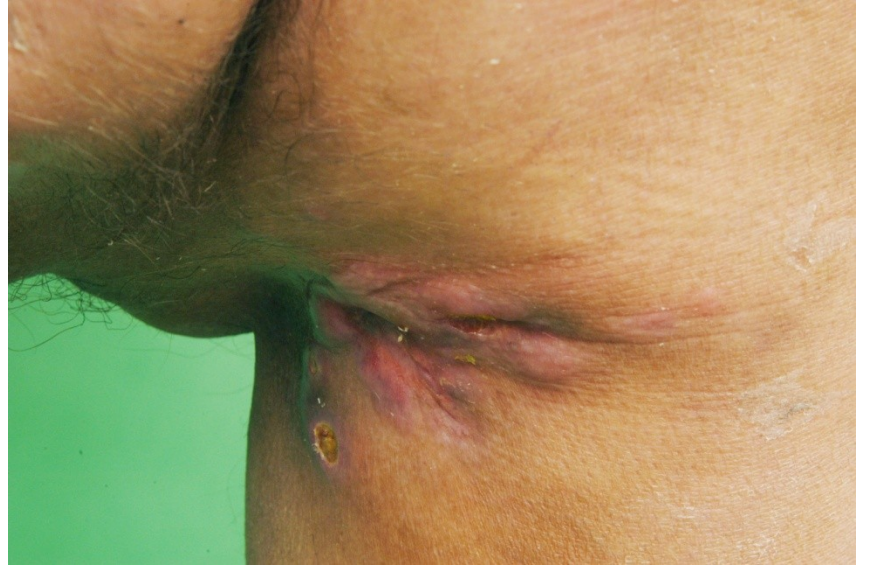

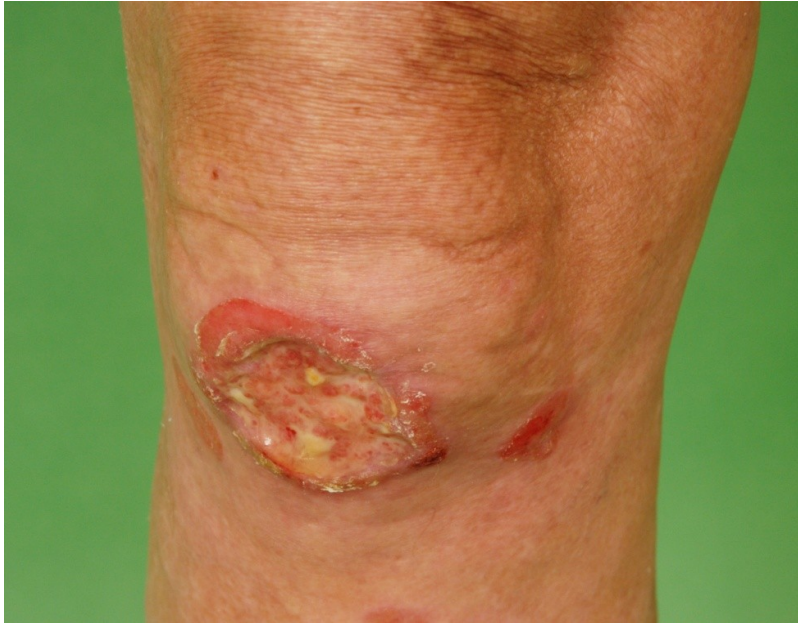

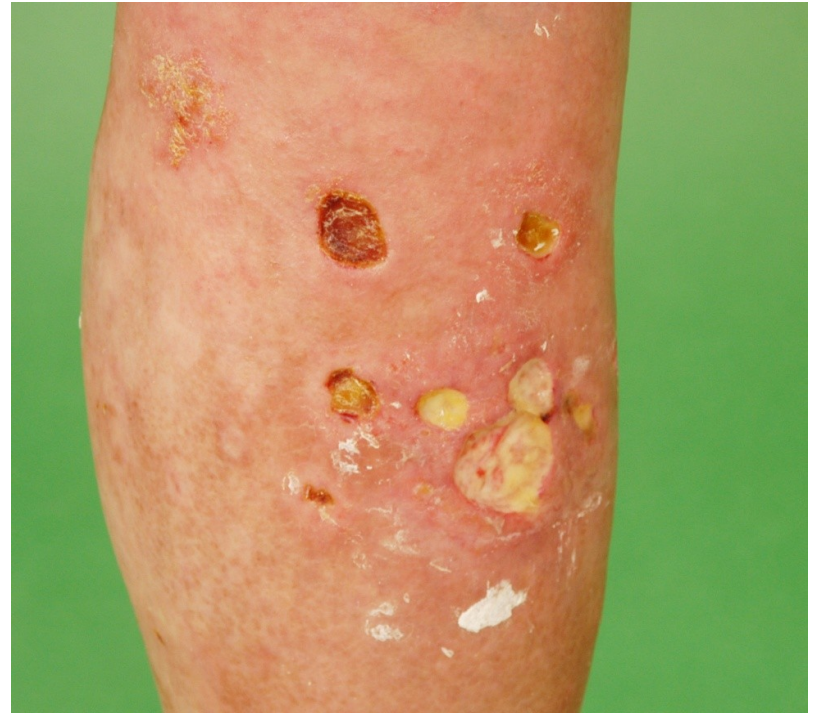

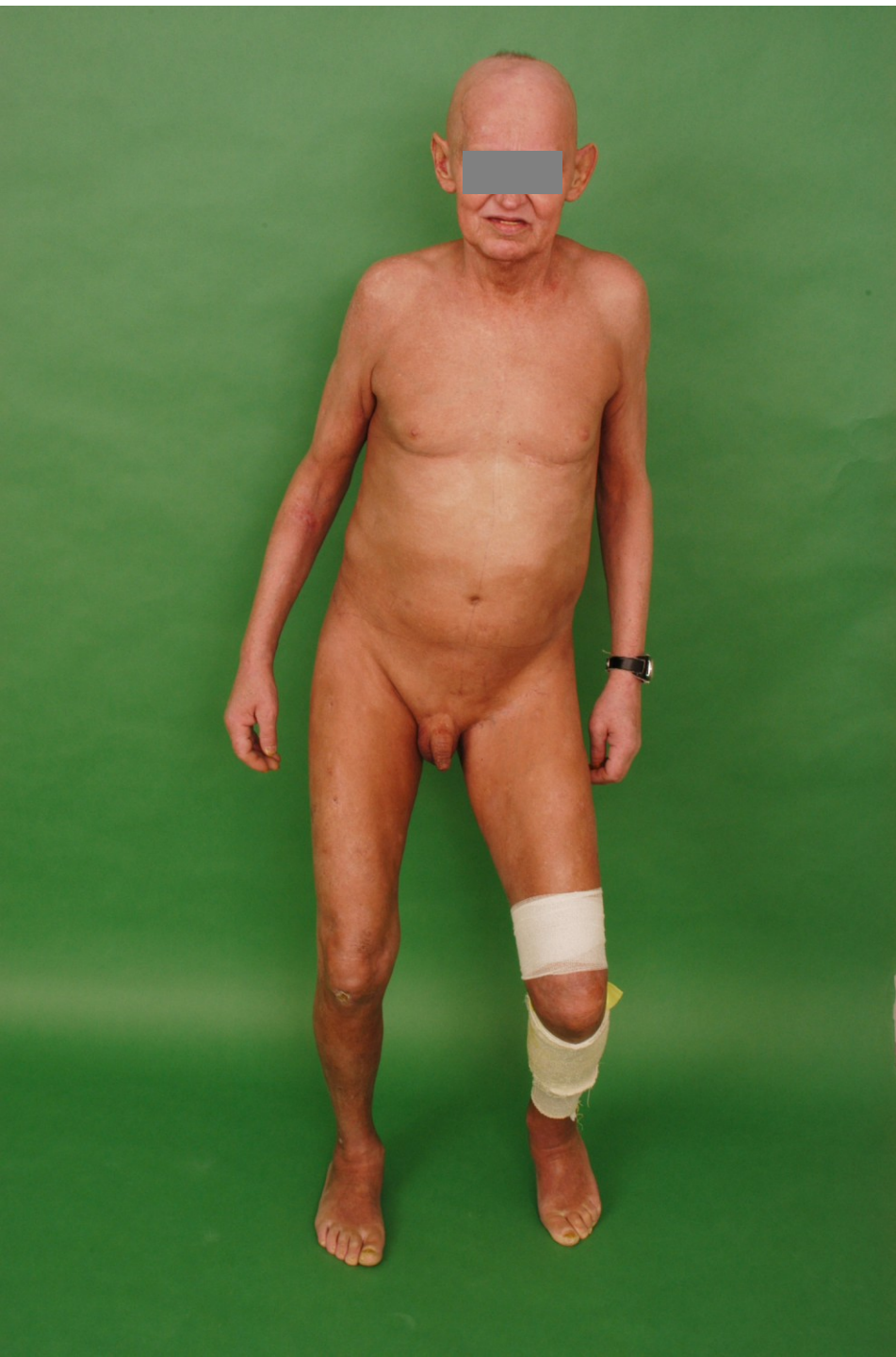

After 2 years of
bexarotene therapy



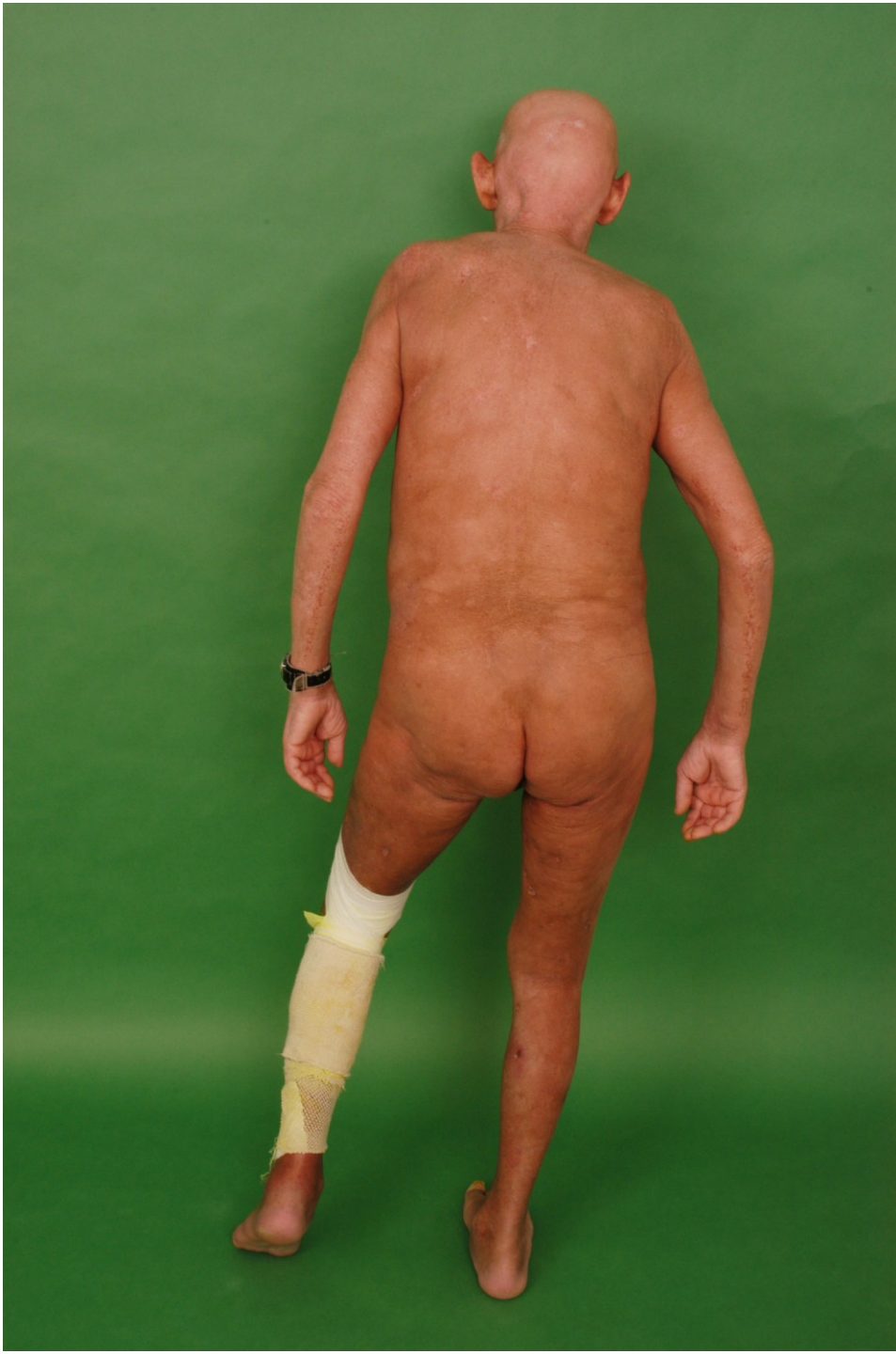

MF – before therapy



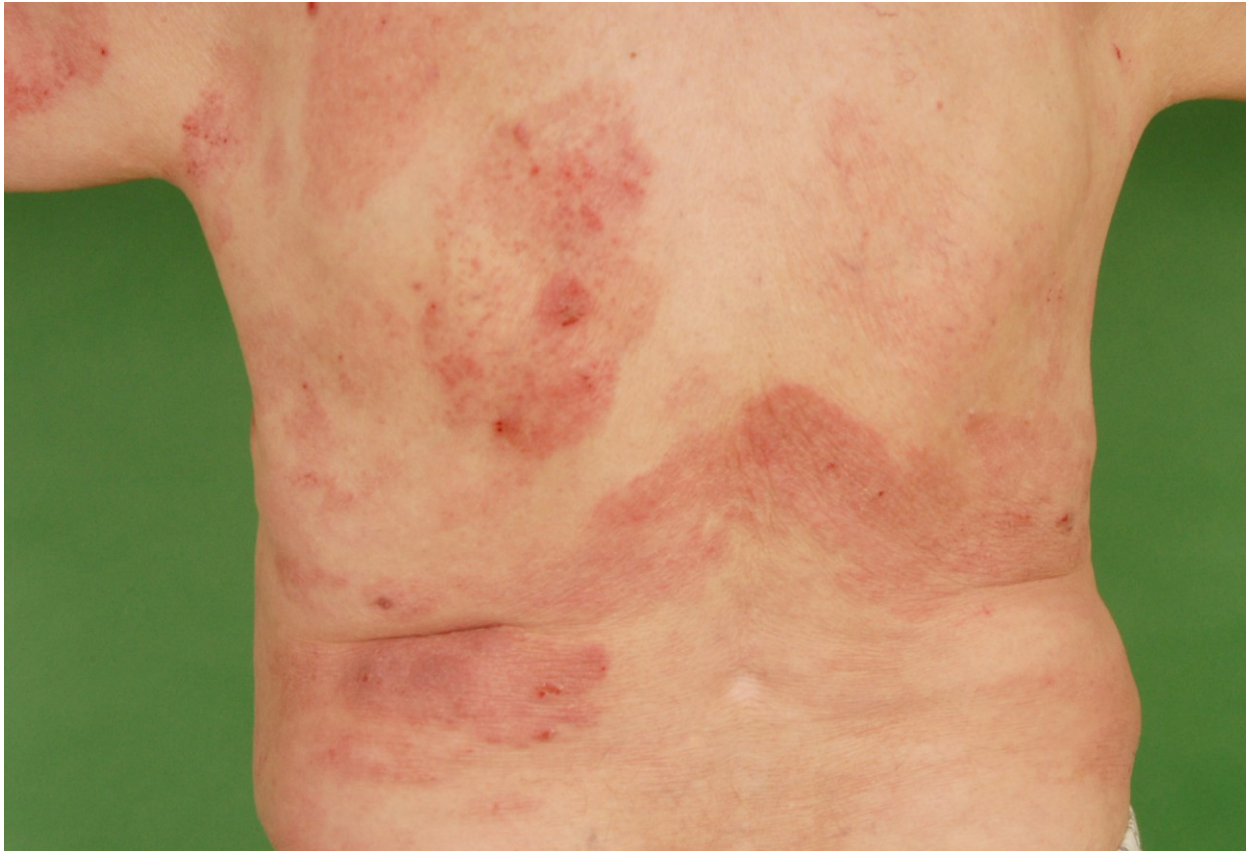

MF – after 2 months bexarotene therapy



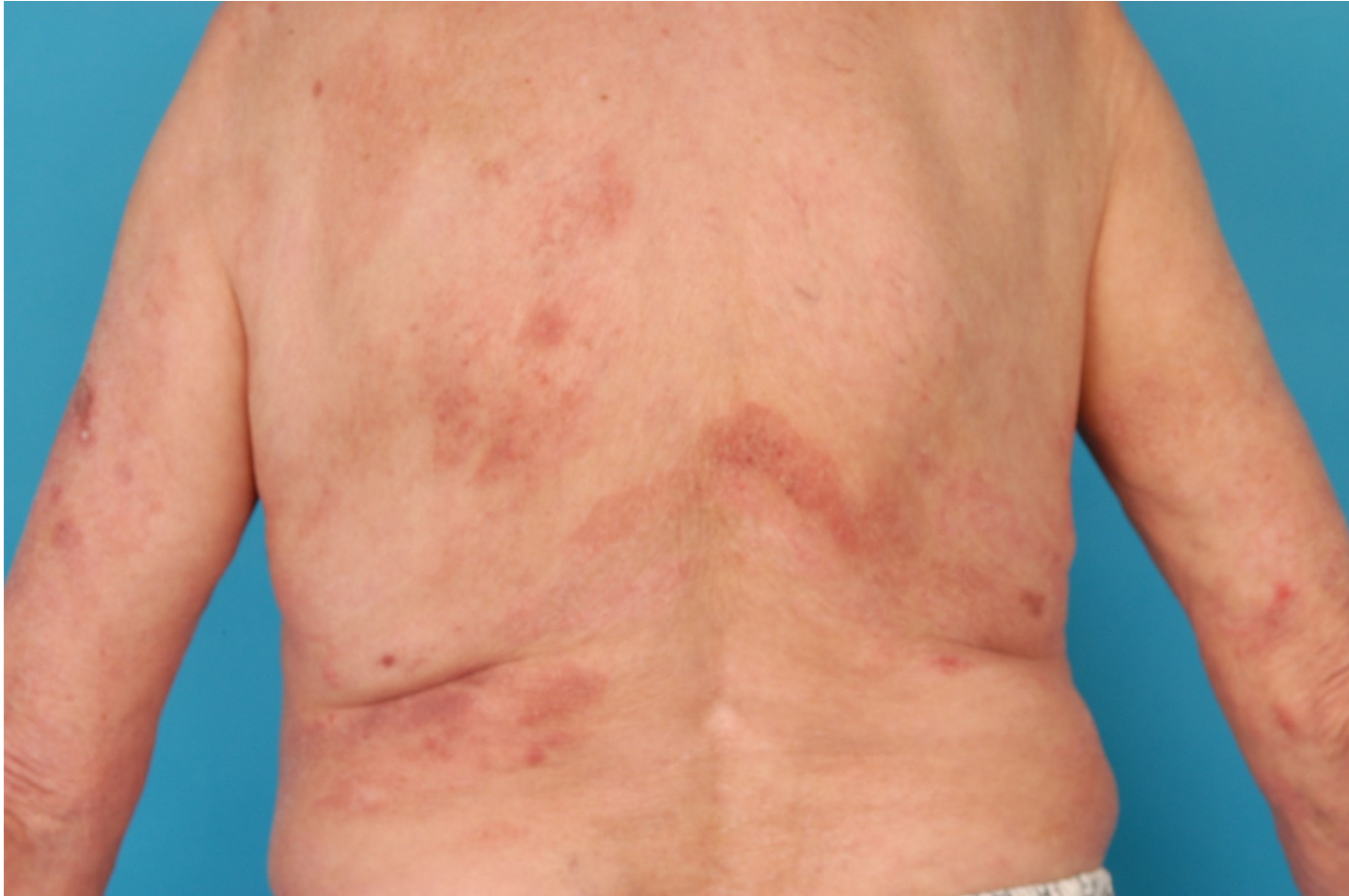

Erythrodermic MF – before therapy 2003



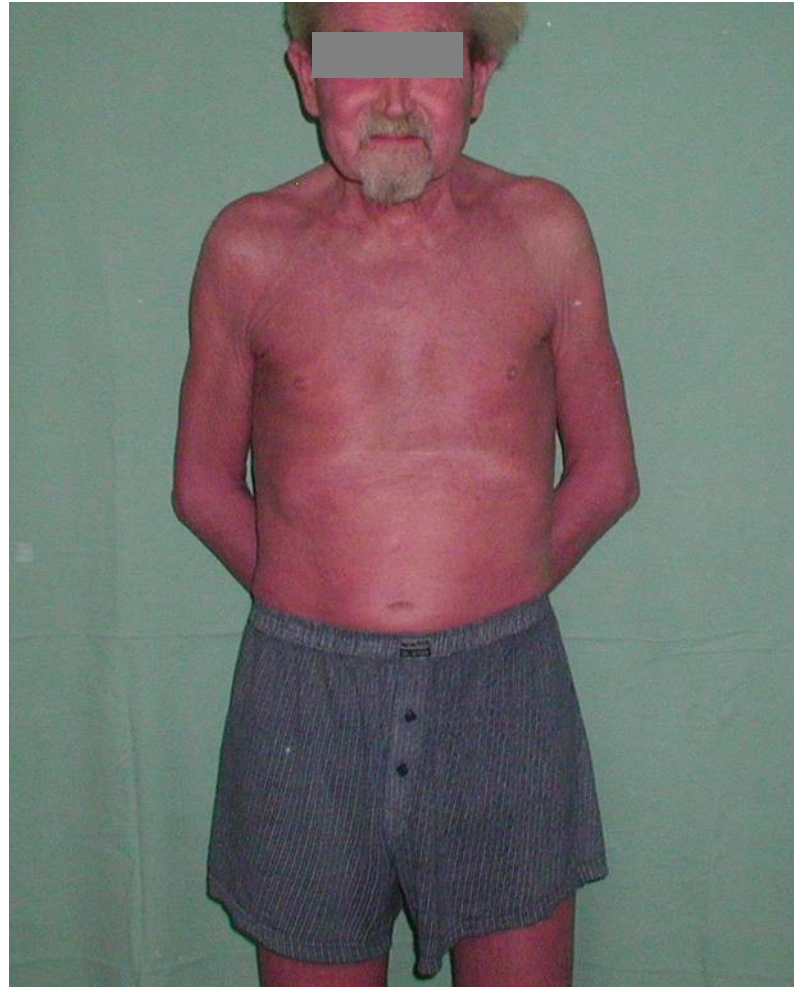

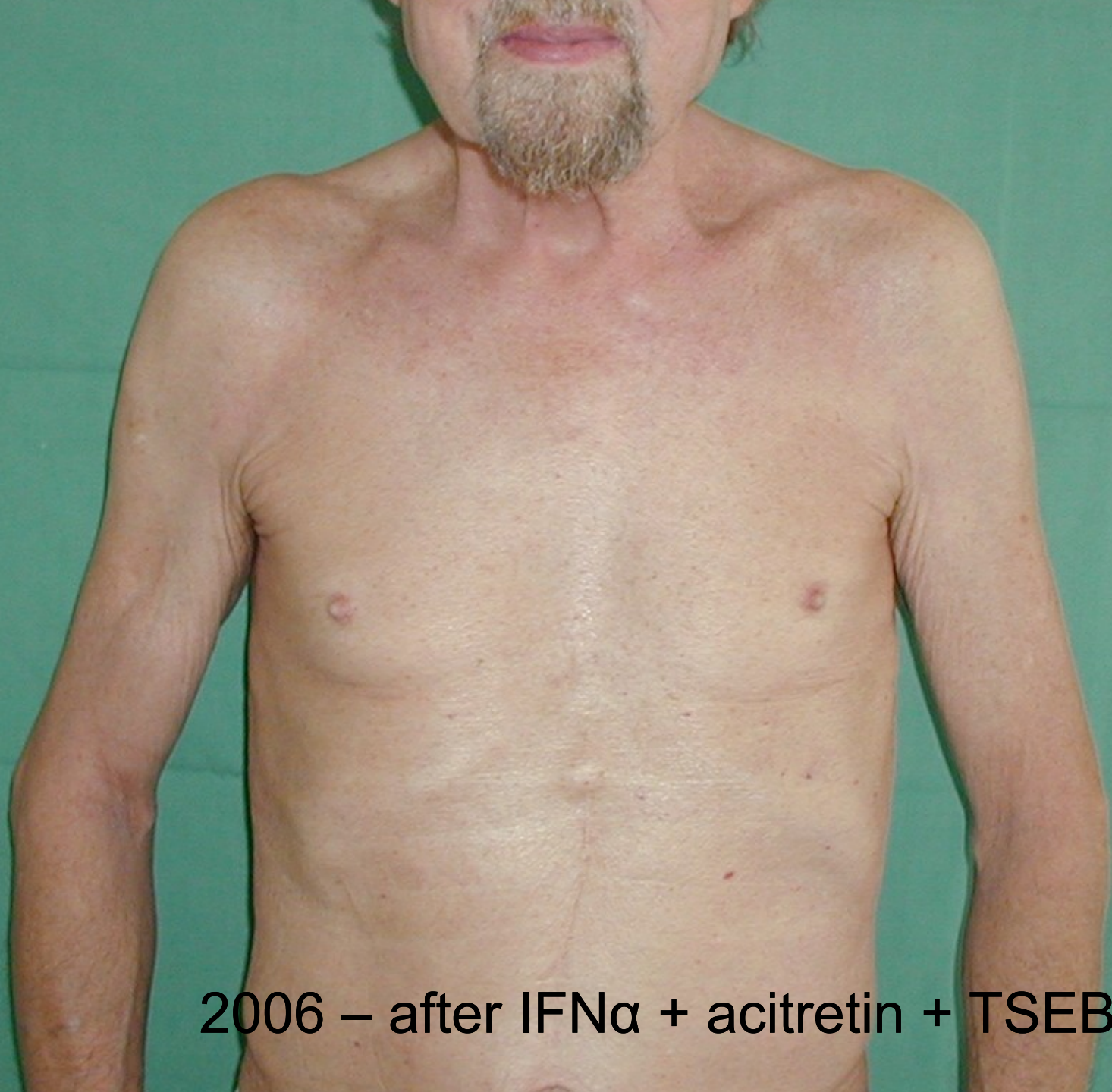

2006 – after IFN α + acitretin + TSEB



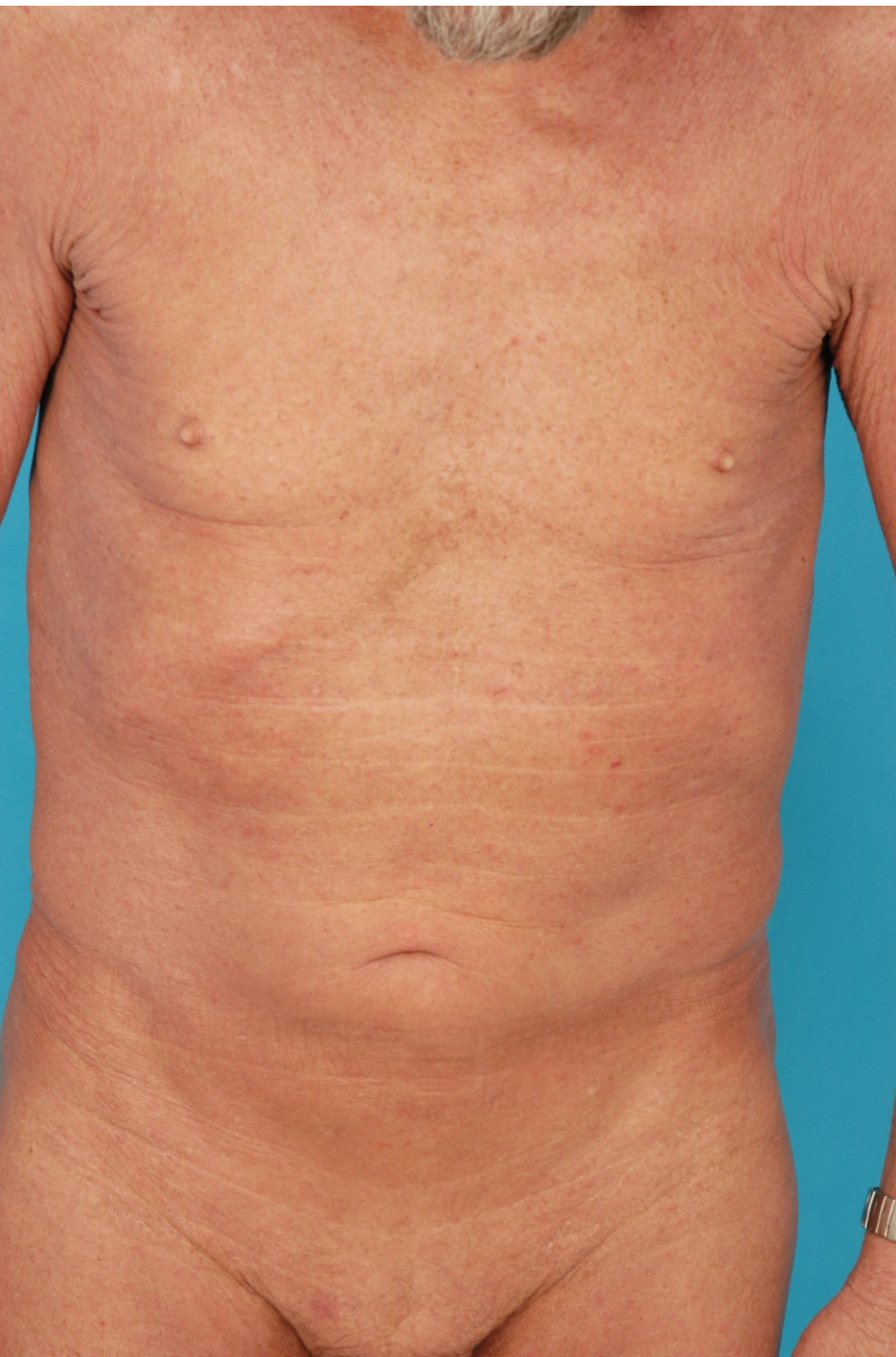

2009 – bexarotene therapy

MF – before therapy



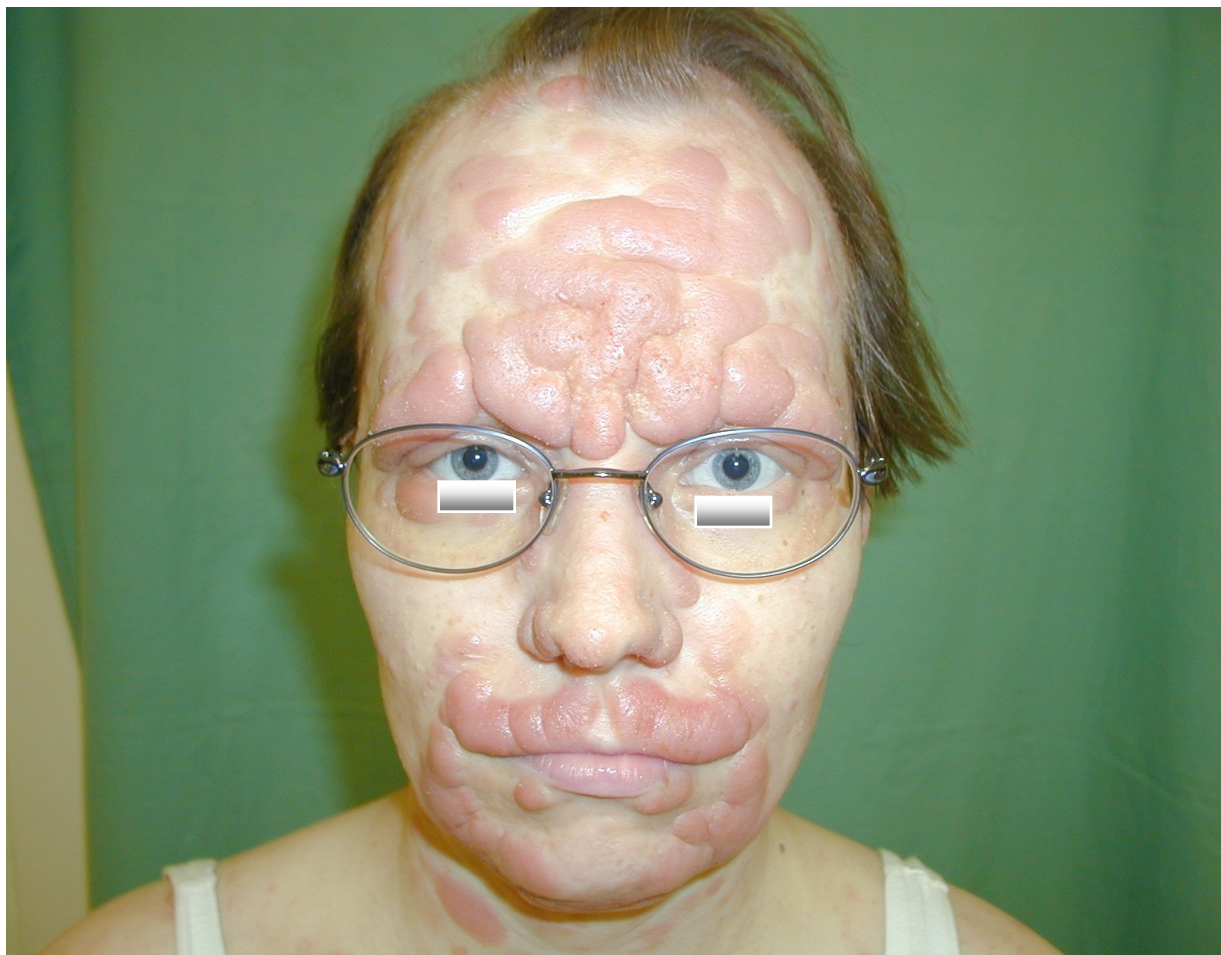

MF – before therapy

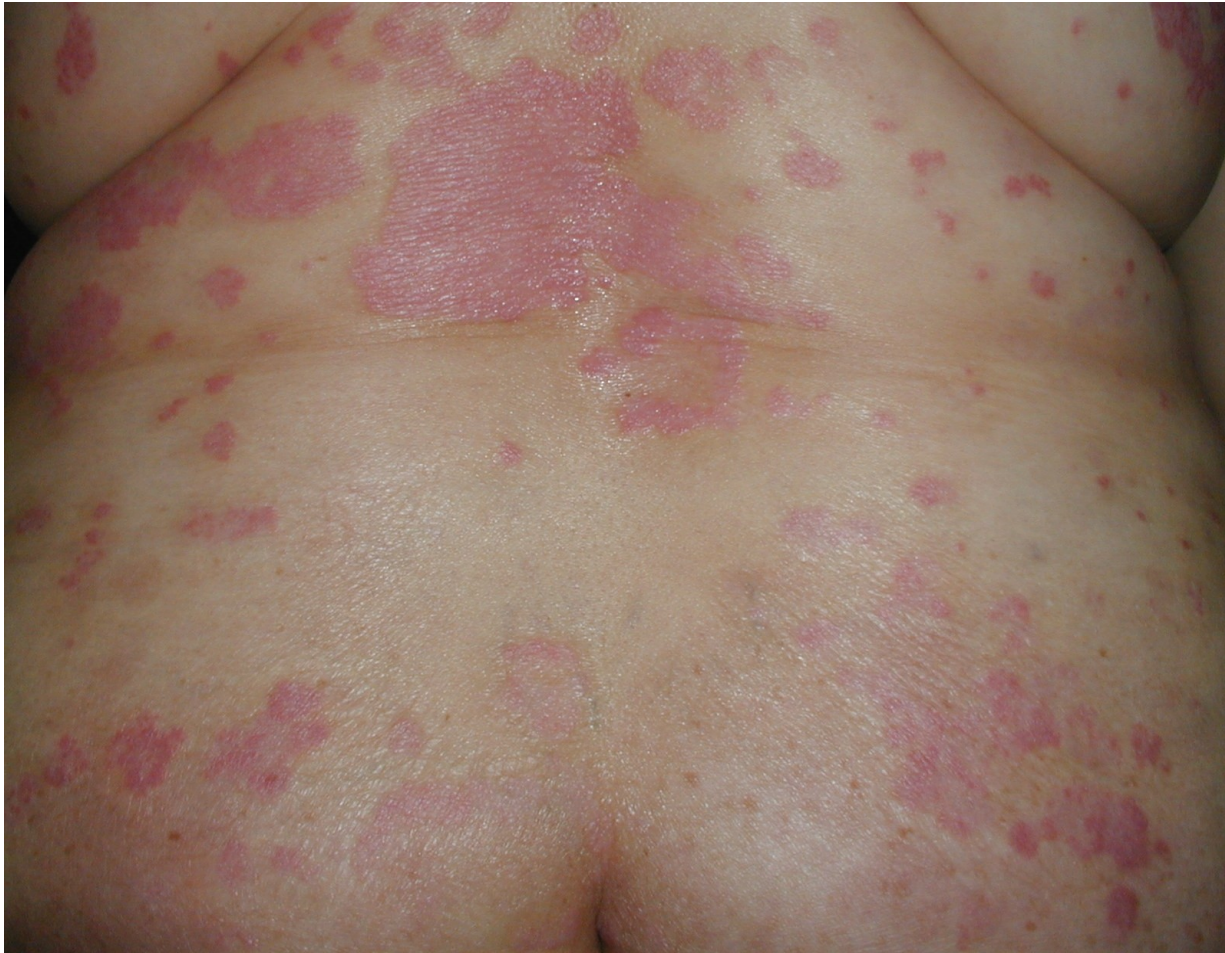

3 months bexarotene therapy + PUVA





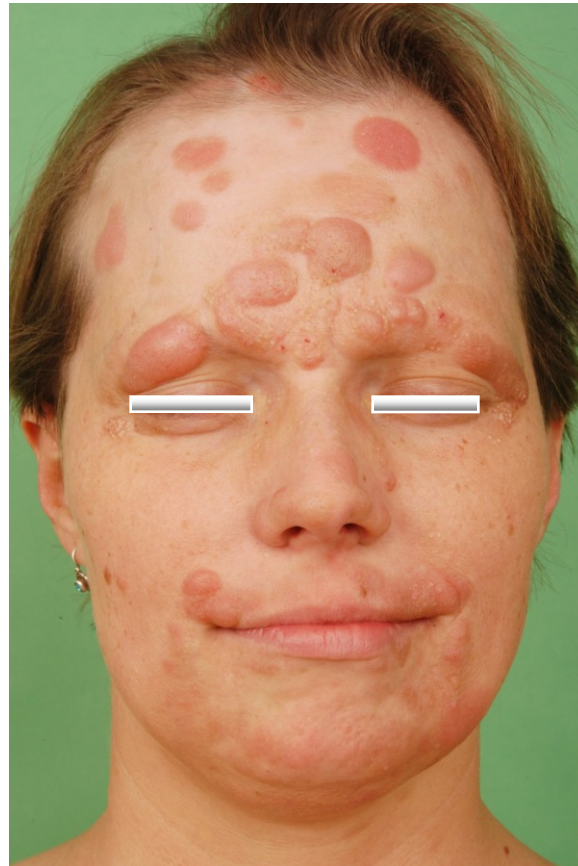

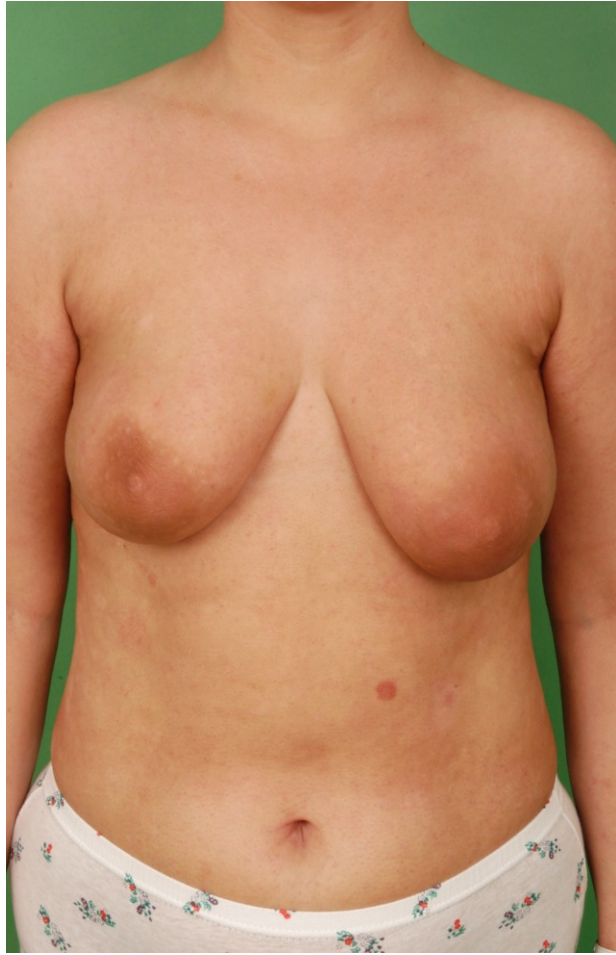

Sézary syndrome



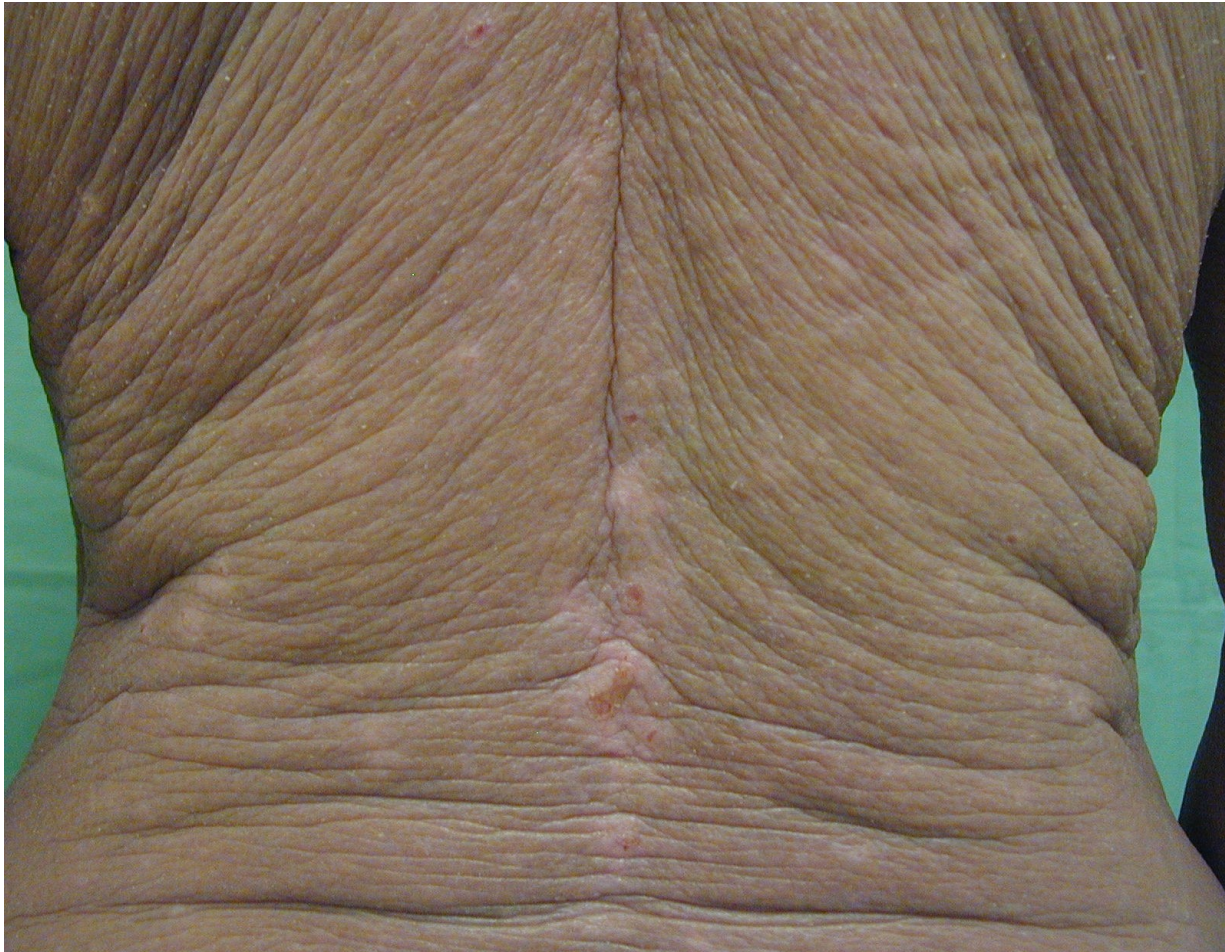

Sézary syndrome – 3 months bexarotene + PUVA therapy





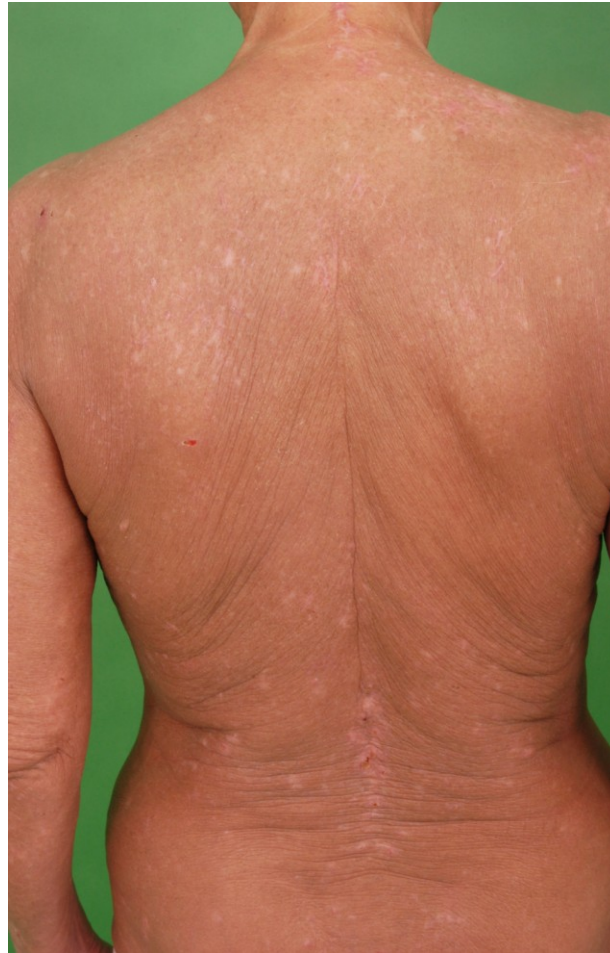

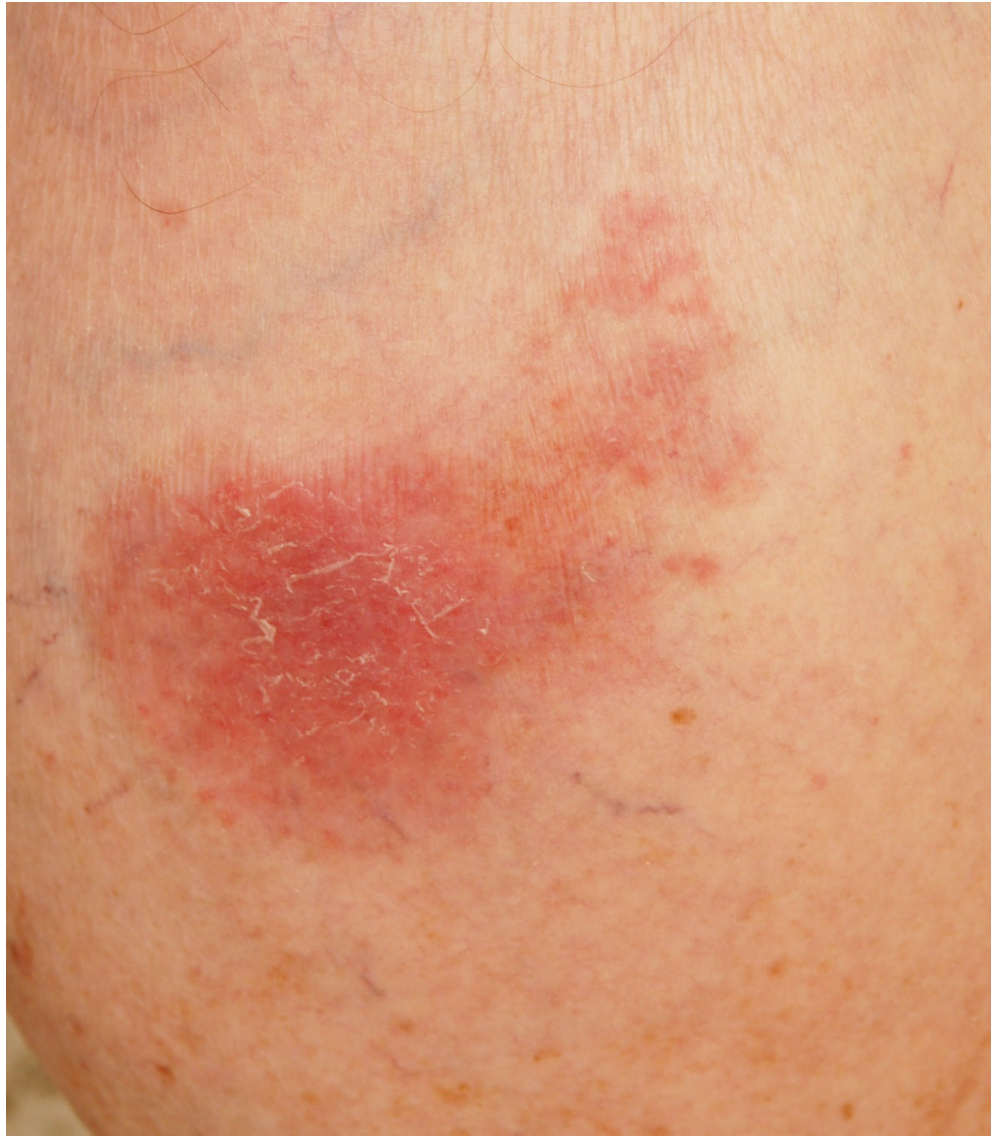

MF before PDT



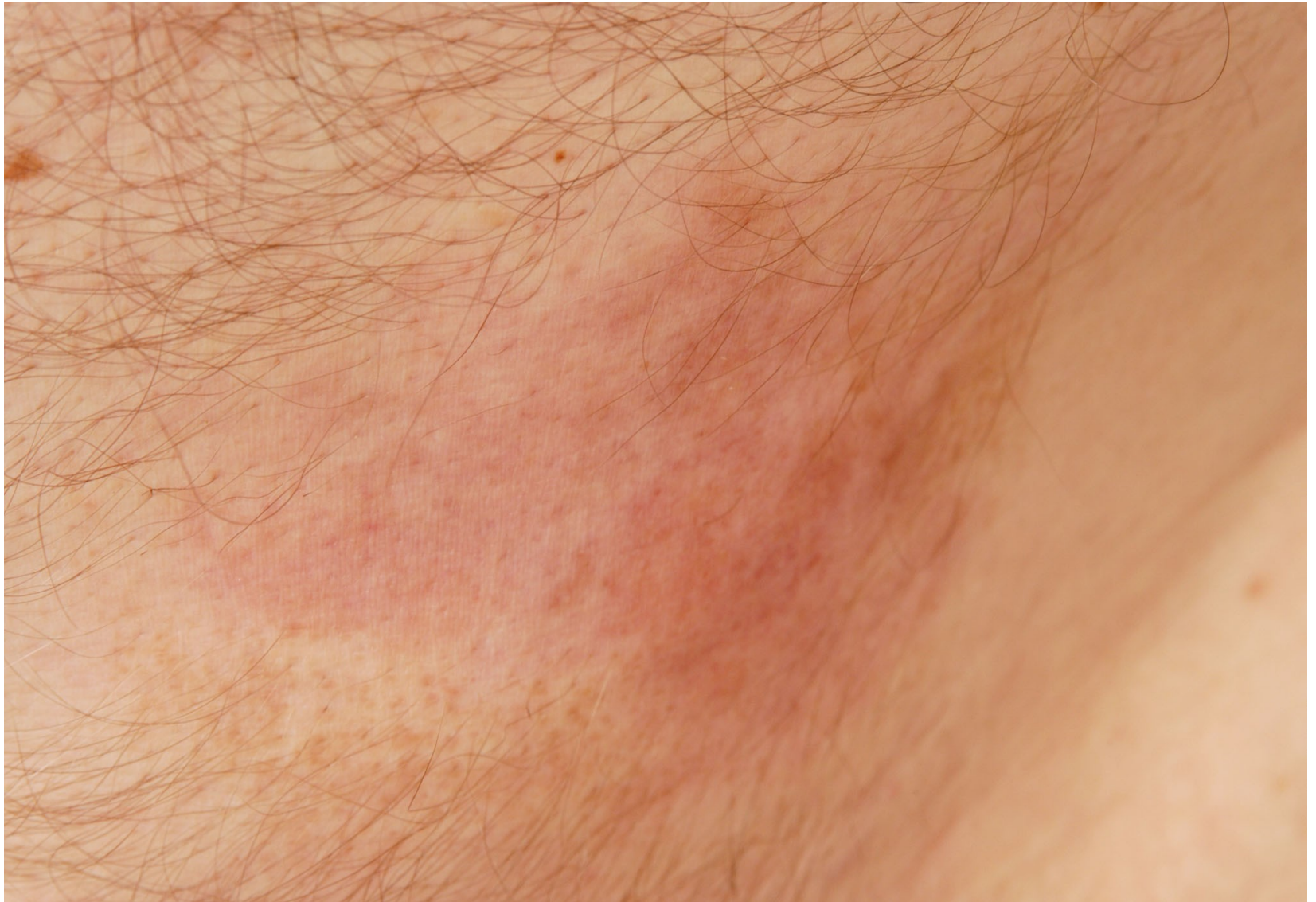

After PDT

Conclusion

- In dermatology we have possibilities to treat CTCL by many methods according to diagnose and staging.
- In initial stage of mycosis fungoides we are able to stop or to control it's development
- In Sézary syndrome recent immunotherapy can attribute to longer remission

