# Urinary system

Aleš Hampl

October 2021

#### Functions of urinary system

- 1. Regulating blood volume and pressure
- 2. Regulating plasma concentrations of sodium, potassium, chloride and other ions
- 3. Stabilising blood pH
- 4. Conserving nutrients
- 5. Detoxifying poisons (with the liver)

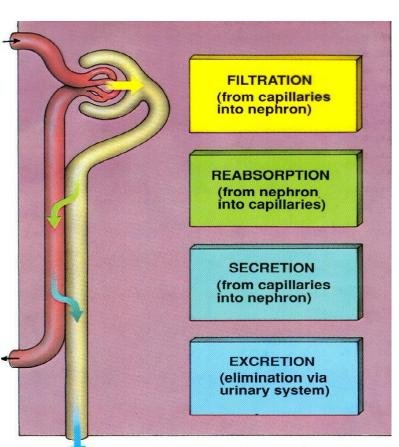

#### Components of urinary system

#### Kidneys

Paired bean-shaped retropertioneal 11 x 4-5 x 2-3 cm

#### Stroma

·Capsule

dense fibroelastic connective tissue myofibroblast layer

Interstitial stroma

loose fibroelastic connective tissue

#### Parenchyma

Nephrons

·Collecting ducts

Vascular components

#### Urethers

Urinary bladder

Urethra

Urinary tract

## Kidneys capsule

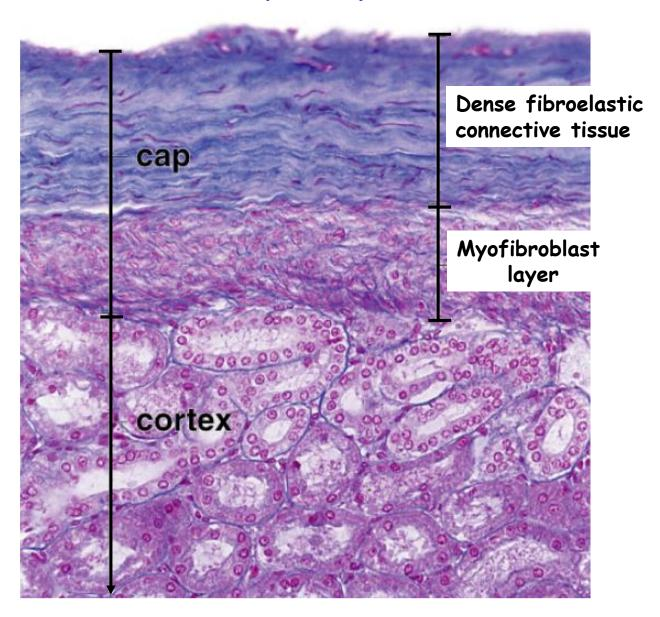

#### Overall organization of kidney

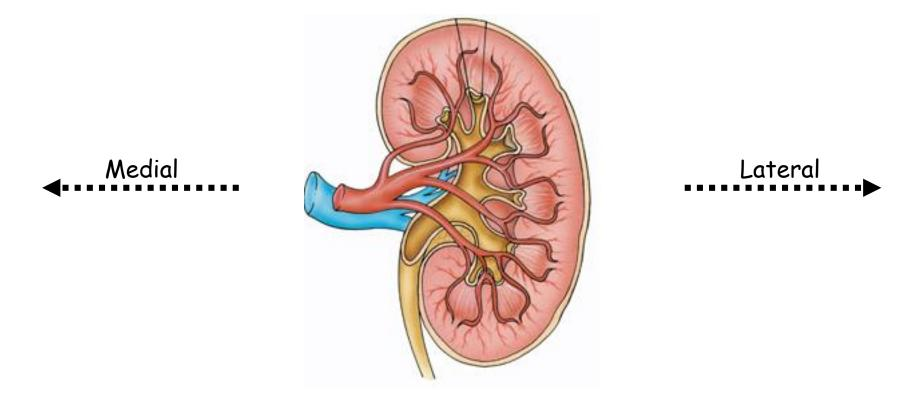

Hilum - portal for renal vessels, nerves and urether

Renal sinus - cavity deep to hilum occupied by renal pelvis and vessels

Renal pelvis - expansion of ureter, extension to major and minor calyces

Renal parenchyma - medulla + cortex

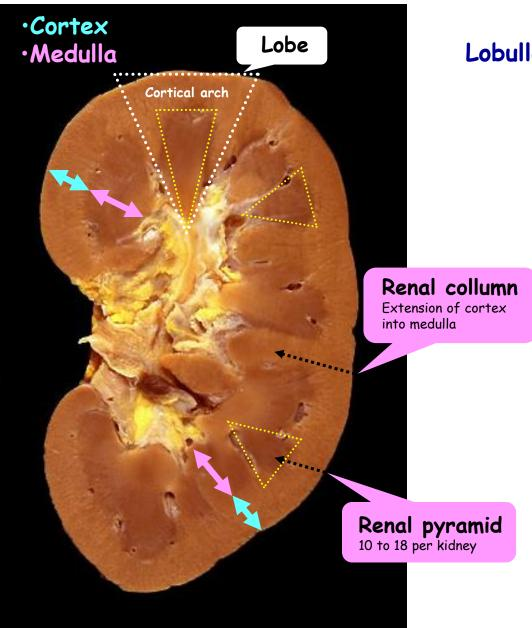

#### Lobullar structure of the kidney

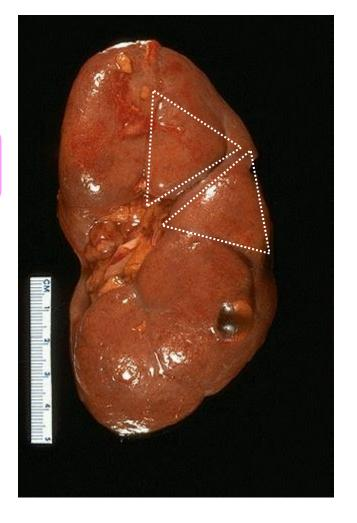

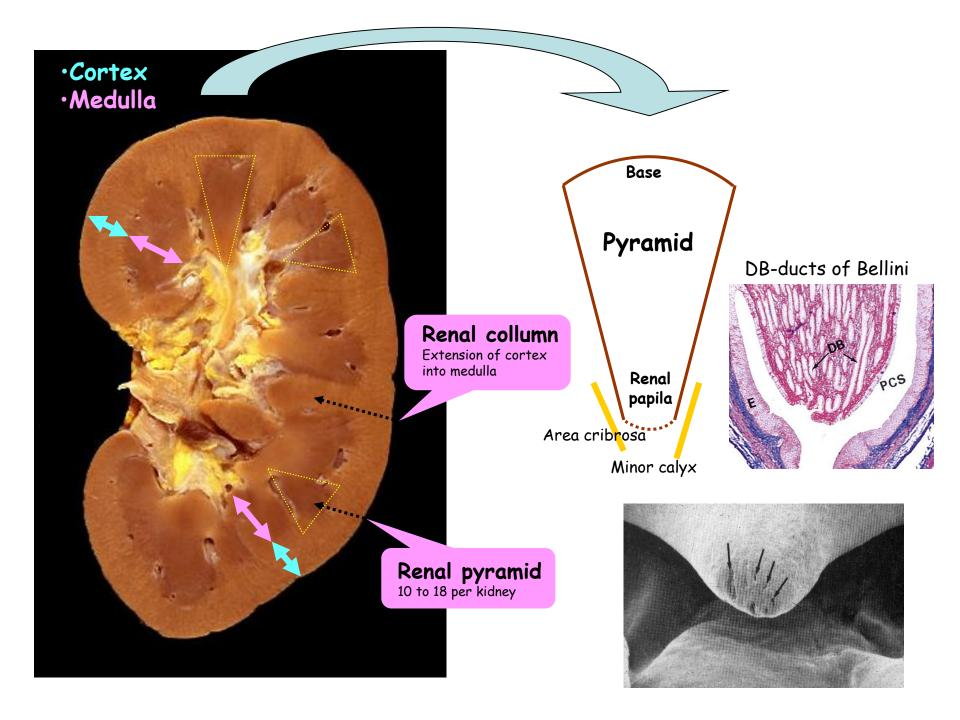

# Kidney medulla

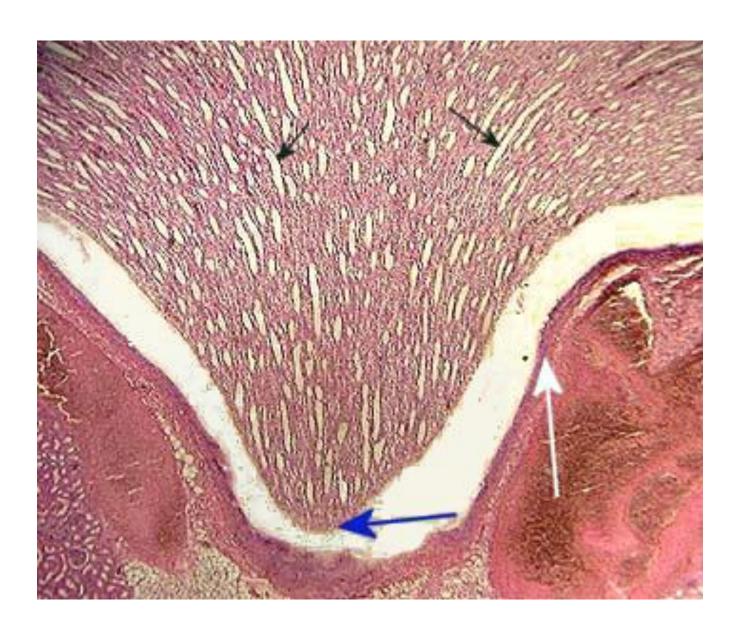

### Kidney cortex

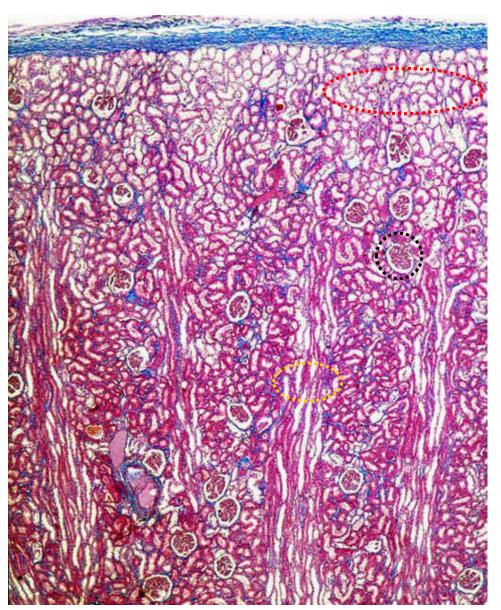

Cortical labyrinth (convoluted tubules)

Renal corpuscles

Cortical rays
(continuation of collecting ducts from renal pyramids)

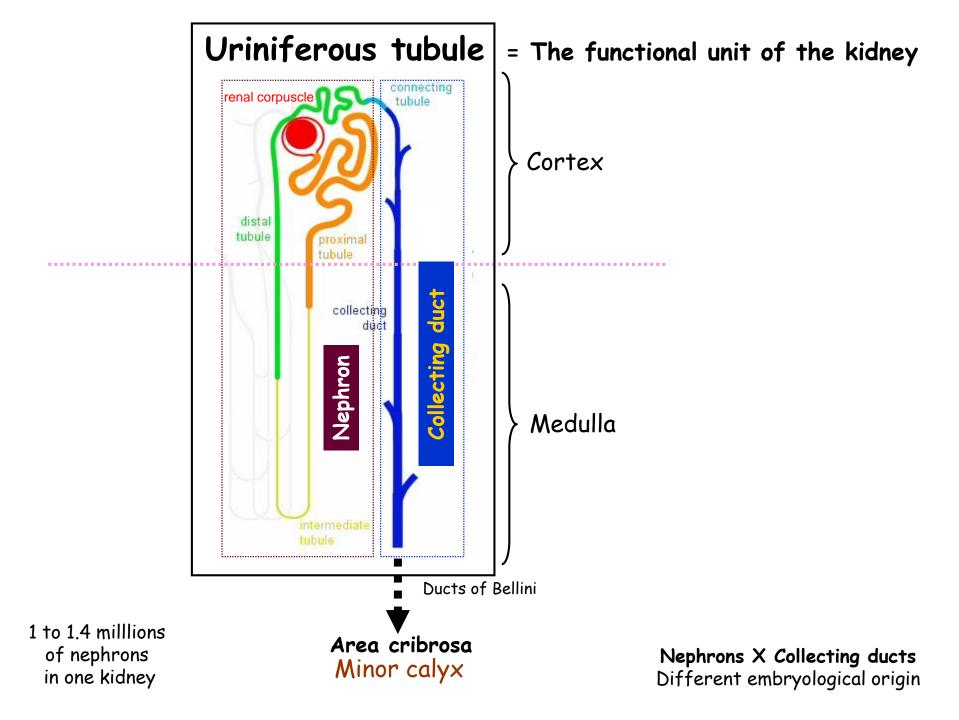

## Nephron

Cortical nephrons
85% of nephrons
Juxtamedullary nephrons
15% of nephrons

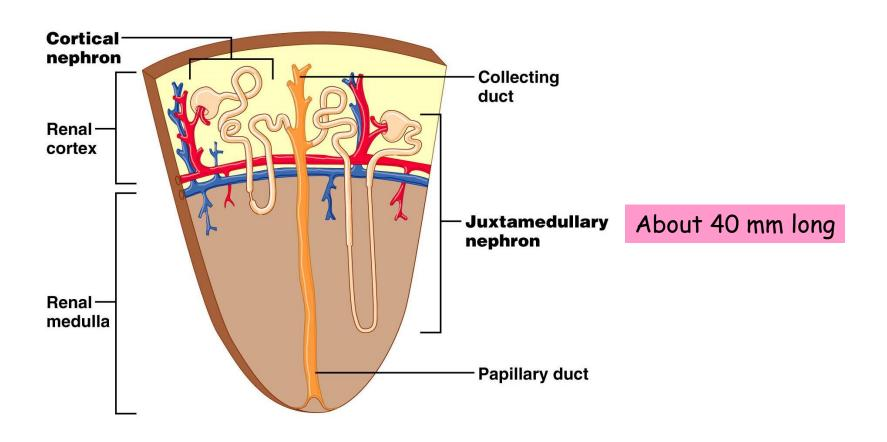

# Nephron

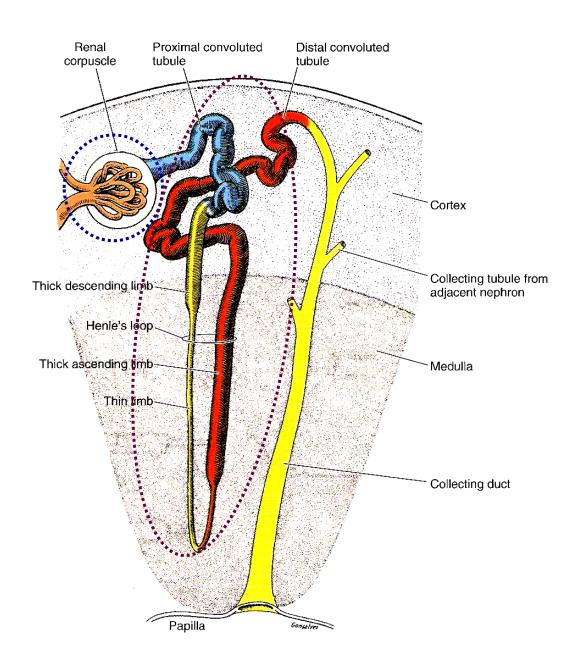

#### Nephron - Renal corpuscle 1

Glomerulus - tuft of capillaries

Bowman's capsule - invaginated dilatation of proximal tubule

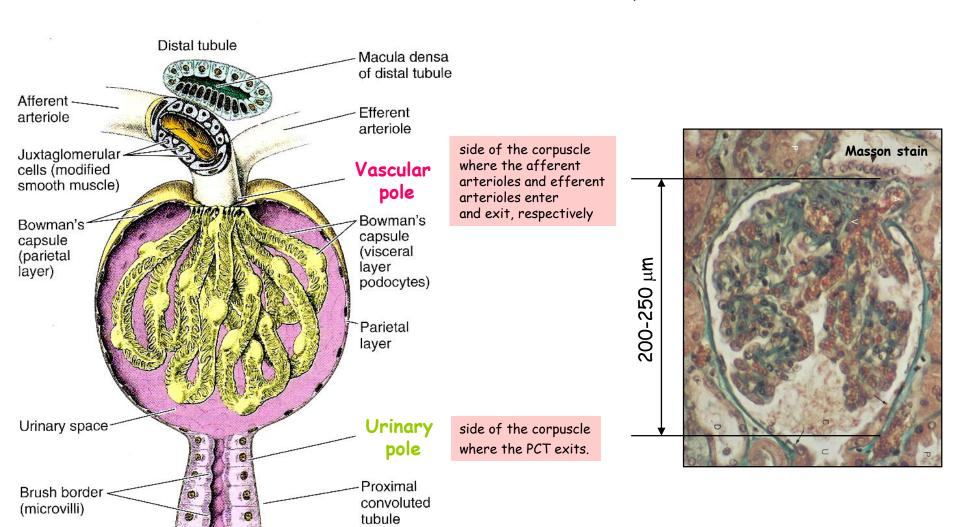

## Nephron - Renal corpuscle 2

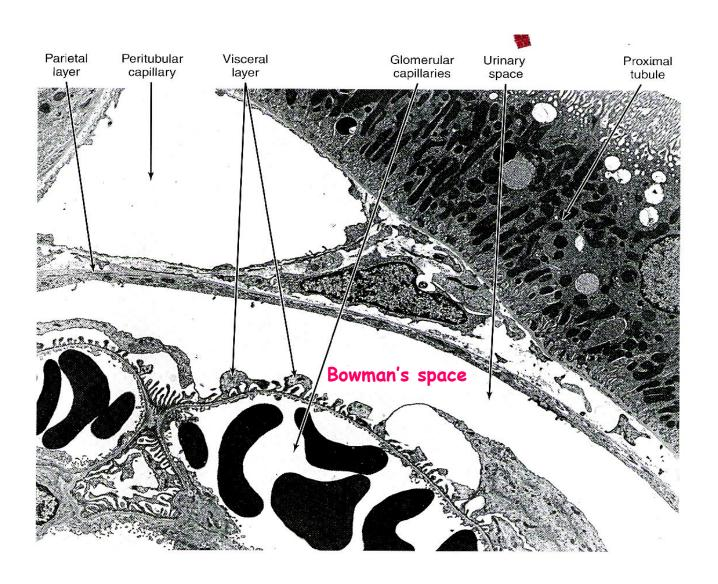

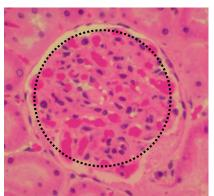

## Nephron - Glomerulus 1

Endothelial cell + Basal lamina + Podocytes + Mesangial cells

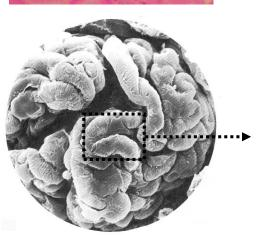

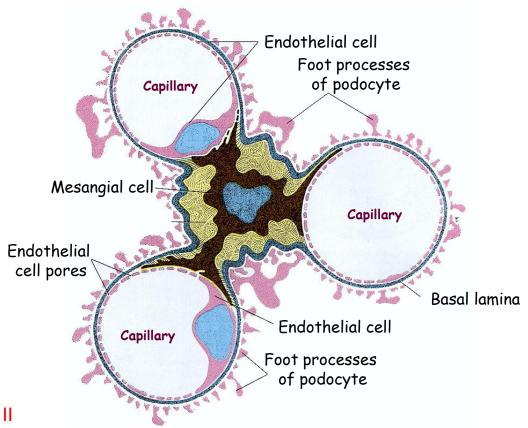

#### Mesangial cells

- Contractile receptors for angiotensin II
- Give structural support to the glomerulus, synthesize ECM
- Endocytose and dispose of normal and pathologic molecules trapped
   by the glomerular basement membrane
- Produce chemical mediators such as cytokines and prostaglandins

Lamina Rara - contain fibronectin (bind them to cells) - physical barrier Lamina Densa - meshwork of Type IV collagen and laminin in a matrix contg (-) charged heparan sulfate that restricts passage of cationic molecules - charge barrier

# Nephron - Glomerulus 2

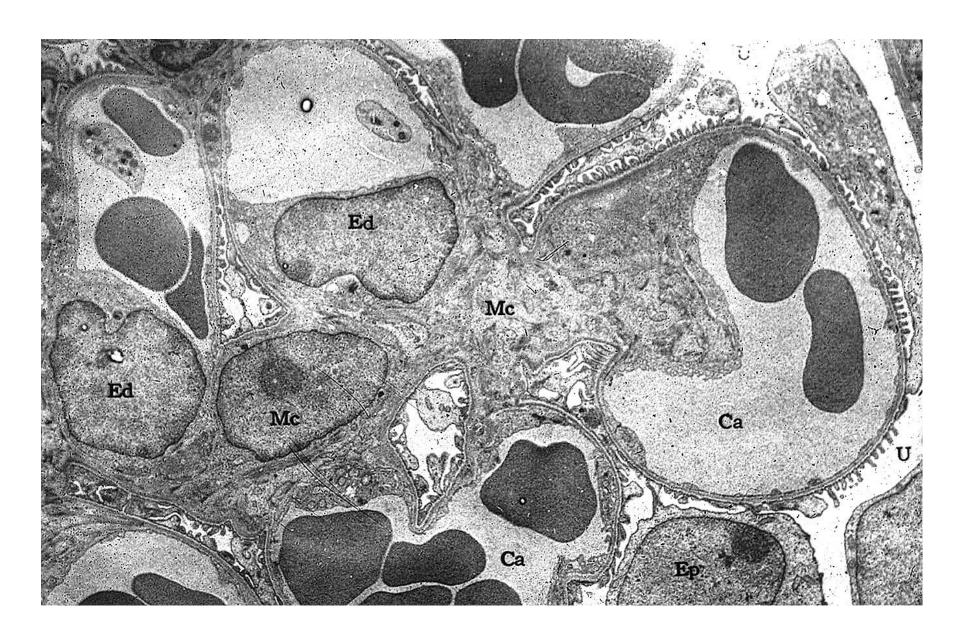

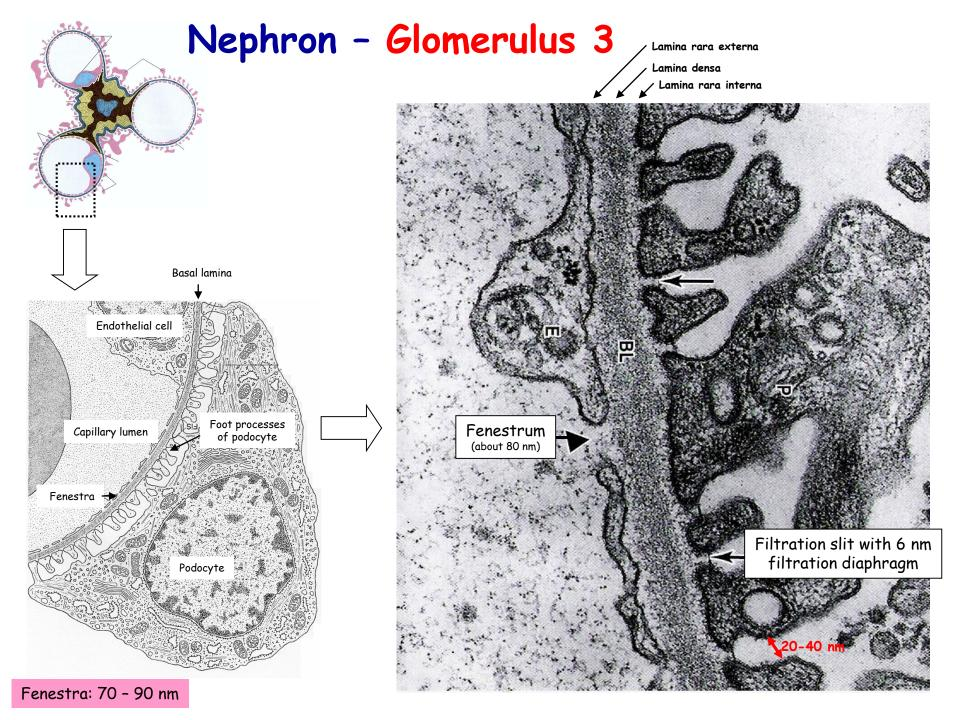



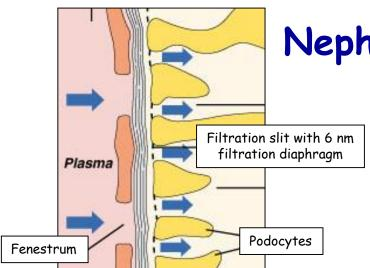

Primary processes

X

Secondary processes

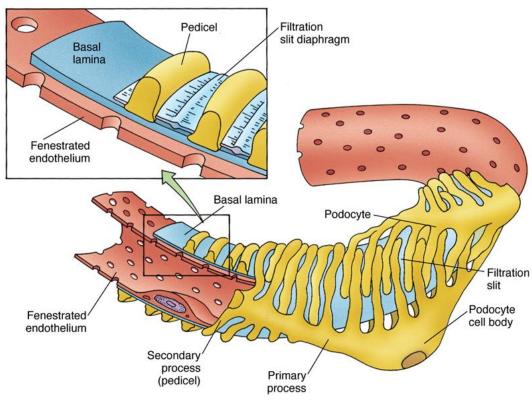

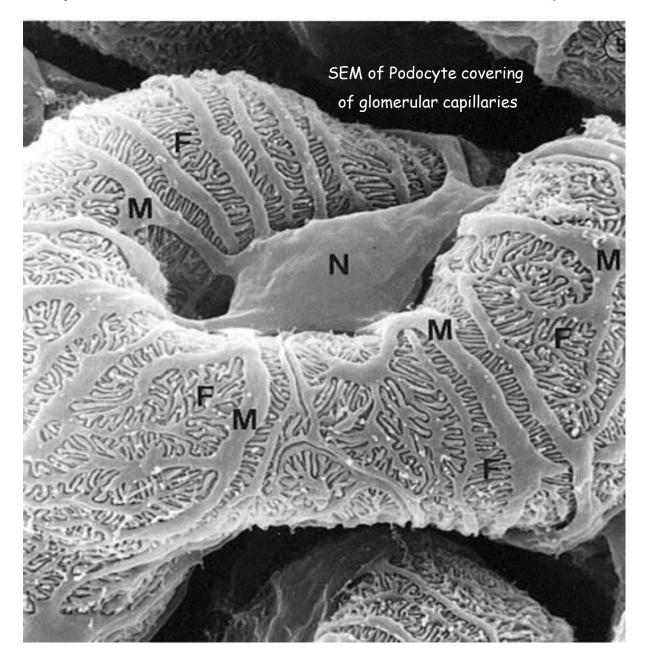

"Octopus-like cell"

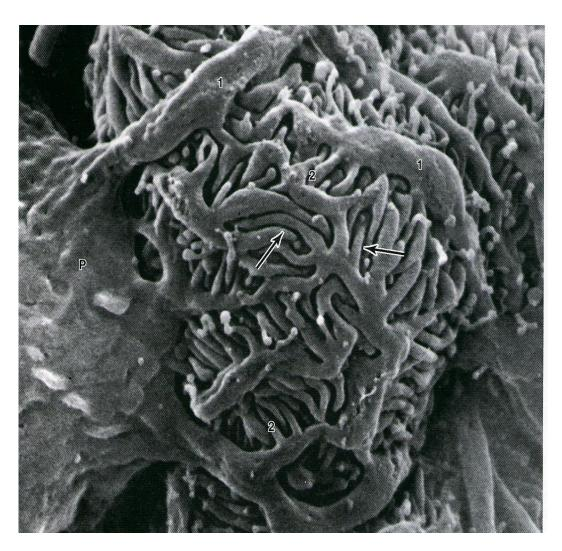

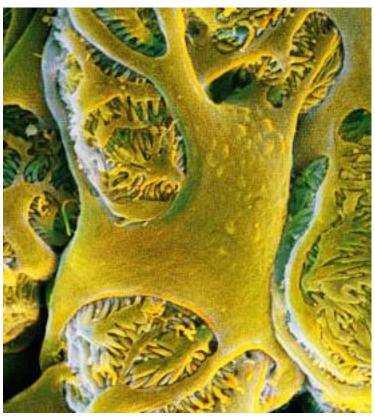

## Nephron - Tubular section 1

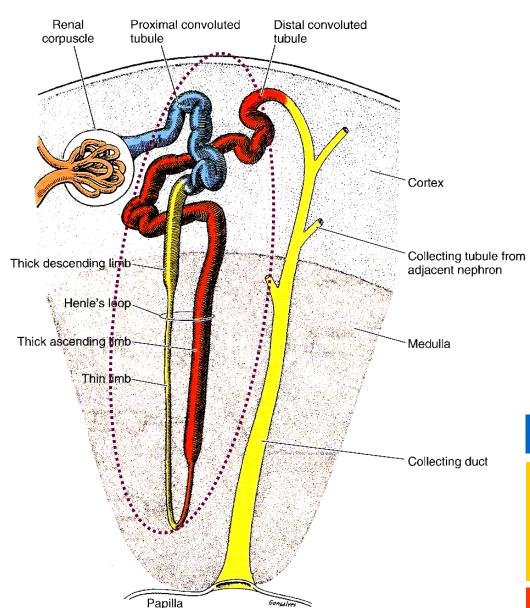

#### Proximal convoluted tubulus

#### Henle's loop

- ·Thick descending limb
- ·Thin limb
- Thick ascending limb

Distal convoluted tubulus

## Nephron - Tubular section 2

Proximal convoluted tubulus + Thick descending limb of HL = 14 mm in length

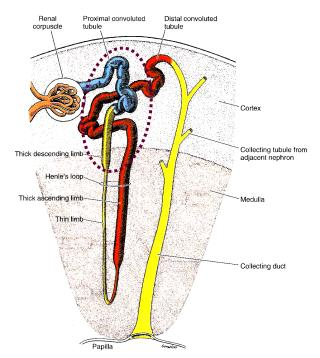

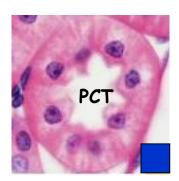

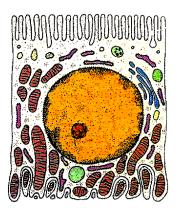

Microvili = Brush border

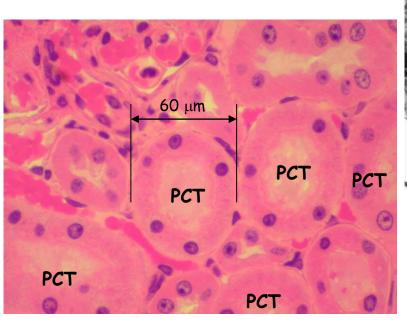

#### Reabsorption

 $\frac{3}{4}$  of sodium, Cl, K, H<sub>2</sub>O, amino acids, proteins

#### Proximal convoluted tubuli

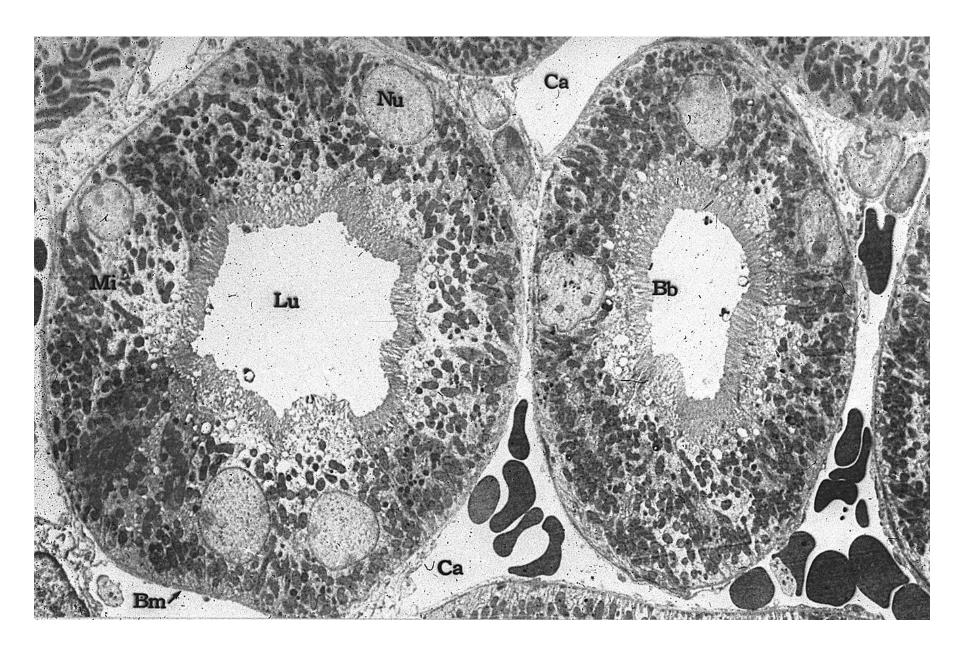

## Nephron - Tubular section 3

Thin descending limb of HL + Thin ascending limb of HL

= 9-10 mm in length

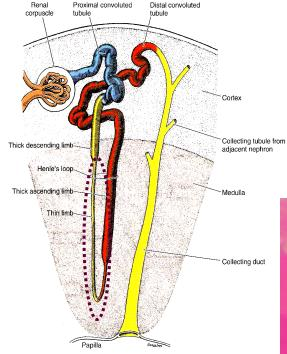

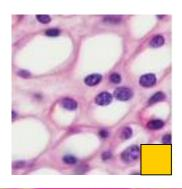

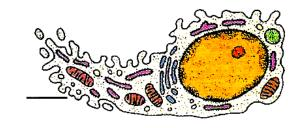

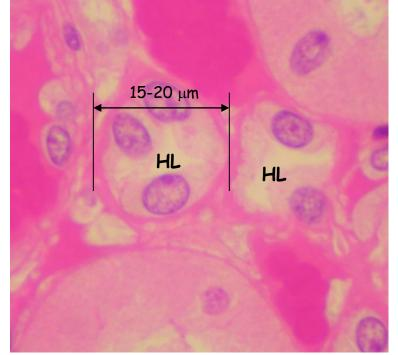

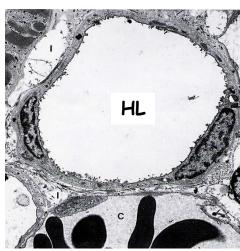

Reabsorption  $H_2O$ 

## Nephron - Tubular section 4

Thick ascending limb of HL + Distal convoluted tubulus

9-10 mm in length + 4-5 mm in length

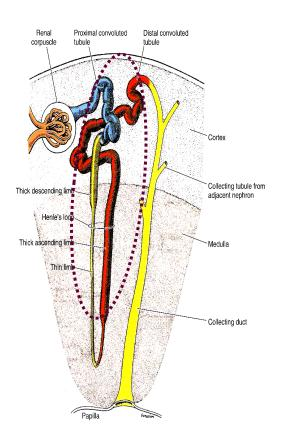

Reabsorption Na, K, Cl

Impermeable for water

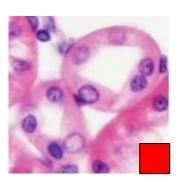

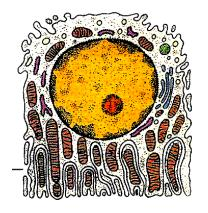

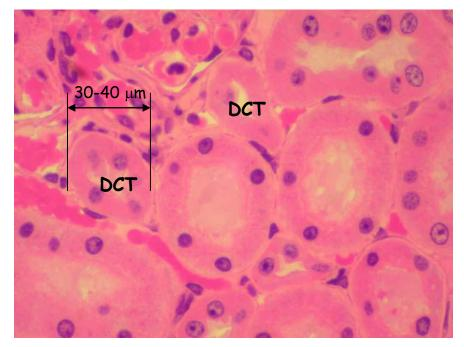

#### Proximal and distal convoluted tubuli

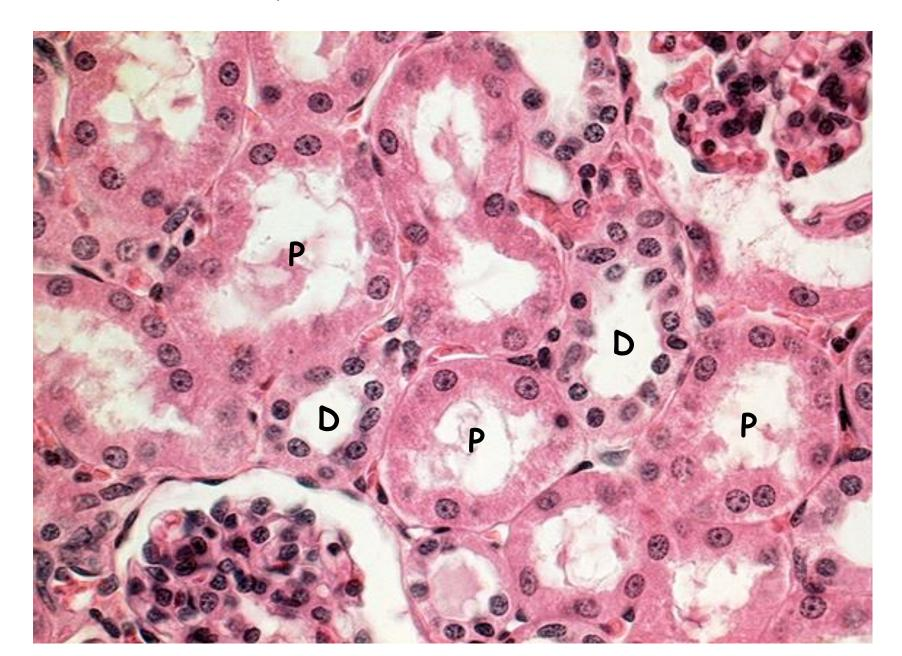

Cortex
Proximal X Distal convoluted tubuli (7:1)

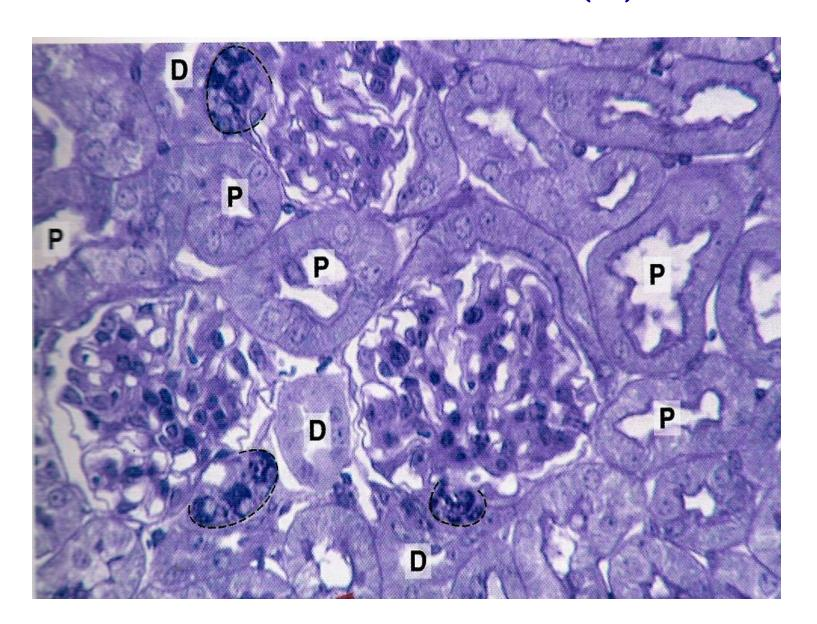

# Nephron - Tubular section - Juxtaglomerular apparatus 1

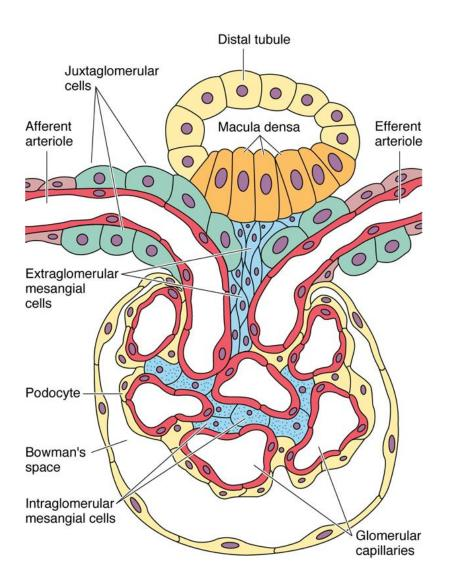

#### Macula densa

Monitors osmotic concentration in the fluid in the nephron and secretes local hormones that alter JG cell secretion.

#### Juxtaglomerular cells

Monitor blood pressure in the afferent arteriole and secrete renin. Renin converts angiotensinogen in blood plasma to angiotensin I which is converted to angiotensin II in the lungs. Angiotensin II causes arteriole constriction throughout the body, raising blood pressure.

Extraglomerular mesangial cells (Lacis cells)

# Nephron - Tubular section - Juxtaglomerular apparatus 2

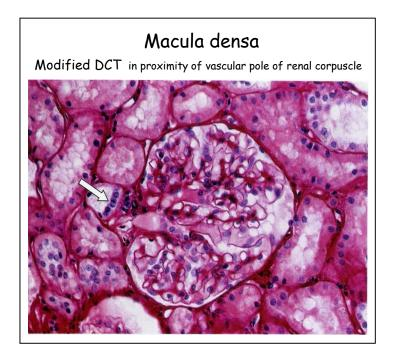

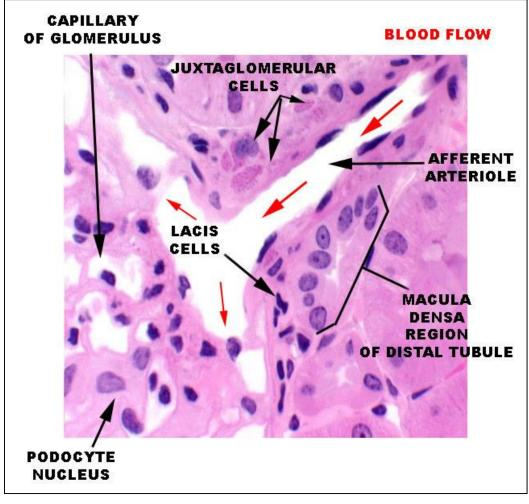

#### Juxtaglomerular cells

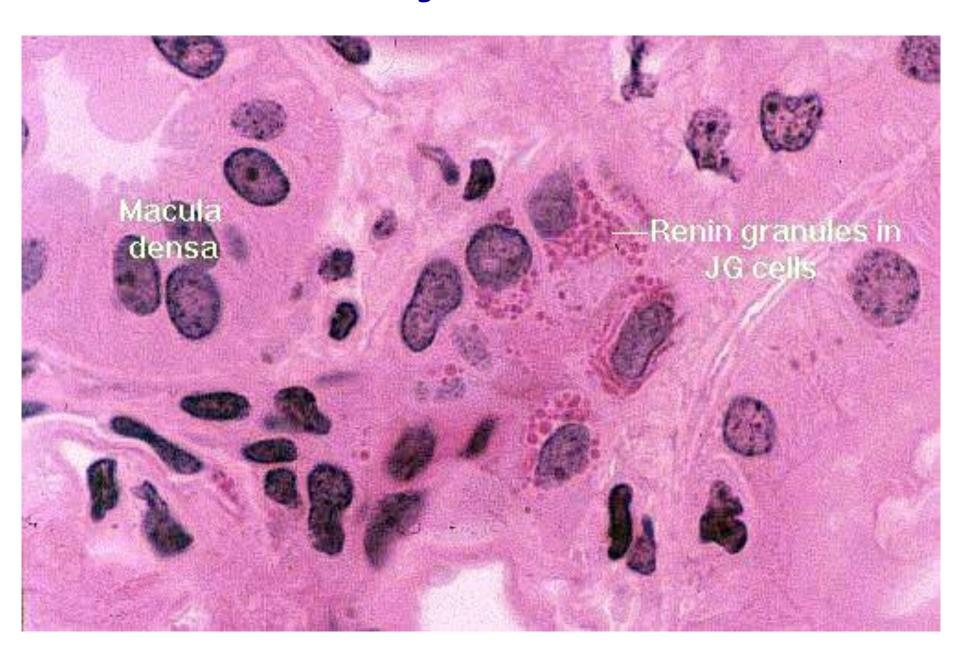

#### Collecting ducts

Cortical + Medullary + Papillary = 20 mm in length

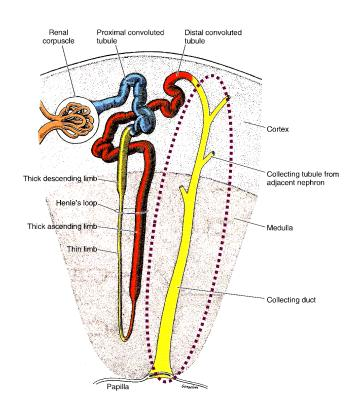

- Conserve body fluids
- Reacts to ADH (antidiuretic hormone) of the posterior pituitary gland
- ADH increases the permeability of the collecting tubules and distal tubules to water so more is reabsorbed
- This decreases the total volume of urine
- Alcohol inhibits the release of ADH, so less water is reabsorbed producing copious amounts of dilute urine (can cause dehydration)

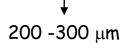

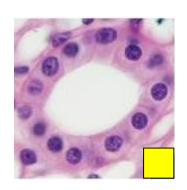

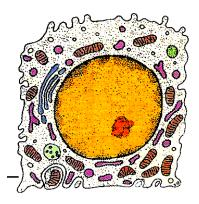

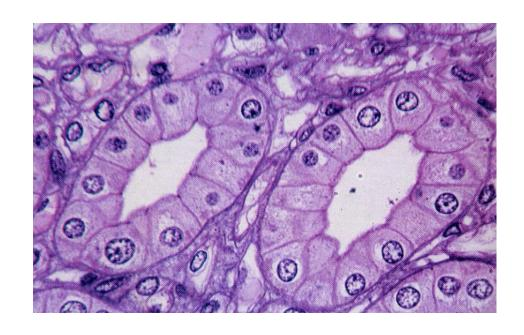

#### Long section of Collecting and proximal tubuli

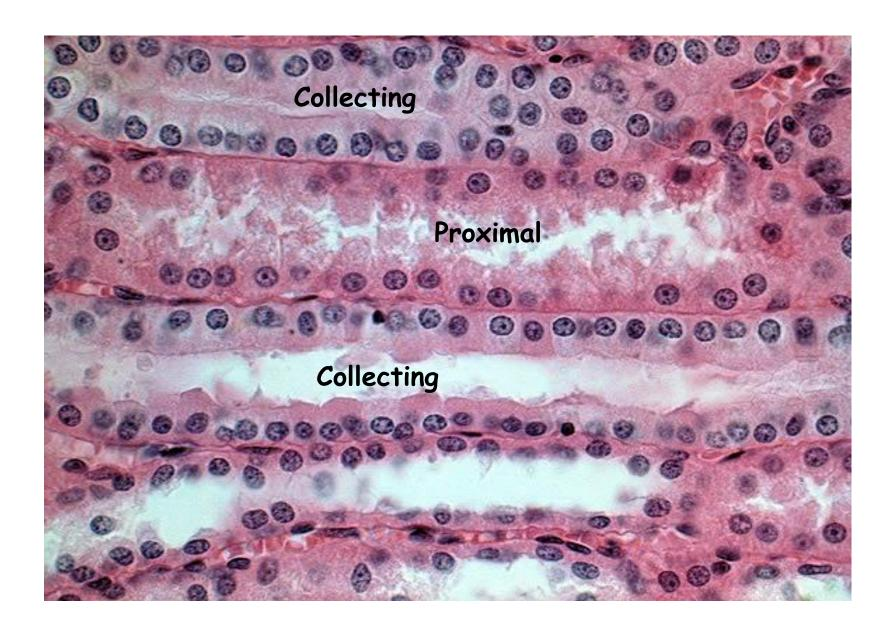

#### **Blood** circulation

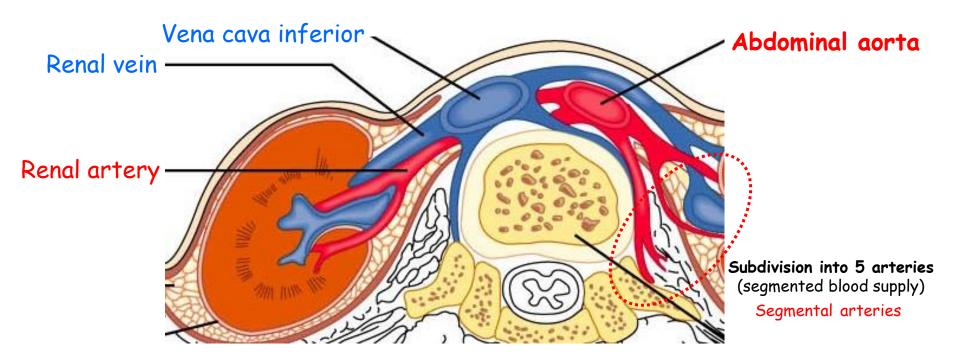

#### **Blood** circulation

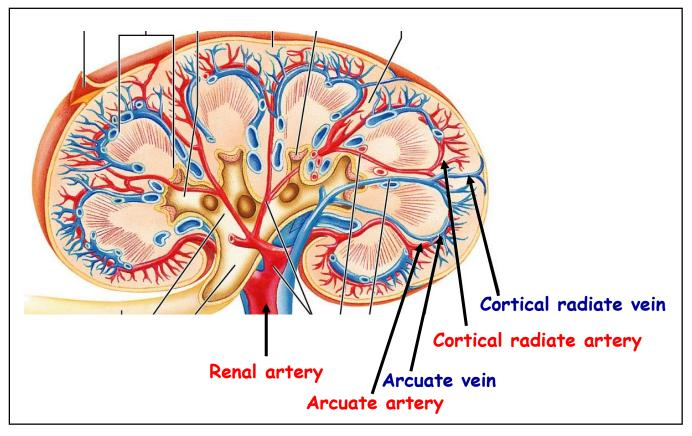

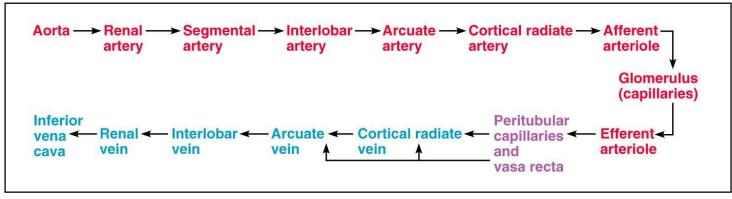

### Blood circulation - Afferent + Efferent arterioles

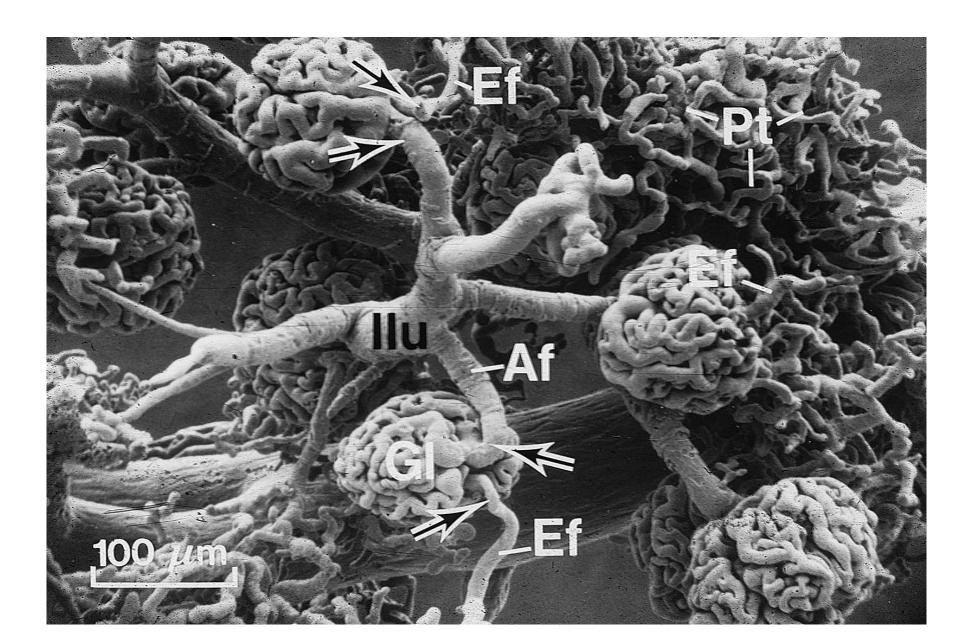

# Blood circulation - Peritubular capilaries

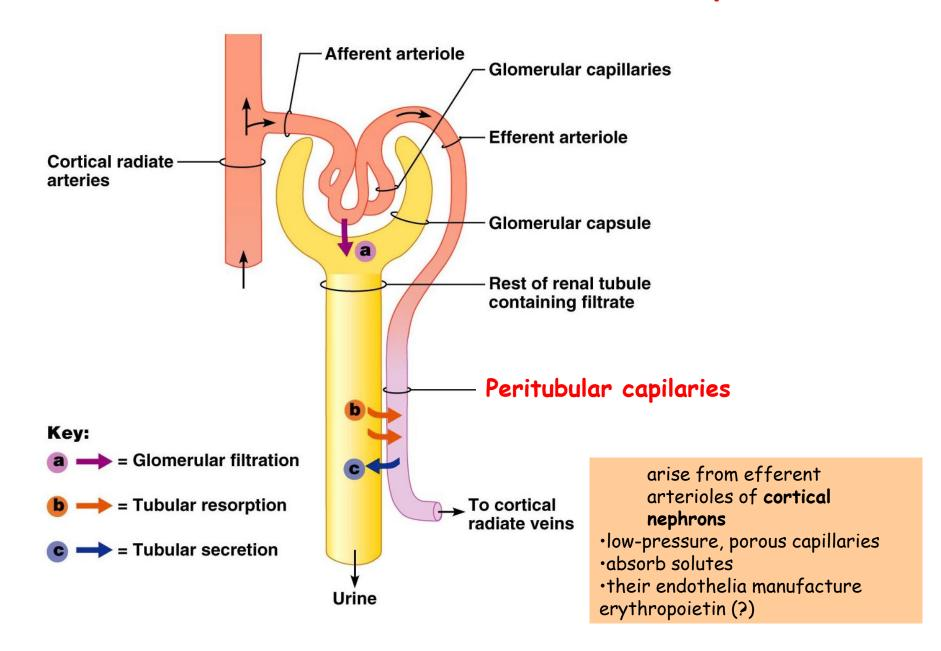

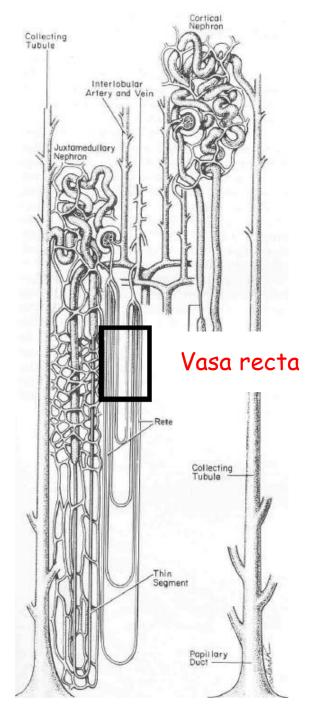

#### Blood circulation - Vasa recta

- •arose from efferent arterioles of juxtamedullary nephron
- thin walled looping vessels
- •10-25 mm long
- ·part of the kidney's urine-concentrating mechanism

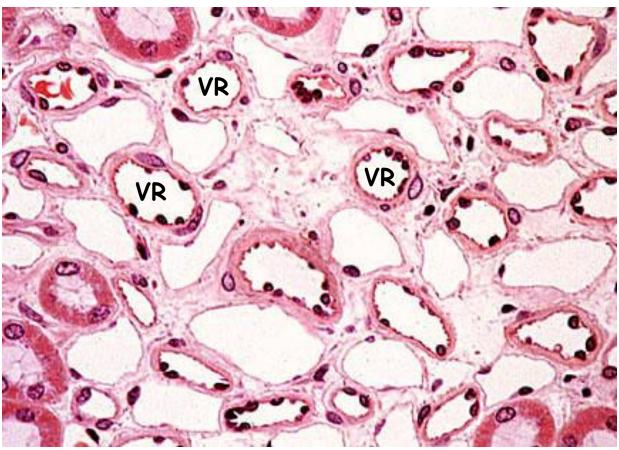

# Excretory passages

- Calyces (minor + major)
- ·Pelvis
- ·Ureters
- ·Urinary bladder
- •Urethra

#### General organizational pattern

(calyces, pelvis, urethers, bladder)

#### ·Mucosa

Luminal sheet epithelium (transitional)
Basal lamina
Lamina propria/submucosa (connective tissue)

- ·Lamina muscularis (smooth muscle)
- ·Lamina adventitia or serosa

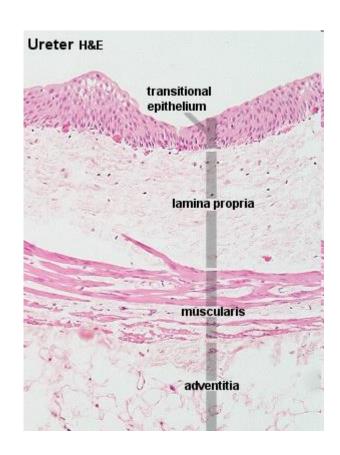

# Renal calyces + pelvis

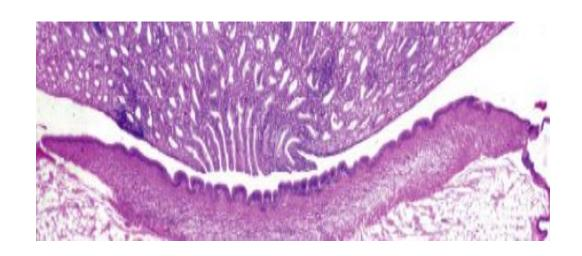

- Minimal lamina propria and submucosa
- · Thin tunica muscularis
- Tunica adventitia blends with adipose tissue in the renal sinus

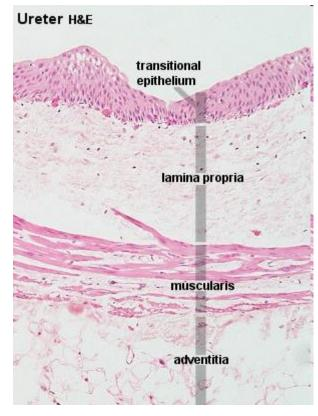

#### Lumen Adventitia Circular m. (outer) Longitudinal m. (inner) **Epithelium** (3-5 layers) Propria (fibroelastic) 3 - 5 mm

Ureters

(25-30 cm long)

- ·Carry urine from renal pelvis to the urinary bladder
- ·Same wall layers as pelvis
- ·Ureter wall thickens and the muscle cells change from a helical to longitudinal array near the bladder
- ·Urine moves by active peristaltic motion

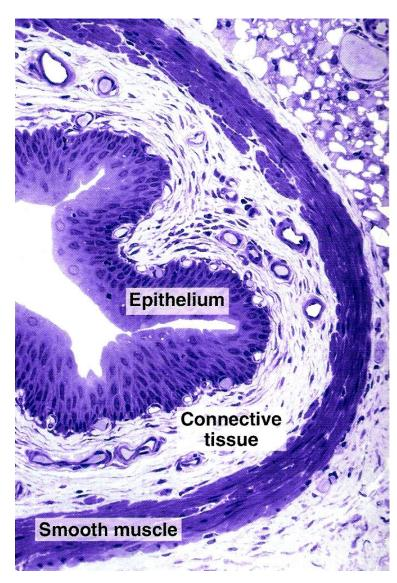

# Urinary bladder

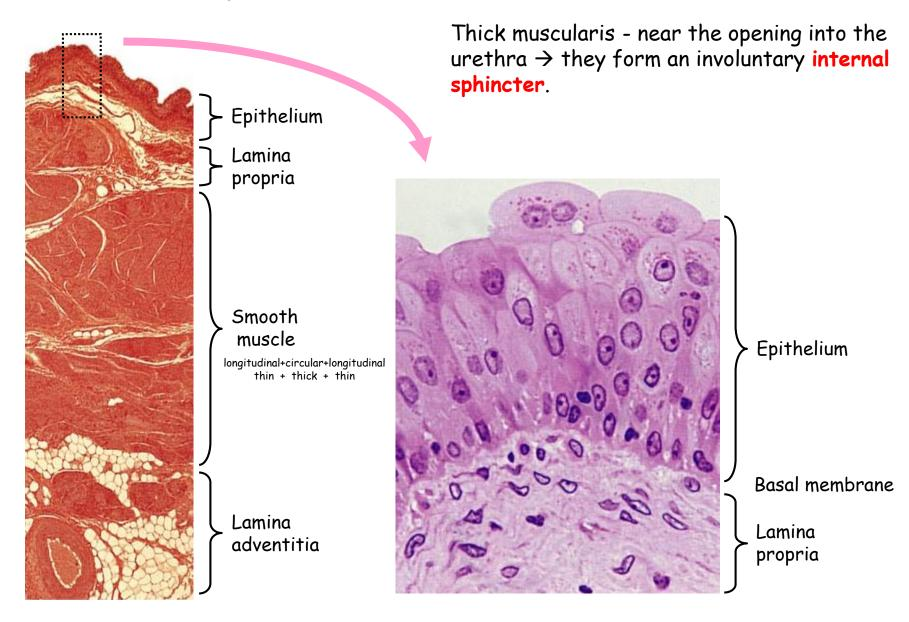

# Urinary bladder

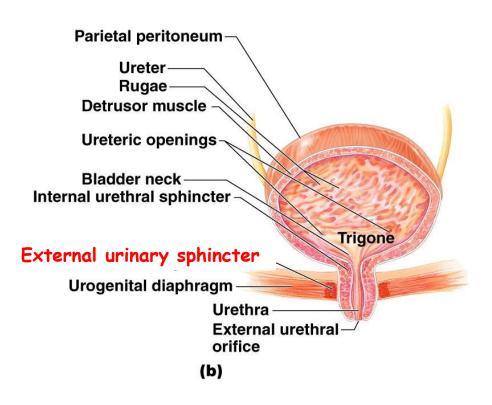

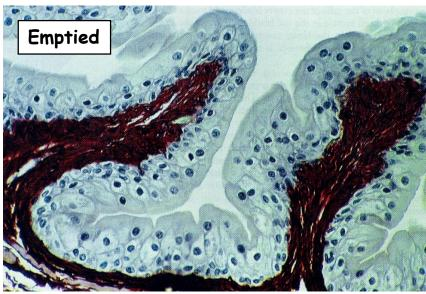

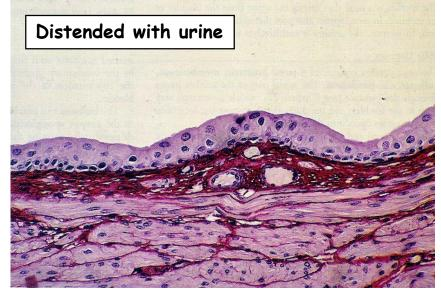

#### Female urethra

(4-5 cm in length)

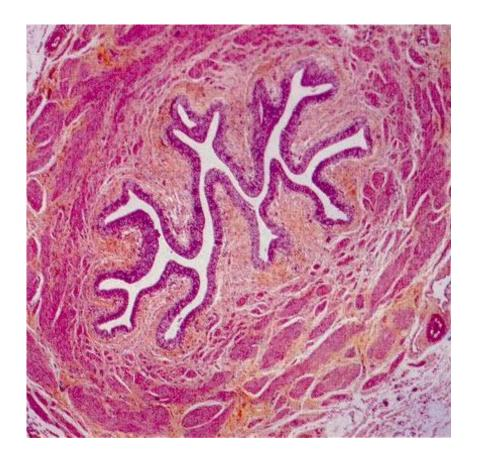

Transitional epithelium

- ·Transitional + stratified squamous nonkeratinizing ep.
- •Folded mucosa (due to fibroelastic propria)
- ·Two-layered muscularis
- ·Glands of Littre

#### Male urethra

(15-20 cm in length)

**Prostatic urethra** - transitional ep., opennings of prostate gland **Membranous urethra** - stratified collumnar ep., through the urogenital diaphragm

Spongy (penile) urethra - stratified collumnar + squamous ep.

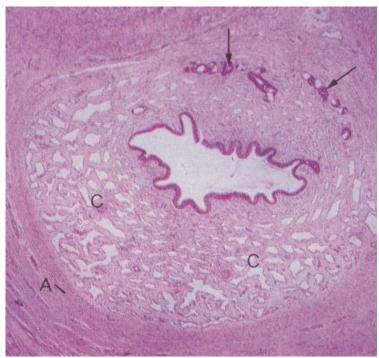

Spongy - penile

A) Tunica albugineaC) Corpus spongiosum (erectile)Arrows) Glands of Littre

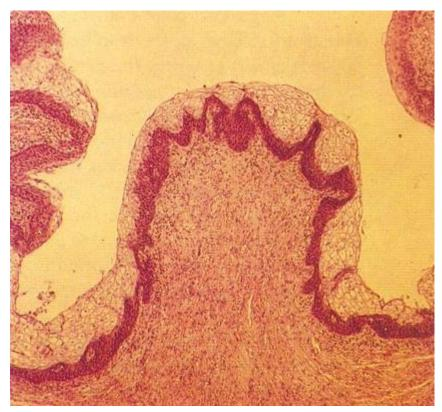

Near the tip of penis - fossa navicularis Stratified squamous epithelium (nonkeratinizing)

# Dialysis x Kidney transplant x Kidney regeneration?

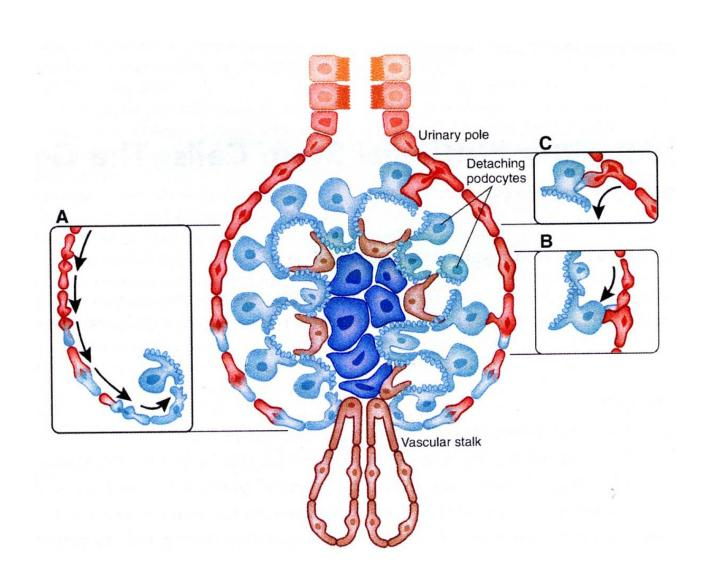

## Urogenital system - Overall picture

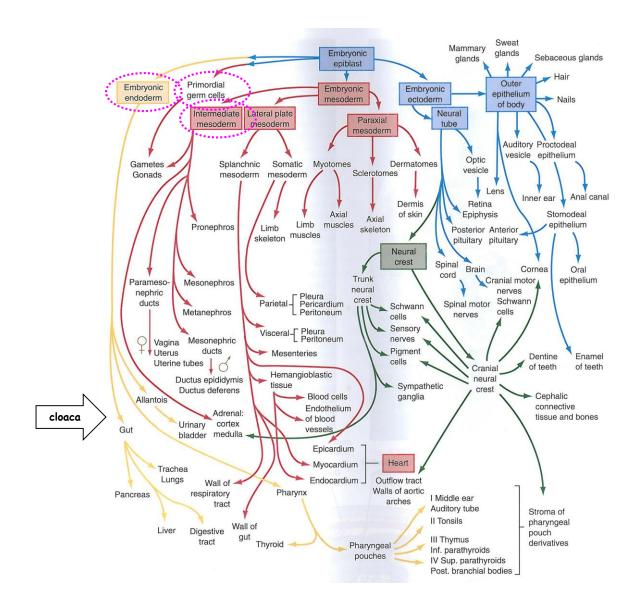

### Urogenital system - Reminder

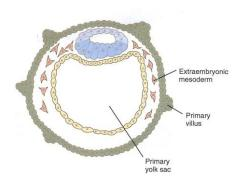

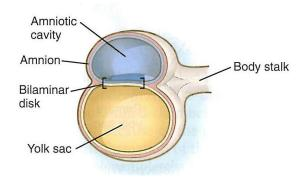

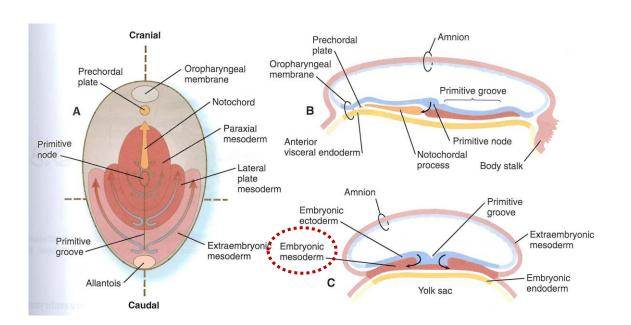

## Urogenital system - Intermediate mesoderm

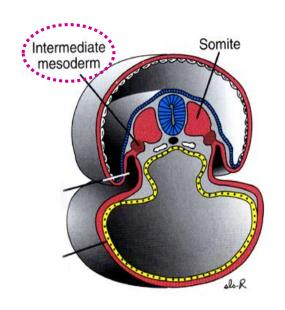

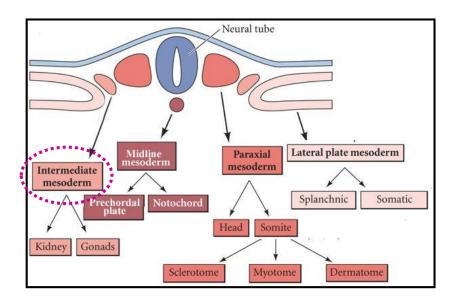

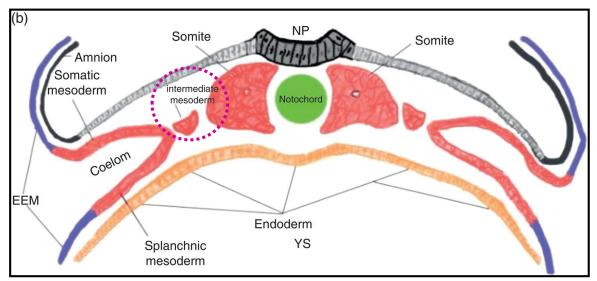

### Urogenital system - Early forms of kidneys - Pronephros

Recapitulation of three stages of evolution of kidneys in a cranial to caudal sequence:

- pronephros
- mesonephros
- metanephros

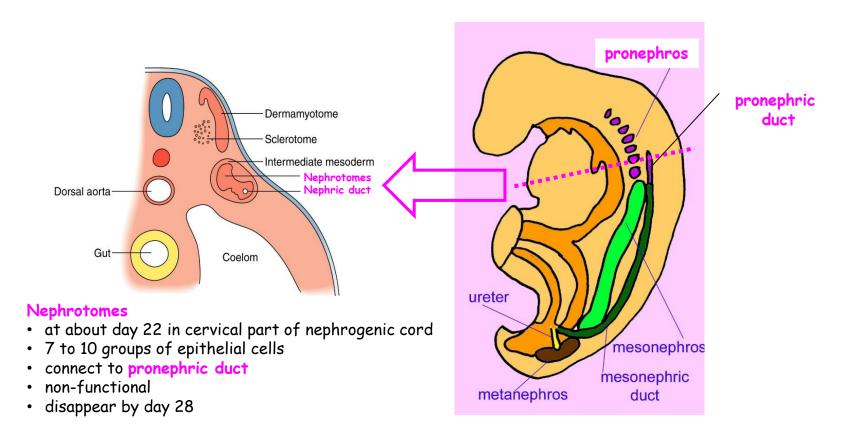

## Urogenital system - Early forms of kidneys - Pronephros

#### Mouse D9 - equivalent to human D27

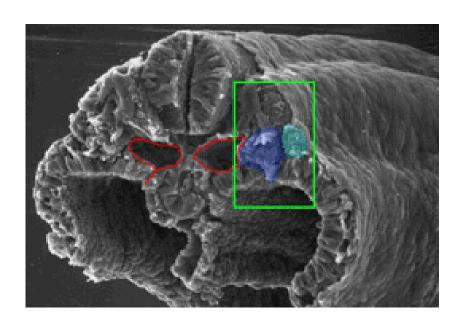

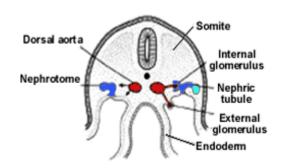

The lumen of each nephrotome opens into the primary nephric duct as well as into the body cavity. Glomeruli form as small vessels extend from the dorsal aortae.

### Urogenital system - Early forms of kidneys - Mesonephros

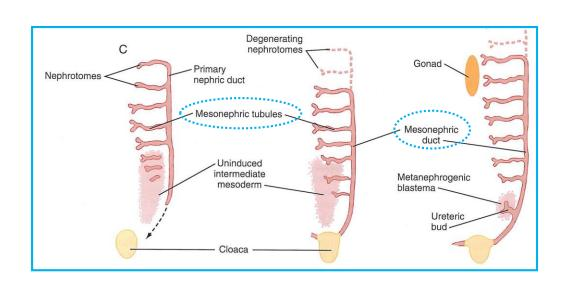

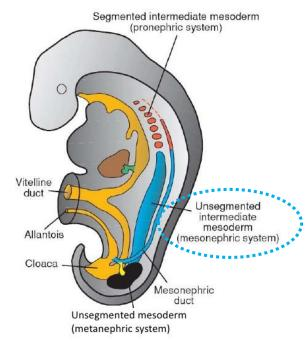

#### Mesonephros

- caudal continuation of nephrogenic cord
- · thoracolumbar region
- · unsegmented intermediate mesoderm
- mesonephric ducts (paired) Wolffian ducts
- · mesonephric tubuli open individually into m. duct
- 36 to 40 m. tubuli in total (on one side)
- some filtration mesonephric unit
- mesonephros is most prominent when metanephros start to shape - active since week 6 til week 10
- · then they diasappear fast
- · mesonephric ducts persist in males

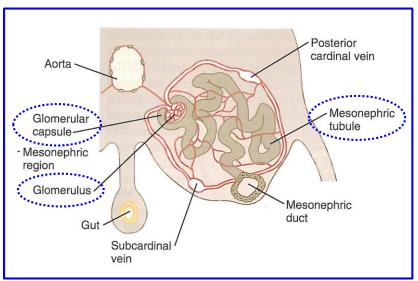

### Urogenital system - Mesonephros - Another view

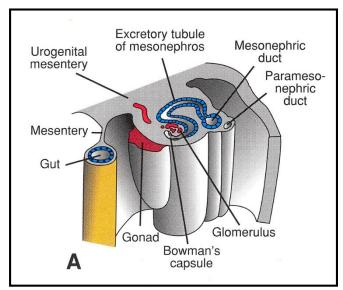

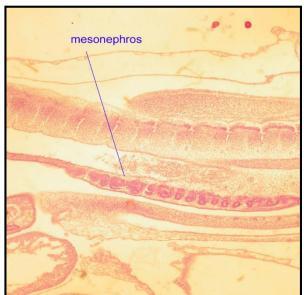

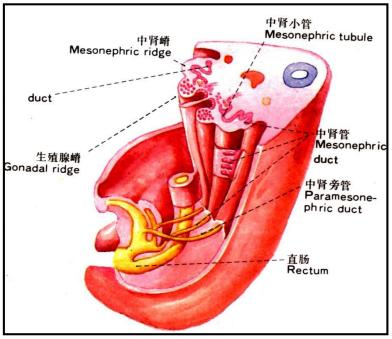

### Urogenital system - Definitive kidneys - Metanephros

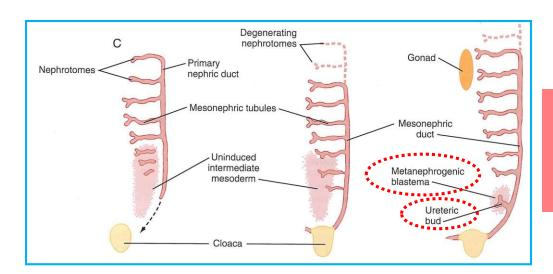

#### Develop since week 5

Ureteric bud = metanefric diverticulum

+

Metanephrogenic blastema
 (mesenchyme)

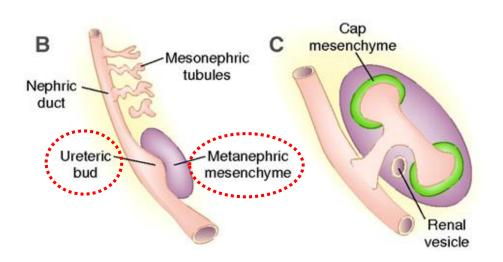

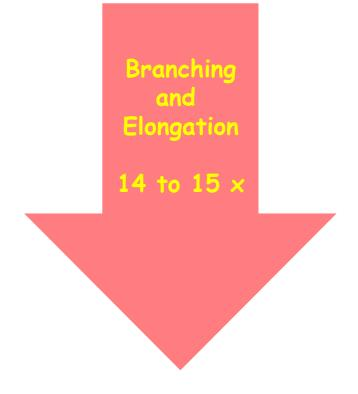

### Urogenital system - Definitive kidneys - Metanephros

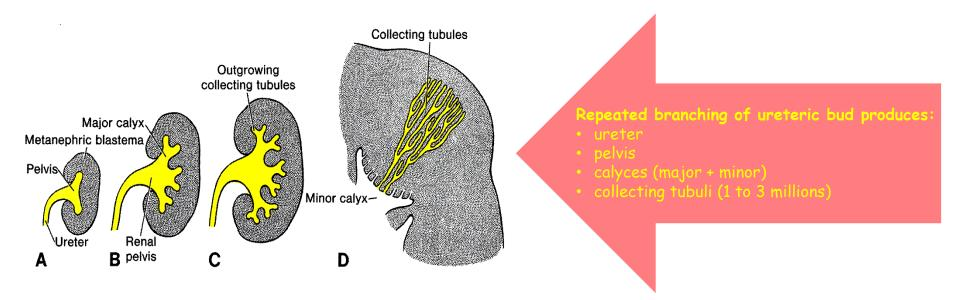

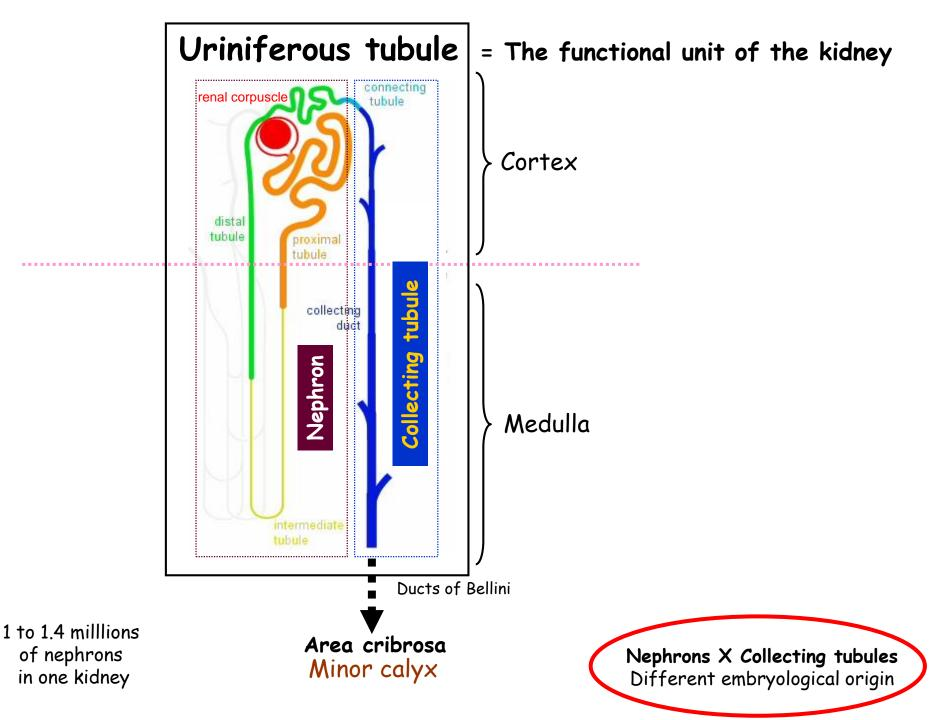

#### Urogenital system - Metanephros - Nephrons

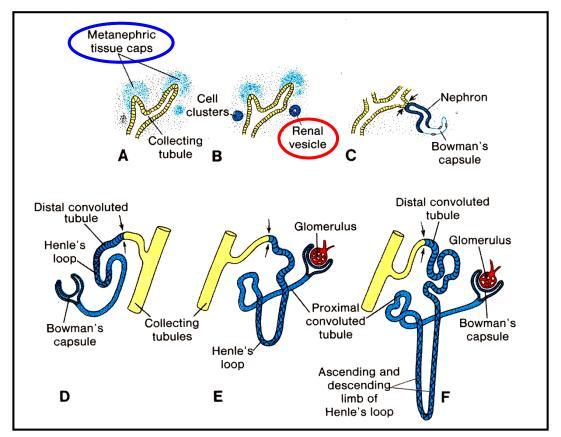

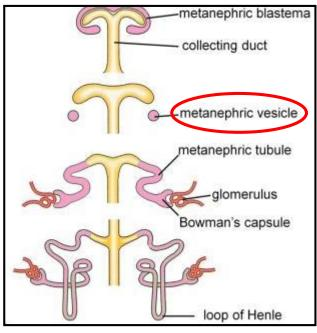

- · arched ampulous endings of ureteric ducts (collecting tubuli) capping by condensed mesenchyme
- · part of the cap cells differentiate into nephrogenic vesicle
- · vesicles elongate
- vesicles open to the collecting tubulus on one end
- distal from the ducts, the cells of elongating vesicles polarize and form lumen and basal lamina
- · precursors of endothelia grow into this area glomerulus
- · endothelia connect to branches of dorsal aorta gromerular circulation
- production of urine since week 10

## Urogenital system - Metanephros - Nephrons

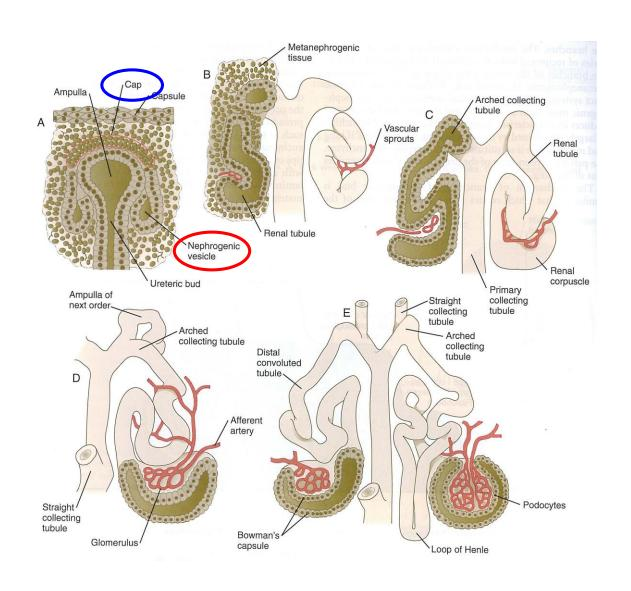

### Urogenital system - Metanephros - Nephrons

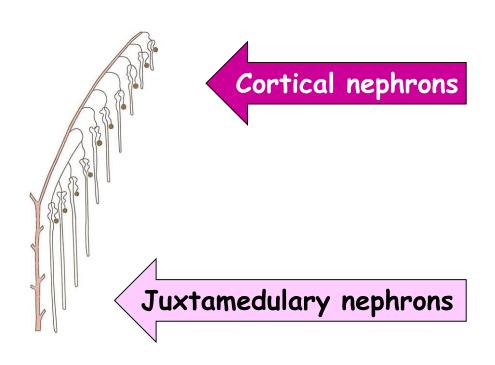

- about 15 successive generations of nephrons in peripheral zone of kidney
- · outermost nephrons are less mature

# Urogenital system - Definitive kidneys - Metanephros

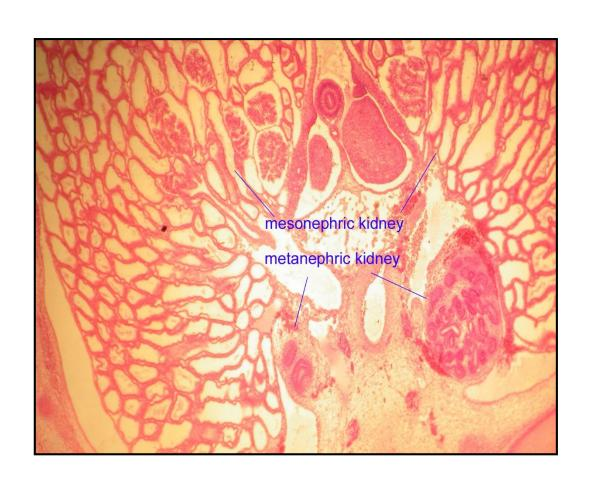

# Urinary system - Bladder

#### Cloaca

=

terminal part of the hindgut + allantois

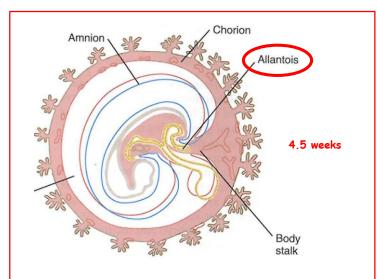

- ventral outpocketing of the hindgut
- sac-like structure (respiration)
- · in umbilical cord
- proximal part URACHUS continuos with bladder
- · URACHUS transforme to Median umbilical ligament

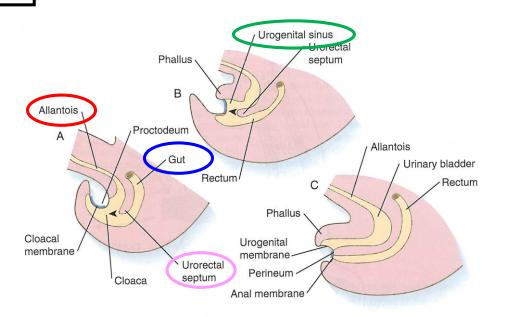

5 weeks 6 weeks 8 weeks

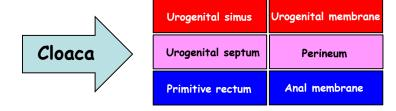

#### Urinary system - Bladder + Ureters + Urethra

#### Posterior view

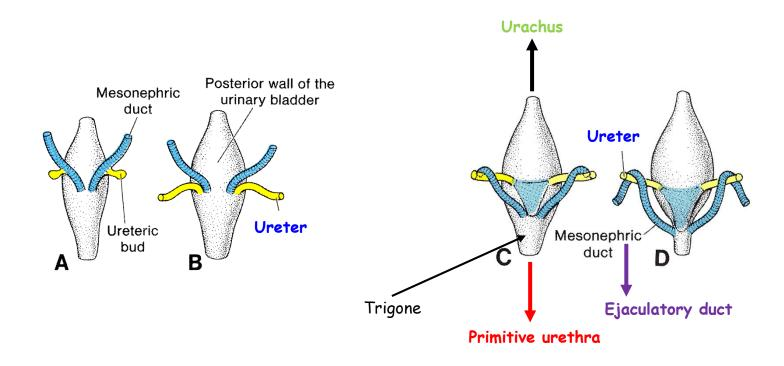

- alantois expands urinary bladder
- initially bladder is continuos with alanotois then obliteration urachus median umbilical ligament
- caudal portions of mesonepric ducts become absorbed by the bladder wall separation ureters + ejaculatory ducts

# Urinary system - Congenital anomalies

- 1. Agenesis
- 2. Duplication
- 3. Anomalies of shape

Horseshoe kidney

- 4. Abnormal of position
- 5. Congenital polycystic kidney



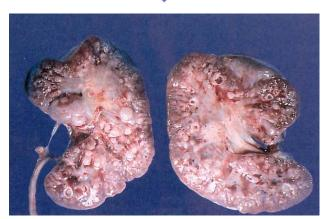

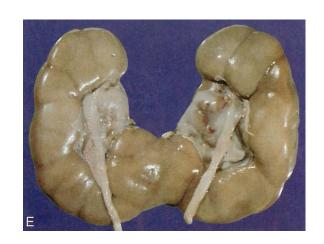

# Thank you for your attention!

Questions and comments at: ahampl@med.muni.cz