Hematopoéza

Bourková L., OKH FN Brno

- bílé krvinky – leukocyty – WBC (*White Blood Cells*)
- červené krvinky – erytrocyty – RBC (*Red Blood Cells*)
- krevní destičky – trombocyty – PLT (*Platelets*)

Kmenové buňky hematopoézy



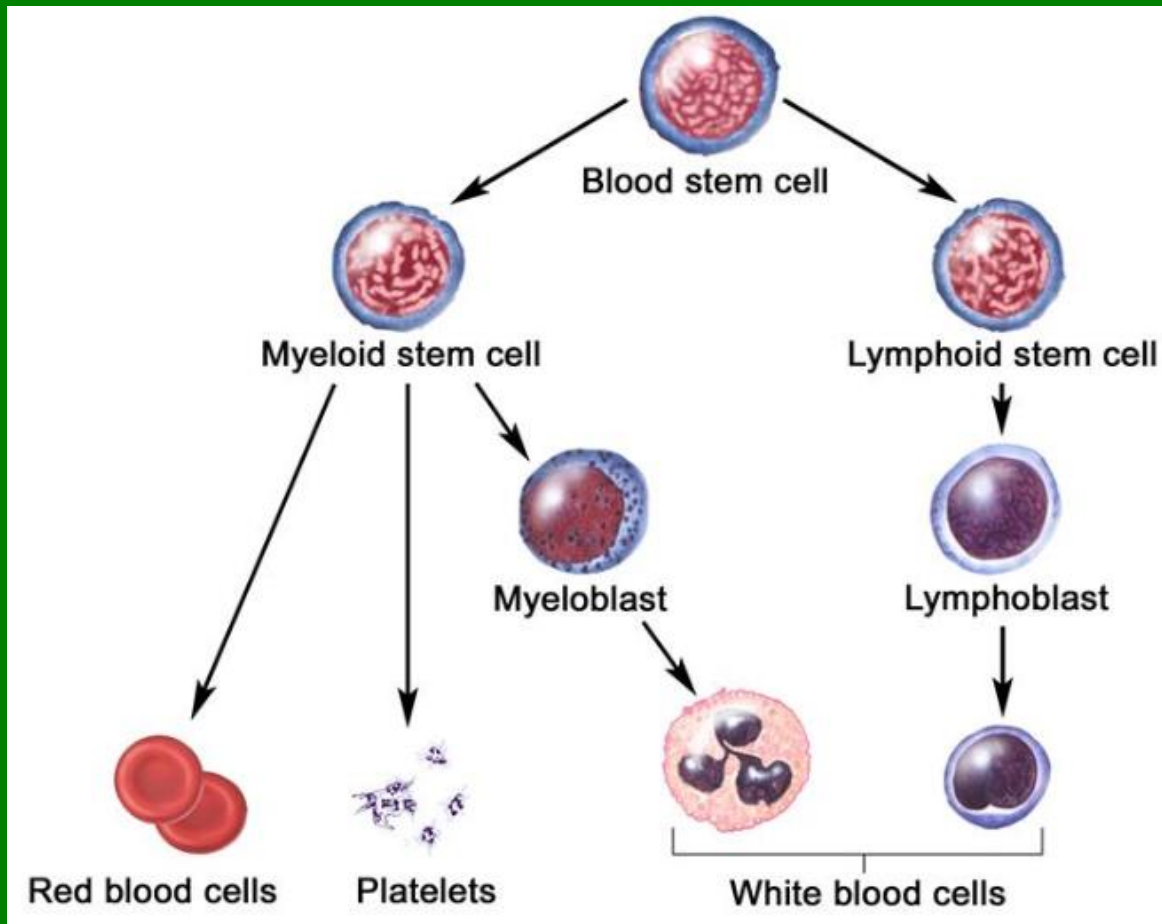

Erythropoéza



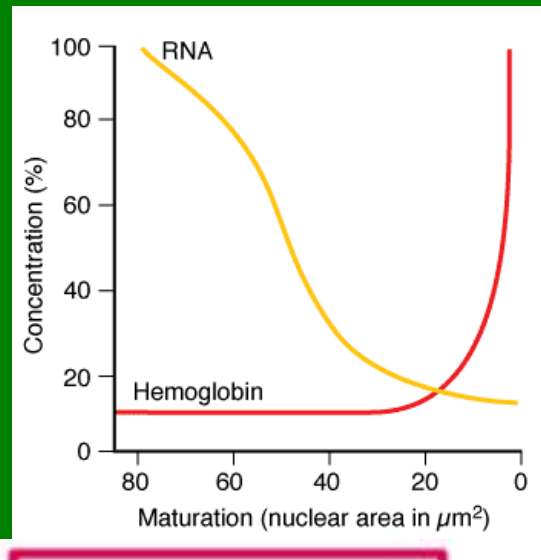

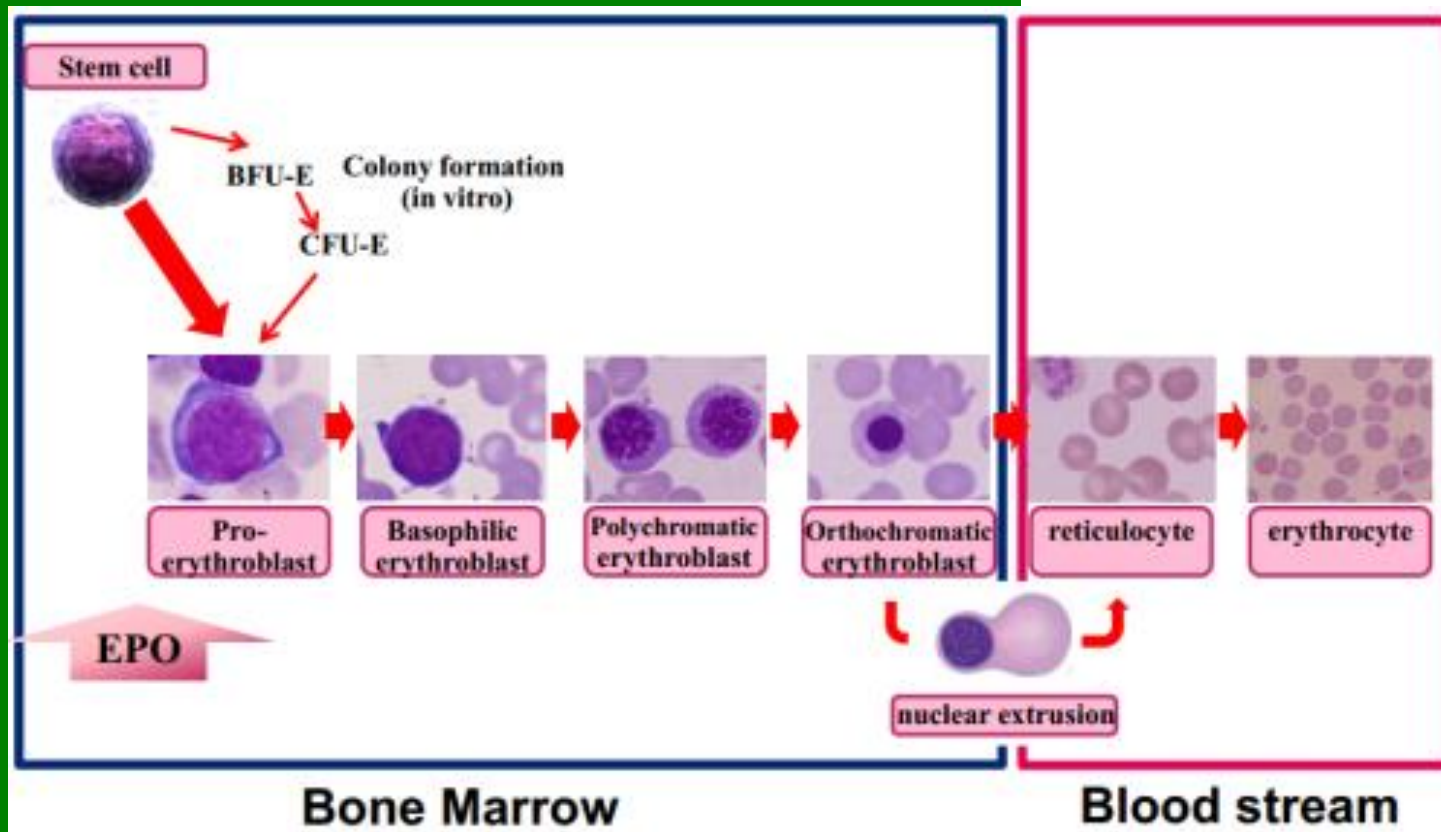

Granulopoéza

myeloblast



promyelocyte



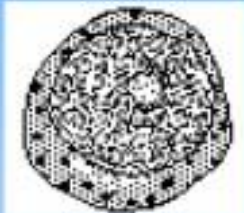

myelocyte



metamyelocyte

band

neutrophil





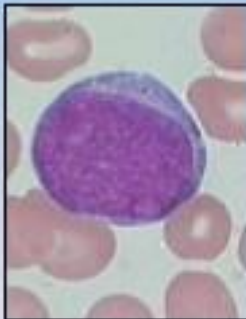

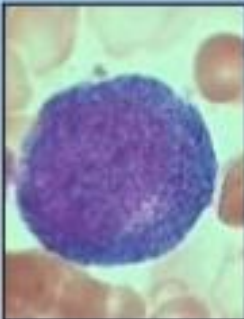

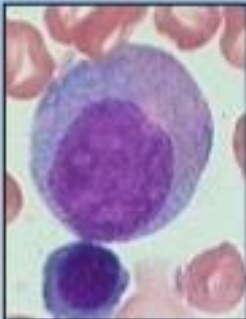

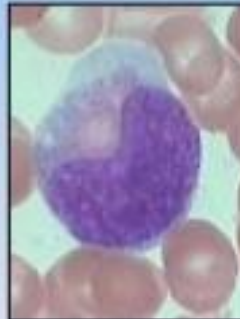

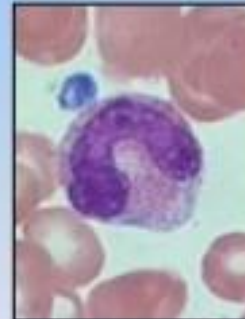

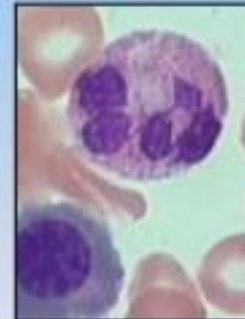

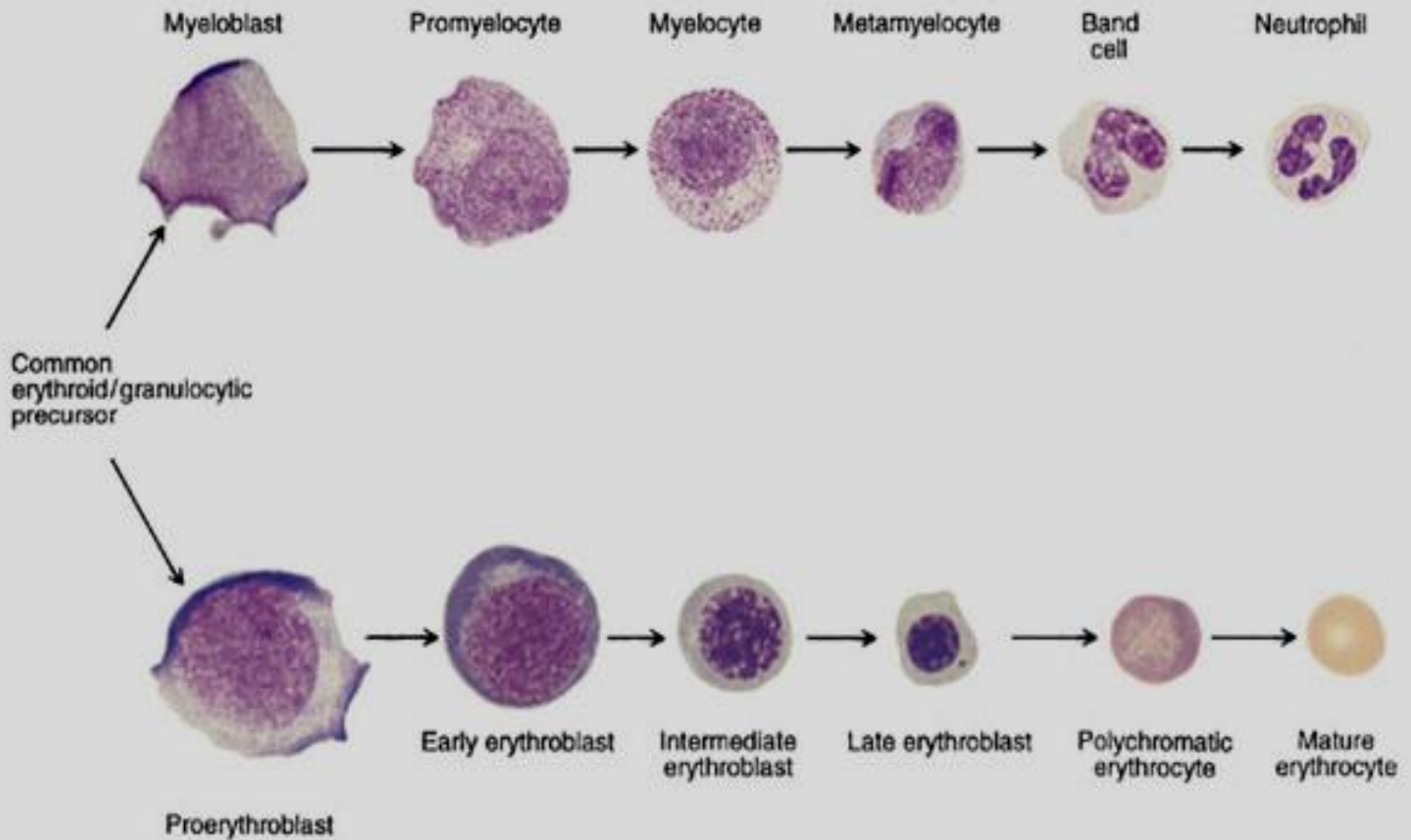

VÝVOJOVÁ STÁDIA HEMATOPOETICKÝCH BUNĚK



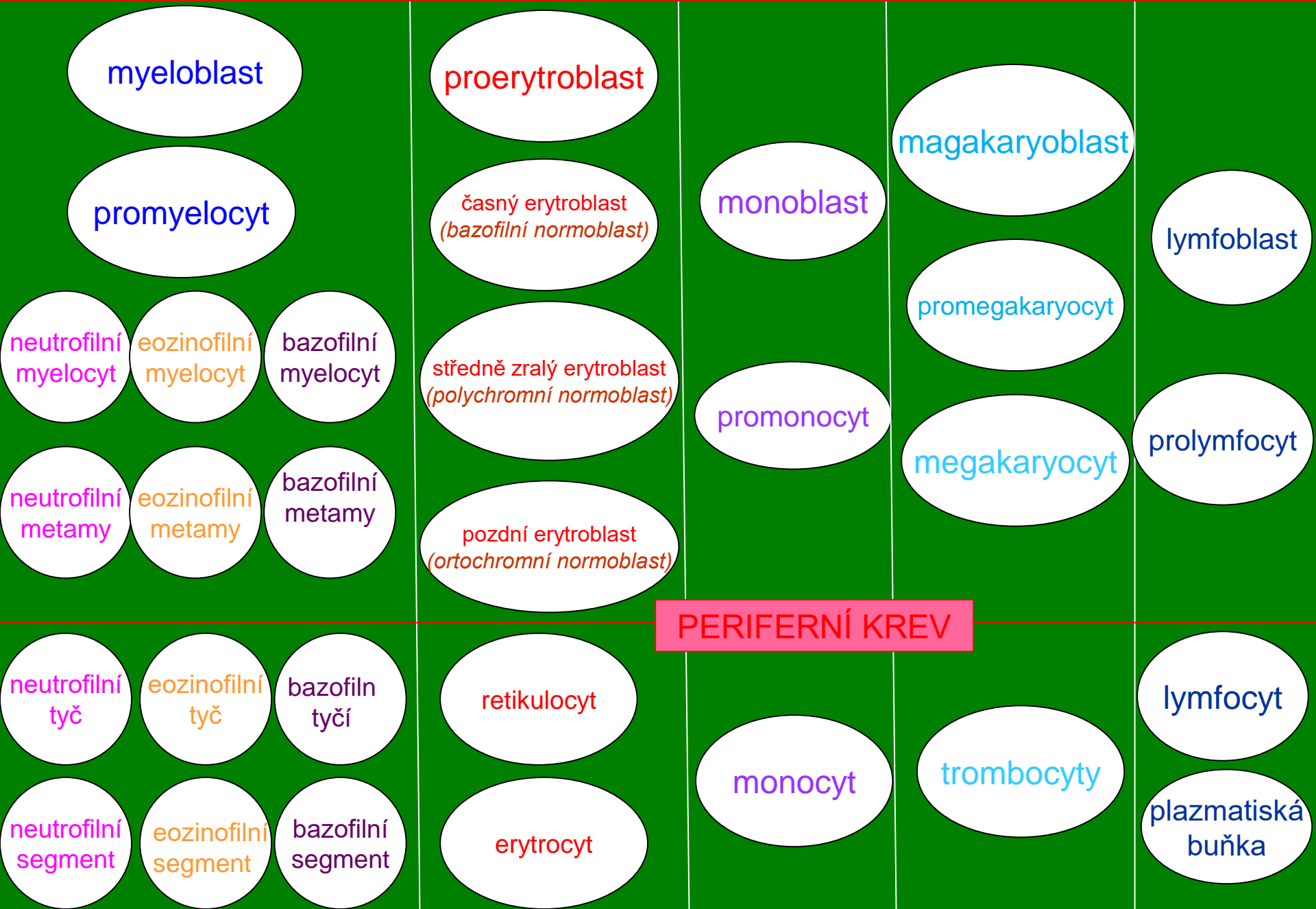

Poznámka

Granulocytární elementy (segmentované leukocyty):

- *primární granulace (nespecifická):*
 - *od promyelocytu*
 - *azurofilní*
- *sekundární granulace (specifická):*
 - *od myelocytu až po segment*
 - *neutrofily*
 - *eozinofily*
 - *bazofily*

rozdíl velikostí leukocytů

Sledování buněčných morfologických změn



A Cell size and cytoplasm color

zbarvení, obsah
cytoplazmy



B Nuclear size and color

velikost, tvar
jádra



C Nuclear chromatin structure

struktura chromatinu,
jadérka



D Composite (Left to right: Rubriblast, Proerythrocyte, Rubricyte, Metarubricyte, Diffusely basophilic erythrocyte, Erythrocyte)

komplexní hodnocení

Myeloblasty



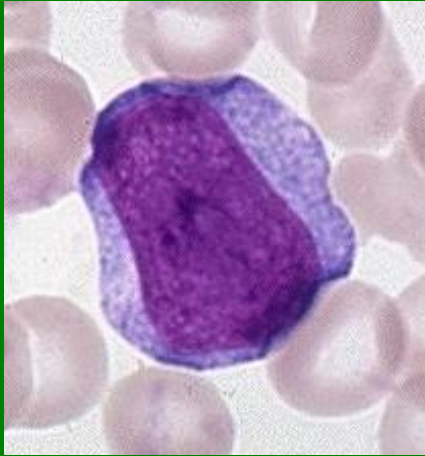

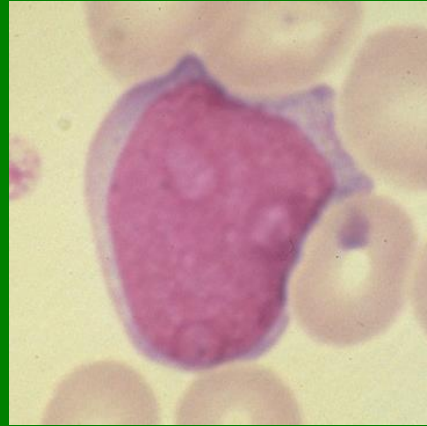

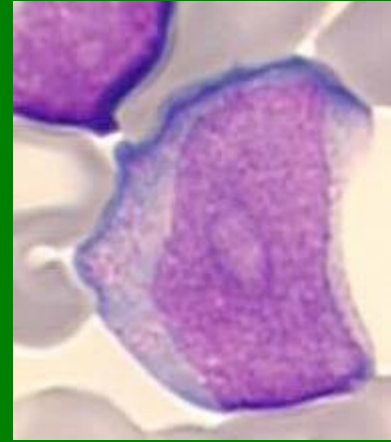

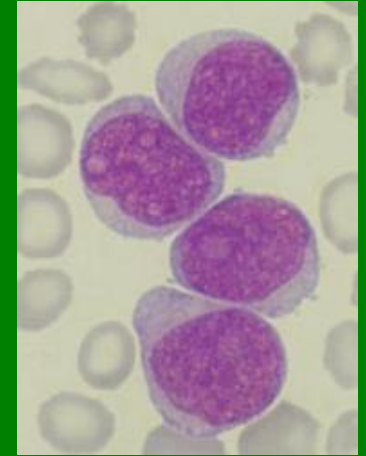

Promyelocyty



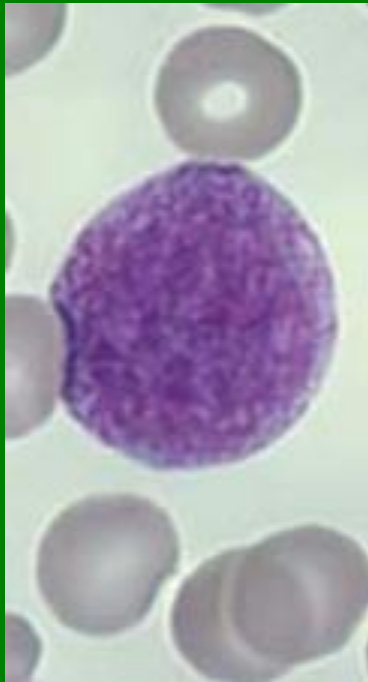

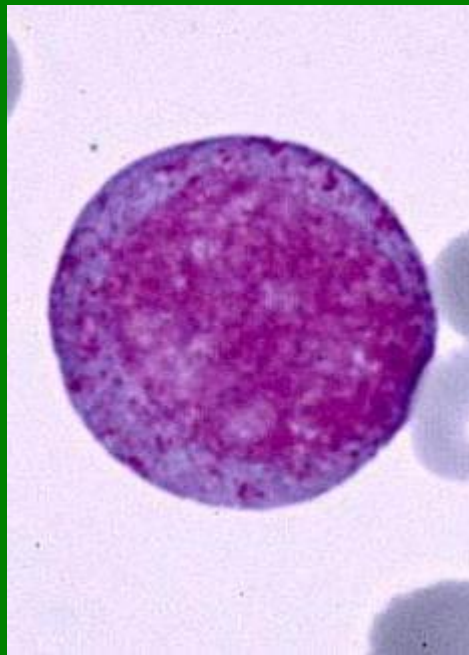

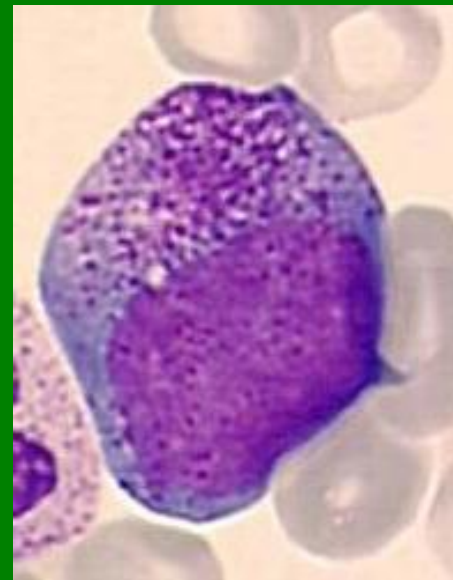

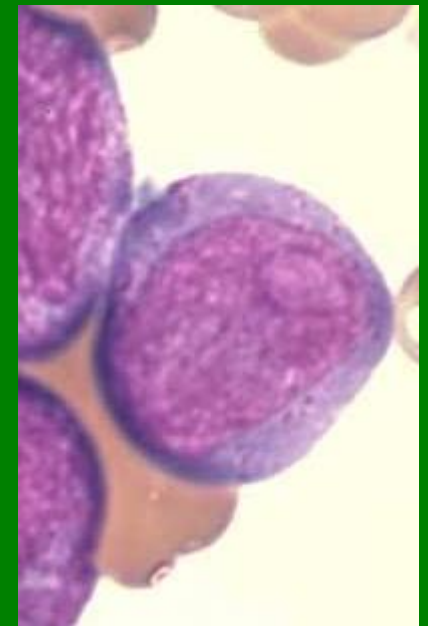

Myelocyty – Ne (nezralé - jadérko, zralé – bez jadérka)



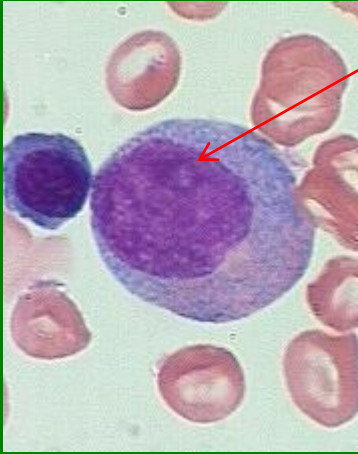

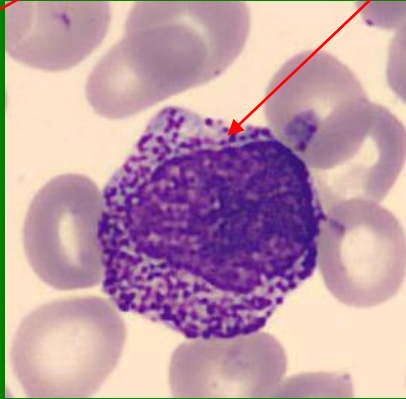

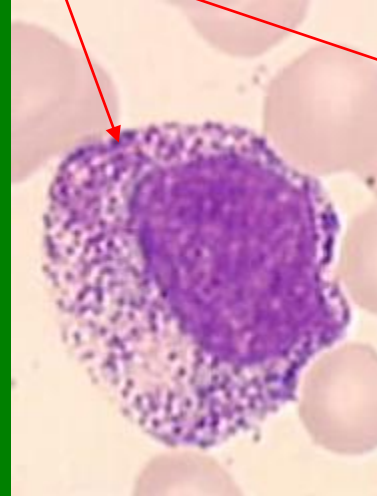

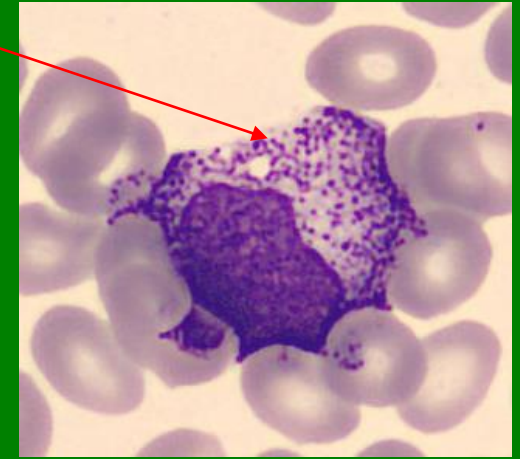

Metamyelocyty - Ne



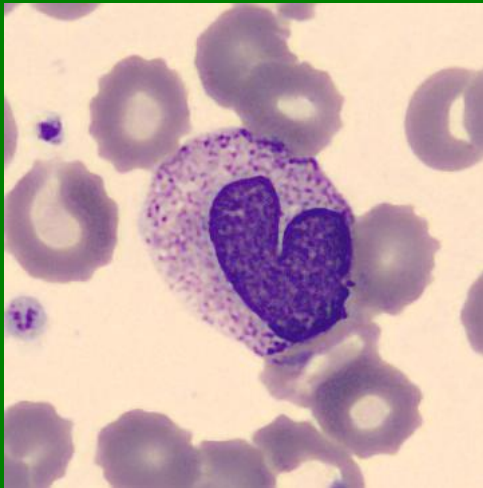

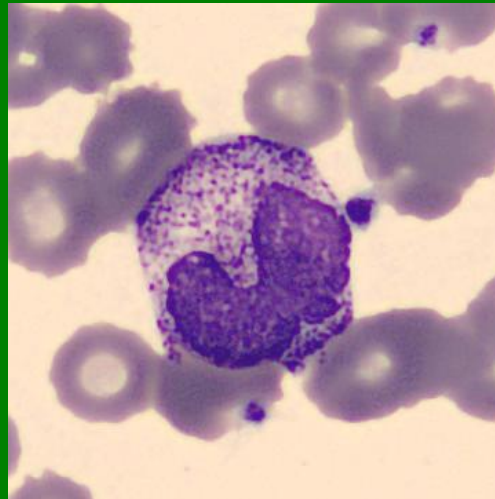

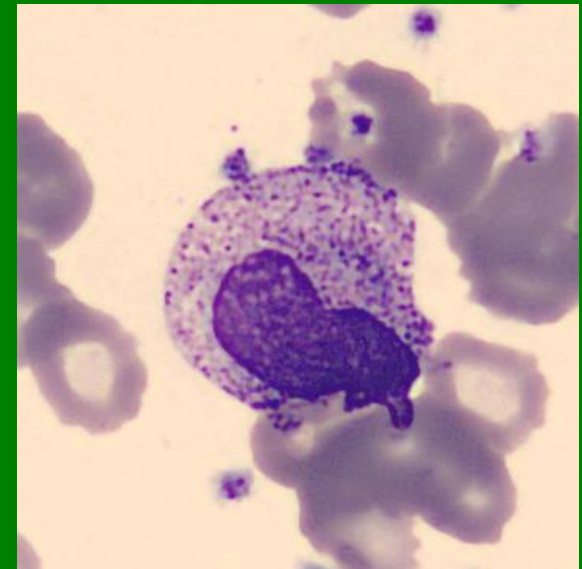

Tyč – Ne (rozdíl mezi nejširším a nejužším tvarem jádra je 1/3 až 1/2)



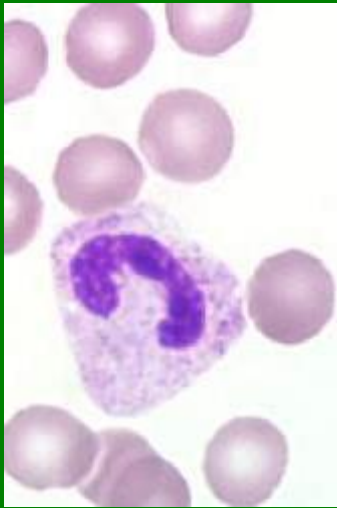

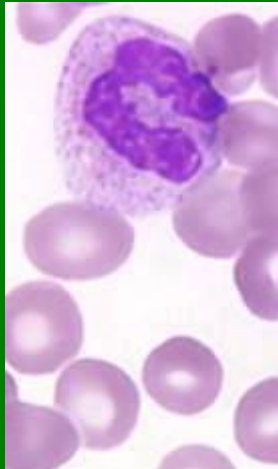

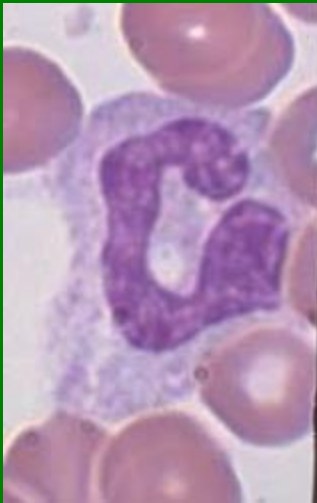

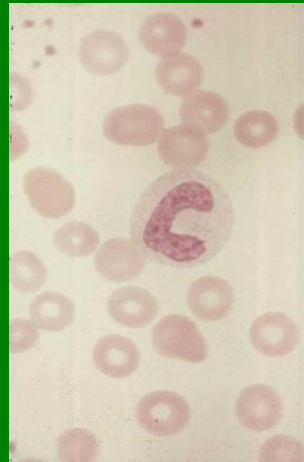

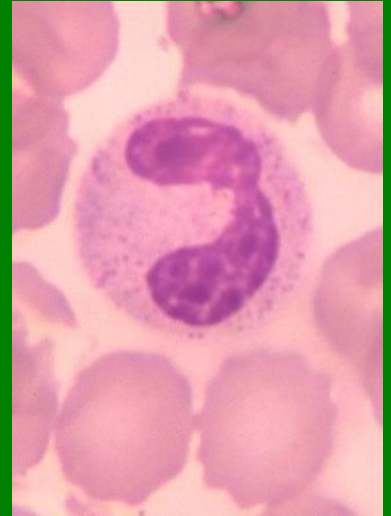

Segment - Ne



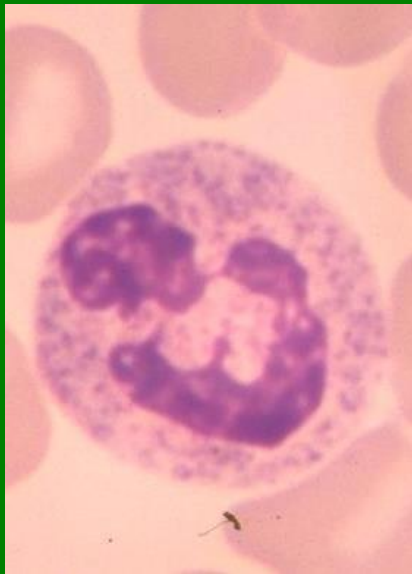

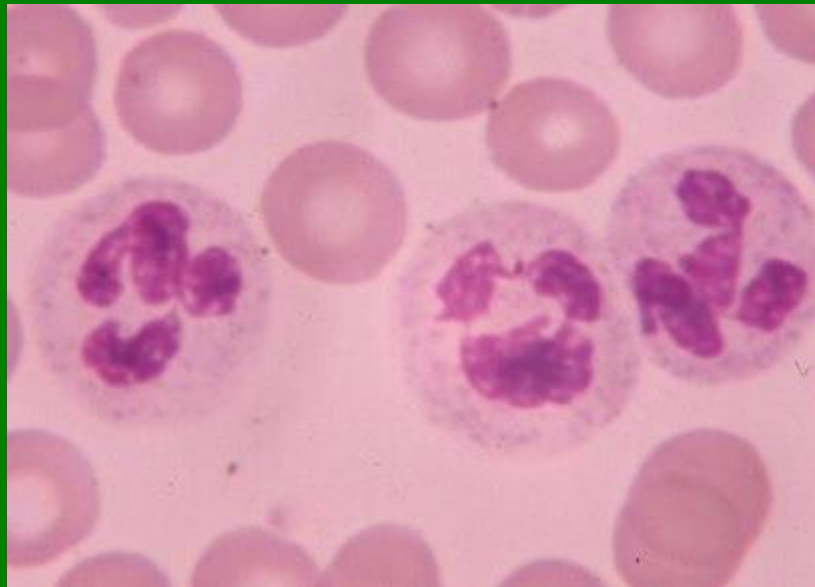

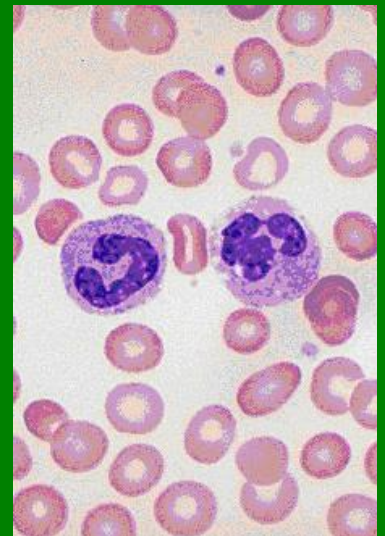

Eozinofily



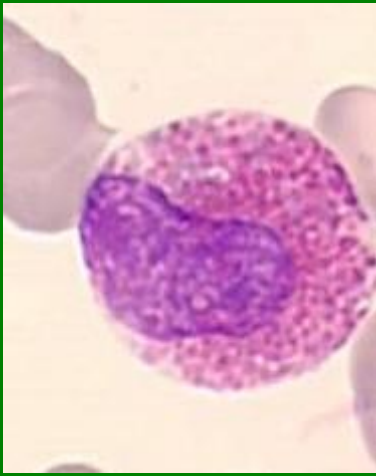

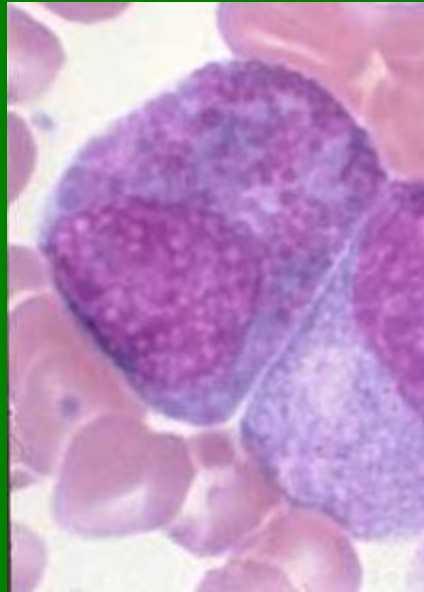

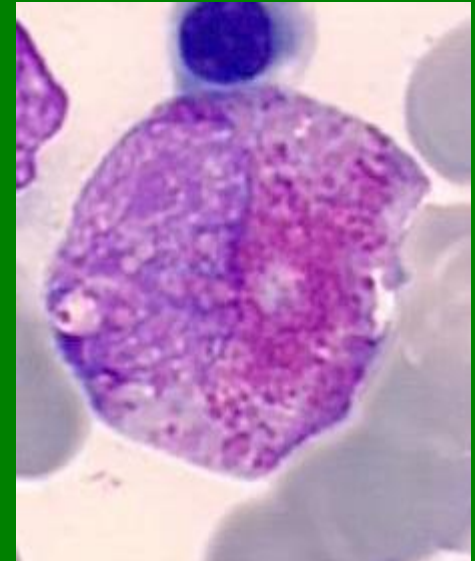

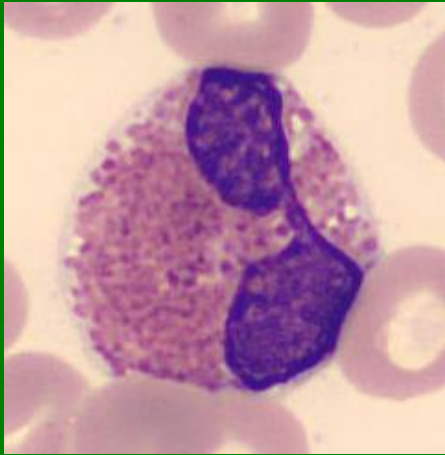

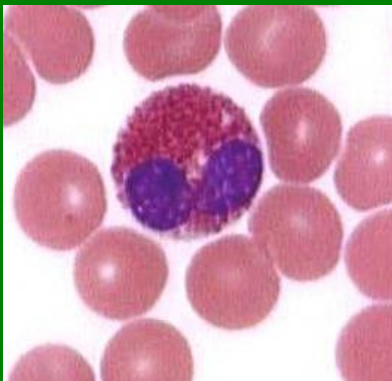

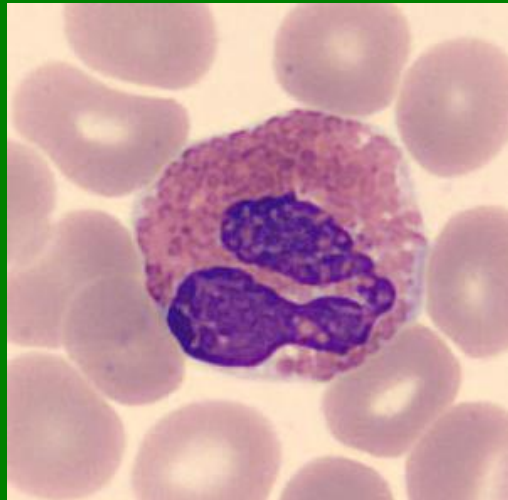

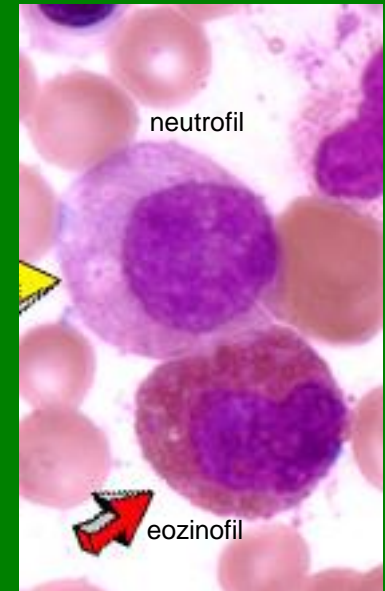

Bazofily



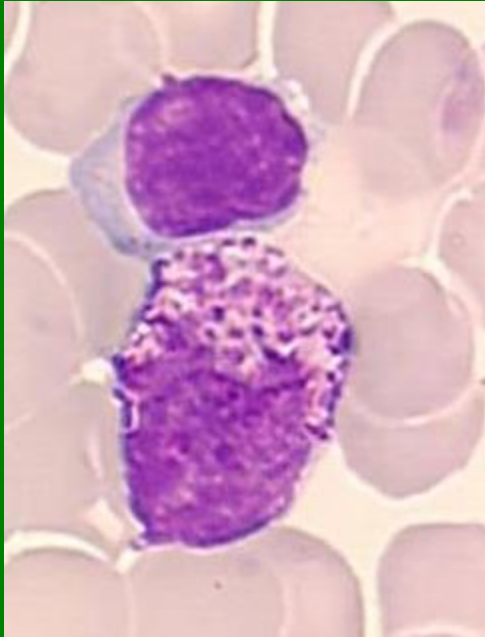

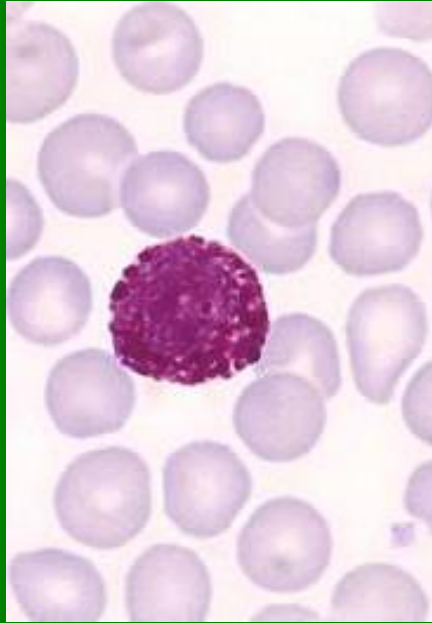

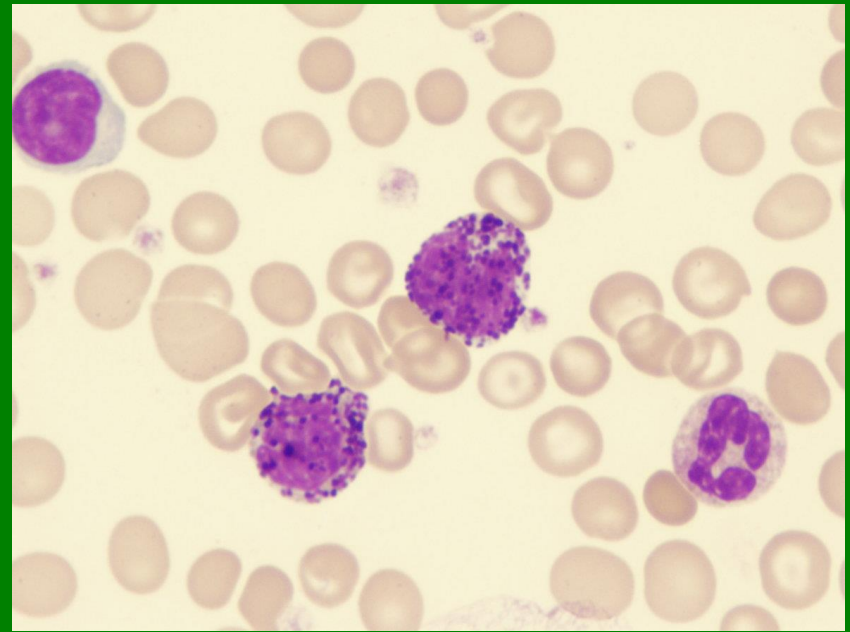

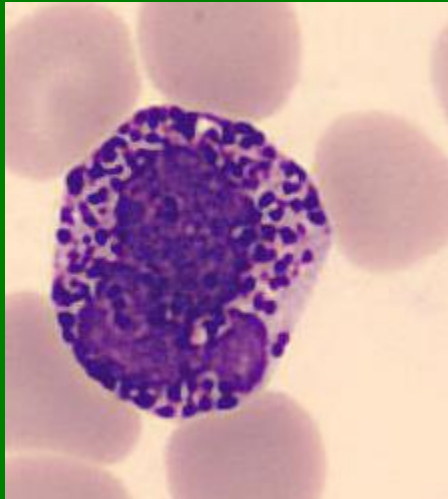

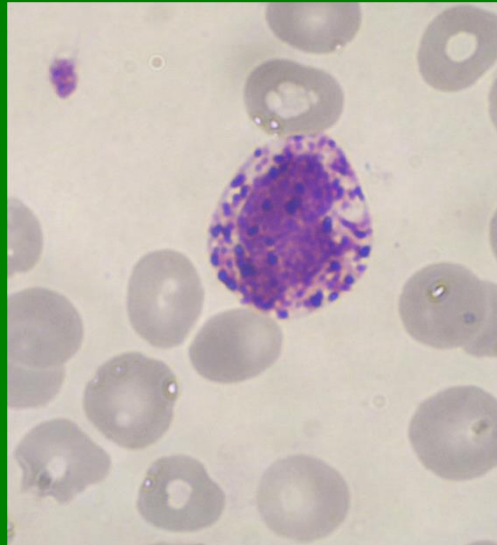

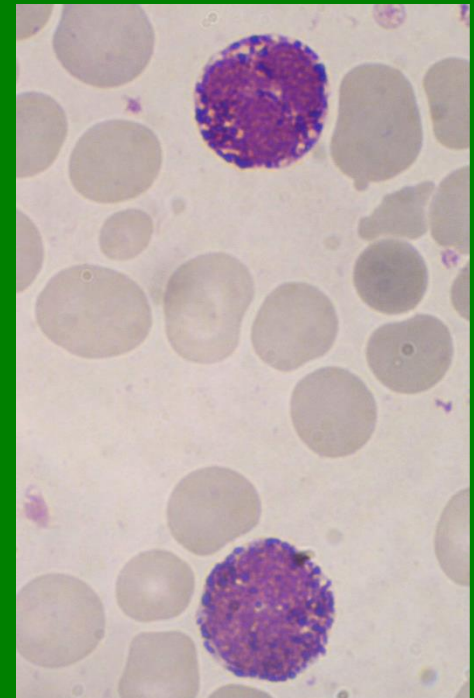

Monocyty



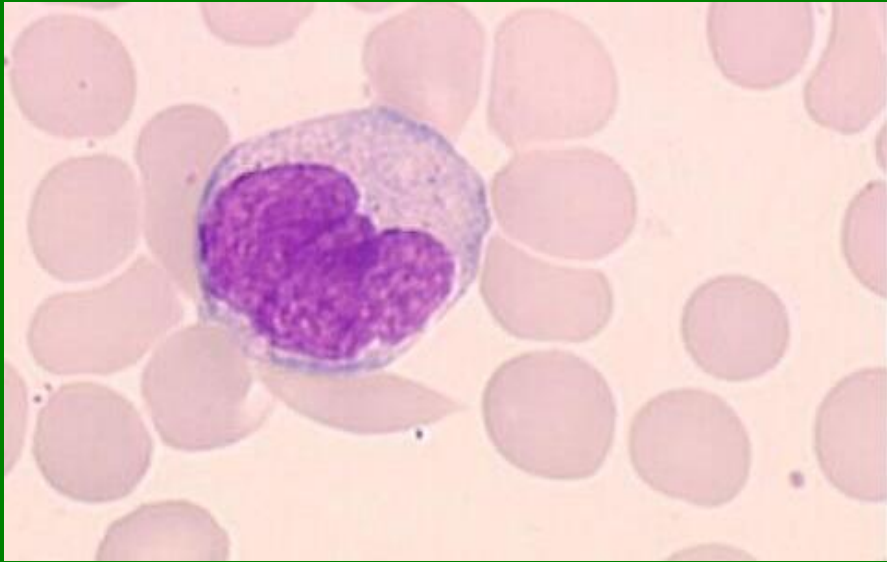

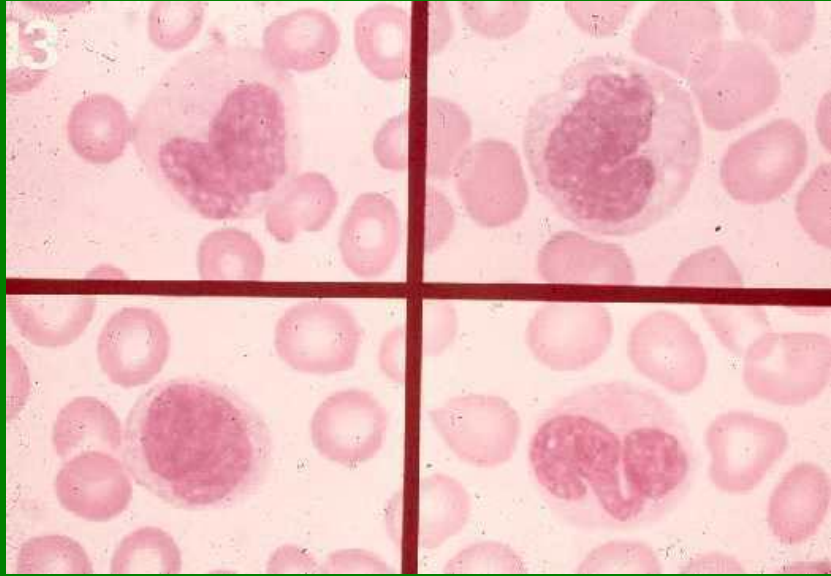

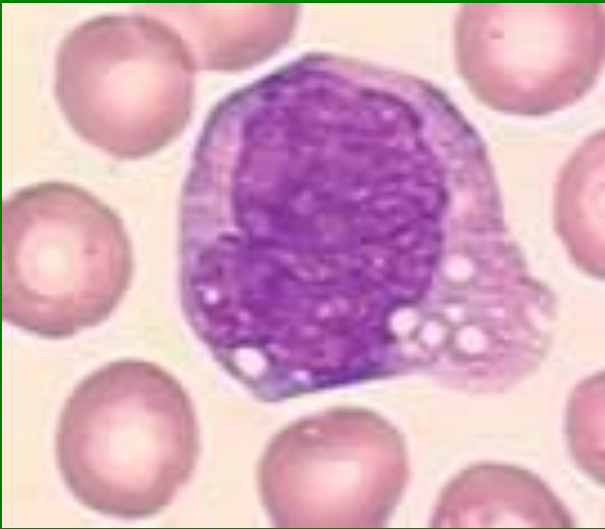

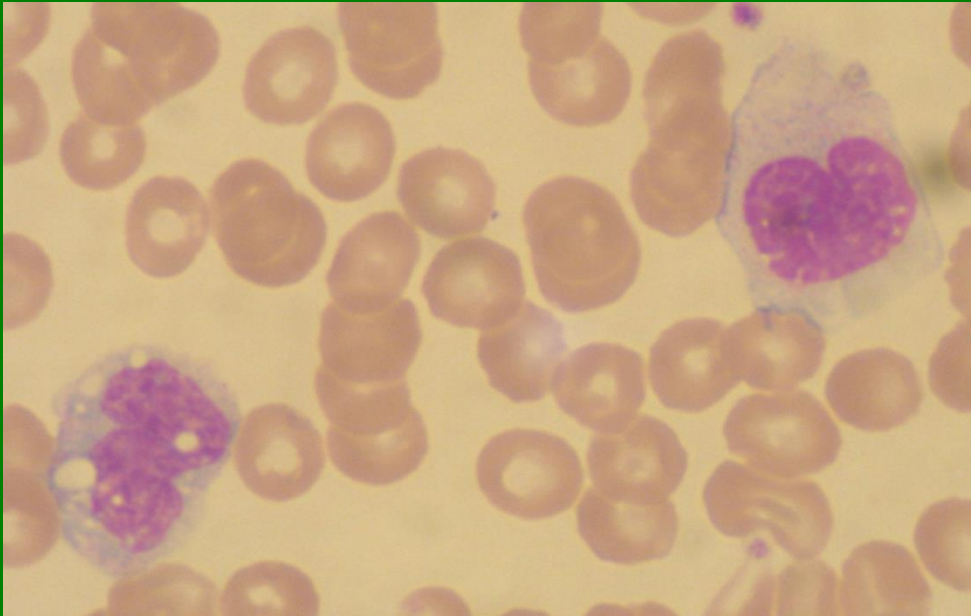

Lymfoblasty



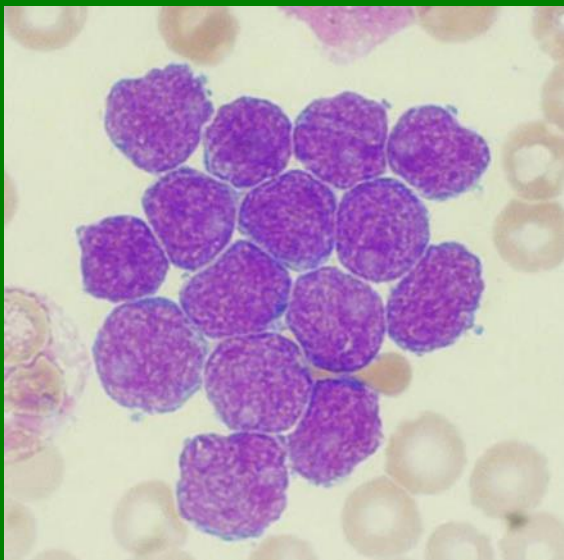

Prolymfocyt



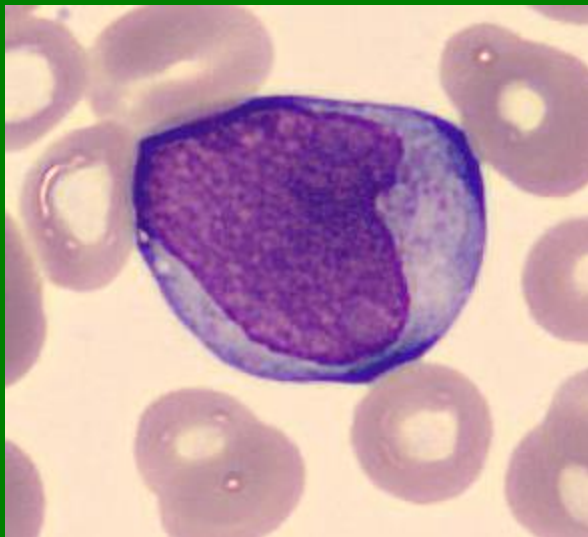

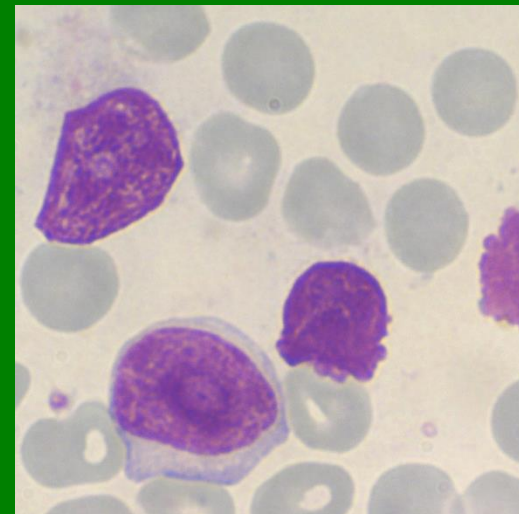

Lymfocyty



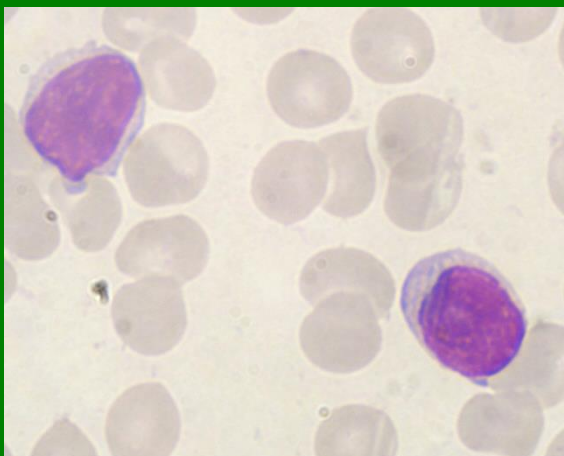

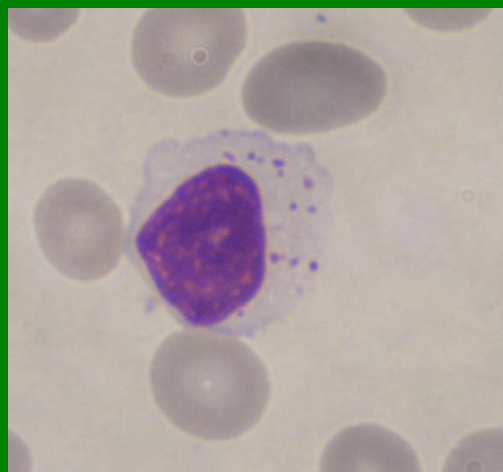

Plazmatická buňka



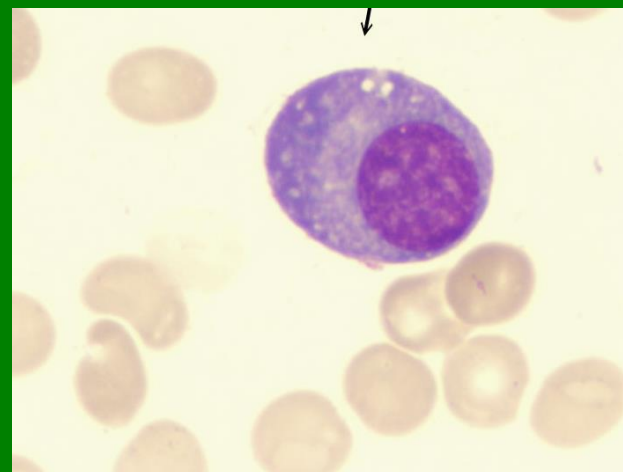

Megakaryocyty, PLT

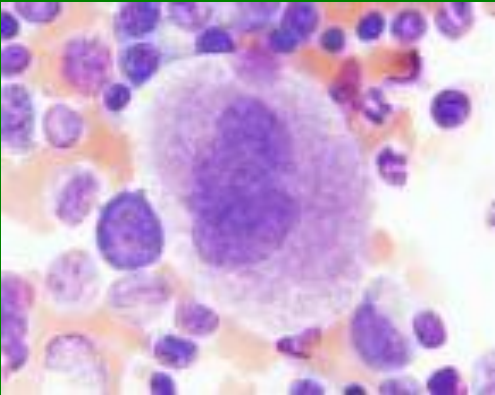

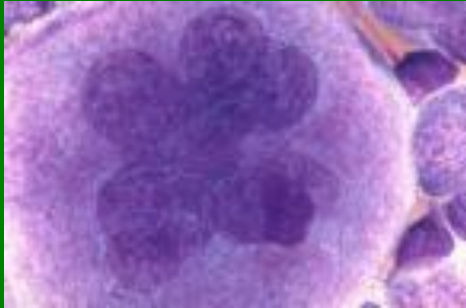

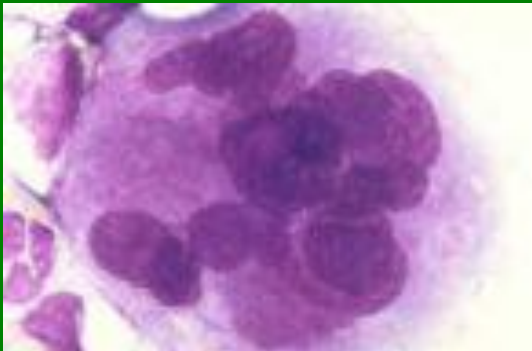

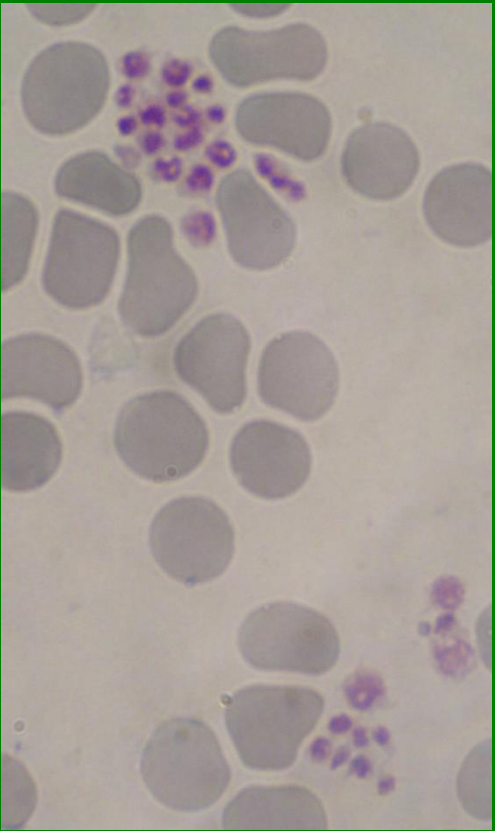

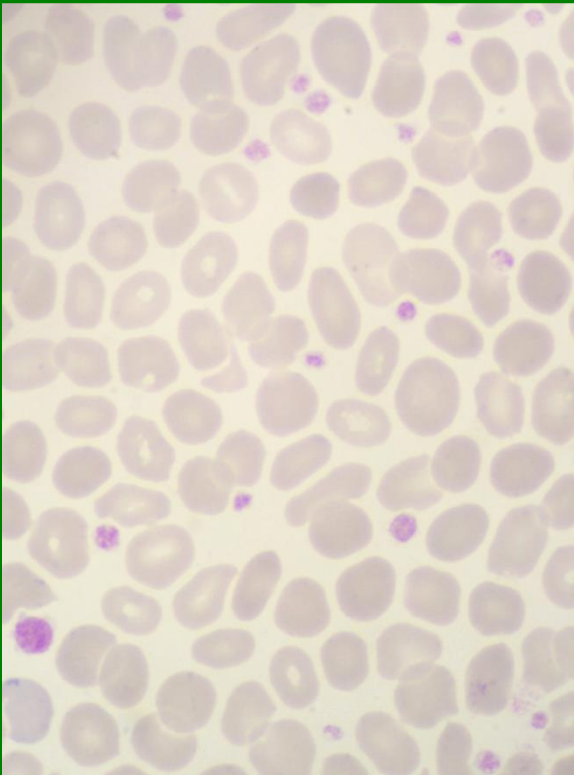

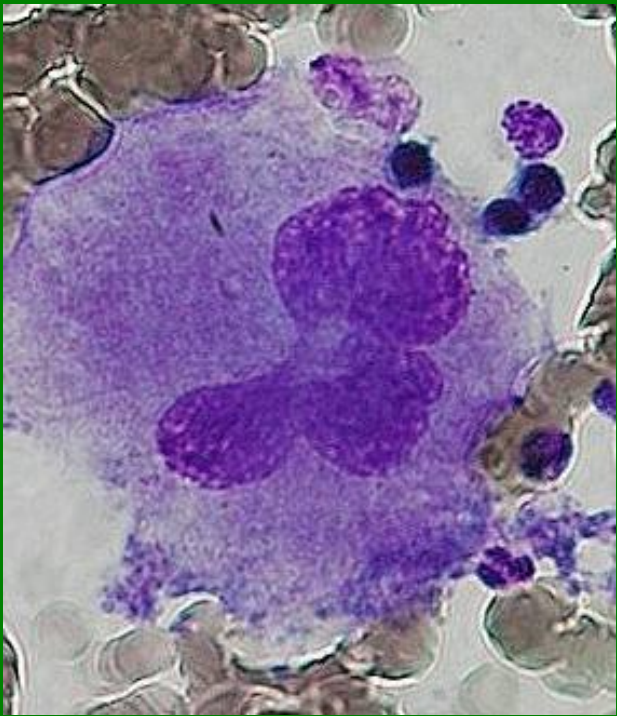

NRBC

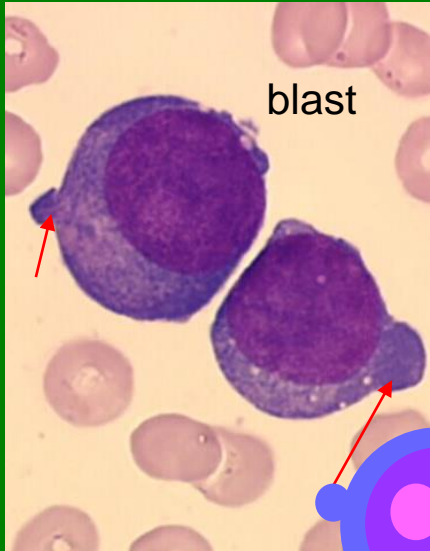

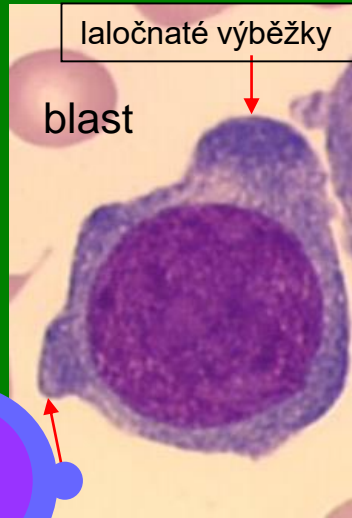

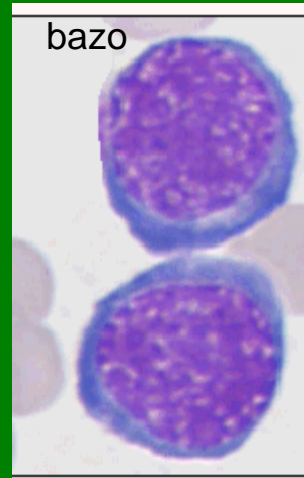

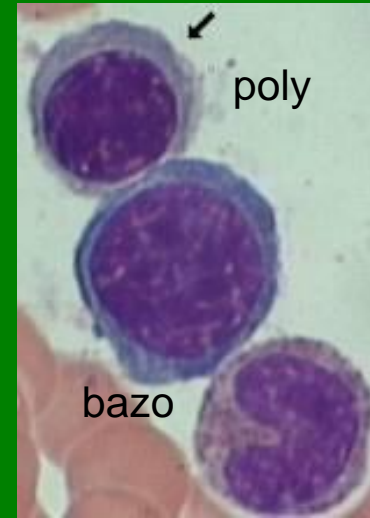

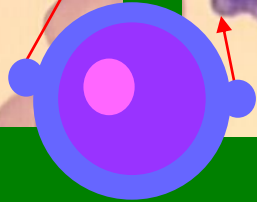

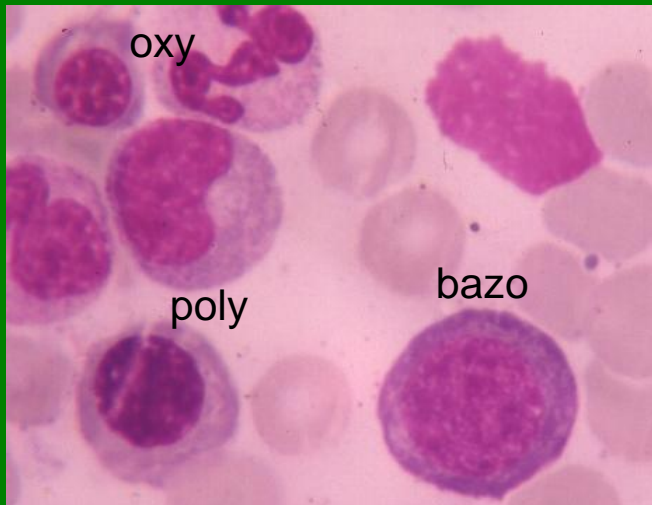

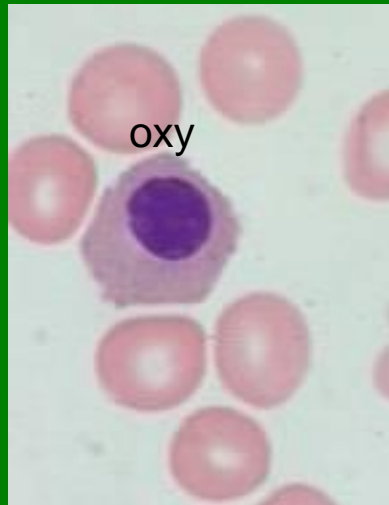

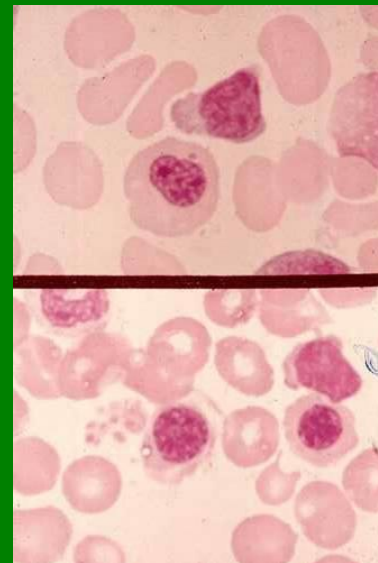

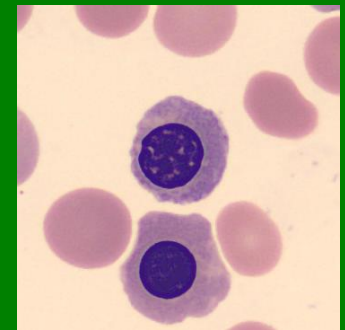

Retikulocyty

RBC/Retic?



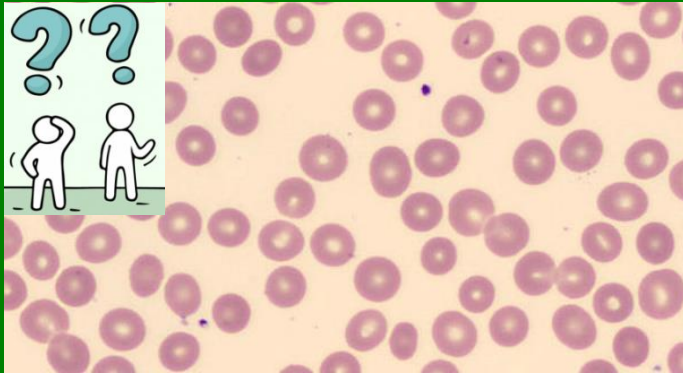

Retic



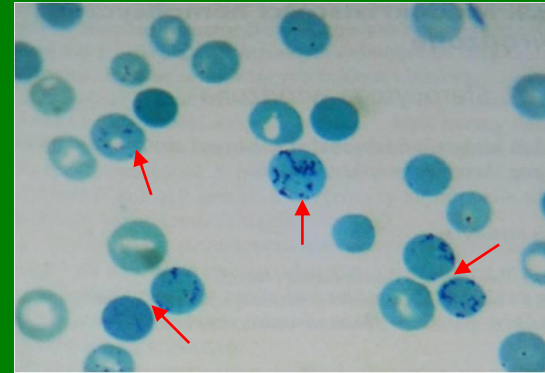

- větší než normocyty
- obsahují zbytky RNA v buněčných organelách (ribozomy, endoplazmatické retikulum)
- proto ještě může docházet k syntéze hemoglobinu
- průkaz speciálním barvením
(nelze prokázat běžným panoptickým barvením)

Kostní dřeň – buněčnost

normální



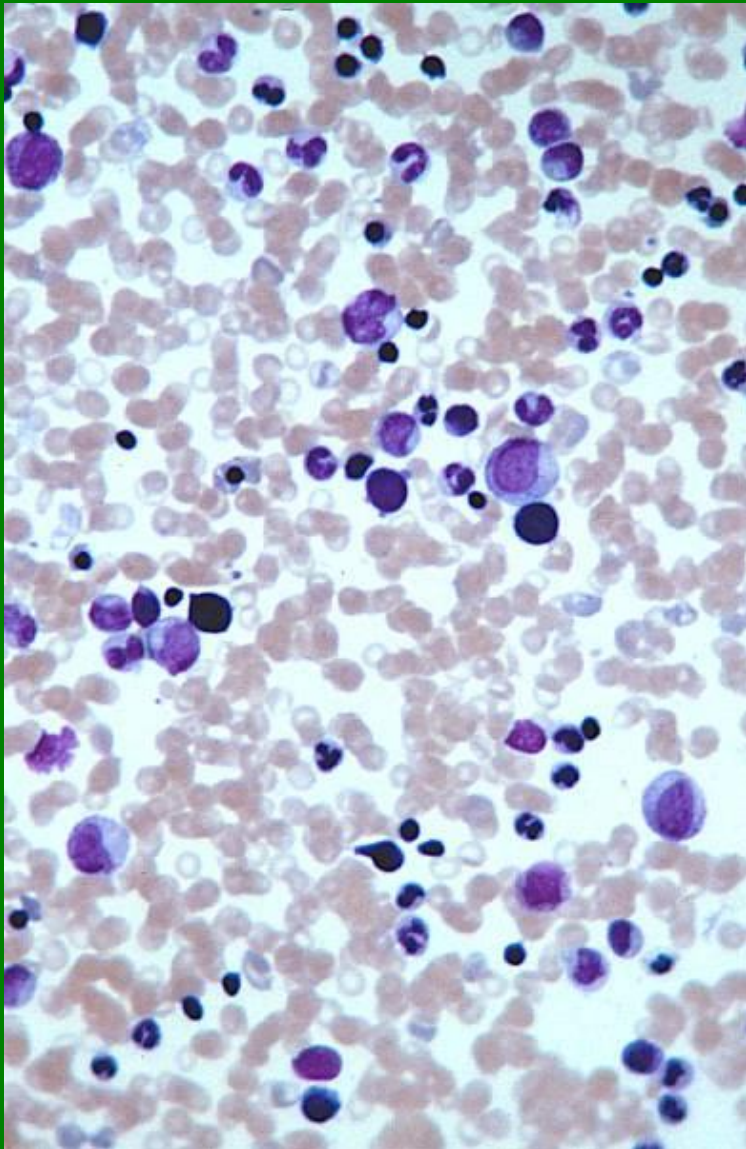

vysoká



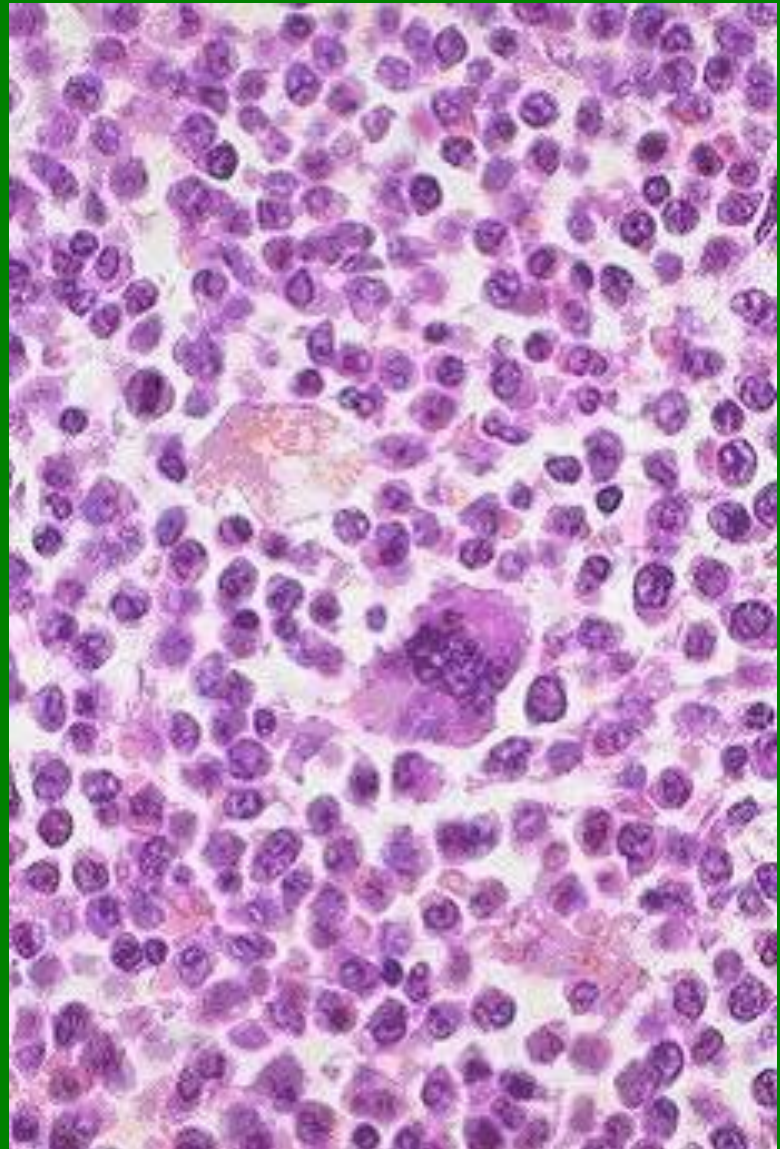

Fyziologické zastoupení buněk

□ kostní dřeň

- Proerytroblast: 0 - 2%
- Erytroblast bazofilní: 1 – 3%
- Erytroblast polychromní: 2 – 20%
- Erytroblast ortochromní: 2 – 15%
- ❖ Červená řada – celkem: 15 – 38%
- Myeloblast: 0 – 3%
- Promyelocyt: 0 – 7%
- Myelocyt neutrofilní: 5 – 20%
- Metamyelocyt neurofilní: 5 – 20%
- Tyč neutrofilní: 5 – 25%
- Segment neutrofilní: 5 – 25%
- Eozinofily celkem: 0 – 5%
- Bazofily: 0 – 1%
- ❖ Granulocytární řada celkem: 50 – 70%
- Žírná buňka: 0 – 0,2%
- Lymfocyt: 5 – 20%
- Plazmatická buňka: 0 – 3%
- Monocyt: 0 – 3%

Poměr: (Granulocyty + Monocyty) : Erytrocyty
1,5 : 1 – 5 : 1 (ženy); 1,5 : 1 – 4,2 : 1 (muži)

■ periferní krev - leukocyty

- Neutrofilní segmenty: 47 – 70%
- Neutrofilní tyče: 0 – 4%
- Lymfocyty: 20 – 45%
- Monocyty: 2 – 10%
- Eozinofily: 0 – 5%
- Bazofily: 0 – 1%