

XXVII. Examination of reflexes in man

Physiology - practices

Reflexes

- Reflex: is an involuntary response of an organism triggered by stimulation of receptors – the main functional unit of the nervous system based on negative feedback
- Reflex arch: consists of 1. receptor, 2. afferent pathway, 3. centre (brain or spinal cord), 4. efferent pathway and 5. effectors organ.
- Particular reflexes have anatomically strictly defined reflex arches, e.g. pathway and centre.
- According to the character of a reflex response to a certain stimulus, we can topically diagnose and point out the place of nervous system disablement.
- Function: correction of changes or protection against damage.



Examination of Reflexes

- When examining reflexes the following items are considered:
 - Elicitability of a reflex if we can elicit the reflex
 - Quantitative changes in the response the strength or symmetry of the response
 - Qualitative changes if the response is as expected or different
- Proprioceptor reflexes (stretch reflexes)
 - Most reflexes are elicited by fast, springy tapping of the corresponding receptor area with a percussion hammer.
 - The tapping of the hammer should be adequately strong, fast, and precise, but not painful.
 - Muscles involved in the muscle response must be sufficiently relaxed.

Facilitating manoeuver consisting of a voluntary contraction of antagonistic muscles should be used if the reflex can not be elicited even in a correct procedure, e.g. Jendrassik's manoeuvre (the patient flexes both sets of fingers into a hook-like form and tries to put them apart)

 $M \in D$

Sometimes it is necessary to distract the subject's attention by asking him to perform a simple calculation (repeated subtraction of a number).

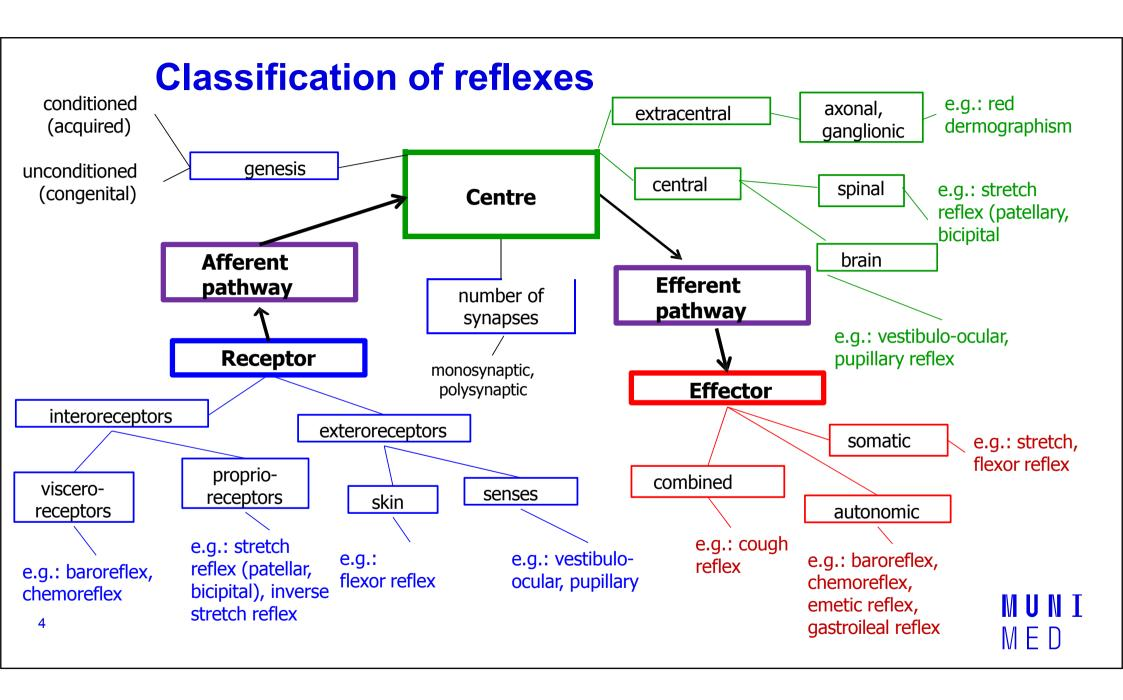

Reflexes in practicals

- Proprioceptive reflexes (myotatic, stretch):
 - jaw thrust reflex (masseter), nasopalpebral
 - biceps, styloradial, triceps
 - patellar (knee jerk), ankle jerk (Achilles' tendon reflex), medioplantar
- Exteroceptive reflexes (cutaneous and mucous):
 - corneal and conjuctival, palatal
 - epigastric, mesogastric, hypogastric
 - plantar
- Sensory reflexes:
 - pupillary reponse to light (direct or indirect), to convergence, to pain
 - twinkle reflex



Proprioreceptors in the muscle

Apart from muscle spindles and Golgi tendon organs, proprioceptors in joints registering the position of a joint also exist

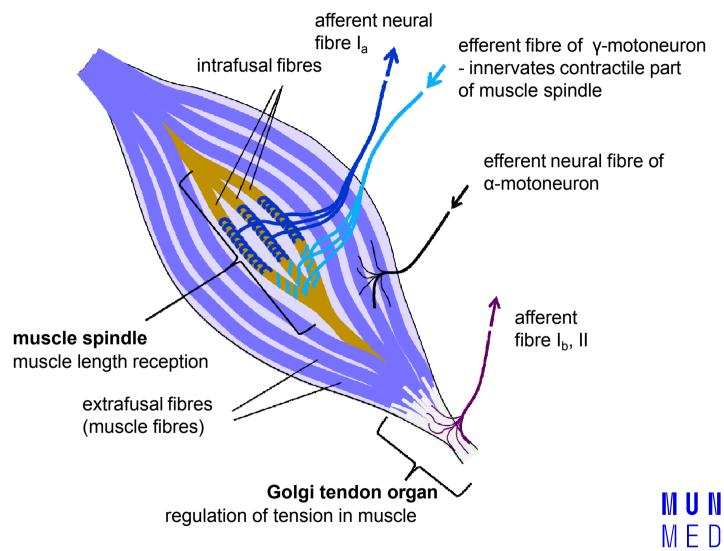

Stretch reflex - reflex arch (myotatic reflex: monosynaptic, proprioceptive)

Main function: Unwanted extension causes contraction of the muscle (containing muscle spindle). Reflex serves as a correction to unwanted prolongation of muscles - maintaining of erect posture, defying gravity (closing of the mouth)

Elicitation: By percussion of the tendon of a muscle with a reflex hammer, passive and involuntary prolongation of the muscle occurs. The muscle spindle is triggered and a reflexive muscle contraction is started.

Receptor: Muscle spindle

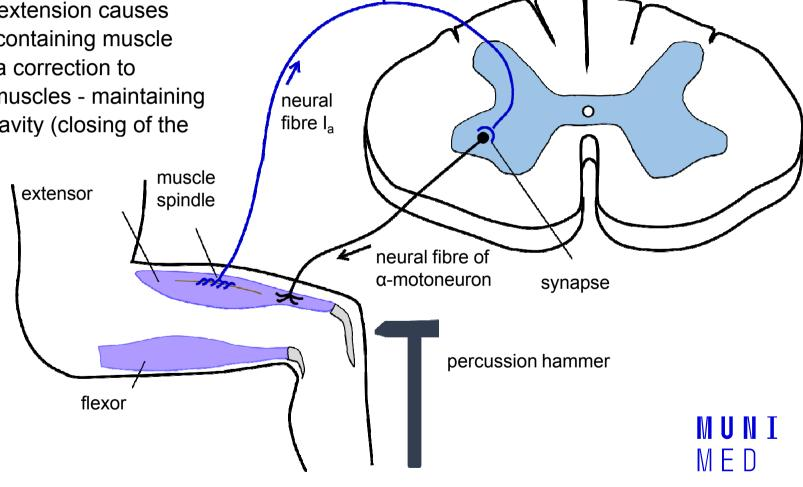

body of neuron la

spinal cord

Stretch reflex – correction of muscle spindle sensitivity

extrapyramidal The activity of γ- motoneurons pyramidal pathways spinal cord regulates muscle spindle pathways sensitivity via contraction of intrafusal fibres. Shortening of muscle spindle fibres leads to higher sensitivity to a stimulus. y-motoneuron extensor muscle spindle α-motoneuron The desired change of muscle length activates simultaneously ymotoneurons and α - motoneurons. Intrafusal and extrafusal fibres extend flexor simultaneously and the sensitivity of the muscle spindle does not change.

Golgi tendom reflex, inverse stretch reflex (bisynaptic, proprioceptive)

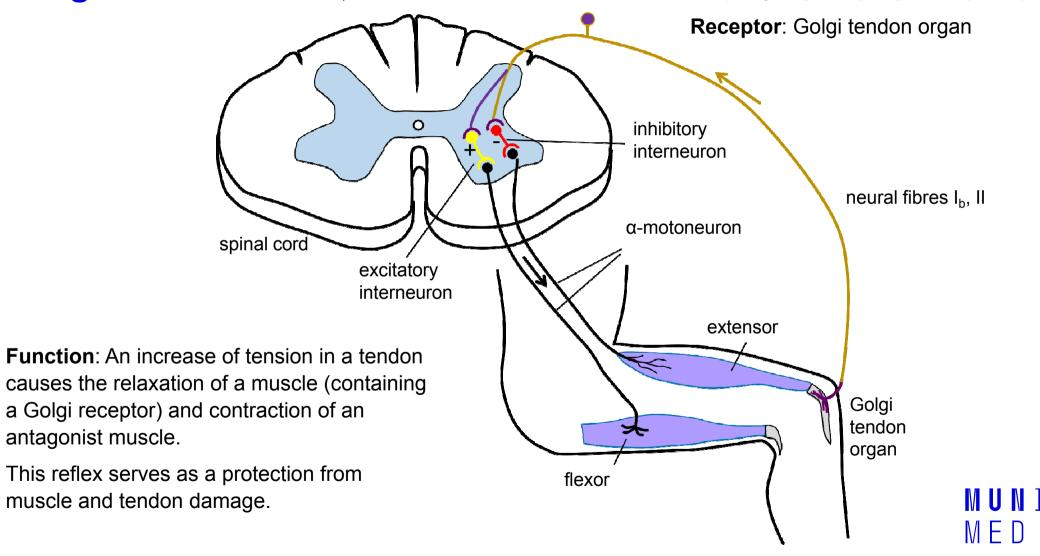

Axon reflex (extracentral)

- The impulses generated in the sensory nerve are transmitted anti-directionally (upstream) to other branches of the sensory fibre
- When irritating the skin receptors, the pulse is converted to nearby arterioles innervated by the same fibre
- Substance P from the nerve endings dilates the arteriol and increases the vascular permeability (red dermographismus)
 - In addition, histamine released from mast cells also dilates the vessels and increases their permeability

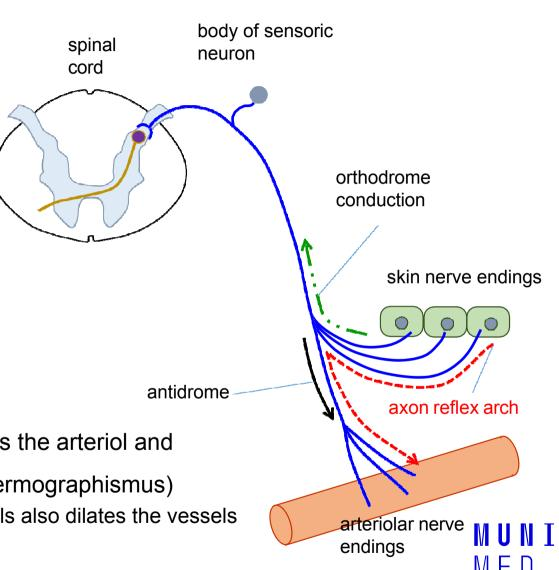

Pupillary response

- Constriction of pupils in reaction to light
 - symmetrical constriction of both pupils
 - miosis constriction of pupils, parasympathetic activity
 - mydriasis dilatation of pupils, sympathetic activity
 - centre of reflex: brainstem (diencephalon)

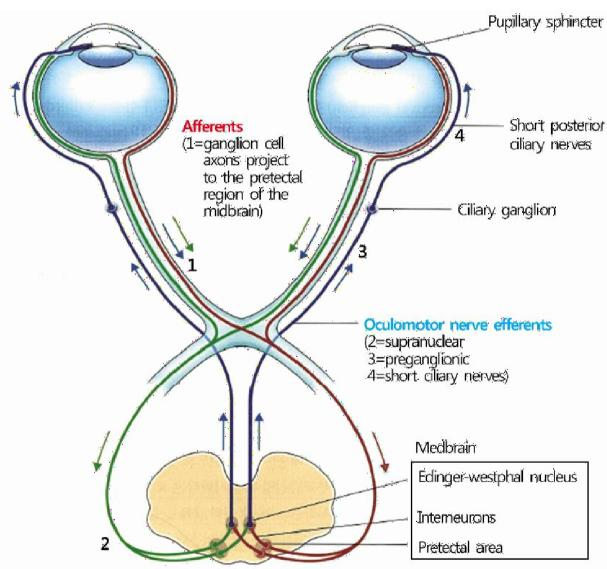



XXVIII. Recording of Achilles' tendon reflex

Physiology - practices

Recording of Achilles' tendon reflex

Aim:

- To learn how to register electrical and mechanical responses of Achilles' tendon reflex.
- After measuring particular values get an idea about the time sequence of electrophysiological processes of reflex response, which start with stimulation of appropriate receptors and ends up in muscle relaxation.
- Achilles' tendon reflex monosynaptic, proprioceptive, somatic, stretch, unconditioned, spinal, monosegmental



- Achilles tendon reflex (or ankle jerk) as a proprioceptive reflex is elicited by tapping the tendon of the soleus muscle with a reflex hammer. The rapid stretch of muscle activates the muscle spindles and evokes an increased discharge of action potentials from the spindles.
- The volley of action potentials in the primary sensors la fibres monosynaptically excites the alpha motoneurons (mainly in the S1 segment) which in turn activate the soleus muscle, where the reflex begins.
- Contraction of muscle is preceded by membrane depolarisation of activated muscle fibres which generate the so called *compound muscle action* potential (CMAP). This potential may be recorded using surface electrodes (electromyographically). Two parameters of electromyogram (EMG) are of interest: the duration of the signal and the interval of its delay, the latency period.

Methods

- The mechanical response of the muscle, contraction and relaxation, may be recorded with a joint goniometer fixed on the calf and the foot. The muscle contraction changes the angle formed by the attached boxes, thereby the deflexion of the fibres and eventually the amount of light converted to an electric signal. The first derivative of the signal yields the velocity of contraction and relaxation.
- Electrodes are placed on the calf and an electromyographic curve is obtained.
- The measurement of Achilles tendon reflex was formerly used to assess indirectly the thyroid function. Prolongation of the mechanical response (specifically the time when the velocity of muscle relaxation reaches its maximal value) is symptomatic of thyroid hypofunction, whereas it is shortened in hyperthyroidism

Position of goniometer and electrodes

on the right leg

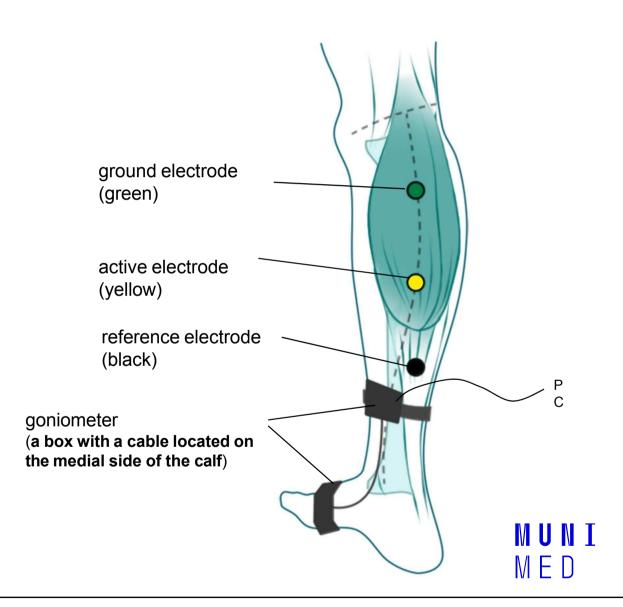

Polygraphic record of the Achilles tendon reflex

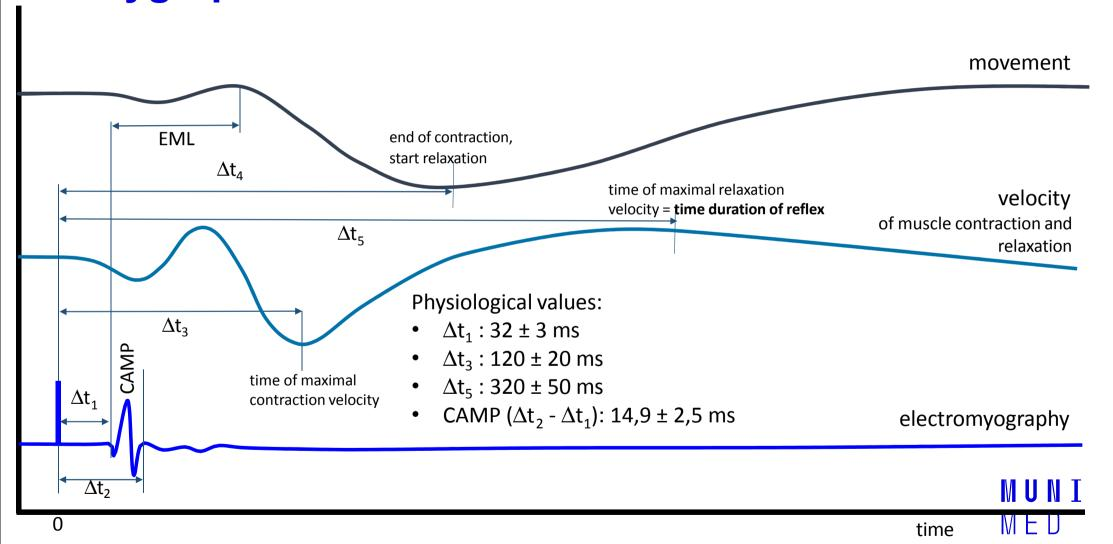

Example of how to process the protocol:

Write results from 5 records in the table

record	1	2	3	4	5	mean	phys. values (ms)
Δt_1							32 ± 3
Δt_2							
Δt_3							120 ± 20
Δt_4							
Δt_5							320 ± 50
CAMP							14,9 ± 2,5

In conclusion:

- Compare acquired values to physiological values
- High ∆t5 values may point to reduced thyroid function and vice versa



Interesting links

- Stretch reflexes
 - https://www.youtube.com/watch?v=0sqClzuotWo
- Babinski and plantar reflex:
 - https://www.youtube.com/watch?v=HnX4bH1WRHQ
 - https://www.youtube.com/watch?v=iV_a2WSbdM8
- Reflexes used in brain dead examination:
 - https://www.youtube.com/watch?v=Nty6bICZlyA
- From 8:40 min
 - https://www.youtube.com/watch?v=qiZBGFWvv4E&t=524s
- Vestibuloocular reflex
 - https://www.youtube.com/watch?v=j_R0LcPnZ_w
- Pupillary reflex
 - https://www.youtube.com/watch?v=aM0ipmW3ikc

