The female reproductive system

Aleš Hampl

November 2022



Functions of the female reproductive system

- 1. Oogenesis
- 2. Copulation receives sperm from male
- 3. Hormone production
- 4. Provides sites for egg fertilization, implantation, and development
- 5. Acts as birth canal

Female genital organs - Gross anatomy 1

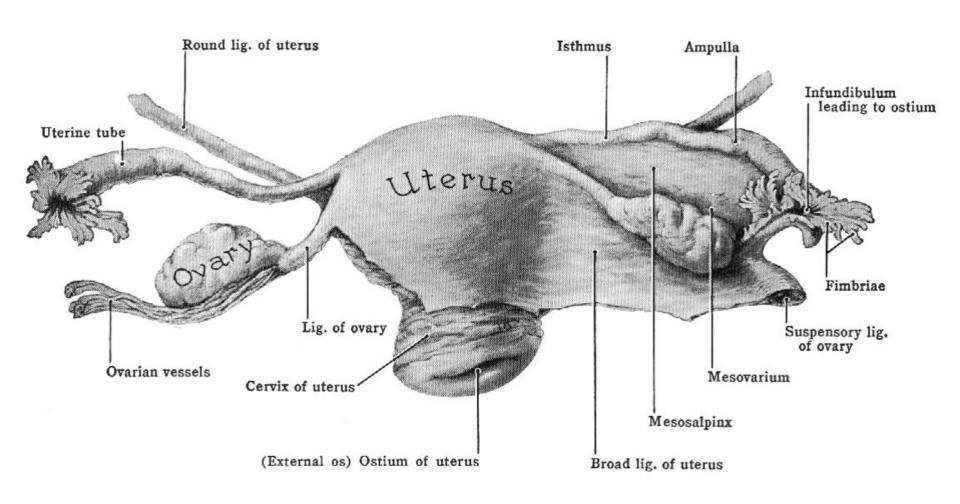

Female genital organs - Gross anatomy 2

Ovary

Uterine tube (fallopian)

Fundus of **uterus**

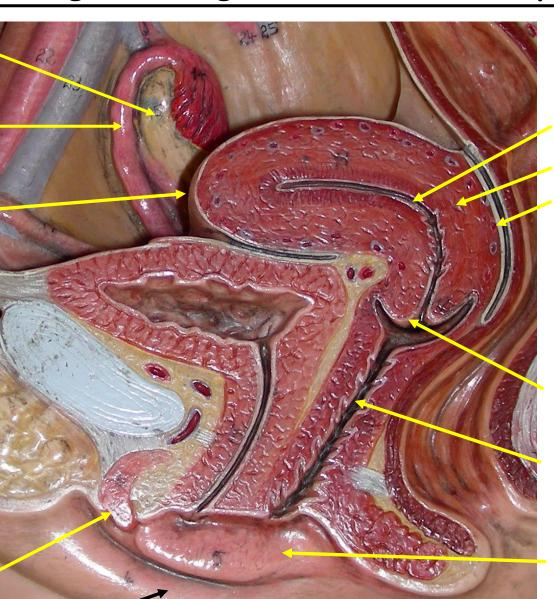

Endometrium Myometrium Epimetrium

Cervix of uterus

Vagina

Labia minora

Clitoris

Labia majora

Length - 3 cm Width - 1.5 cm Thickness - 1 cm

Ovary - Overall structure

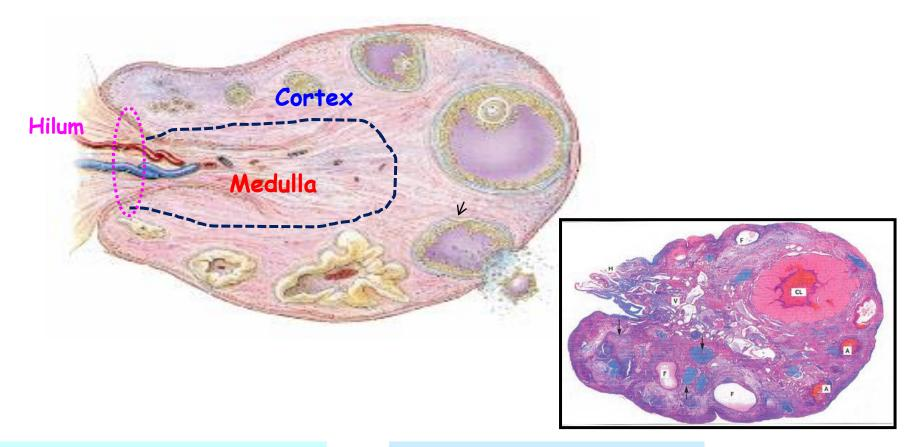

Cortex

- Follicles
- · Highly vascularized stroma

Medulla

- Vessels
- Loose connective tissue

4 5 1 2 Cortex

Surface epithelium (germinal) cuboidal cells Tunica albuginea dense connective t.

Ovary - Surface

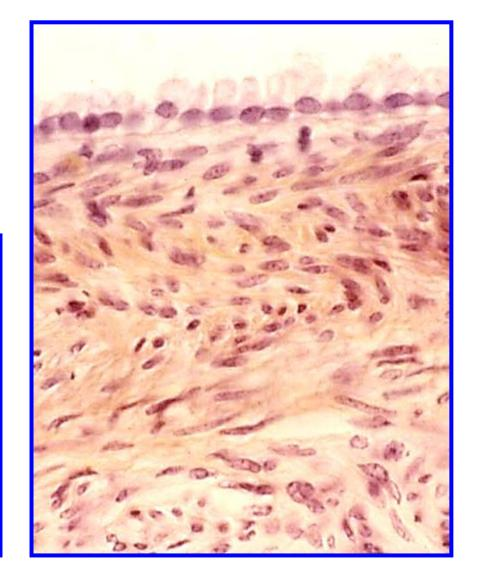

Oogenesis - Key periods

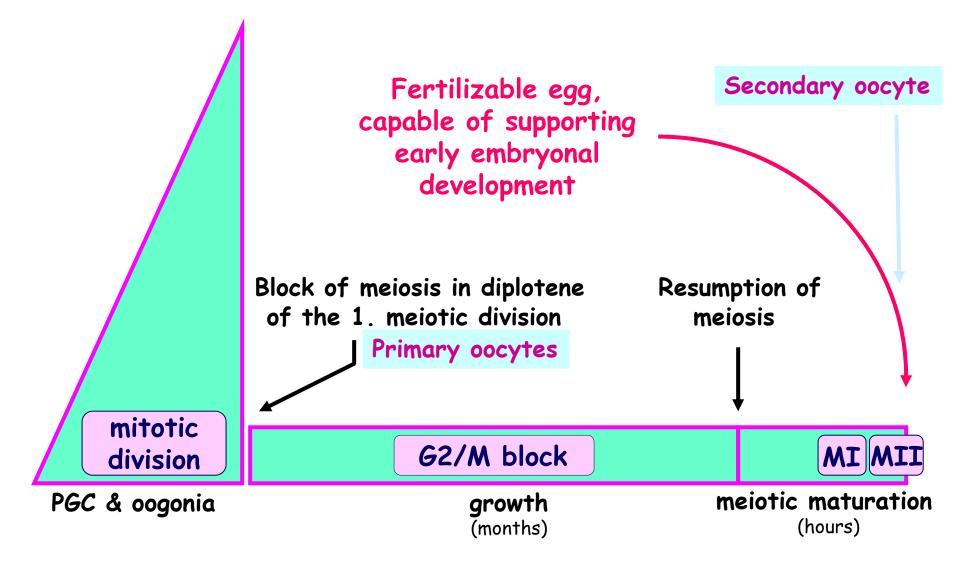

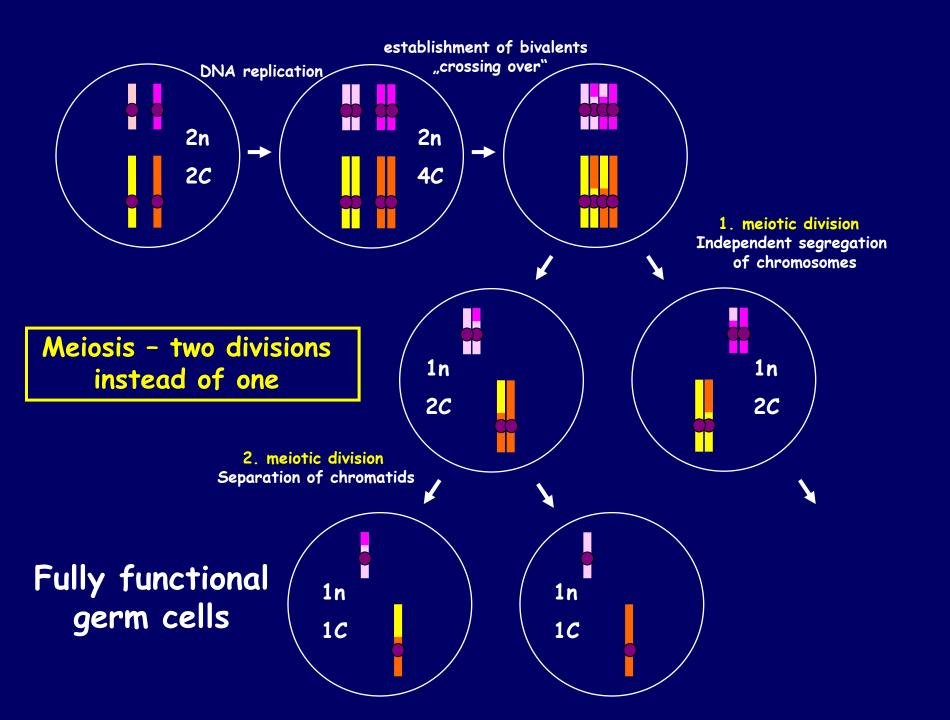

Oogenesis - Lifetime summary

At the end of 6 month of fetal development ~ 6 - 7 millions of primary oocytes



Atresia

At the time of birth ~ 500 thousands of primary oocytes



Atresia
Ovulation (~ 500 oocytes)

At the time of menopause max. 100 - 1000 remaining oocytes

Oogenesis - Polar body production

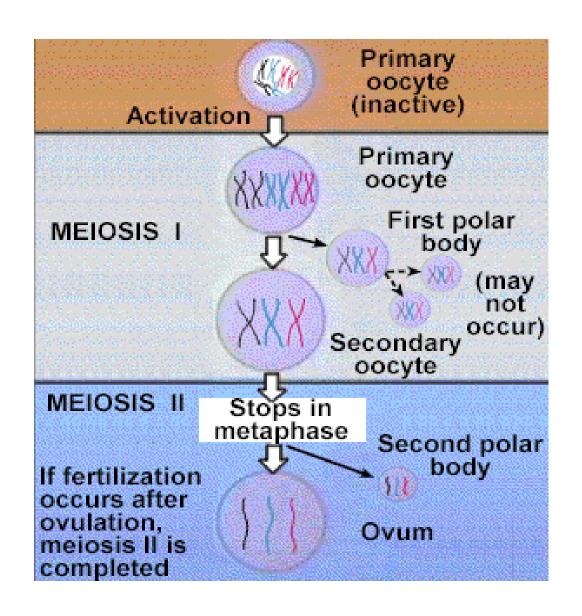

Ooogenesis - stages of the oocyte development

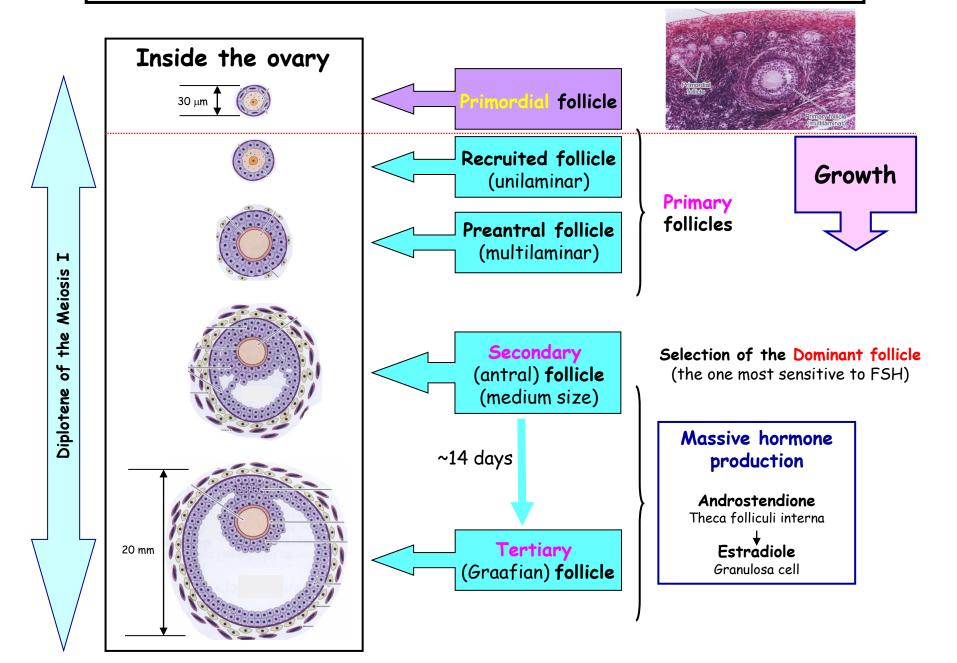

Oogenesis - Overall picture inside the ovary

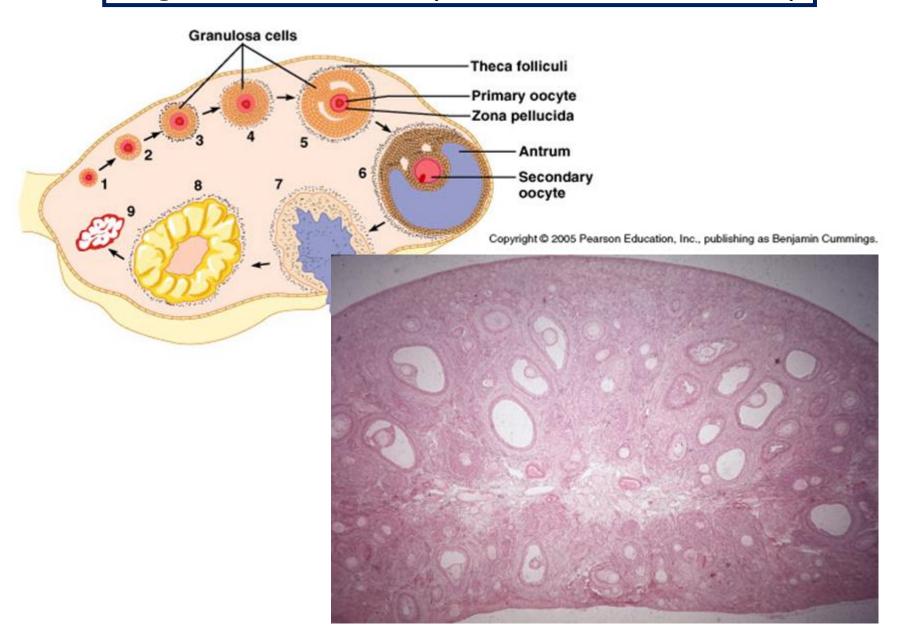

Oogenesis - Primordial follicles

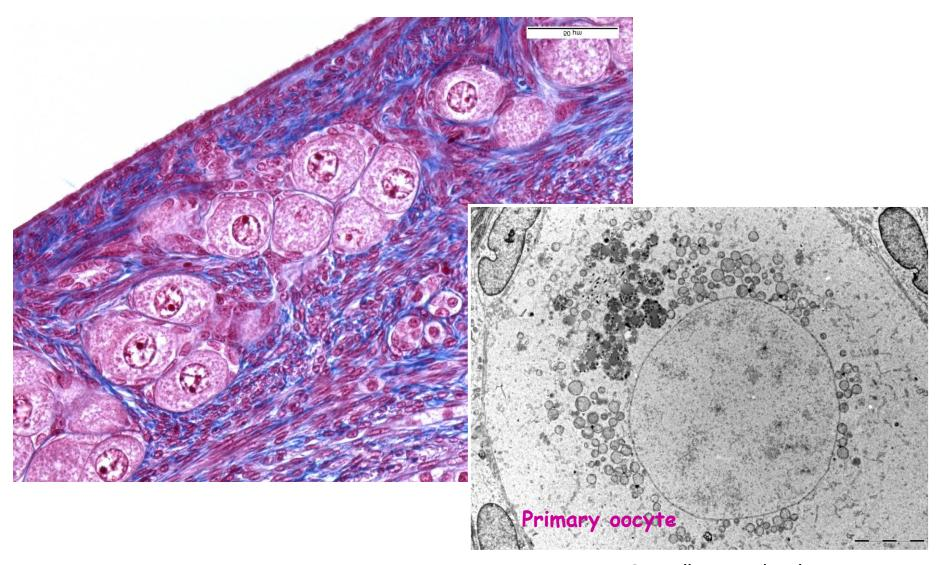

- · Organelles around nucleus
- · Abundant mitochondria
- · Abundant RER

Oogenesis - Primary follicles

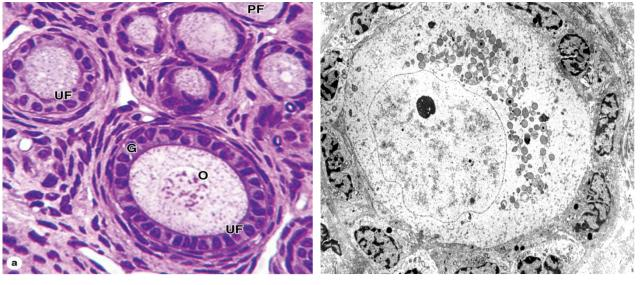

Unilaminar

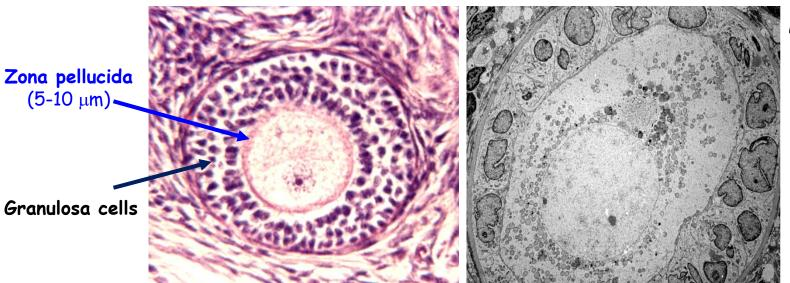

Multilaminar

Oogenesis - Secondary (antral) follicles

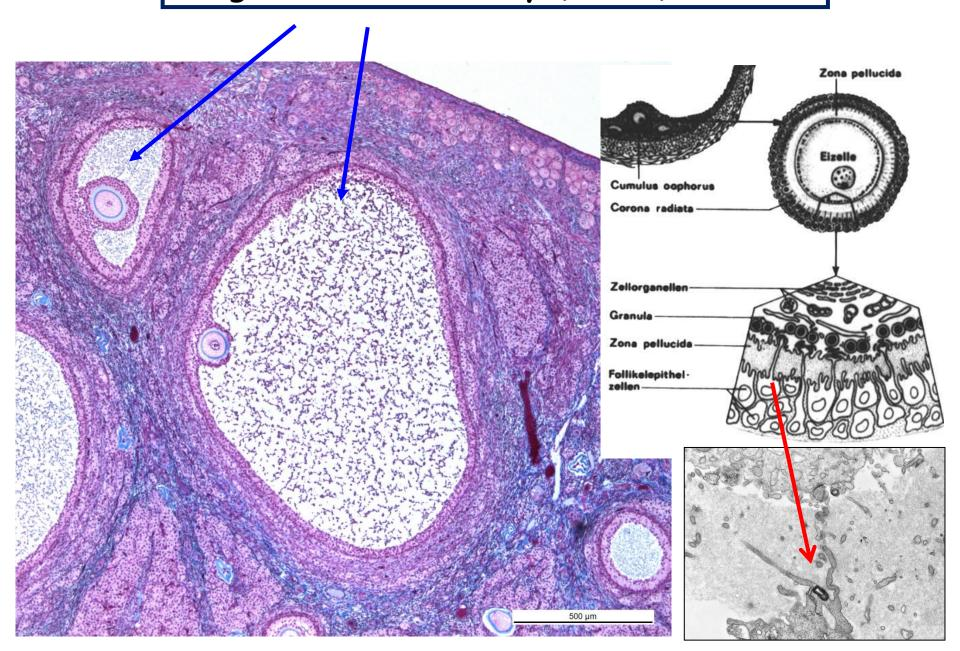

Oogenesis - Tertiary (Graafian, preovulatory) follicle

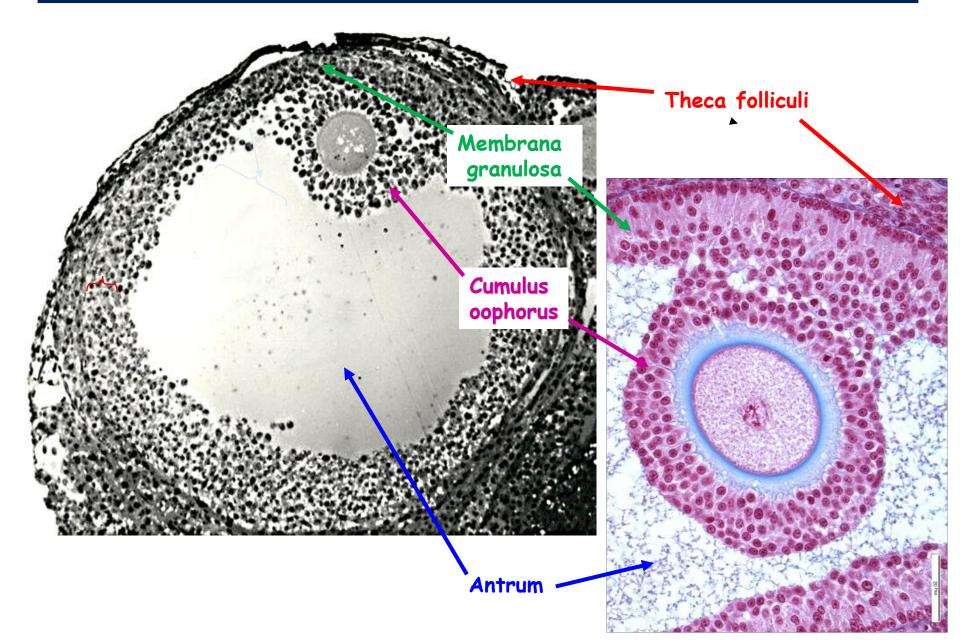

Oogenesis - Wall of tertiary follicle

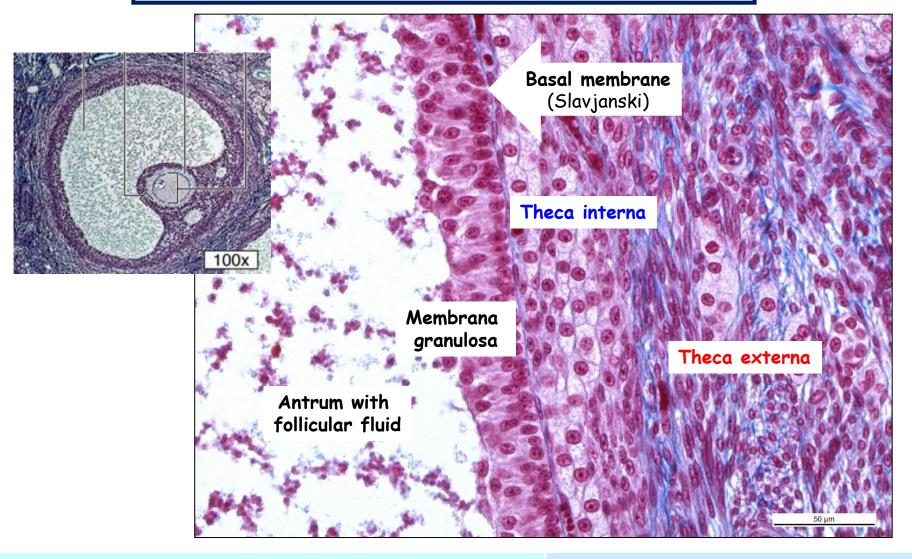

Theca interna

- Vascularized
- Androstendione to granulosa cells estradiol

Theca externa

• Fibrous with smooth m. cells

Oogenesis - MI phase oocyte surrounded by corona radiata

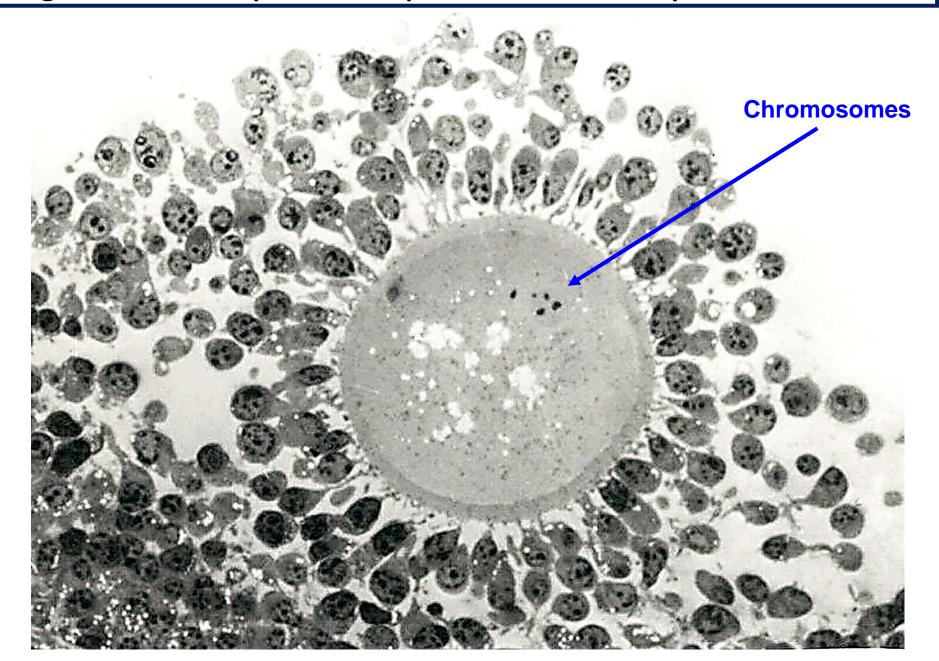

Oogenesis - MII phase oocyte

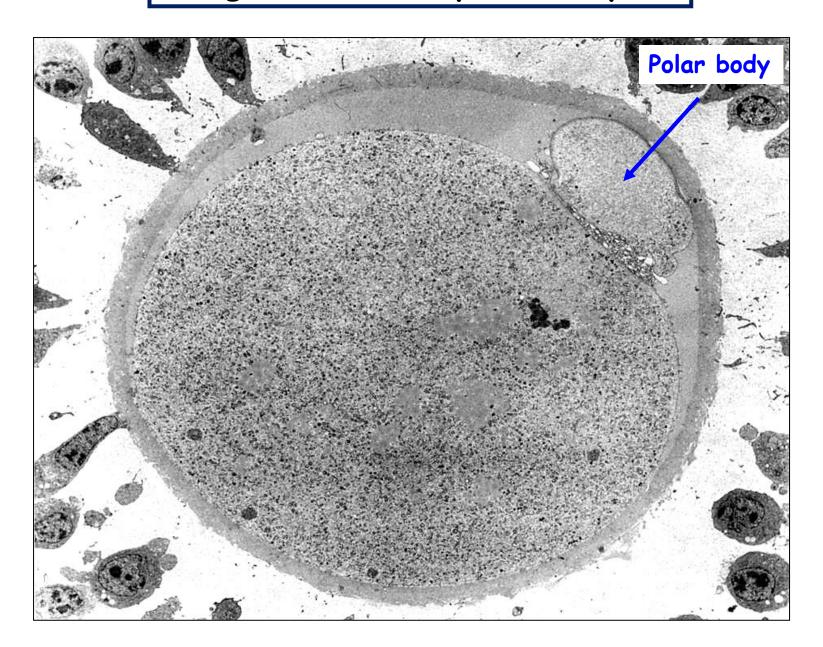

Oogenesis - Ovulation

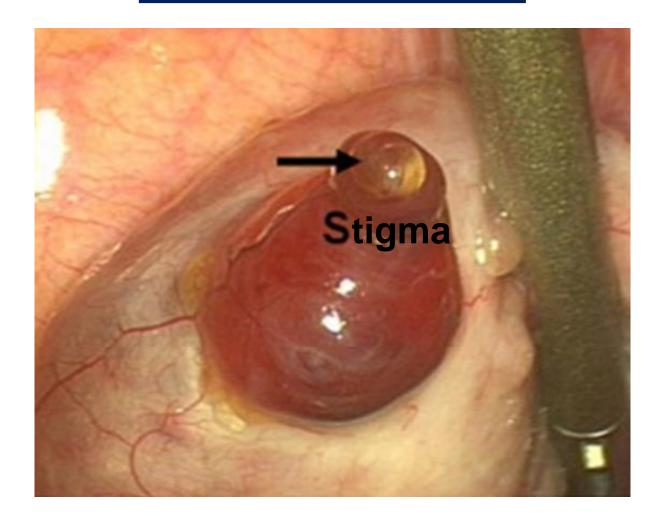

- initiated by LH surge
- no blood flow at stigma ischemia smooth muscle contractions theca f. externa

Oogenesis - Ovulated oocyte

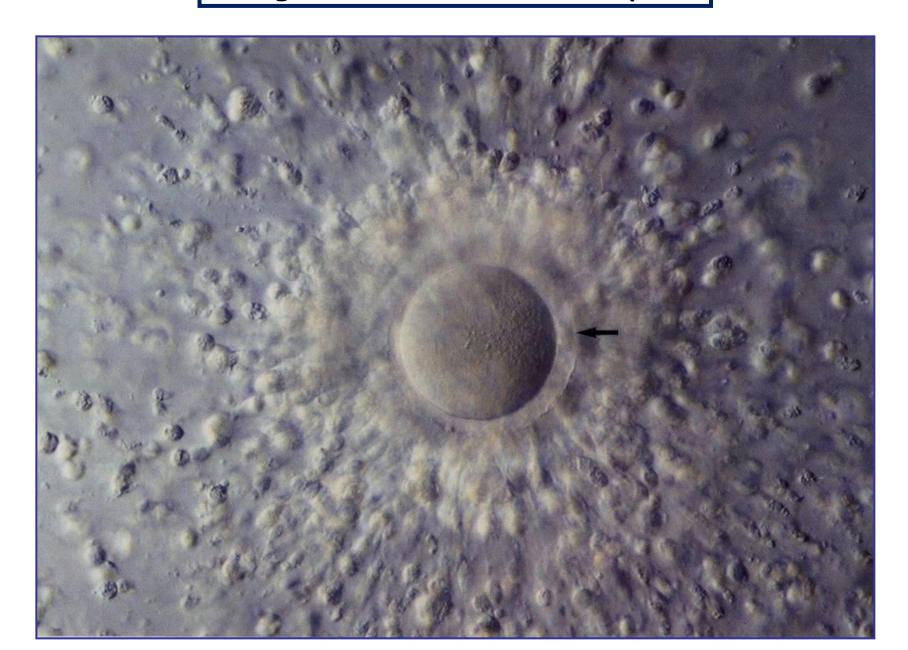

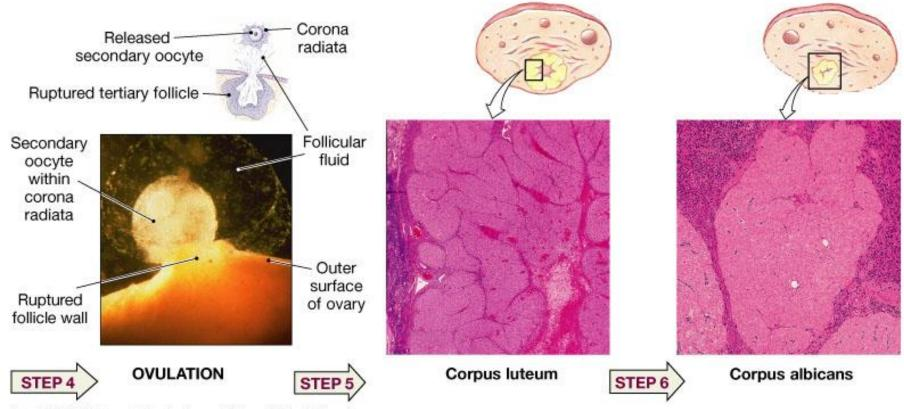

Copyright © 2004 Pearson Education, Inc., publishing as Benjamin Cummings.

Granulosa cells - Granulosa lutein cells

- large (20-30 μm)
- 80 % of CL
- convert androstendione to progesterone and estradiol

Theca interna cells - Theca lutein cells

- smaller (10-15 μm)
- production of steroids
- vascularized fenestrated caps.

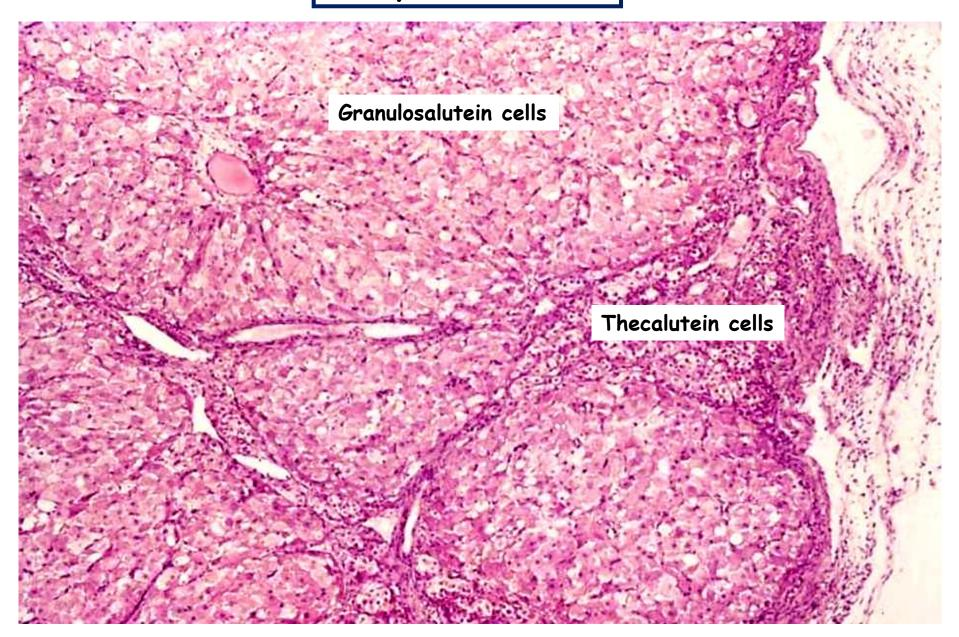

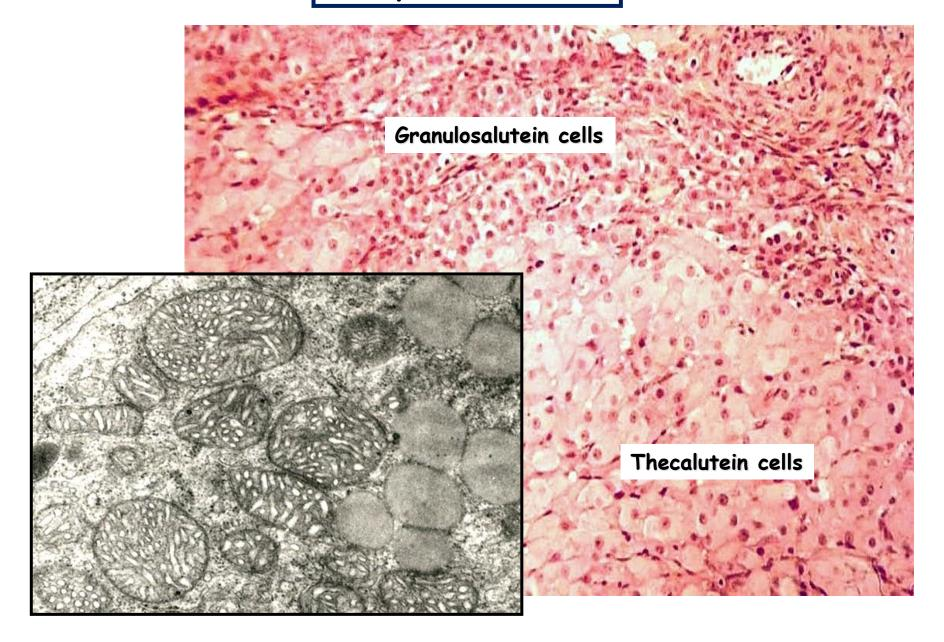

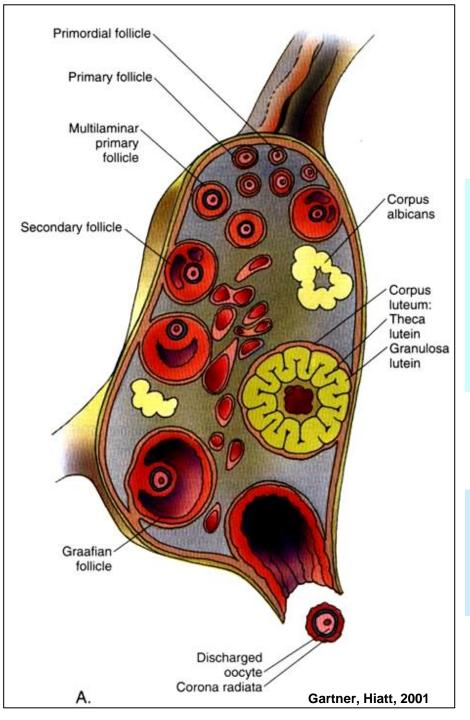

CL graviditatis

- diameter 2 3 cm
- maintains pregnancy
- mantained by chorionic gonadotropin (HCG)
- maximal at 2 months
- changes to c. albicans at month 4-5

CL menstruationis

- 10 12 days
- changes to c. albicans
 (dense connective tissue collagen + fibroblasts)

Corpus luteum & albicans

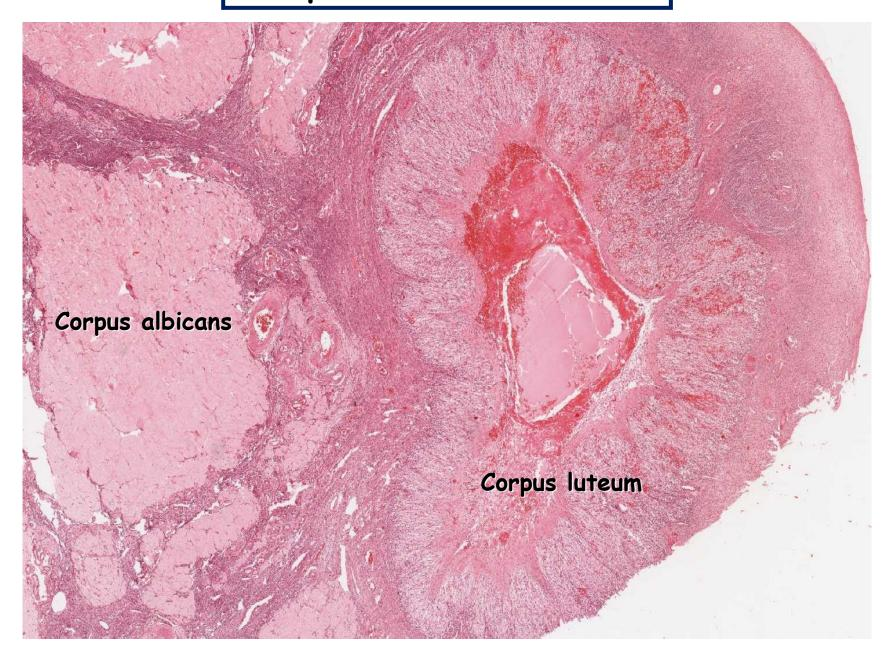

Corpus albicans

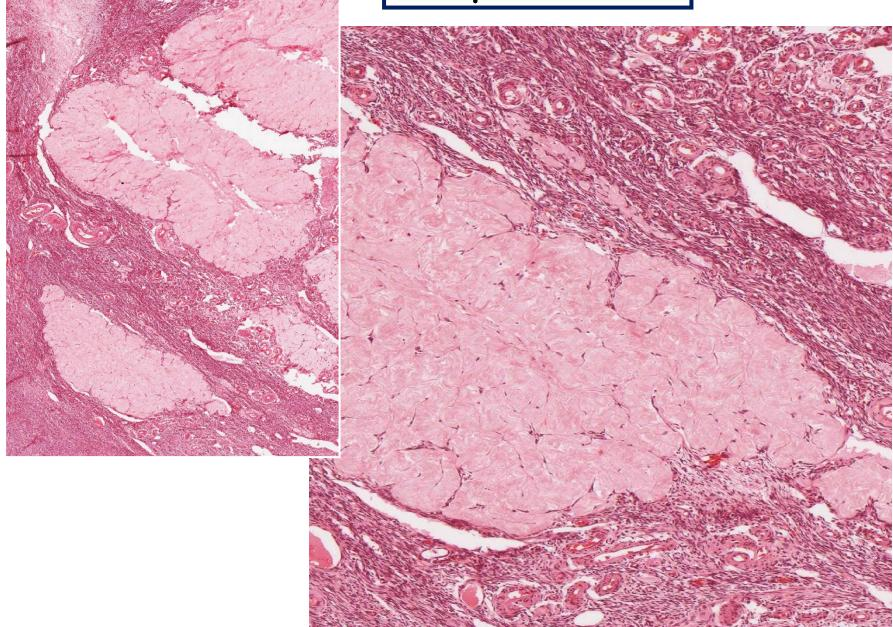

Follicular atresia

- all types of follicles apoptosis of follicular cells autolysis (autophagy) oocytes phagocytosis by macrophages zona pellucida and basal lamina persist the longest time

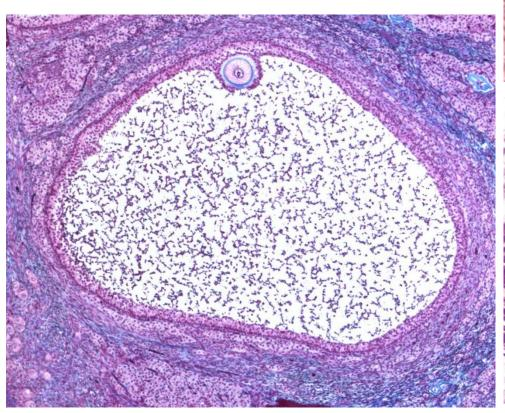

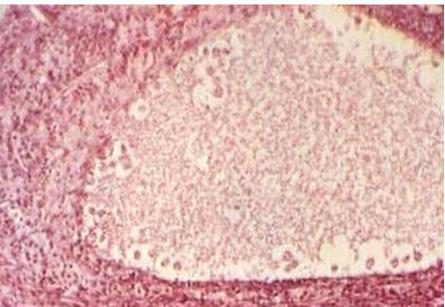

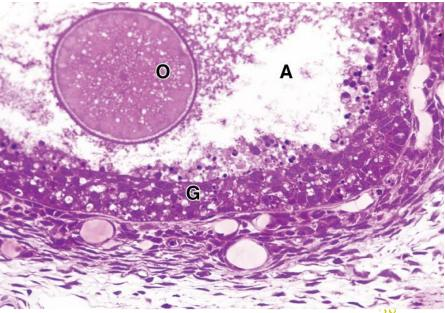

Ovarian cycle - 28 days

Preovulatory phase

- days 1 to 14
- growth and maturation of follicles
- production of streid hormones

Ovulation

at day 15

Postovulatory phase

- days 16 to 28
- corpus luteum
- production of progesterone

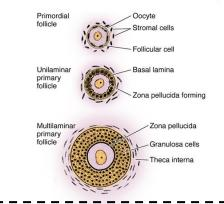

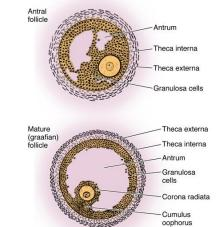

Mescher, 2010

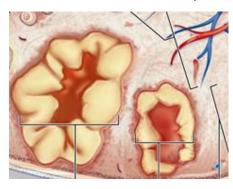

Uterine tubes = Fallopian tubes = Oviducts

- connect the ovaries to the uterus
- 12 to 15 cm long x 0.7 to 5 cm in diameter
- location of fertilization and early embryonic development

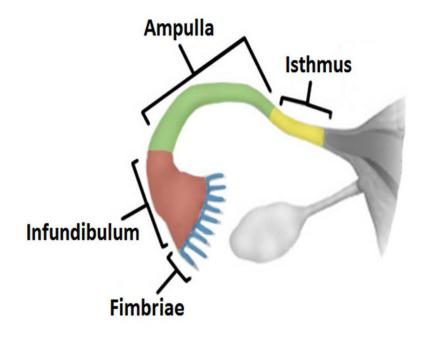

Teachmeanatomy.info

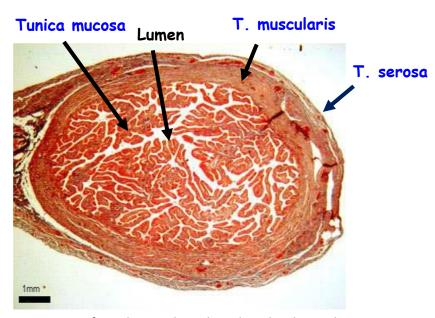

University of Leeds Histolgoy, histology.leeds.ac.uk

Oviduct – Ampula

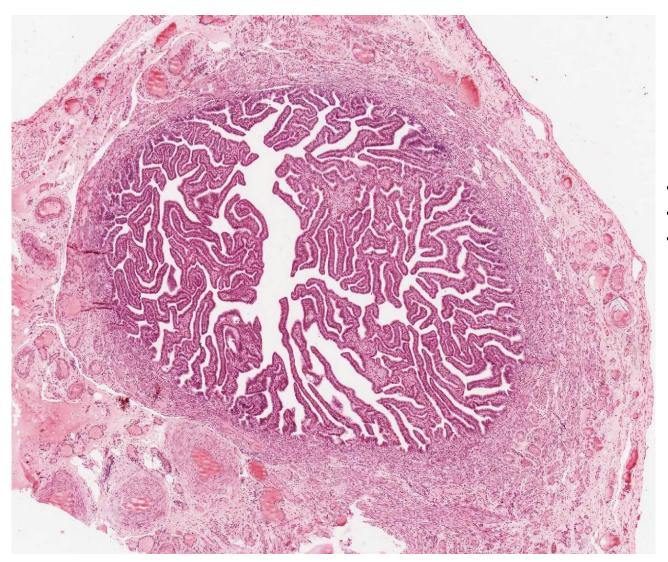

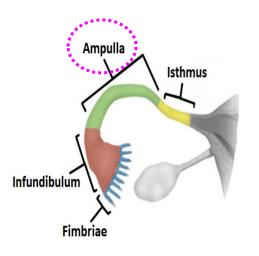

- highly branched mucosa
- longitudinal folds
- · labyrinth



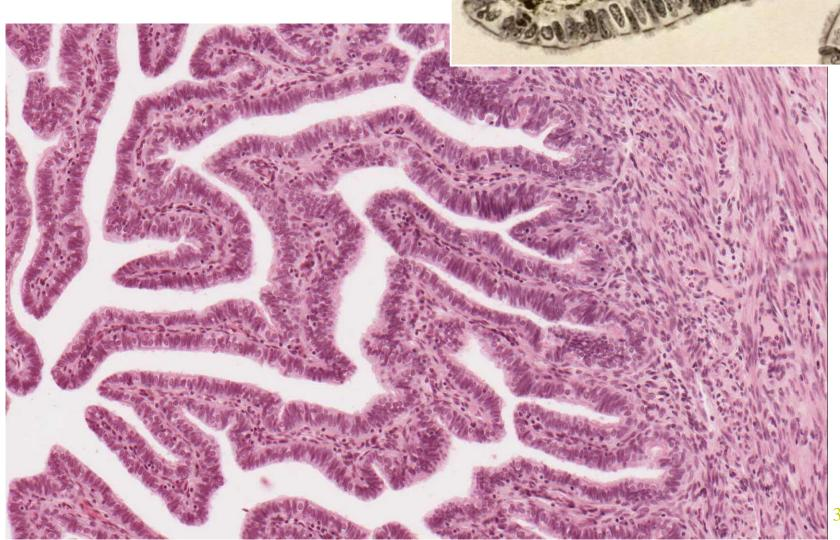

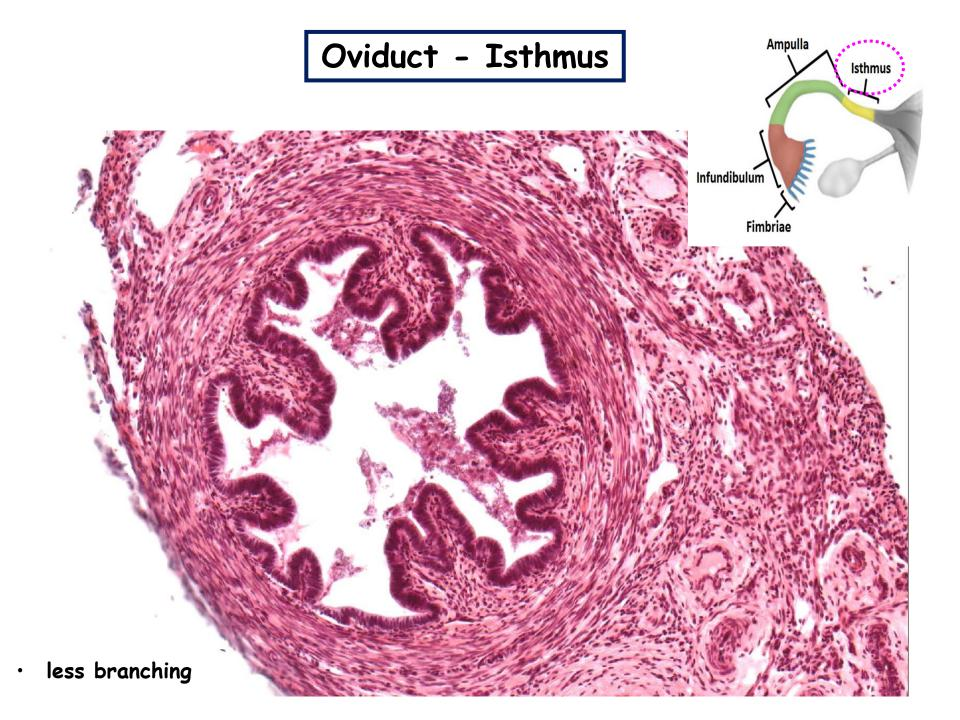

Oviduct

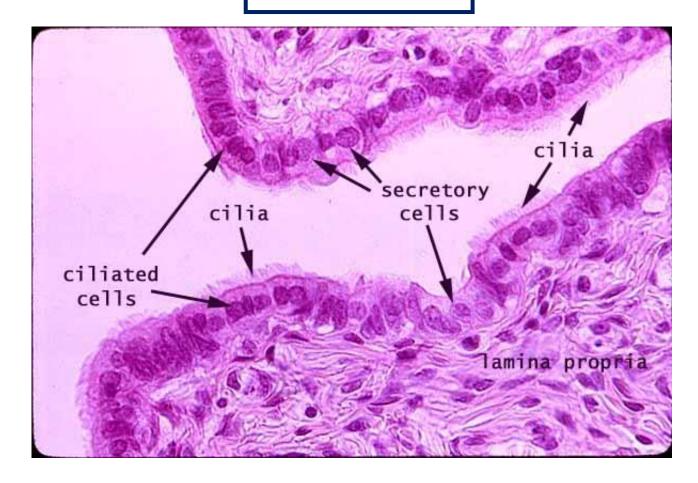

Tunica mucosa

- lamina epithelialis simple columnar epithelium
- 1.) CILIATED CELLS -possess many cilia- transport of the ovum and embryo
- 2.) SECRETORY CELLS (PEG) secrete a nutrient rich medium
- lamina propria loose connective tissue (is richly vascularized!)

Uterus 1

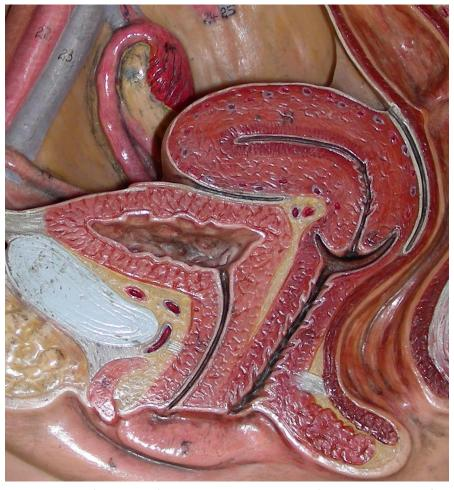

- Mechanical protection and nutritional support to developing embryo
- Bends anteriorly (anteflexion)
- Stabilized by broad, uterosacral, round, and lateral ligaments

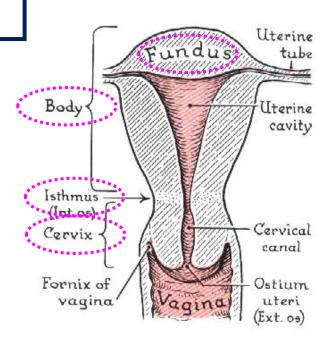

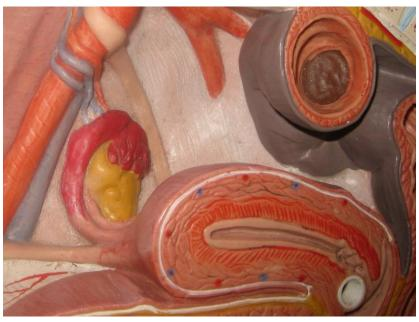

Uterus 2

Uterine wall ~ 1.5 - 2 cm

- 1. Endometrium T. Mucosa
- 2. Myometrium T. muscularis
- 3. Perimetrium T. Serosa

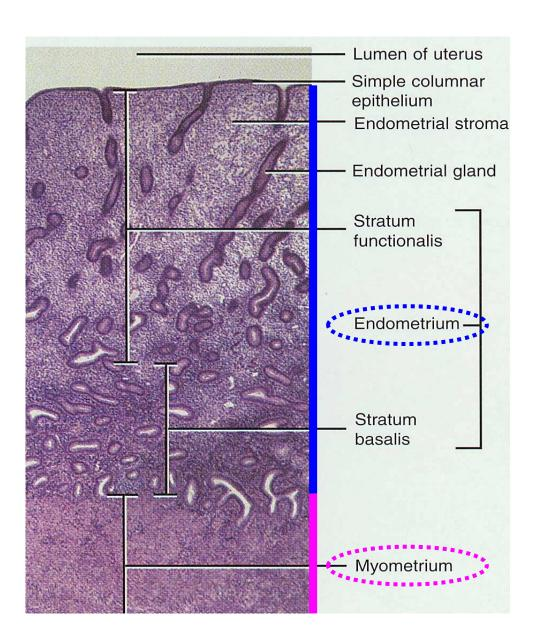

Uterus - Endometrium 1

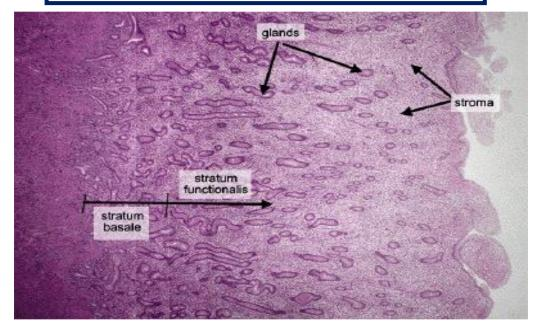

Dartmouth Medical School, Virtual Histology http://www.dartmouth.edu/~anatomy/Histo

- consists of lamina epithelialis and lamina propria
- epithelial lining simple columnar epithelium containing secretory and ciliated cells
- lamina propria loose connective tissue with many stellate fibroblasts, contains abundant amorphous ground substance uterine glands simple tubular glands (covered by simple columnar epithelial cells)

1. Stratum functionalis (~ 5 mm)

- o exhibit dramatic changes during menstrual cycle every month (hormone-driven)
- shed during menstruation!

2. Stratum basale (~ 1 mm)

- o undergoes little changes during the menstrual cycle
- o not shed during menstruation!
- o provides a new epithelium and lamina propria for the renewal of the endometrium!

Uterus - Endometrium 2

Simple columnar epithelium

Endometrial glands

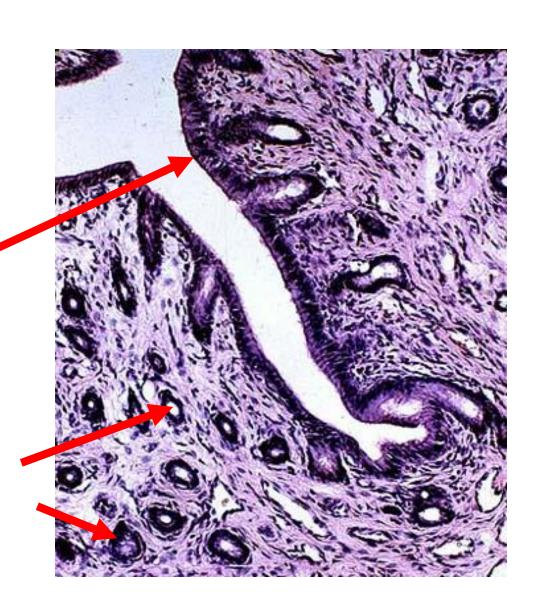

Uterus - Endometrium - Blood supply

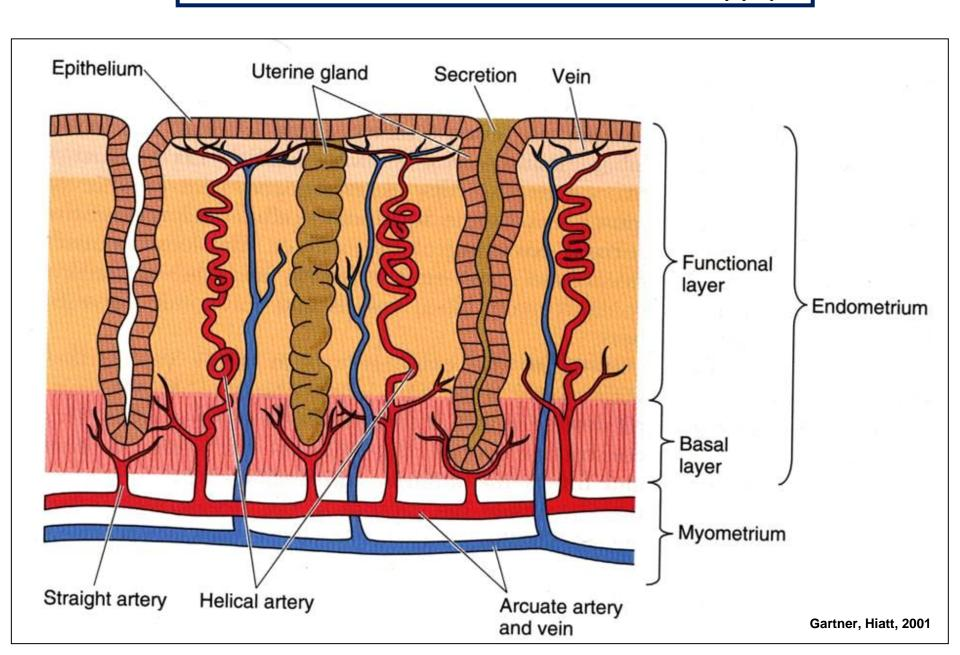

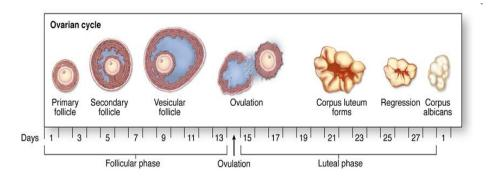

Gonadotropin levels Pays The pays of the payon in the p

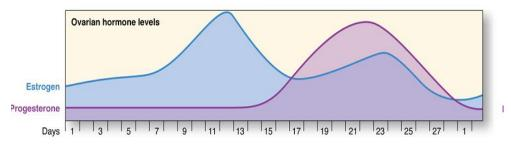

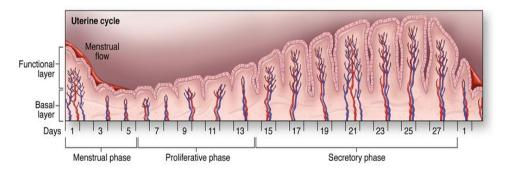

Uterus - Menstrual cycle

(28 days)

Menstrual phase (days 1 - 4)

Proliferative phase (days 5 - 15) (driven by estrogens)

Secretory phase (days 16 - 27) (driven by progesteron)

Ischemic phase (day 28)

Endometrium - Proliferative phase

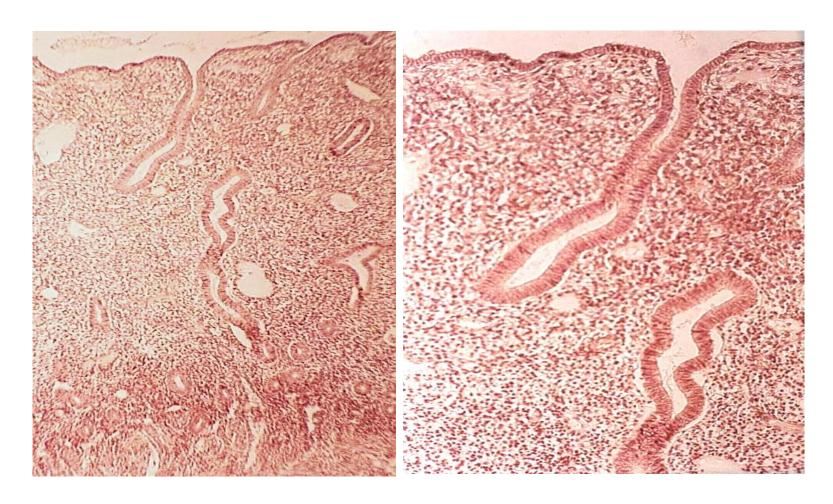

- · rising estrogen from the developing follicles
- · the stratum basalis is regrowing the stratum functionalis new glands form
- · long and straight uterine glands which are not yet functional

Endometrium - Secretory phase

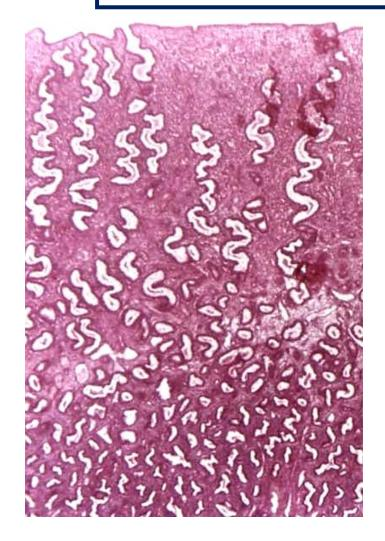

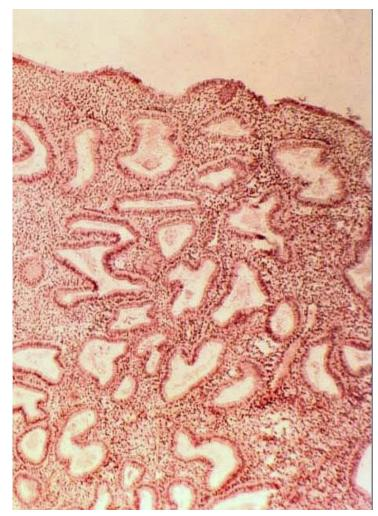

Sobotta, 1995

- · under the control of estrogen and progesterone from the corpus luteum
- · the uterine glands of the stratum functionalis begin to function, producing glycogen
- · the curvy and dilated glands and elongated spiral arteries

Endometrium - Menstrual phase

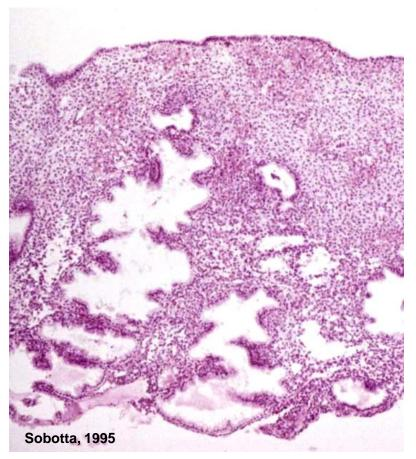

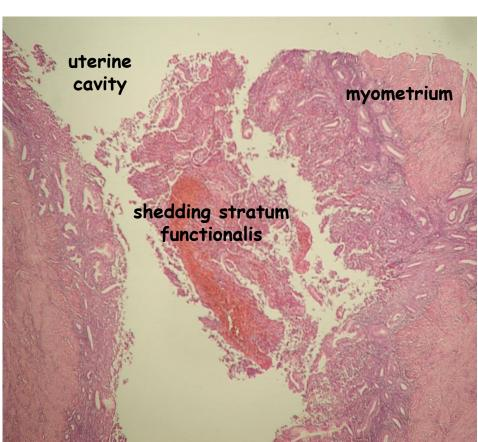

- · lack of estrogen and progesterone from the dead corpus luteum
- the stratum functionalis dies and loses its anatomical integrity, breaking lose and shedding from the stratum basalis

Uterus - Myometrium

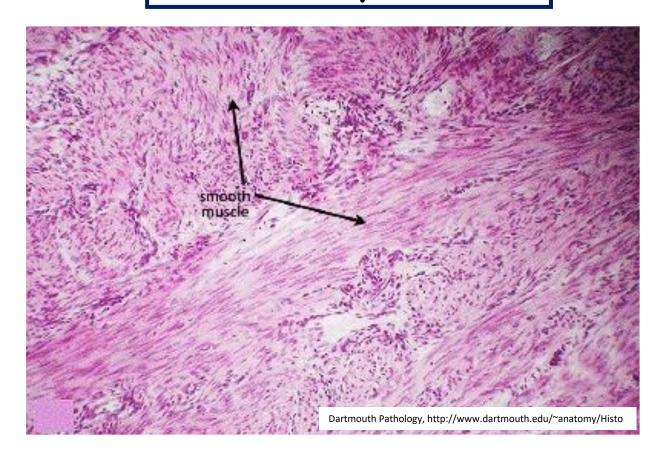

- three intewoven layers of smooth muscle
- · during pregnancy smooth muscle cell hyperplasia + hypotrophy
- · contract in response to oxytocin during labor to expel the fetus from the uterus

The Cervix + Orificium externum uteri

- 2-3 cm in length
- · cylindrical shape
- cervical canal connects lumen of uterus to lumen of vagina
- numerous mucous glands
- changes thickness throughout ovulation cycle
- important for pregnancy and childbirth
- contributes to capacitation

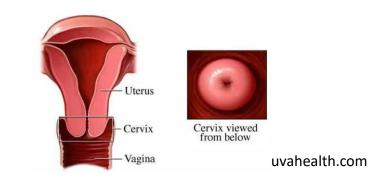

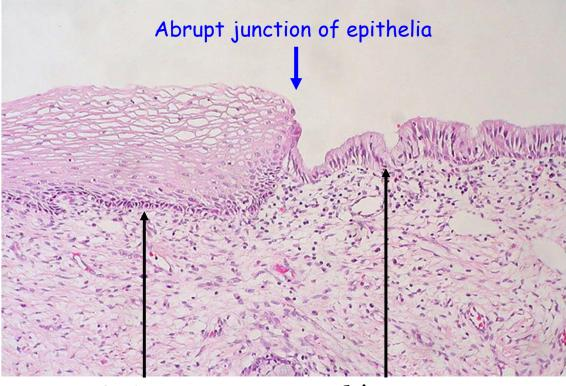

Stratified squamous ep.

Columnar ep.

The Cervix

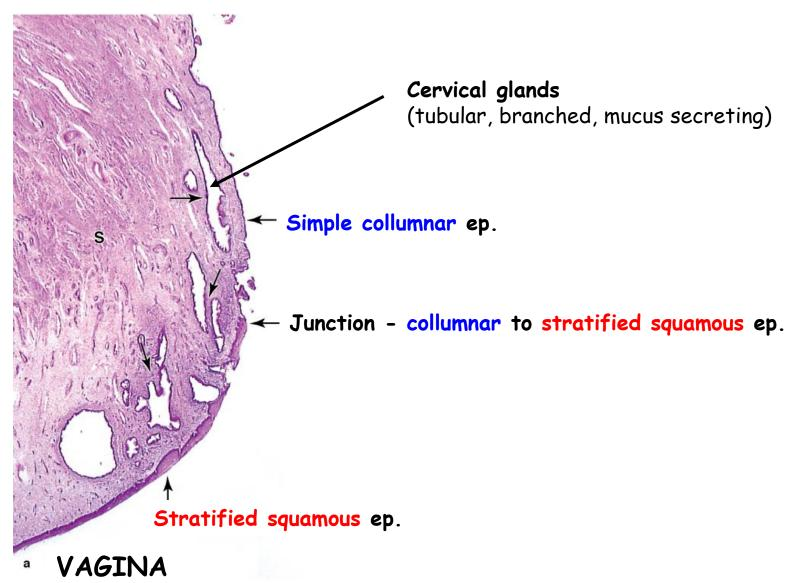

Vagina 1

- receives sperm during copulation
- serves as birth canal

3 tissue layers

- a) mucosal layer inner layer; non-keratinizing stratified squamous
- b) muscular layer middle layer; smooth muscle in two layers
- c) adventitia outer layer; areolar connective tissue

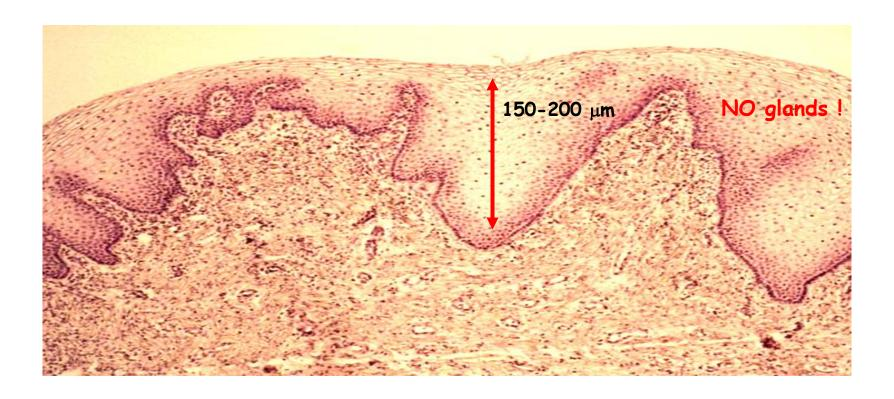

Vagina 2

Epithelial cells sythesize and accumulate glycogen (upon stimulation by estrogens)

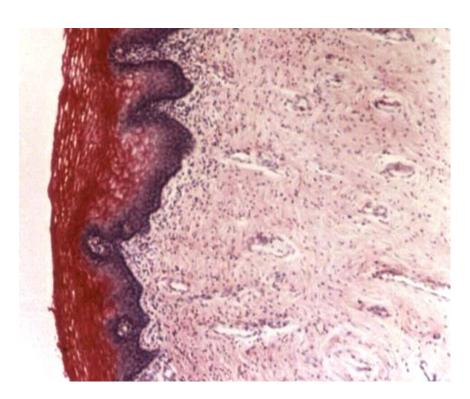

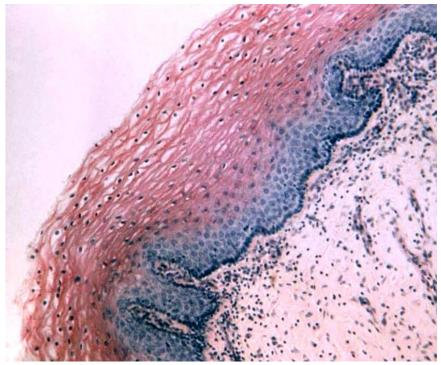

Vagina 3

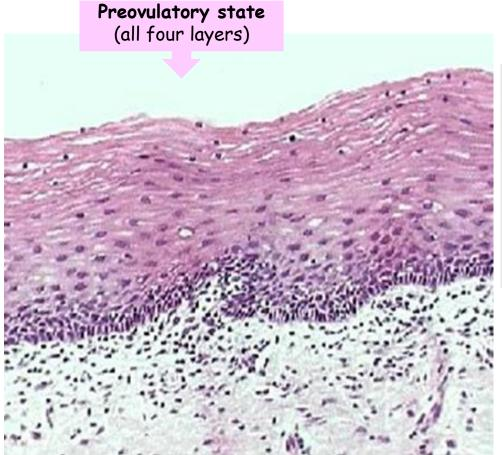

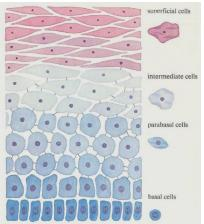

Released after ovulation

- glycogen Lactobacillus
- acidification

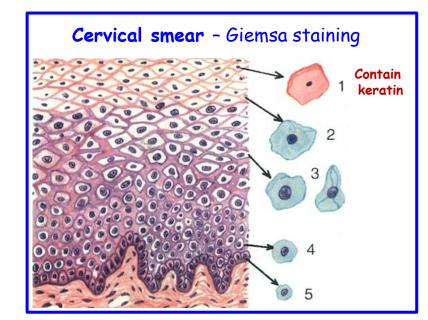



Covered by hairless skin



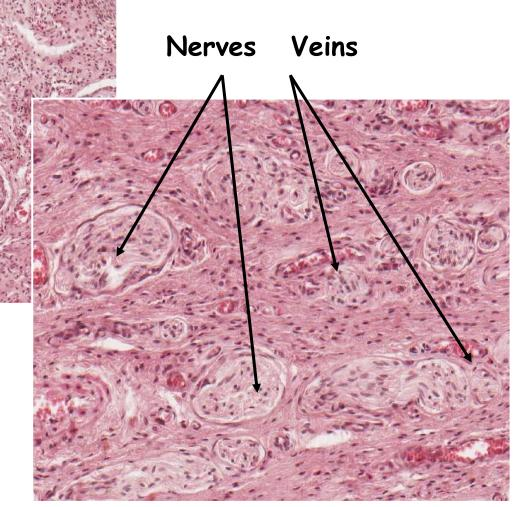

Temporary organ

Functions

- 1) transport (water, oxygen, carbon dioxide, nutrients, antibodies, drugs, waste, ...)
- 2) metabolism (synthesis of glycogen, cholesterol, fatty acids)
- 3) hormonal production

steroids: progesteron, estrogen - maintenance of pregnancy

peptides: human chorionic gonadotropin, human placentar lactogen, relaxin, leptin, growth factors)

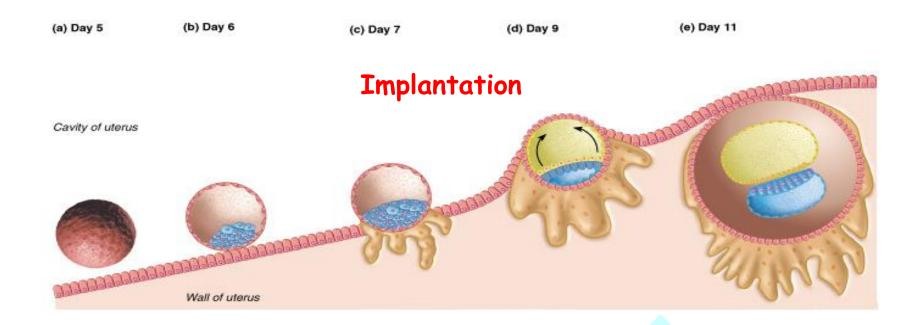

Copyright @ Pearson Education, Inc., publishing as Benjamin Cummings.

Syncytiotrophoblast invades the sorrounding stroma

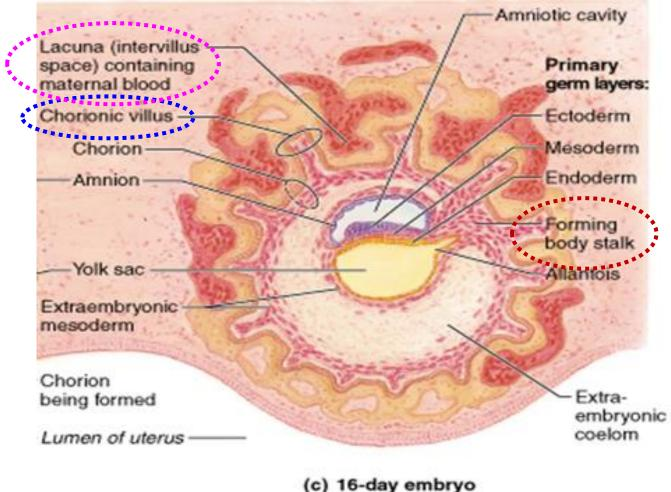

(c) 16-day embryo

Chorionic villi - finger like projection of embryonic tissue that come in contact with bleeding endometrium

Decidual cells - fibroblast of endometrium (large, cuboidal, very active proteosynthesis) Placenta - thick disk made by decidua and chorionic villi (formed at the start of month 4)

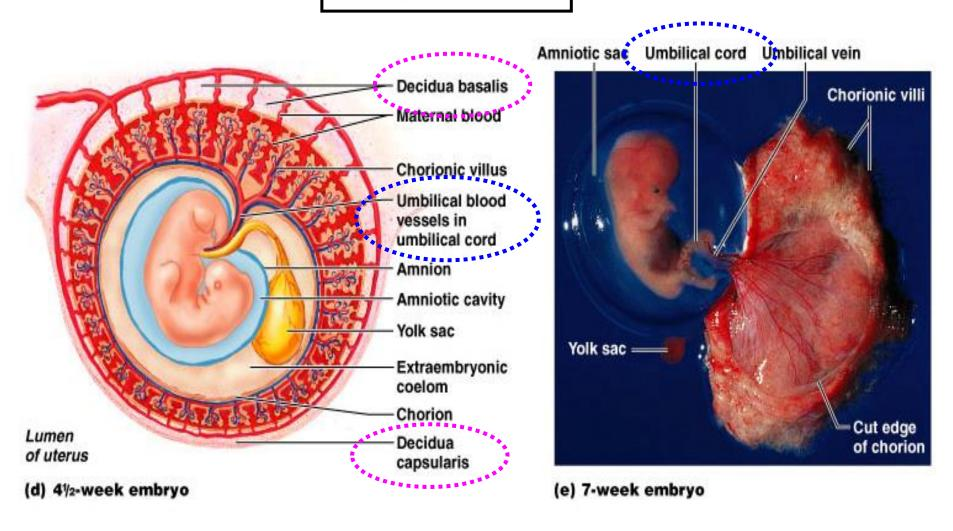

Decidua basalis - between embryo and myometrium

Decidua capsularis - between embryo and the uterine lumen (thins as the embryo grow)

discoid 15 - 20 cm 400 - 600 g

Placenta 4

Discoidalis + Hemochorialis

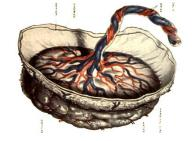

- pars fetalis chorion plate, chorion villi (anchored, free = terminal)
- · pars materna decidua basalis
- intervilous spaces develop from lacunes

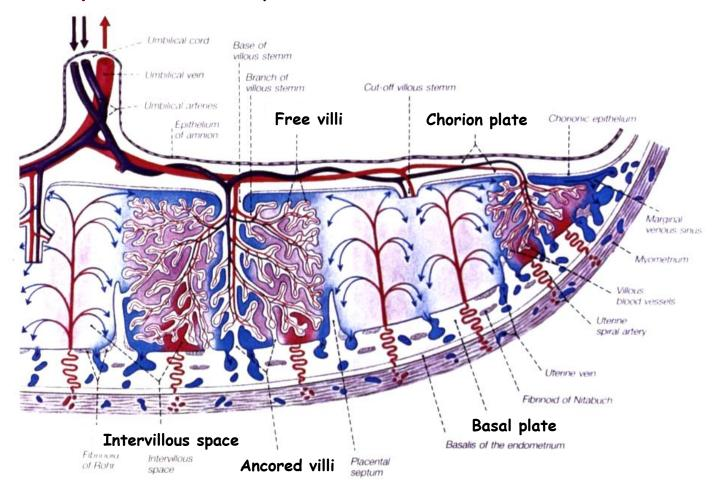

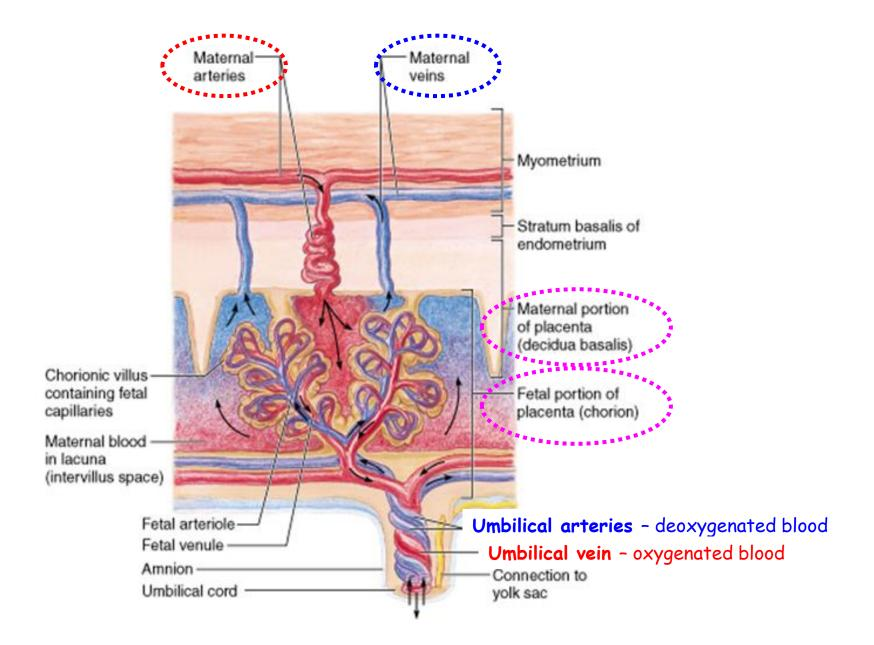

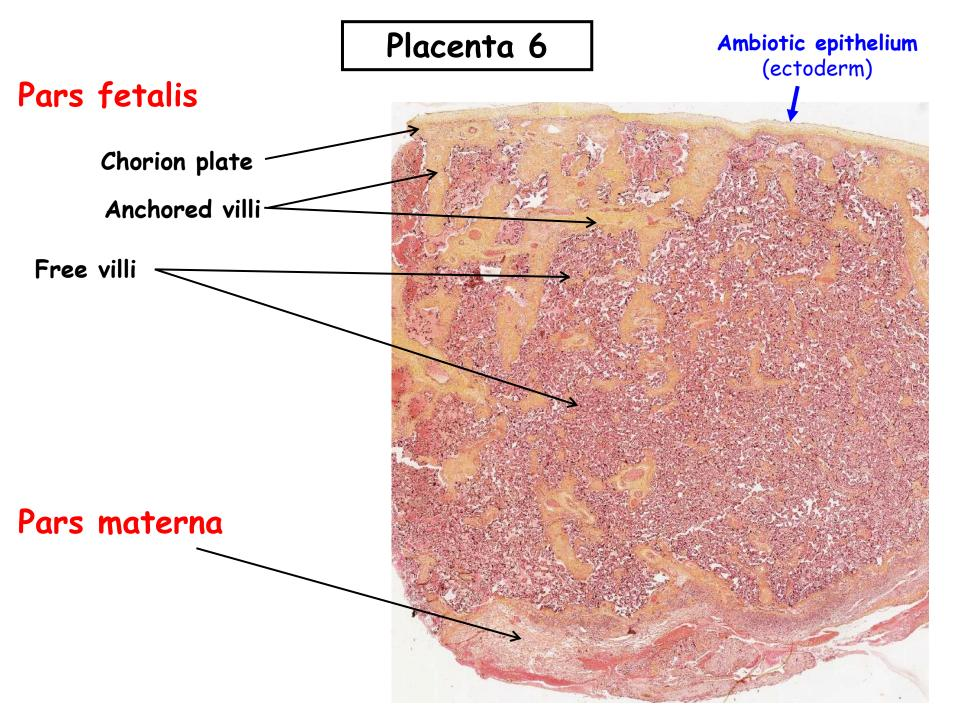

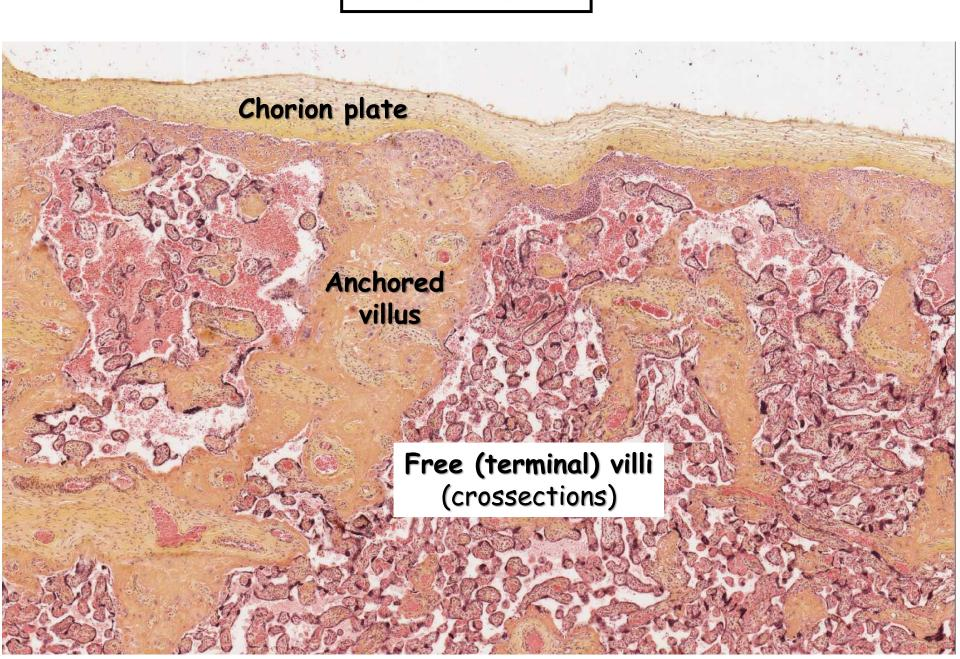

Placenta 8 - Free villi

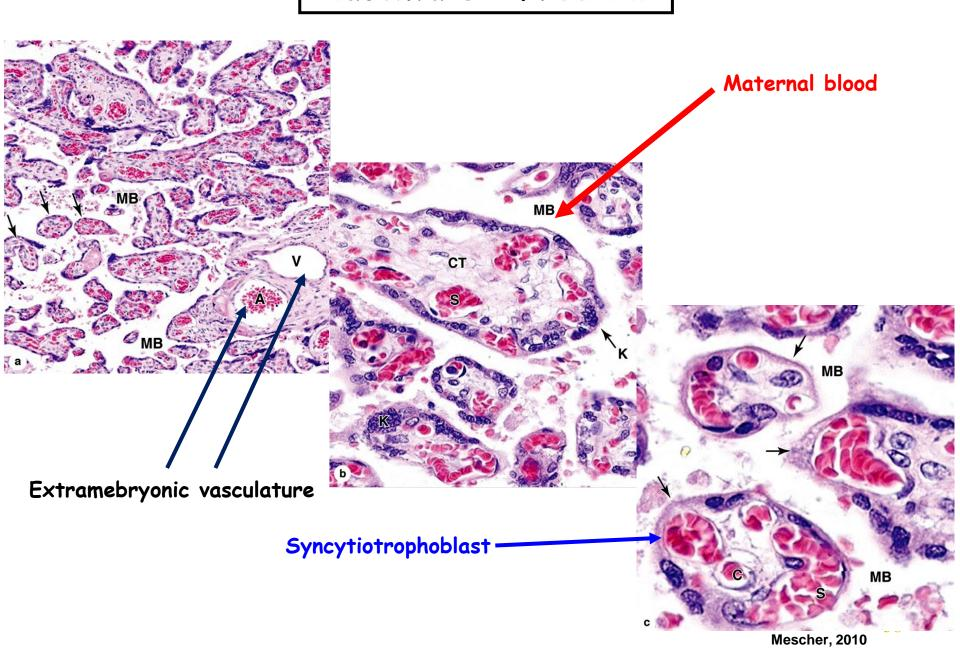

Placental barrier

Until mid pregnancy

- capillary endothelium
- basal lamina of endothelium
- mucous connective tissue
- cytotrophoblast
- basal lamina of syncytiotrophoblast
- syncytiotrophoblast

Since month 5

- capillary endothelium
- basal lamina of endothelium
- basal lamina of syncytiotrophoblast
- syncytiotrophoblast

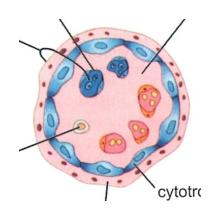

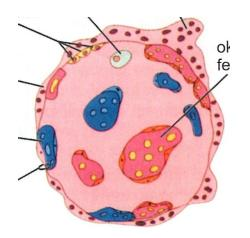

Umbilical cord

- links foetus to placenta
- · about 55 cm in legth

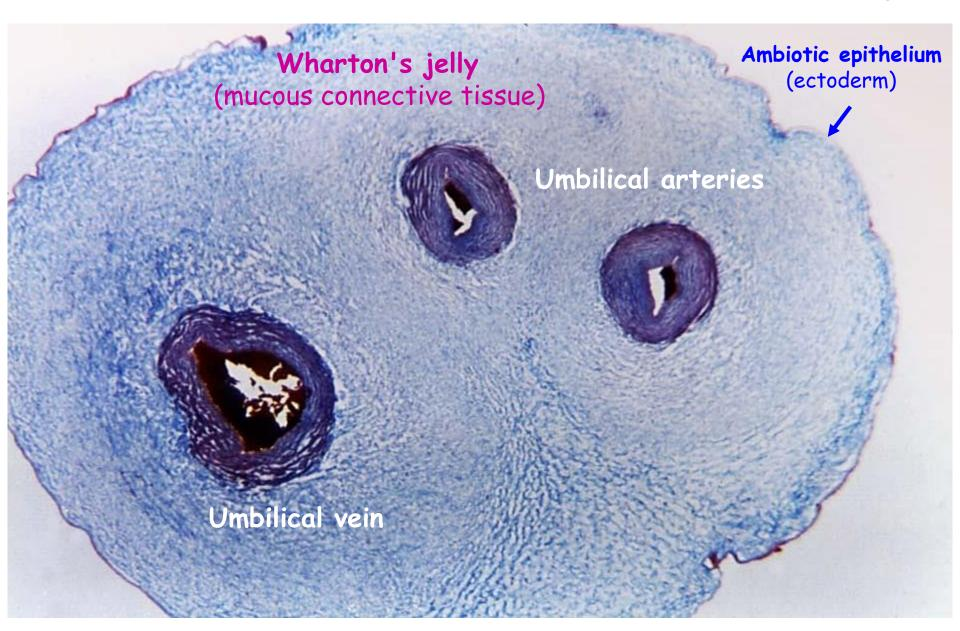

Urogenital system - Overall picture

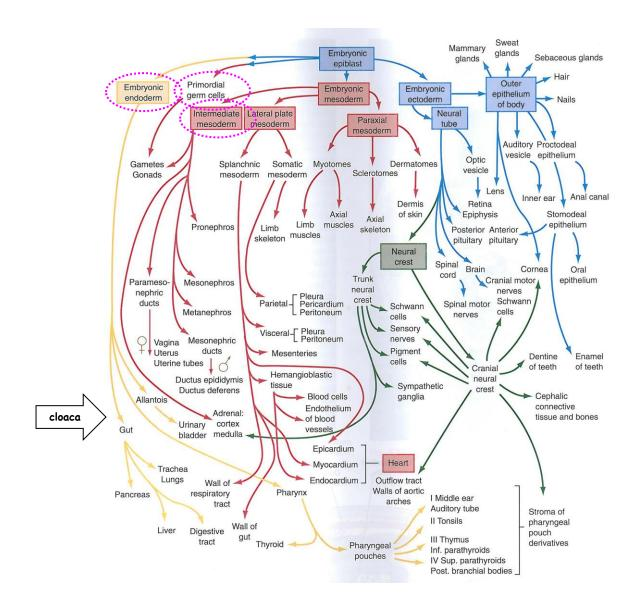

Urogenital system - Reminder

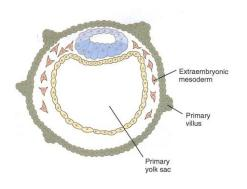

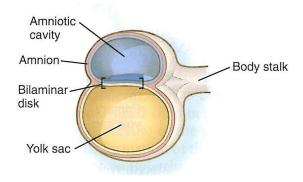

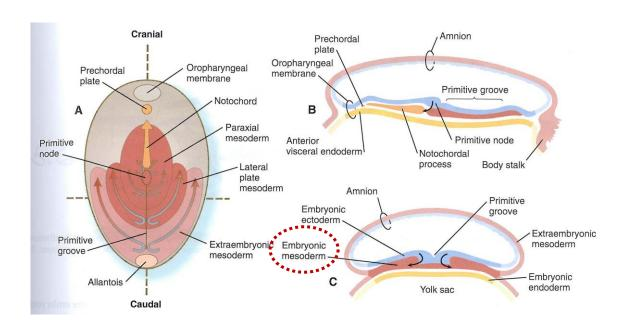

Urogenital system - Intermediate mesoderm

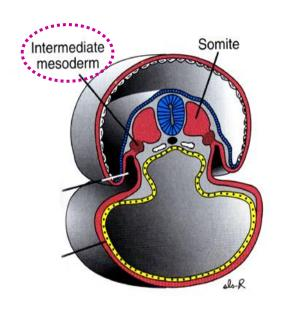

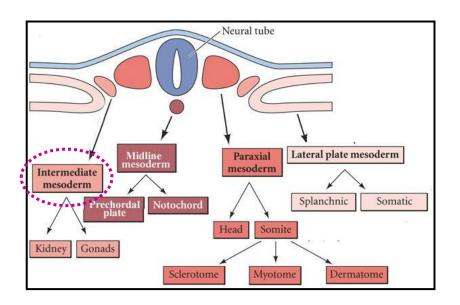

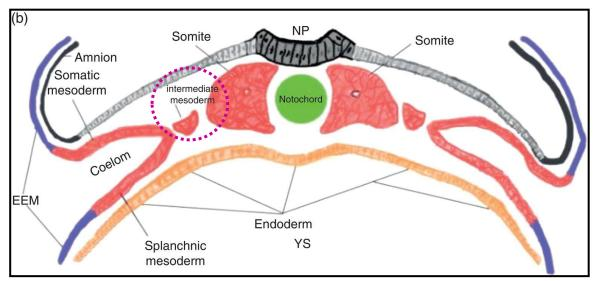

Genital system

Sexual dimorfism - individual can only have one type of genital organs

Genetic determination:

- Heterogametic (XY) male
- Homogametic (XX) female



genetic gender established (Barr body)

Genital system - Sry gene

Y chromosome decides XXY - male X0 - female

Sry gene - Sox family TF - on short arm of Y chromosome

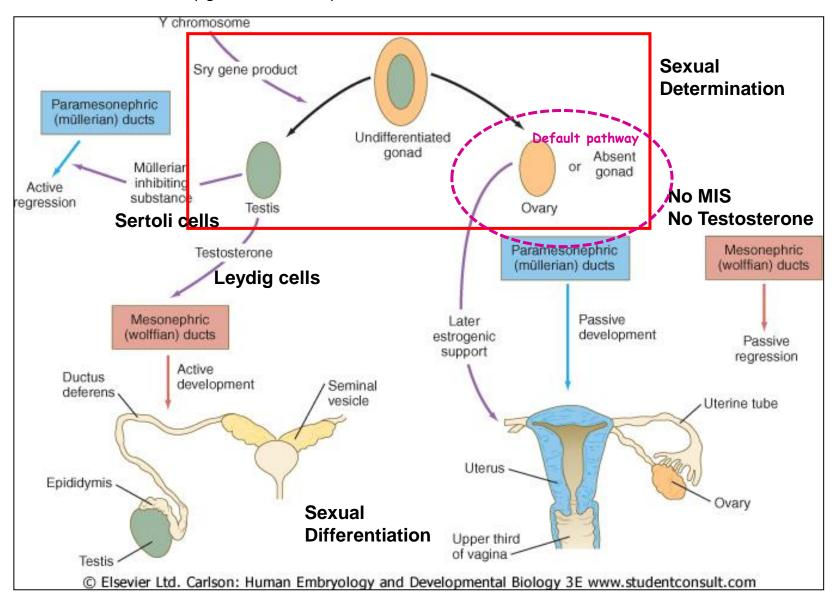

Genital system - Sry gene

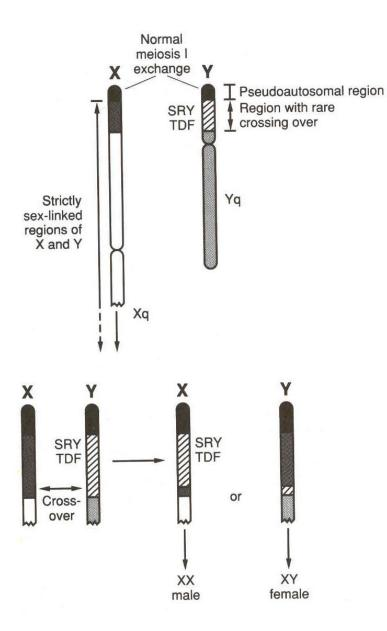

Pairing of X and Y chromosomes in pseudoautosomal region during meiosis

Rare crossing-over causes translocation of SRY to X chromosome: XY females or XX males

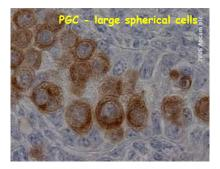

Genital system - Primordial germ cells

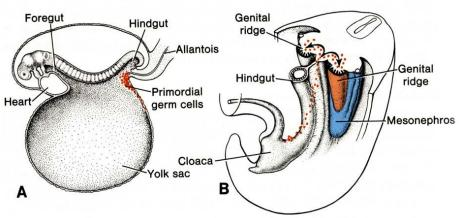

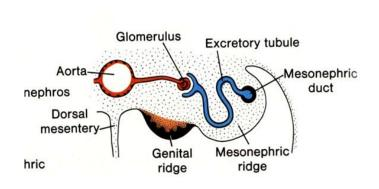

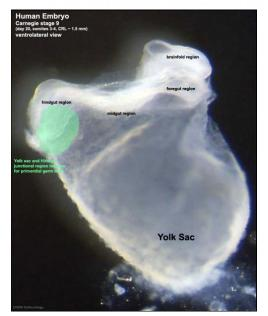

Primordial germ cells (PGC)

- · first recognizable at day 24
- · from epiblast-derived extraembryonic msoderm
- · few cells among endodermal cells of the yolk sac
- they migrate through the dorsal mesentery of the hindgut
- · migrate towards genital rigdes (plicae genitales)
- proliferate during migration
- reach (1-2 thousands) genital ridges on week 6 of gestation

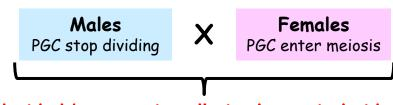

decided by somatic cells in the genital ridges

Genital system - indifferent gonade (week 6)

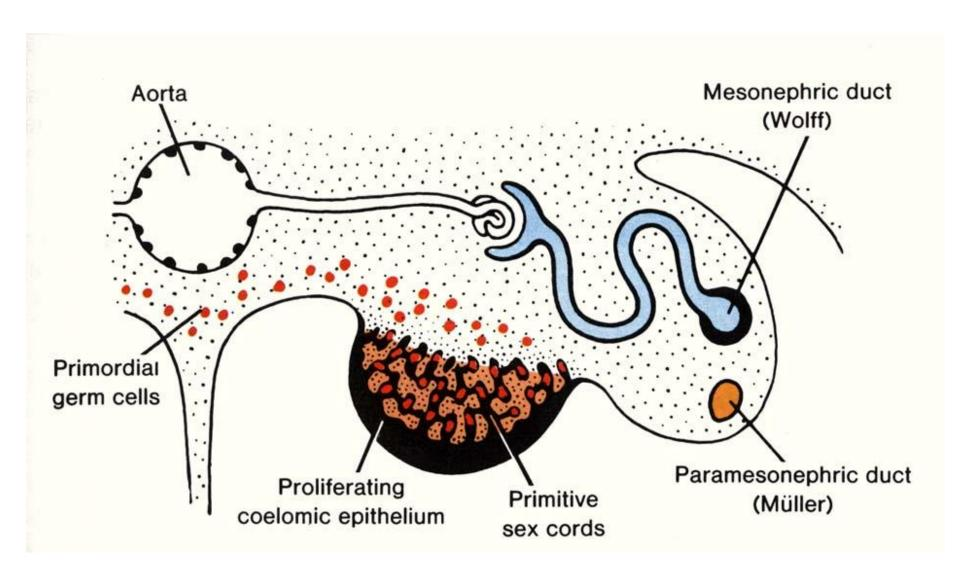

Genital system - Differentiation of the ovaries

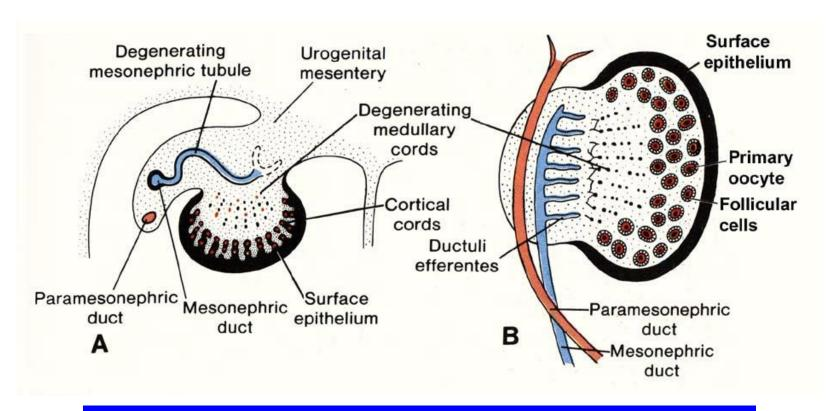

- PGC concentrate in the cortical region
- PGC proliferate (max until week 22) and then enter meiosis arrest in prophase
- Ovarian follicles develop
 (somatic cell contribution is not understood)
- Transient rete ovarii develops in medullary region
- · Medulla contains connetive tissue and vasculature derived from mesonephros

Genital system - Sexual duct system - Indifferent stage

Week 7

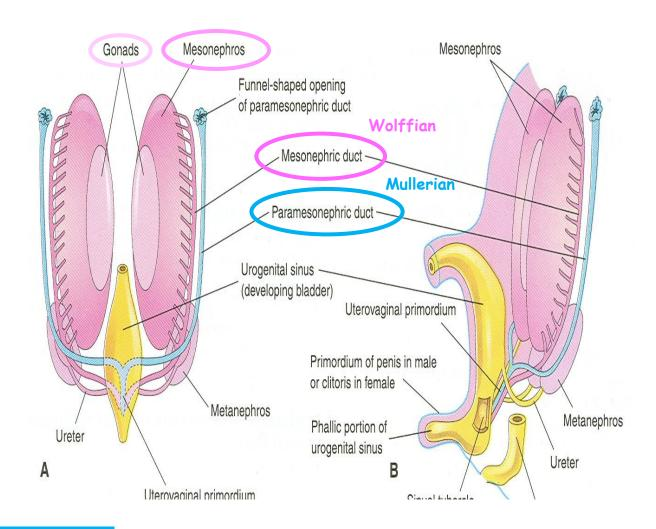

Paramesonephric duct
Develops at days 44 to 48
Cranially opens to coelomic cavity

Genital system - Sexual duct system - Female

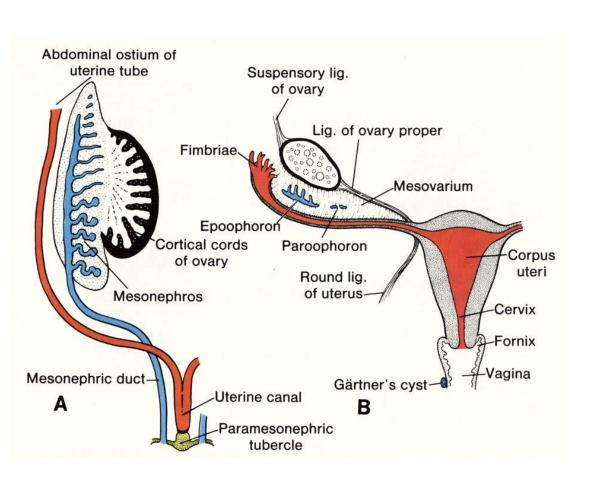

Mesonephric ducts (Wolffian)

regresses (absence of testosterone)

• Gartners cyst (caudal part)

Paramesonephric ducts (Mullerian)

- Uterine tubes (falopian t.)
- Uterus
- Vagina

Mesonephros (+Mesonephric duct)

- **Epoophoron** (appendix of ovary)
- · Paraophoron

Genital system - Sexual duct system - Uterus

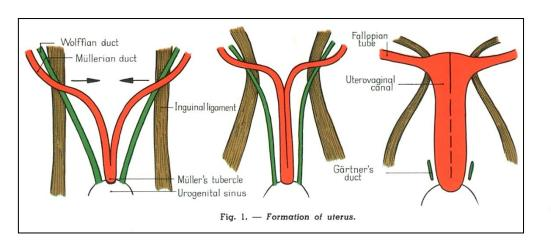

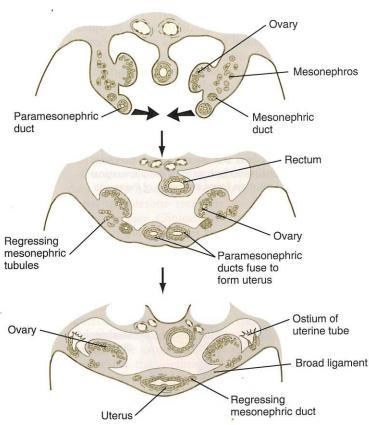

Genital system - Duct system - Uterovaginal channel

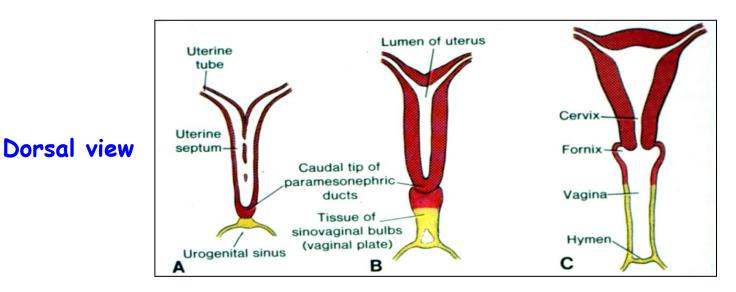

Lateral view

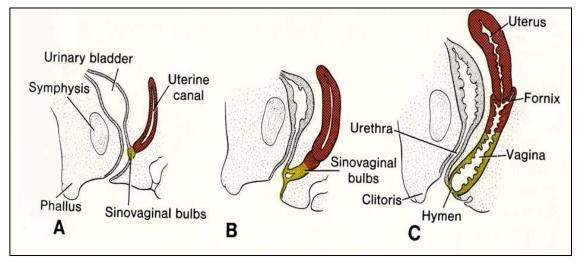

Paramesonephric (Mullerian) ducts fuse to form uterus and upper 1/3 of vagina

Genital system - Uterovaginal channel - Anomalies

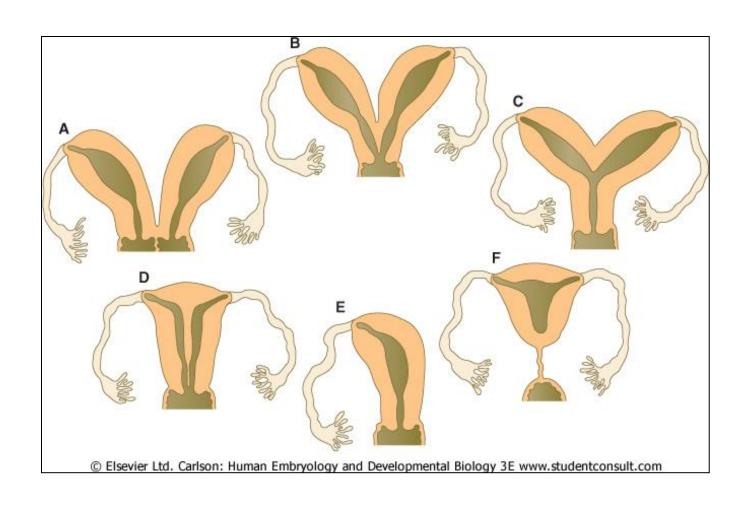

Genital system - External genitalia - Indifferent stage

They are derived from a complex mesodermal tissue located around cloaca.



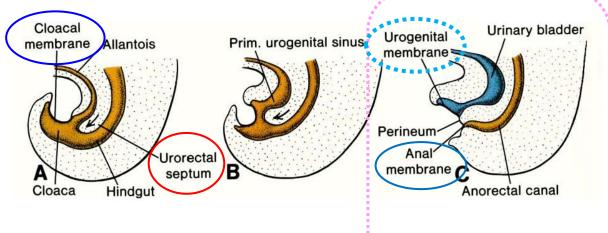

Orificium urogenitale primitivum demarcated by:

Genital tubercle - Phallus Urethral (genital) folds - Plicae urogenitales Genital swellings - Tori genitales

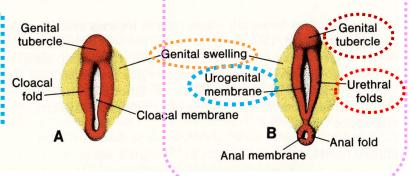

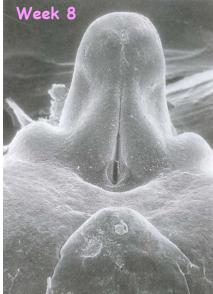

Genital system - External genitalia - Dimorphism

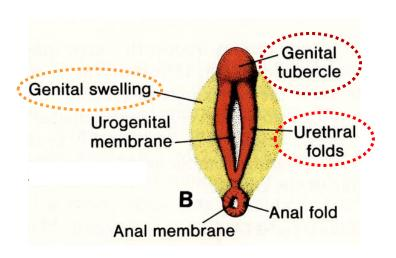

Week 9 to 13

Weeks 12 + 13 are particularly critical = fusing of urethral folds

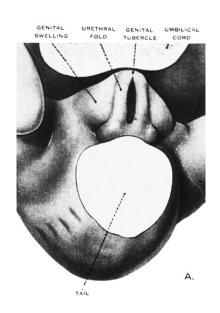

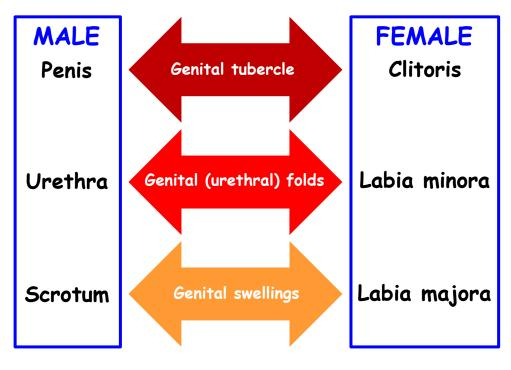

Genital system - External genitalia - Female

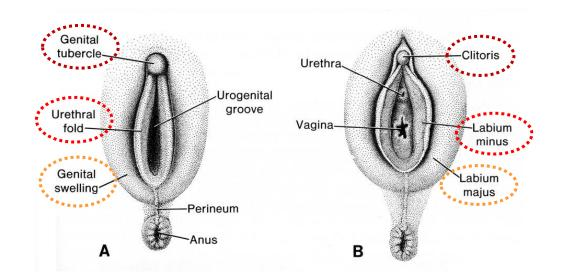

urethra and vagina open into **vestibule** = from urogenital sinus

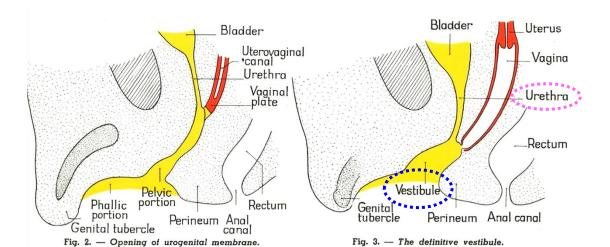

urethra develops from the more cranial part of urogenital sinus - equivalent to prostatic urethra

Thank you for your attention!

Questions and comments at: ahampl@med.muni.cz