

# **Restorative dentistry**

Dentin hypersensitivity and non carious lesions (defects)

# DENTIN HYPERSENSITIVITY charakteristics

Sharp intensive pain in response to stimulus, decreasing and stopping immediately with the stimulus.

Dentin must be exposed, frequently in cervical area

Stimuli: thermal, chemical, osmotic, mechanical.



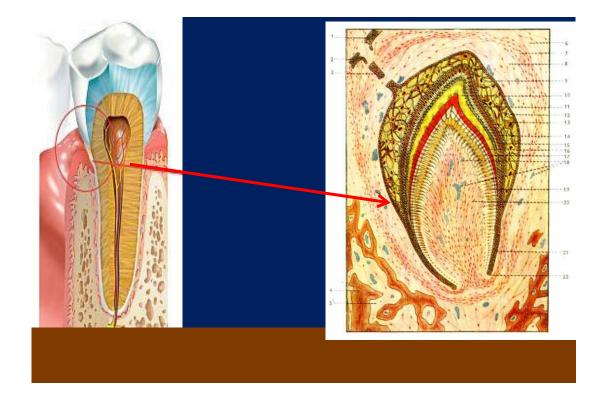

Enamel
Dentin
Cementum

Dental pulp Periodontal tissues

#### **Enamel**

Covers the crown 98% inorganic subst. Thin layer in cervical area



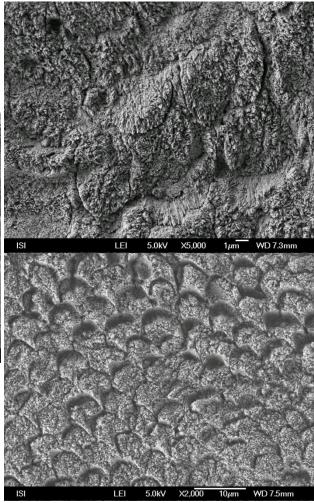

#### Cementum

#### Covers the root

50% inorganic substances Insertion of collagen fibers (Sharpey).

Thin layer in cervical area





#### **Dentin**

Core of the tooth
75% inorganic substances
Collagen fibers incrusted with
hydroxyapatite crystals
Dentin tubules – Tomes fibres
(cytoplasmatic fibres
of odontoblasts)



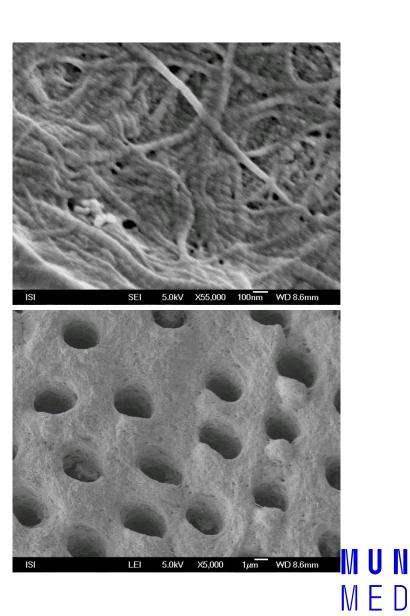

## **Dental pulp**

The tisue in the pulp chambre, It contains cells, intercellular substance, vesssels and nerves.

Odontoblasts at the periphery.

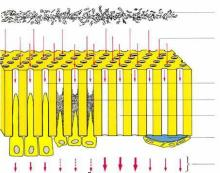

Primary, secondary, terciary, sklerotic dentin.

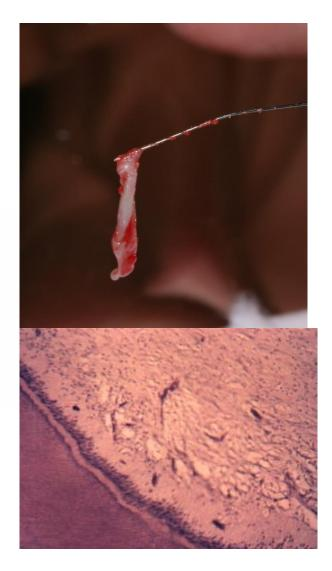





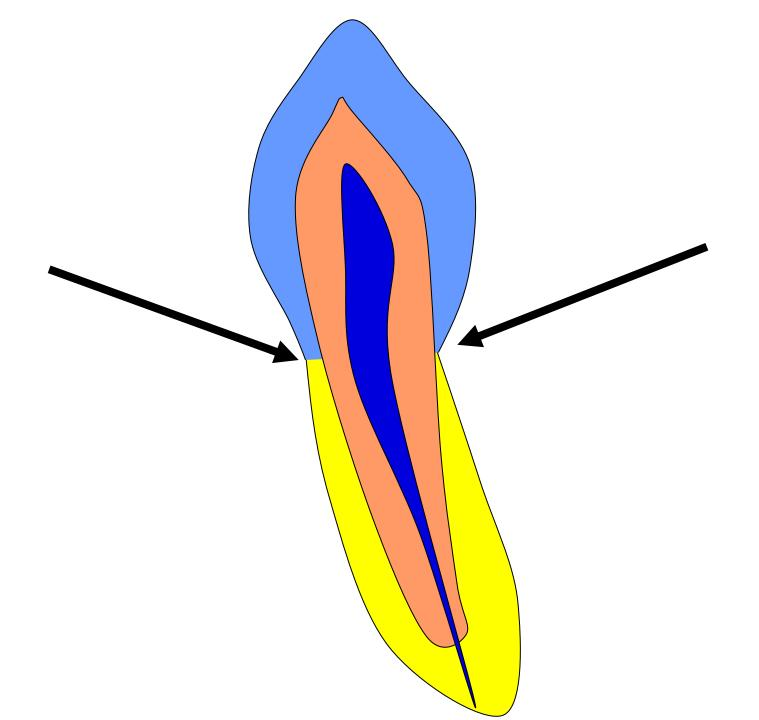

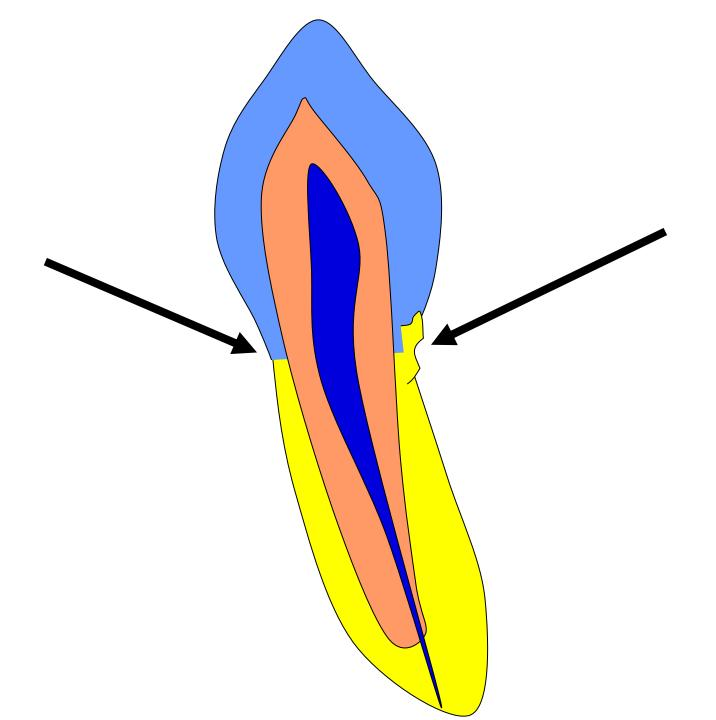

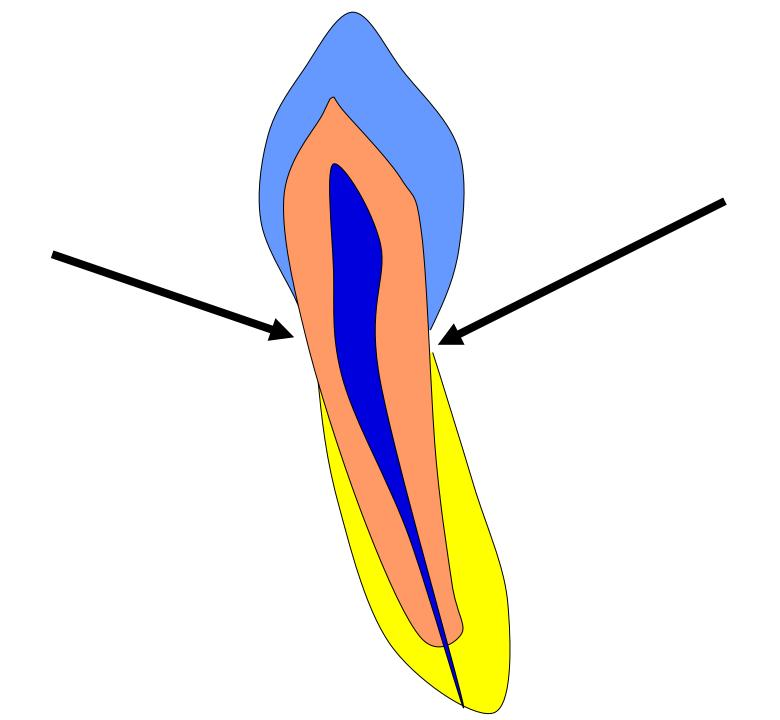

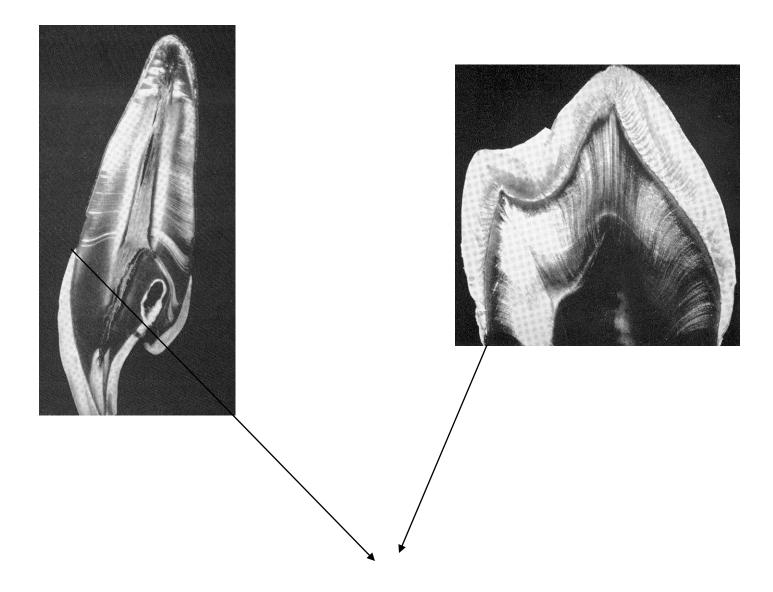

Sklovina v cervikální oblasti

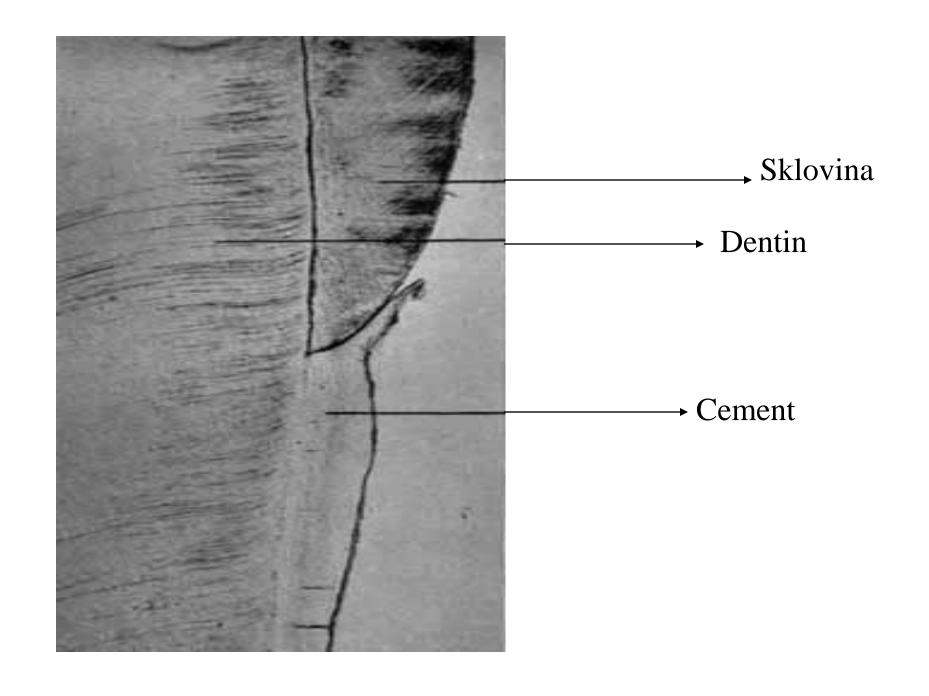

## **Anatomical and clinical crown**

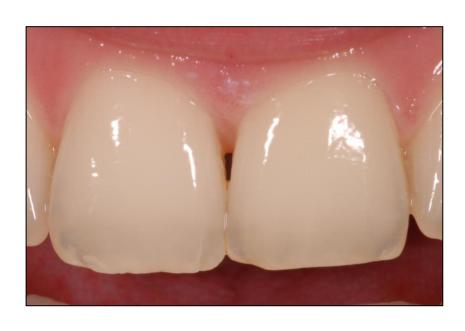

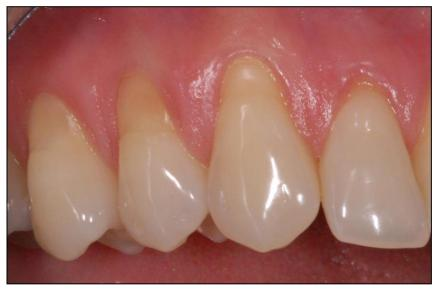



#### **Cervical** area

- ➤ Special arrangement of hard dental tissues
- ➤ Caries danger area
- ➤ Gingiva in close proximity
- Special loading by elastic deformation of dental crown by occlusal loading.



# **Exposure of dentine in cervical** area





Tubular liquid Odontoblast Nerv

Hot

Cold
Dessication
Osmotic stimuli –hypertonic solution

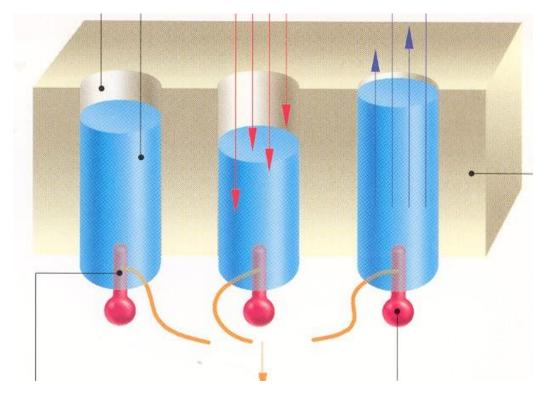

The movement of the tubular liquid – irritation of odontoblasts – transmission on the nerve fibres

Hydrodynamic theory



# Sharp pain on cold



- Cold stimulus –shrinkage of the liquid higher
   pressure extrusion- the liquid flows out pain.
- Warm stimulus expansion of the liquid
   expans the liquid flows towards dental pulp –
   the pain is not so sharp.



# **Dentin exposure**

- Loss of enamel
- Gingival recession
- Combination

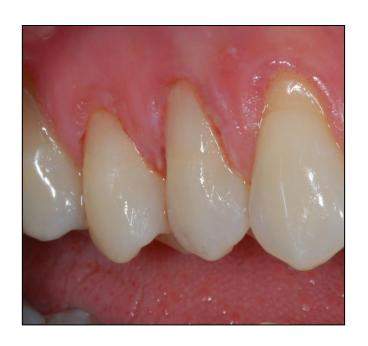



## Loss of enamel

Eroze

– Abraze

Atrice

Abfrakce



#### **Erosion**

 Irreversible loss of hard dental tissue as a consequency of demineralization without participation of microbs. Repeated contact with chemicals of low pH (1-3) is necessary.



# Acidic food and beverages alimentar source of acids

- Fresh fruit (citrus)
- Fresh vegetable
- Food with winegar, marinade pickle
- Dressings with winegar
- Ketchup
- Fruit bonbons



# Acidic food and beverages alimentar source of acids – external sources of acid. Erosion on the vestibular surface

Fruit juice (citrus)

Vegetable juice

Soft deinks

Limonades

Carbonated beverages

Acidic mineral water

Energetic beverages

Isotonic beverages

Vine, sect

Fruit tea



# Internal sources of acid – erosions on oral surface

Gastric acid

Vomitus, regurgitation, reflux

- Anatomic defects (hiat hernia, insuficient function of gastroesophag.sfincter, oesophageal diverticulosis)
- Gastrointestinal disorders (gastroesofageal reflux)
- Anorexia mentalis
- Bulimia nervosa
- Hyperemesis gravidarum
- Alcoholism
- Stress
- Diabetes mellitus
- Chemoterapy
- Peptic cicatrix
- Uraemia



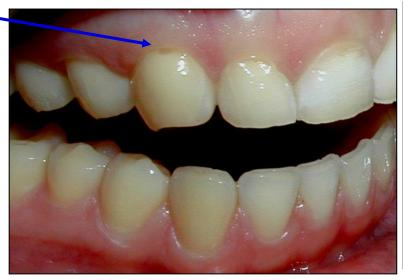

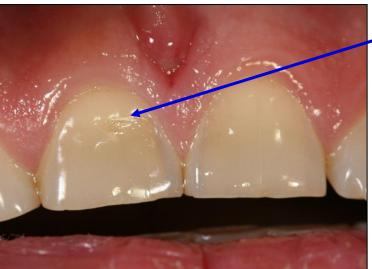

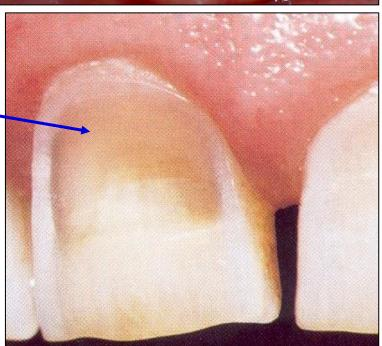

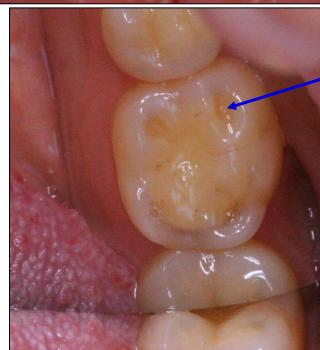

#### **Abrasion**

 Abrasion is a lost of hard dental tissues caused mechanically with some substance or objects. Abrasion is often combined with erosion. Typical location – cervical area of canines and premolars.



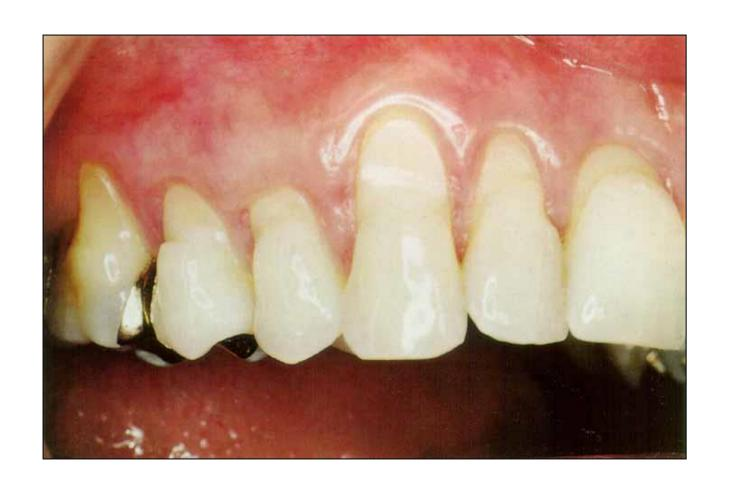



#### **Abrasion**

 Demastication (food), parafunctions (biting of various objects e.g. pencil), toothbrushing (abrasive pastes, hard toothbrushes)



#### **Attrition**

- Loss of hard dental tissues by direct contact of

antagonists. Gritting, bruxism.

#### Reasons:

- Psychogenic factors (stres,anger)
- -Physical effort
- Complicated intermaxillary relationships

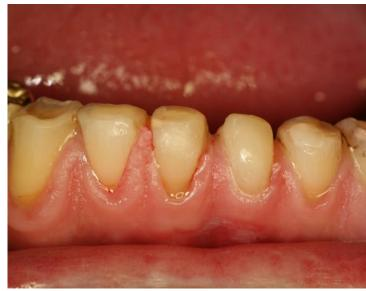





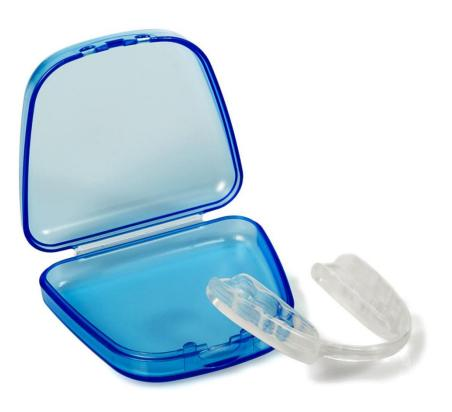



## V-shaped defects

Typical defects V – shaped in cervical area
 Smooth bottom, no pain, teeth with atypical position

(rotation) or atypical loading, sometimes without any reason.

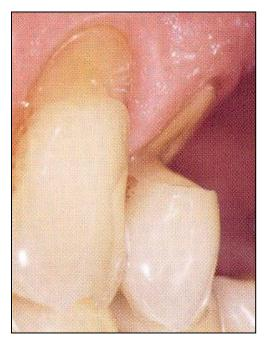



# **Aethiology - abfraction**

#### During the occlusal loading

- elastic deformation of dentin
- enamel looses the support
- fracture of small pieces
- abfraction

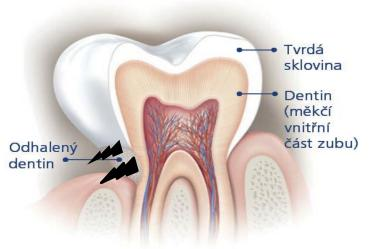

Hard enamel Elastic dentin



#### **Combination of factors**

➤ Abrasive effect of tooth brushes and pastes

It is not tlikely



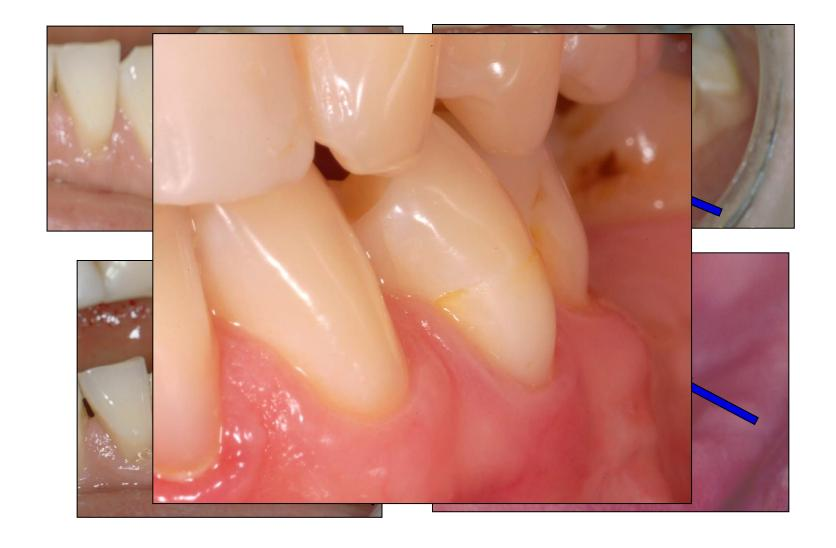



## **Caries**

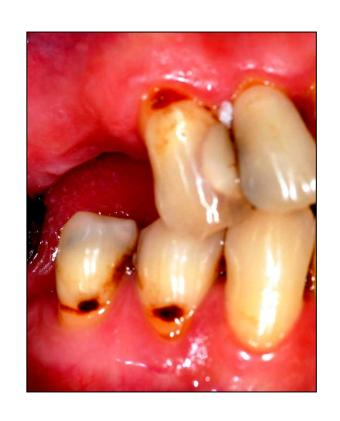

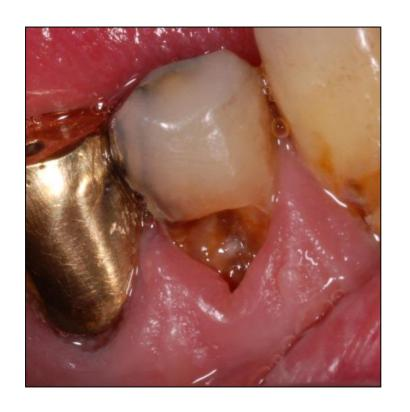



## **Cervical defects – erosion+abrasion**

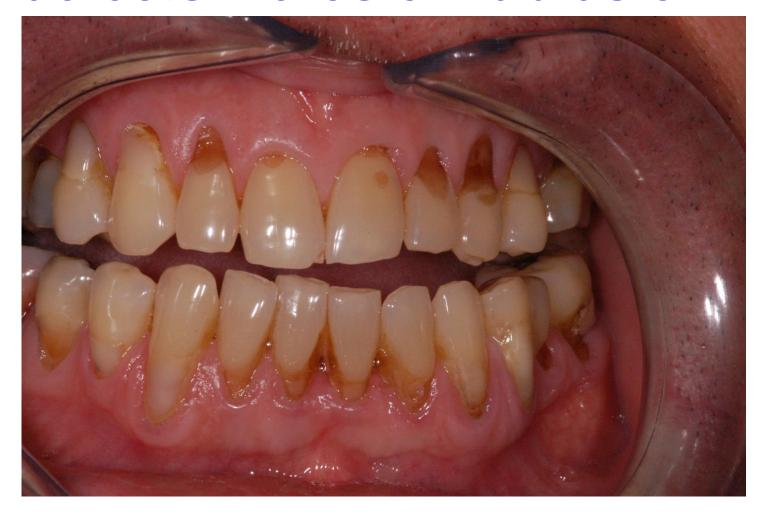



## **Gingival recessions**

- Hard toothbrush
- Horizontal technique
- Toothpaste with high RDA



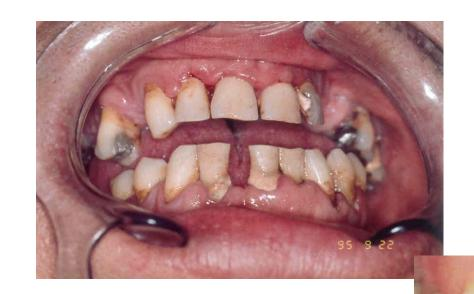



#### lroubalikova@gmail.com

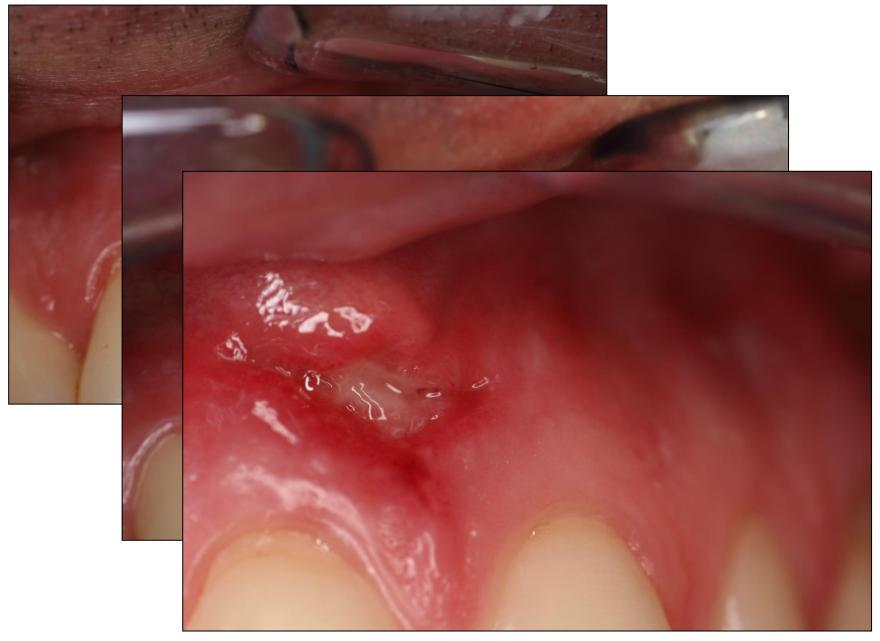

## Recessions

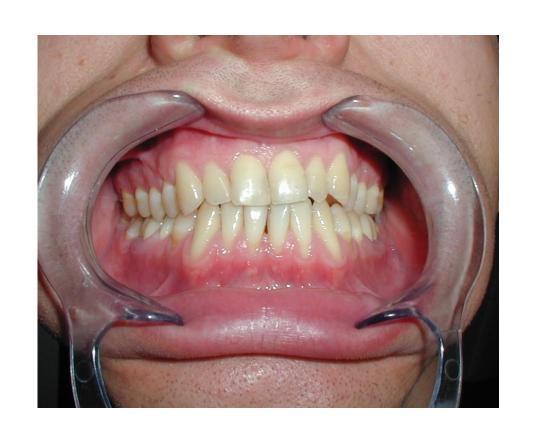

## Strategy of the therapy

- Find the reason

Remove the reason

- Treatment



## Strategy of the therapy of dentin hypersensitivity

#### Physical

- Closure of dentin tubules
- Chemical

Coagulation of proteins in dentin tubules, creation of non soluble complex of calcium, interferention with the sensoric activity.



#### **Fluorides**

Calcium fluoride Precipitates

Fluoride reacts with calcium ions in tubular liquid Reversible

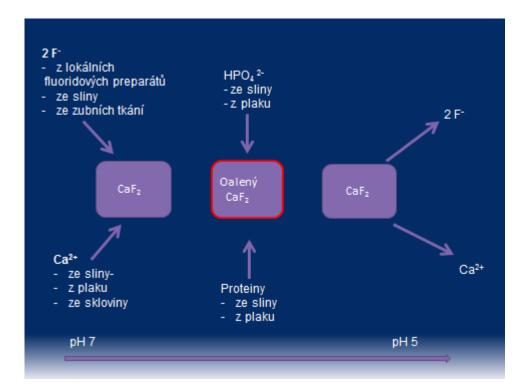



## Fluoride gels

1 g Elmex Gelee obsahuje: aminfluorida mixta 33,19 mg
 (olaflurum 30,32

mg, dectaflurum 2,87 mg), natrii fluoridum 22,10 mg (odpovídá

12,5 mg

fluoridu).



1x týdně



#### Varnishes with fluorides

**Duraphat®** Colgate Oral Pharmaceuticals

Fluor - Protector® Ivoclar Vivadent

n

Flor - Opal® Ultradent

Bifluorid 12® VOCO

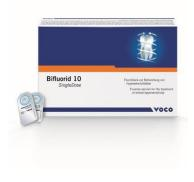



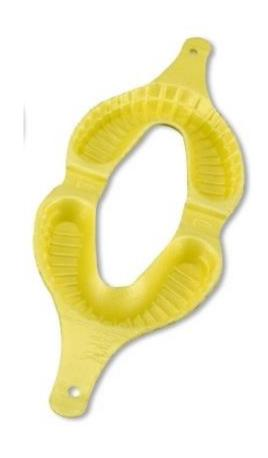





#### Other chemicals

 Potassium oxalate – closure of dentin tubules and depolarization of nerve fibres

Strontium chloride - closure of dentin tubules

Resins – chemicals similar to adhesives: hybrid layer formation.



#### Recaldent

Casein phosphopeptid

Closure of dentin tubules

Tooth Mousse, MI Paste Plus (GC, Japan)





#### **NovaMin**

Syntetic mineral containing natrium, calcium, phosphates, silica particles (sodium calcium phosphosilicat)

In contact with saliva calcium, sodium and phosphates are releasing. Good adhesion to the tooth surfaces and long term remineralization.





## Pro - Argin<sup>™</sup>

- Arginin bicarbonáe complex of aminoacid and calciumcarbonate.
- Good adhesion and closure of dentin tubules.





NovaMin



Pro-Argin

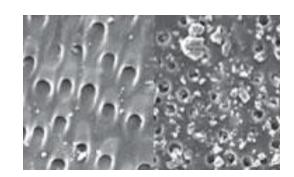

Recaldent

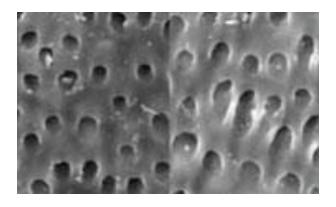

Comparison of NovaMin and other Calcium Phosphate technologies, Dentist. Net

### **CHitoActive**

Chitosan, aminfluorid, stannum fluoride
 Protective film

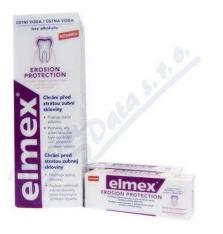





#### **MICROREPAIR®**

#### Hydroxyapatite and zink ions



#### Zink ions:

Activation of hydroxyaatite

Antibacterial effect

Hydroxyapatit

- Support of hard dental tissues
- Effect against halitosis (absorbtion of sulphate compounds)
- Účinný proti halitóze.
- Biorepaire Plus Sensitivity, Biorepair Total Night Protection, Biorepaire Total Plus Protection







## **Hydroxyapatite and fluorides**

– Remin Pro (VOCO)





# Adhesive systems –sealing of dentin tubules

HEMA

Glutaraldehyd

Triclosan

Also precipitation of proteins



## Filling therapy

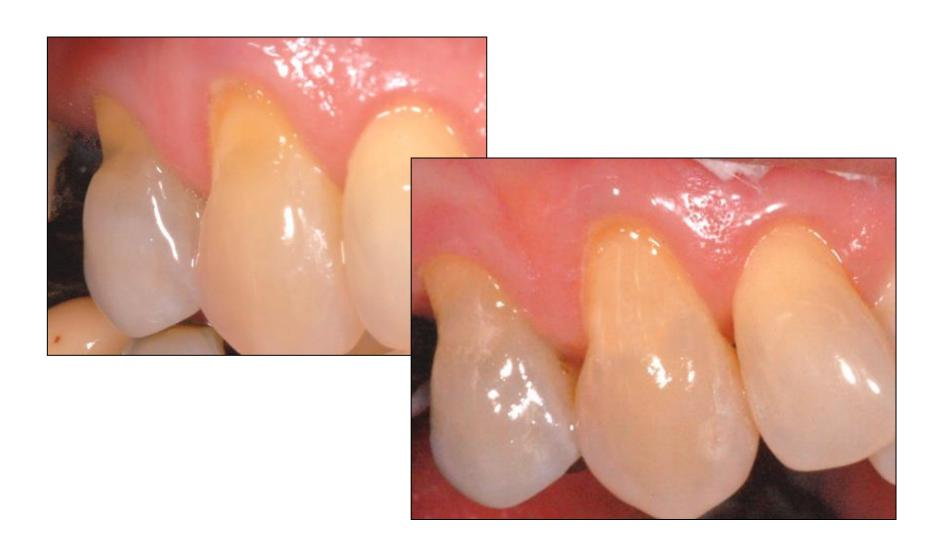



lroubalikova@gmail.com Vega ©Tescan tal Microscopy Imaging

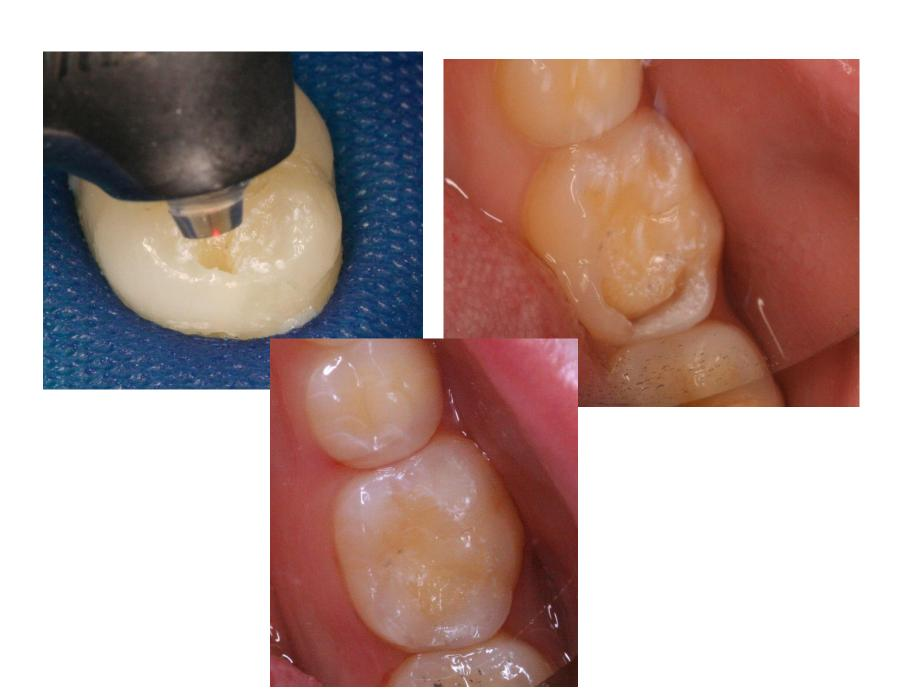



#### Laser

Biostimulation a analgetic effekt, closure of dentine tubuls

– Nd:YAG

Er:YAG

Diodový laser







## Surgical therapy of exposed necks





