Orthodontics

MDDr. David Hrňa david.hrna@fnusa.cz

ORTHODONTICS

Stomatological specialisation dealing with prevention, diagnostics and therapy of irregular tooth position, relationship of dental arches and jawbones

GOALS OF TREATMENT:

- Ideal functional occlusion
- Ideal soft tissue proportions and adaptation
- Ideal jaw, skeletal and dental relationship

Ideal occlusion

- correct relationship of molars
- correct overjet and overbite
- Correct intercuspidation of teeth
- Points of contact are lined in an regular arch
- Deciduous dentition is ended either by a small step or the posterior teeth surfaces are aligned

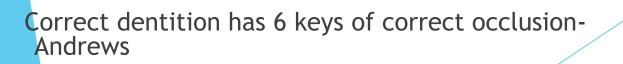

HS

Ideal occlusion

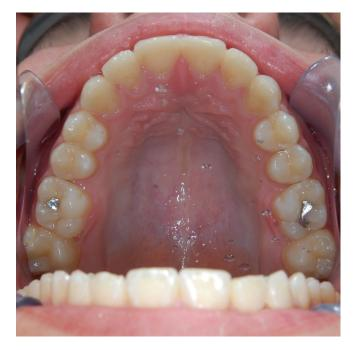

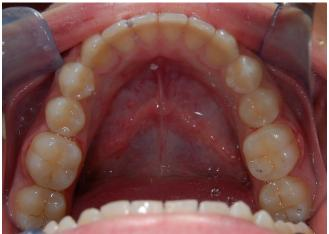

Overjet and overbite

- Upper dental arch covers the lower dental arch in horizontal plane = OVERJET distance between vestibular plane of lower incisor and incisal edge of the upper incisor
- Upper dental arch covers the lower dental arch in vertical plane = OVERBITE - distane between incial edge of lower incisor and incisal edge of the upper incisor

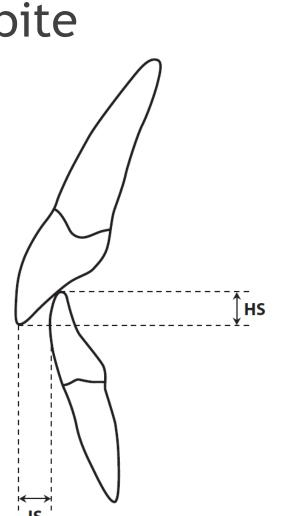

Overjet = IS, Overbite = HS

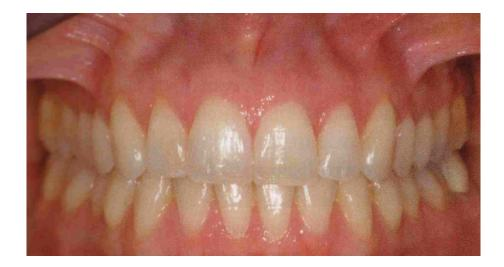

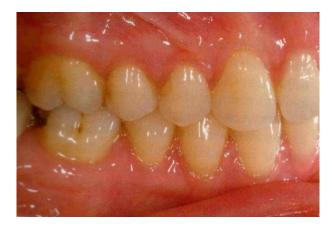

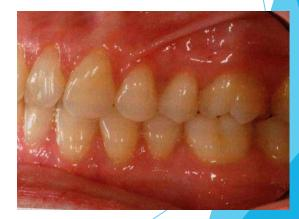



1. Anomalies of single tooth

Inclination - tooth tipping mesially, distally,

vestibular =protrusion, oral=retrusion, vestibular, lingual, palatal eruption

Vertical anomalies - supraocclusion, infraocclusion

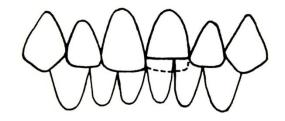



Protrusion x Retrusion

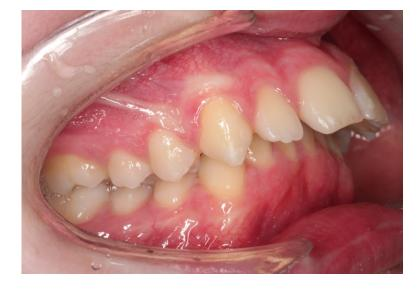

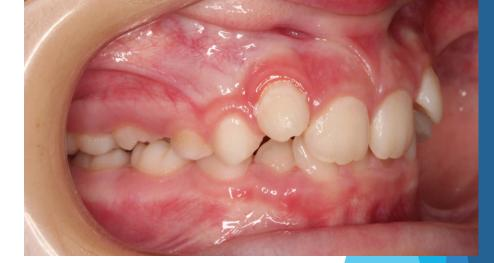

Protrusion

Retrusion

Supraocclusion

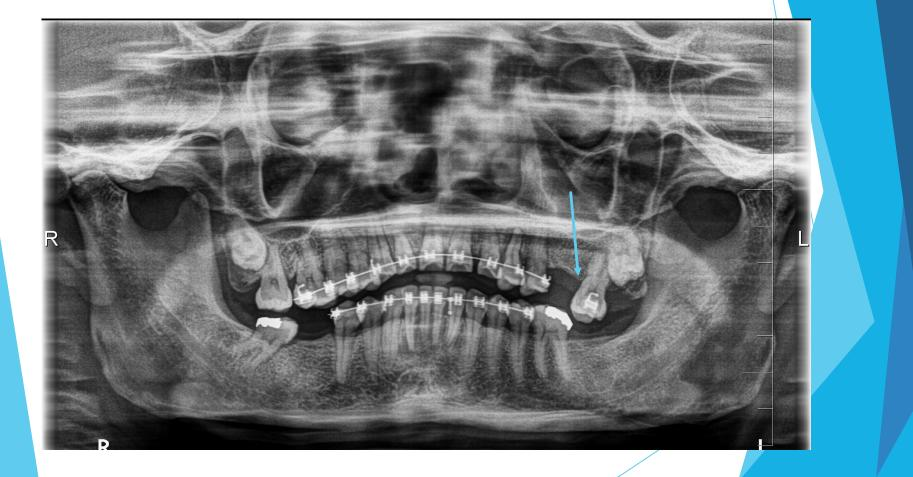

Infraocclusion

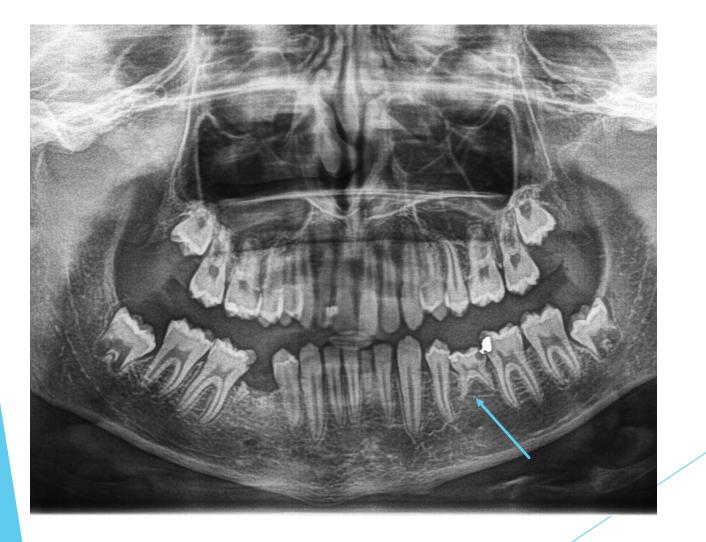

1. Anomalies of single tooth

Nonocclusion - buccal, lingual, palatal

upper teeth are not in contact with lower teeth

Transposition - change of sequence of teeth in one arch, eg. the canine and first premolar or canine and lateral incisor



1. Anomalies of single tooth

Rotation - mesial, distal

Impacted teeth - the teeth is developed, but not erupted, most often: wisdom teeth, upper canine Ankylosis, reinclusion

Hyperodontia - the number of permanent teeth is higher [supernumerary teeth, most frequently- mesiodens, upper incisors]

Hypodontia - the correct number of teeth is reduced because some teeth are absent due to agenesis of their germs [most frequently- upper lateral incisors, third permanent molars, premolars]



Rotation

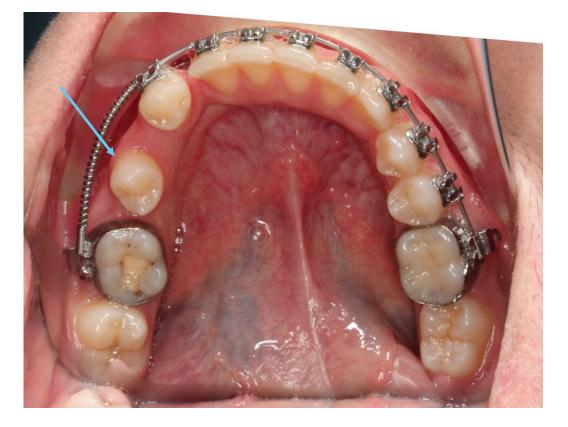



Hypodontia

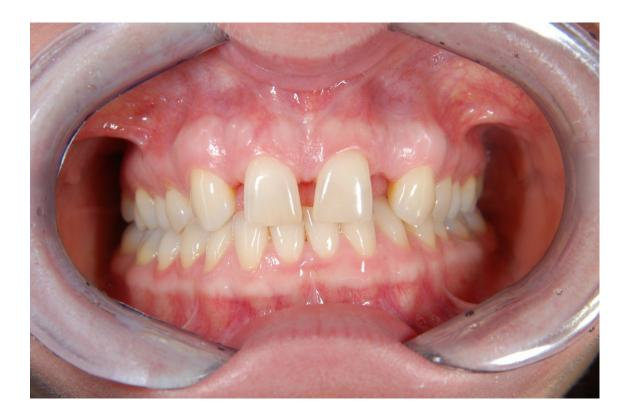



Hyperodontia

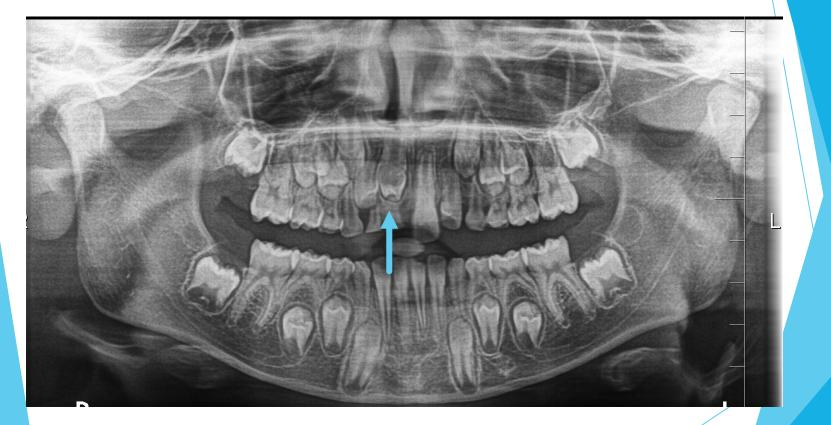



Impacted tooth

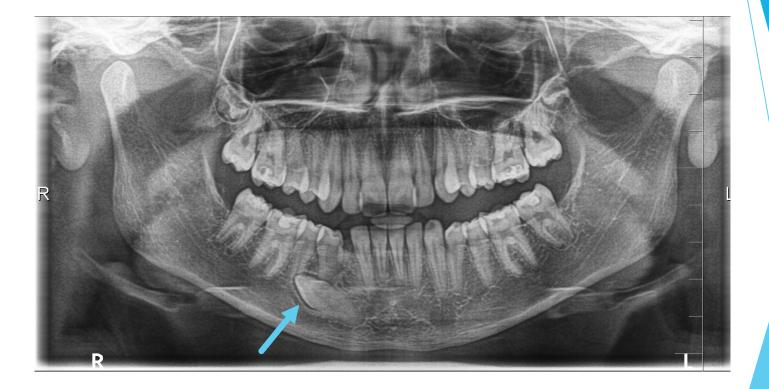



Palatal eruption

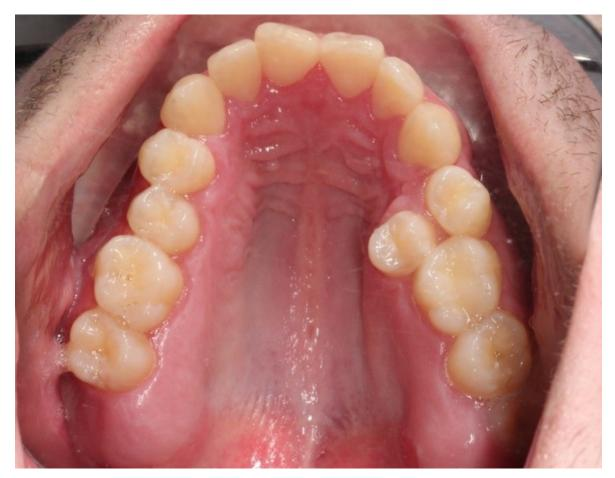

 Palatal eruption of the upper second premolar



Palatal eruption

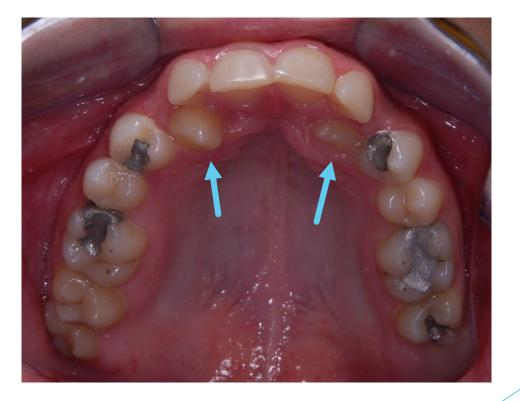



Vestibular eruption

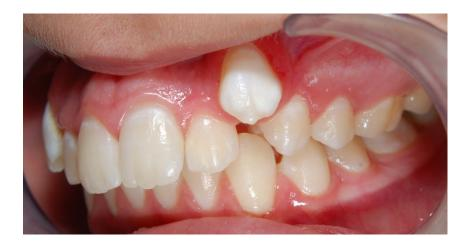

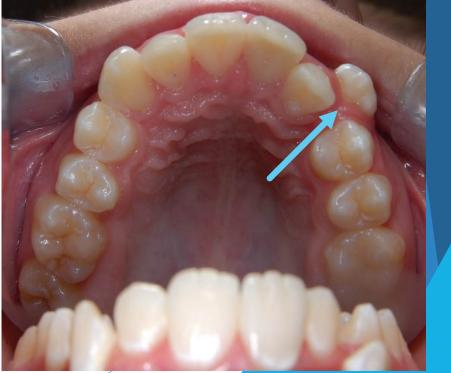

Anomalies of the shape of teeth

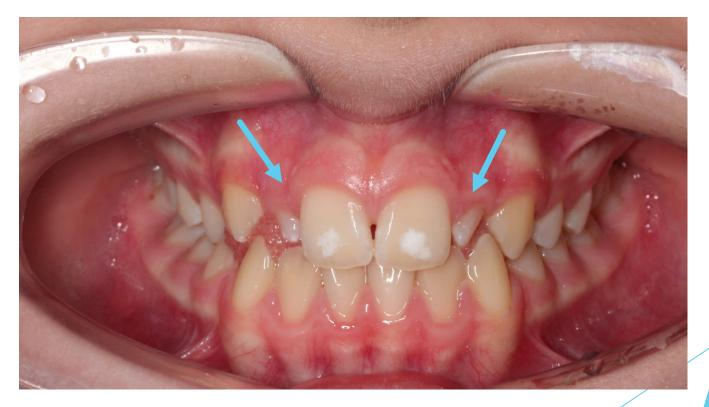

Peg teeth - lateral incisors



2. Anomalies of groups of teeth

- groups of teeth are in irregular position

Protrusion, retrusion

Anterior cross bite- is in the frontal part lower tooth is more anteriorly than the upper tooth

Protrusion with deep bite

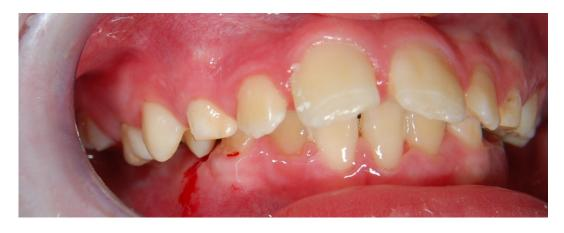

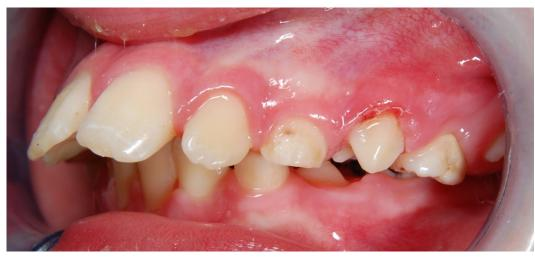



Inverted bite

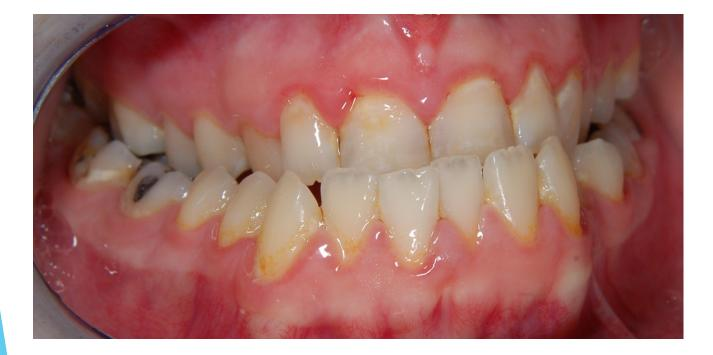



2. Anomalies of groups of teeth

Cross bite - in lateral part the buccal cuspids of lower molars are more buccaly than the in the intercuspidal line



Open bite - negativ overbite

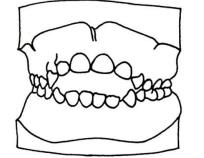



Cross bite

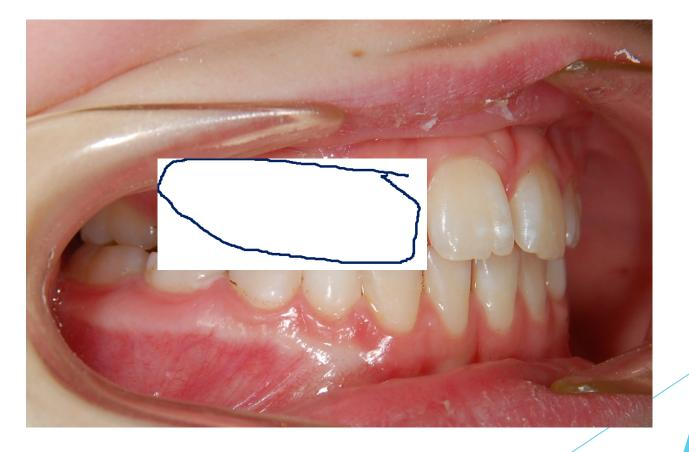



Open bite

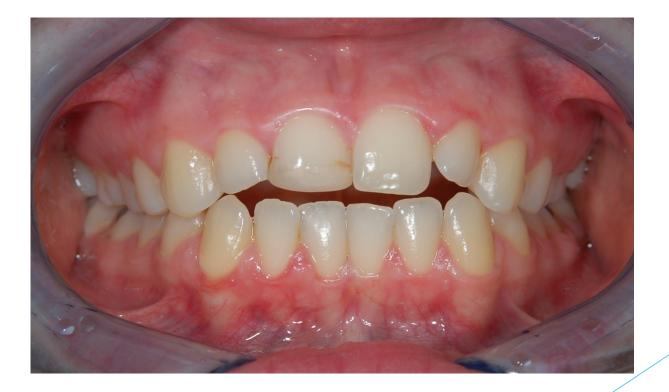



2. Anomalies of groups of teeth

Deep bite - the overbite is increased, the upper incisors cover more than the incisal third of the lower incisors
 Spacing, diastema

Crowding - primary, secondary, tertiary



Deep bite

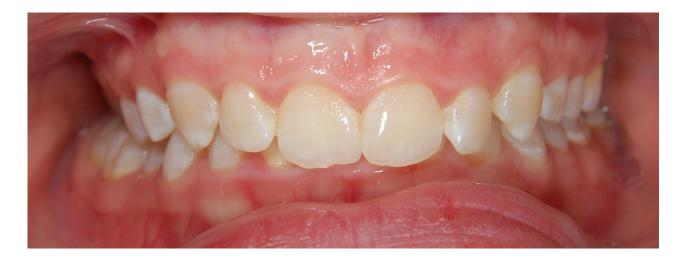



Crowding

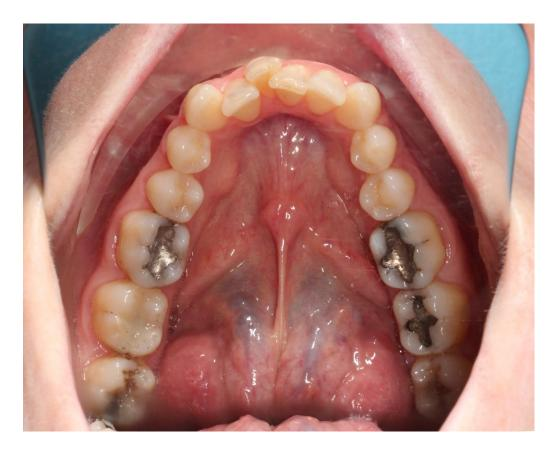



3. Anomalies of the relationship of dental arches = Angles classification

Class I . normoocclusion

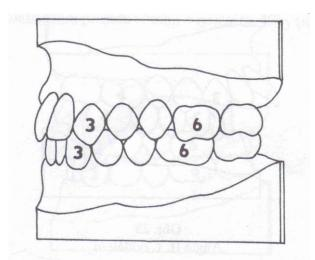

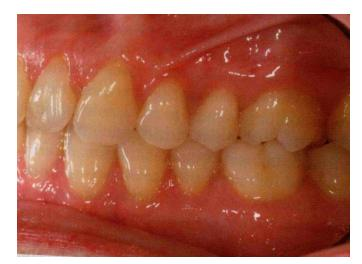



Angle I

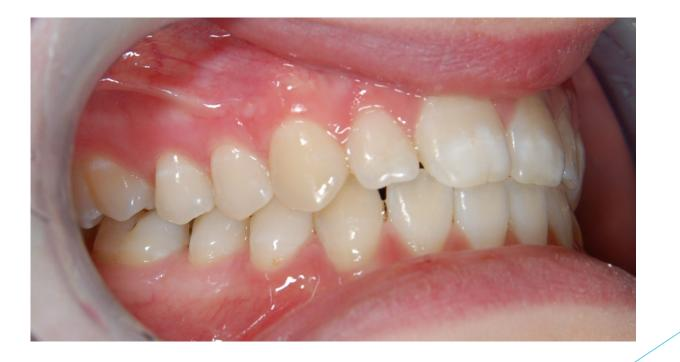



Class II : distal occlusion

- with protrusion of upper incisors
 - with retrusion of upper

incisors

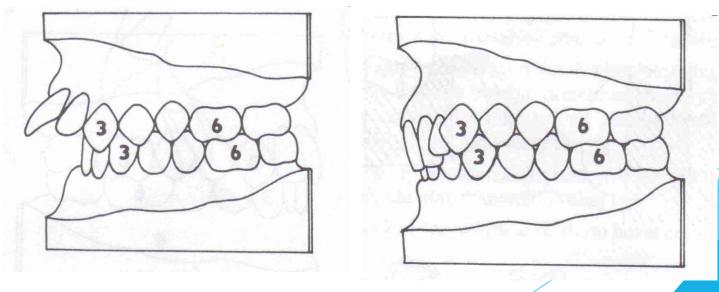



Angle II

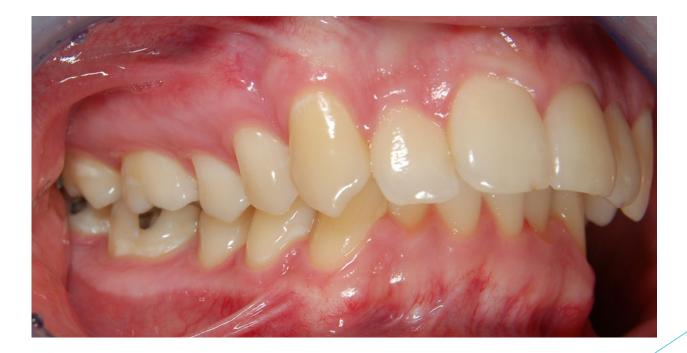



Class III : mesial occlusion

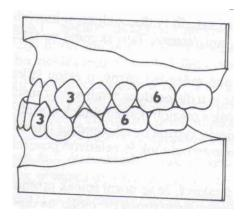

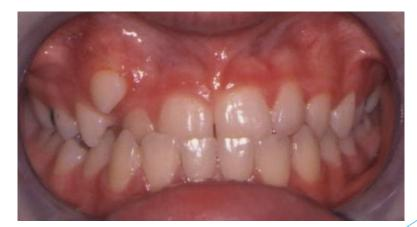



Angle III

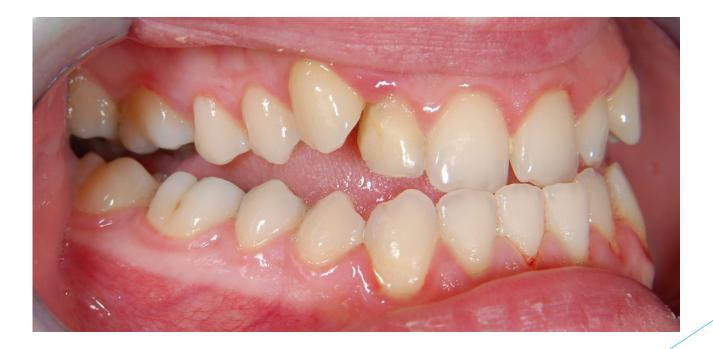



4. Anomalies of position, size and relationship of the jaws-bones





1 - Juist of



4. Anomalies of position, size and relationship of the jaws-bones
Skeletal class I : relationship of jaws without any deviation

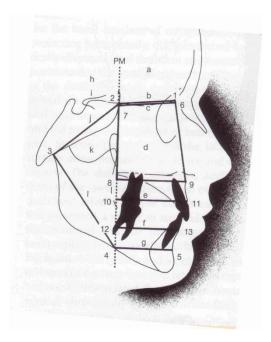



Skeletal class II: the lower jaw is more distally to the upper jaw (small lower jaw, large upper jaw)

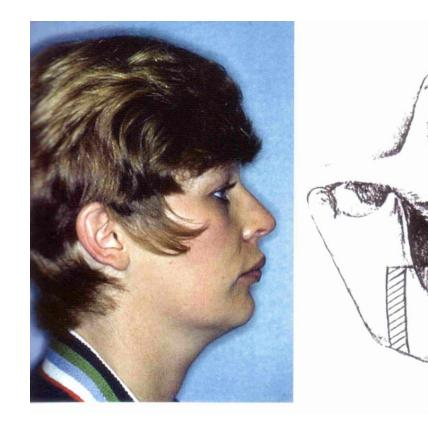



LAPE

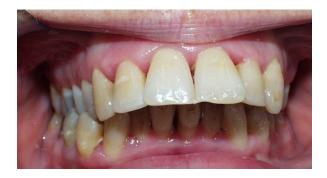

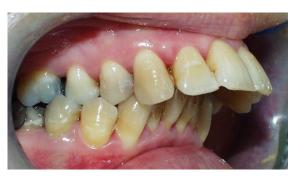

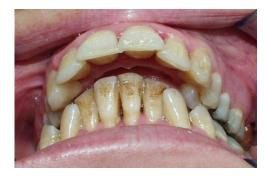

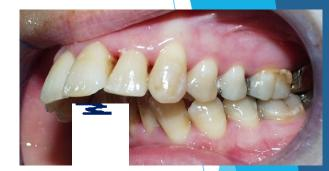

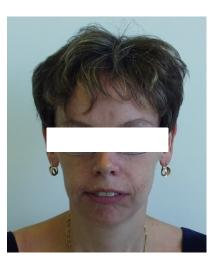

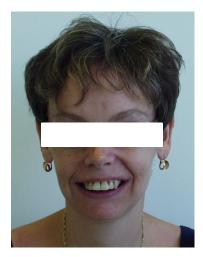





Skeletal class III: the lower jaw is ventral to the upper jaw (progenia - large mandible, pseudoprogenia - small maxilla)

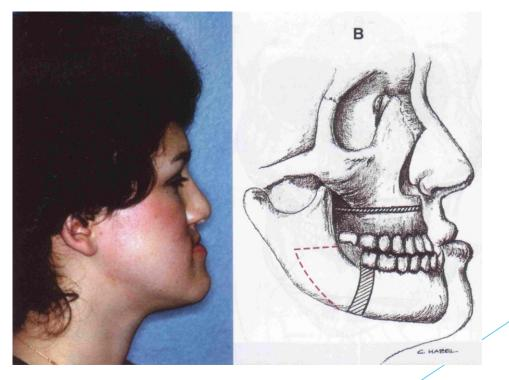







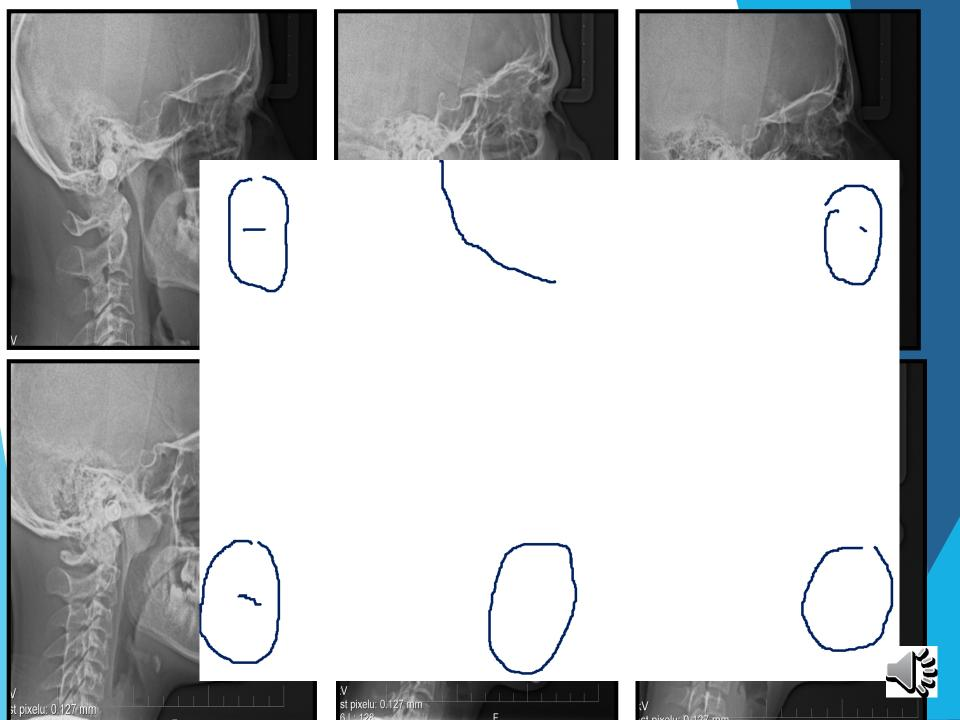

1. ANAMNESIS

a] Family anamnesis

- dental problems of parents
- orthodontic anomalies of parents
- genetic health problems



1. ANAMNESIS

b] health anamnesis of the patient

- medicaments
- allergies
- facial and dental injury
- contagious disease



1. ANAMNESIS

<u>c] special anamnesis of the patient</u>

- frenulectomy
- adenotomy
- habits
- mouth breathing



2. CLINICAL EXAMINATION

a] extraoral examination

- profile [convex, concave, straight]
- face symmetry
- temporomandibular joints



2. CLINICAL EXAMINATION b] intraoral examination

- Status of dentition, caries, fillings
- Anomalies of the relationship of dental arches
 Angles classification
- Overjet, overbite
- Status of oral soft tissues, frenulum
- Functional examination, centric occlusion
- hygiene



3. MODEL EXAMINATION

- space analysis, discrepancy
- arch form
- dental anatomy
- intercuspidation



4. RADIOGRAPHS

a] Panoramic

- -detection of congenital absences of teeth
- -detection of supernumerary teeth
- -evaluation of the dental health of the permanent teeth
- -assessment of trauma to the teeth after injury
- -determination of dental age of the patient
- -calculation of root resorption
- -condyles



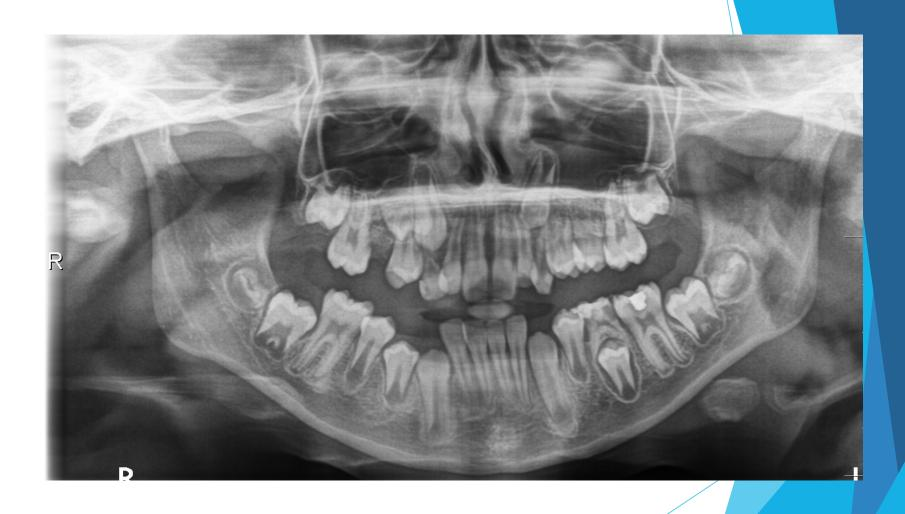



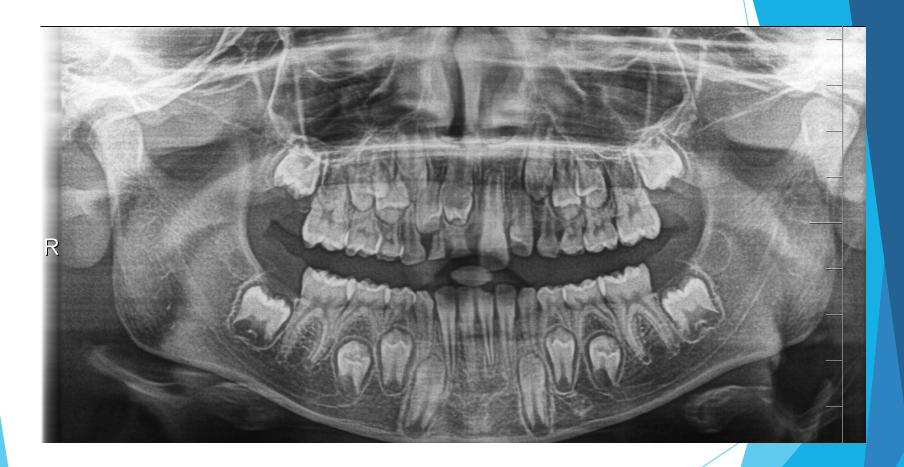



4. RADIOGRAPHS

b] Cephalometric radiographs

- evaluation of craniofaciodental relationship
- assessment of the soft tissue matrix
- determination of mandibular position
- prediction of growth and development
- detection of skeletal age



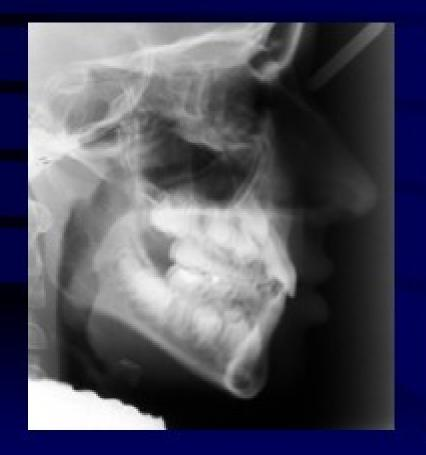

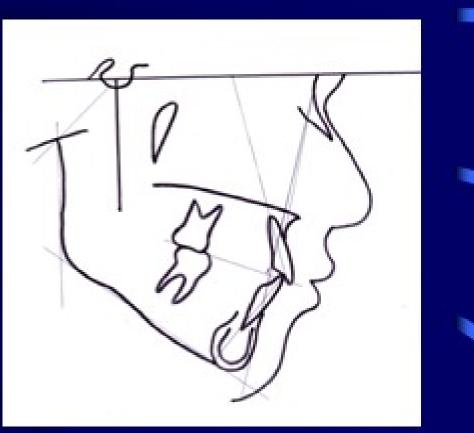



```
N - nasion (1)
S – sella (2)
a – articulare (3)
Me – menton (6)
Po – pogonion (7)
SpA – spina nasalis ant. (9)
SpP – spina nasalis post. (10)
A – bod A (11)
Is'- apex (12)
Is – incisale superius (13)
Ii – incisale inferius (14)
Ii´- apex (15)
B – bod B (17)
Go – gonion (kontr. bod: 1. a-4,
Gn – gnation (konstr. bod: 1. N-
Po, 2. ML)
```

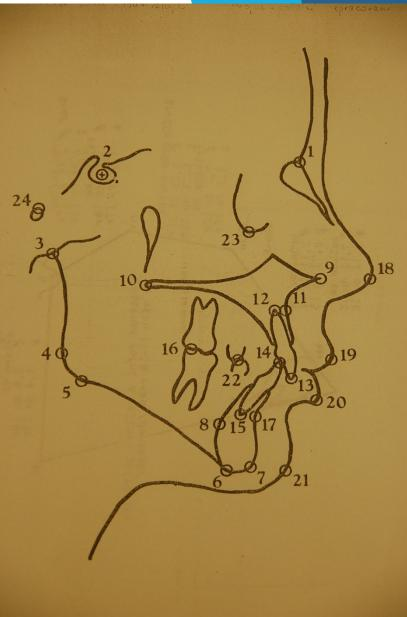



Cephalometric analysis

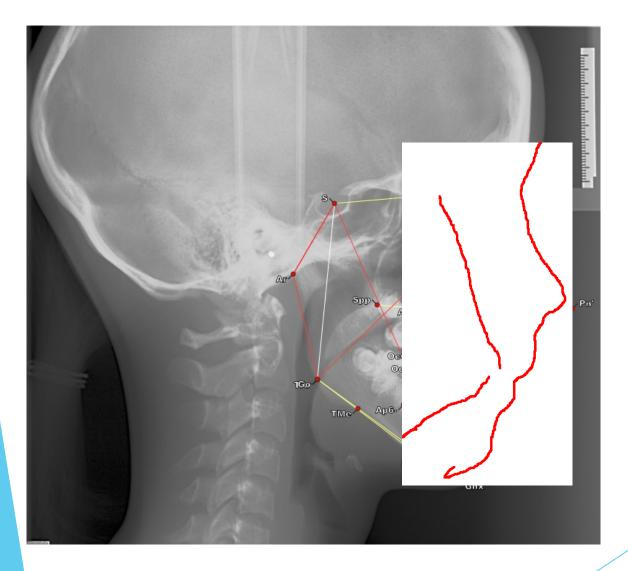



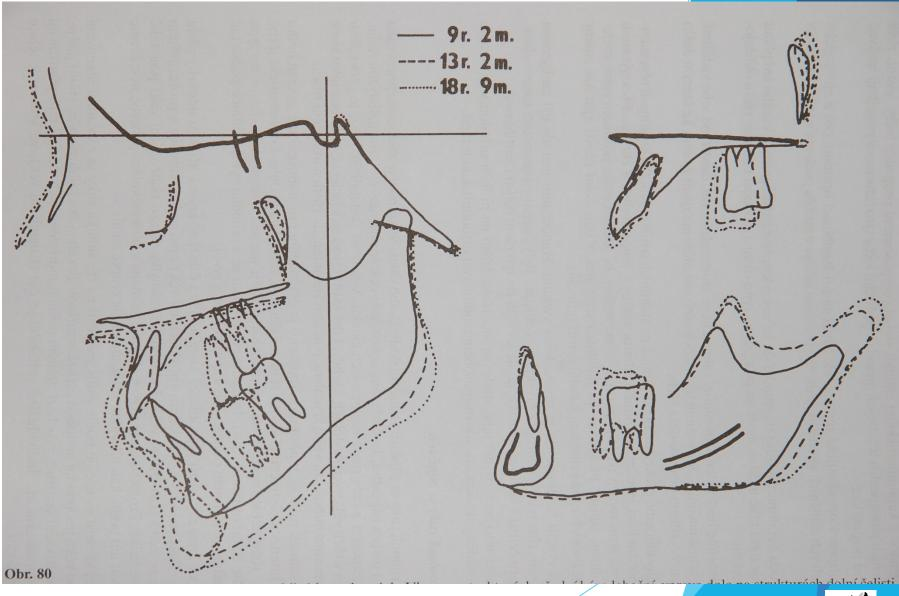

J.

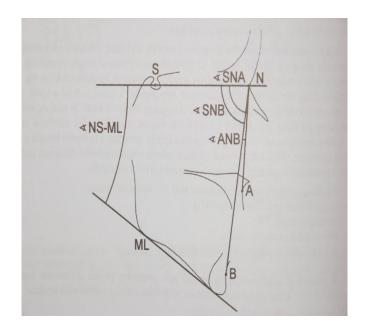

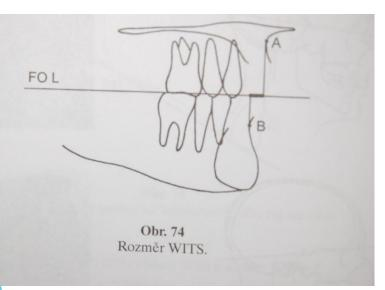



► ANB (-1° to +5°)

► WITS (-2 to +2mm)



Skeletal class I

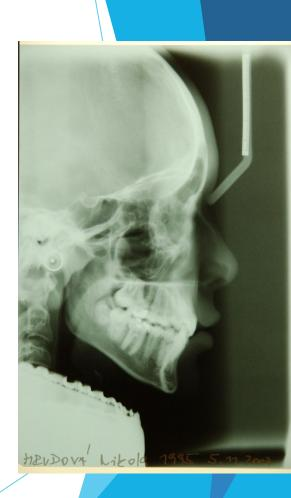



Skeletal class II

with protrusion of incisors

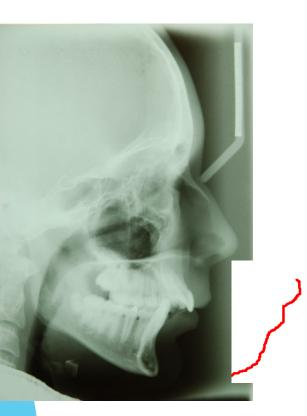

with retrusion of upper incisors

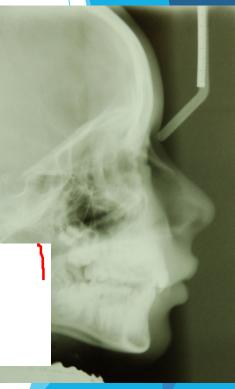



Skeletal class III



4. RADIOGRAPHS

c] Other radiographs

- Bitewing caries detection
- Hand wrist detection of skeletal age
- Computer tomography -CT scan [impacted tooth, ankylosed tooth, difficult skeletal anomalies
- Digital imaging computer generated model reconstructed from the initial imaging data



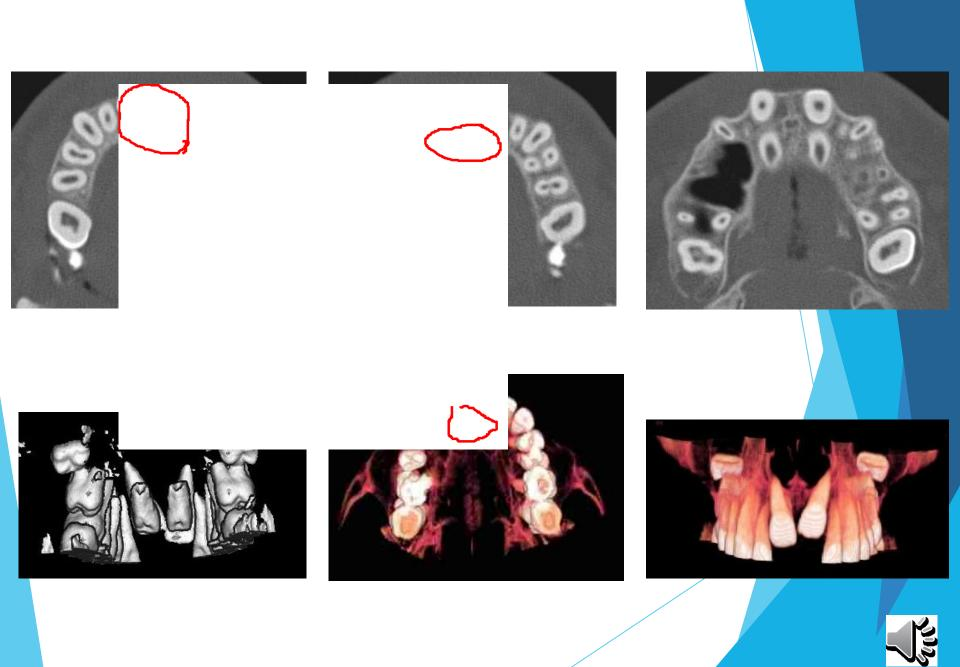

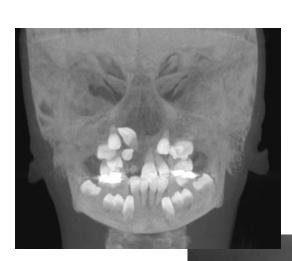

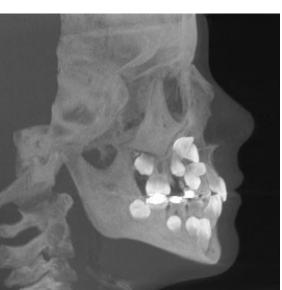

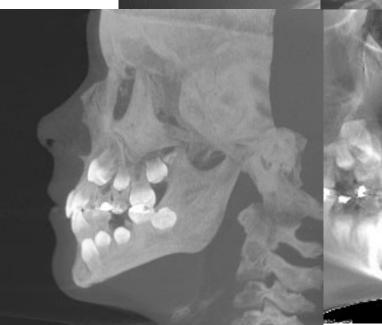



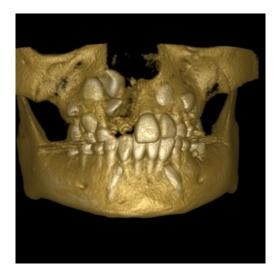

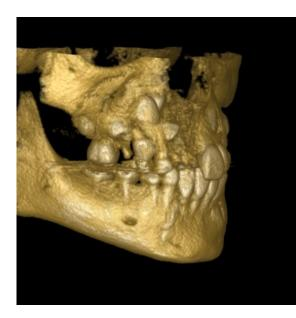

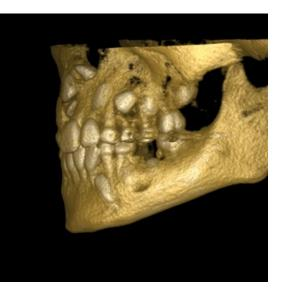

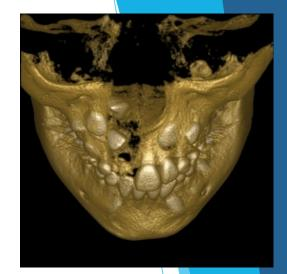

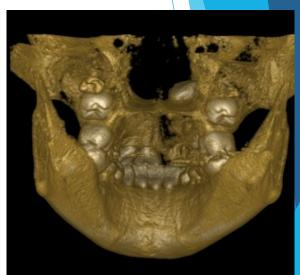



5. PHOTOGRAPHS

- extraoral photographs frontal
 - profile
 - smile
- Intaoral photographs frontal teeth
 - right and left side
 - upper and lower

arch



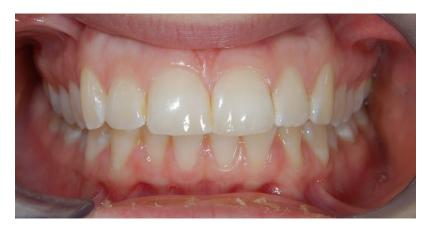

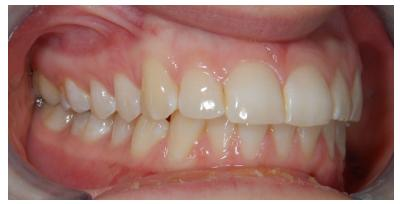

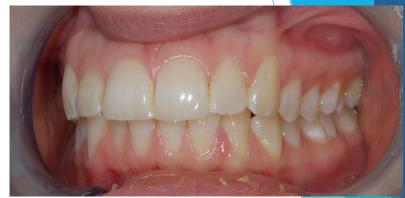

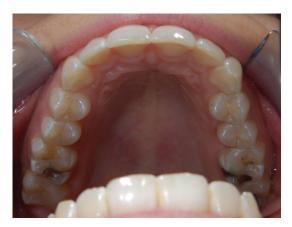

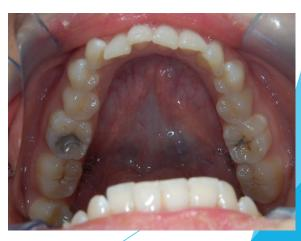





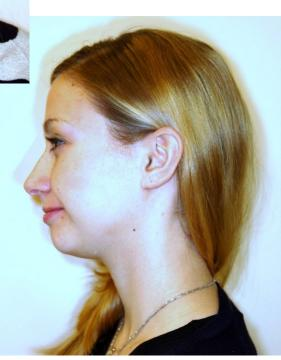





Ideal set of teeth can be seen in aprox. 25% of population

40% need treatment

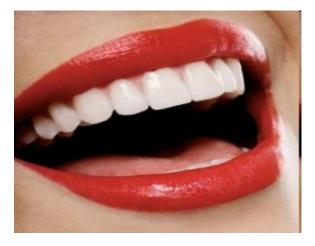

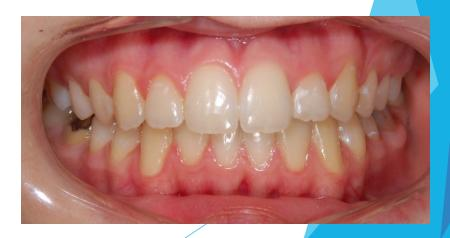



Malocclusion is a manifestation of genetic and environmental interaction on the development of

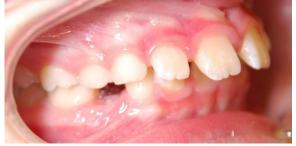

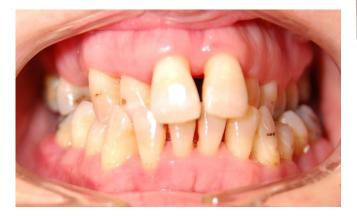

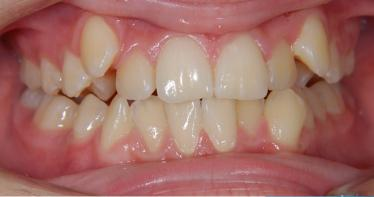



The etiological factors:

- 1. genetic influences
- 2. prenatal factors
- 3. postnatal, environmental influences



Hereditary are mainly:

- Shape and size of tooth
- Teeth number
- Shape and size of jawbones
- Time of teeth eruption
- Time and type growing jawbones



Mainly hereditary anomalies:

- -True mandibular progenia
- -Skeletal open bite
- -Skeletal deep bite
- -Primary crowding
- -Skeletal class II and III
- -Hypodontia, hyperodontia
- -Deep bite with retrusion of incisors
- -Retention or impaction of teeth
- -clefts



Mainly hereditary anomalies- mandibular prognatism in the Hapsburg family







Mainly hereditary anomalies - skeletal class III

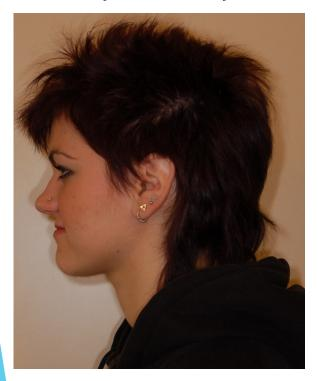

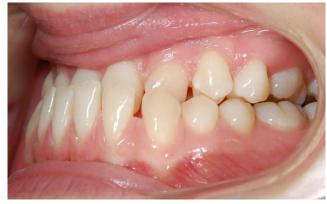

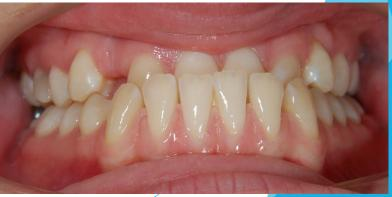



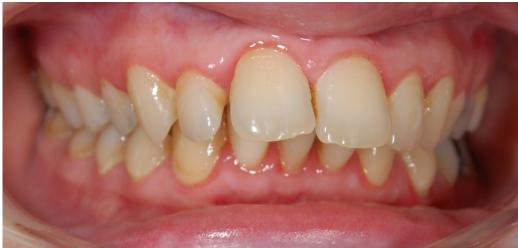

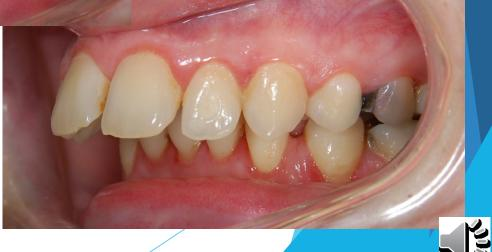

Mainly hereditary anomalies - skeletal deep bite

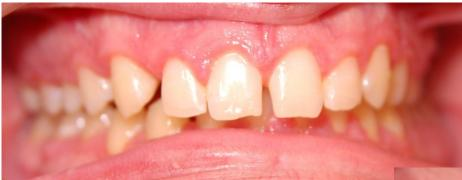

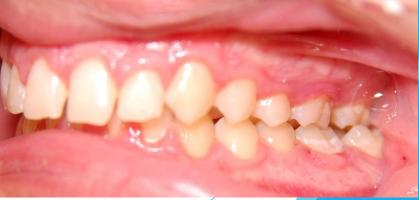



Mainly hereditary anomalies- skeletal open bite

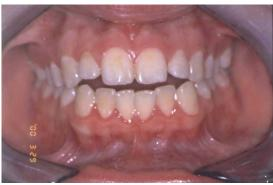

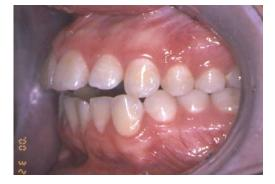

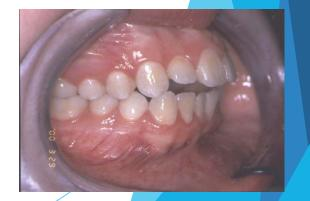



Mainly hereditary anomalies - primary crowding

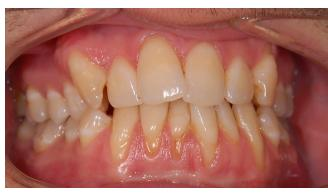

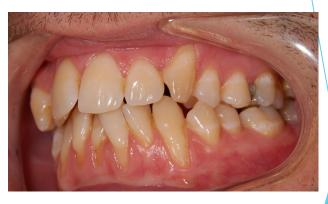

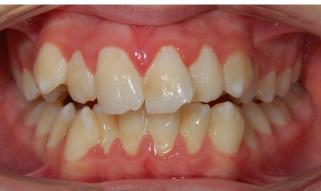

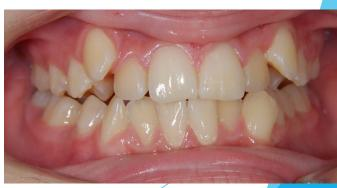



Mainly hereditary anomalies- hypodontia

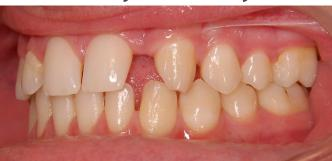

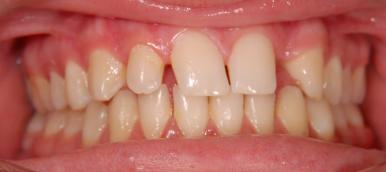

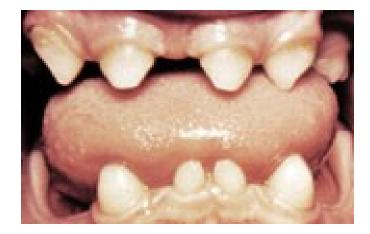



Mainly hereditary anomalies- hype

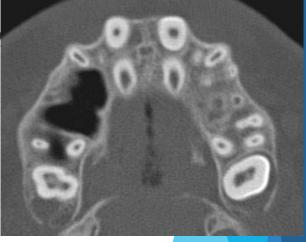

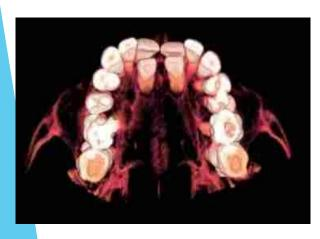

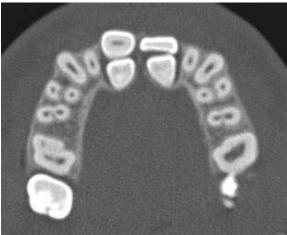

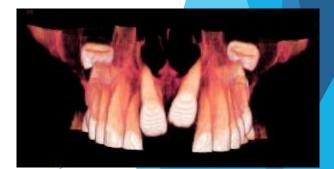



hyperodontia



2. Prenatal factors

A.- teratogens

influence of physical, chemical and infectionals effects during gravidity- if acting in critical time



A.- teratogens affecting dentofacial development

Teratogens

Effect

Aspirin, Valium Cigarette smoke[hypoxia] Cytomegalovirus Ethyl alcohol 6-Mercaptopurin Rubella virus Thalidomide Toxoplasma X-radiation Vitamin D excess cleft lip and palate cleft lip and palate microcephaly, hydrocephaly central mid-face deficiency cleft palate microftalmia, cataracts hemifacial microsomia microcephaly, Hydrocephaly microcephaly premature suture closure



____Clefts lip_and palate____

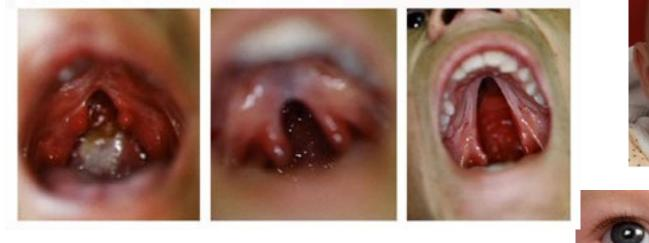

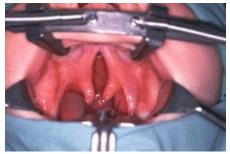

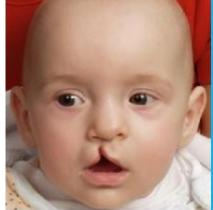

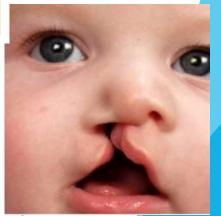



► 3. Postnatal influences

- <u>Trauma</u> undiagnosed fractures of the mandibular condyles can cause disorders of the growth of the mandibular ramus =asymmetry
- Hormonal disorders growth hormone deficiency, thyroid hormone deficiency - can contribute to the origin of acquired anomalies



Orthodontic treatment Objectives of orthodontic treatment

Aesthetics

- Treatment of impacted teeth
- Prevention of dental injuries
- Before prosthetic treatment
- Decay prevention
- Prevention and treatment of chewing malfunction and jaw joint disorders



Methods of orthodontic treatment

- Orthodontics movement of teeth
- Orthopedic movement effects of growth
- Myofunctional therapy
- Serial extraction, controlled extraction
- Ortho prosthetic treatment
- Ortho surgical treatment



Orthodontic treatment

- 1. Orthodontic treatment by infants
- clefts
- syndromes and defects that complicate nutrition and breathing
- We use individual removable plates



Orthodontic treatment

2. Deciduous teeth

We treat - bite defects inverted bite cross bite - bad habits

We use - removable appliances





Orthodontic treatment

3. 6-9 years [1. phase of mixed dentition]

The best time for treatment :

- cross bite
- inverted bite
- impacted incisors
- diastema more than 3 mm
- big primary crowding

We use : removable appliances small fixed appliances <u>face mask</u> for inverted bite by class III



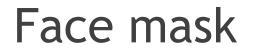

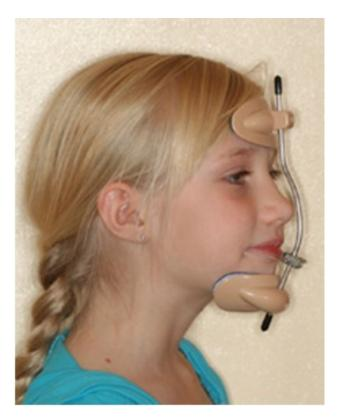

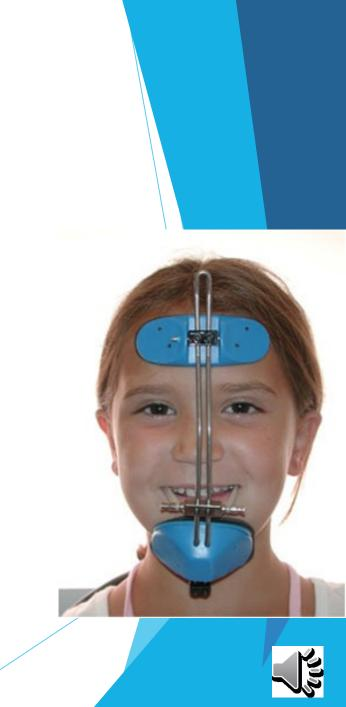

Orthodontic treatment 4. 9-12 year [second phase of mixed dentition]

- Large forming ability of the tissues
- We can use and influence the growth
- Growth mandible from the joints
- We treat: previous untreated anomalies
 - crowding
 - Angle class II div. 1 and 2
 - overjet more than 5 mm
 - deep bite
 - movements teeth after the early loss of teeth and anodontia
 - Controlled tooth eruption
 - Suspected retention of canines, premolars
- The best time for functional appliances
 - removable appliances
 - Small fixed appliances
 - Headgear appliance



Orthodontic treatment5. Permanent teeth

We treat:

- All anomalies, previous untreated anomalies,
- Angle class III
- Crowding
- Open bite, deep bite
- Impacted tooth
- Skeletal anomalies

Adult therapy - periodontics problems, preprosthetic therapy

- problems with TMJ
- bruxism

We use : fixed appliances extraction surgical treatment by big skeletal anomalies



Othodontic treatment

- Removable appliances:
- 1. Active
- 2. Passive
- 3. Functional



Therapy of ortodontical anomalies

Conservativ

orthodontical appliances :

removable

fixed

Surgical

- extraction of teeth
- surgical expositions of crowns of retined tooth surgical movements of maxila, mandible



Active removable appliances

-Treatment of anomalous position of teeth [inclination, rotation of incisors]

-Treatment the dental arch shape

- Individual resin plates
- Active elements : springs, screws, wire bows



Removable active appliances





Removable appliances - active





Removable functional appliances



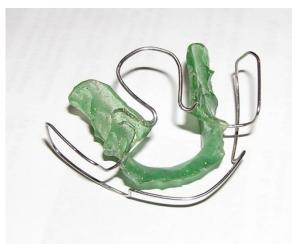

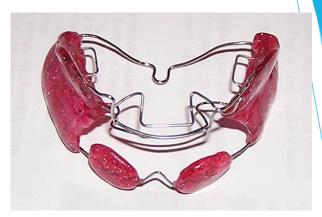

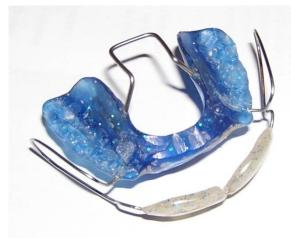



Removable appliances-passive

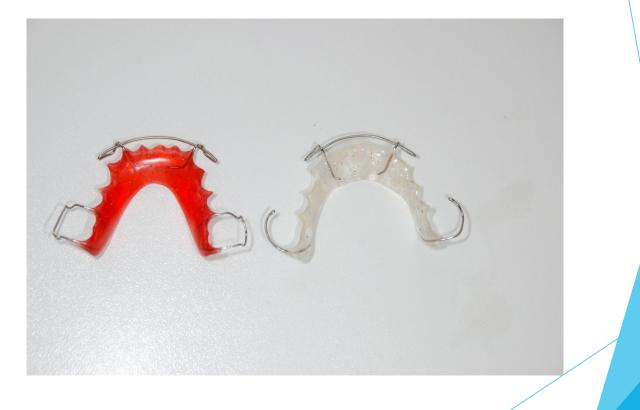



Fixed appliances -History

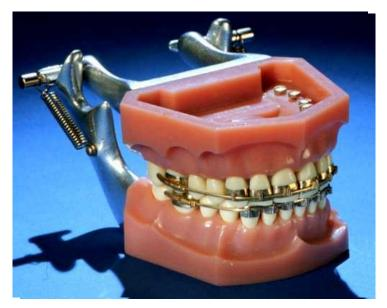

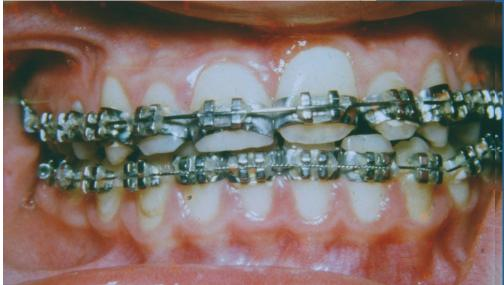



Orthodontics brackets Stainless steel brackets

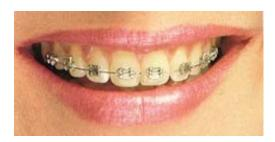

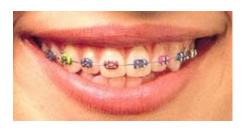

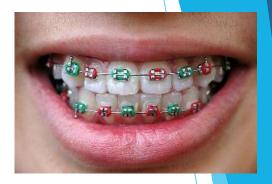

Advantages

- strong, do not crack
 smooth, low profile
 recyclable
 low friction

- price



Stainless steel brackets

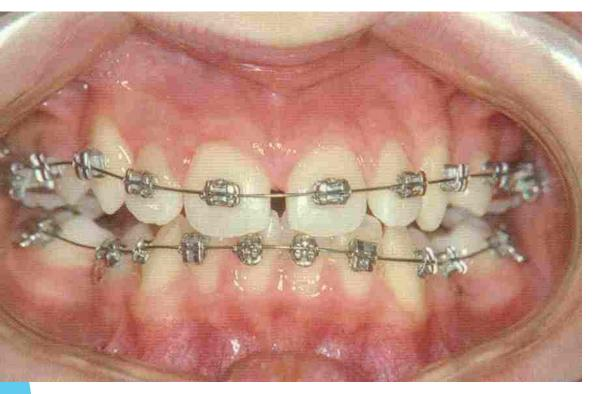



Orthodontics brackets Ceramic brackets

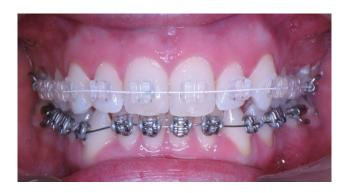

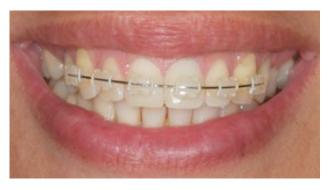

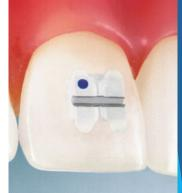

Advantages:

Disadvantages:

- Aesthetics

- repeated bonding problem
 robust

 - crack
 - higher friction (avoid metal slot)
 - price



Ceramic brackets

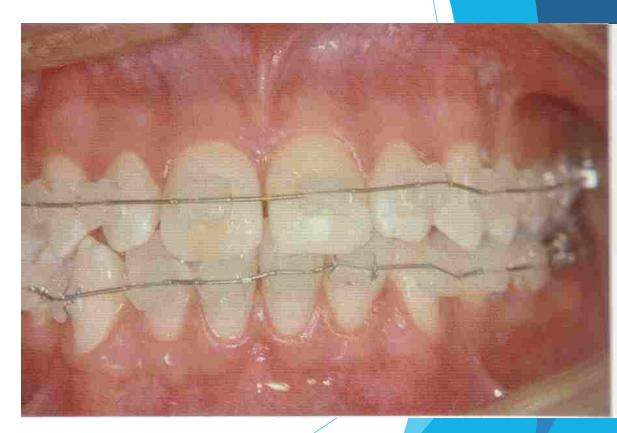



Ceramic brackets

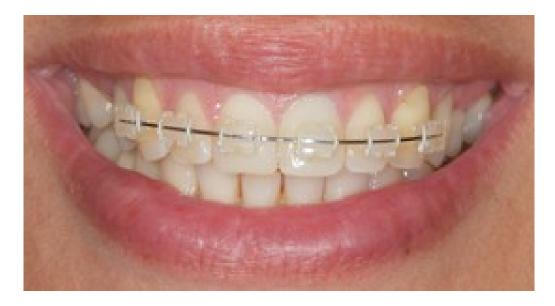



Orthodontics brackets

Sapphire brackets

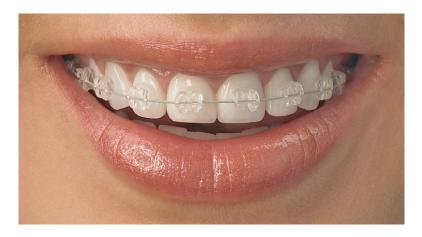

- aesthetic

Disadvantages:

- repeated bonding problem robust

- crack
 higher friction (avoid metal slot)
 price



Orthodontics brackets

Gold-coated brackets



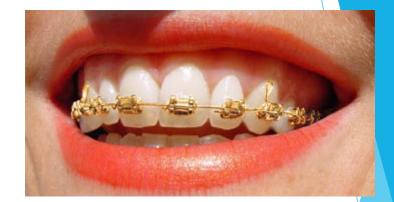

- suitable for allergy sufferers
 strong, do not crack
 smooth, low profile
 recyclable
 Low friction
 Aesthetics

- price



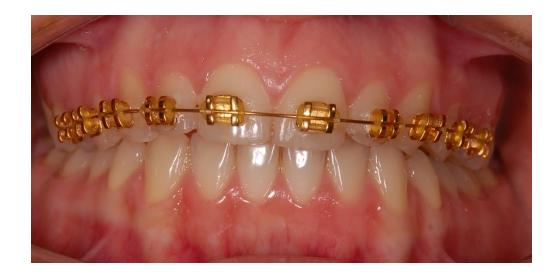

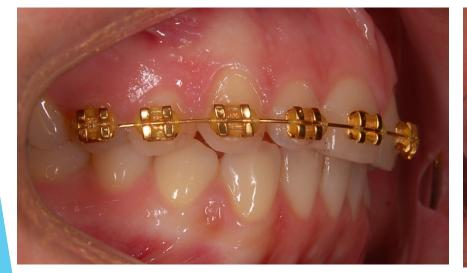

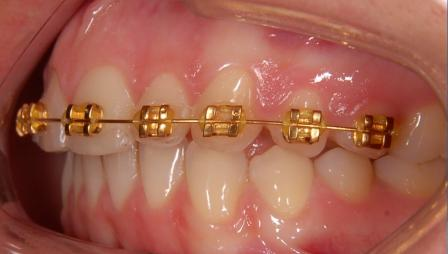



Orthodontics brackets Selfligating brackets - metal and ceramic

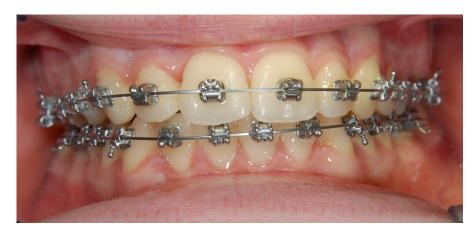

Advantages:

Disadvantages:

types of defects

- not suitable for all

- minimum friction
- low power
- faster treatment
 - Fewer office visits



Orthodontics brackets Lingual brackets - 2D,3D

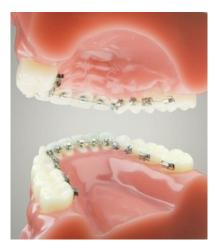

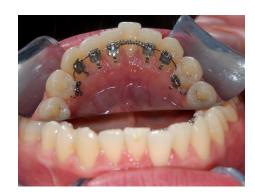

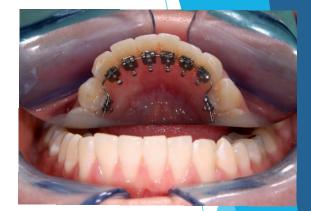

Advantages:

- Aesthetics

Disadvantages:

- unsuitable for all types of defects
 Difficulty hygiene
 (patient discomfort)



Lingual bracket

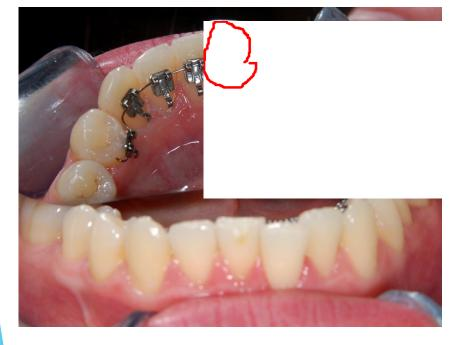

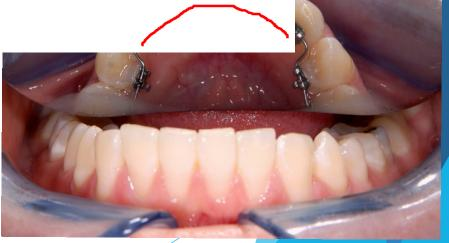



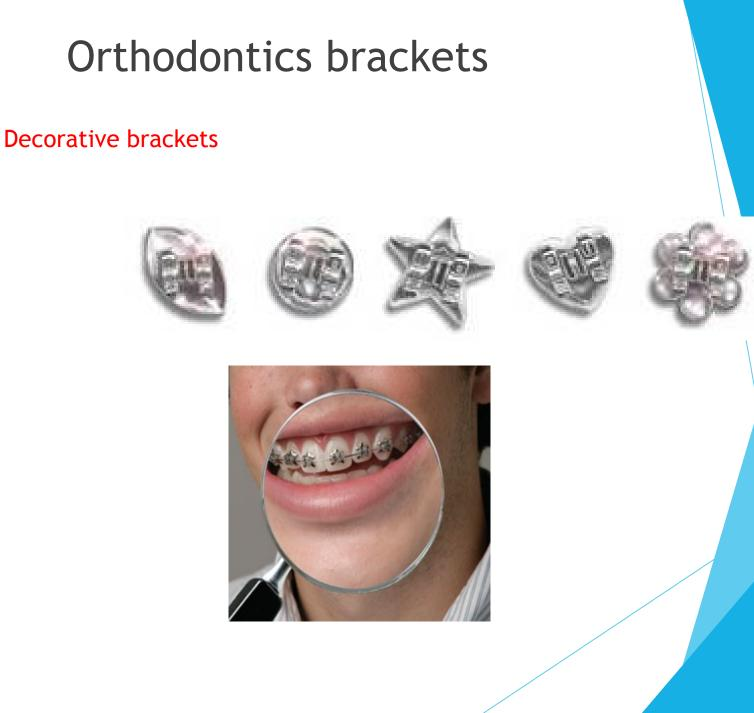





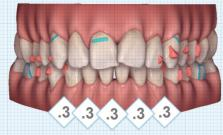

Software

novements, actual treatment results may vary. at and the actual treatment plan are determined by your doctor.

🔆 invisalign®

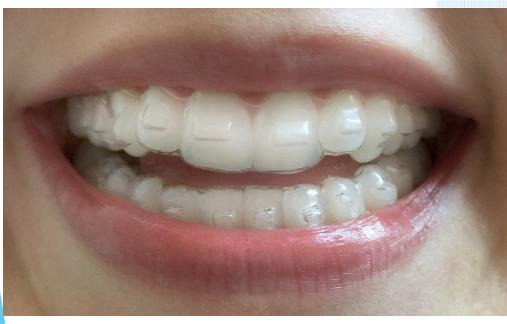



Fixed lingual retainer

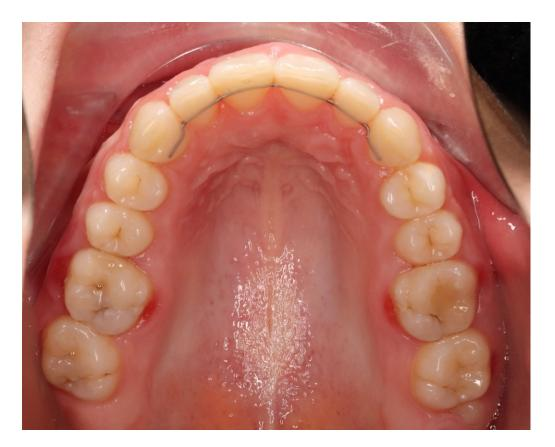



Case 1 – hyperodontia - supernumerrary incisor, cowding









Case 1

before

after treatment

Treatment - fixed appliance - 11 months
 Retention - removable appliance



Case 2 – hyperodontia – supernumerrary 2 incisors





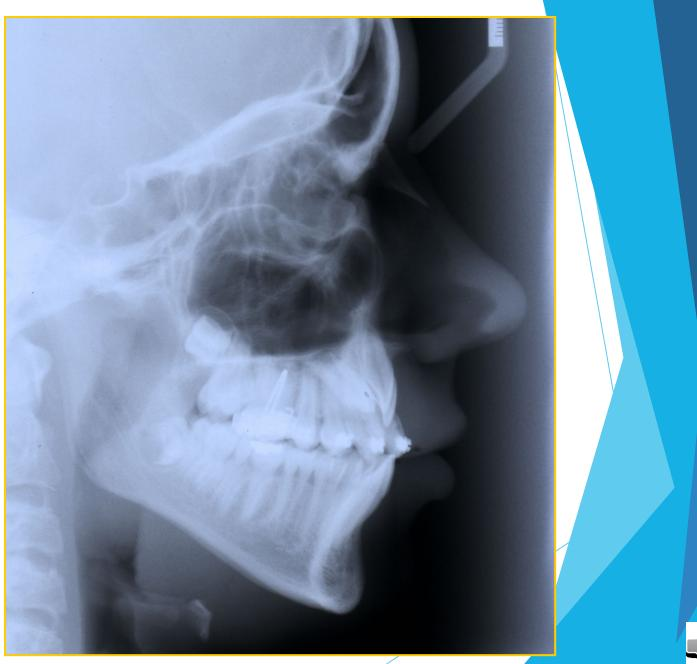



CBCT

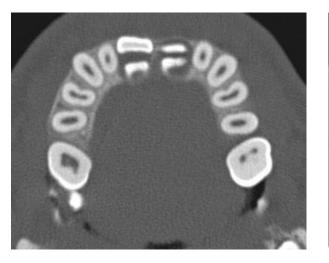

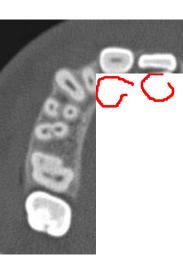

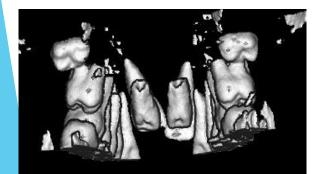

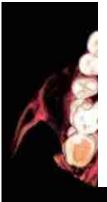

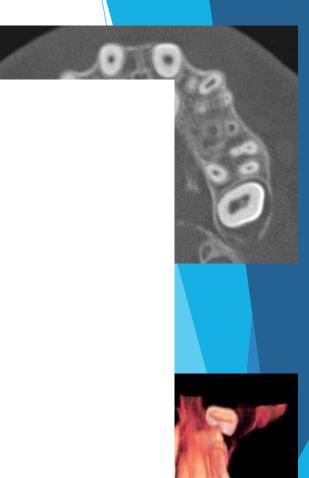



Extraction of the supernumerrary incisors

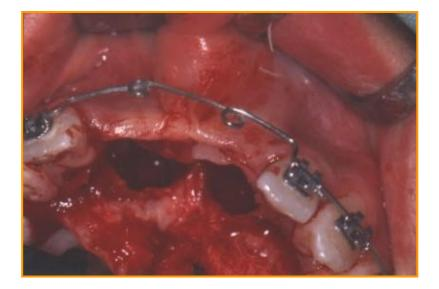

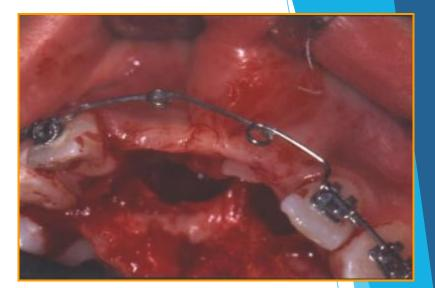

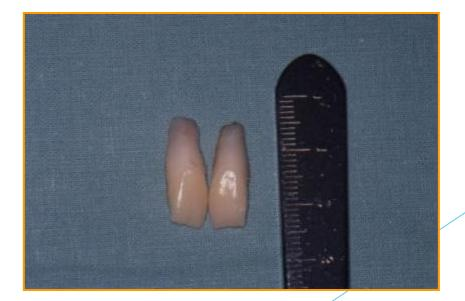



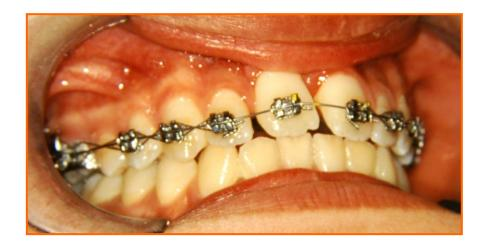





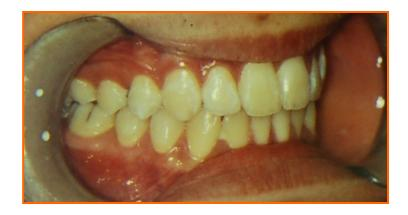

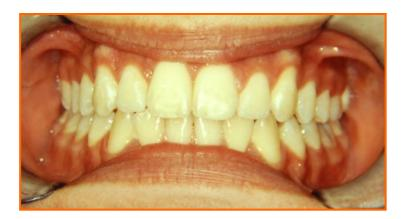

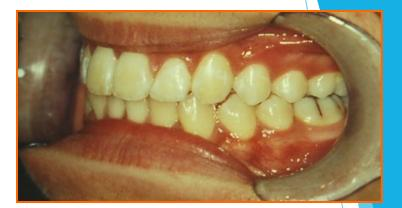



Case 2 - before

after treatment

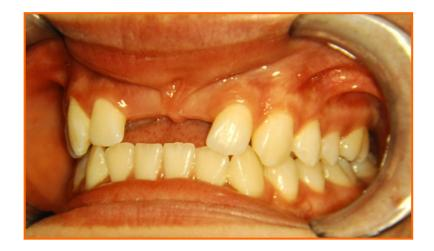

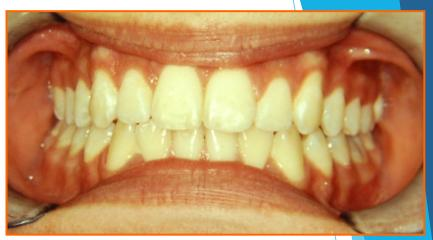

treatment - 16 months



Case 3 – deep bite, crowding

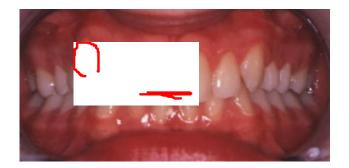

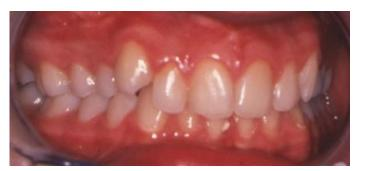

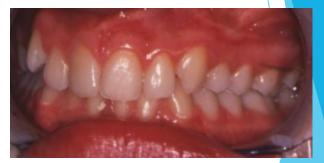



Case 3 – deep bite, crowding – after treatment with fixed appliance – 1,5 year

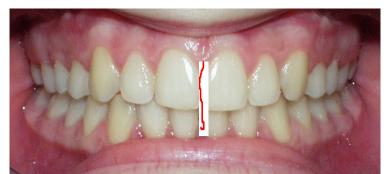

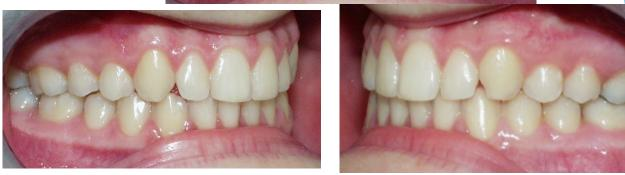



Case 4 – inverted bite, crowding, vestibular eruption canine

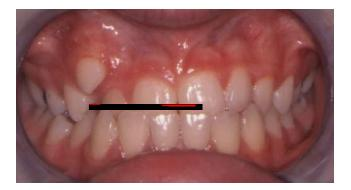

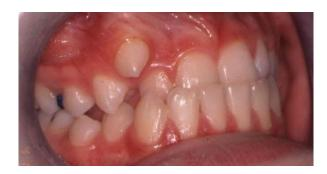

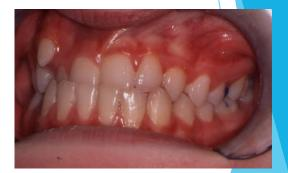





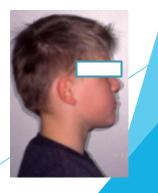



Case 4 – inverted bite, crowding, vestibular eruption canine – after treatment with fixed appliance – no extraction, 2 years

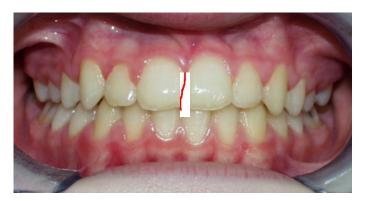

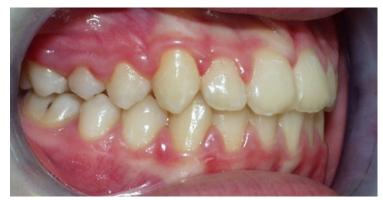



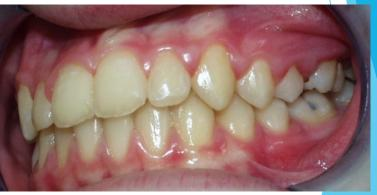

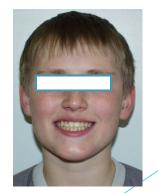

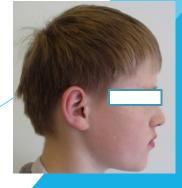



Case 5 – retention of second premolars no space for eruption

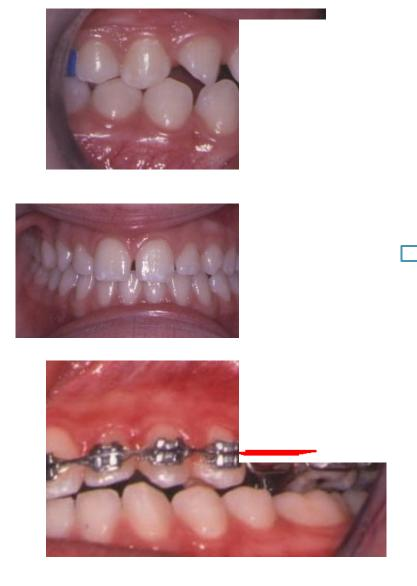

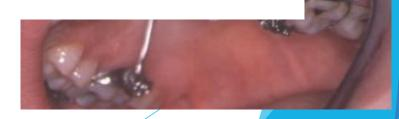



Case 5 – retention of second premolars no space for eruption – after treatment – epanzion, no extraction – 2 years

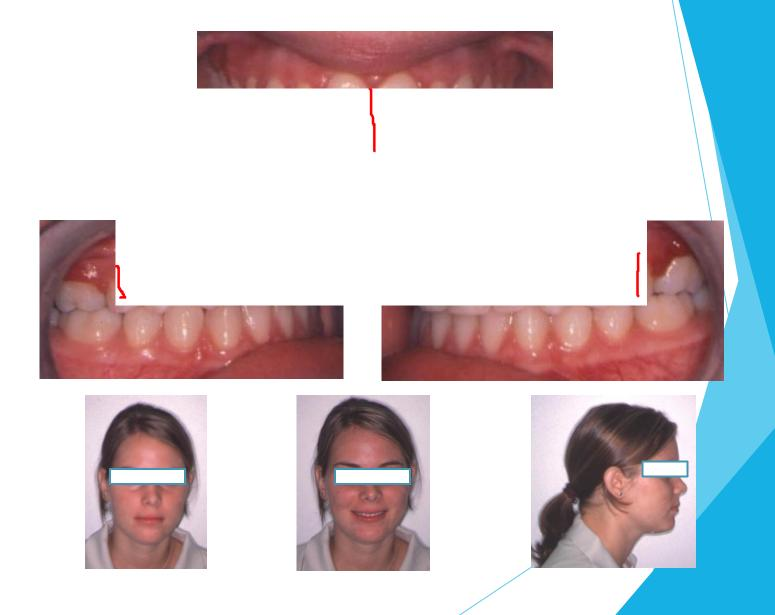



Case 6 – retention of canine, palatal eruption

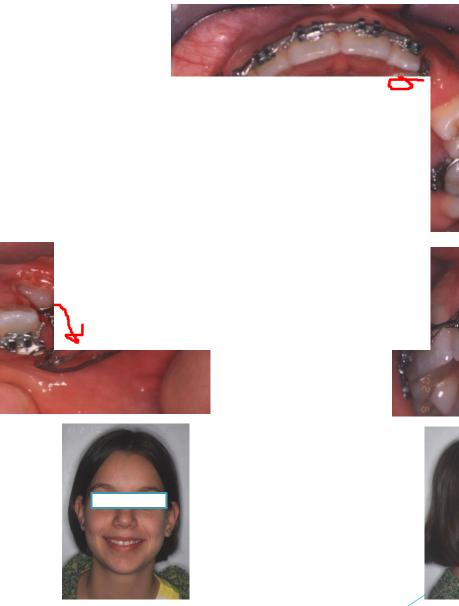

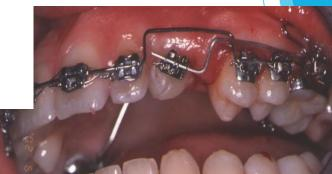

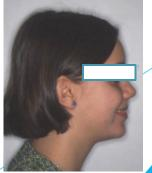



Case 6 – after treatment – expanzion, alignment canine

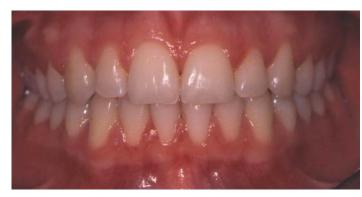

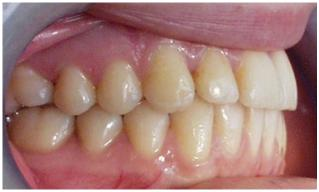

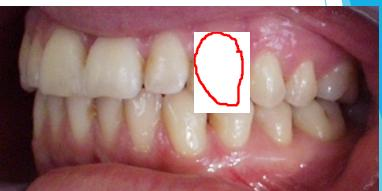



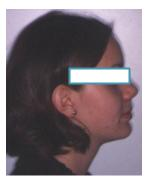



Case – orthodontic treatment with surgery correction – mandibular progenia, skeletal class III, open bite, crowding

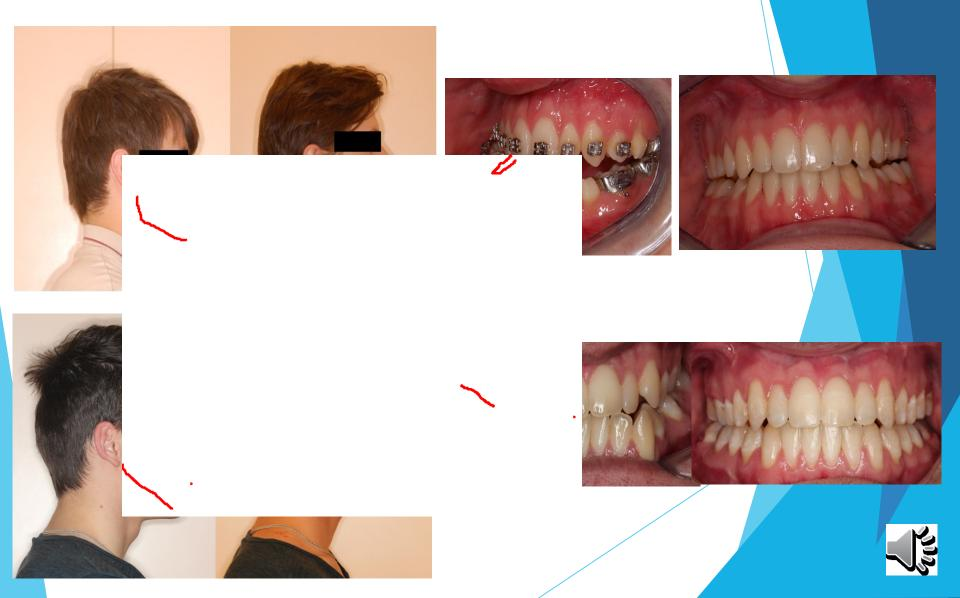

Case – orthodontic treatment with surgery correction – mandibular progenia, skeletal class III, open bite, crowding

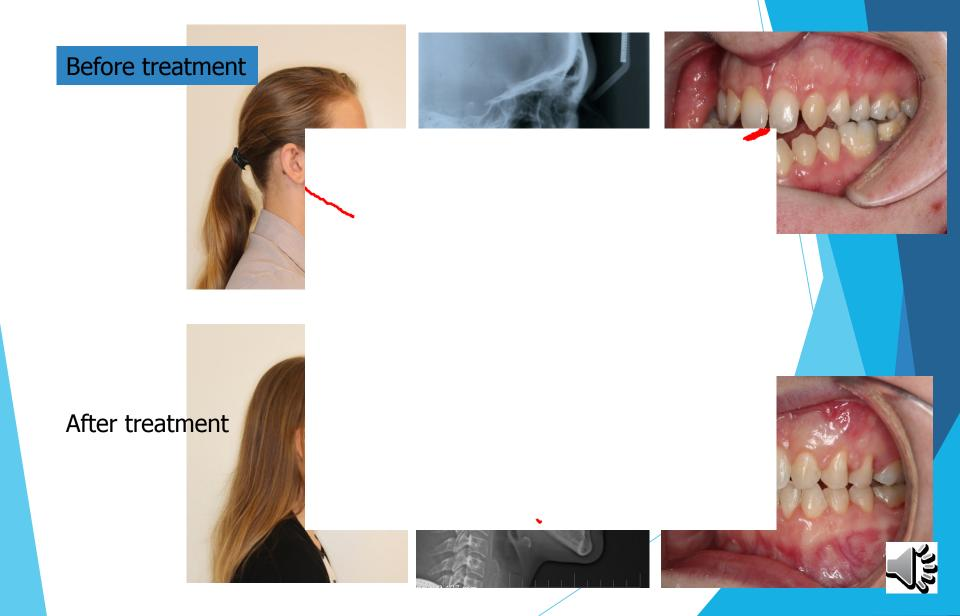

Orthodontic treatment with lingual appliance

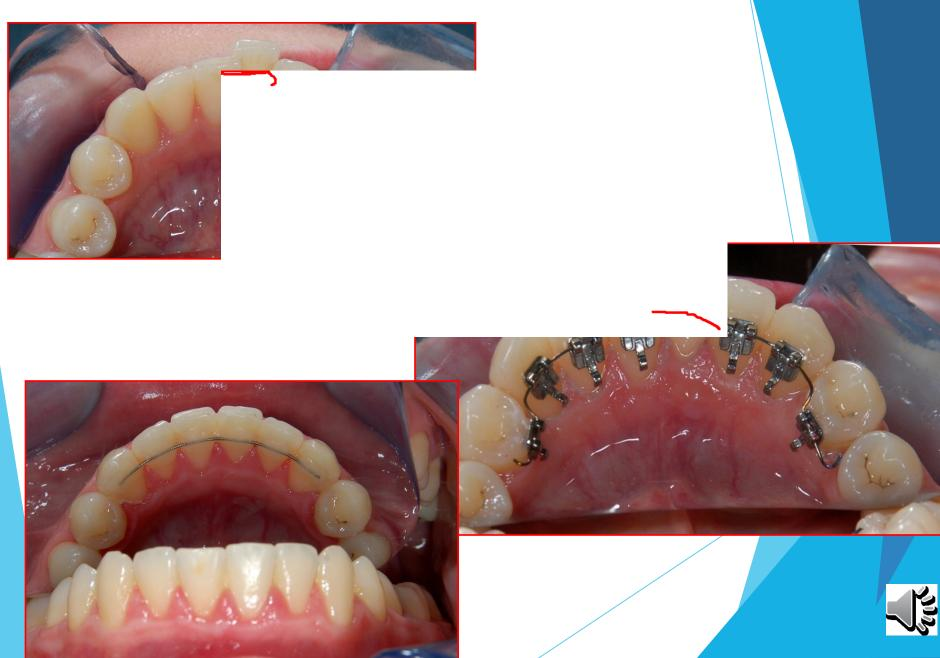

Orthodontic treatment with lingual appliance

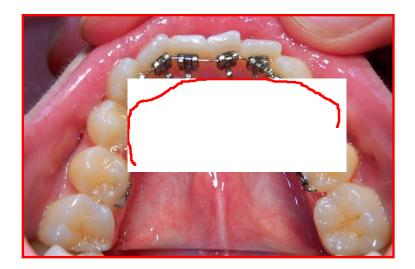

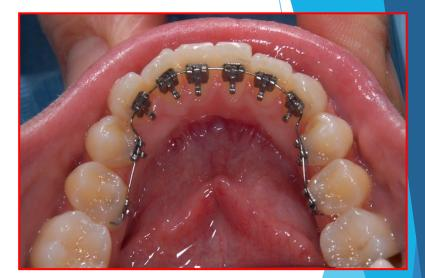

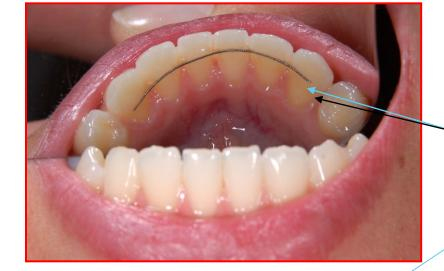

Fixed retainer after treatment



Treatment - crowding - with lingual appliance

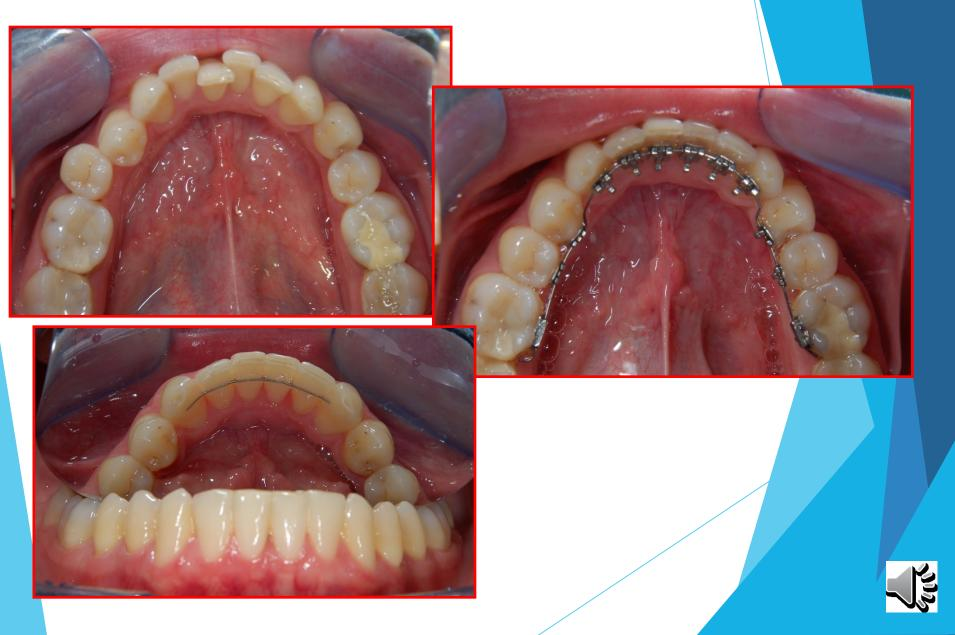

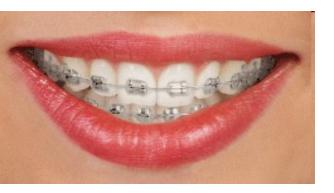

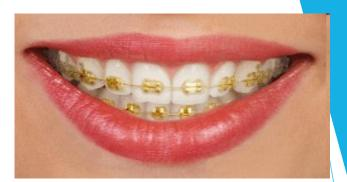

Thank You four Your attention

Questions – email – alena.brysova@fnusa.cz

Consultation – Orthodontic department - St. Anne's Hospital, building D2b – Thursday 1-2 p.m.





