RESPIRATORY SYSTEM

- Respiratory passages
 - Nasal cavity (concha nasi)
 - Pharynx
 - Larynx
 - Trachea
 - Bronchi
- Lung (pulmo)



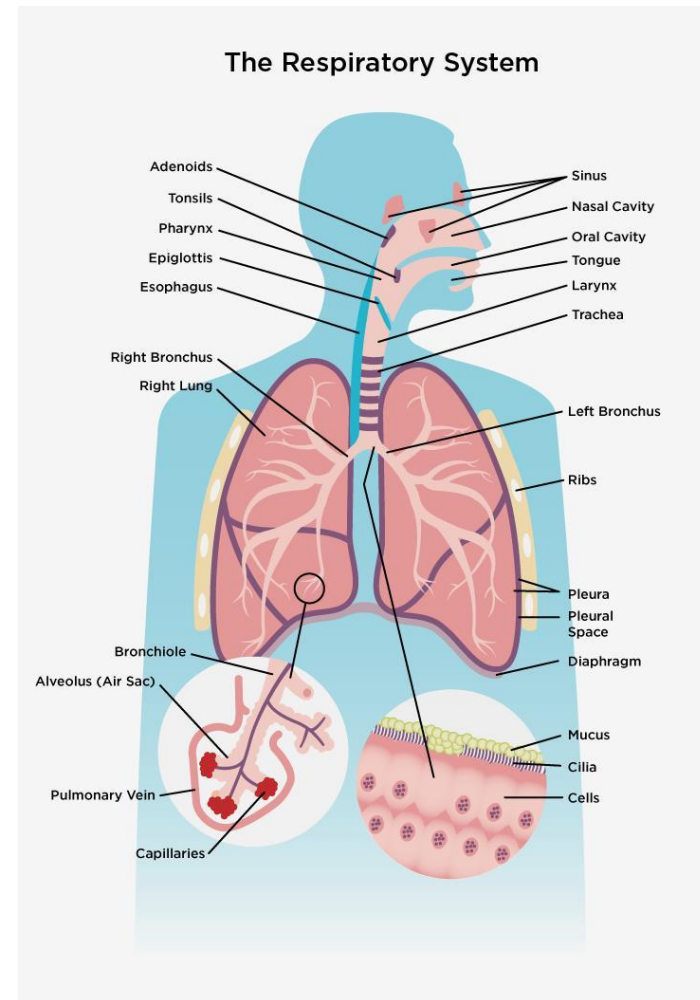

Concha nasi



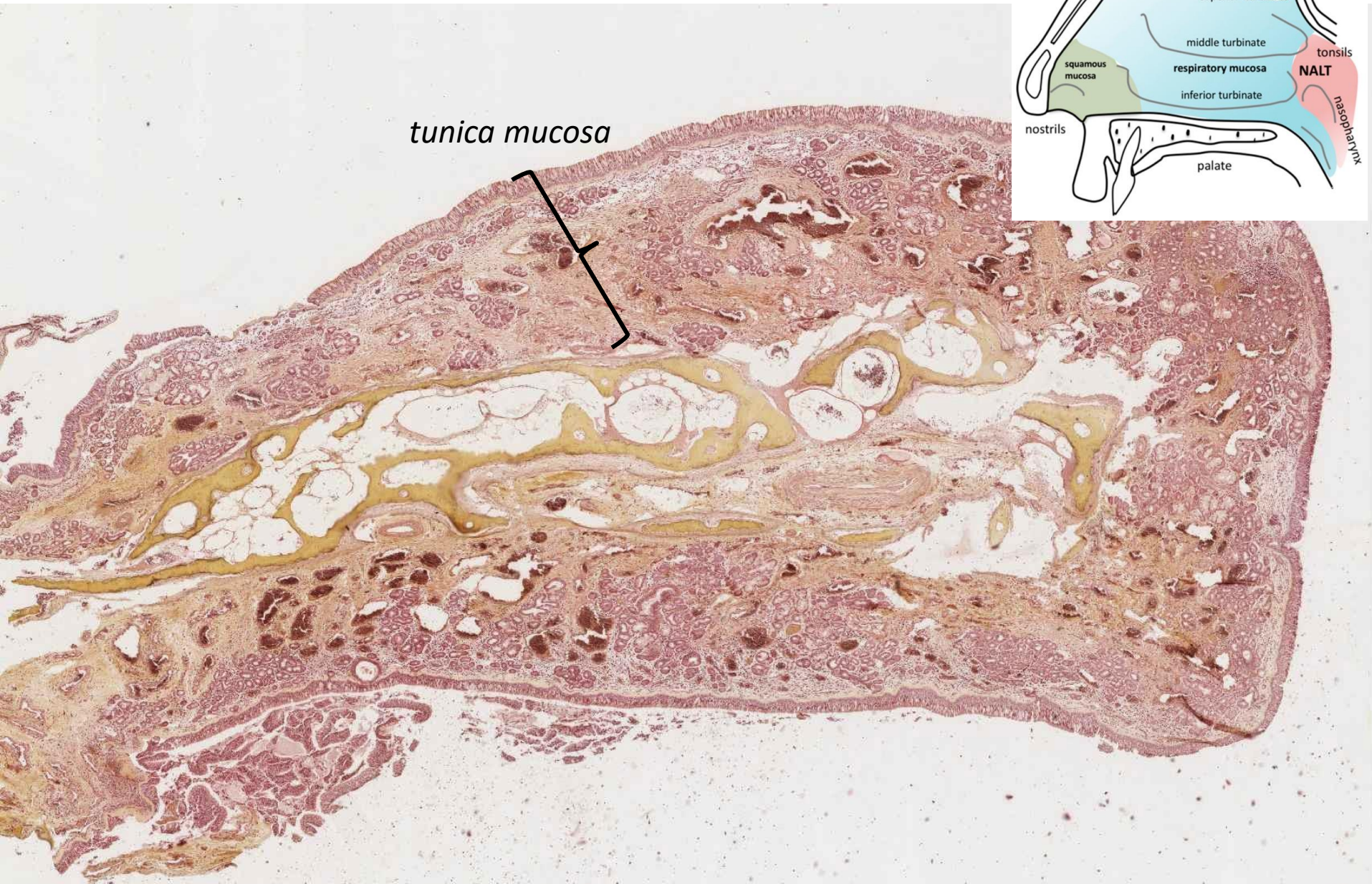

Concha nasi



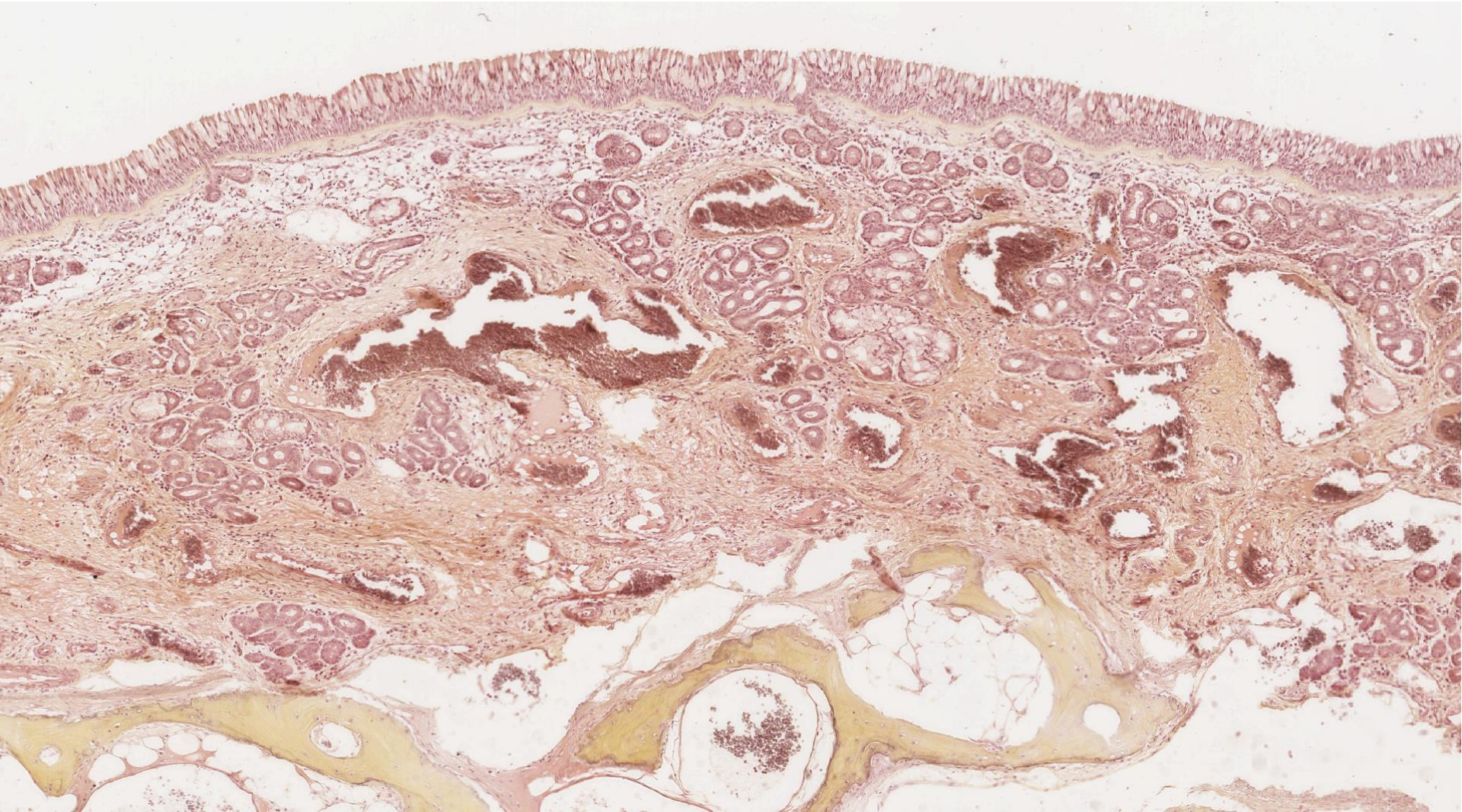

Concha nasi – sensory epithelium (mice)



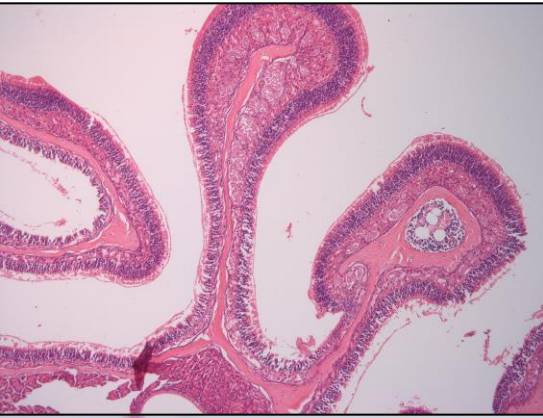

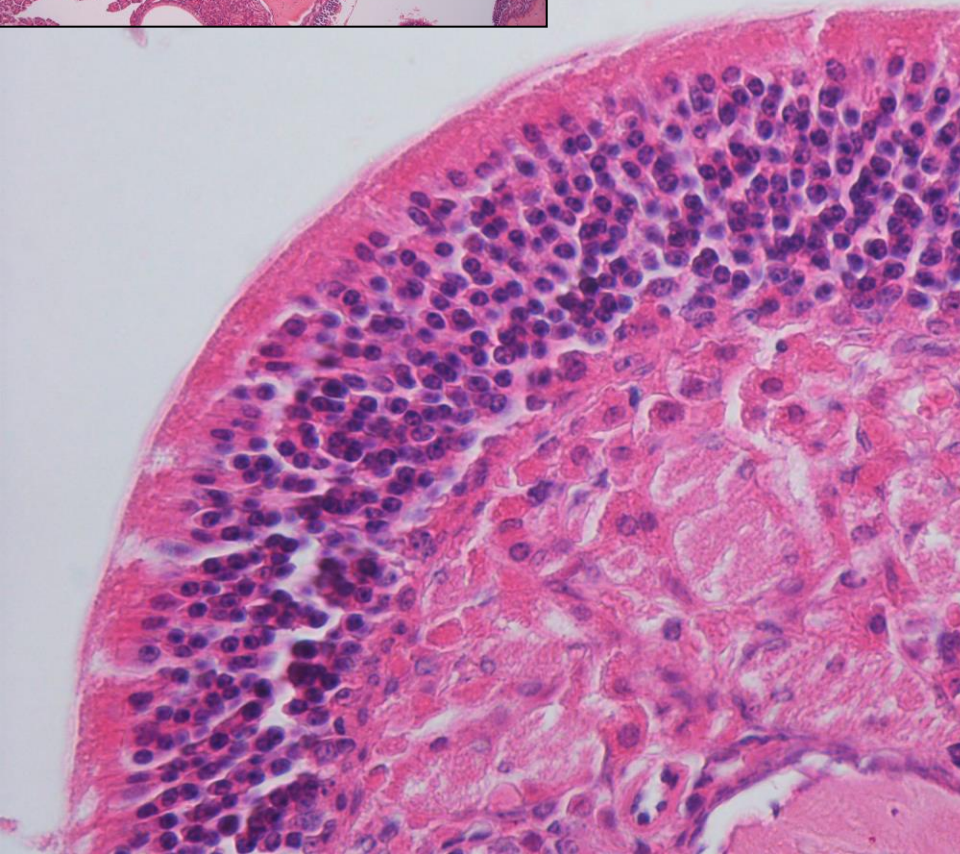

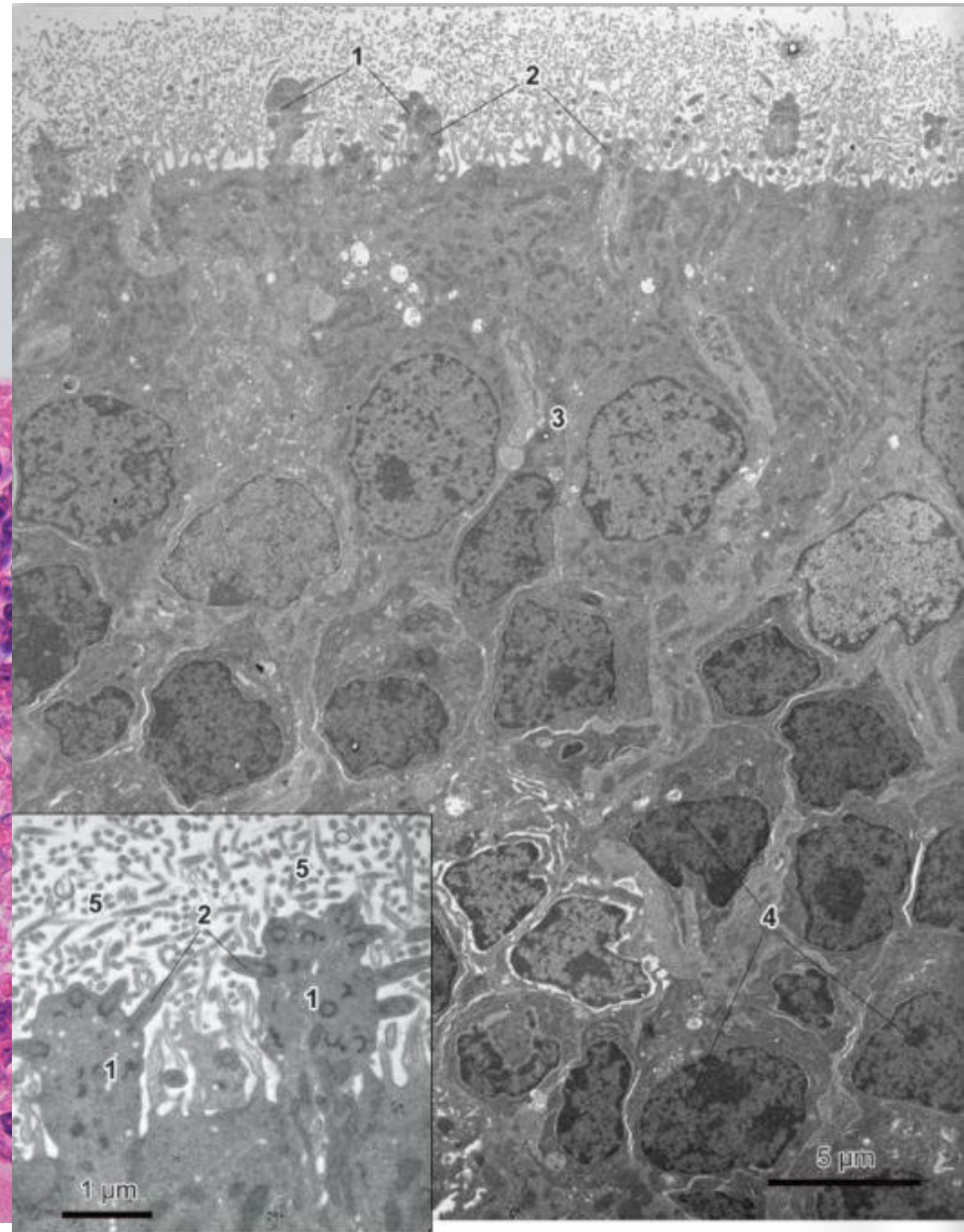

Larynx



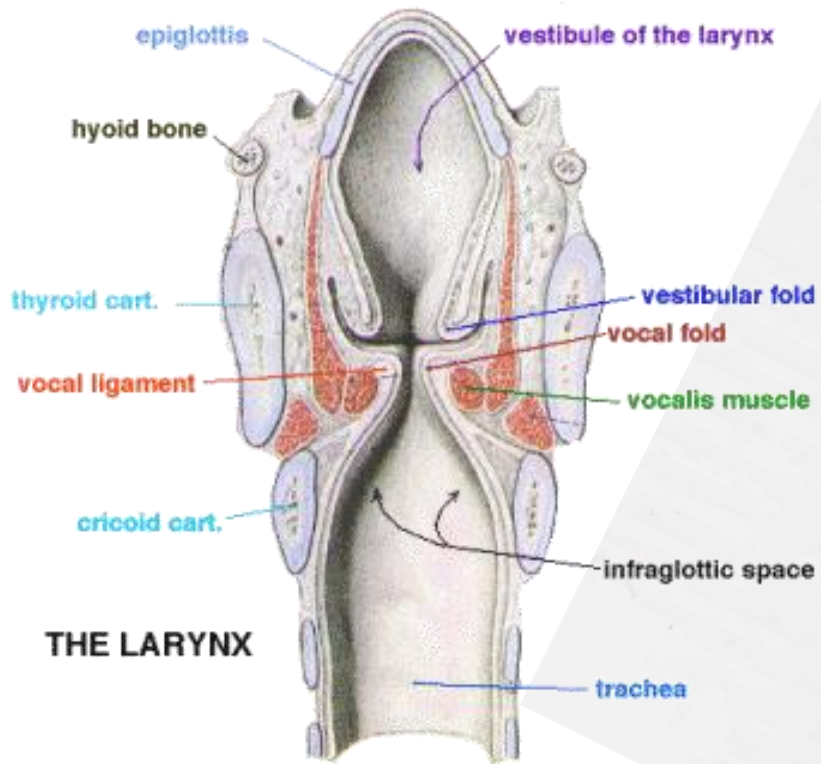

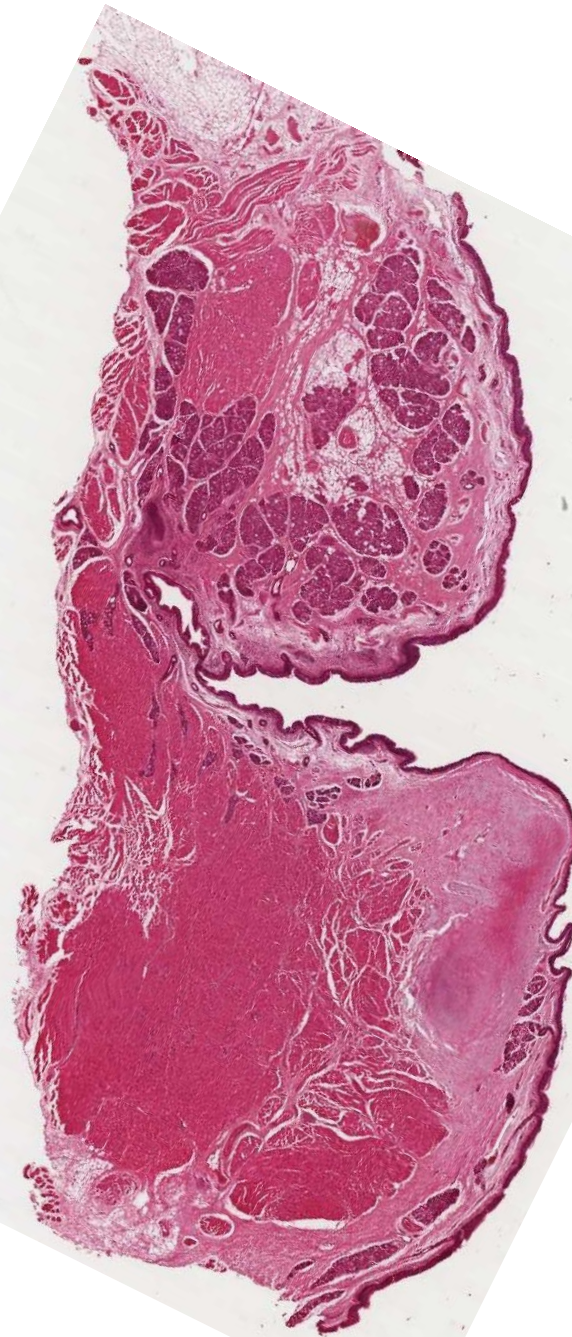

Larynx – plica vocalis



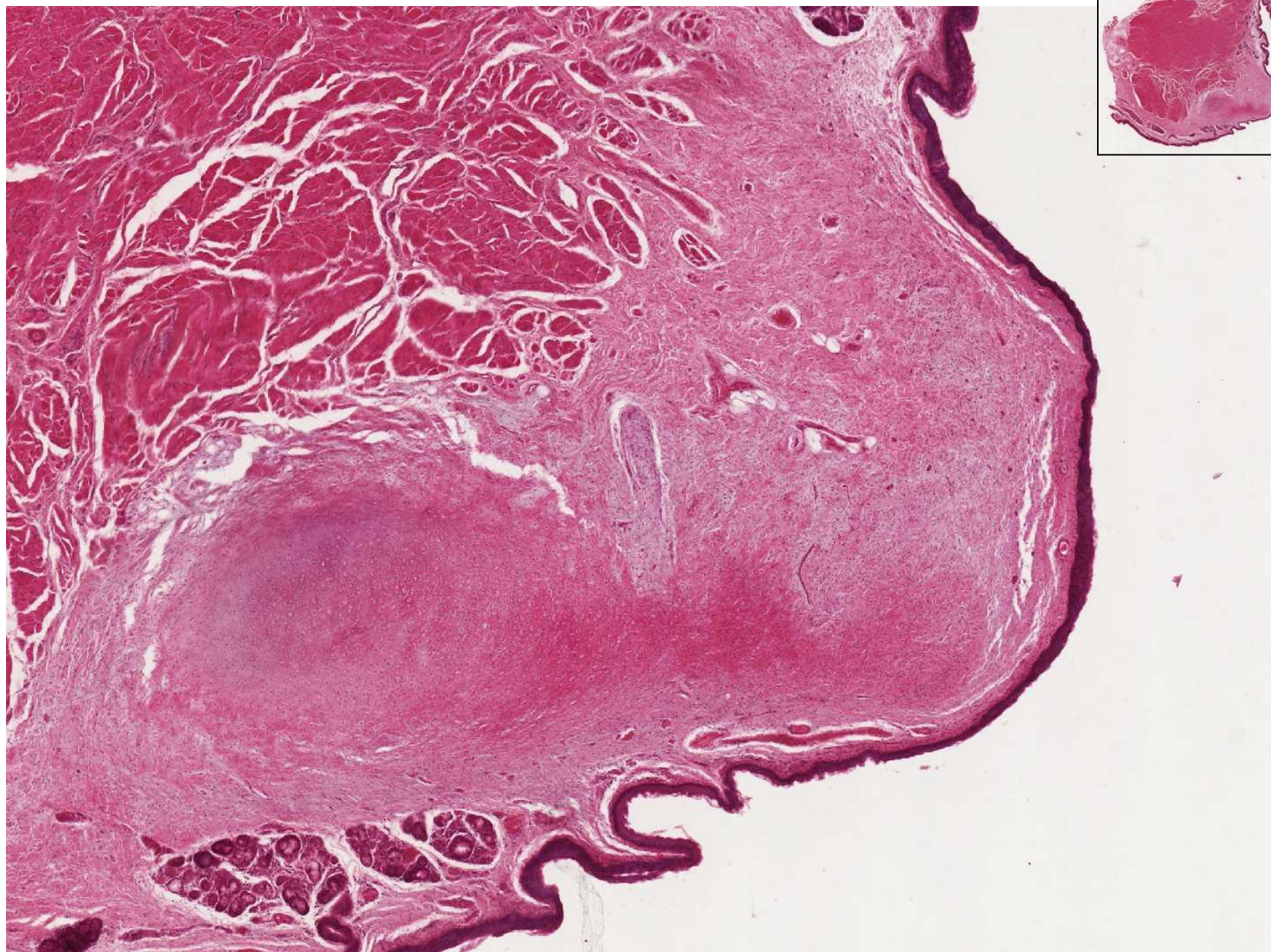

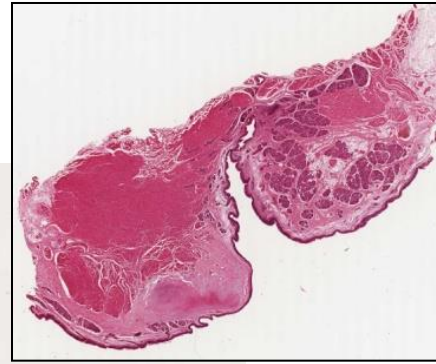

Larynx – plica ventricularis



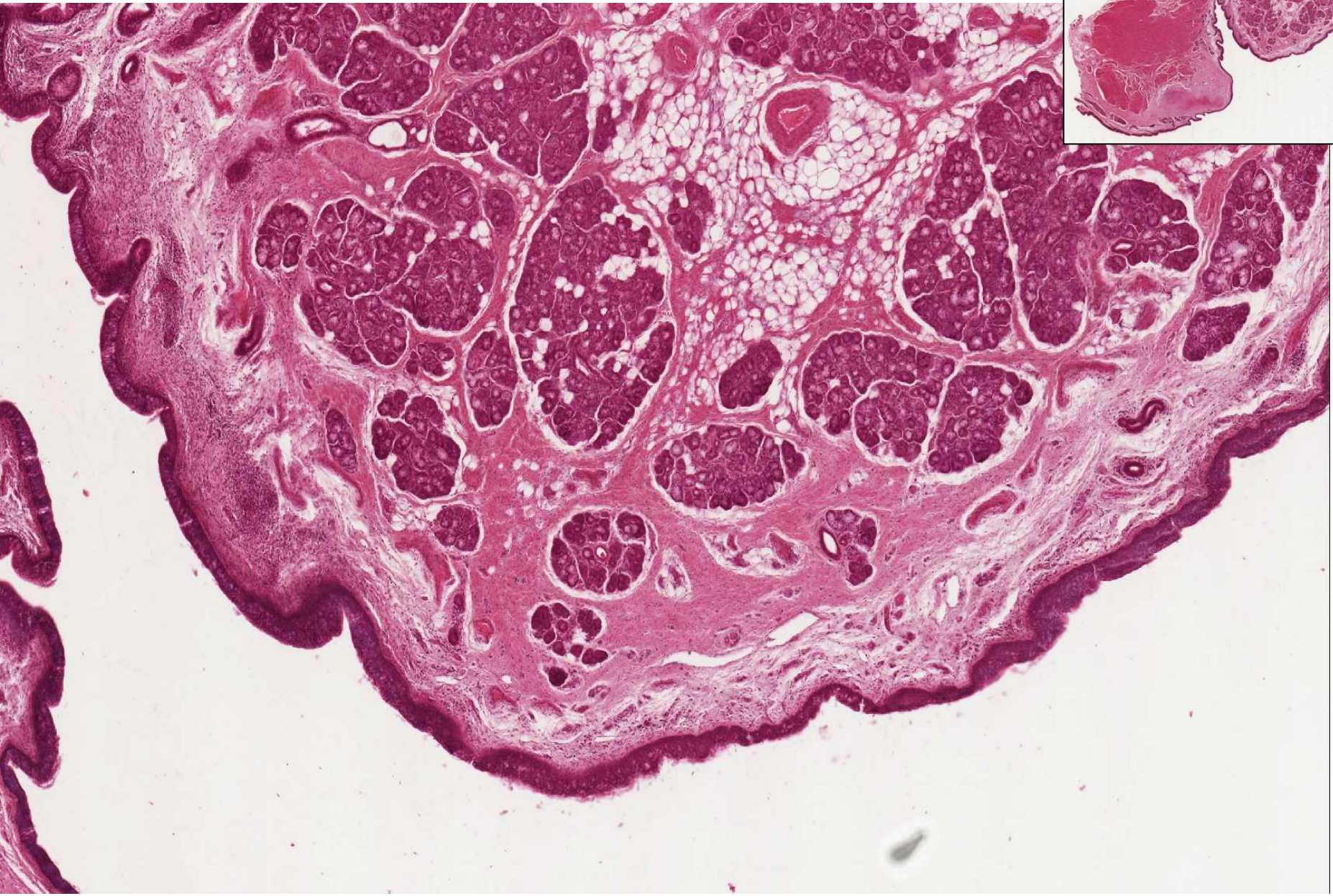

Epiglottis

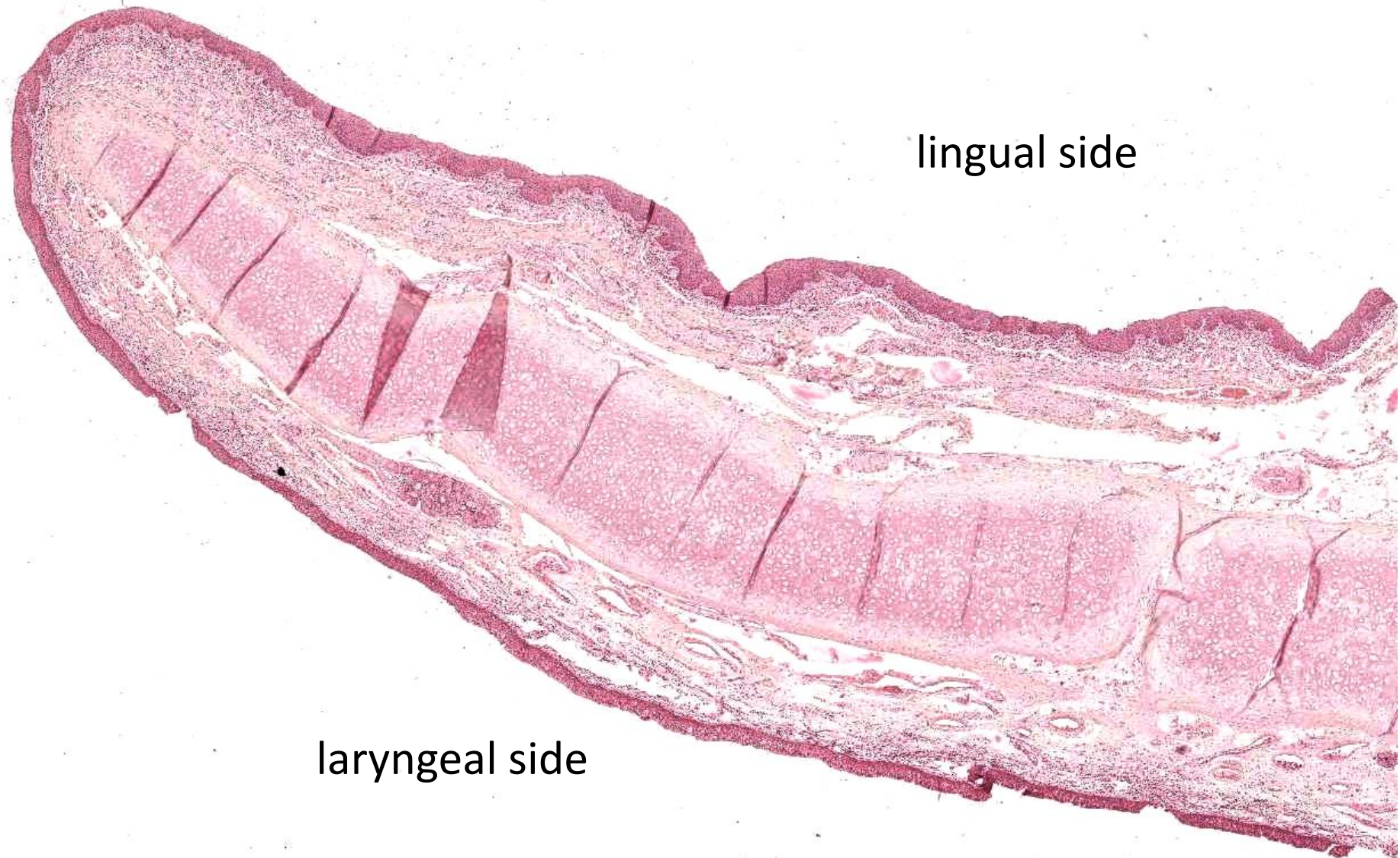

Epiglottis

laryngeal side



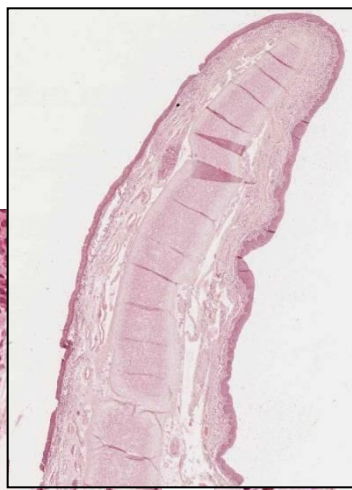

lingual side



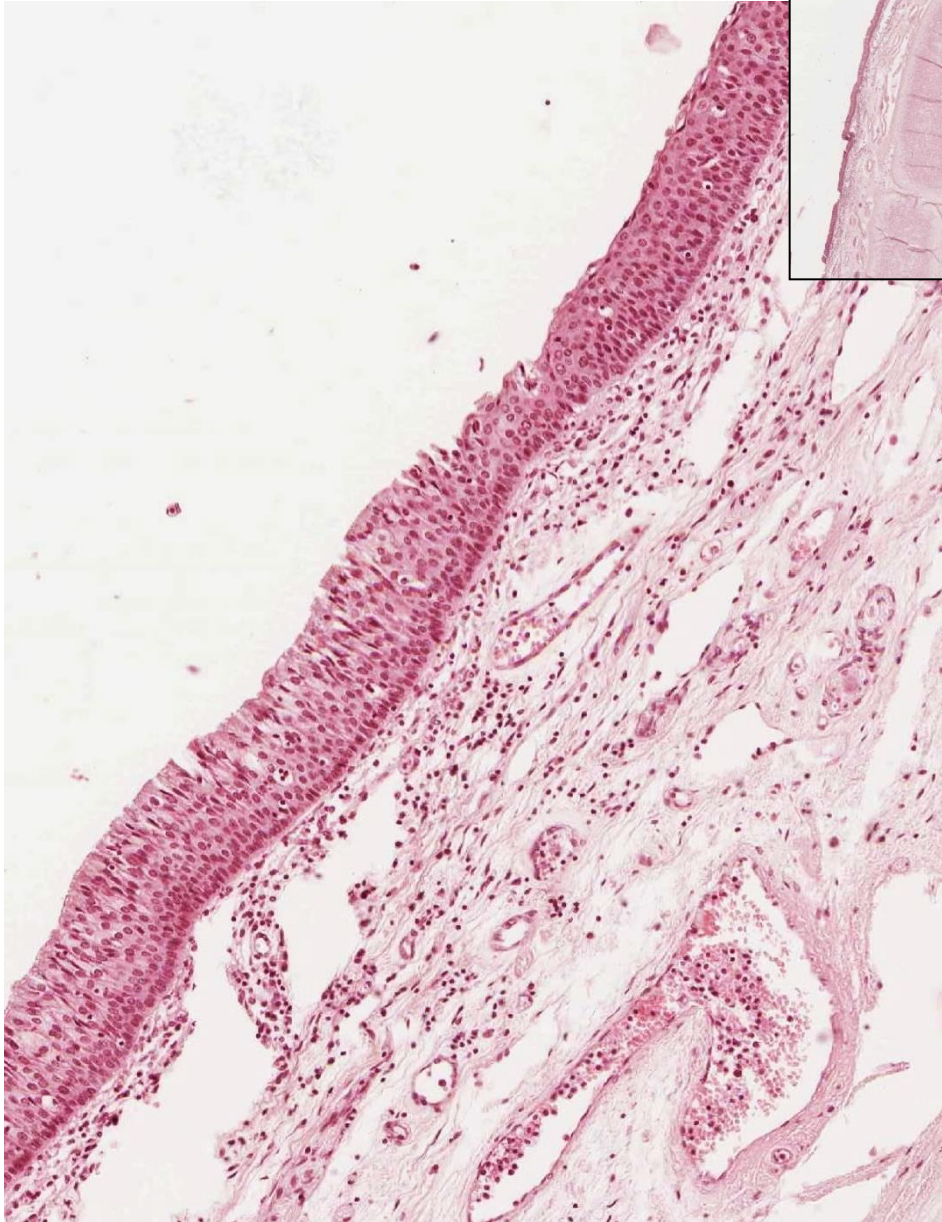

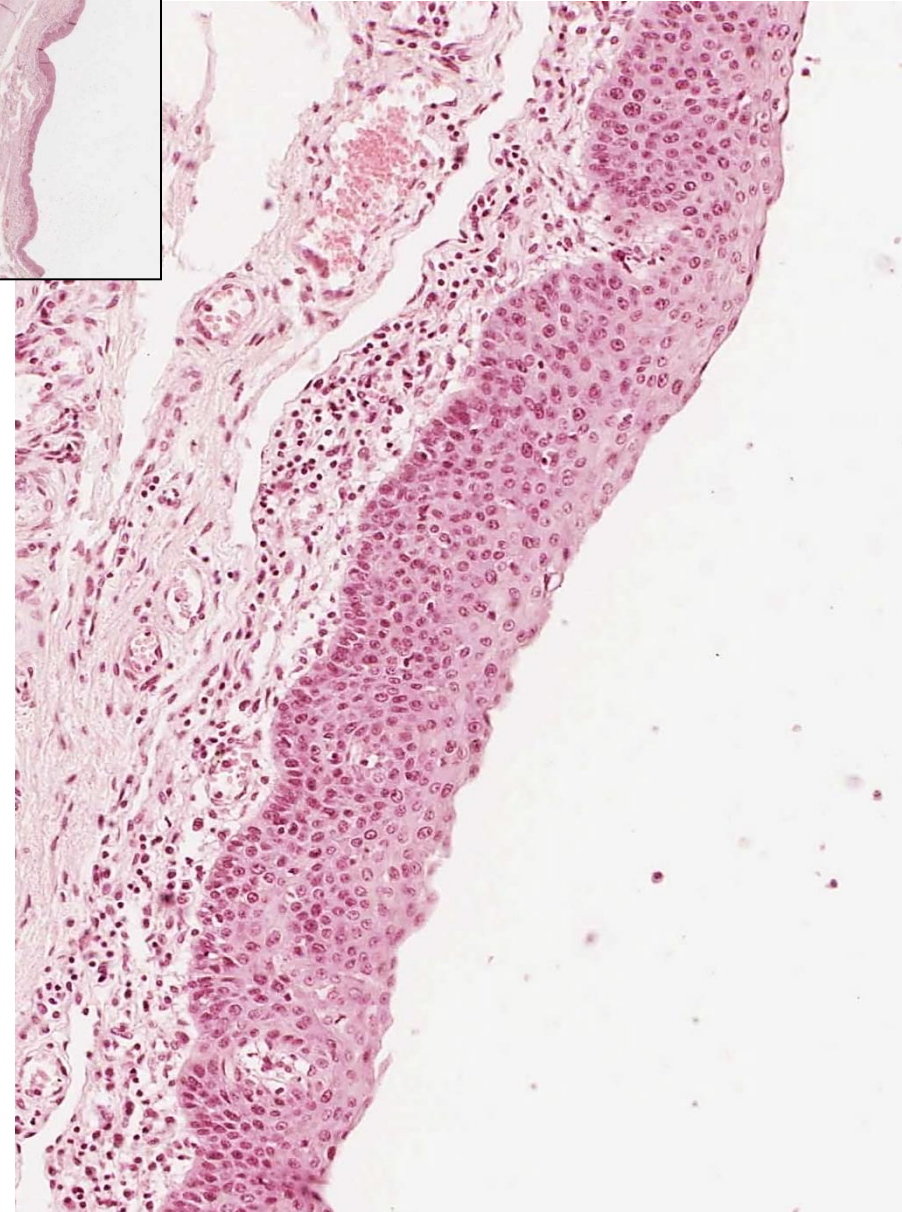

Trachea



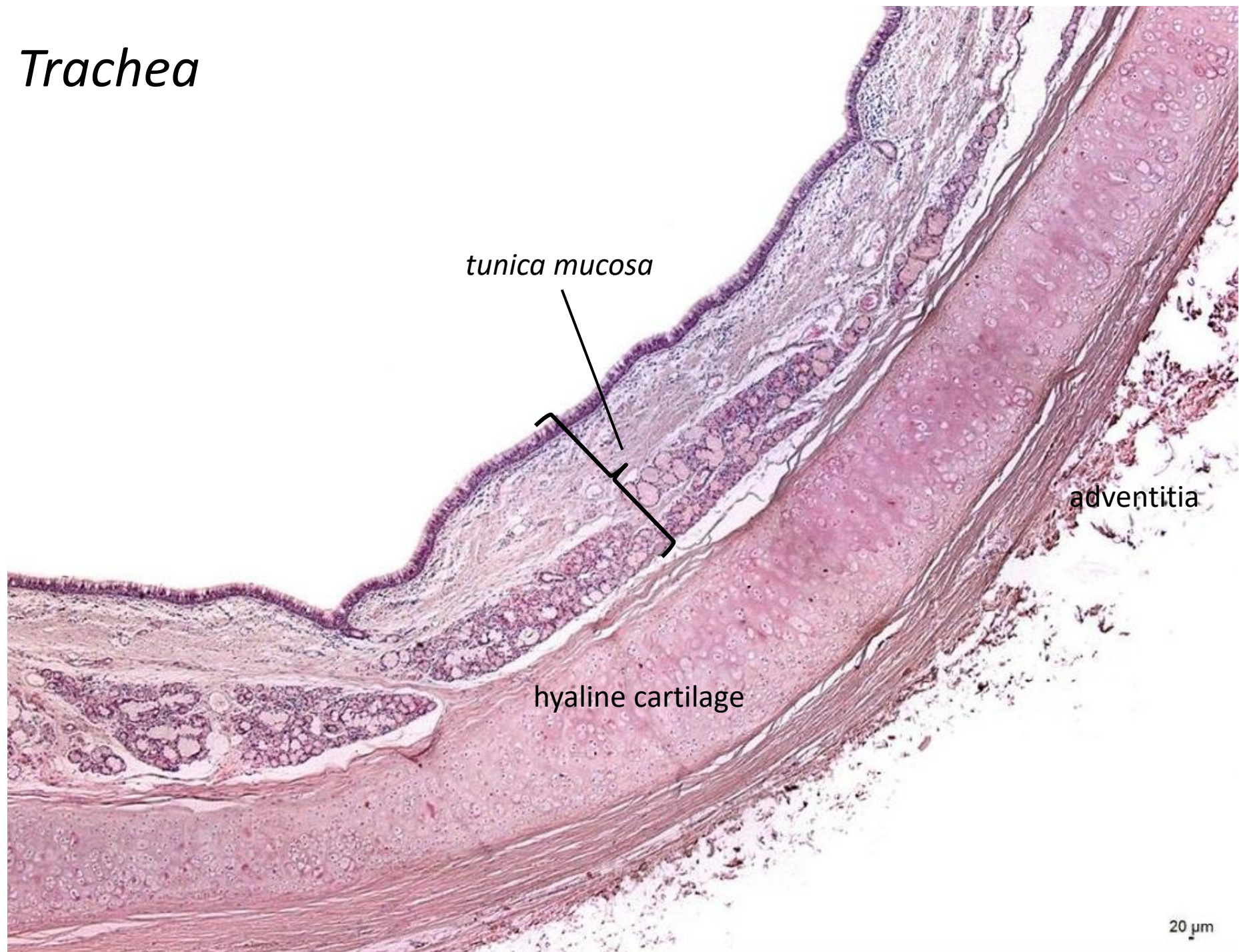

Trachea - mucosa



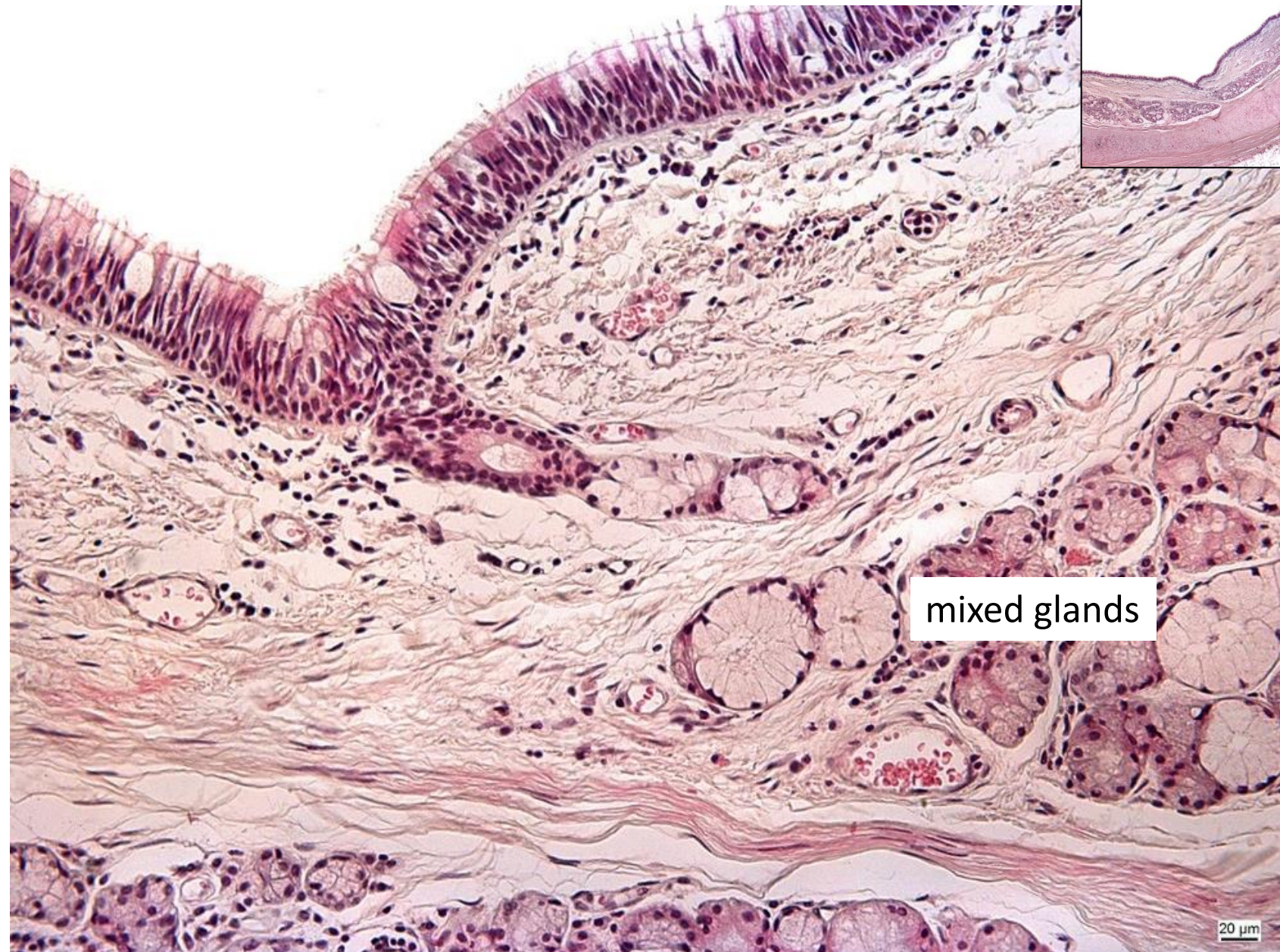

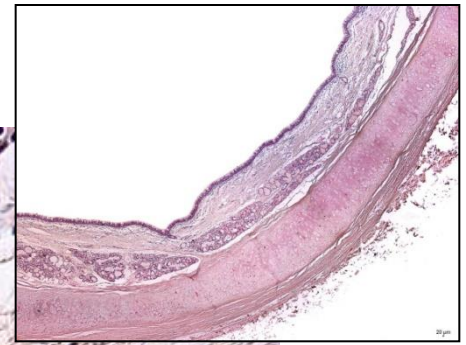

Lung



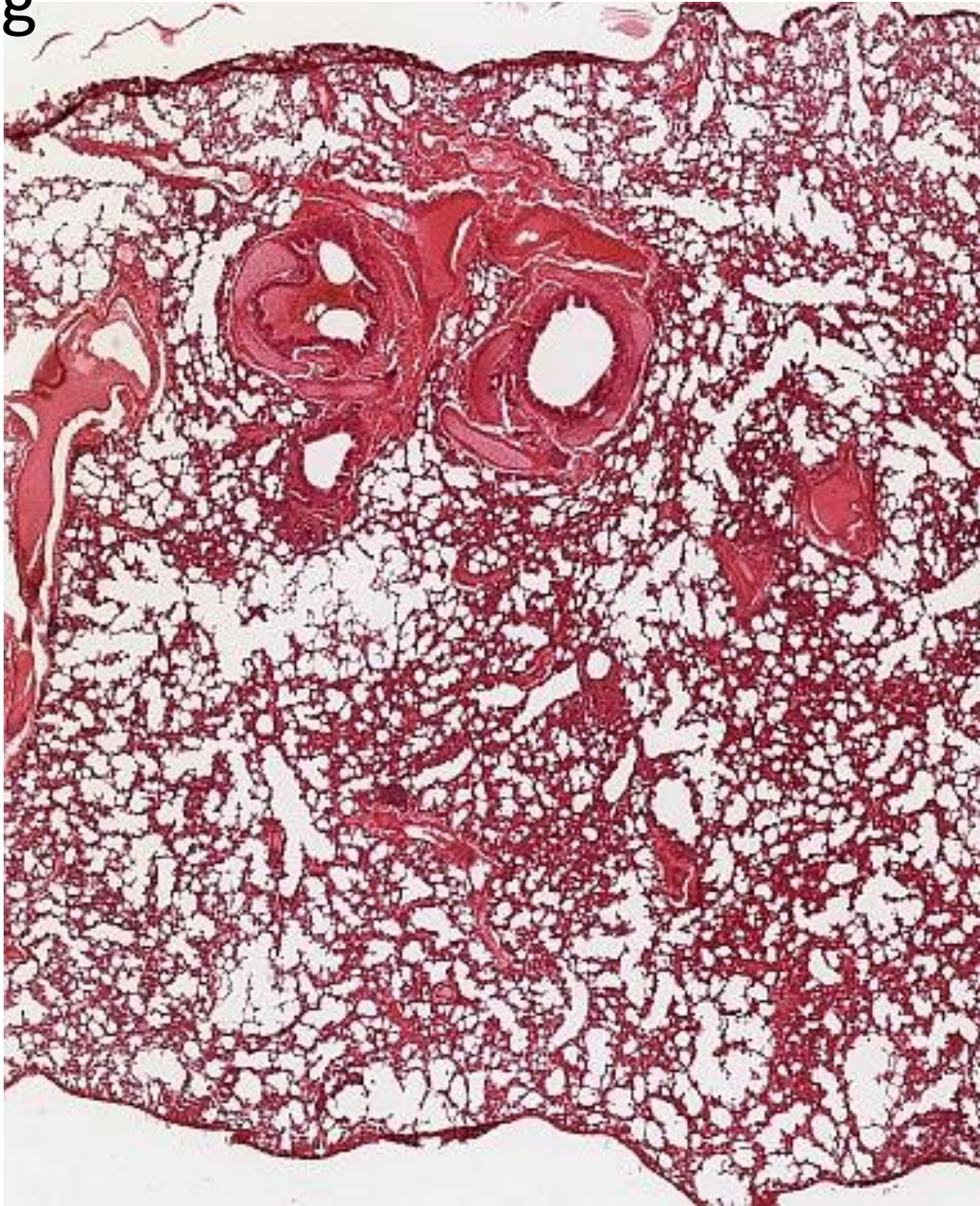

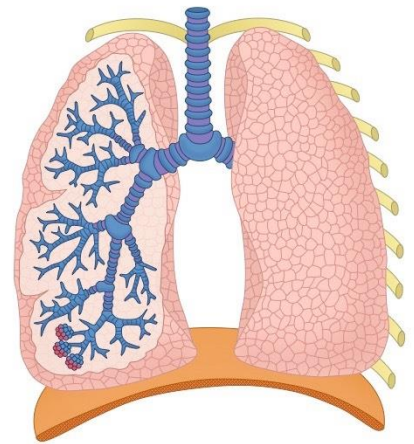

Bronchus / terminal bronchiole



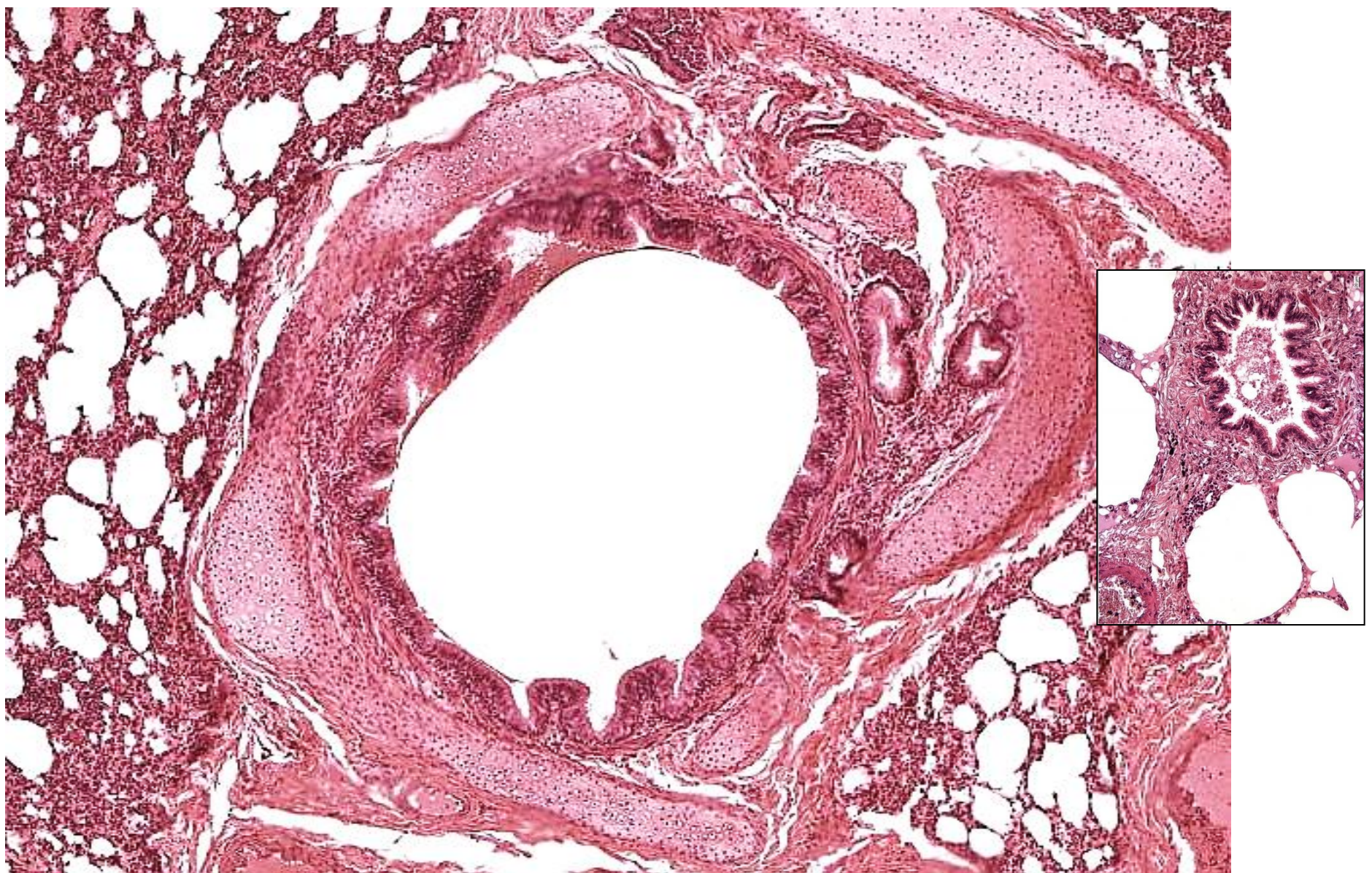

Terminal bronchiole / alveoli



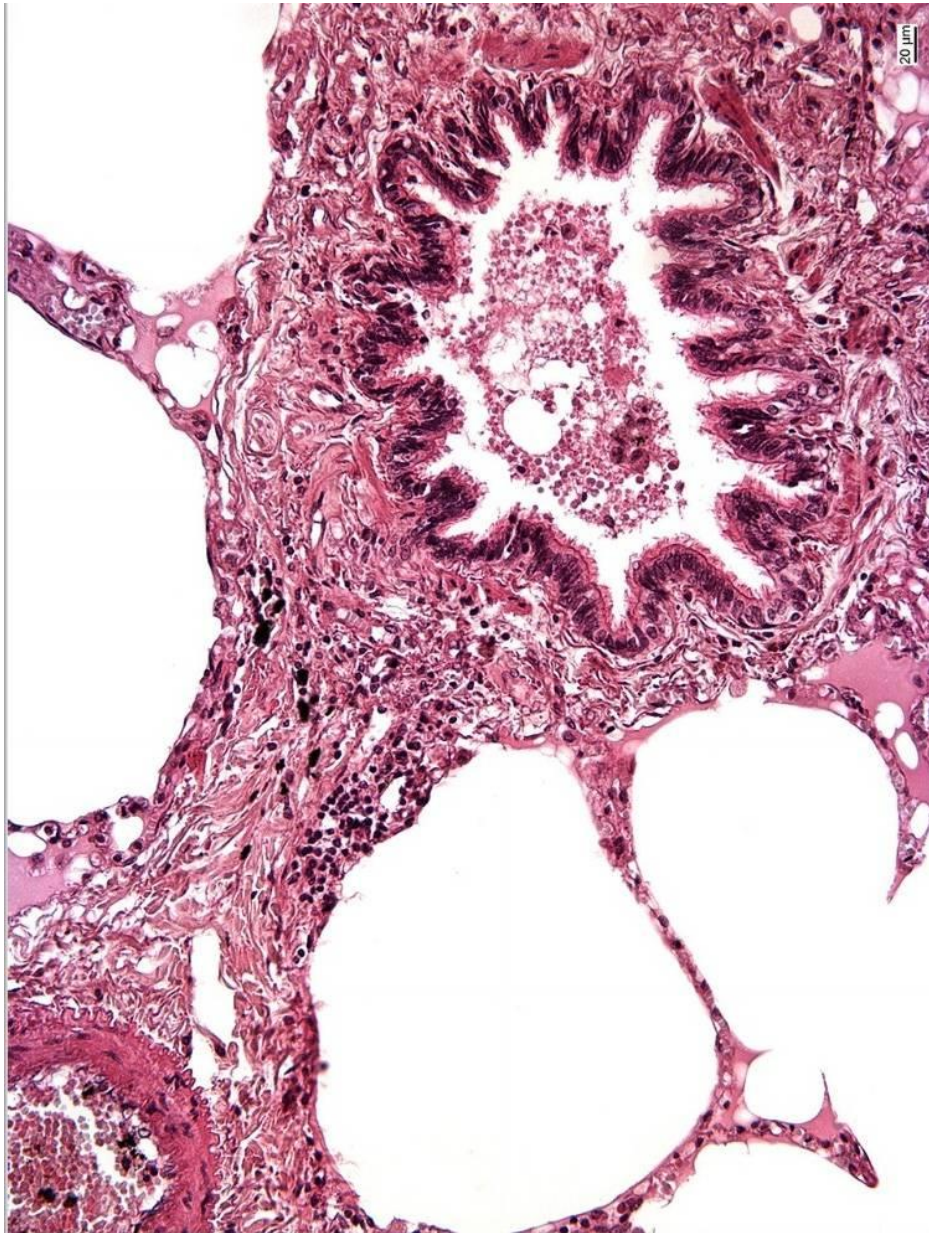

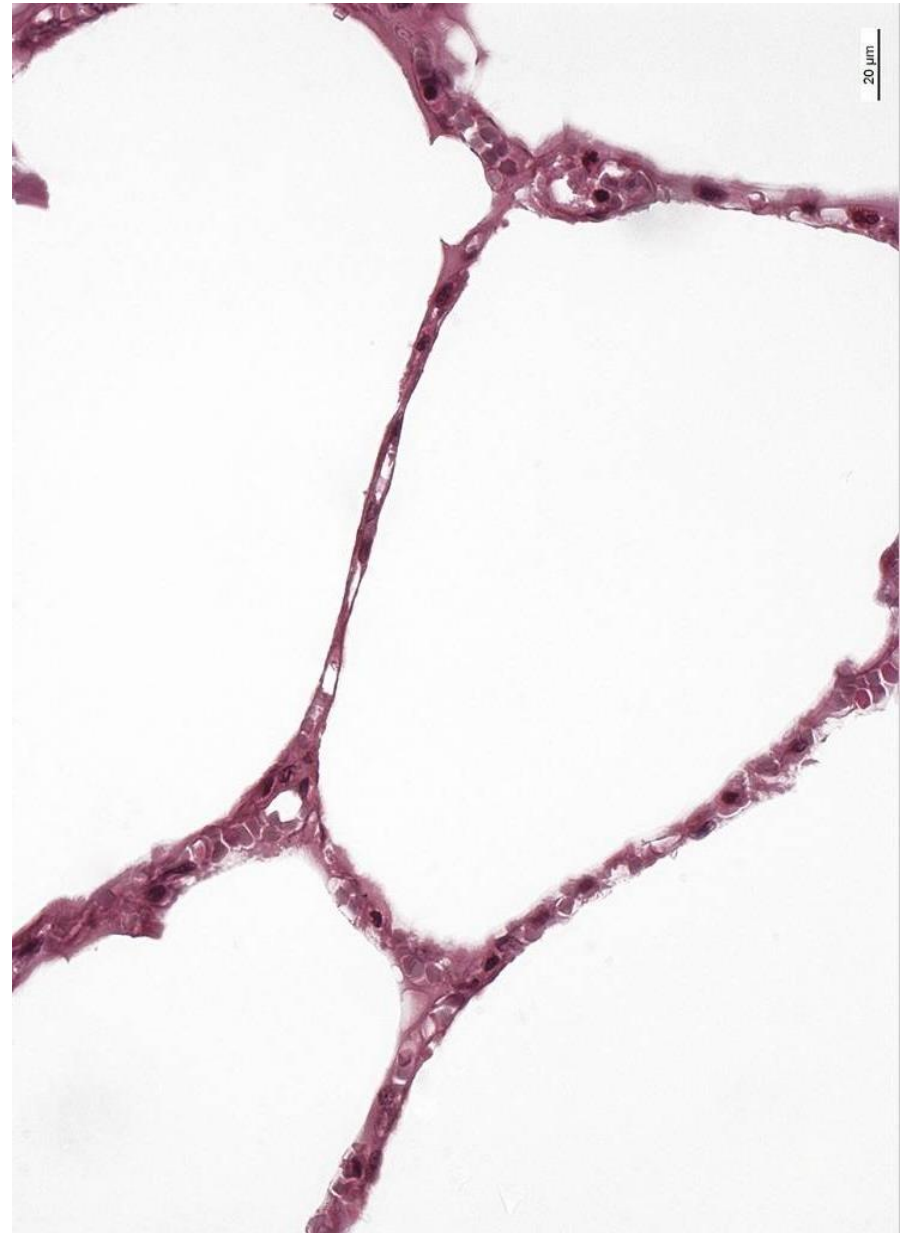

Ductus alveolaris (alveolar duct)



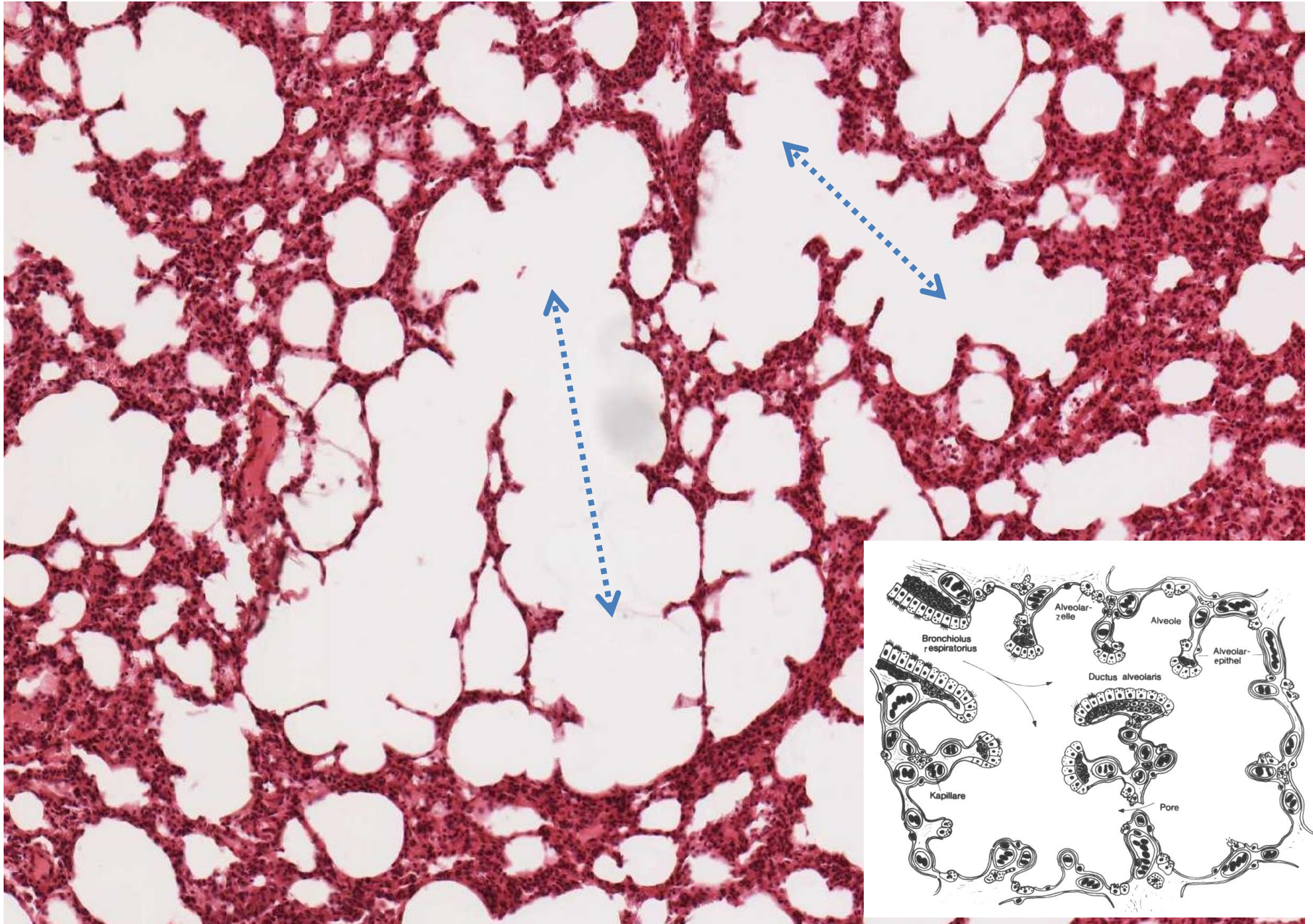

Interalveolar septum, alveolar epithelium



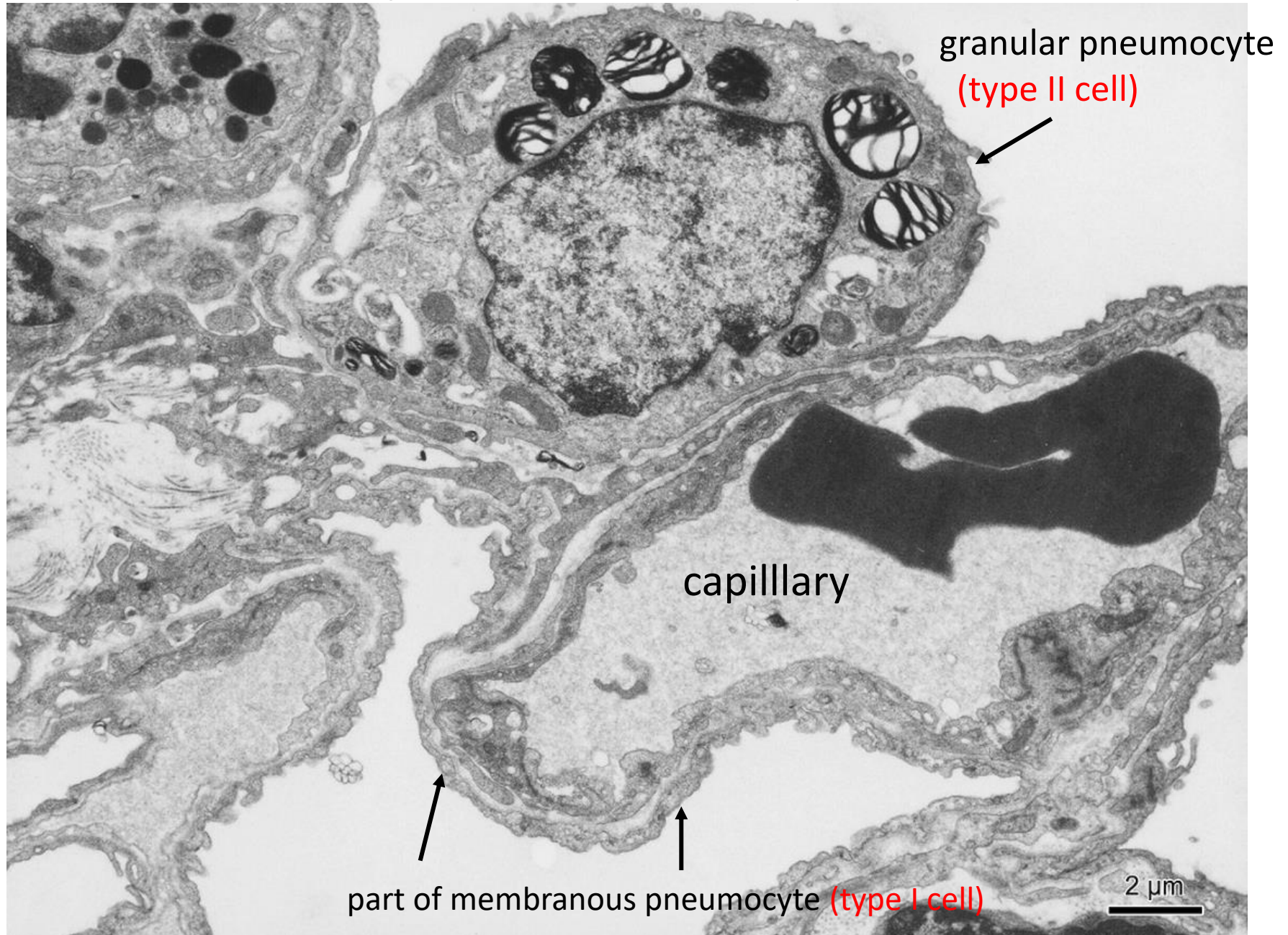

Development of respiratory system

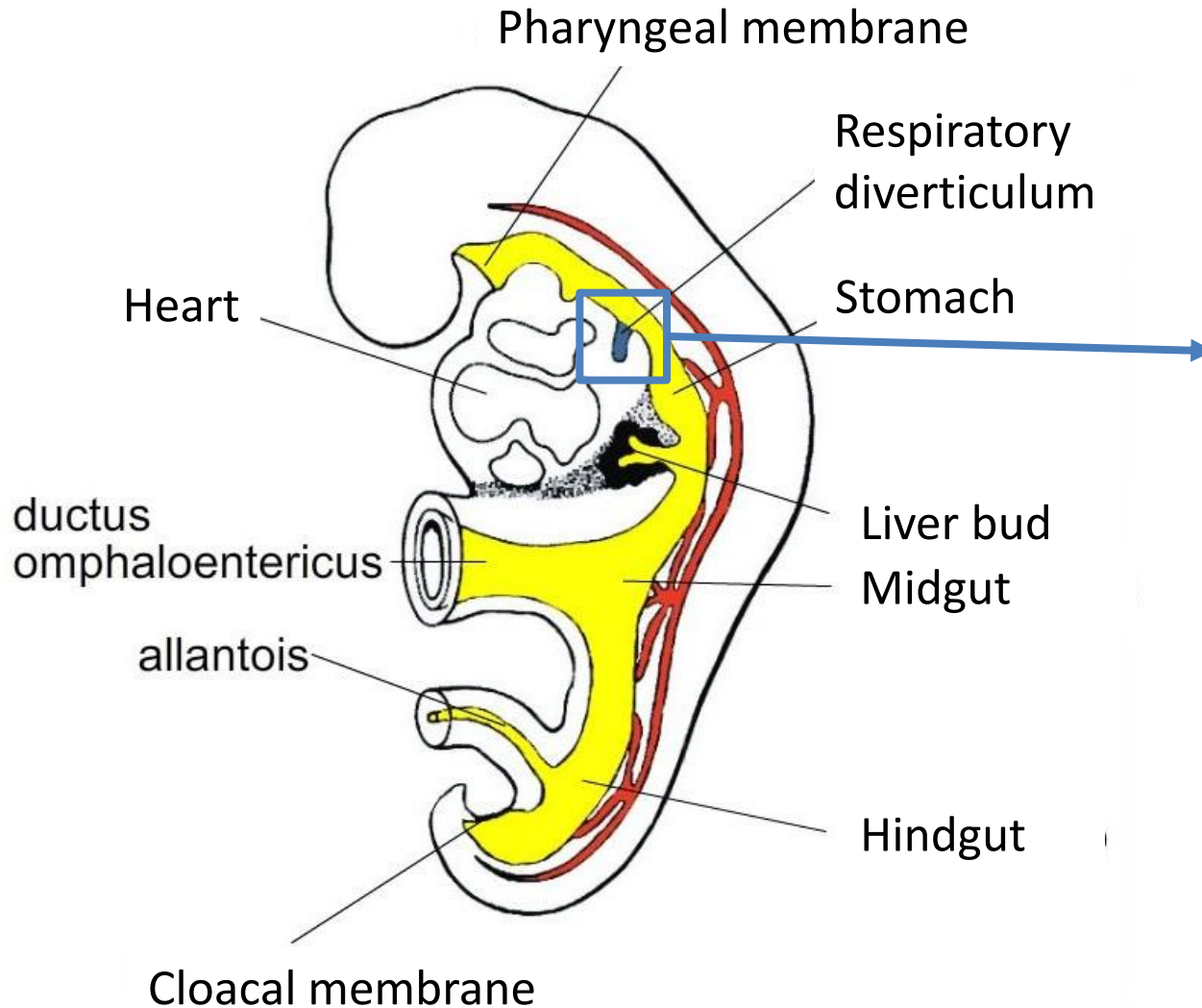

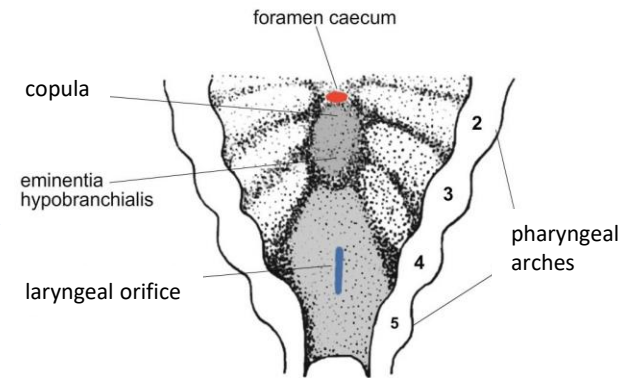

Respiratory diverticulum

Foregut

Esophagotracheal
ridge

Bronchopulmonary
buds





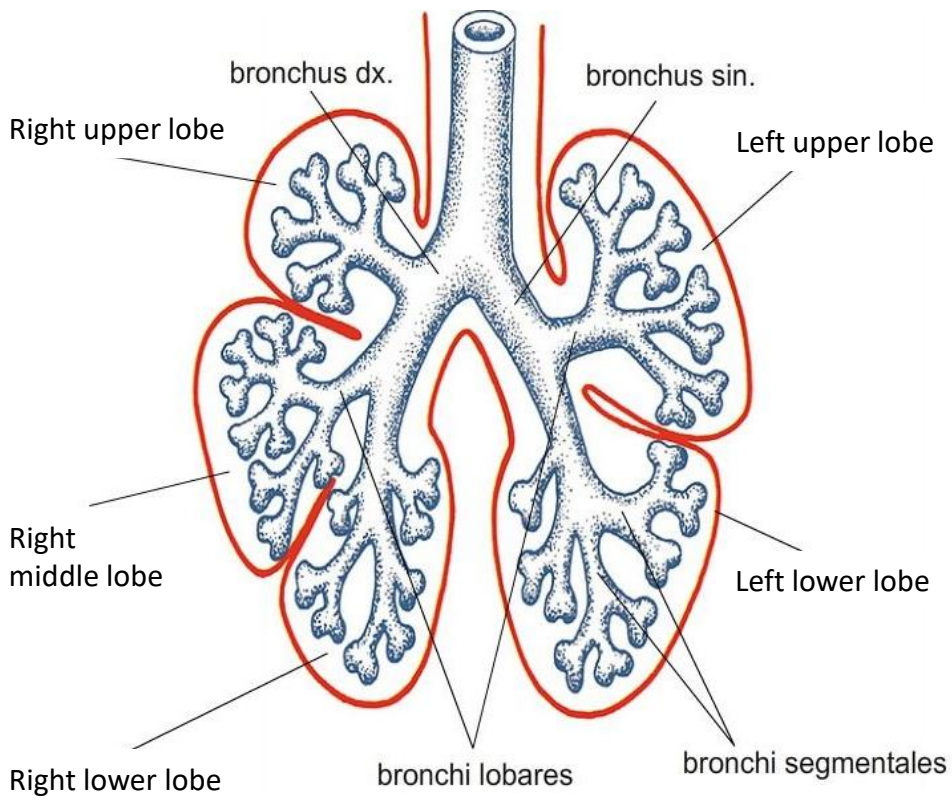

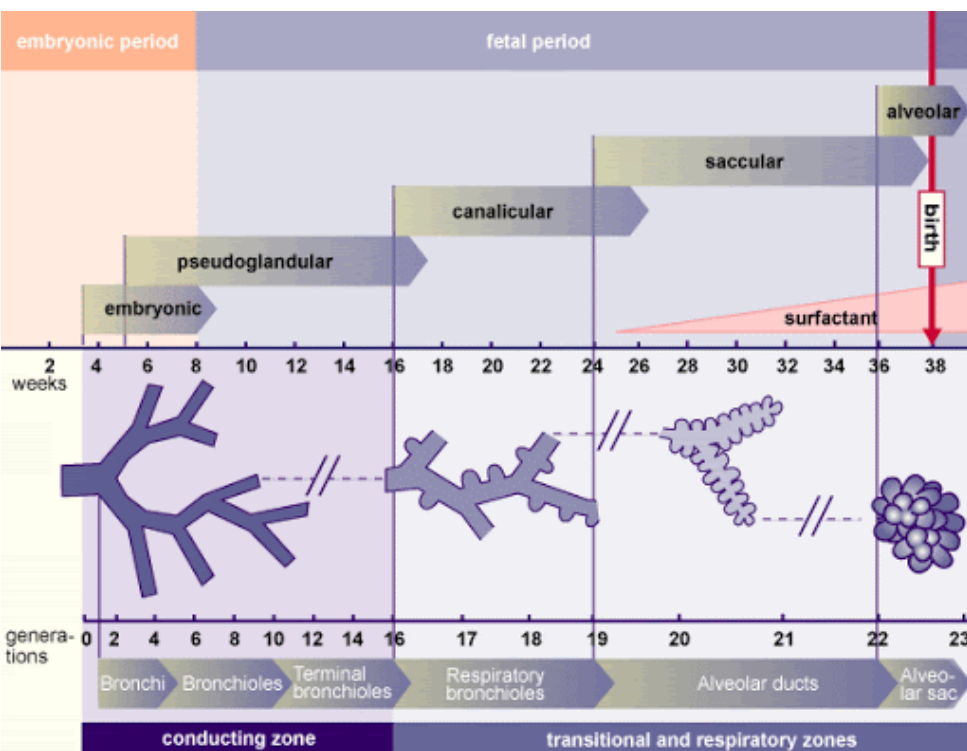

Human embryo (8th week)





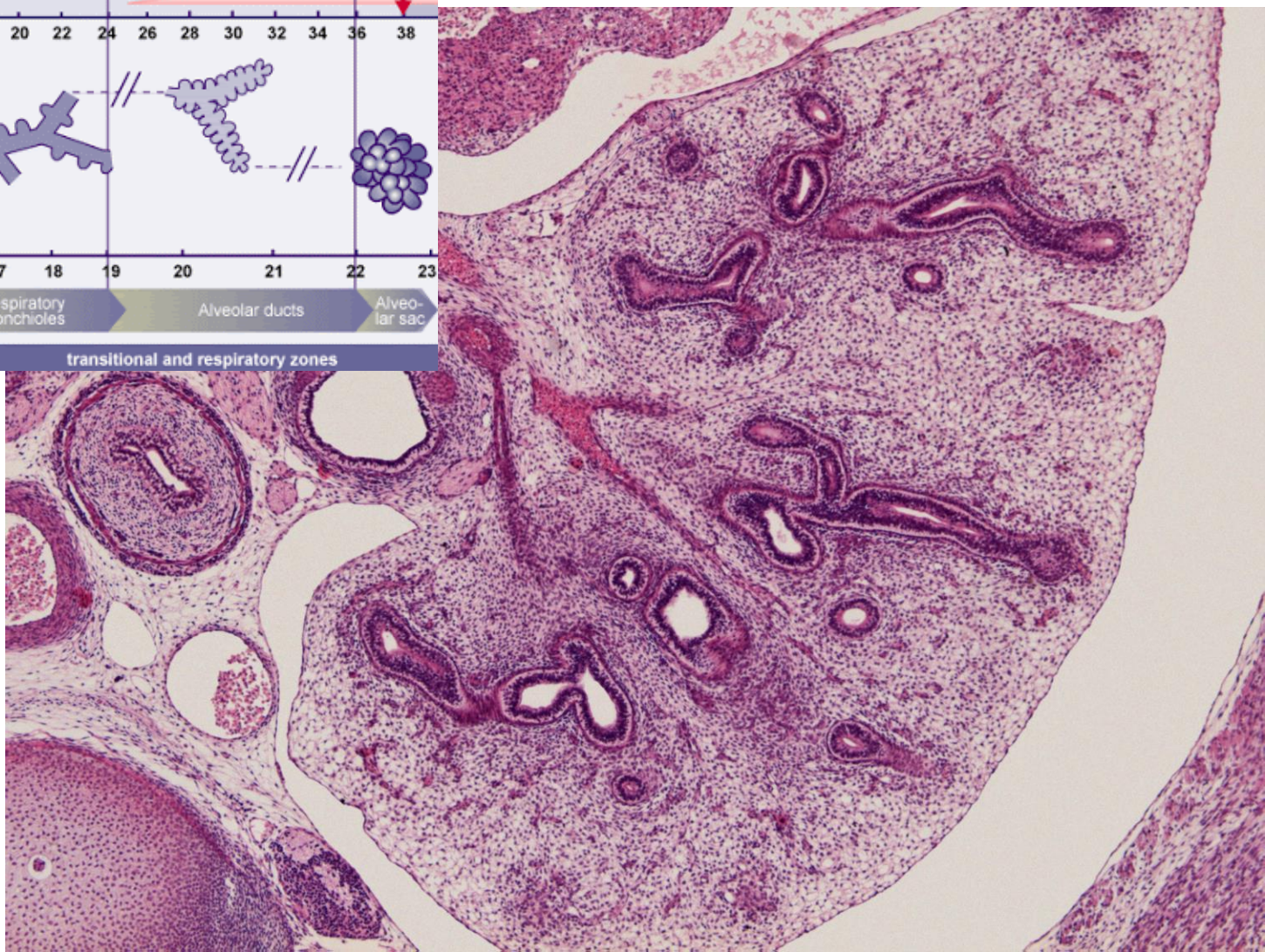

Slides

Respiratory system

- 24. Concha nasi
- 25. Epiglottis (HE)
- 26. Larynx
- 27. Trachea
- 28. Epiglottis (orcein)
- 29. Pulmo

Atlas EM

- Olfactory epithelium (23)
- Bronchiolus (60)
- Alveolar epithelium (61)
- Development of lung (83)