

Muscle tissue

Petr Vaňhara, PhD

Dept. Histology & Embryology Faculty of Medicine MU

pvanhara@med.muni.cz

General characteristic of muscle tissue

Hallmarks

- Unique cell architecture
- Excitability and contraction
- Mesodermal origin

Muscle tissue

- Skeletal
- Cardiac
- Smooth

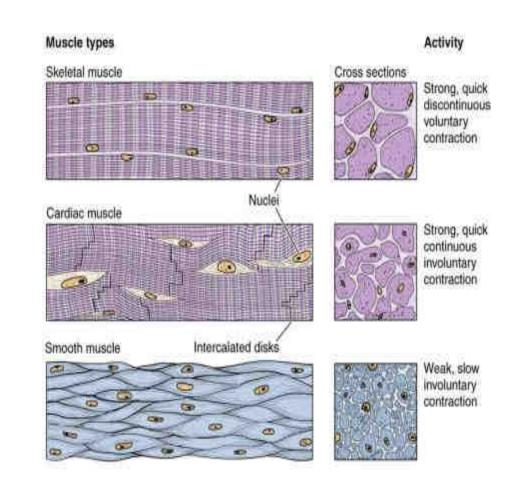

Histology of skeletal muscle tissue

- Composition: muscle cells + connective tissue, blood vessels
- Unique cell architecture long multinuclear cells muscle fibers (rhabdomyocytes)
- Long axis of cells is oriented parallel with direction of contraction
- Specific terminology:
 - cell membrane = sarcolemma
 - cytoplasm = sarcoplasm
 - sER = sarcoplasmic reticulum
 - Muscle fiber microscopic unit of skeletal muscle
 - Myofibril LM unit myofilaments unit of muscle fibers
 - Myofilaments filaments of actin and myosin (EM)

Connective tissue of skeletal muscle

- Containment
- Limit of expansion of the muscle
- Transmission of muscular forces
- Endomysium around each muscle cell (fiber)
- Perimysium around and among the primary bundles of muscle cells
- Epimysium dense irregular collagen c.t.,
 continuous with tendons and fascia
- Fascia dense regular collagen c.t.

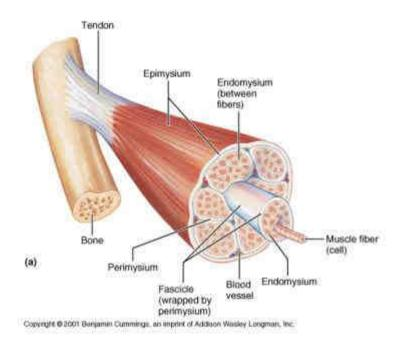

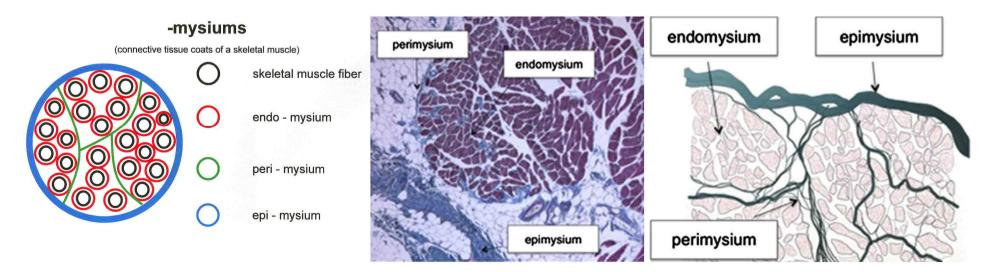

Connective tissue of skeletal muscle

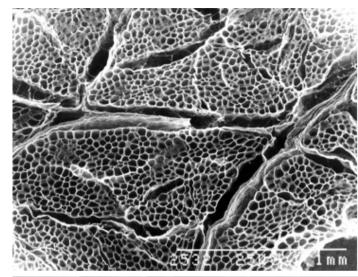



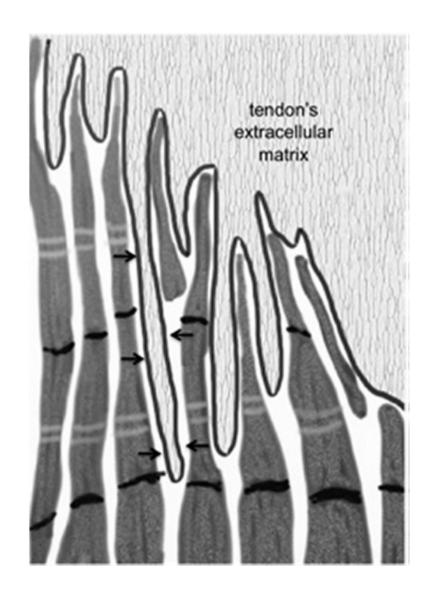

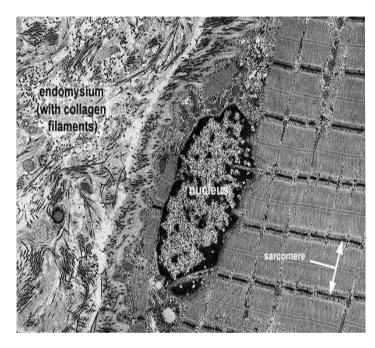





Structure of skeletal muscle

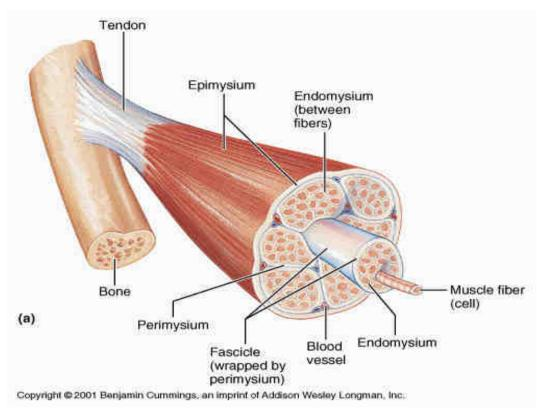

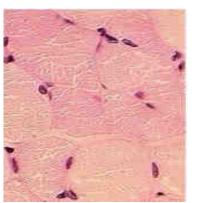

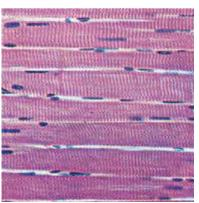

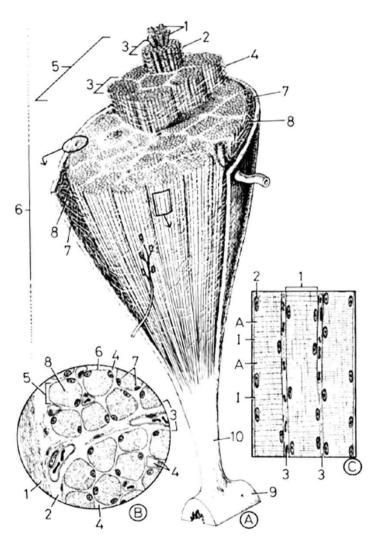

Structure of skeletal muscle

- morphological and functional unit: muscle fiber (rhabdomyocyte) elongated, cylindrical-shaped, multinucleated cell (syncytium)
- nuclei are located at the periphery (under sarcolemma)
- myofibrils show cross striation
- diameter of muscle fiber: 25-100 μm
- length: millimeters centimeters (up to 15)

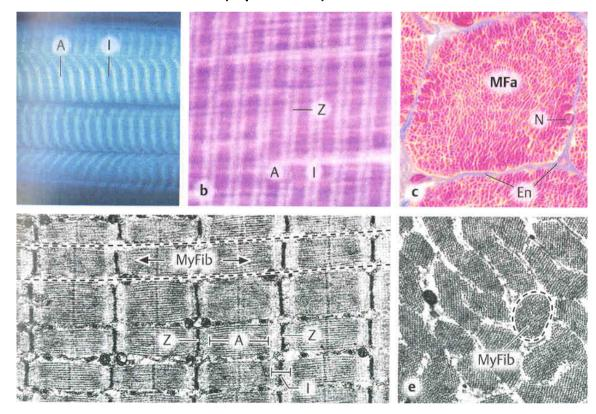

Classification of skeletal muscle fibers

- Myosin heavy chain (MHC) type I and II
- distinct metabolic, contractile, and motor-unit properties
- ATPase aktivity
- Twitch type
- Fast vs. slow
- Fiber color
- Red vs. white
- Myoglobin content
- Glycogen content
- Energy metabolism
- Endurance

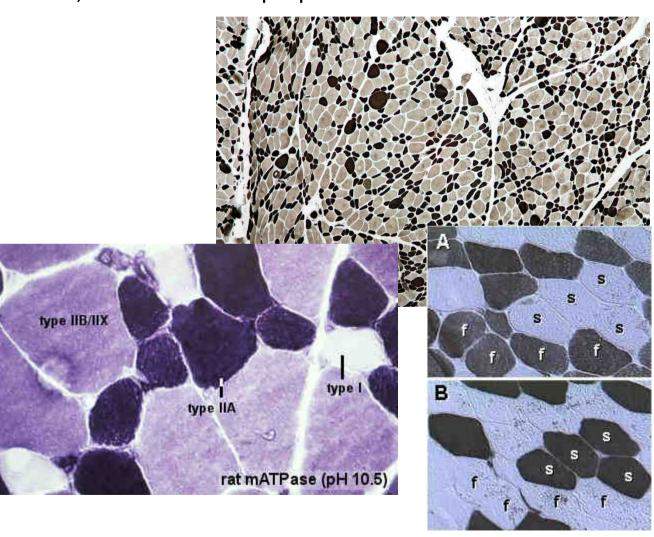

Classification of skeletal muscle fibers Fast and slow twitch fibers

1.Type I fibers

"red" or "slow twitch", small diameter muscle fibers with high resistance to fatigue, higher concentration of ATPase, relatively low glycogen content and lower concentration of SDH (succinatdehydrogenase) as well as - besides the above mentioned high myoglobin content - a large number of mitochondria. They are mainly found in the "red" musculature and possess a good energy supply due to being well capillarized. They are employed in long-lasting movements with limited development of force.

2.Type II fibers

"white" or "fast twitch", large diameter muscle fibers

1. Type IIA fibers:

"fast" or "fast twitch" fibers with a high fatigue tendency, high content of glycolytic and oxidative enzymes that are needed with longer lasting contractions with relatively higher development of force.

2. Type IIB fibers:

fast, easily fatigued fibers with high glycogen and low mitochondria content. Their energy supply occurs very rapidly, mainly via glycolysis, which is important for short or intermittent strain with a high amount of force development.

3. Type IIC fibers:

so-called intermediary fibers, which can be ordered between types I and II and, depending on the training, develop more type I or more type II characteristics.

Properties	Type I fibers	Type IIA fibers	Type IIX fibers
Motor Unit Type	Slow Oxidative (SO)	Fast Oxidative/Glycolytic (FOG)	Fast Glycolytic (FG)
Twitch Speed	Slow	Fast	Fast
Twitch Force	Small	Medium	Large
Resistance to fatigue	High	High	Low
Glycogen Content	Low	High	High
Capillary Supply	Rich	Rich	Poor
Myoglobin	High	High	Low
Red Color	Dark	Dark	Pale
Mitochondrial density	High	High	Low
Capillary density	High	Intermediate	Low
Oxidative Enzyme Capacity	High	Intermediate-high	Low
Z-Line Width	Intermediate	Wide	Narrow
Alkaline ATPase Activity	Low	High	High
Acidic ATPase Activity	High	Medium-high	Low

Ultrastructure of rhabdomyocyte

Muscle fiber = myofiber = syncitium = rhabdomyocyte

Muscle fiber – morphologic and functional unit of skeletal muscle [\emptyset 25 – 100 μ m]

Myofibrils – compartment of fiber sarcoplasm [Ø $0.5 - 1.5 \mu m$]

Sarcomere – the smallest contractile unit [2.5 µm], serial arrangement in myofibrils

Myofilaments – actin and myosin, are organized into sarcomeres [Ø 8 and 15 nm]

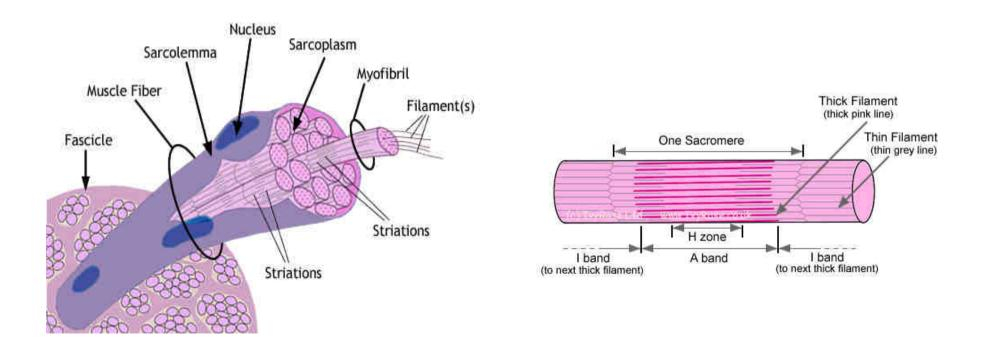

Ultrastructure of rhabdomyocyte

Sarcoplasm:

Nuclei, Mitochondria, Golgi apparatus, Glycogen (β granules)

Sarcoplasmic reticulum (smooth ER) – reservoir of Ca²⁺

Myofibrils (parallel to the length of the muscle fiber)

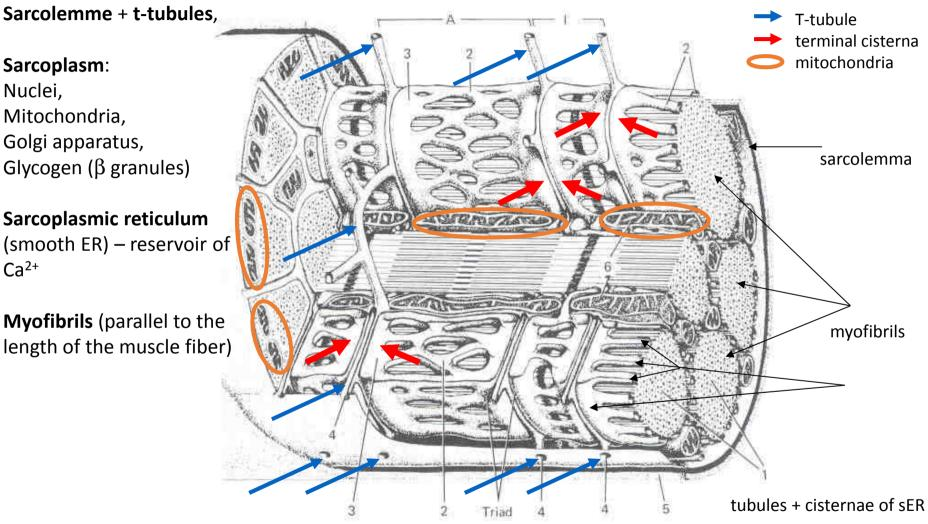

Myofibrils

– elongated structures [Ø $0.5 - 1.5 \mu$] in sarcoplasm of muscle fiber oriented in parallel to the length of the fiber,

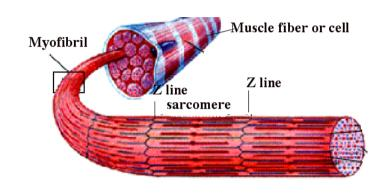

- Actin + myosin myofilaments
- Sarcomere
- Z-line
- M-line and H-zone
- I-band, A-band

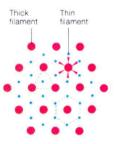

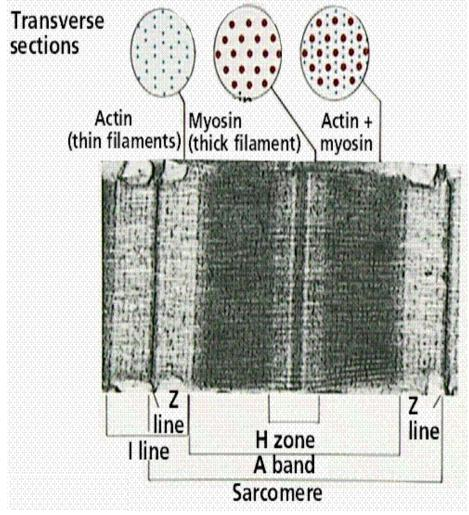

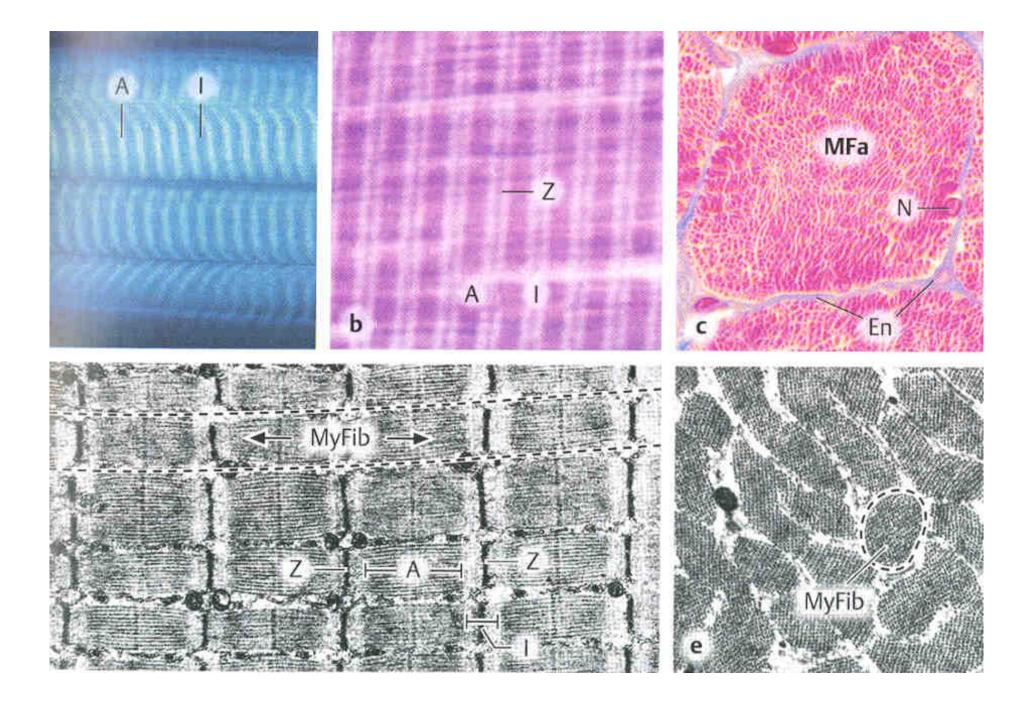

Sarcomere

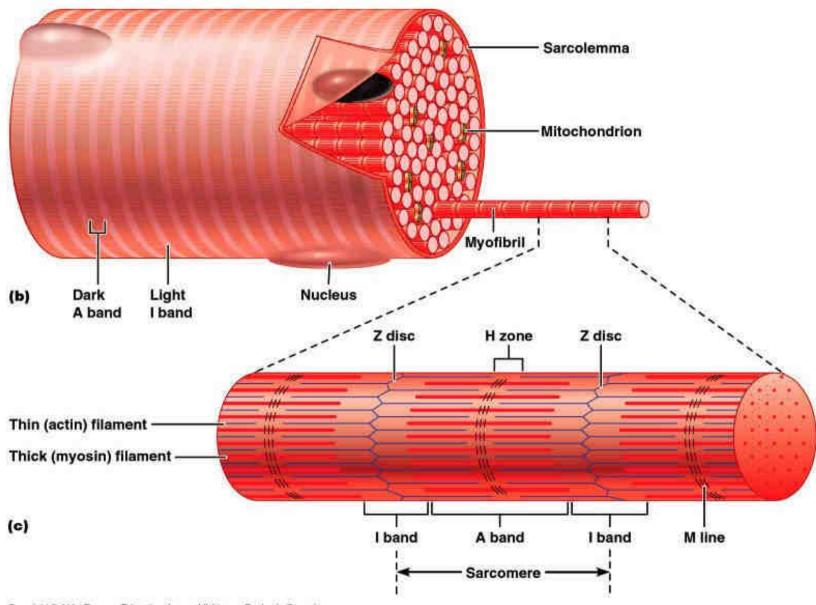

Copyright © 2004 Pearson Education, Inc., publishing as Benjamin Cummings.

Sarcomere

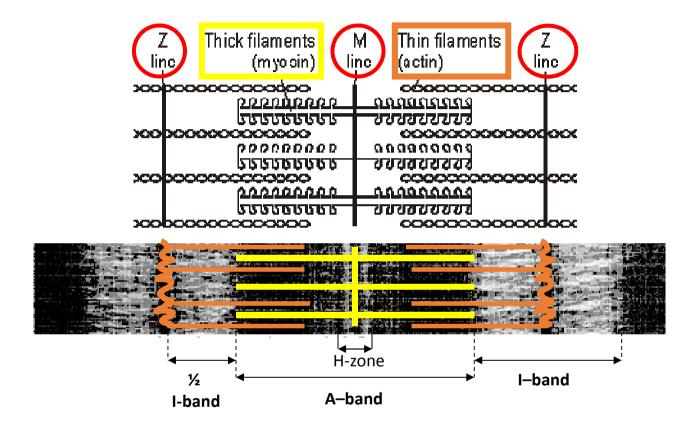

Sarcomere

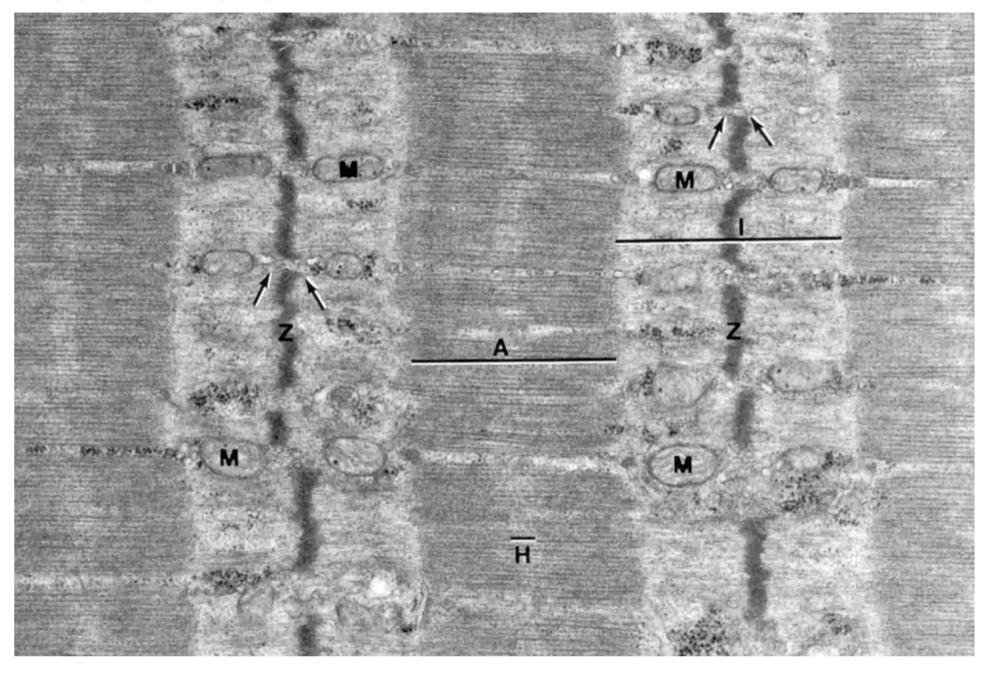

Sarcoplasmic reticulum, t-tubule

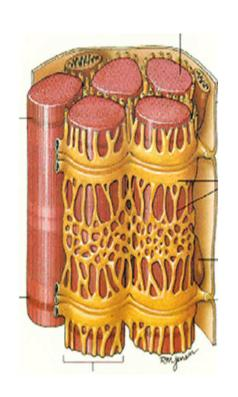

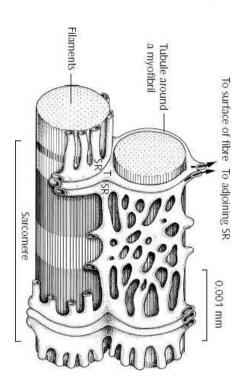

Terminal cisterna T-tubule Terminal cisterna

TRIAD

communicating intracellular cavities around myofibrils, separated from cytosol **terminal cisternae** ("junction") and **longitudinal tubules** ("L" system). reservoir of Ca ions

T-tubules ("T" system) are invaginations of sarcoplasm and bring action potential to terminal cisternae change permeability of membrane for Ca ions

Sarcoplasmic reticulum, t-tubule

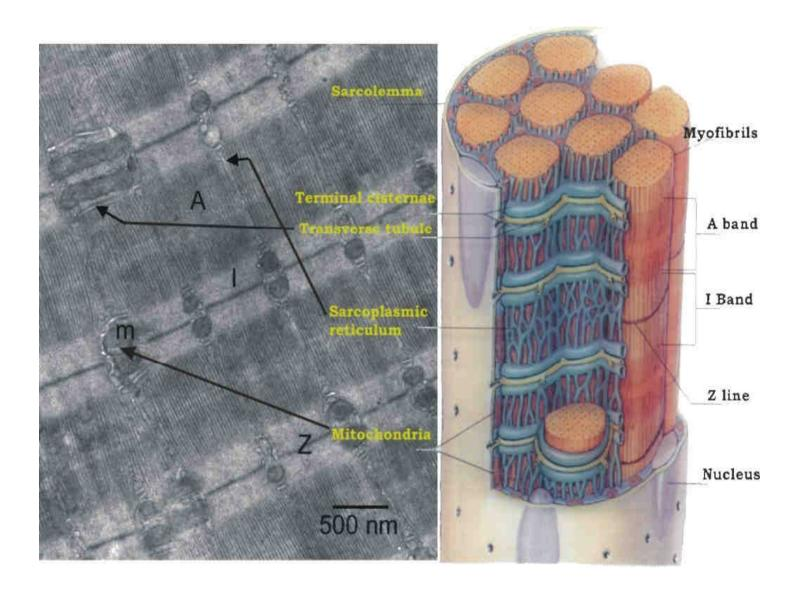

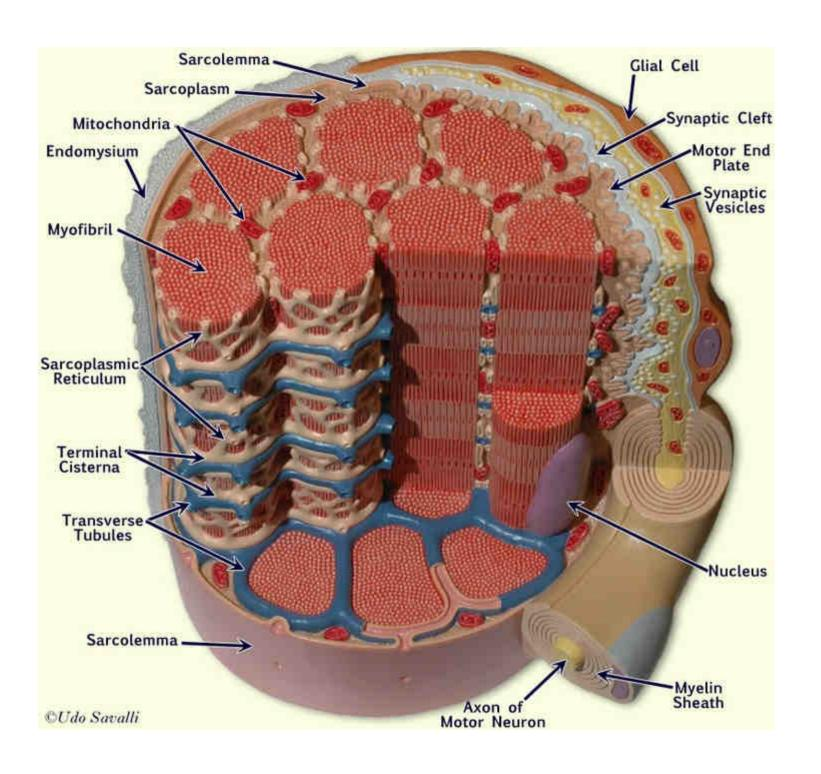

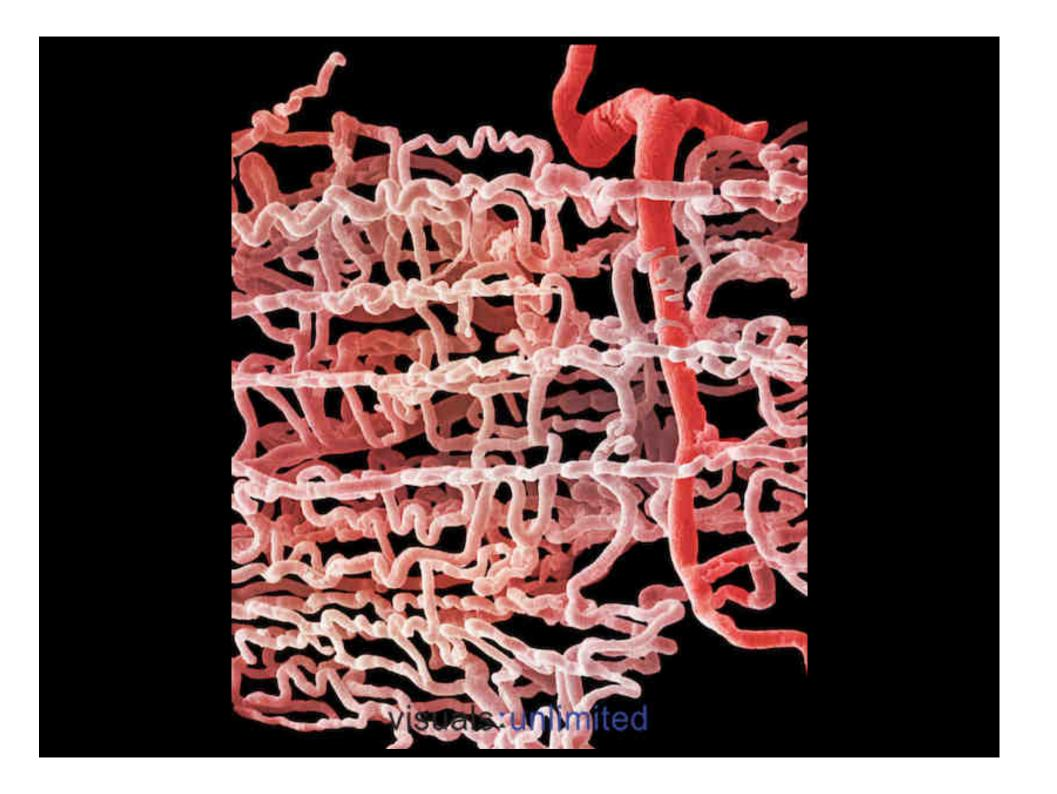

Thin myofilaments

Fibrilar actin (F-actin)

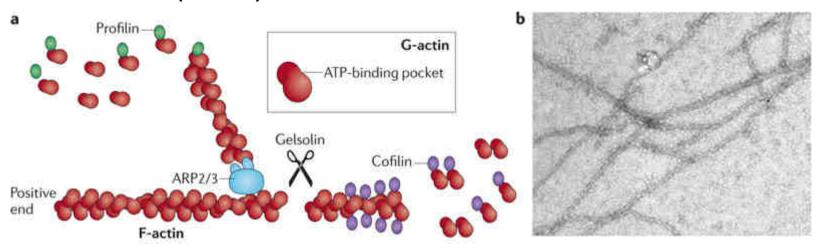

- Tropomyosin thin double helix in groove of actin double helix, spans 7 monomers of G-actin
- Troponin complex of 3 globular proteins
 - TnT (Troponin T) binds tropomyosin
 - TnC (Troponin C) binds calcium
 - Tnl (Troponin I) inhibits interaction between thick and thin filaments

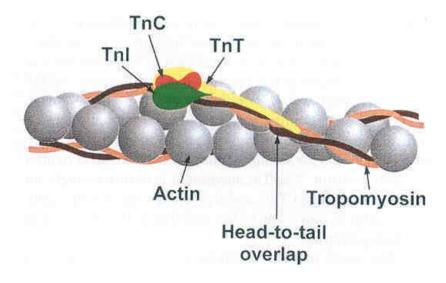

Thick myofilaments

- Myosin
- Large polypeptide, golf stick shape
- Bundles of myosin molecules form thick myofilament

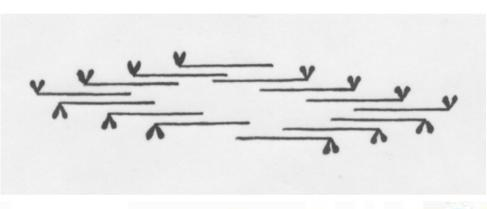

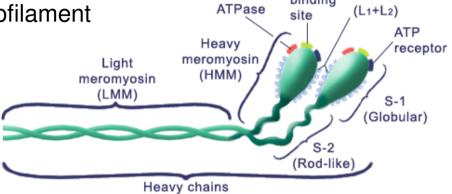

Light

chains

Actin

binding

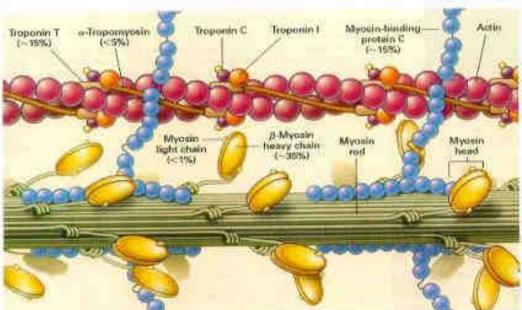

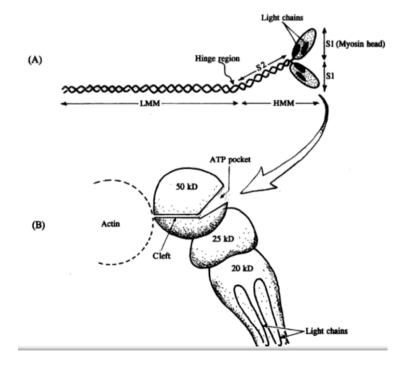

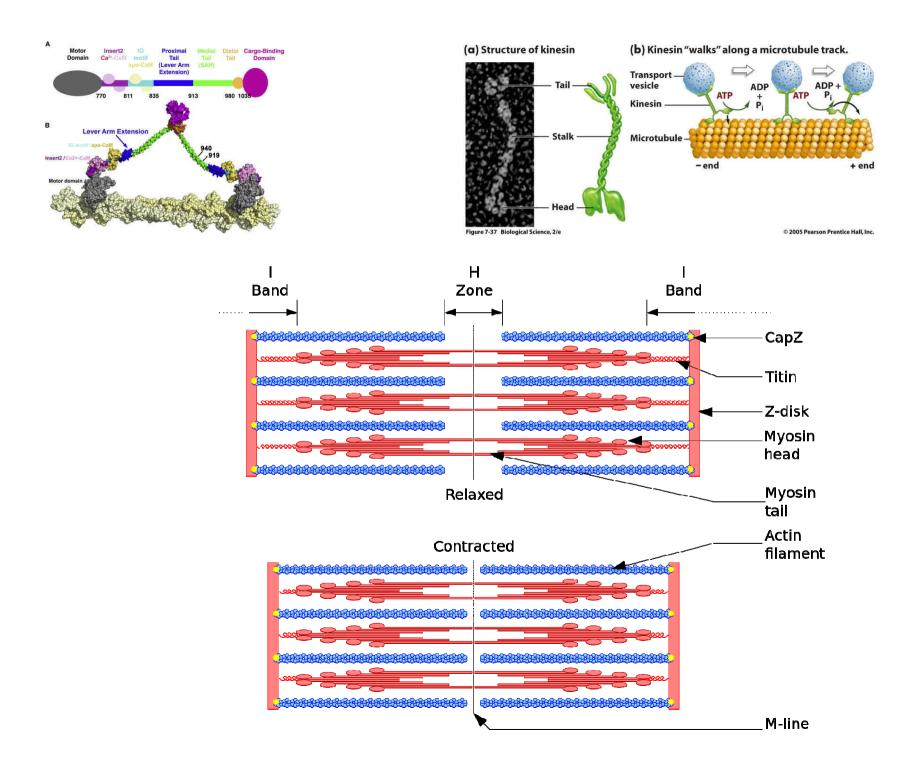

Contraction

- Propagation of action potential (depolarization) via T-tubule (= invagination of sarcolemma)
- Change of terminal cisternae permeability releasing of Ca⁺ ions increases their concentration in sarcoplasm
- Myosin binds actin sarcomera then shortens by sliding movement contraction
- Relaxation: repolarization, decreasing of Ca²⁺ ions concentration, inactivation of binding sites of actin for myosin

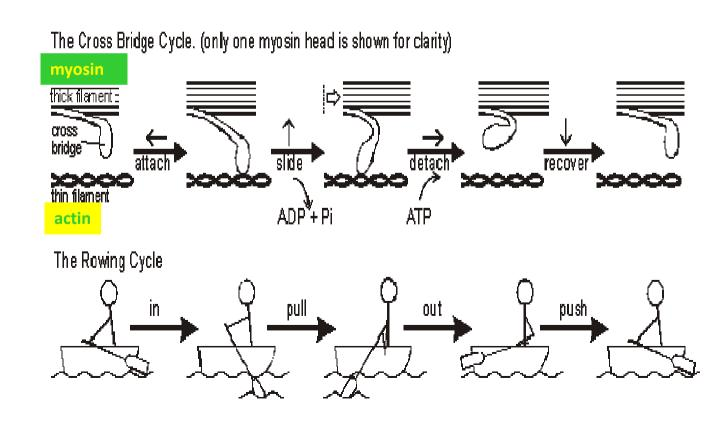

Contraction

Impulse along motor neuron axon Depolarization of presynpatic membrane (Na⁺ influx) Synaptic vesicle fuse with presynaptic membrane Acetylcholine exocyted to synaptic cleft Acetylcholine diffuse over synaptic cleft Acetylcholine bind to receptors in postsynaptic membrane

T-tubules depolarization

Depolarization of terminal cisternae of sER Depolarization of complete sER Release of Call+ from sER to sarcoplasm Call+ binds TnC

Troponin complex changes configuration Tnl removed from actin-myosin binding sites Globular parts of myosin bind to actin ATPase in globular parts of myosin activated Energy generated from ATP \rightarrow ADP + Pi Movement of globular parts of myosin Actin myofilament drag to the center of sarcomere Sarcomere contracts (I-band shortens) Myofibrils contracted Muscle fiber contracted

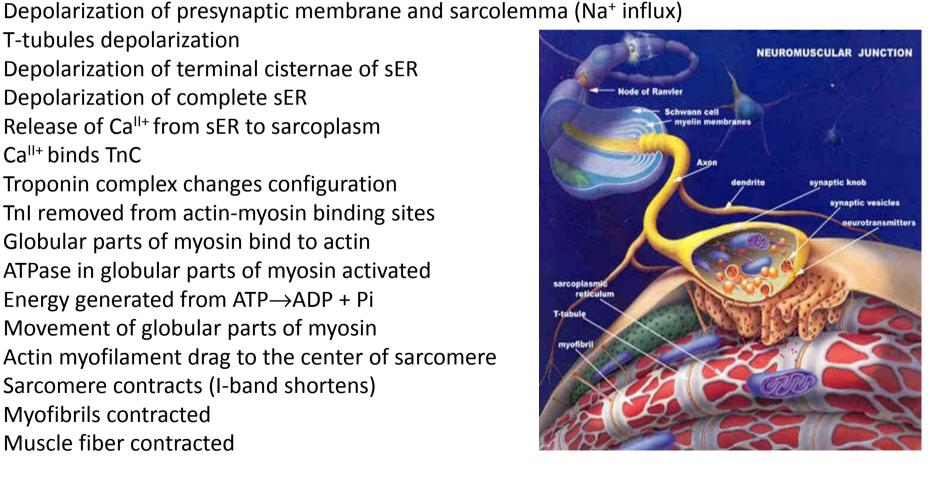



Neuromuscular junction

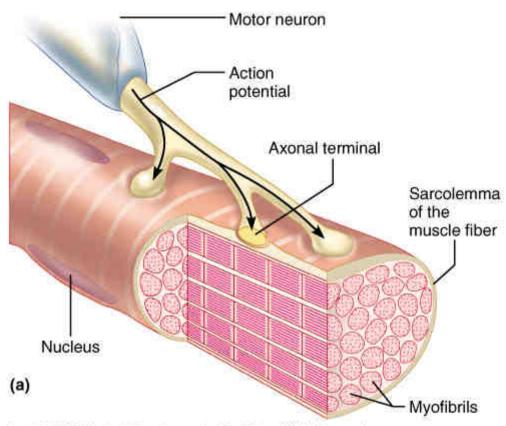

Copyright @ 2001 Benjamin Cummings; an imprint of Addison Wesley Longman, Inc.

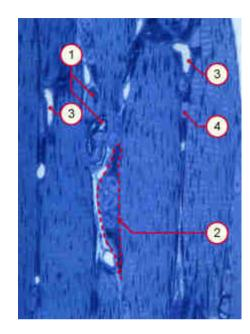

- 1 Myelinated axons
- 2 Neuromuscular junction
- 3 Capillaries
- 4 Muscle fiber nucleus

Costameres

- Structural components linking myofibrils to sarcolemma
- Circumferential alignment
- dystrophin-associated glycoprotein (DAG) complex
 - links internal cytoskelet to ECM
 - Integrity of muscle fiber

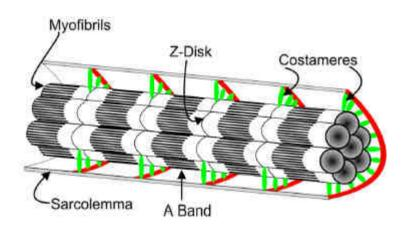

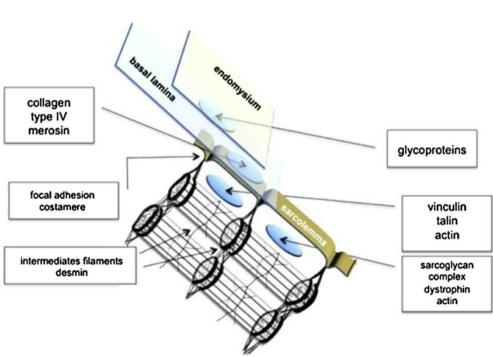

Duchenne muscular dystrophy

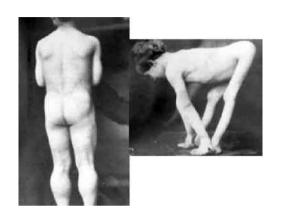

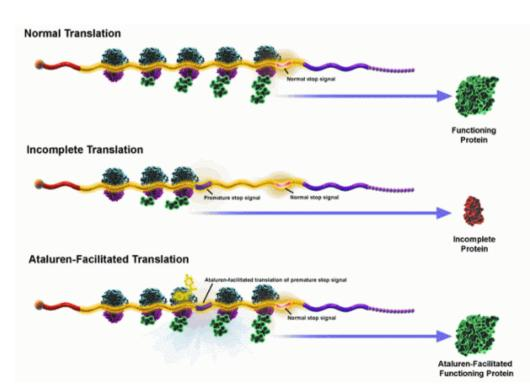

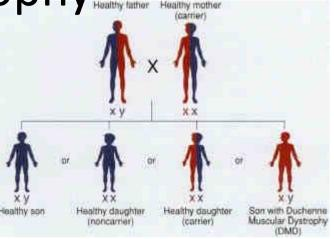

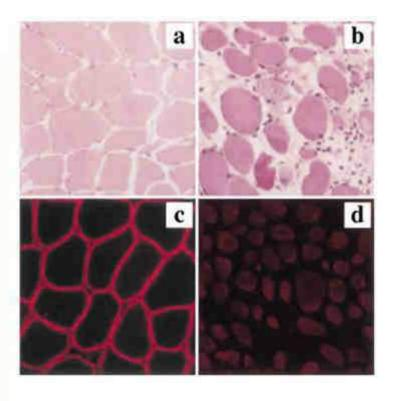

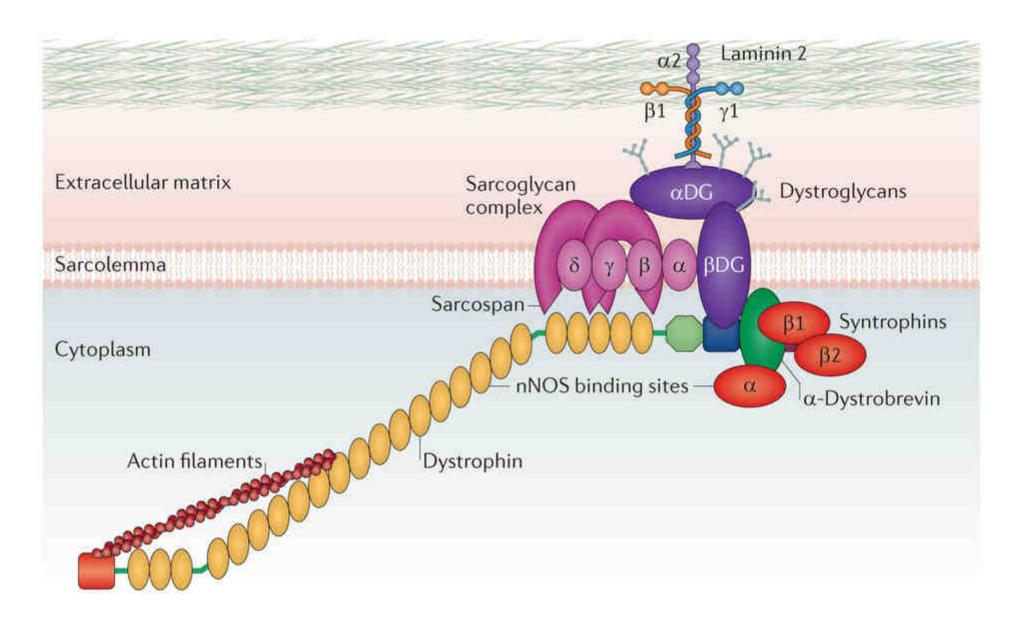

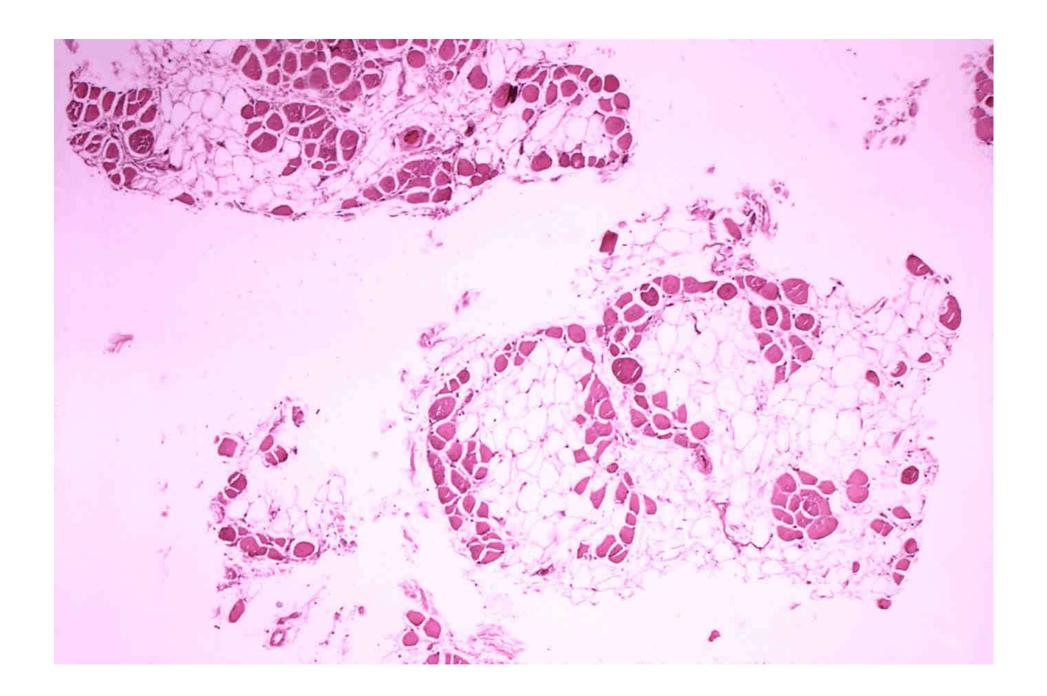

BREAK

Histology of skeletal muscle tissue - myocardium

made up of long branched fiber (cells) – cardiomyocytes,

- cardiomyocytes are <u>cylindrical cells</u>, branched on one or both ends (Y, X shaped cells),
- Sarcoplasm: single nucleus in the center of cell, striated myofibrils, numerous mitochondria,
- cells are attached to one another by end-to-end junctions intercalated discs.

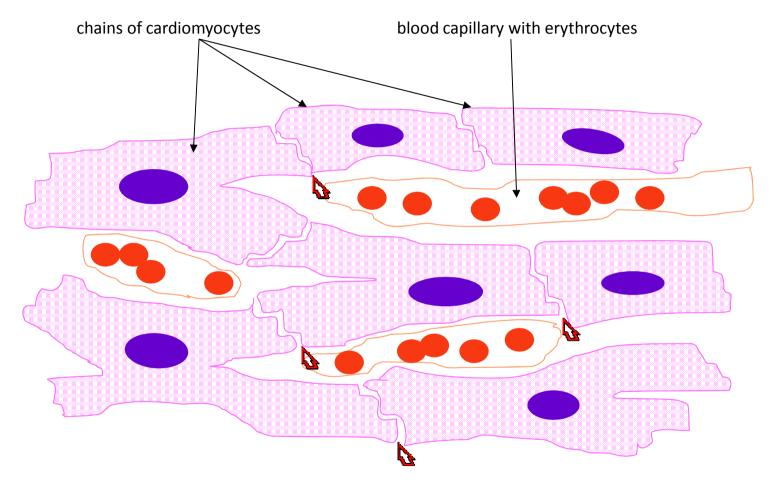

Intercalated disc

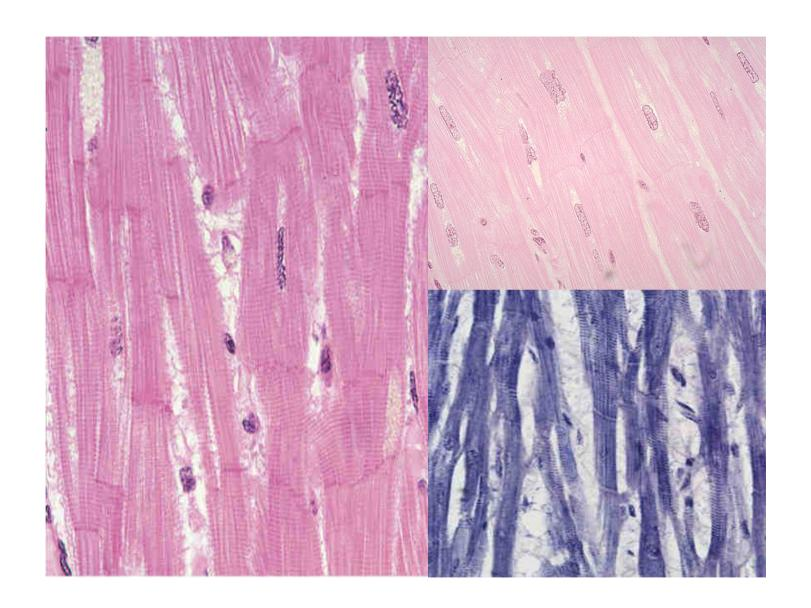





FIG. 10-10 CARDIAC MUSCLE

CARDIAC MUSCLE TISSUES COMPARED TO SKELETAL

- no triads, but diads: 1 t-tubule + 1 cisterna
- t-tubules around the sarcomeres at the Z lines rather than at the zone of overlap
- sarcoplasmic reticulum via its tubules contact sarcolemma as well as the t-tubules
- cardiac muscle cells are totally dependent on aerobic metabolism to obtain the energy
- large numbers of mitochondria in sarcoplasm and abundant reserves of myoglobin (to store oxygen)
- abundant glycogen and lipid inclusions

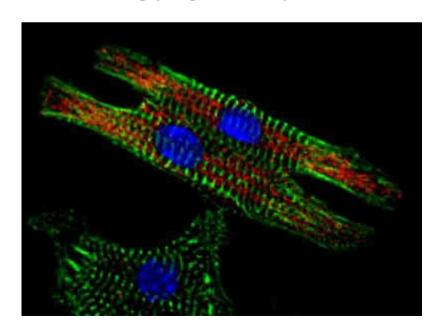

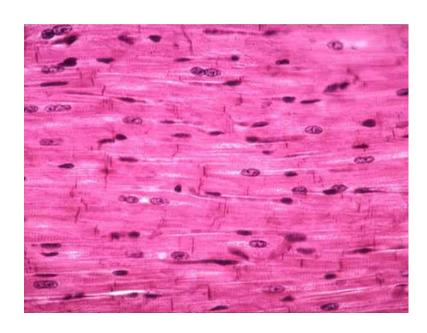

Intercalated disc

- "scalariform" shape of cell ends
- fasciae adherentes (adhesion of cells)
- Nexus (quick intercellular communication transport of ions, electric impulses, information)

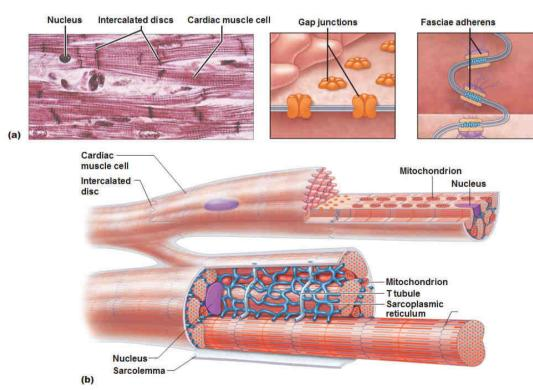

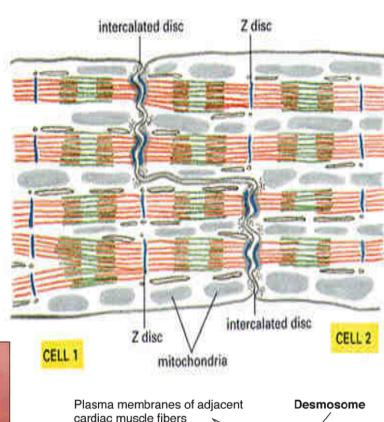

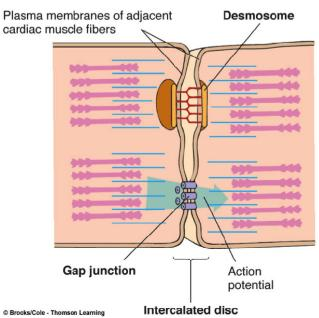

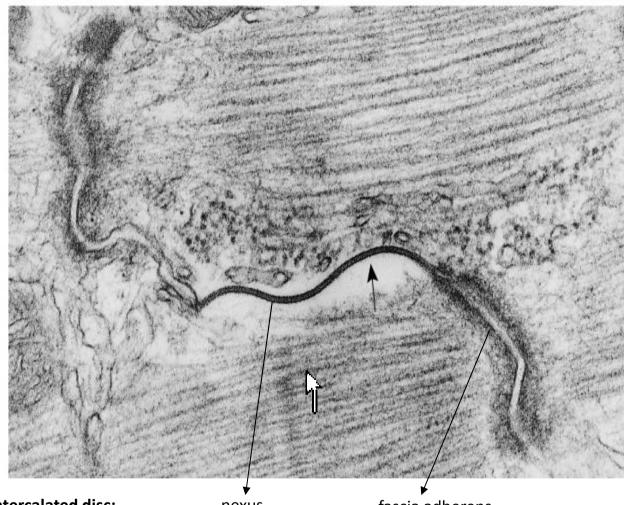

Intercalated disc: nexus fascia adherens

Myofibril of cardiomyocyte

- Actin + myosin myofilaments
- Sarcomere
- Z-line
- M-line and H-zone
- I-band, A-band
- T-tubule + 1 cisterna = diad (around Z-line)

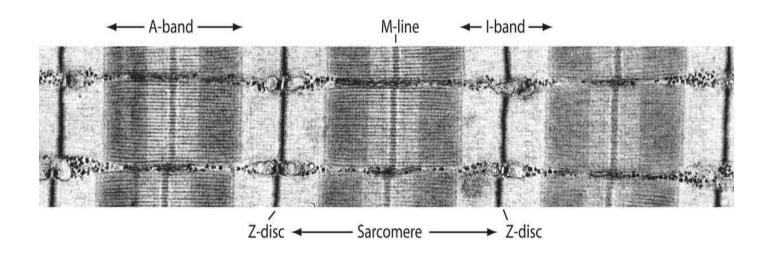

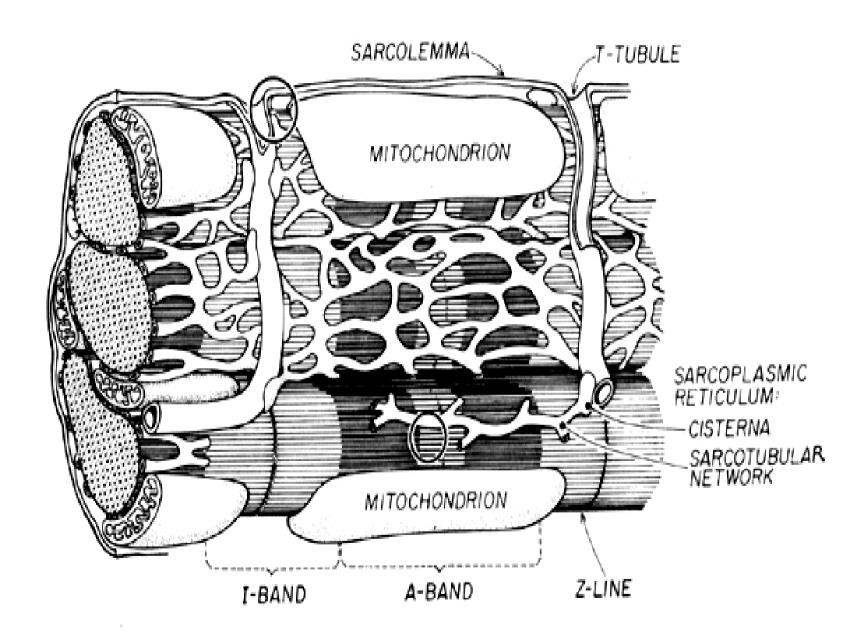

Purkinje fibers

- are located in the inner layer of heart ventricle wall
- are specialized cells fibers that conduct an electrical stimuli or impulses that enables the heart to contract in a coordinated fashion
- numerous sodium ion channels and mitochondria, fewer myofibrils

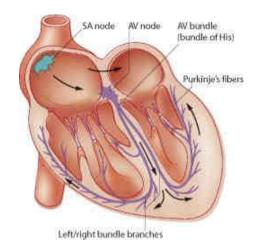

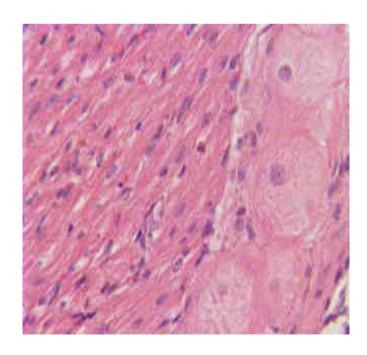

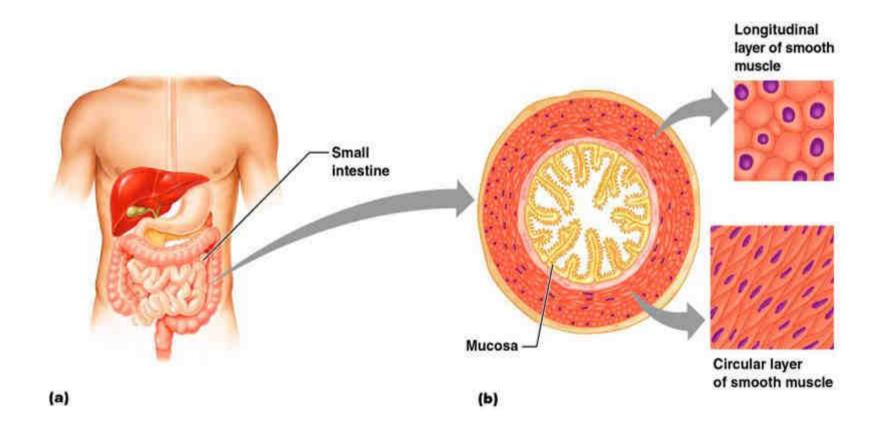

- spindle shaped cells (leiomyocytes) with myofilaments not arranged into myofibrils (no striation), 1 nucleus in the centre of the cell
- myofilaments form bands throughout the cell
- actin filaments attach to the sarcolemma by focal adhesions or to the dense bodies substituting Z-lines in sarcoplasm
- calmodulin
- sarcoplasmic reticulum forms only tubules, Ca ions are transported to the cell via pinocytic vesicles
- zonulae occludentes and nexuses connect cells

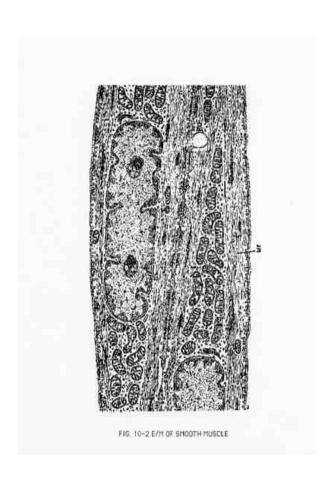

Caveolae are equivalent to t-tubule and in their membrane ions channel are present to bring Ca needed fo Contraction.

Caveolae are in contact with sarcoplasmic reticulum.

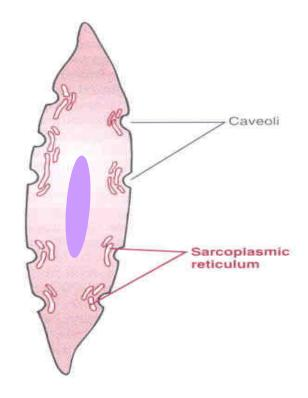





Contracted smooth muscle cell

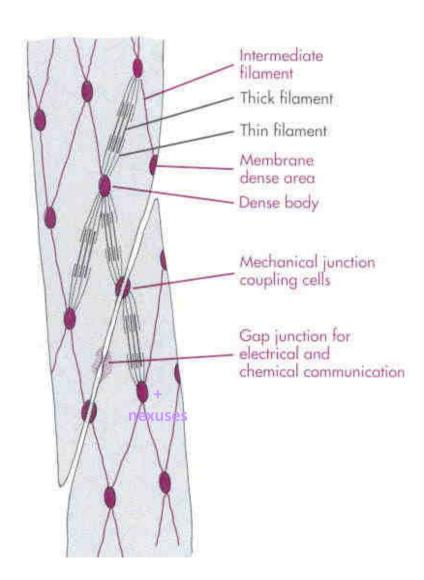

Leiomyocytes are arranged into layers in walls of hollow (usually tubular) organs

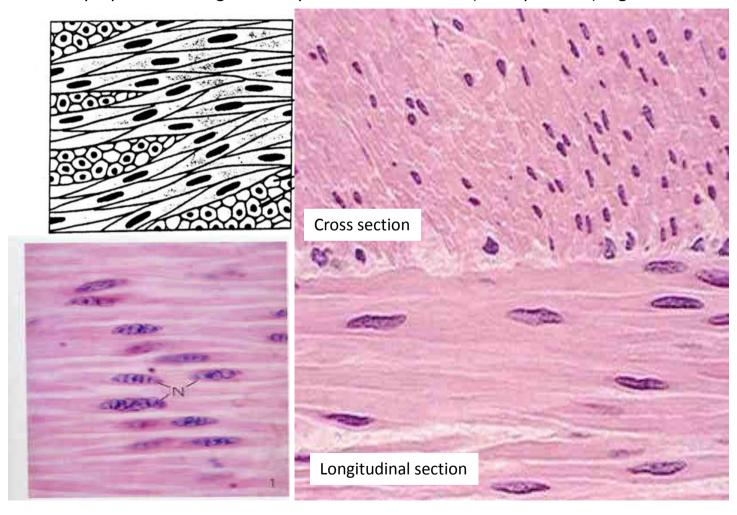

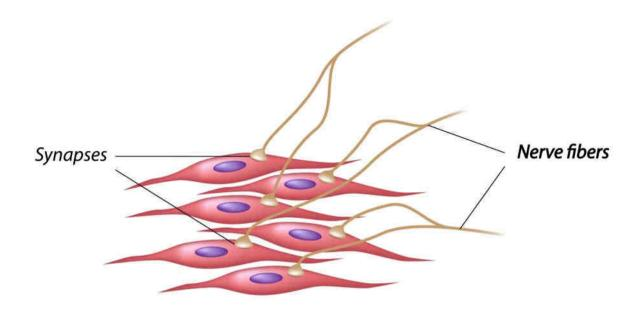

Multiunit Smooth Muscle

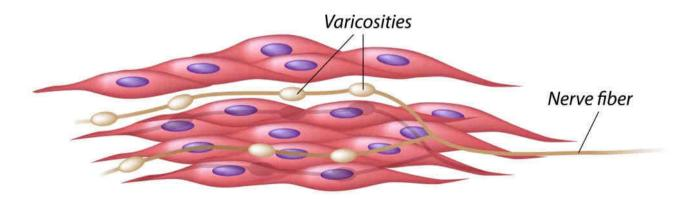

Single-unit Smooth Muscle

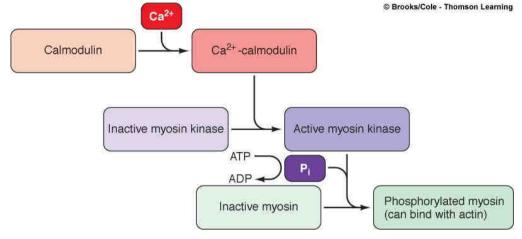

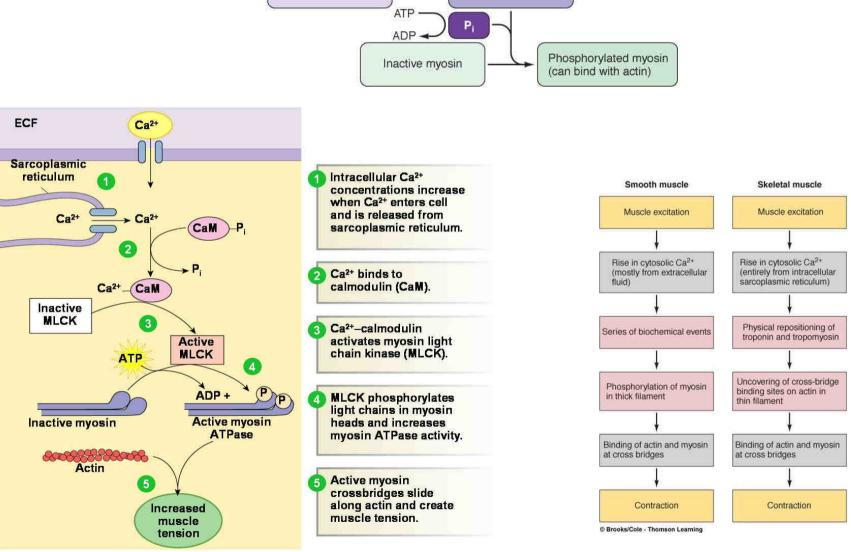

Summary

Hallmark	Skeletal muscle	Cardiac muscle	Smooth muscle
Cells	Thick, long, cylindrical, non-branched	Branched, cylindrical	Small, spindle- shaped
Nuclei	Abundant, peripherally	1-2, centrally	1, centrally
Filaments ratio (thin:thick)	6:1	6:1	12:1
sER and myofibrils	Regular sER around myofibrils	Less regular sER, myofibrils less apparent	Less regular sER, myofibrils not developer
T tubules	Between A-I band, triads	Z lines, diads	Not developer
Motor end plate	Present	Not present	Not present
Motor regulation	Voluntary control	No voluntary control	No voluntary control
Other	Bundles, c.t.	Intercalated discs	Caveoli, overlapping cells

Embryonic development

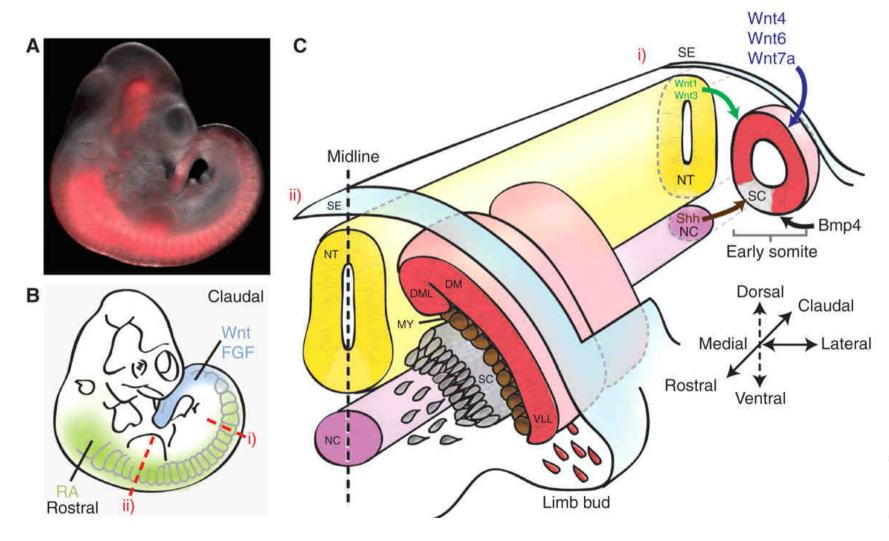



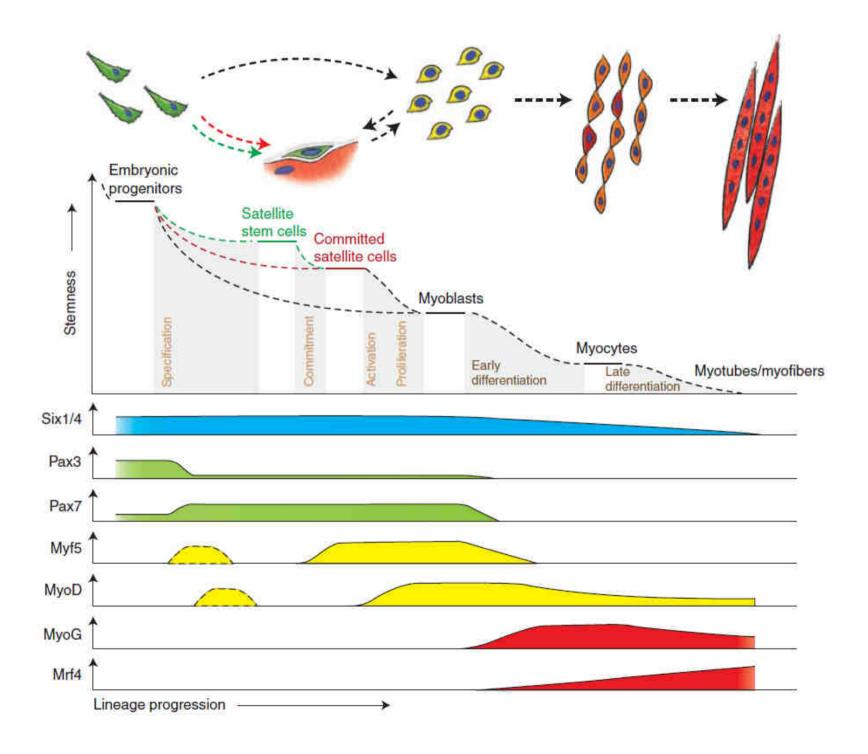

Regeneration

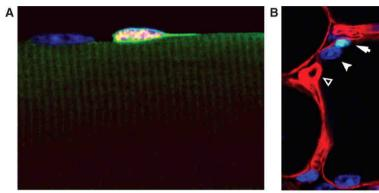

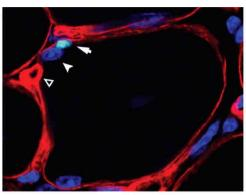

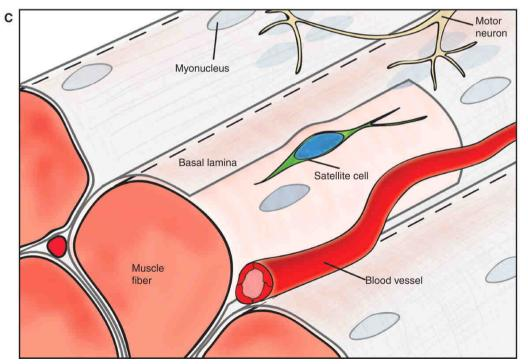

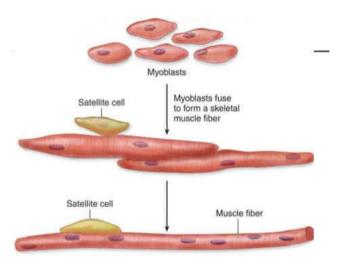



Regeneration

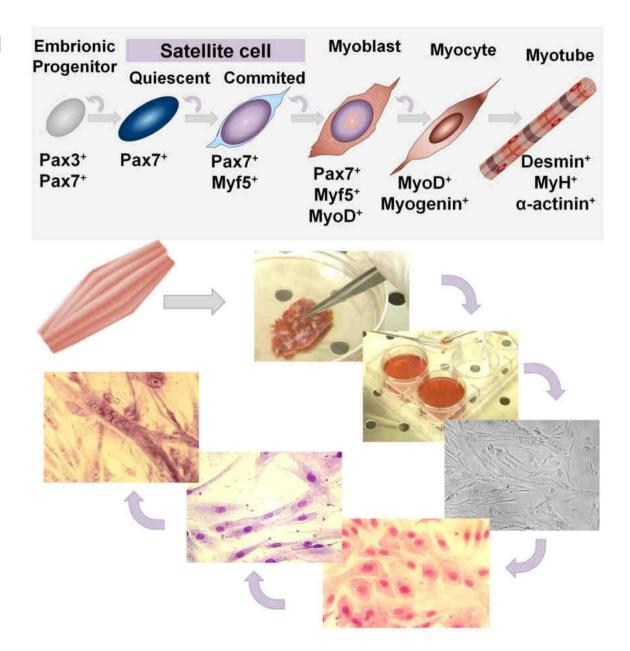

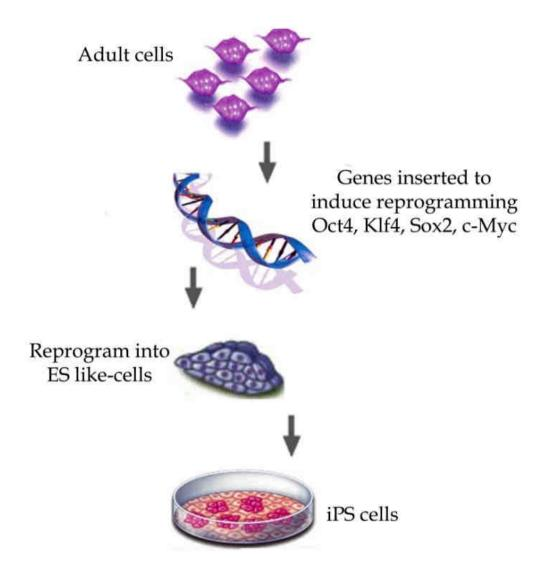

https://www.youtube.com/watch?v=b1WD564sjWw

Tissue engineering

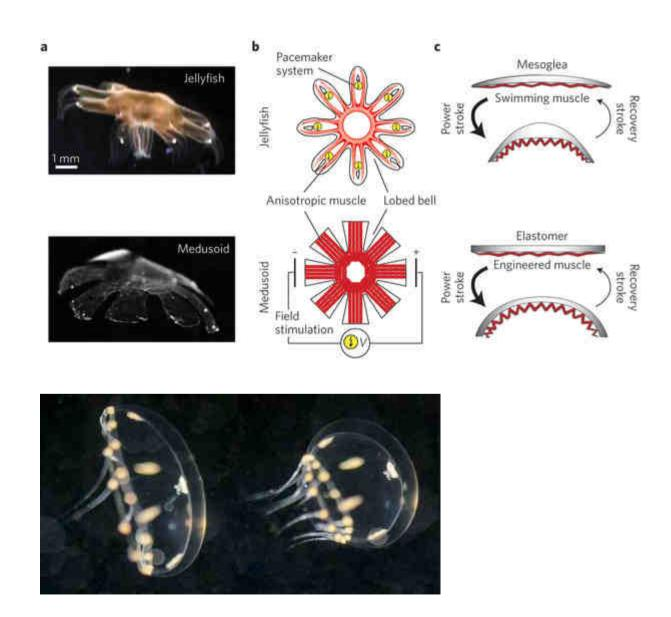

Thank you for attention

pvanhara@med.muni.cz

http://www.med.muni.cz/histology



