Kosti ruky – ossa manus

# Ossa manus



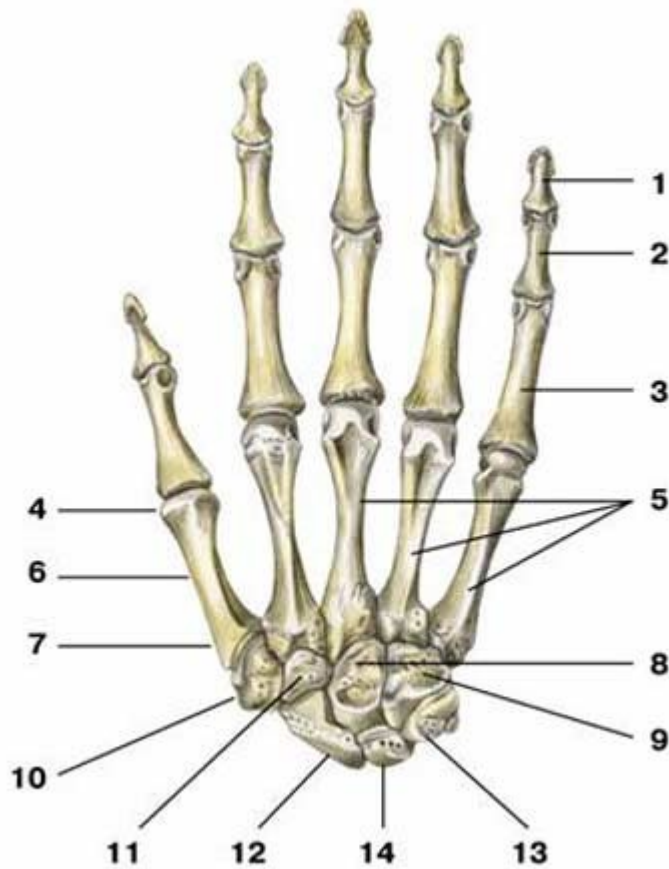

- 1 - distal phalanx sistalis
- 2 - phalanx media
- 3 - phalanx proximalis
- 4 - caput ossis metacarpalis
- 5 - os metacarpi
- 6 - corpus ossis metacarpi
- 7 - basis ossis metacarpi
- 8 - capitatum
- 9 - hamatum
- 10 - trapezium
- 11 - trapezoideum
- 12 - scaphoideum
- 13 - triquetrum
- 14 - lunare

# Člunkovitá kost – os scaphoideum



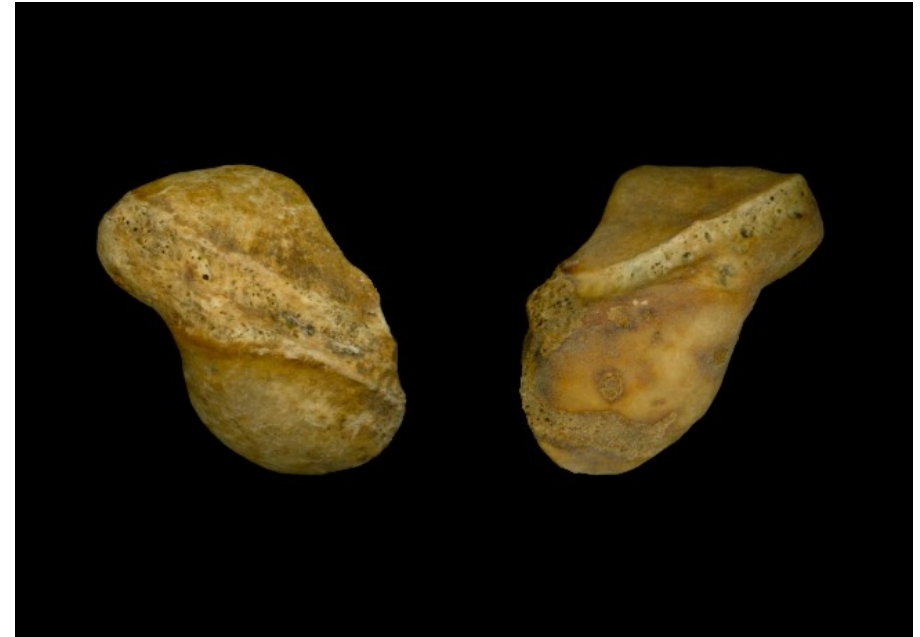

Skloubení s:

radiem  
os trapezium  
os lunatum  
os capitatum

# Poloměsíčitá kost - os lunatum



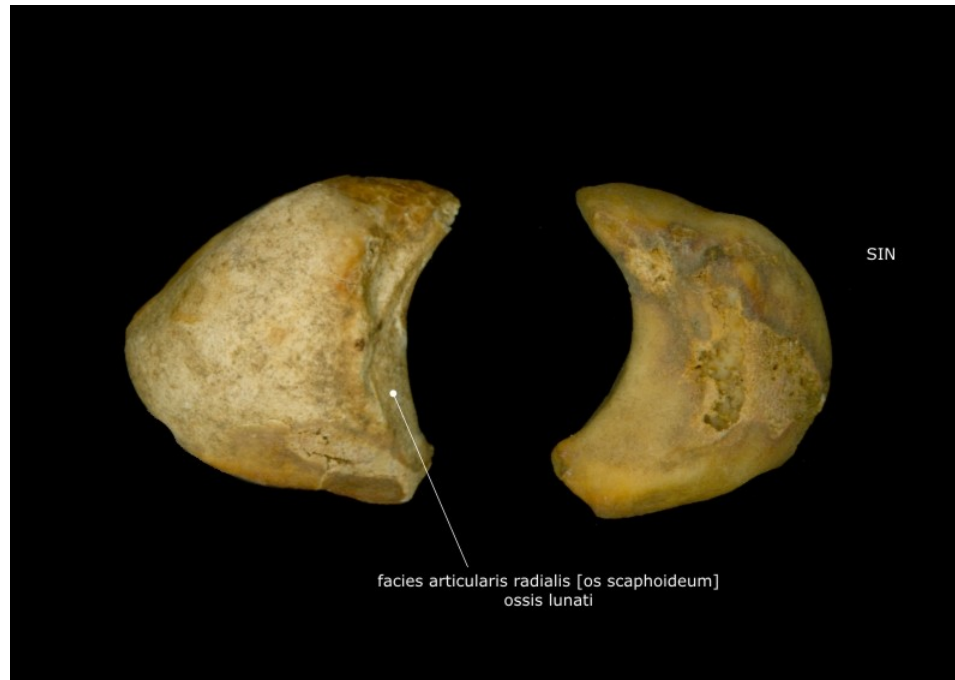

Skloubení s:

radiem  
os spaphoieum  
os lunatum  
os triquetrum

# Trojhranná kost – Os triquetrum



Skloubení s:            os metacarpi primum et secundum  
                             os os scaphoideum a trapezoideum  
                             žlábek pro musculus flexor carpi radialis

Tuberculum ossis trapezii

# Hrášková kost - os pisiforme



Skloubení s:

os scaphoideum  
os trapezium, os capitatum  
os hamatum

# Sedlová kost – os trapezium



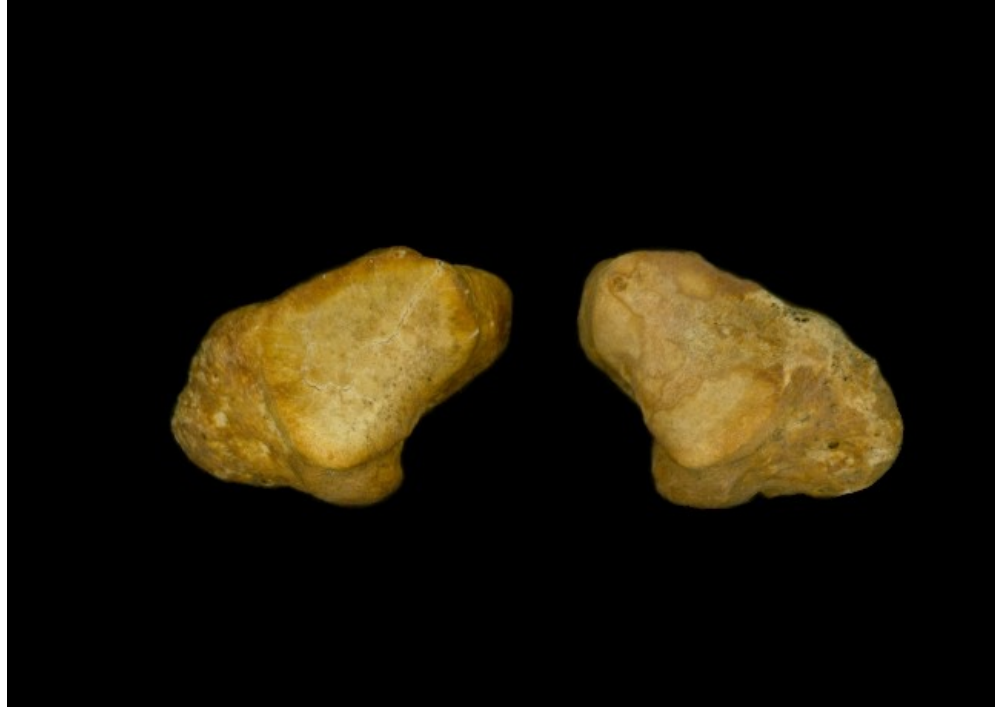

Skloubení s:

os metacarpi primum et secundum  
os hamatum

# Botičková kost – os trapezoideum



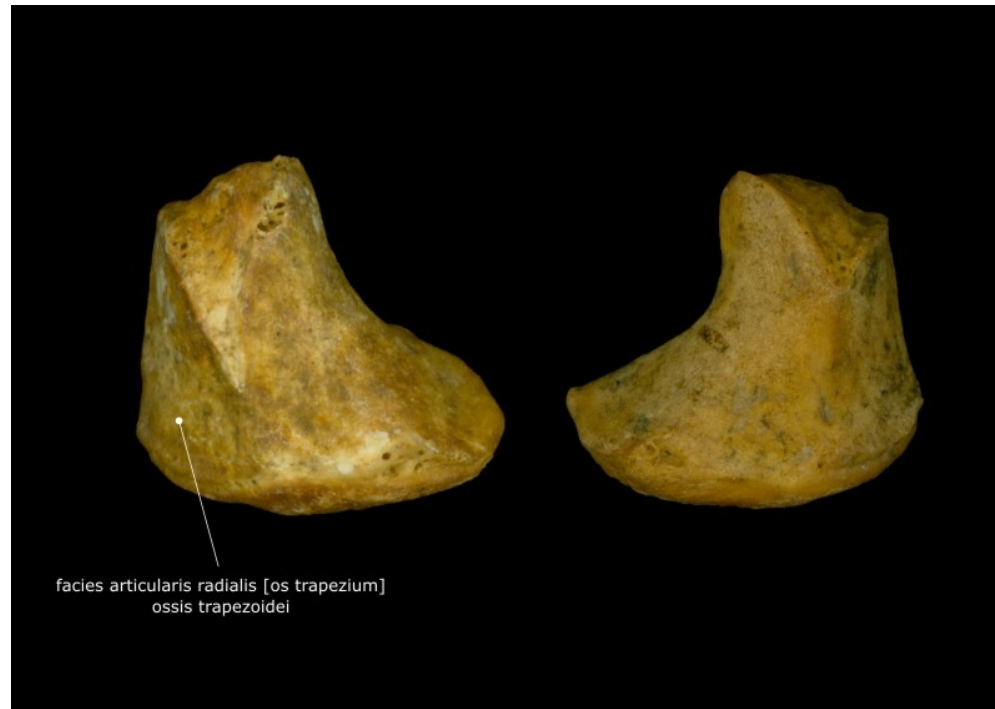

Skloubení s:

os scaphoideum  
os trapezium, os capitatum  
os metacarpi secunda



# Hlavatá kost - os capitatum



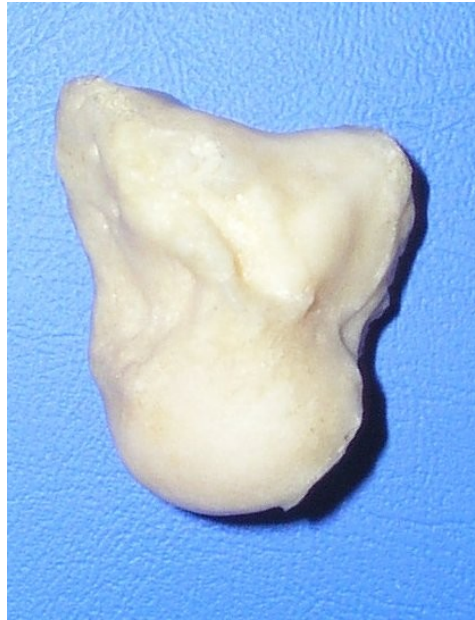

Skloubení s:            os scaphoideum a os lunatum  
                             os os trapezoideum a os hamatum  
                             os metacarpi tertium

Caput ossis capitati – lig. carpi radialis

# Háková kost – os hamatum



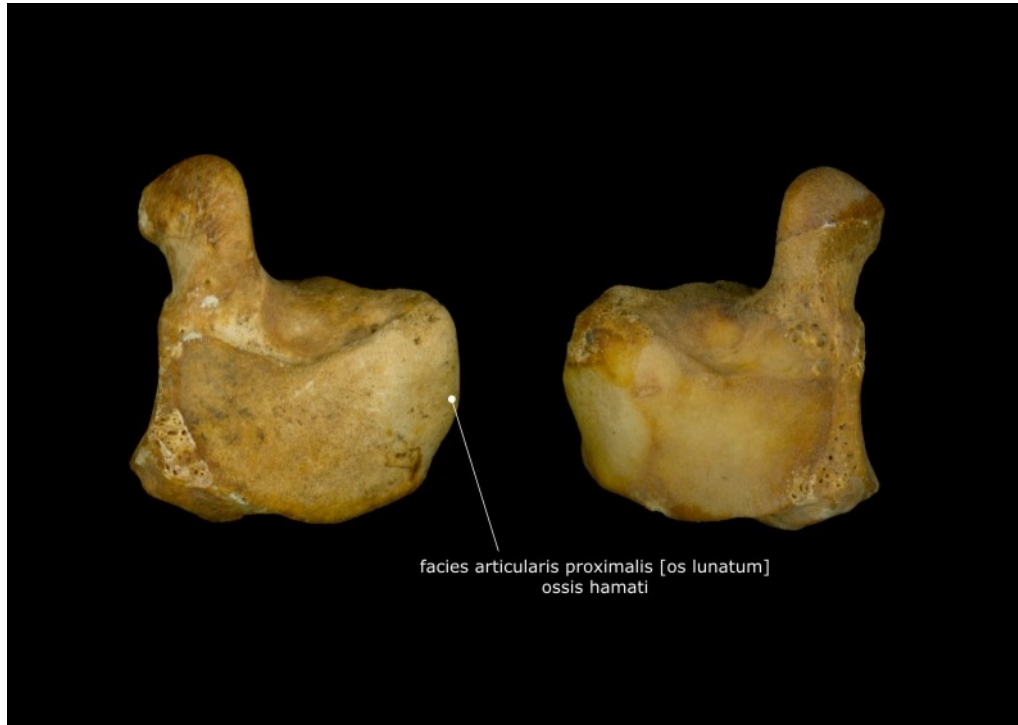

Skloubení s: os capitatum, os triquetrum  
os metacarpi quatum et quintum

Hamulus ossis hamati – úpon lig. pisohamatum

# Záprstní kosti – Ossa metacarpi

Obecná stavba: basis, corpus, caput

I. Os metacarpi primum

II. Os metacarpi secundum

III. Os metacarpi tertium

IV. Os metacarpi quatum

V. Os metacarpi quintum

# Články prstů – Ossa digitorum

- Phalanx proximalis
- Phalanx media
- Phalanx distalis

Basis – coprus – caput

Basis – coprus – tuberositas phalangis distalis