# Morfologie trombocytů

*Bourková L., OKH FN Brno*

# Příklad vývojových stádií megakaryocytů



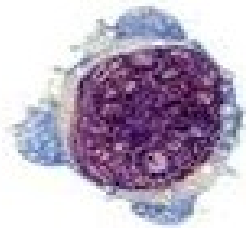

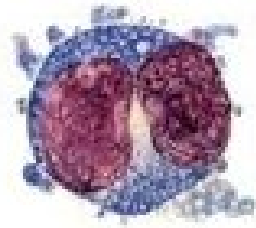

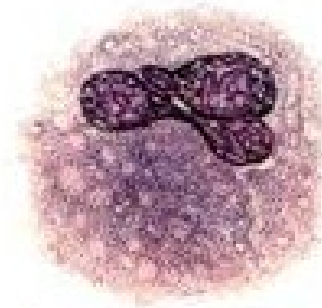

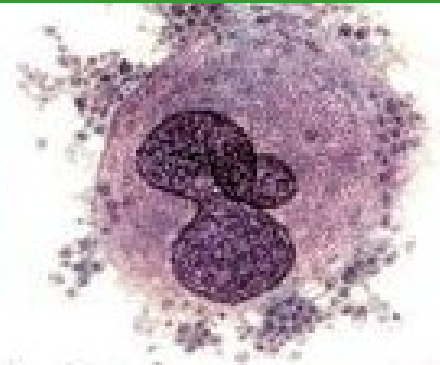

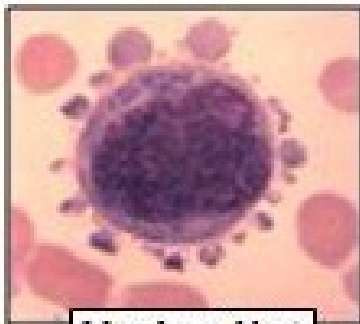

Megakaryoblast



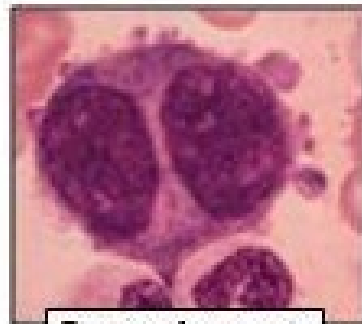

Promegakaryocyte

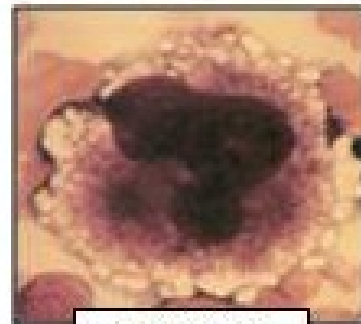

Immature  
Megakaryocyte

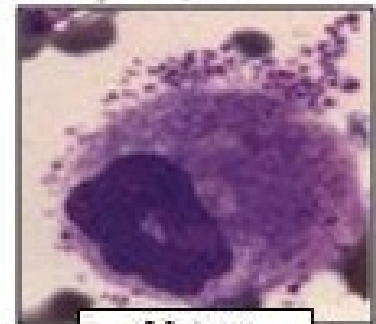

Mature  
Megakaryocyte

# Fyziologické trombocyty



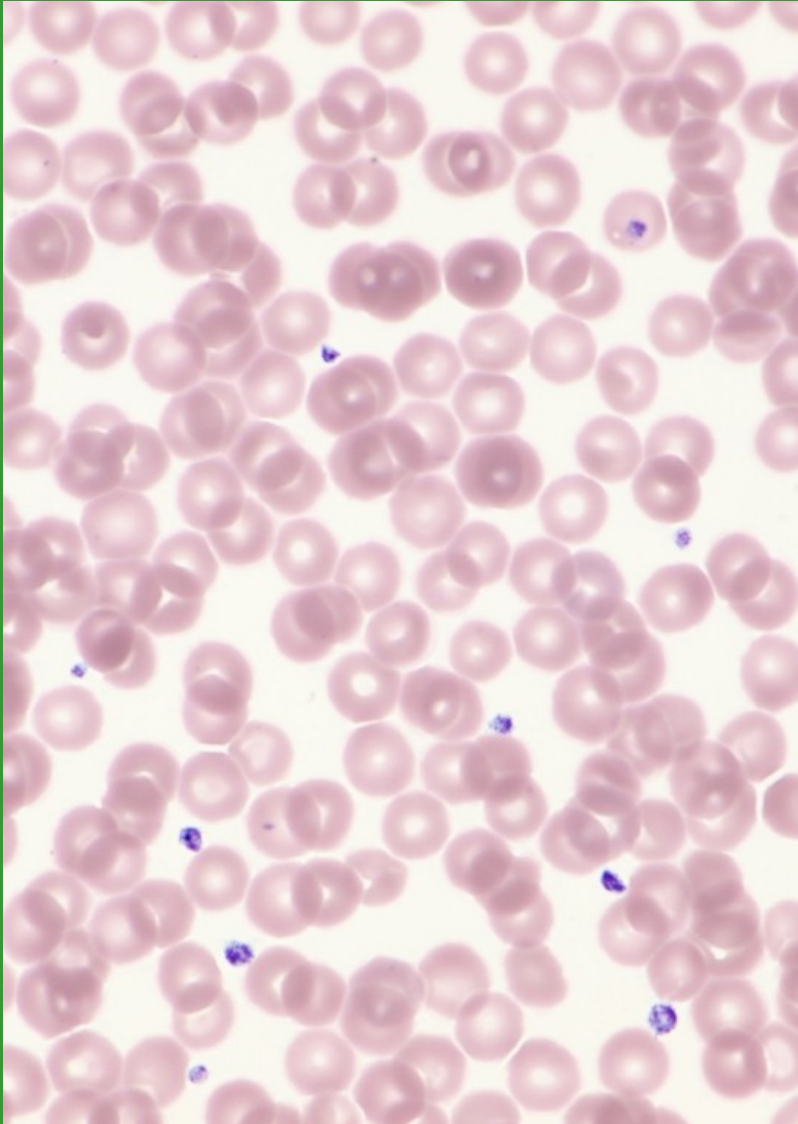

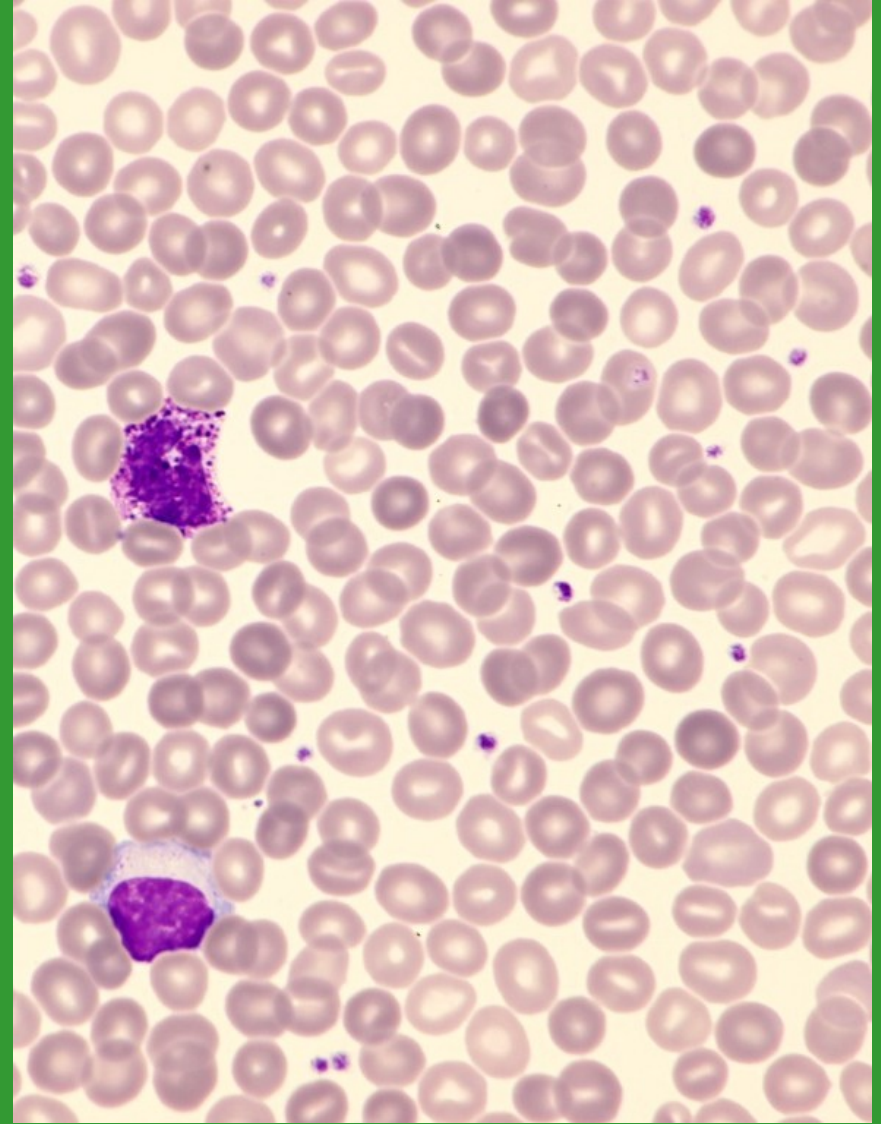

# Anizocytóza trombocytů



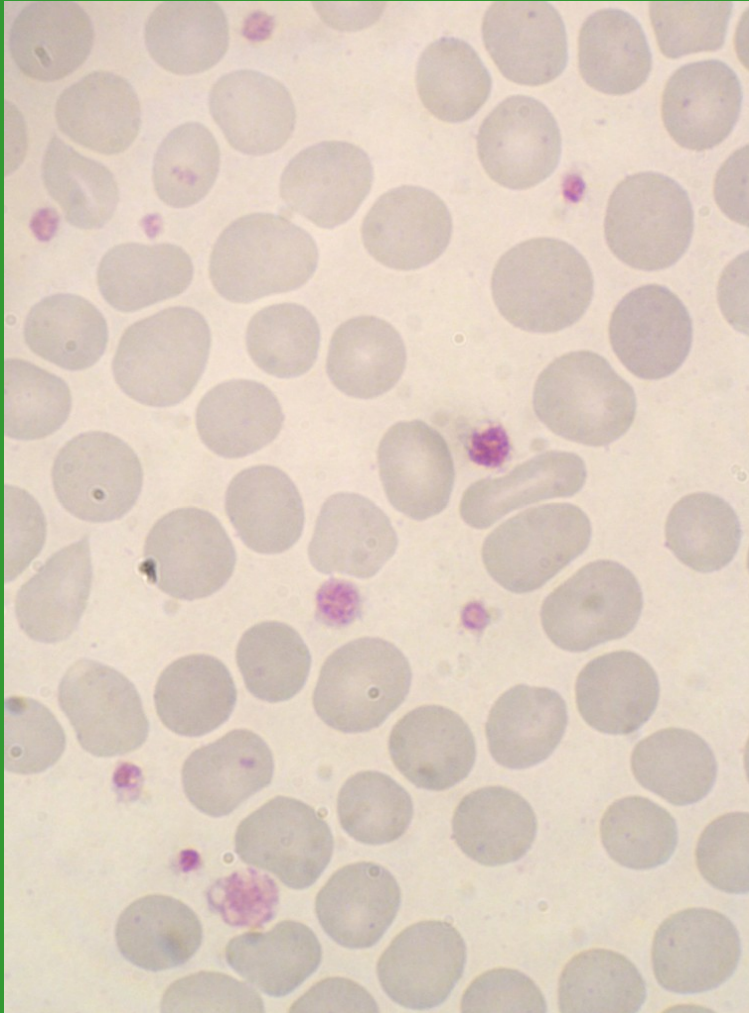

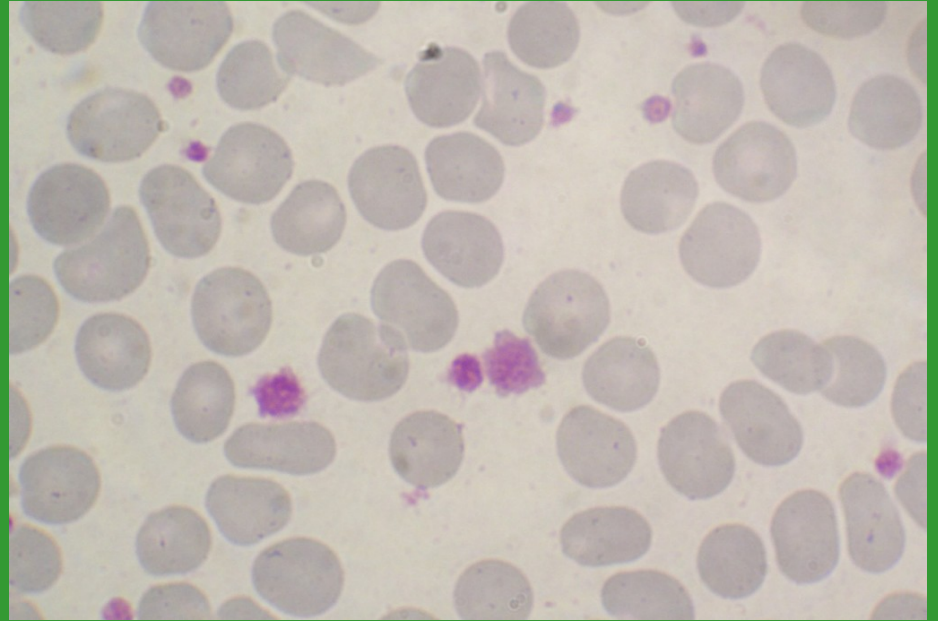

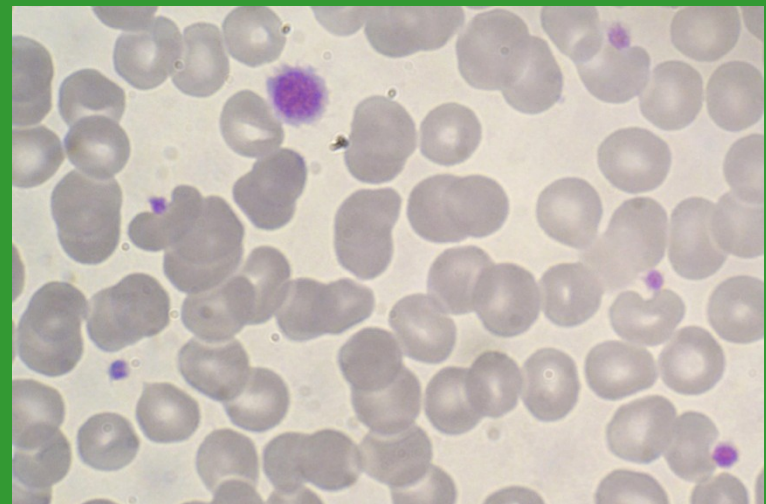

# Makrotrombocyty – gigantické trombocyty



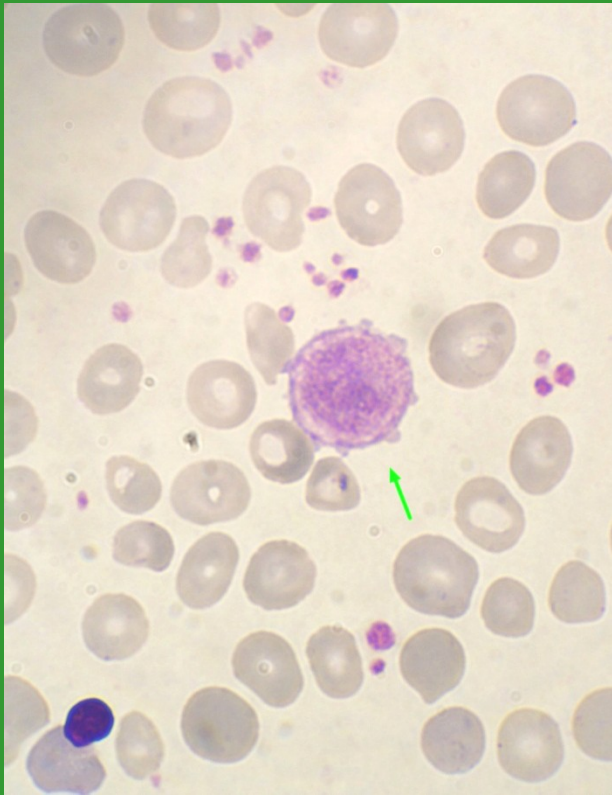

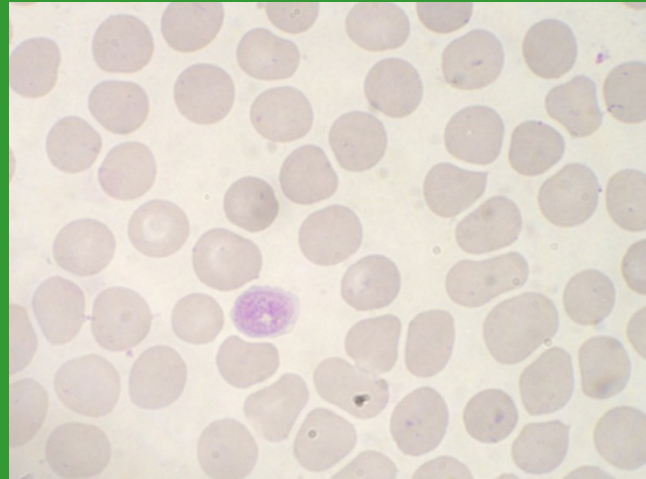

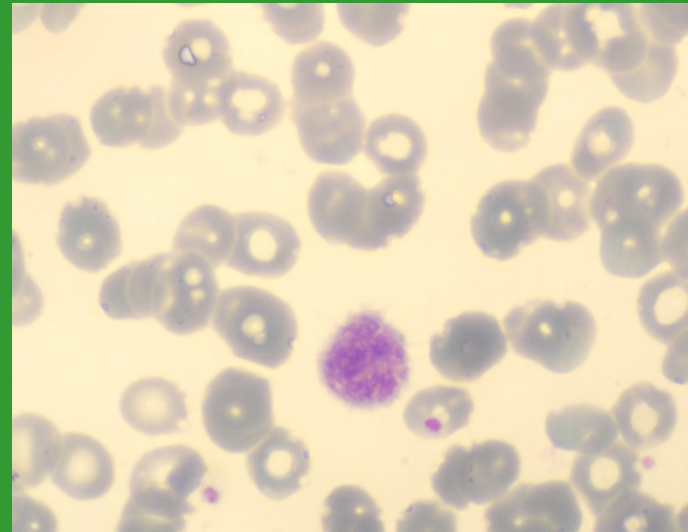

# Hypogranulární trombocyty



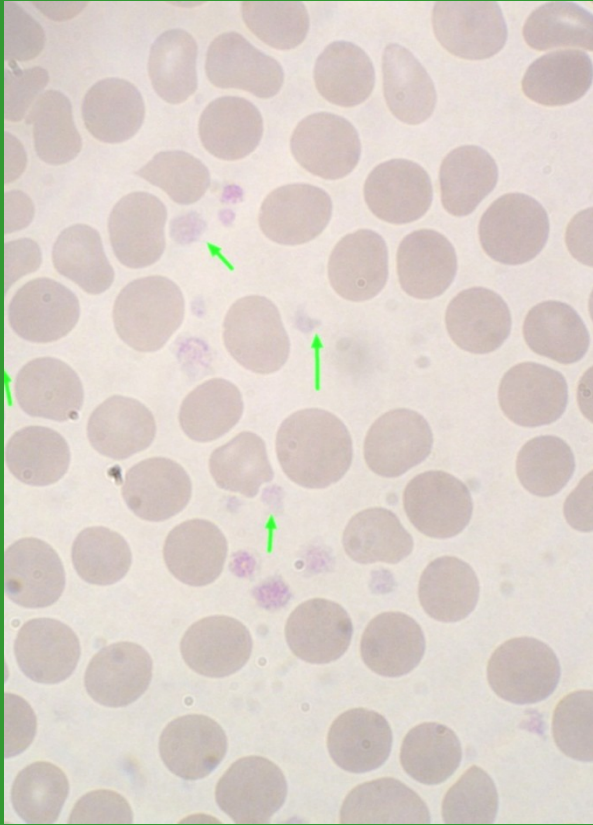

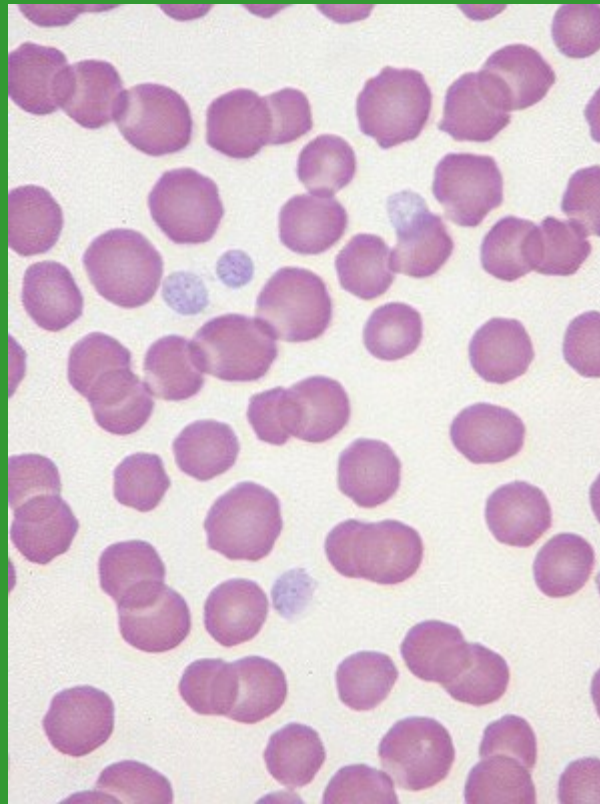

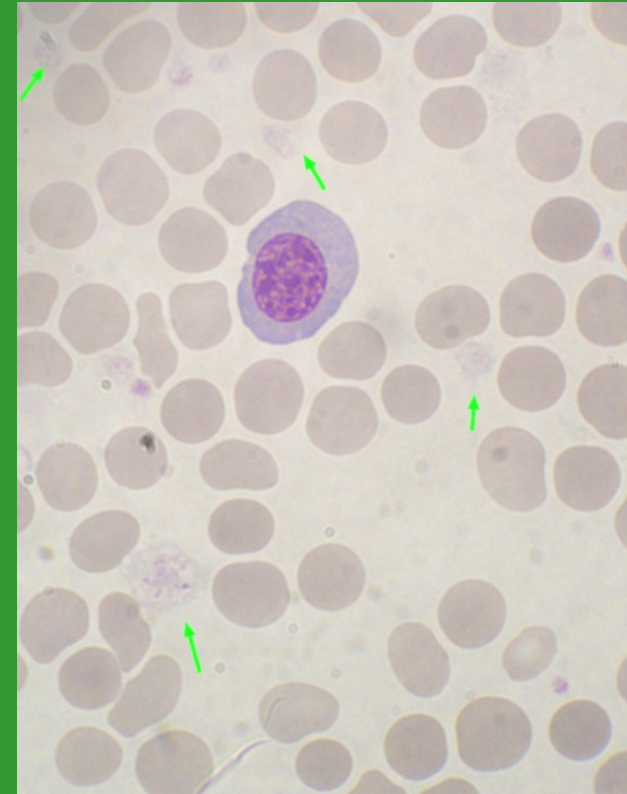

# Fragmenty cytoplazmy (MGK x WBC)

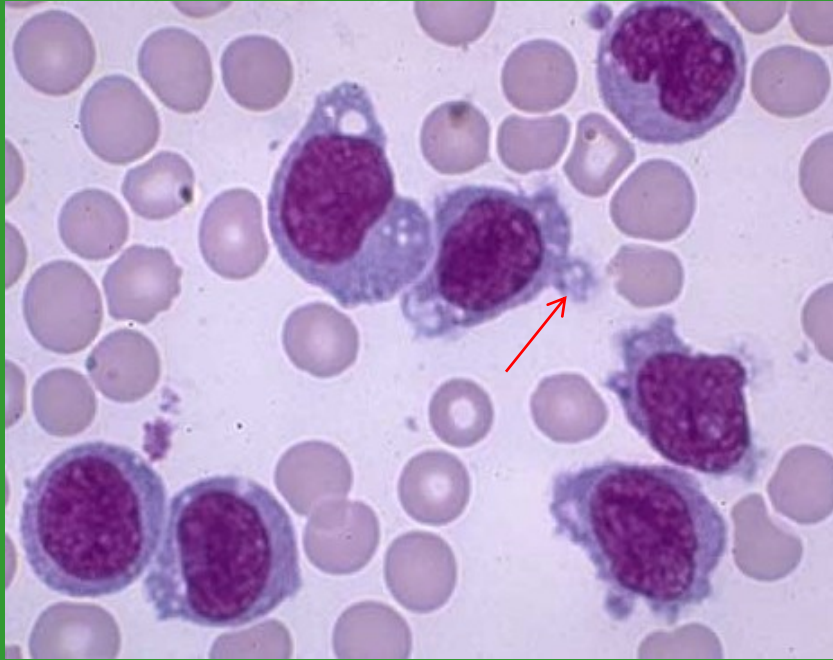

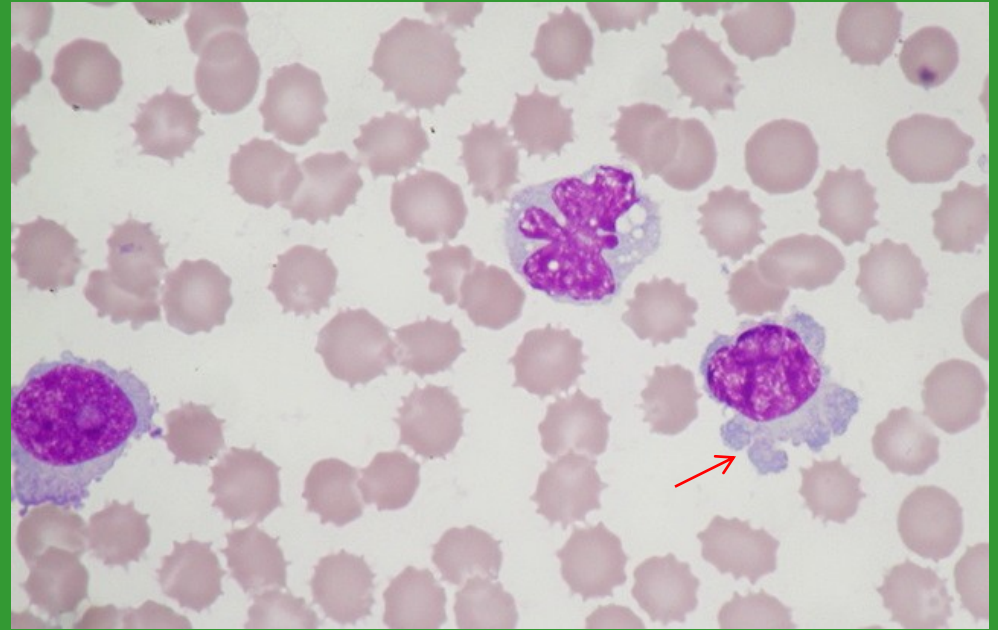

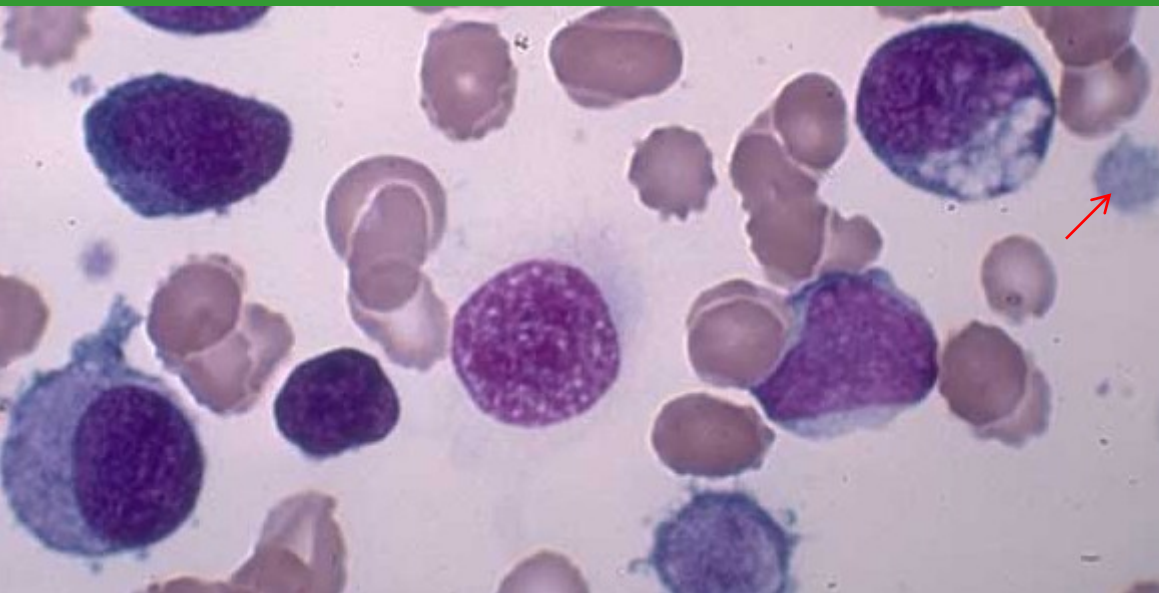

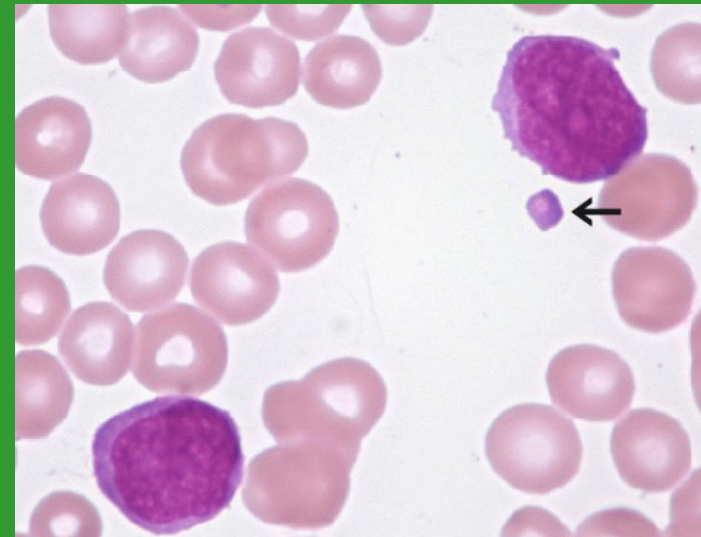

PLT – hypogranulace x buněčné fragmenty x mikrocyty

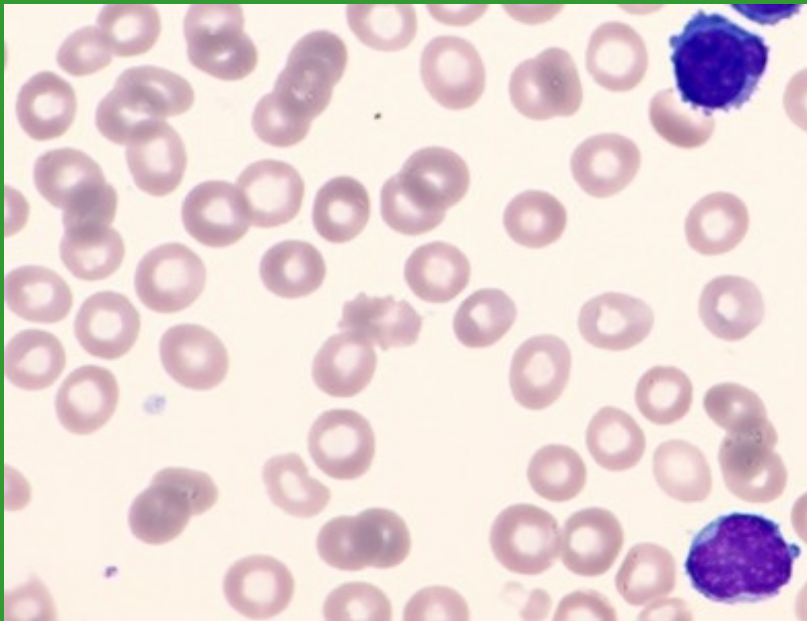

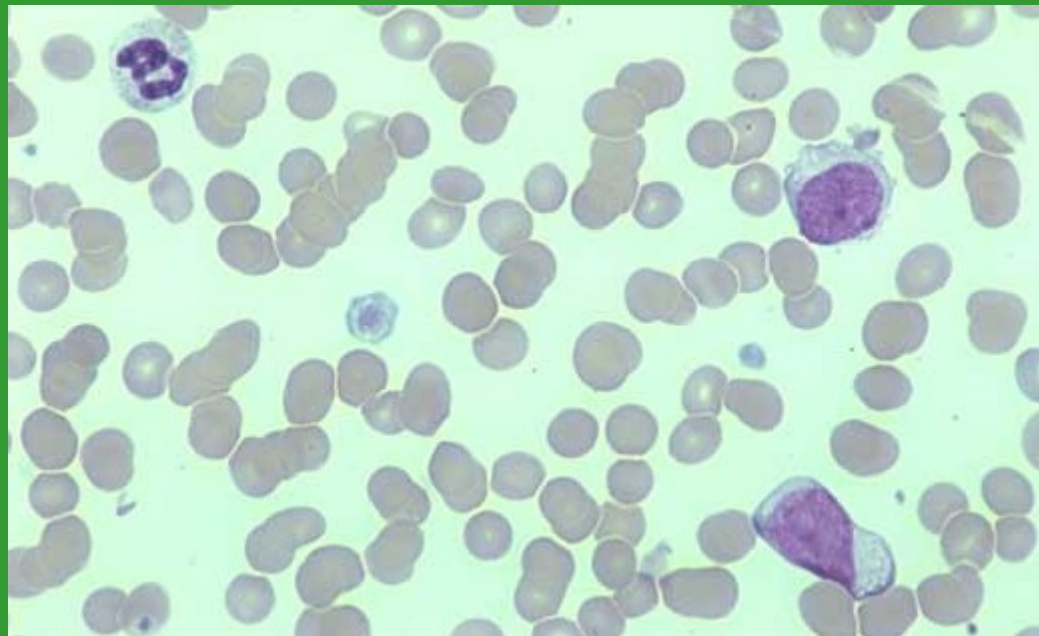

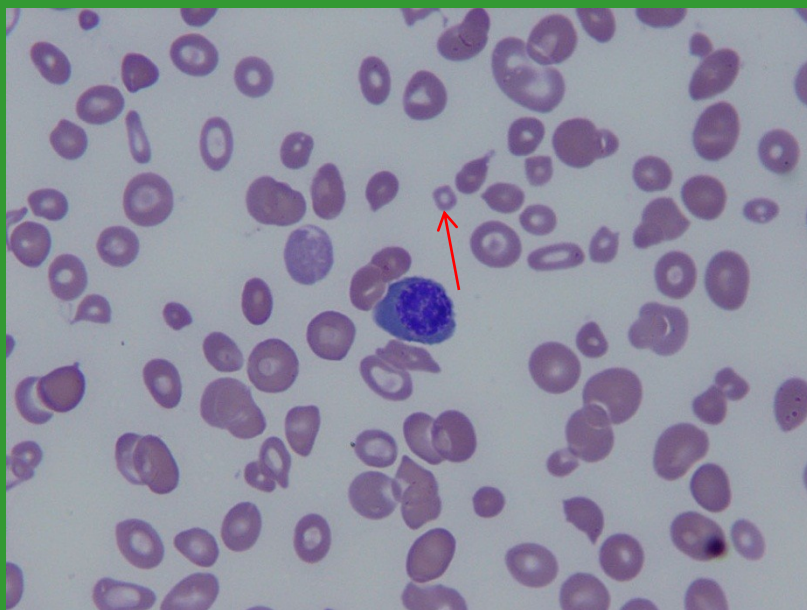

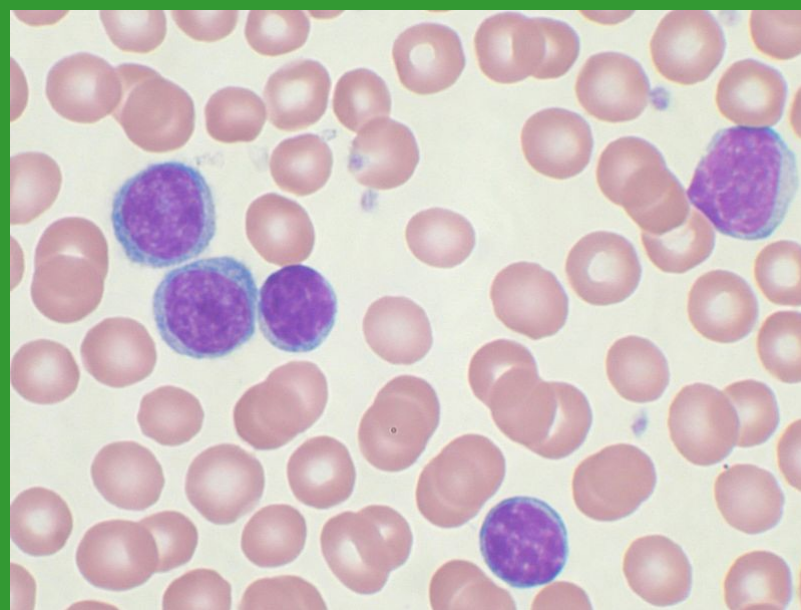

# Shluky/sraženiny trombocytů

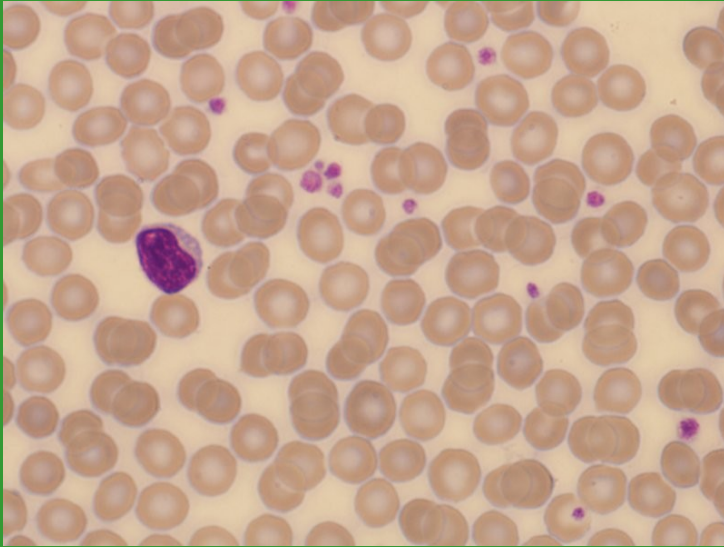

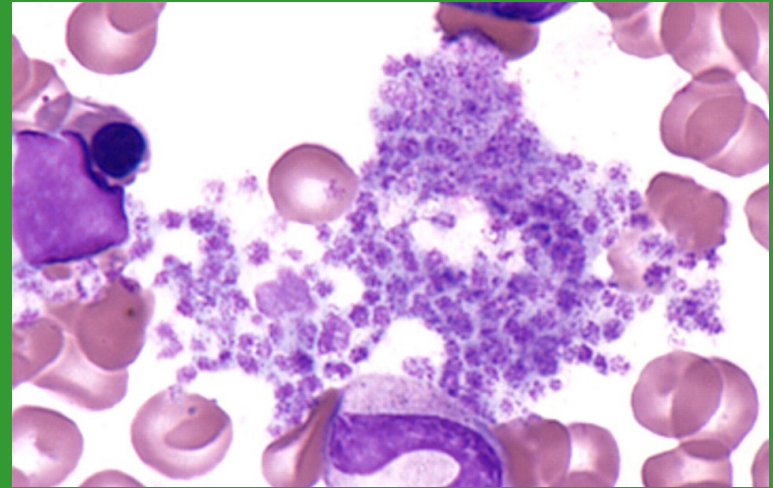

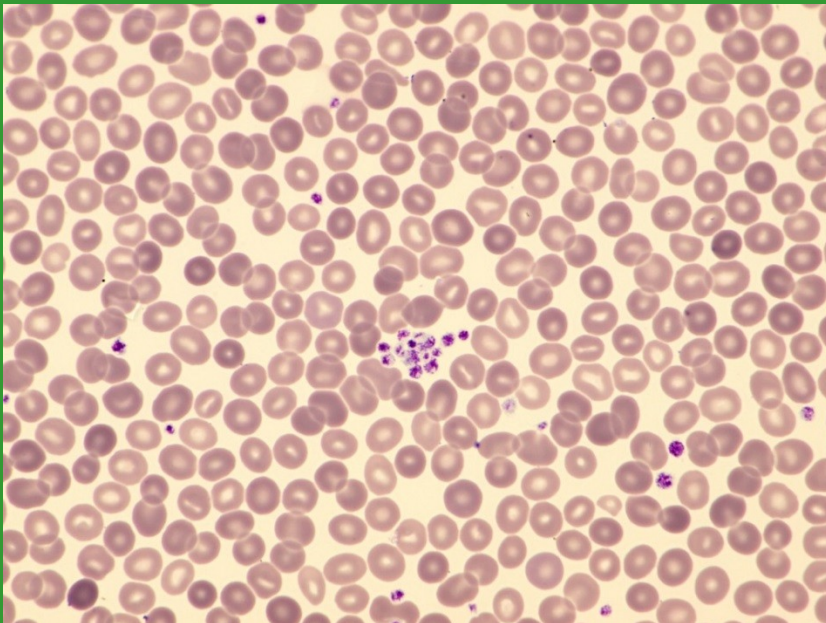

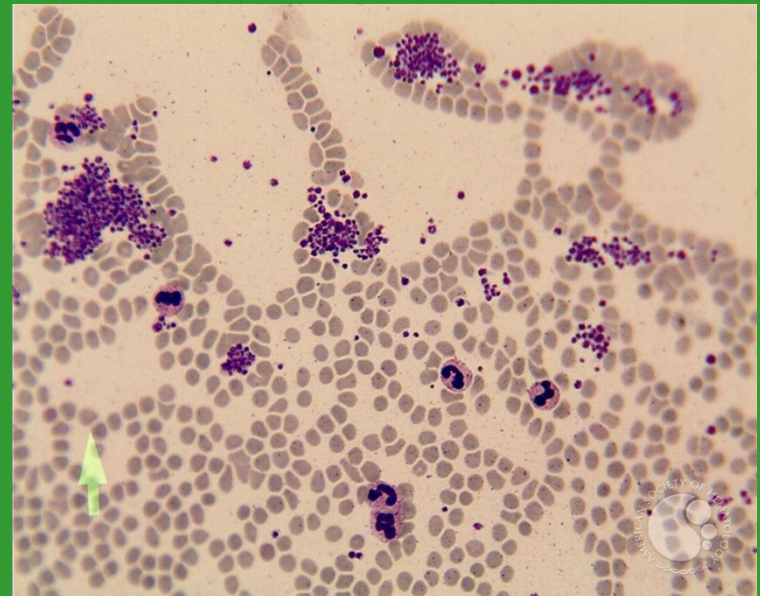

# Satelitismus trombocytů



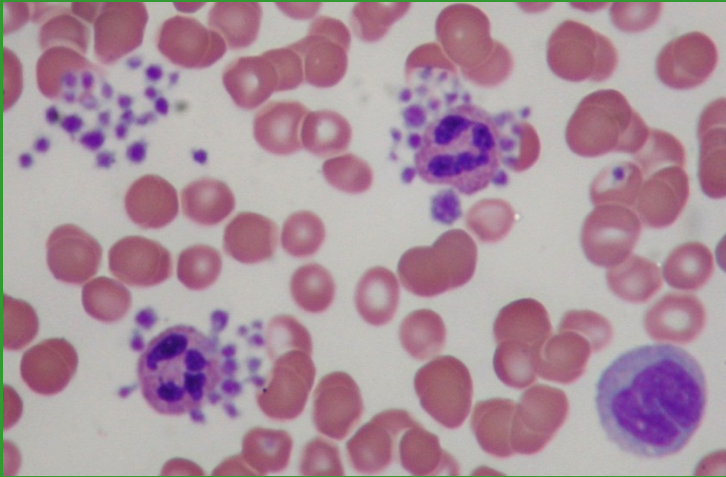

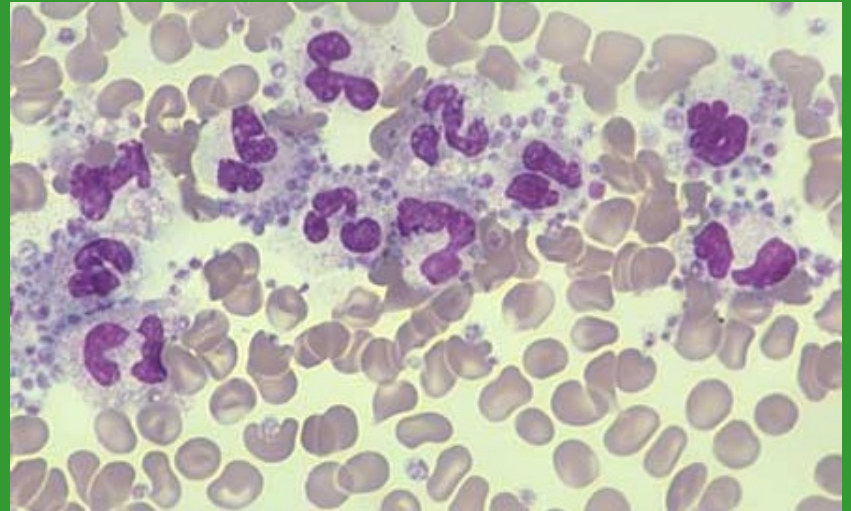

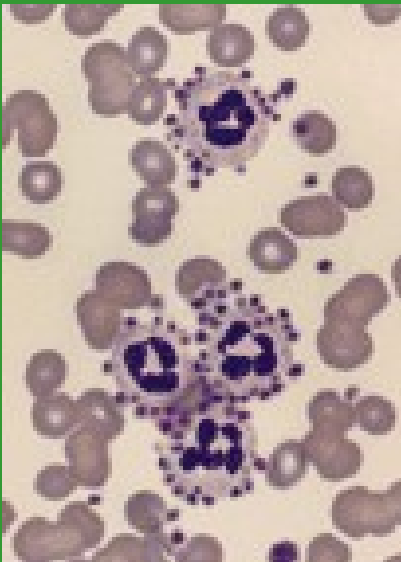

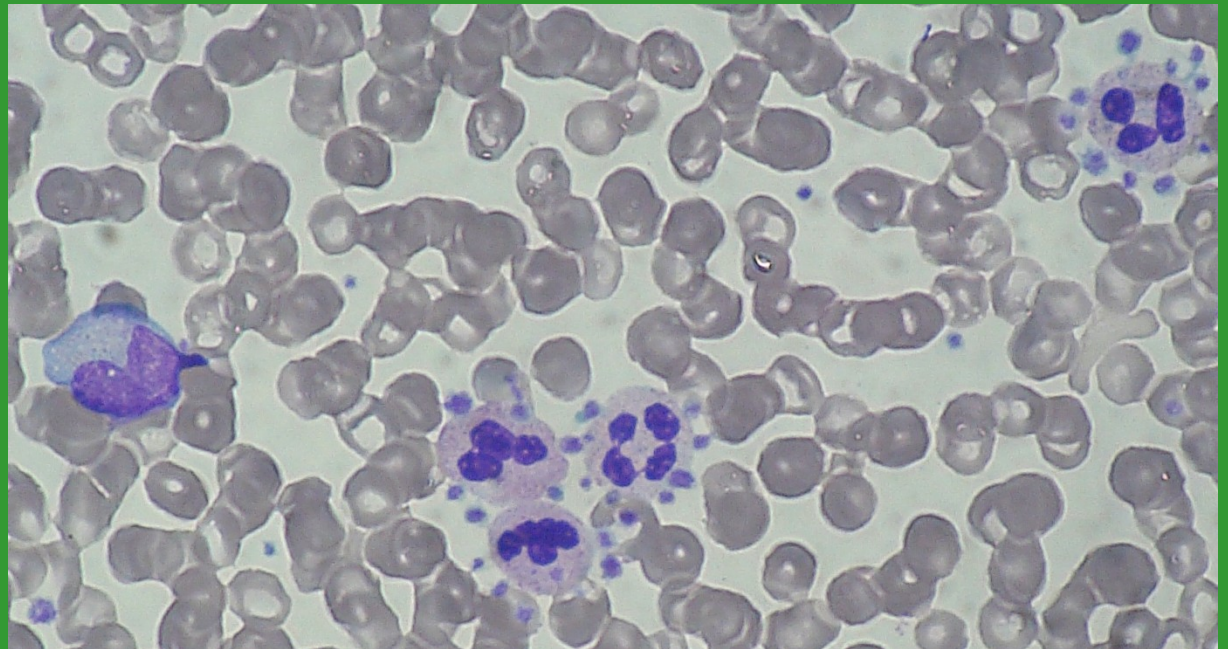

# Megakaryocyty

holé jádro MGK v PK



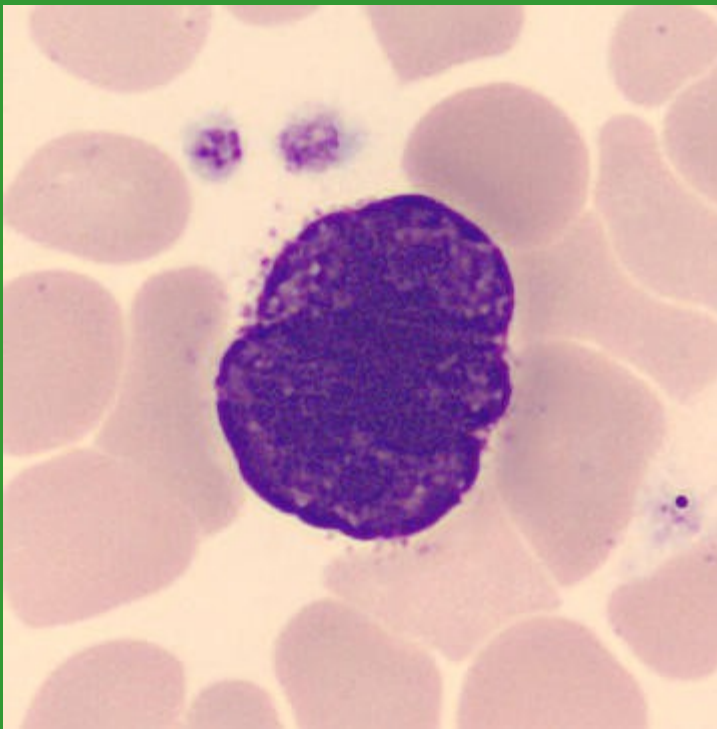

MGK v KD

