

LYMPHATIC SYSTEM

Petr Vaňhara

MUNI Department
MED of Histology
and Embryology

LECTURE CONTENT

- Principles of immune response
 - Innate and acquired immunity
 - Humoral and cellular immunity
- Structures essential for development and activation of immune cells
 - Lymphatic circuitry
 - Lymphatic follicles
 - Lymph nodes
 - Spleen
 - Thymus
 - MALT
- Development of lymphatic system



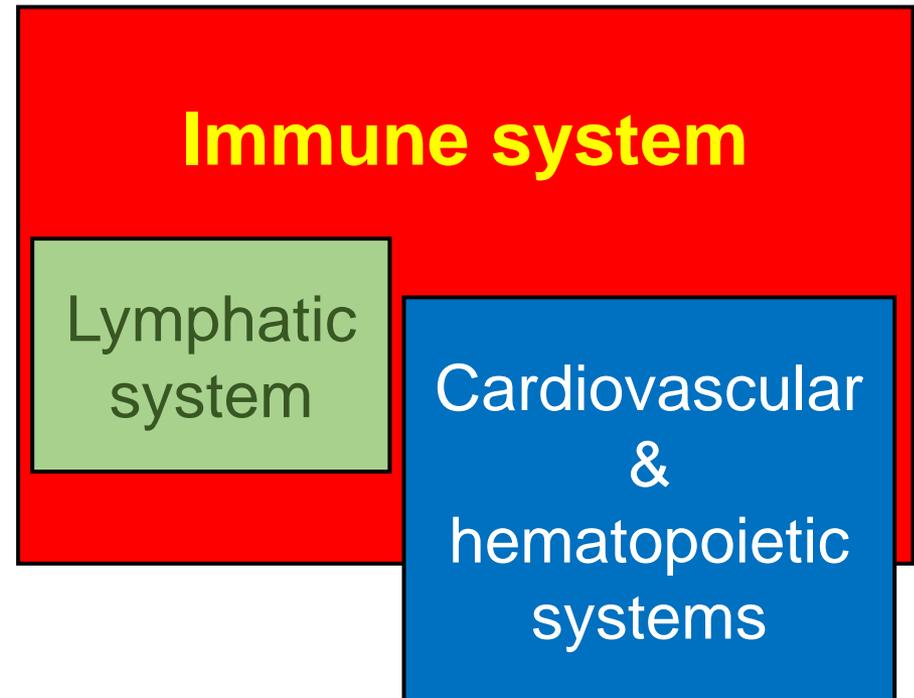

IMMUNE SYSTEM

Immunity = self defense

- **Epithelial:** epithelial barriers equipped with antimicrobial substances
- **Innate:** complement, macrophages and neutrophils, natural killers
- **Acquired:** T and B lymphocytes

Clinical relevance

- Autoimmune disorders
- Immunodeficiency

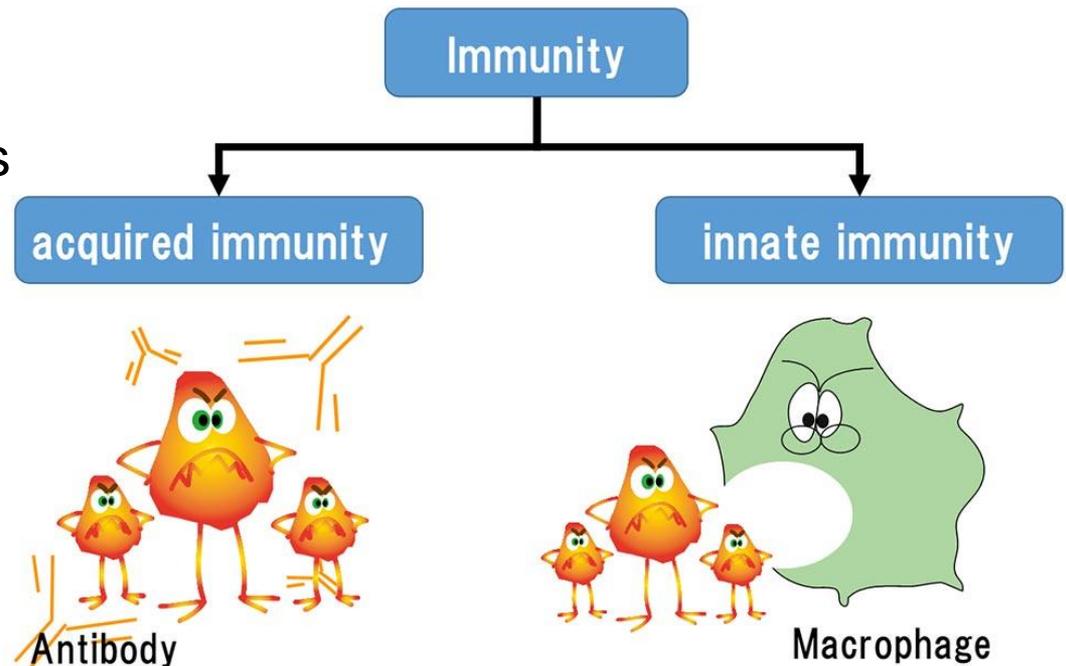

EPITHELIAL IMMUNE RESPONSE



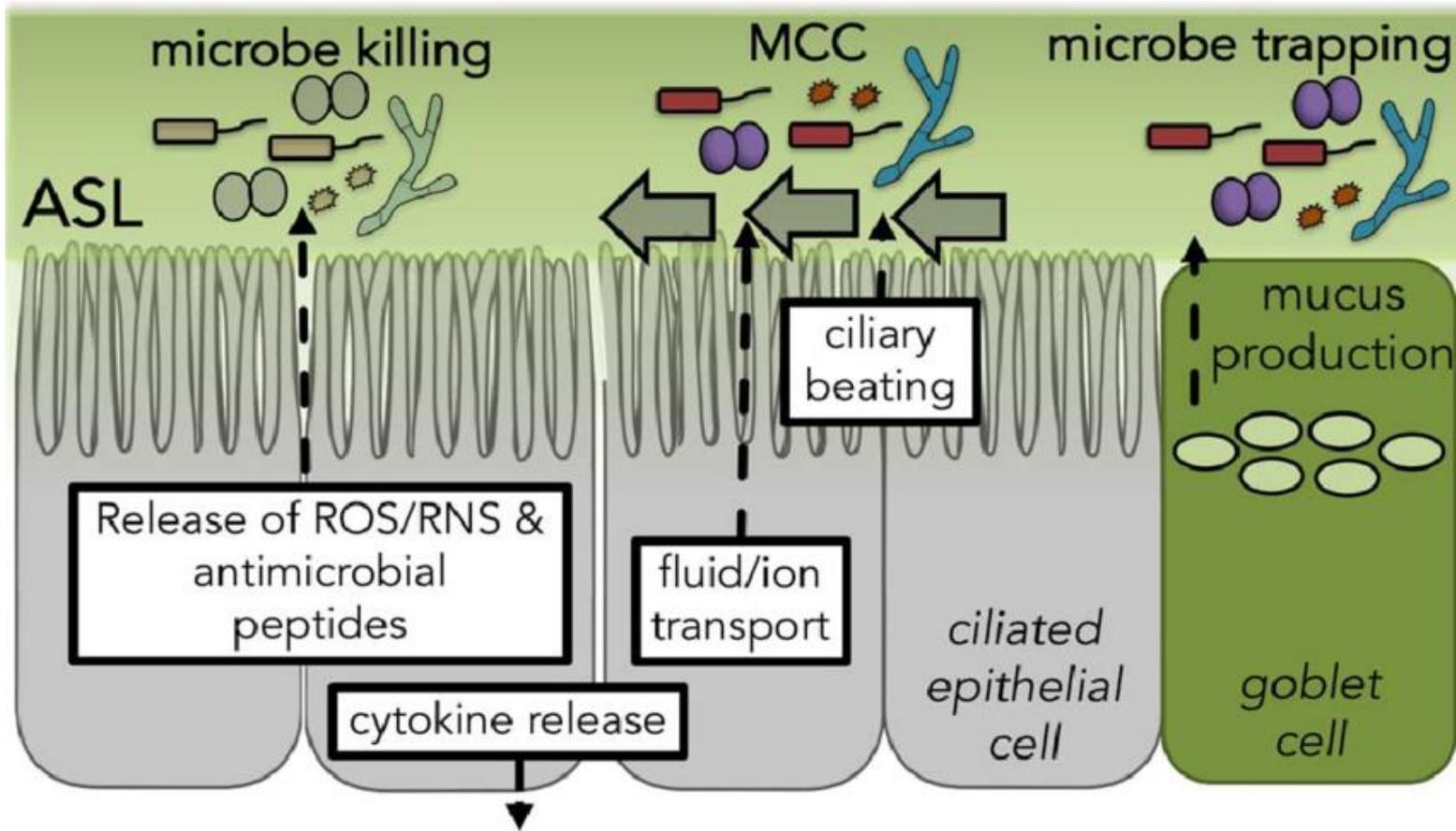

EPITHELIUM OF RESPIRATORY PASSAGES

EPITHELIAL INFLAMMATORY RESPONSE



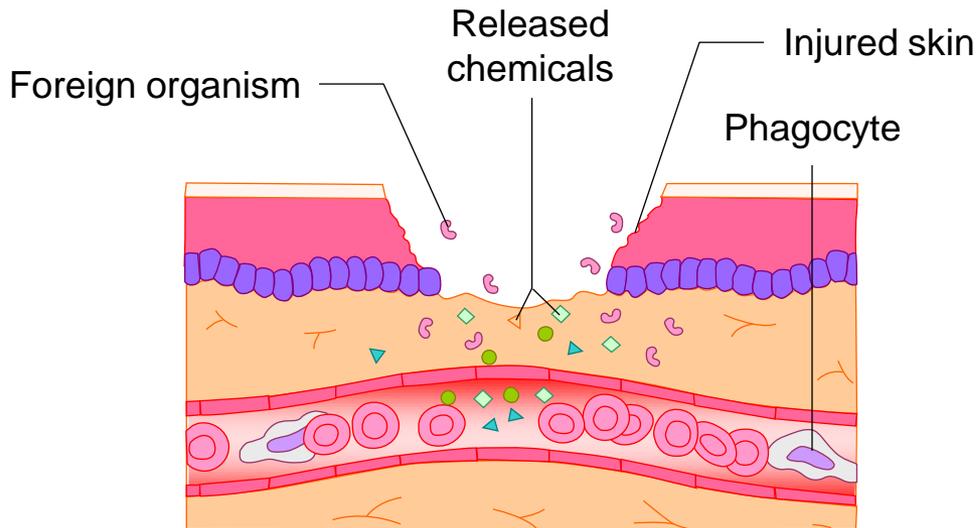

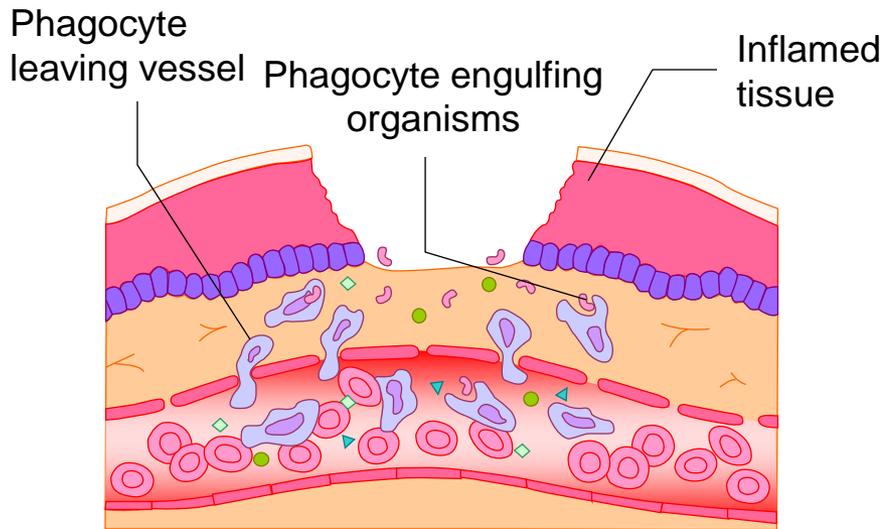

- Chemotaxis and extravasation of leukocytes, mostly neutrophils, monocytes and dendritic cells to the site of inflammation
- Pro-inflammatory cytokines
 - interleukins (e.g. IL-1, IL-8)
 - TNF α , TGF β
 - interferons
- Other signaling molecules
 - prostaglandins
 - GM-CSF, M-CSF

and many others

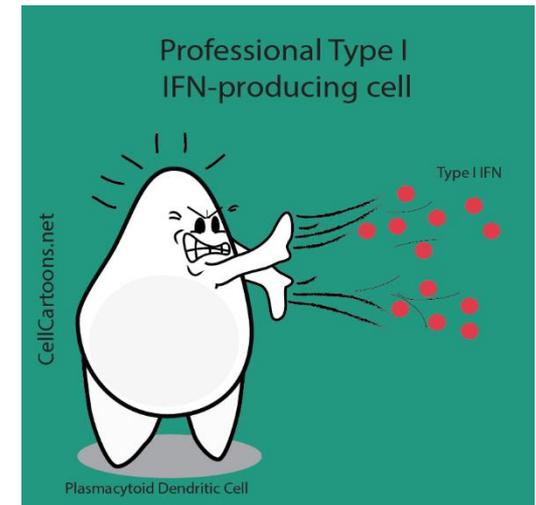

EPITHELIAL IMMUNE RESPONSE

Damage-associated molecular patterns (DAMPs)



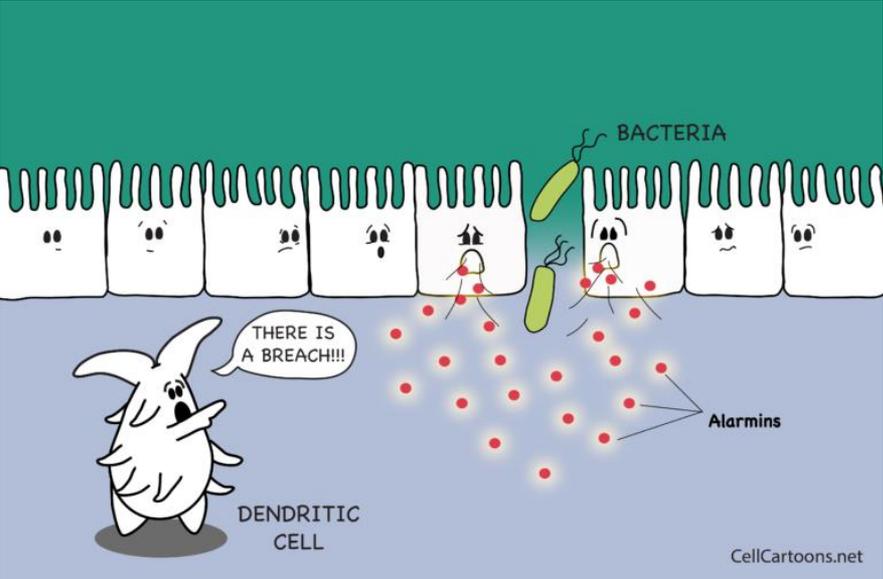

Activation of immune response



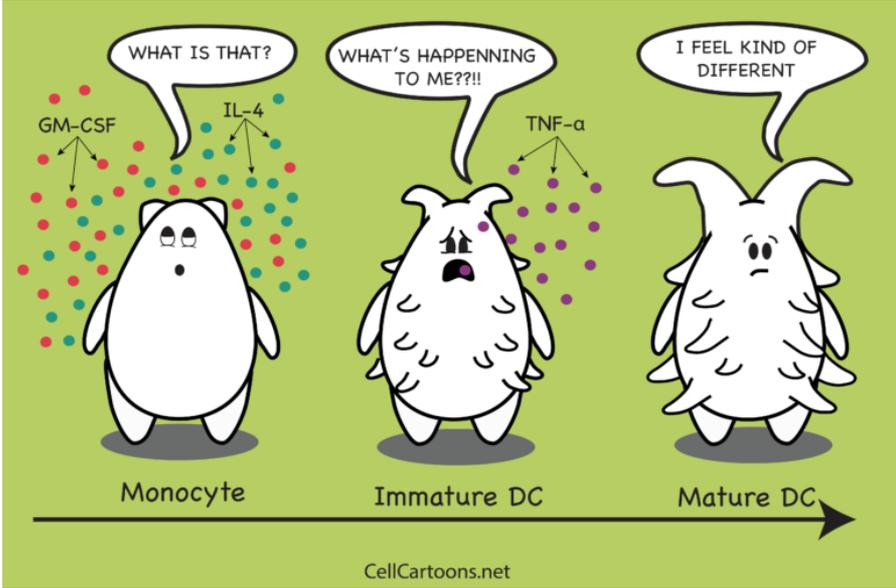

DENDRITIC CELLS

- „professional“ antigen presentation = activation of immune cells with high efficiency
- antigen processing – MHC II
- cytokine production
- component of monocyte-macrophage system
- lymphatic organs, epithelia, connective tissue

TCR recognizing antigen presented in **MHC complex** is essential for activation of **T-cells**



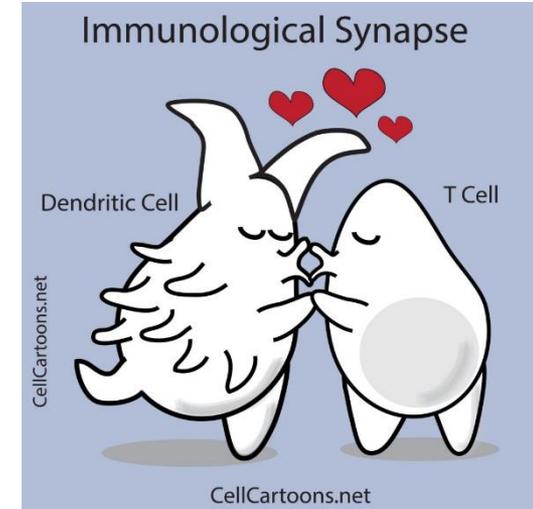

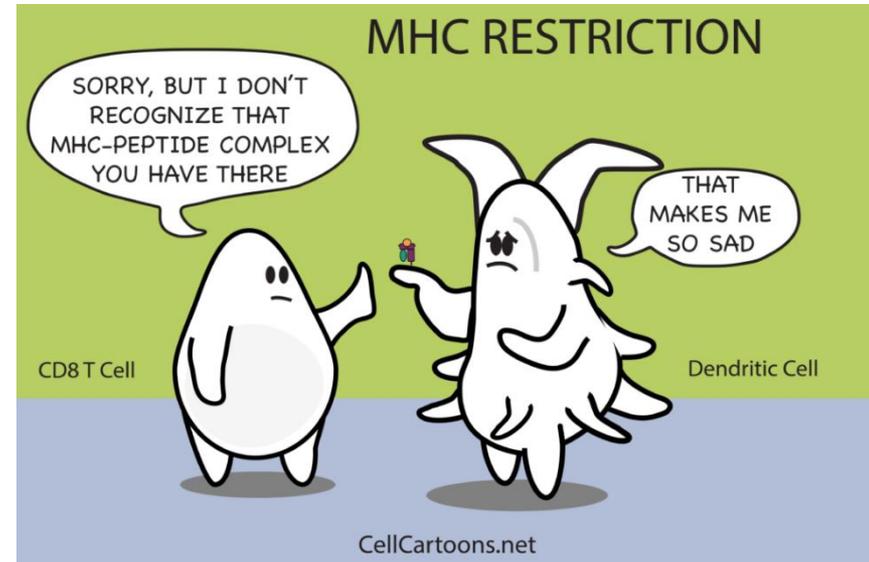

DENDRITIC CELLS



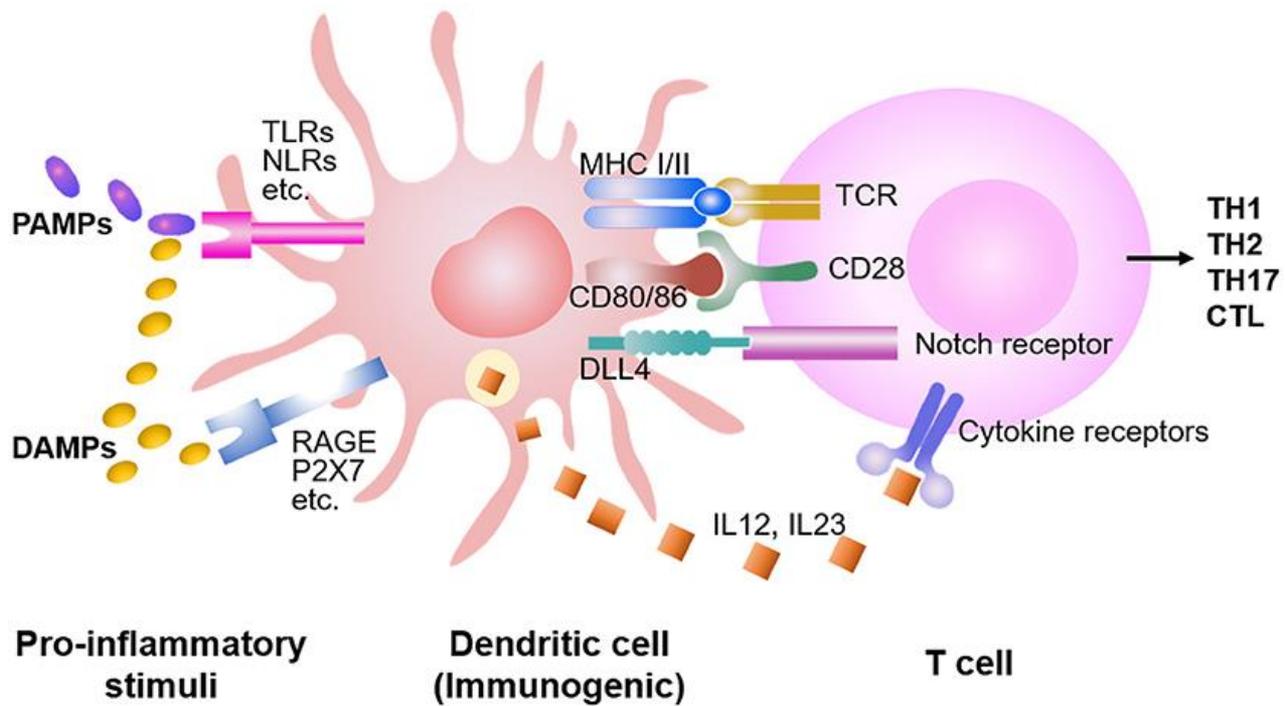

LYMPHOCYTES



- „Clusters of differentiation“, CD
- Surface molecules constituting immunophenotype
- Molecular signaling regulating immune response
- Clinically relevant in diagnostics and therapy

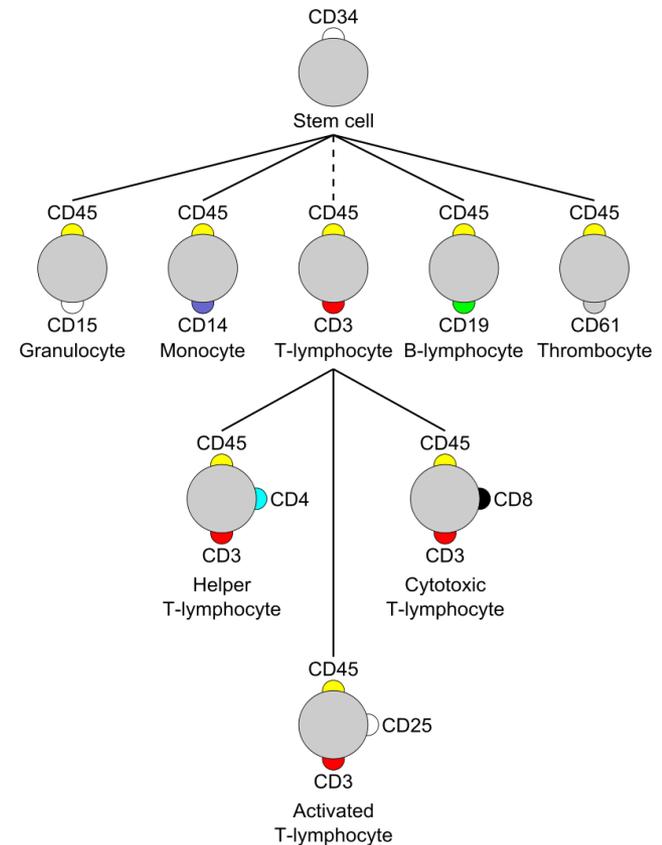

ANTIBODY (HUMORAL) RESPONSE

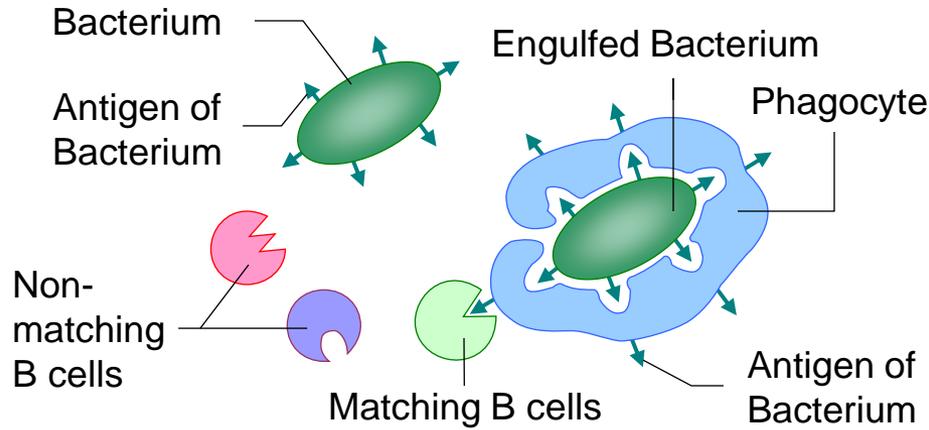

1. Antigen presentation and activation of B-cells

Memory B cell
Second exposure to the same bacteria activates this cell to rapidly produce plasma cells

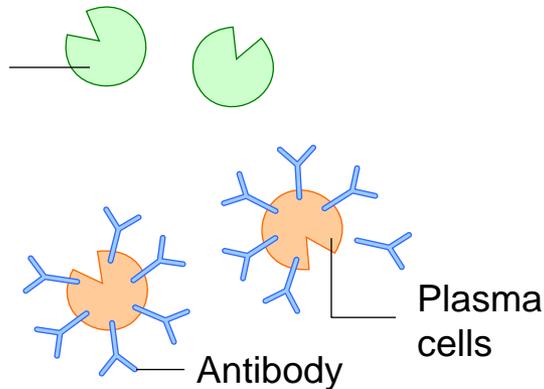

2. Activated B-cells proliferate and expand



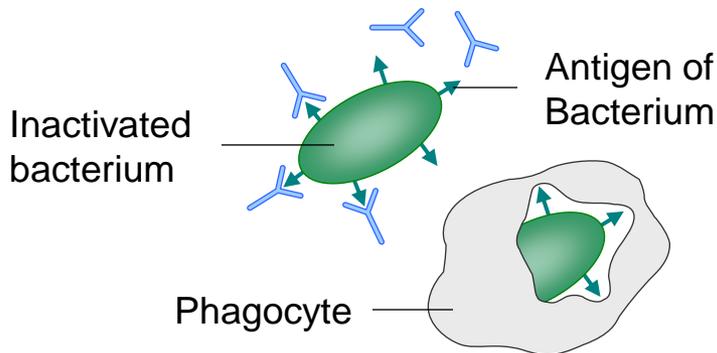

3. Most of B-cells differentiate to plasma cells, some will convert to memory cells

ANTIBODY (HUMORAL) RESPONSE



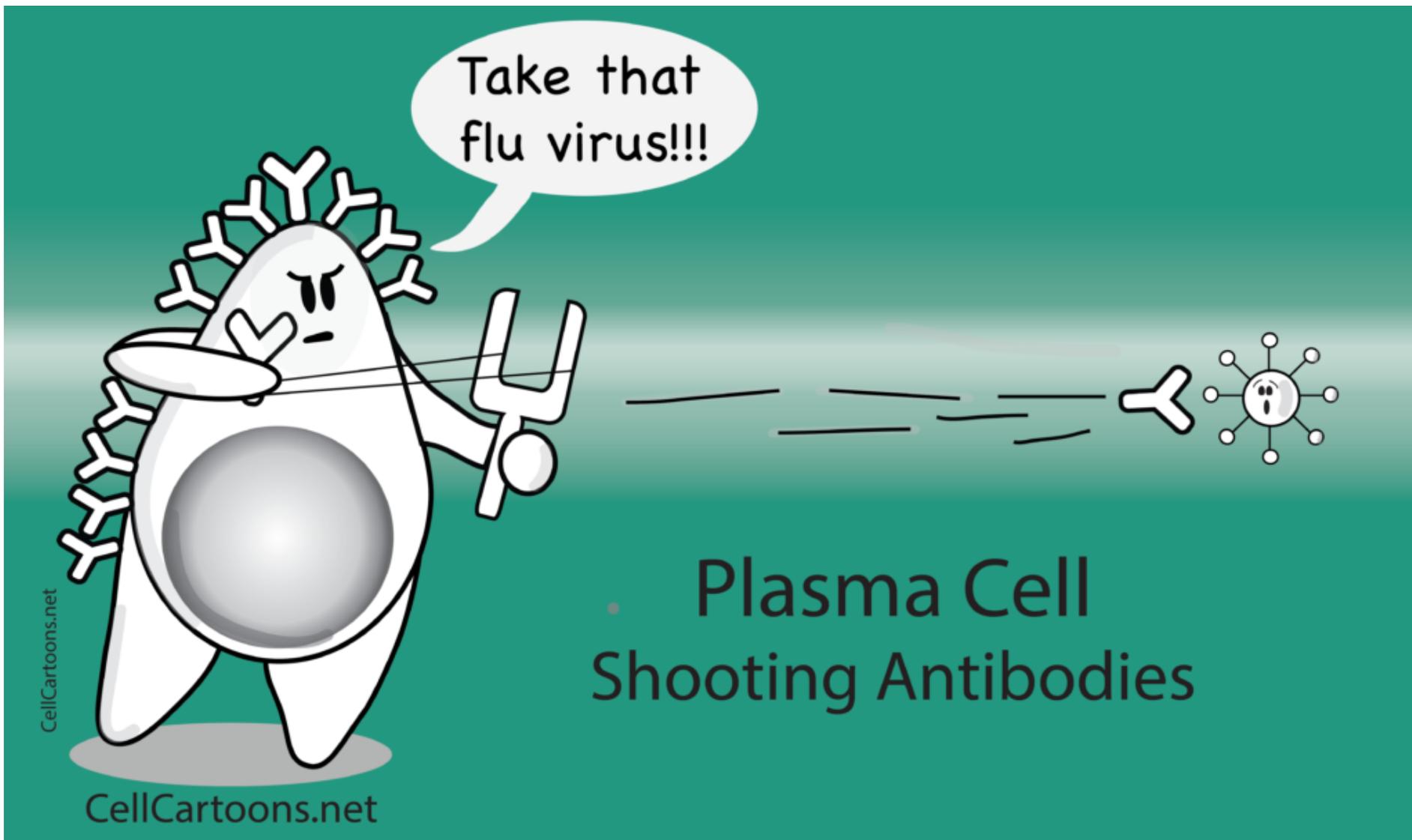

Take that flu virus!!!

Plasma Cell Shooting Antibodies

CellCartoons.net

CellCartoons.net

ANTIBODIES

- Immunoglobulins
- Large proteins with defined structure capable of binding antigens
- Variable and constant regions
- Fc region bound by Fc receptor on immune cells



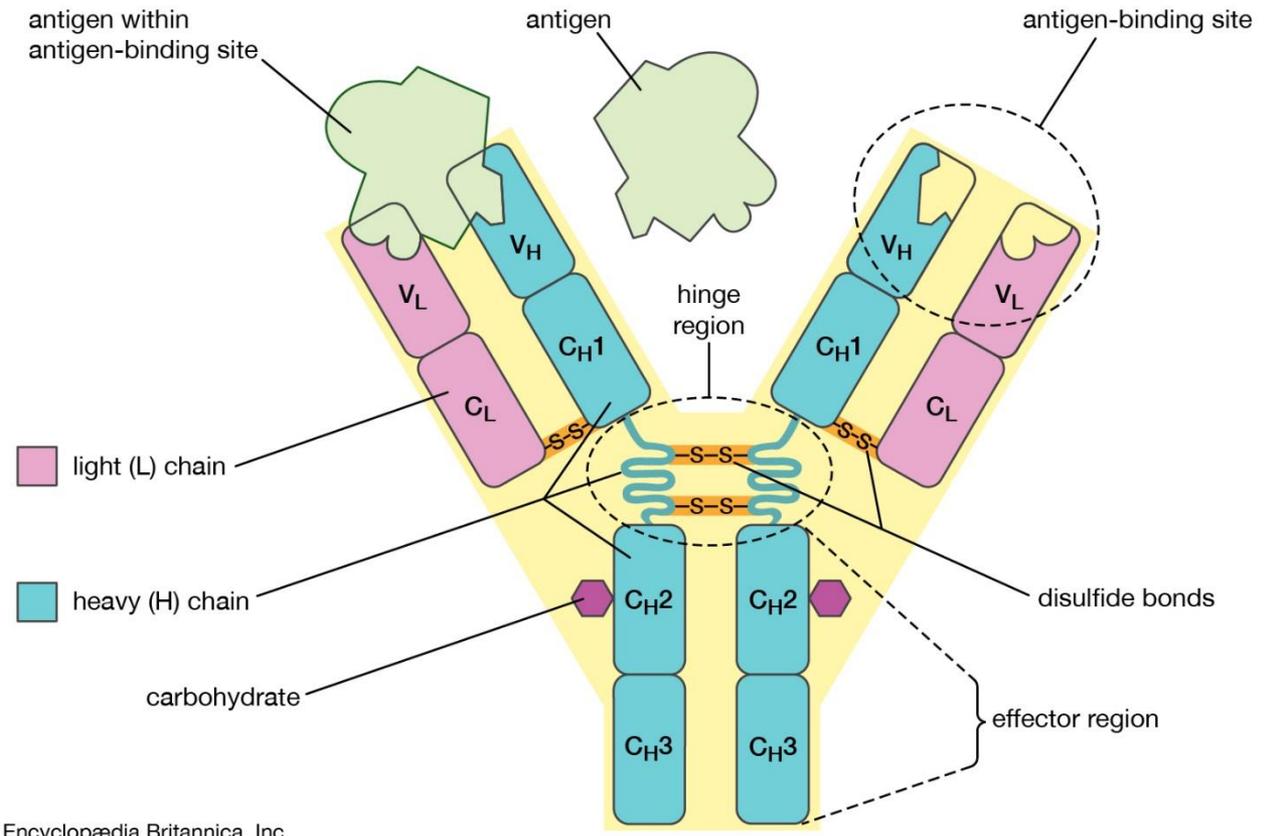

ANTIBODIES

- Genome rearrangements leading to generation of unique antibody transcripts (>10 billions)
- V(D)J recombination during development
- Isotype switching

Genes in heavy chain locus



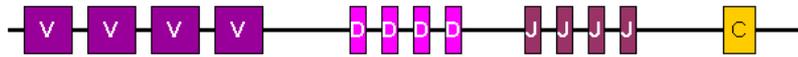

Removal of unwanted D and J gene segment



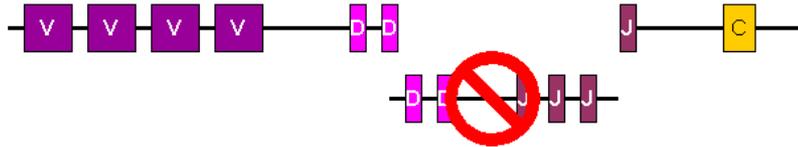

Recombination of D and J exons – DJ recombination



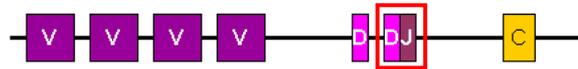

Removal of unwanted V and D gene segment

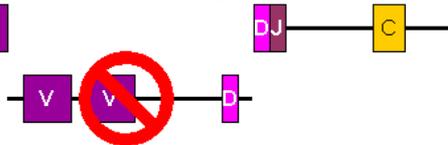

Recombination of V and DJ exons – VDJ recombination

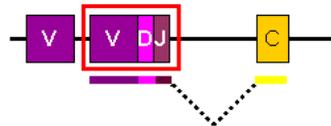

Antibody transcript will also include constant domain gene

Genes in heavy chain locus of an IgM expressing B cell

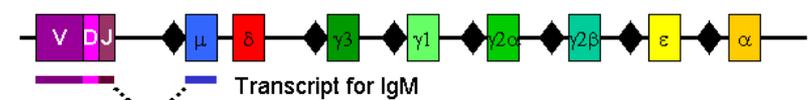

Removal of DNA segment by enzyme activity between switch regions

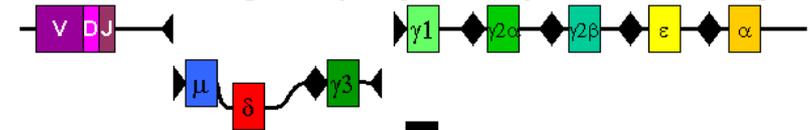

Non-homologous end joining of DNA at switch regions

Genes in heavy chain locus of an IgG expressing B cell

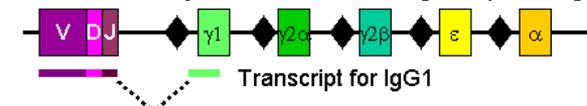

Excised DNA segment



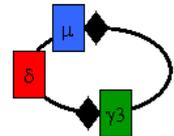

ANTIBODIES

- Five principal classes
 - IgG: most common (>75%), soluble, stable
 - IgA: in exocrine secretions, mucosa
 - IgM: natural immunity, activator of complement
 - IgE: activator of mast cells
 - IgD: B-cells activators

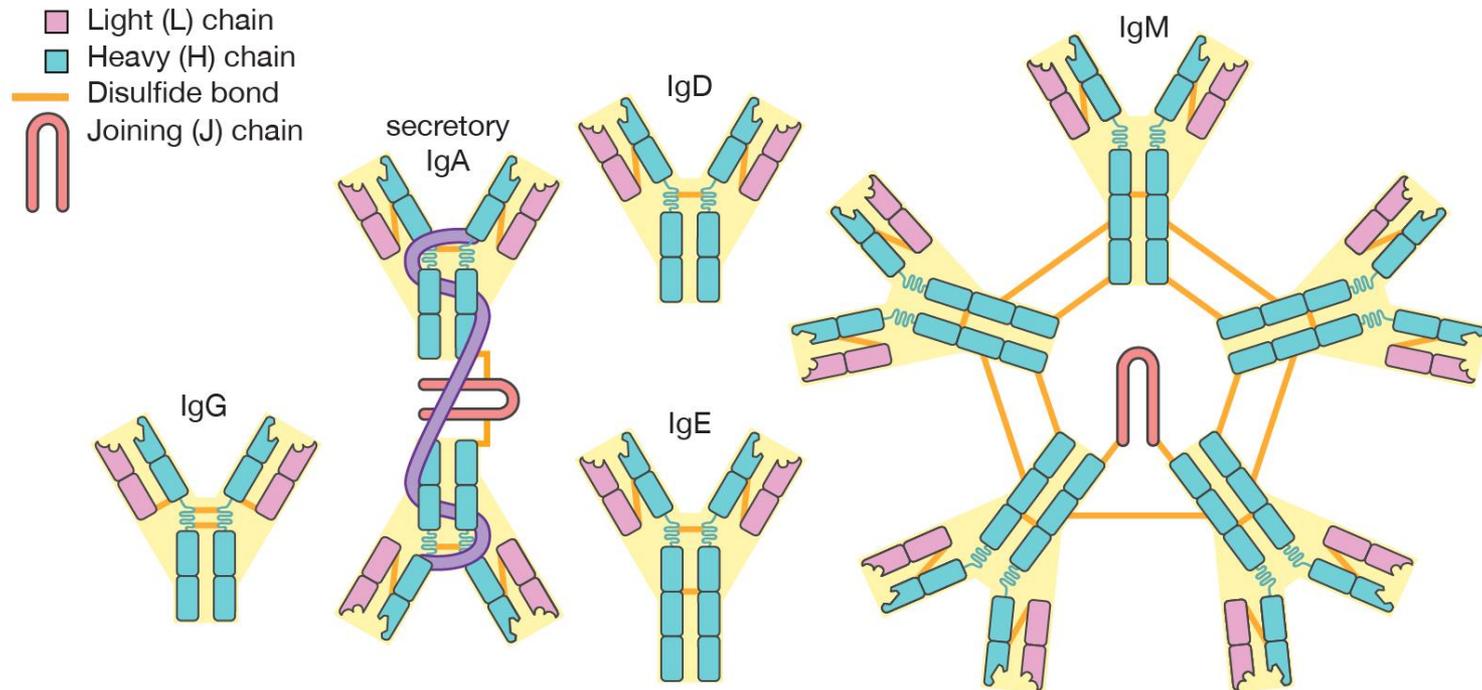

ANTIBODIES

- IgE: activator of mast cells

CellCartoons.net

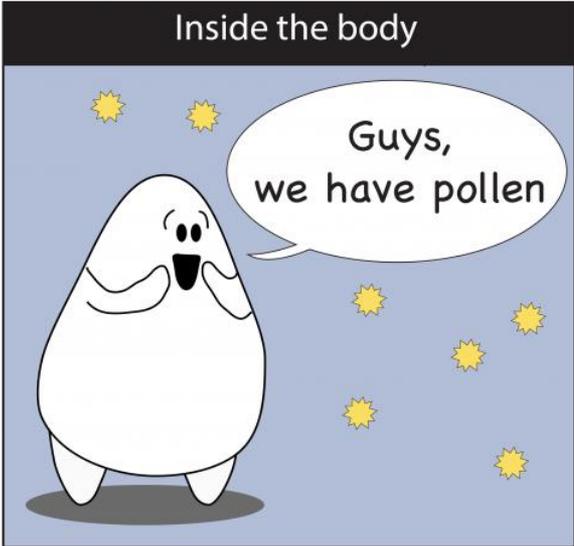

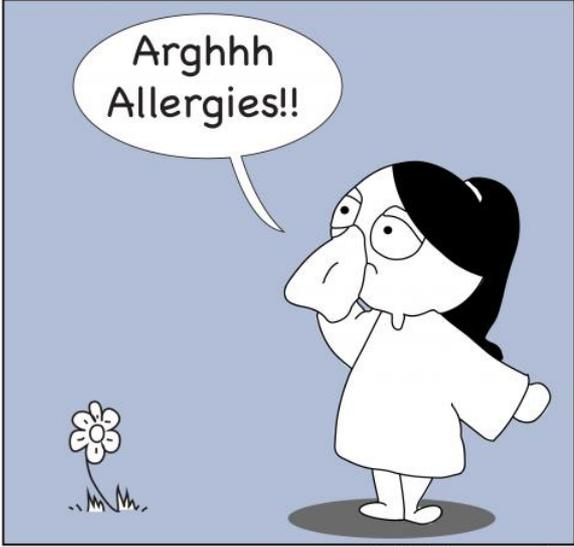

CellCartoons.net

CELLULAR RESPONSE



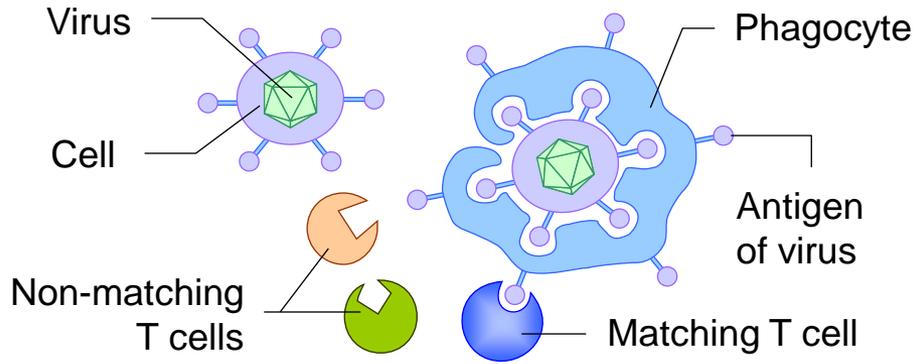

1. Antigen presentation and activation of T-cells

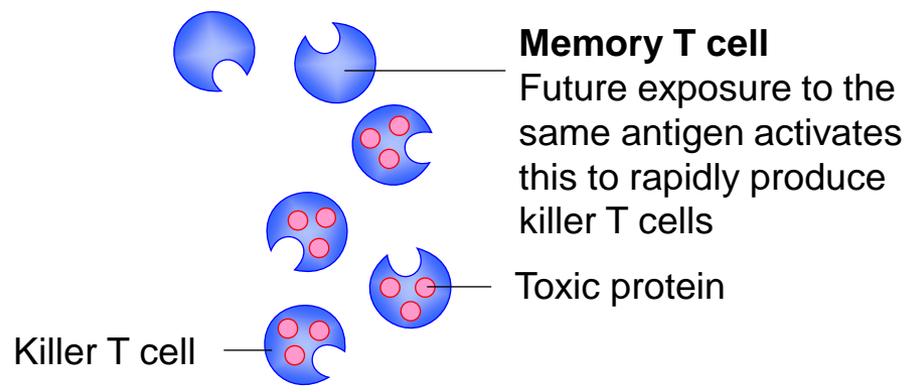

2. T-cells differentiate to cytotoxic Tc cells, memory t cells or regulatory cells



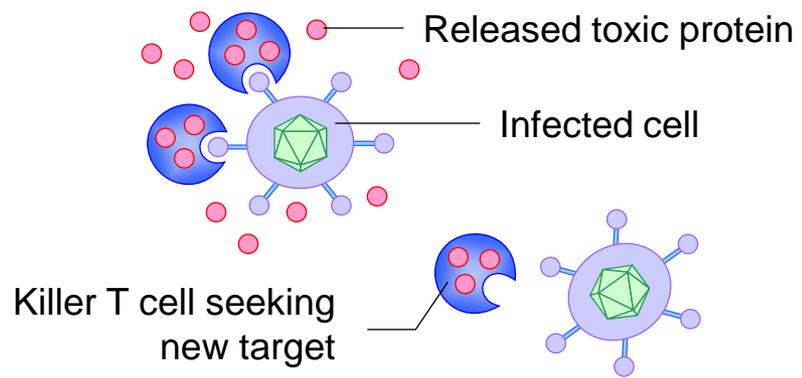

3. Cytotoxic Tc eliminate abnormal cells

CELLULAR RESPONSE



Oh nooo!
I'm shedding virus particles!
Does that mean I'm infected?
What will happen to me?

VIRAL PARTICLES



INFECTED CELL

CellCartoons.net

I'M READY TO FIND AND
KILL THOSE INFECTED CELLS!

CD8 Cytotoxic T Cell
a.k.a 'Killer T cell'

CellCartoons.net

MONOCYTE-MACROPHAGE SYSTEM

- mononuclear phagocytic system, reticuloendothelial system
- originate in bone marrow: monoblasts → monocytes
- after extravasation → macrophages
- irregular surface (hallmark of phagocytosis)
- numerous lysosomes
- Golgi apparatus and rER
- long-living cells (months)
- phagocytosis (large particles)



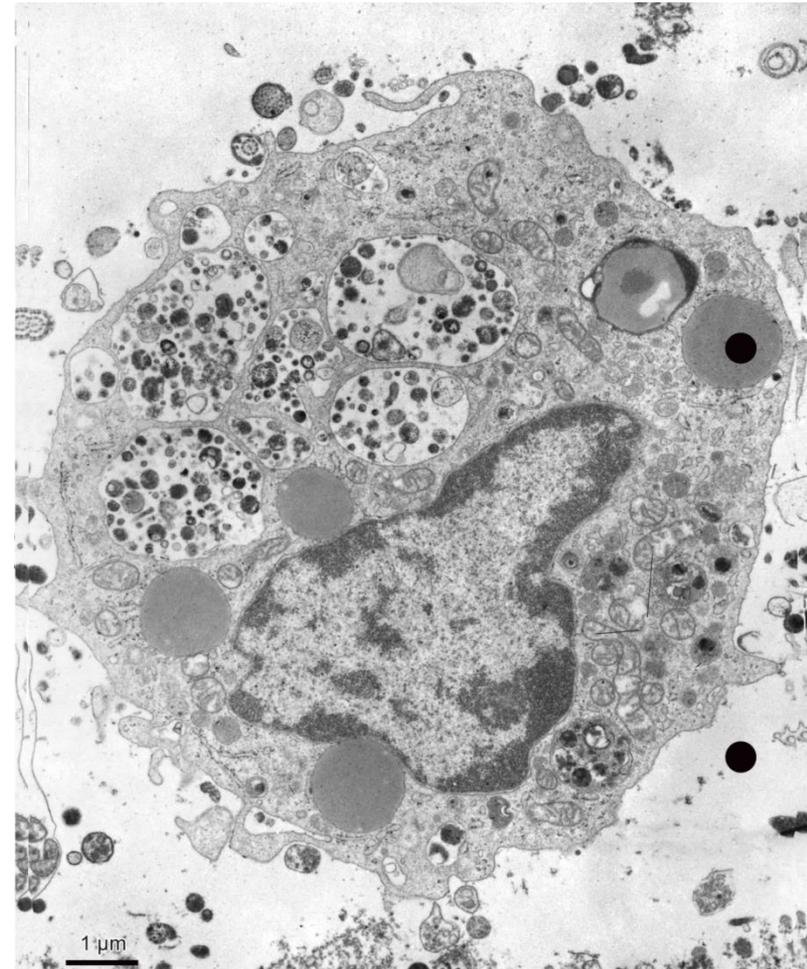

MONOCYTE-MACROPHAGE SYSTEM

- monocytes (circulation)
- macrophages (histiocytes) of c.t.
- Kupffer cells (liver)
- osteoclasts (bones)
- microglia (CNS)
- alveolar macrophages (lungs)
- macrophages and dendritic cells (lymphatic organs, epithelia, c.t.)
- Langerhans cells (skin)
- mesangial cells (kidney)



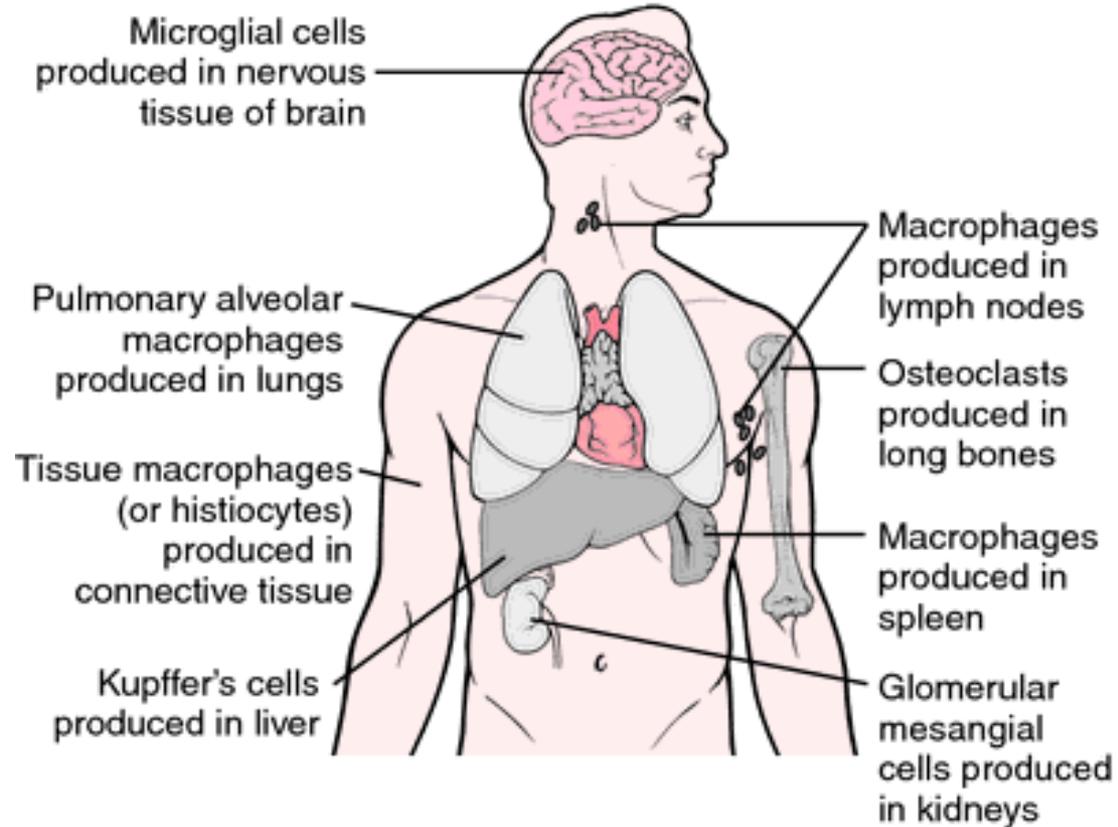

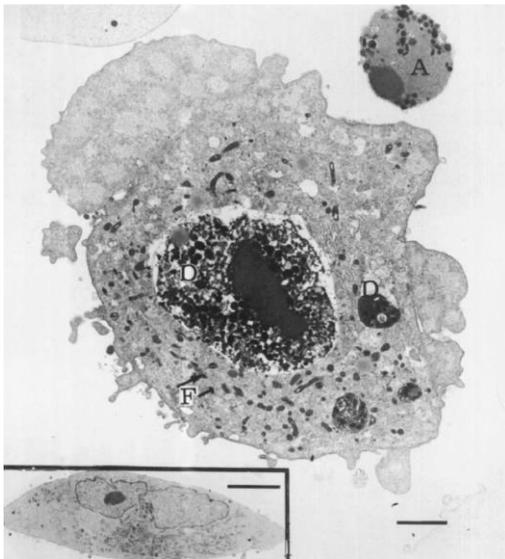

MHC PROTEINS

- Major histocompatibility complex
- Activation or attenuation of T-cell response
- Peptide display

- MHC I: all nucleated cells and platelets
- MHC II: antigen presenting cells
- (MHC III: structurally similar to MHC I and II, but with rather unknown function in immune response)



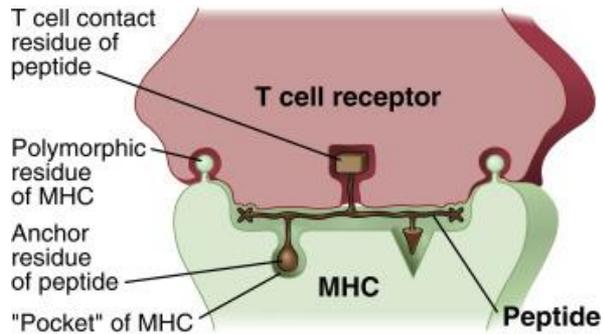

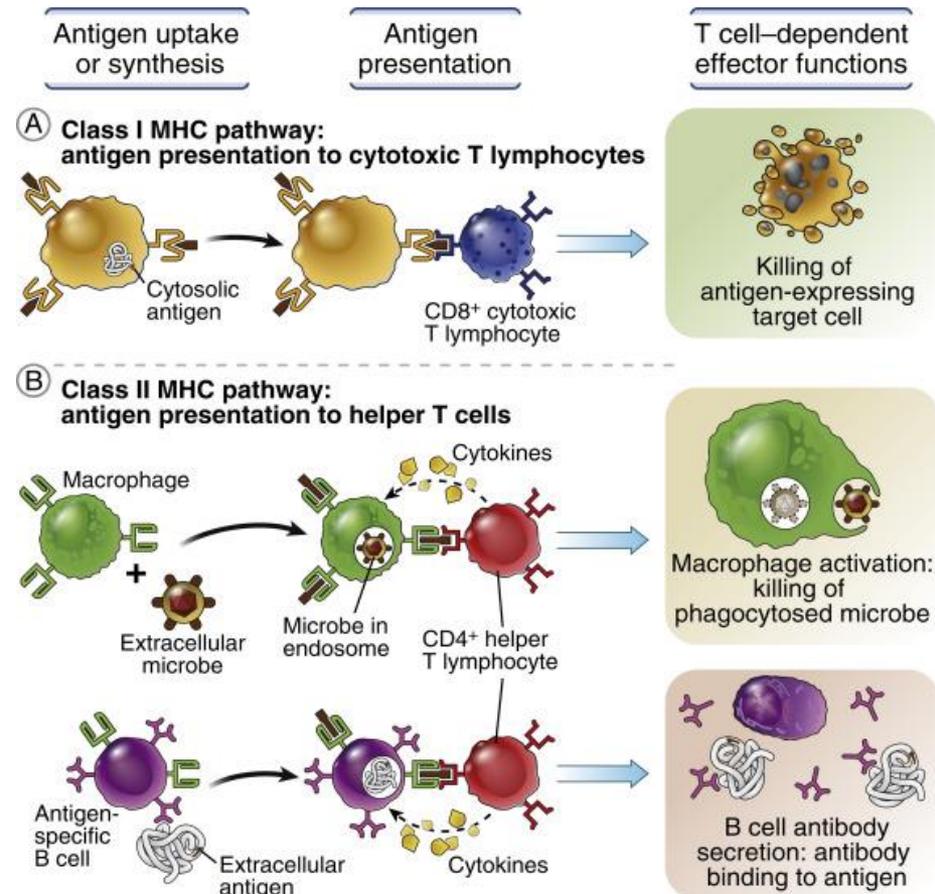

B- AND T- LYMPHOCYTES IN HUMAN BODY

T-lymphocytes

- paracortical zone of lymph nodes
- white pulp of spleen (periarteriolar sheath)
- interfollicular regions in other lymphatic organs (tonsils)

B-lymphocytes

- lymphatic follicles and medullary cords of lymph nodes
- Spleen follicles and marginal zone of white pulp
- lymphatic follicles in other organs

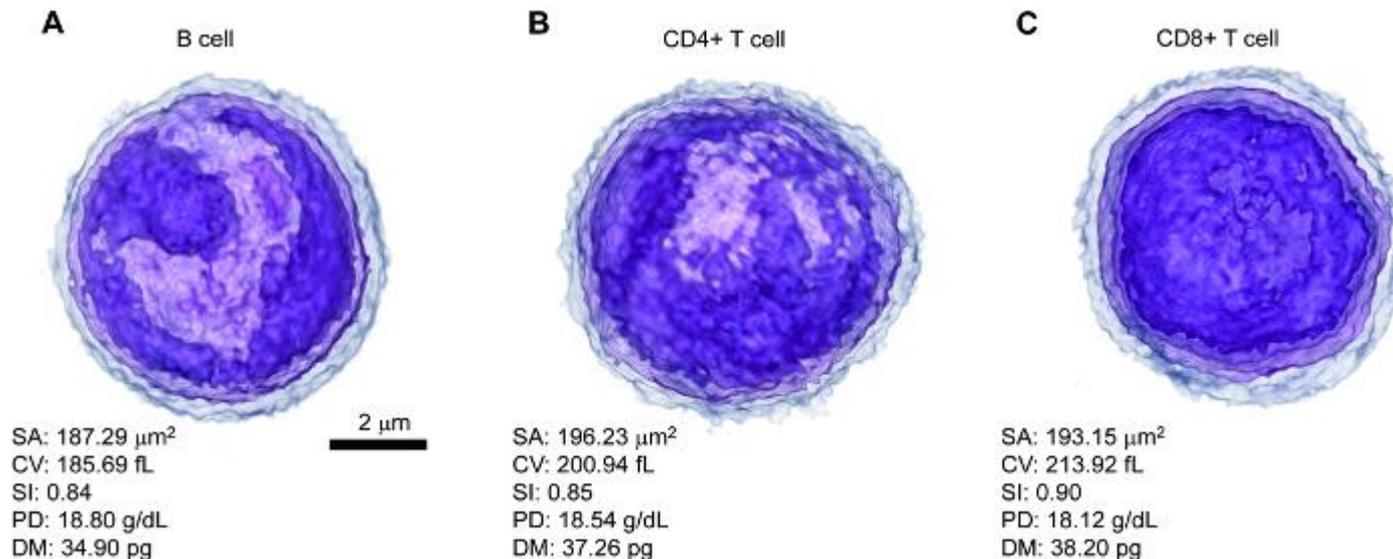

INNATE AND ACQUIRED IMMUNITY

Innate Immunity



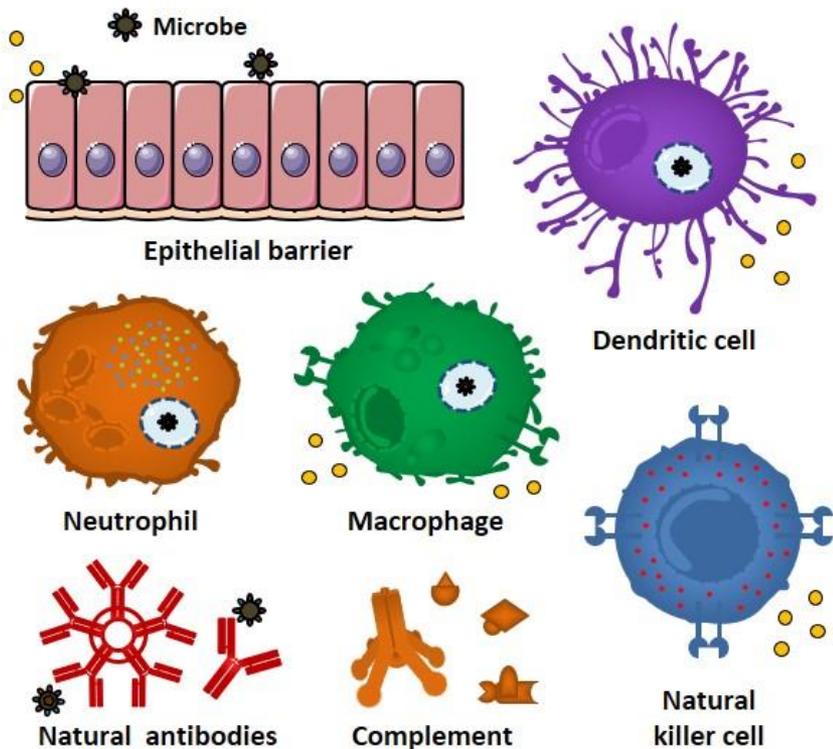

Adaptive Immunity



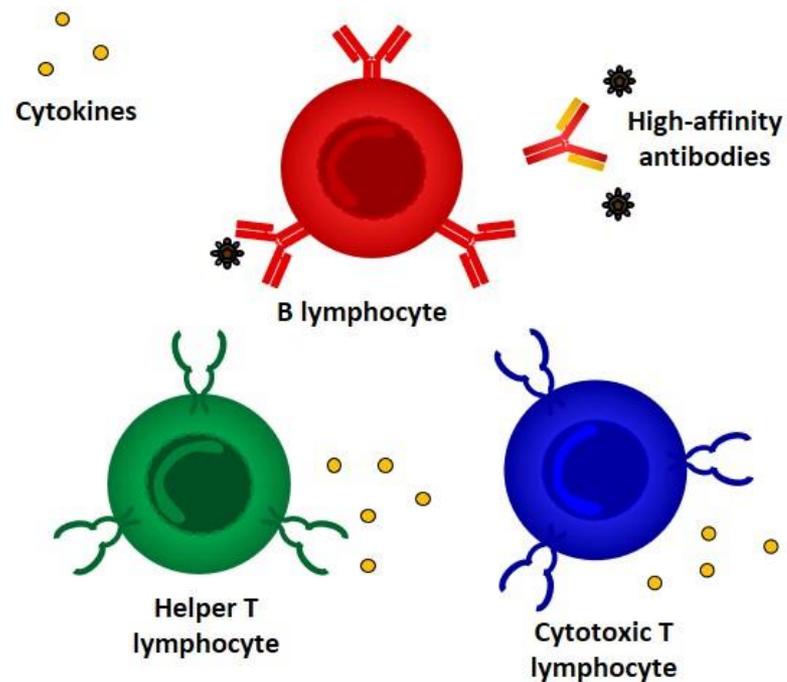

ACQUIRED IMMUNITY

Histology:

- Leukocytes
 - Lymphocytes
 - Antigen presenting cells
- Lymphatic organs



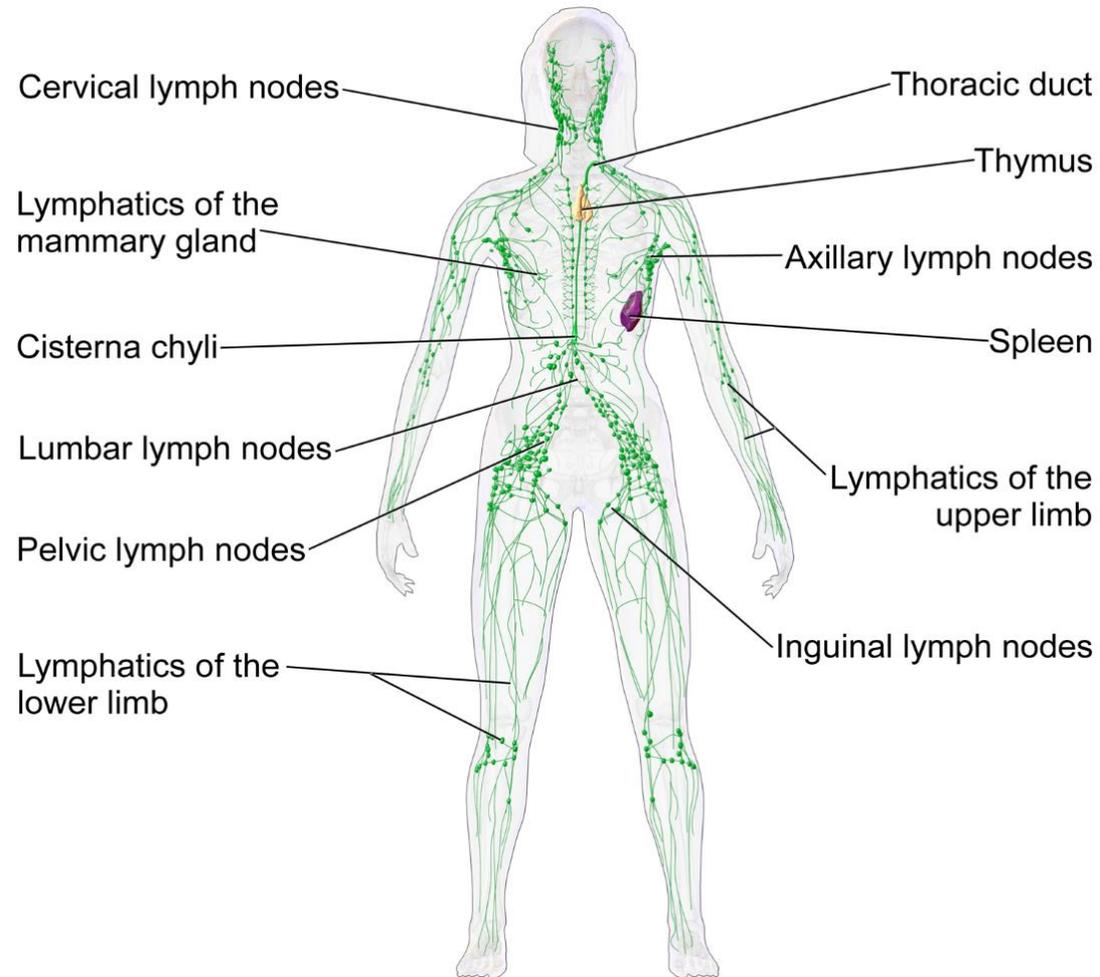

LYMPHATIC ORGANS

Development of lymphocytes and APC:

Primary lymphatic organs

- bone marrow
- thymus

Secondary lymphatic organs

- lymph nodes
- spleen
- MALT including tonsils and appendix

Tissues

- blood
- lymph
- epithelia
- connective tissues

LYMPHATIC CIRCULATION

Lymph vessels



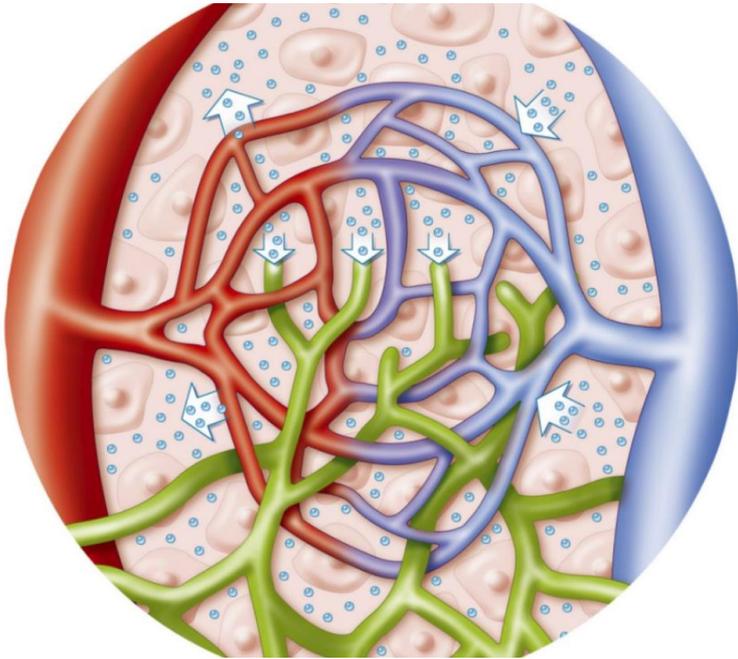

Function

- Collect interstitial fluid
- Microenvironment for lymphocyte development and maturation
- Lipid transport (chylomicrons)

Histology

- Lymph capillaries
 - Thin walled, blunt ended vessels with irregular lamina basalis
 - Anchoring filaments, tiny valves
- Lymph vessels
 - T. intima – endothelium and subendothelial c.t.
 - T. media - few layers of smooth muscle cells
 - T. adventitia - collagen c.t.
- Similar to small veins
- Valves derived from t. intima
- Open to d. thoracicus and d. lymphaticus dx. → v. subclavia (at v. jugularis int.)

LYMPHATIC CIRCULATION

Lymph capillaries



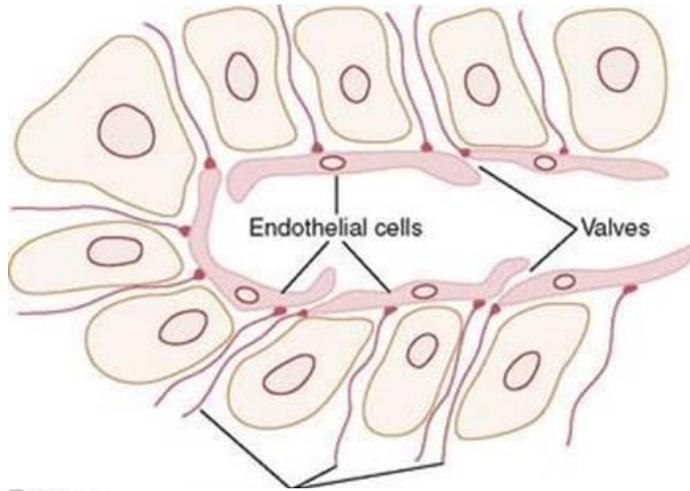

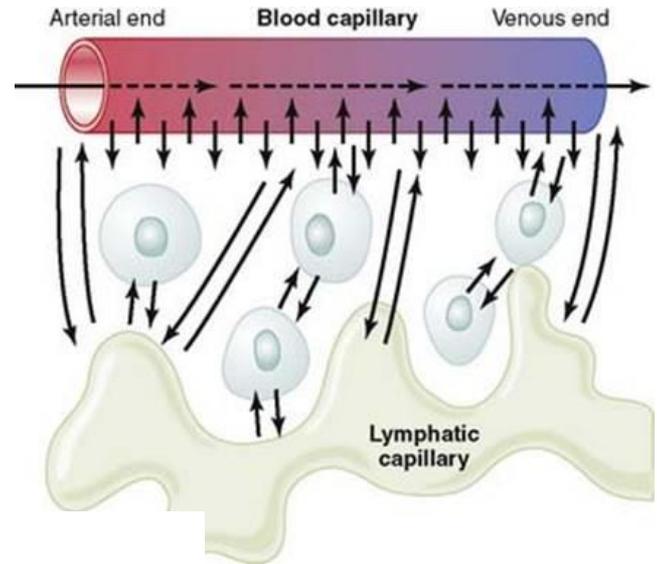

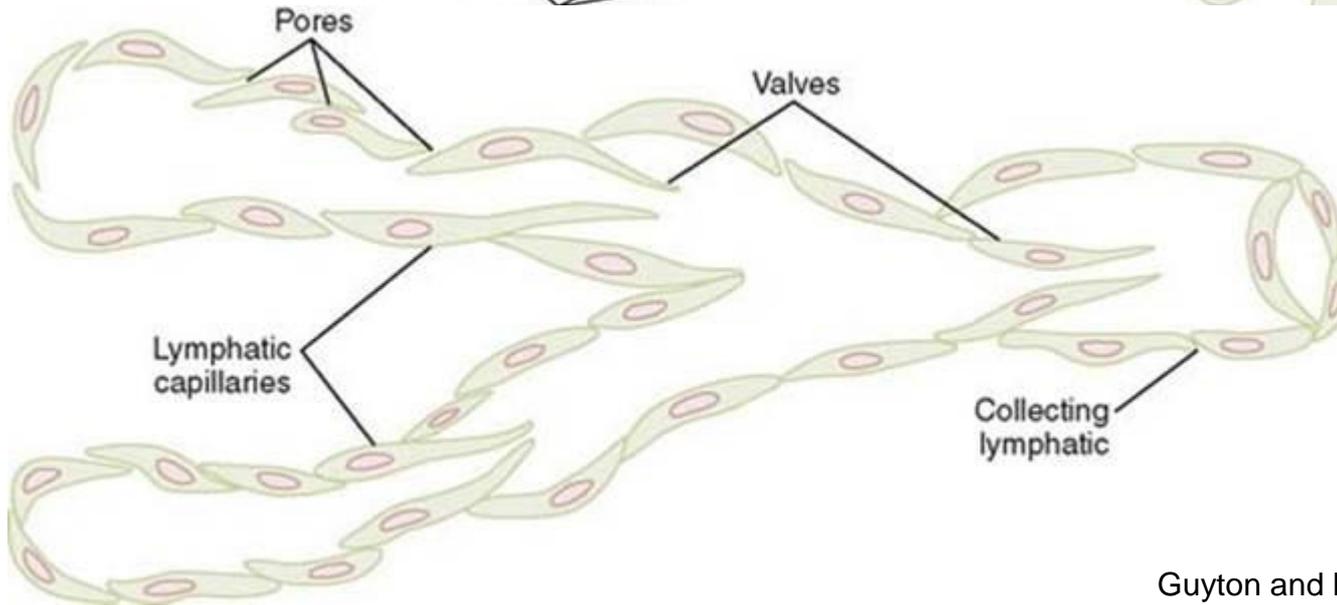

LYMPHATIC CIRCULATION

Lymph flow is unidirectional

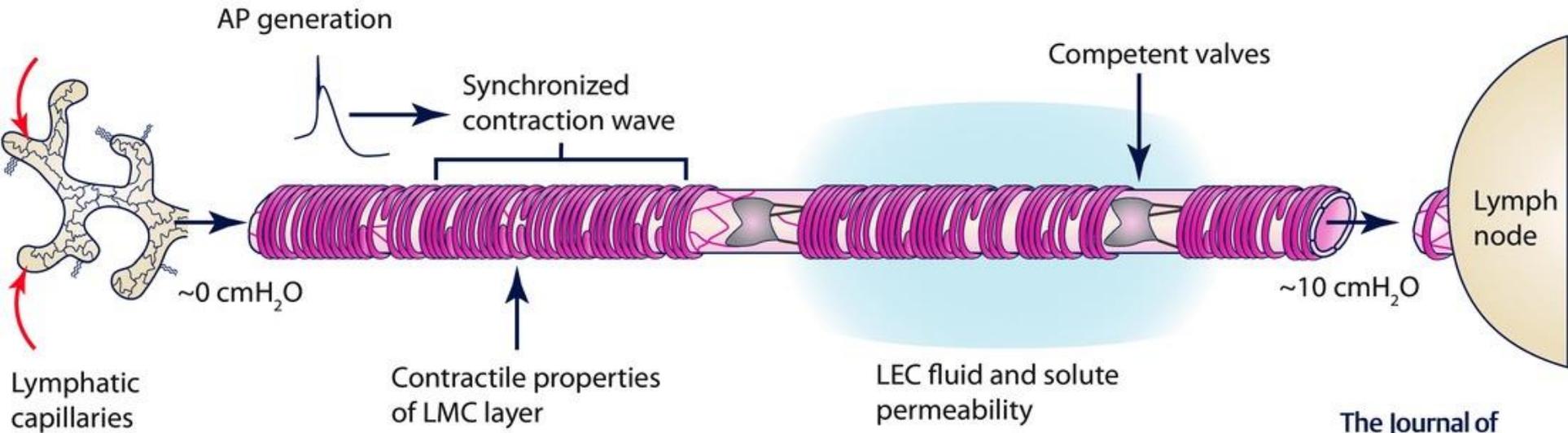

The Journal of
Physiology

<https://doi.org/10.1113/JP272088>

Lymph composition

- Contains similar concentration of ions to plasma, but lower levels of proteins
- Lipid-rich lymph from intestine - chylus
- Immune cells
- Volume in the circulation ca. 1L (2-2.5L new lymph from interstitial fluid per day)



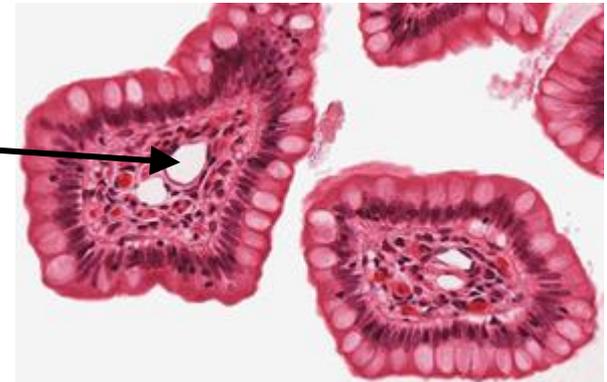

LYMPHATIC ORGANS

Central (primary):

- thymus
- bone marrow – also hematopoietic organ

Peripheral (secondary):

- encapsulated – lymph node, spleen
- mucosa associated lymphoid tissue – MALT
 - tonsils
 - lymphatic follicles in mucosa of hollow organs



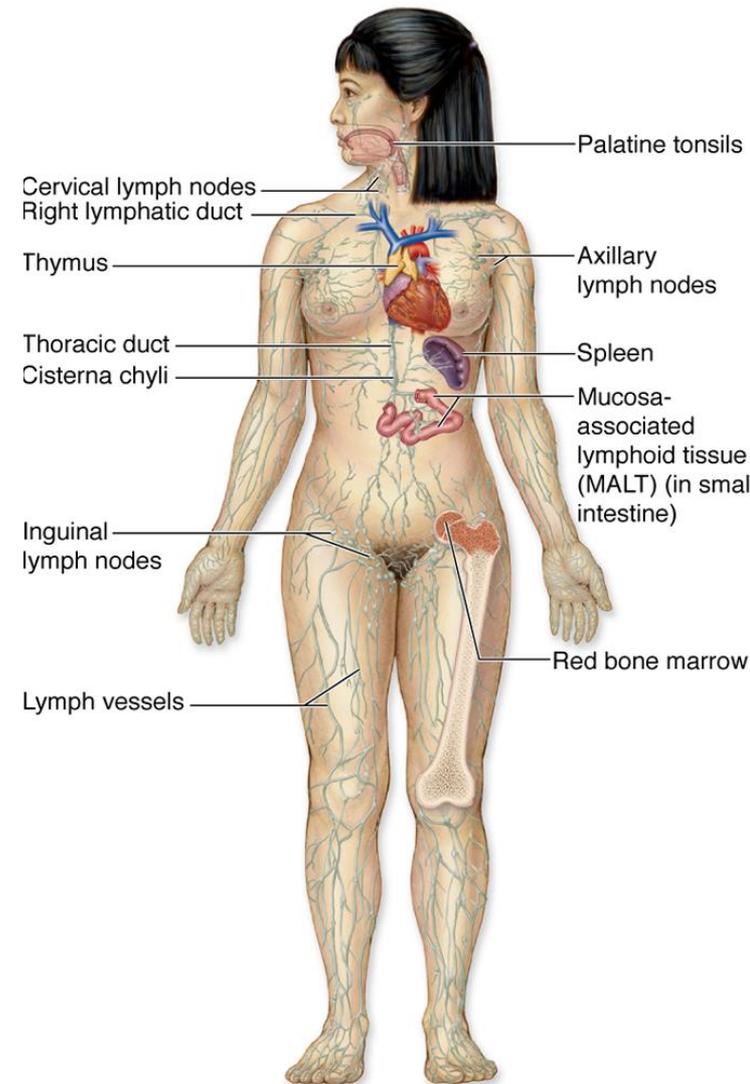

LYMPHATIC FOLLICLE

Folliculus, nodulus lymphaticus)

- non-encapsulated aggregates of reticular connective tissue and lymphocytes
- peripheral lymphatic organs
- mucosa of hollow organs (GIT, respiratory, urinary, reproductive system)
- **primary** – prior any contact with antigen
- **secondary** – stimulated by antigen
 - pale germinative center
 - dark mantle zone

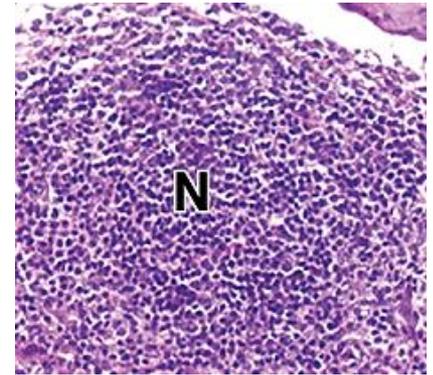

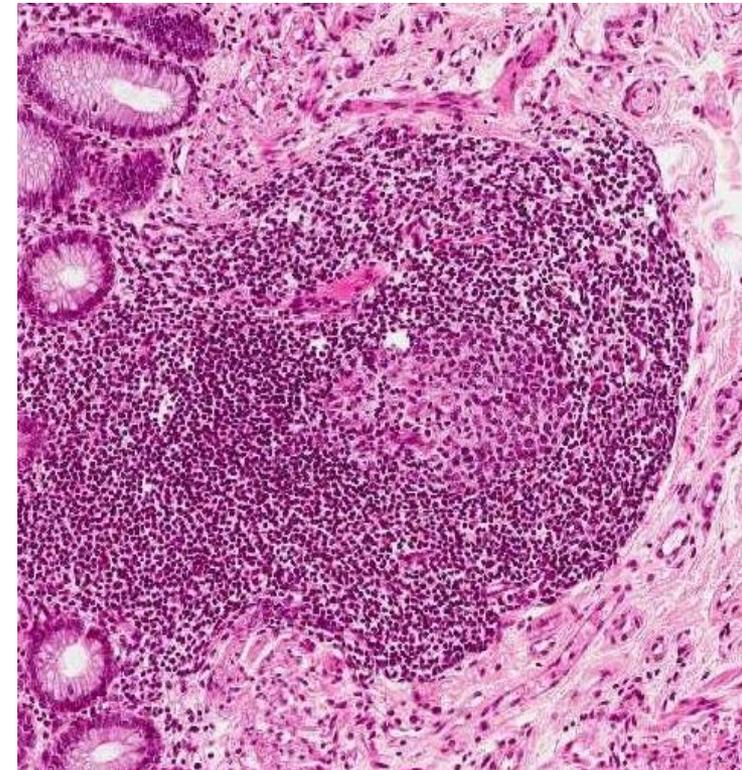

LYMPHATIC (LYMPHORETICULAR) TISSUE



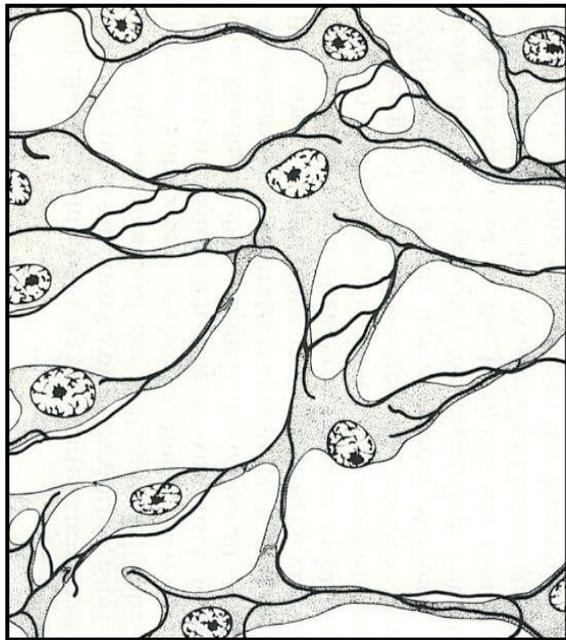

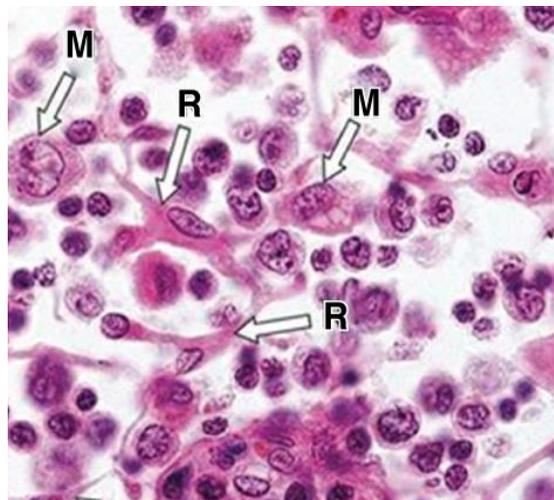

Mescher

- reticular connective tissue + lymphocytes



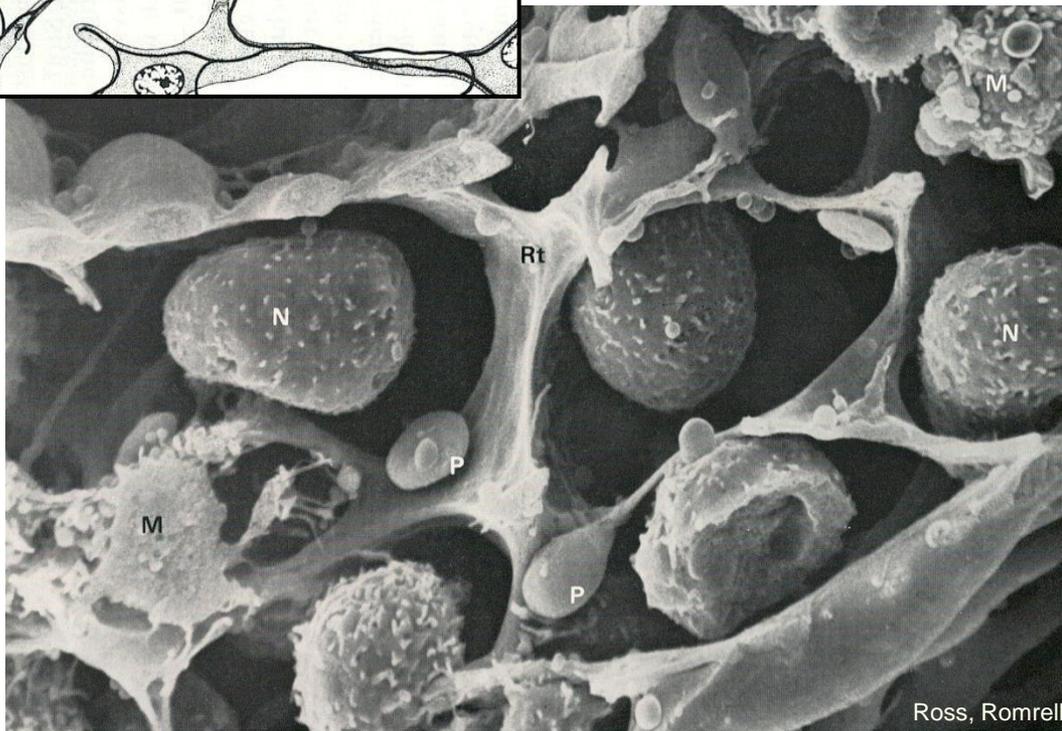

Ross, Romrell



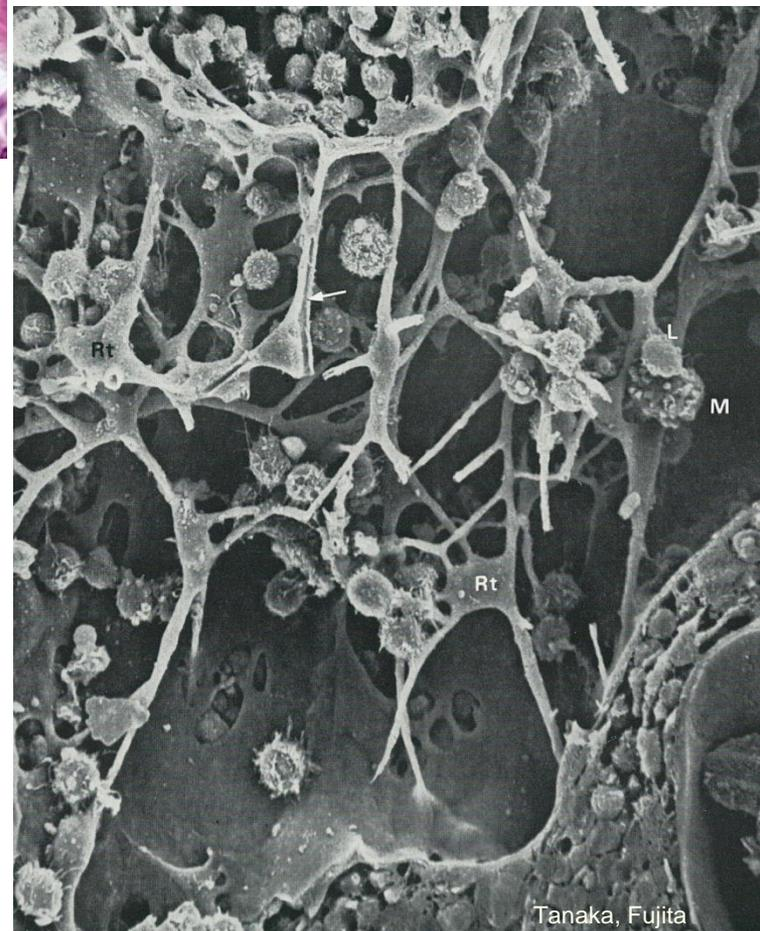

Tanaka, Fujita

LYMPH NODE (nodus lymphaticus, lymphonodus)

- C.t. capsule containing *hilus with vessels*
- parenchyma = lymphoreticular tissue (reticular c.t. and lymphocytes):
- cortex (lymphatic follicles and sinuses) (B-cells)
- medulla (cords and sinuses) (B-cells)
- paracortical region (T-cells)
- sinuses: subcapsular (marginal), perifollicular (cortical), medullary
- *Littoral cells* – lining of sinuses, phagocytosis



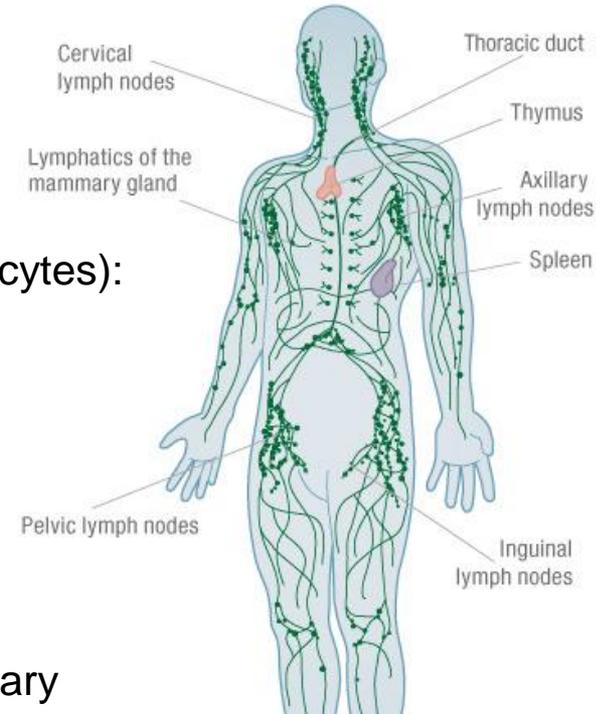

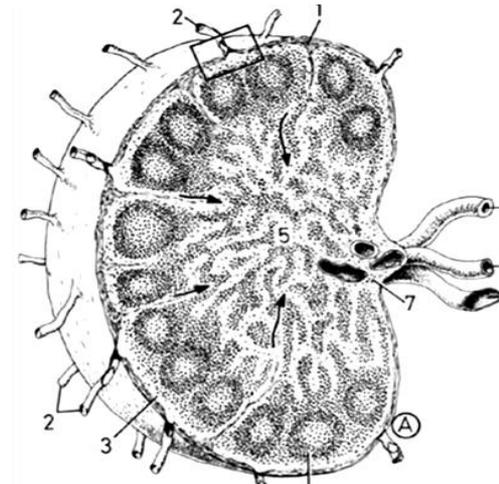

LYMPH NODE (nodus lymphaticus, lymphonodus)



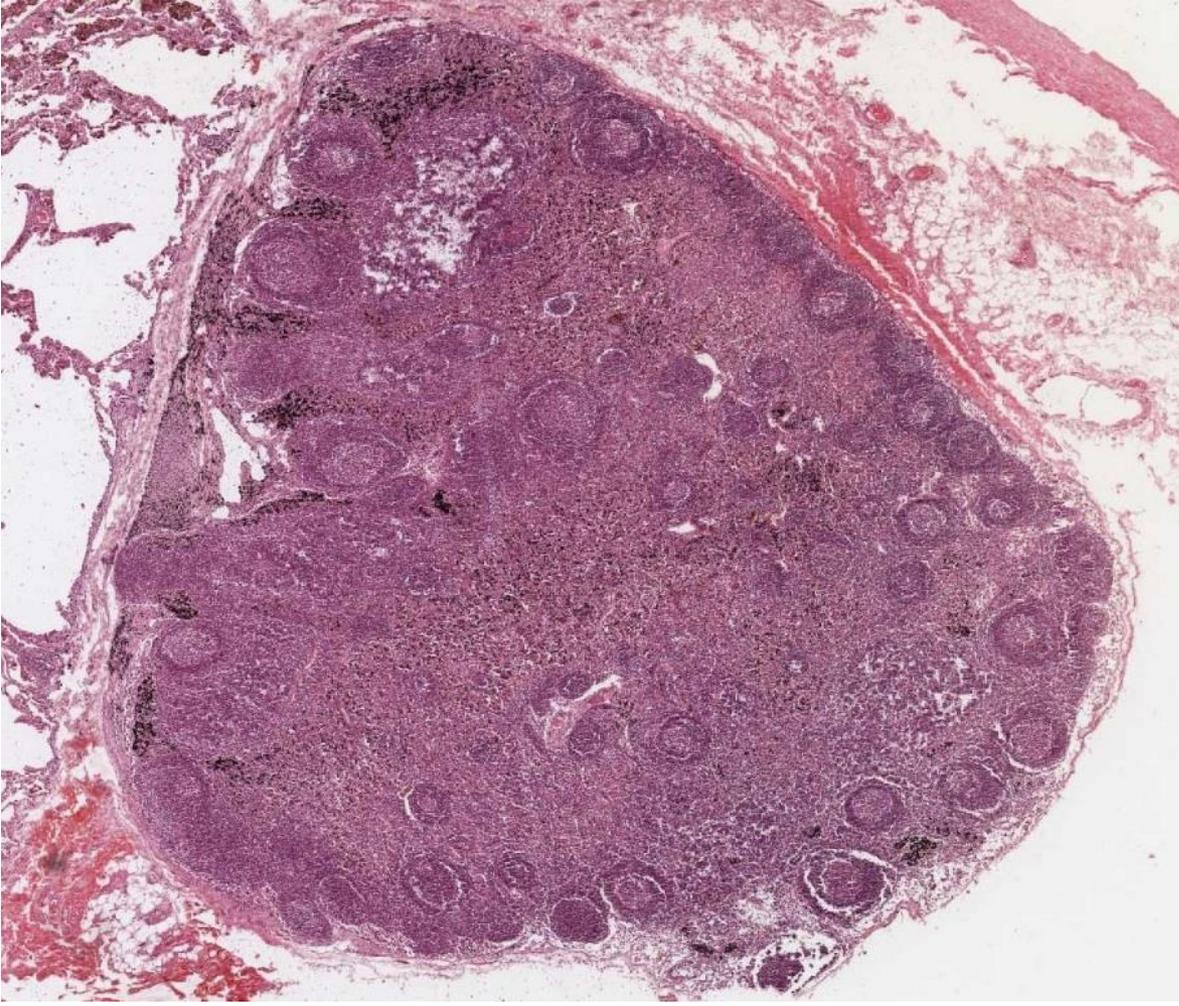

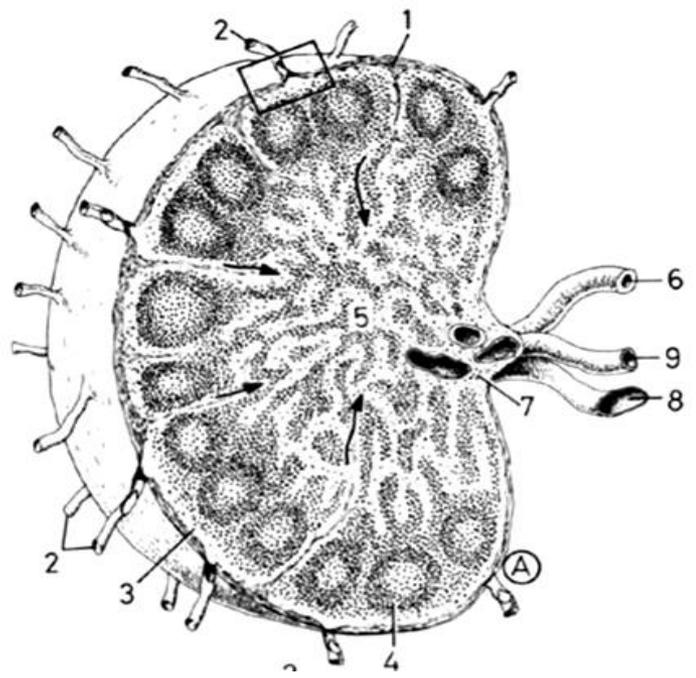

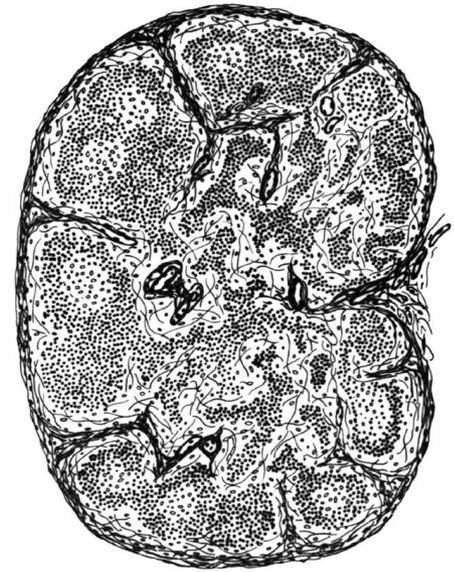

LYMPH NODE CIRCULATION (BLOOD AND LYMPH)



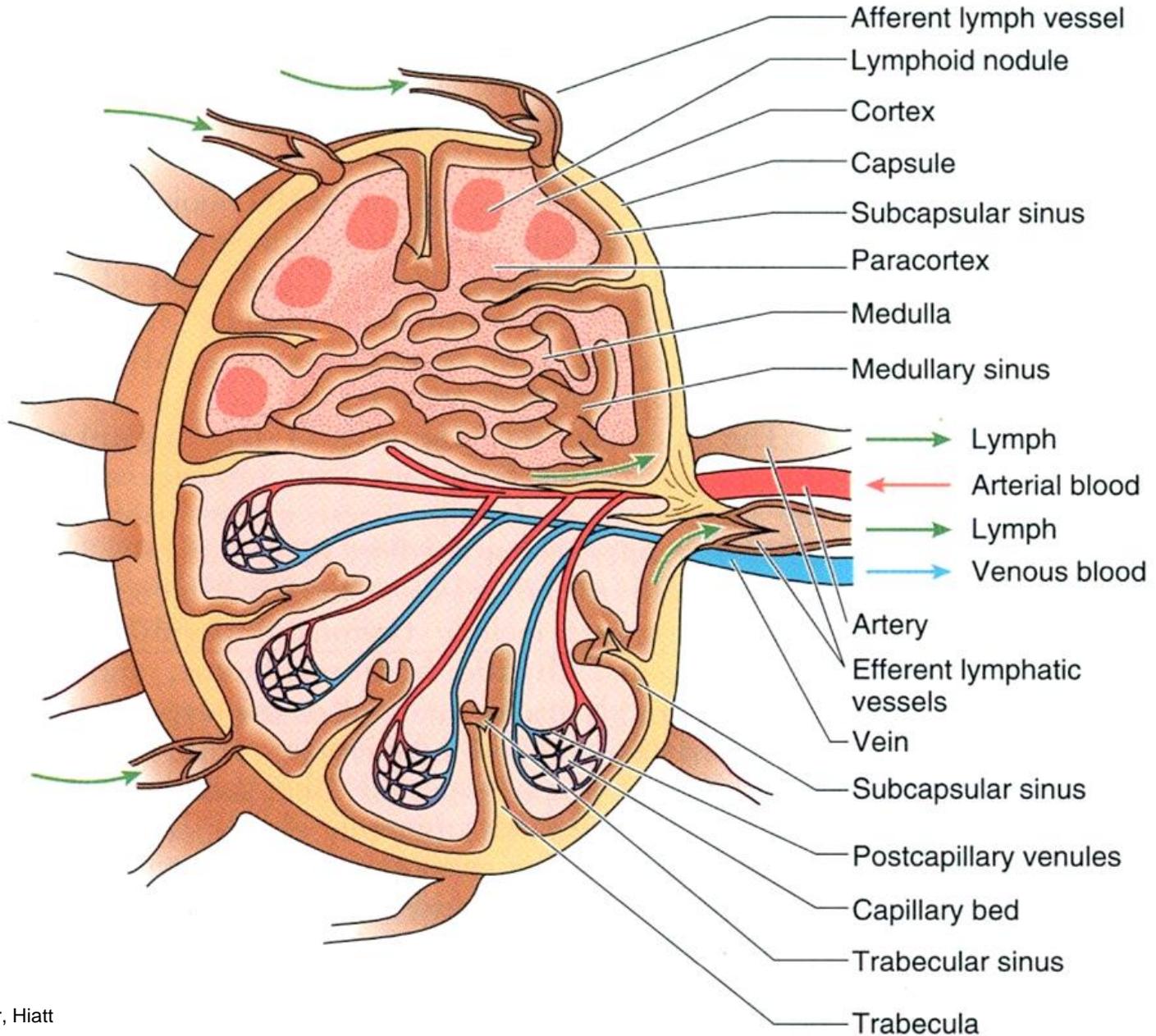

LYMPH NODE (NODUS LYMPHATICUS, LYMPHONODUS)



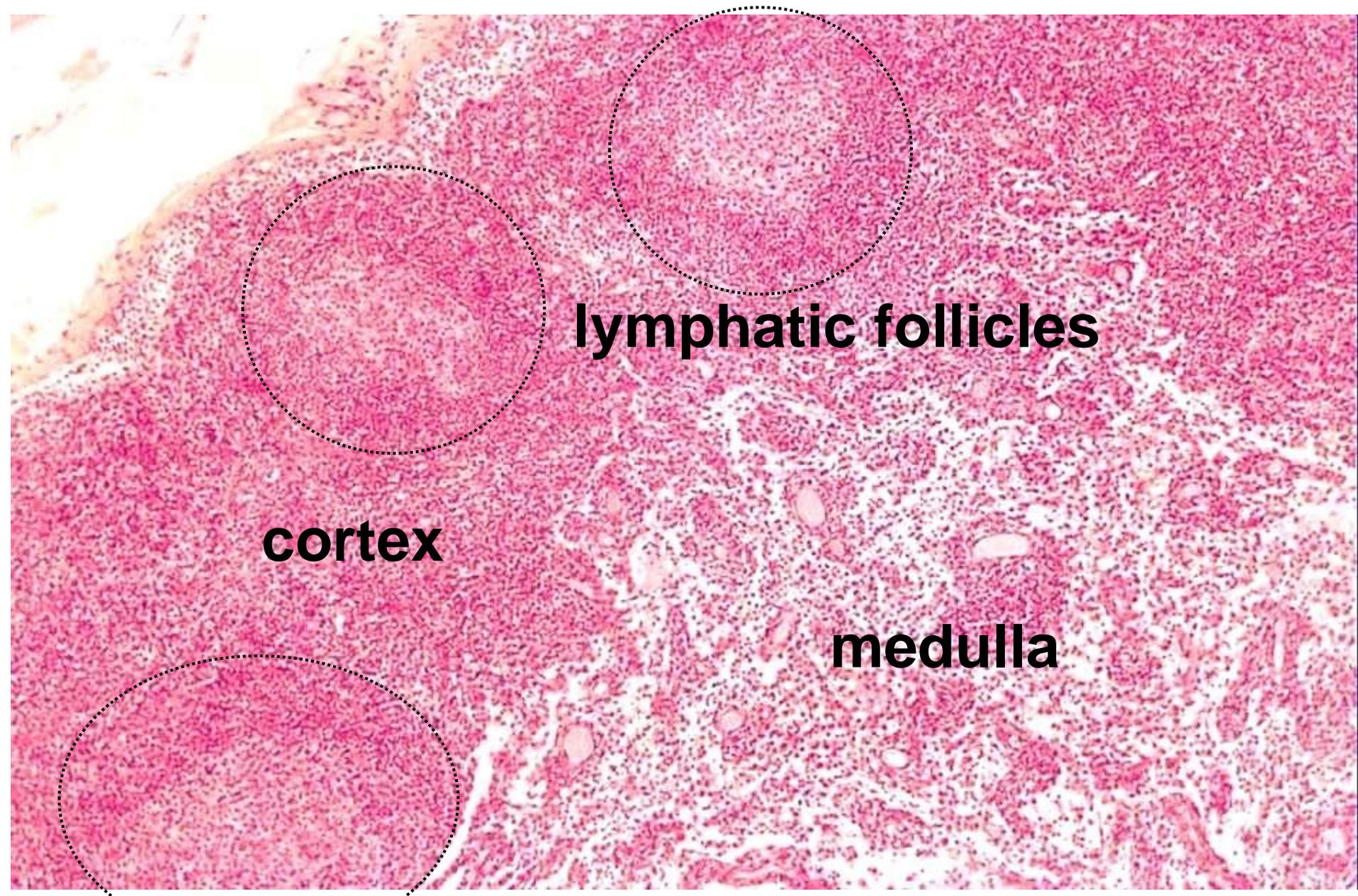

lymphatic follicles

cortex

medulla

LYMPH NODE (NODUS LYMPHATICUS, LYMPHONODUS)

subcapsular sinus

lymphatic follicle

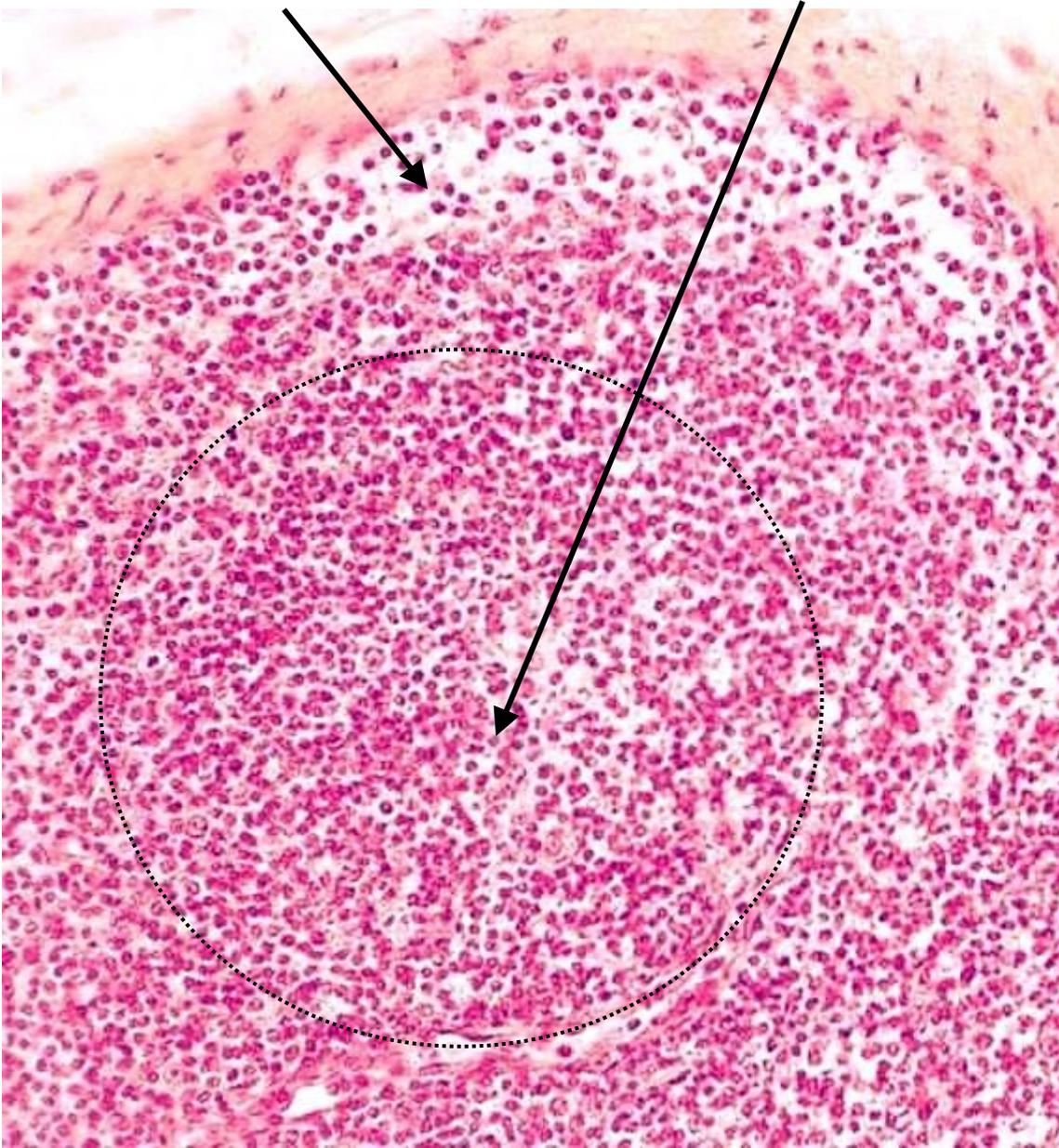

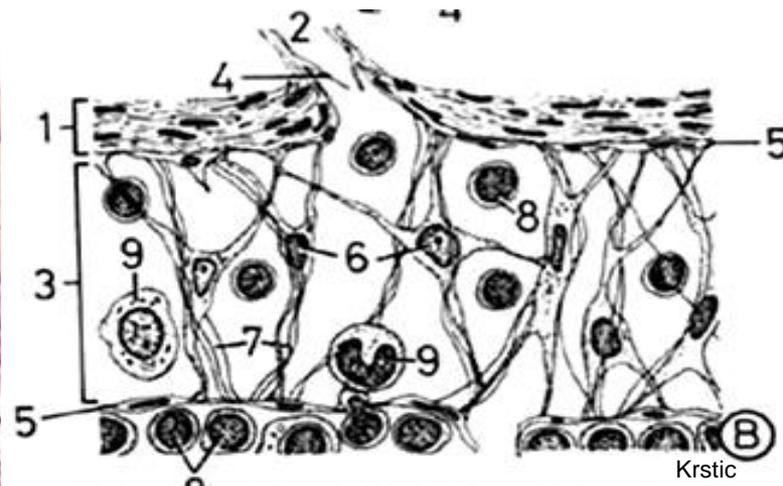

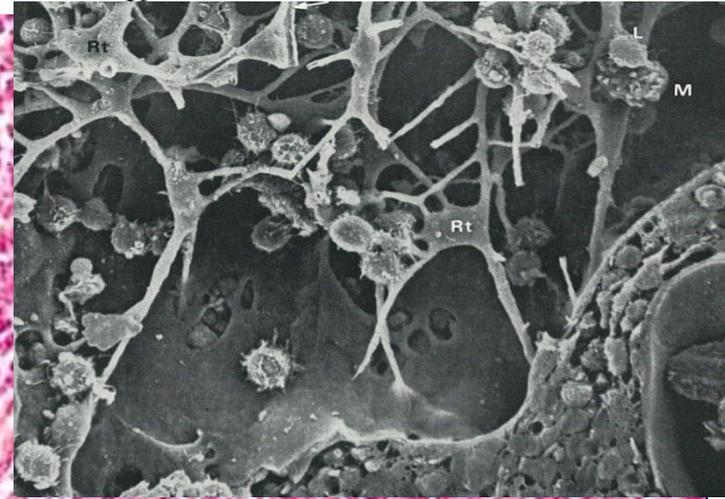

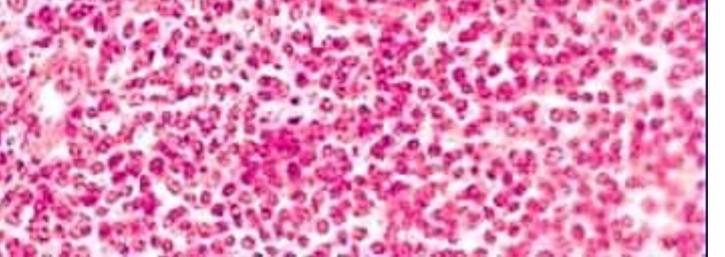

LYMPH NODE MEDULLA

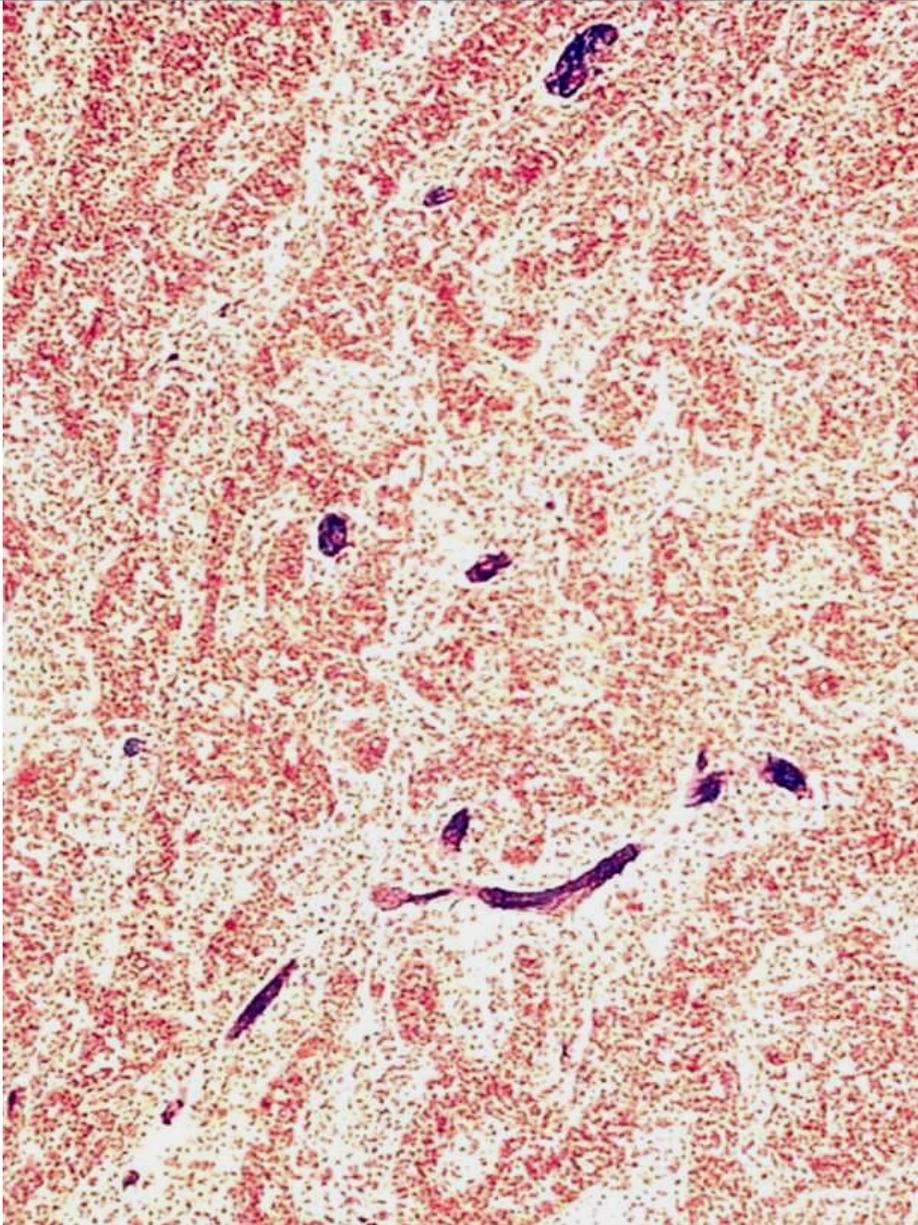

Medullary cords and sinuses

Lymph node from lung hilus with dust (carbon) deposits



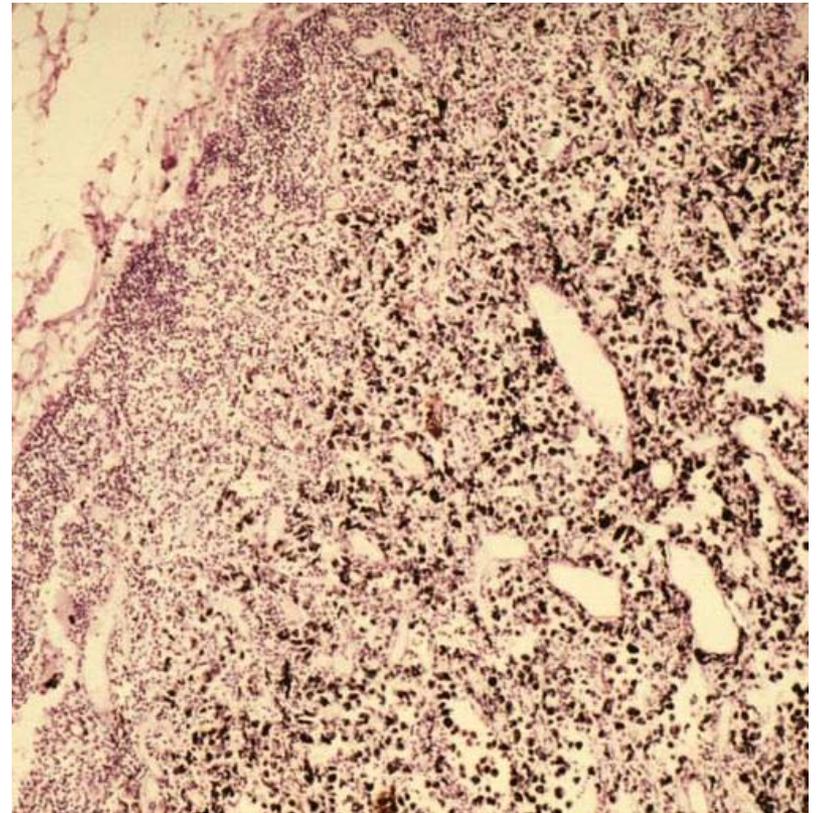

LYMPH NODE MEDULLA



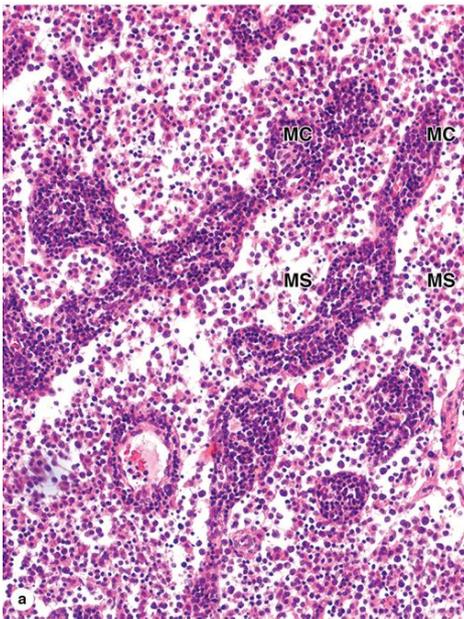

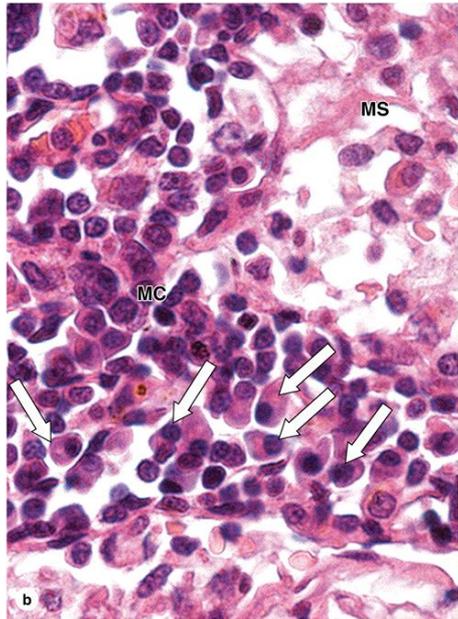

Medullary cords and sinuses

- Plasma cells in medullary cords
- High endothelium post-capillary venules – extravasation of leukocytes from blood to lymph node parenchyma

Mescher

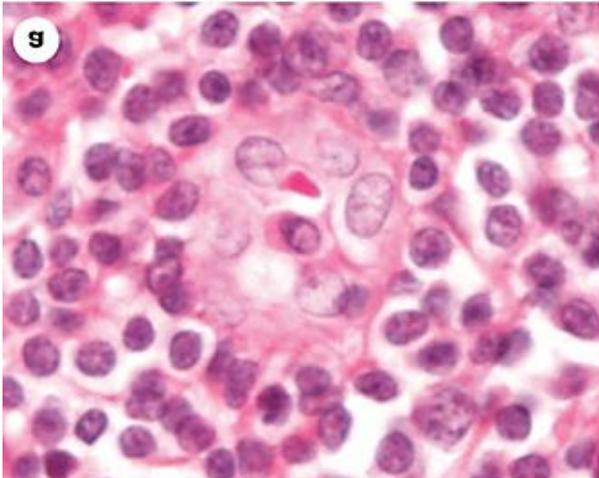

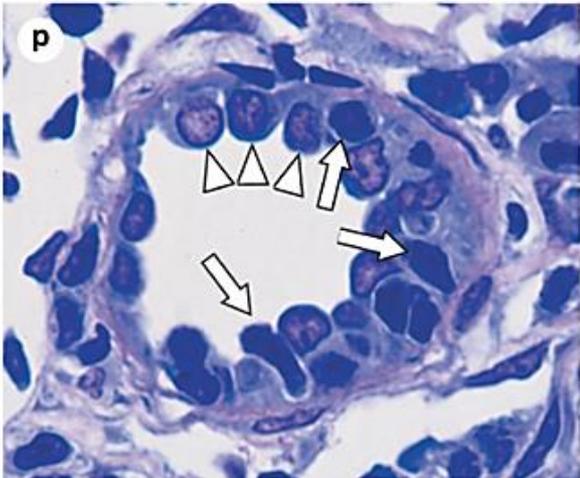

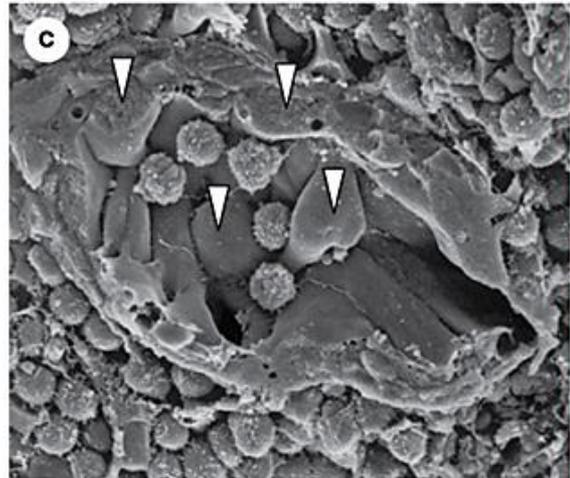

SPLEEN (LIEN)

- C.t. capsule and trabecules
- Parenchyma = pulp
- **white** (lymphoid)
 - periarteriolar lymphatic sheath - PALS
 - Malpighian bodies - follicles)
- **red** (non-lymphoid)
 - cords of Billroth
 - venous sinuses
- **marginal zone** between lymphoid and non-lymphoid regions in the spleen



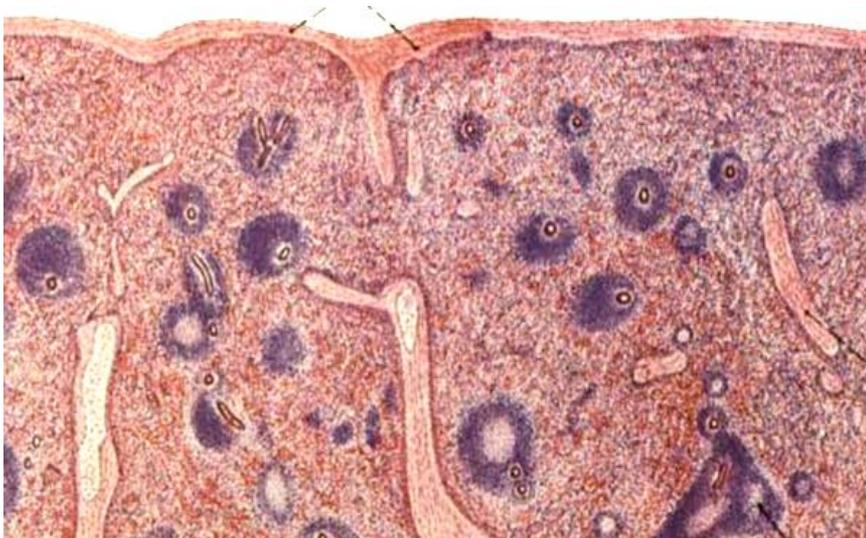

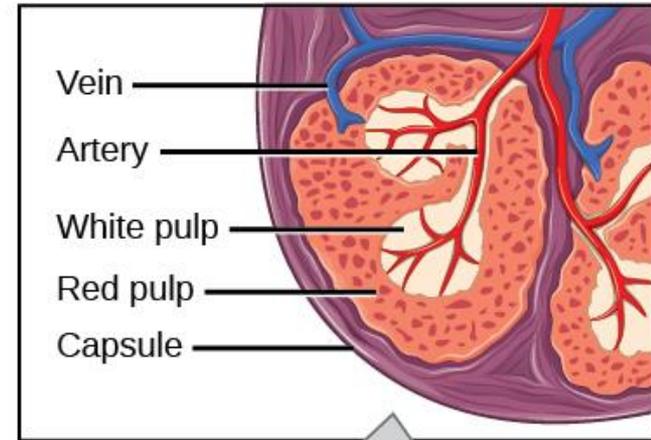

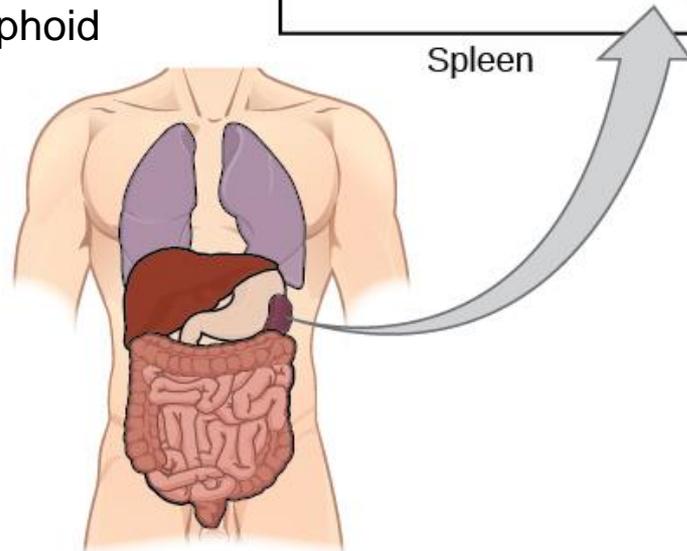

SPLEEN (LIEN)



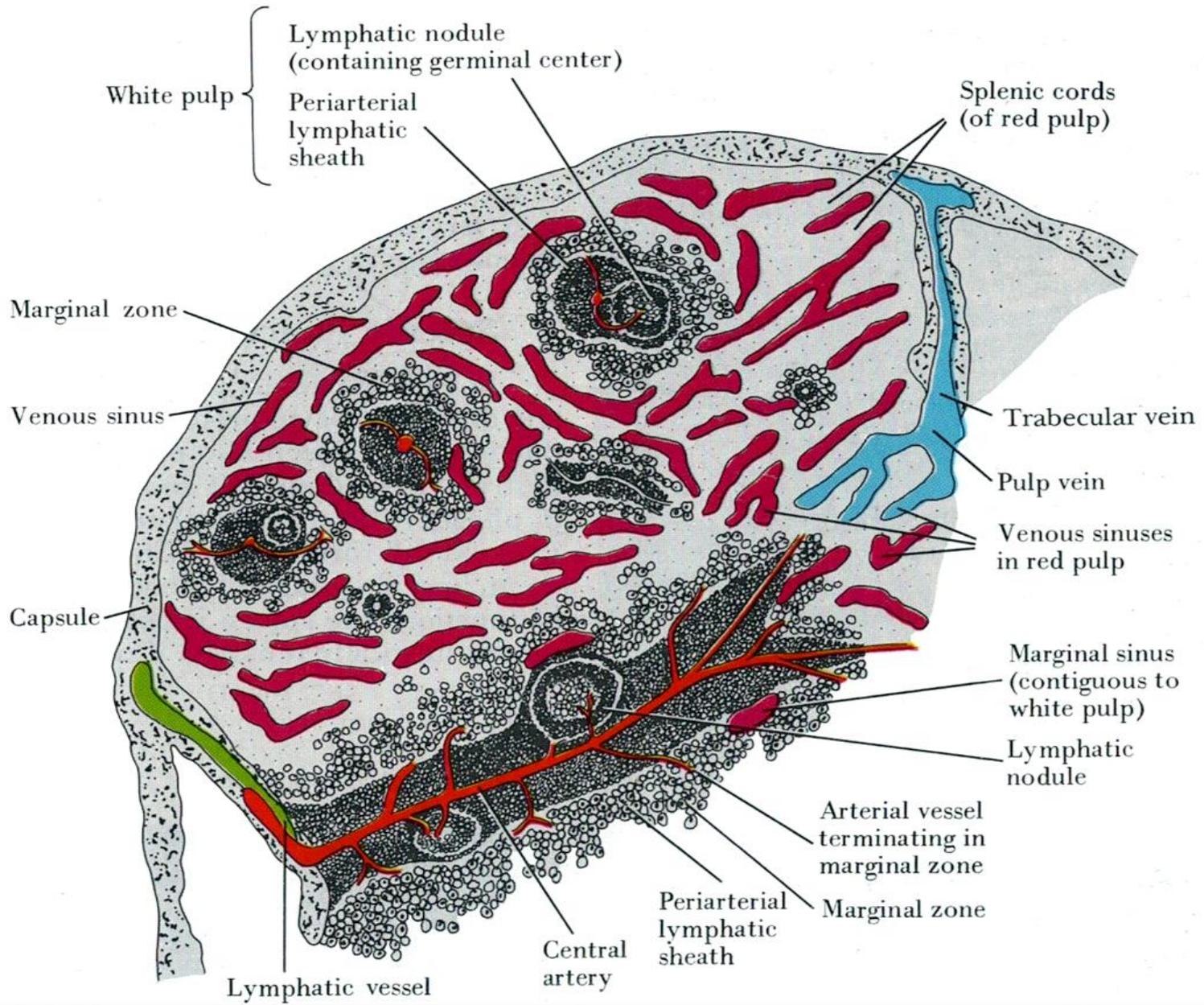

SPLEEN (LIEN)



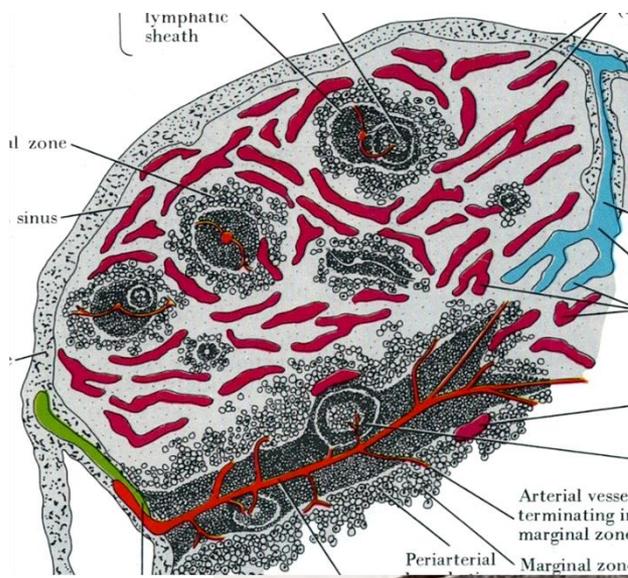

Impregnation



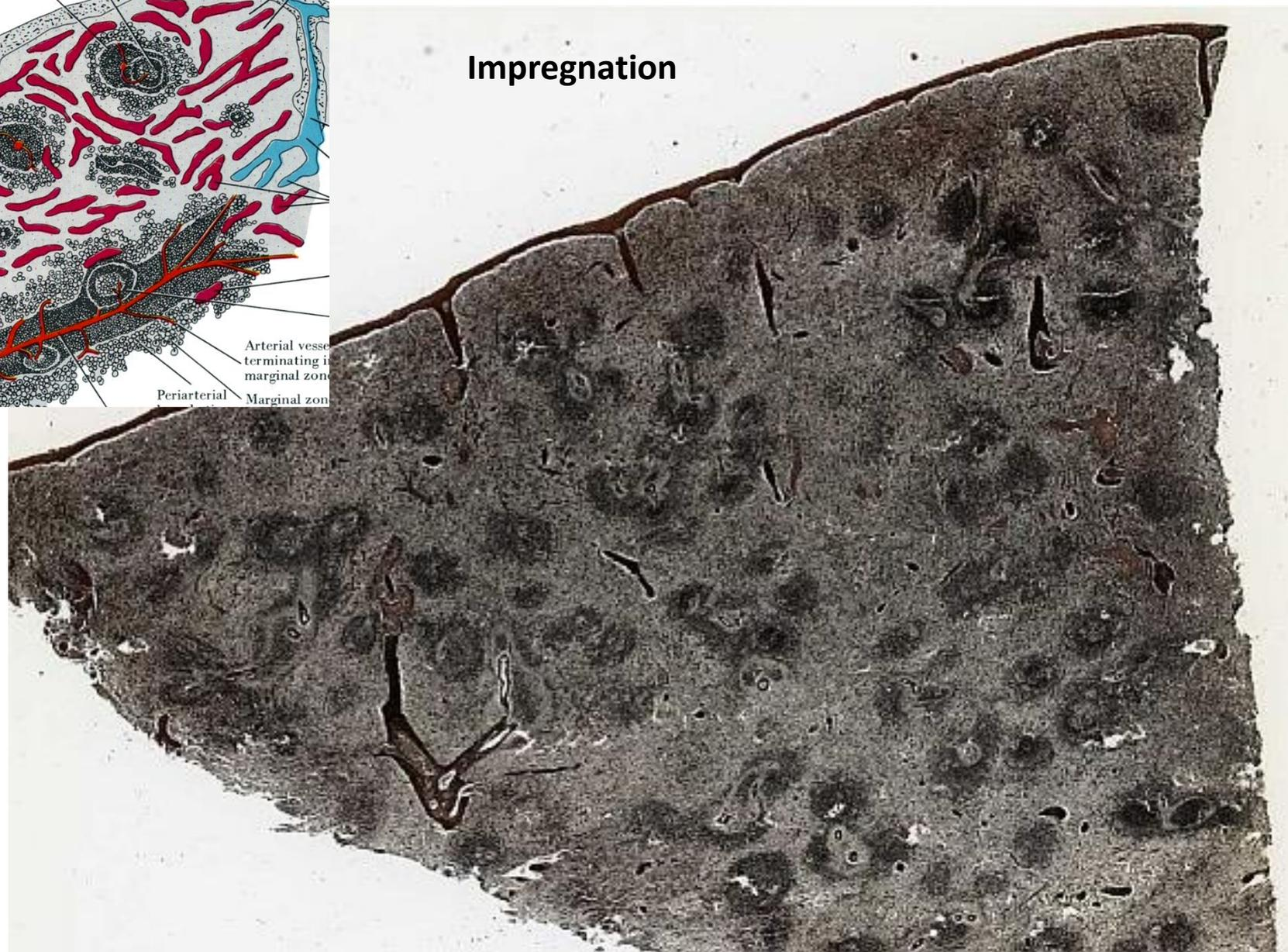

SPLEEN (LIEN)



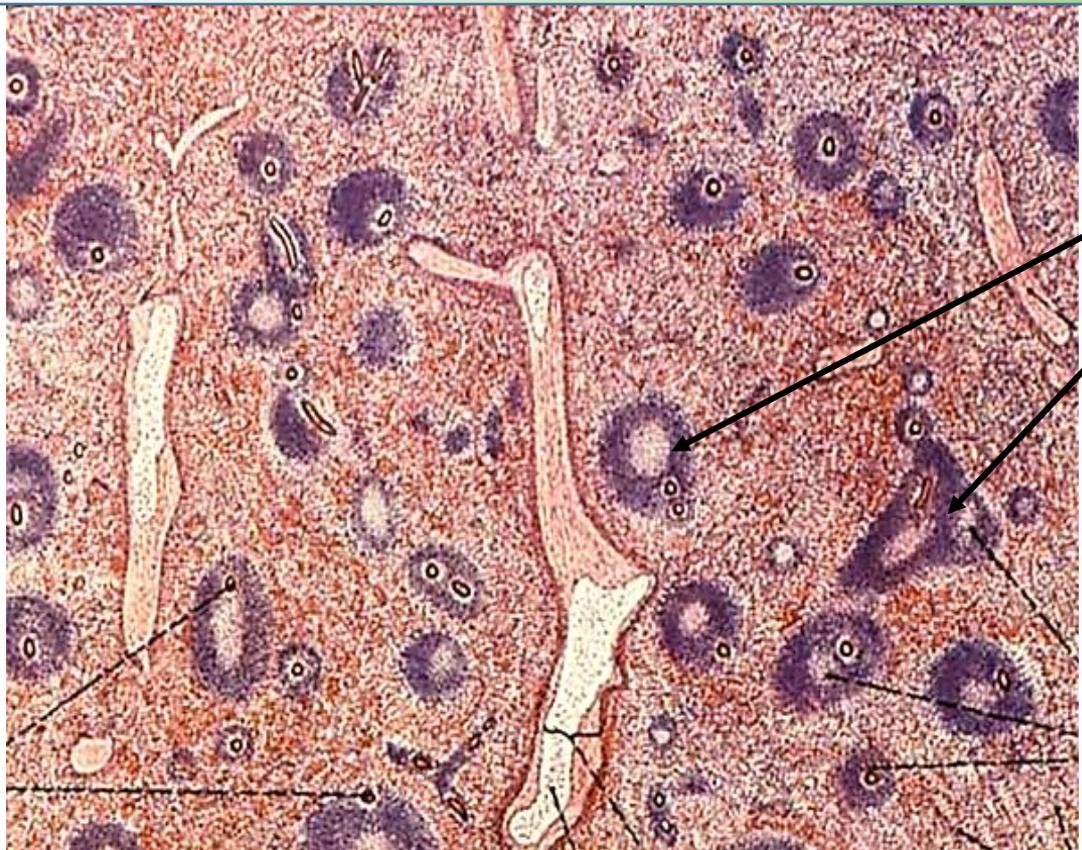

Sobotta



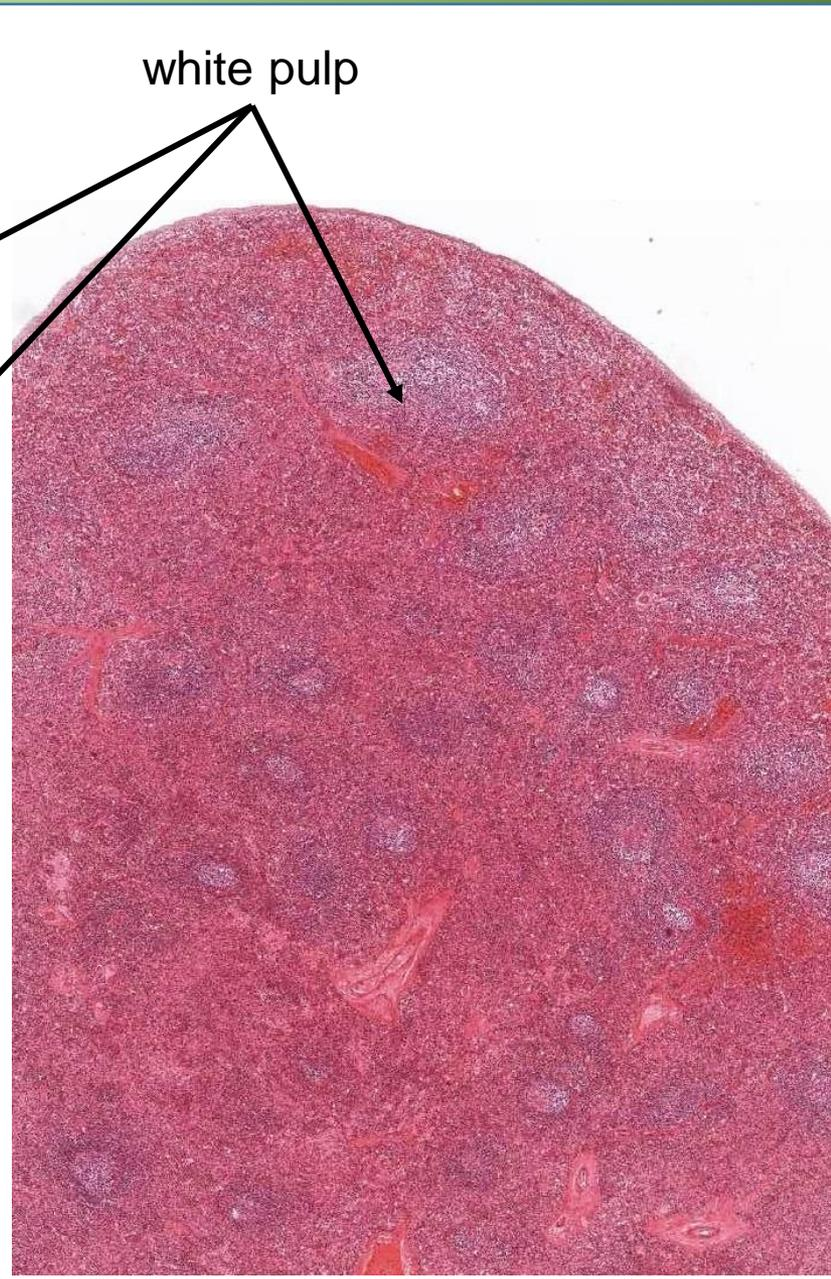

SPLEEN (LIEN)



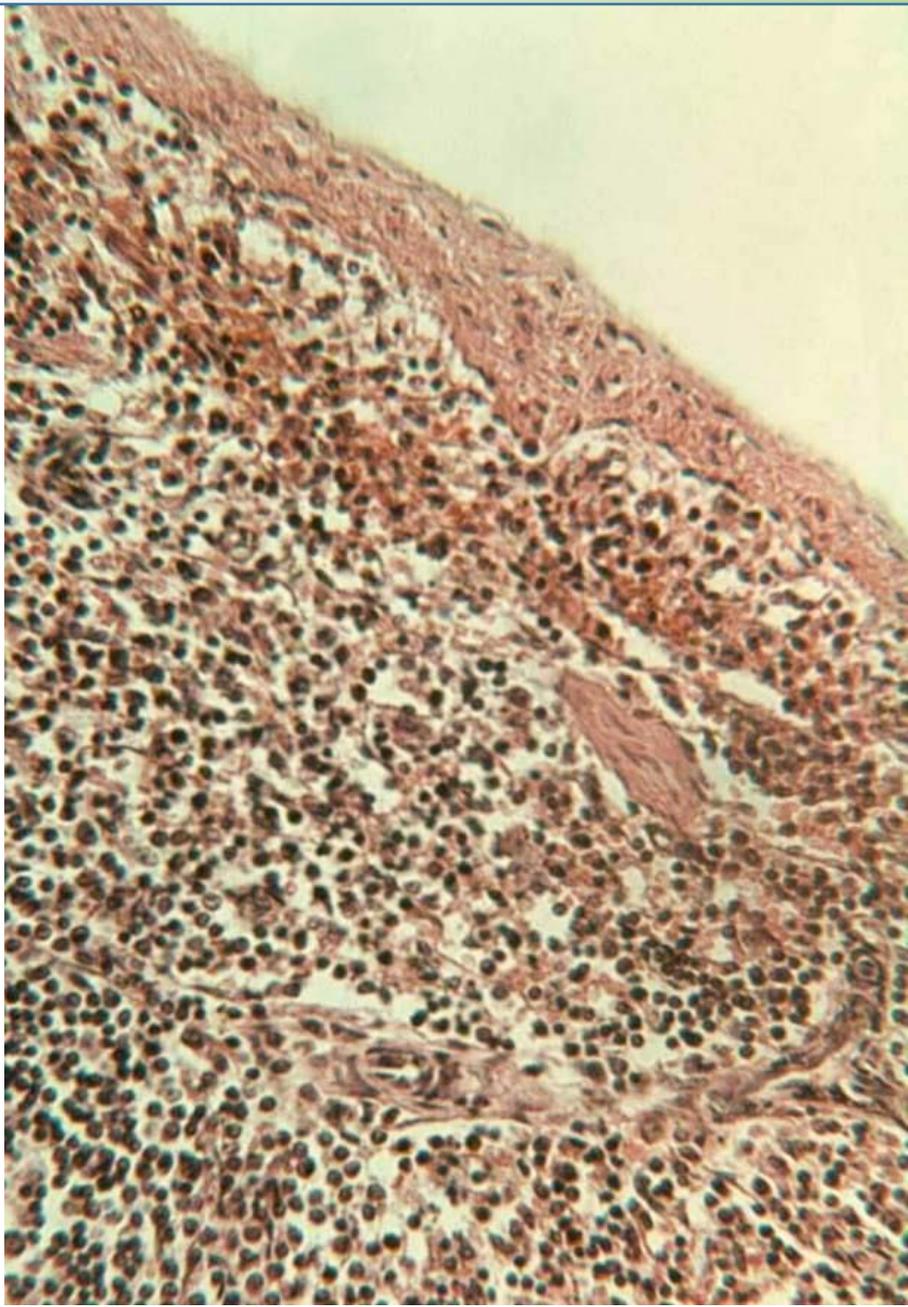

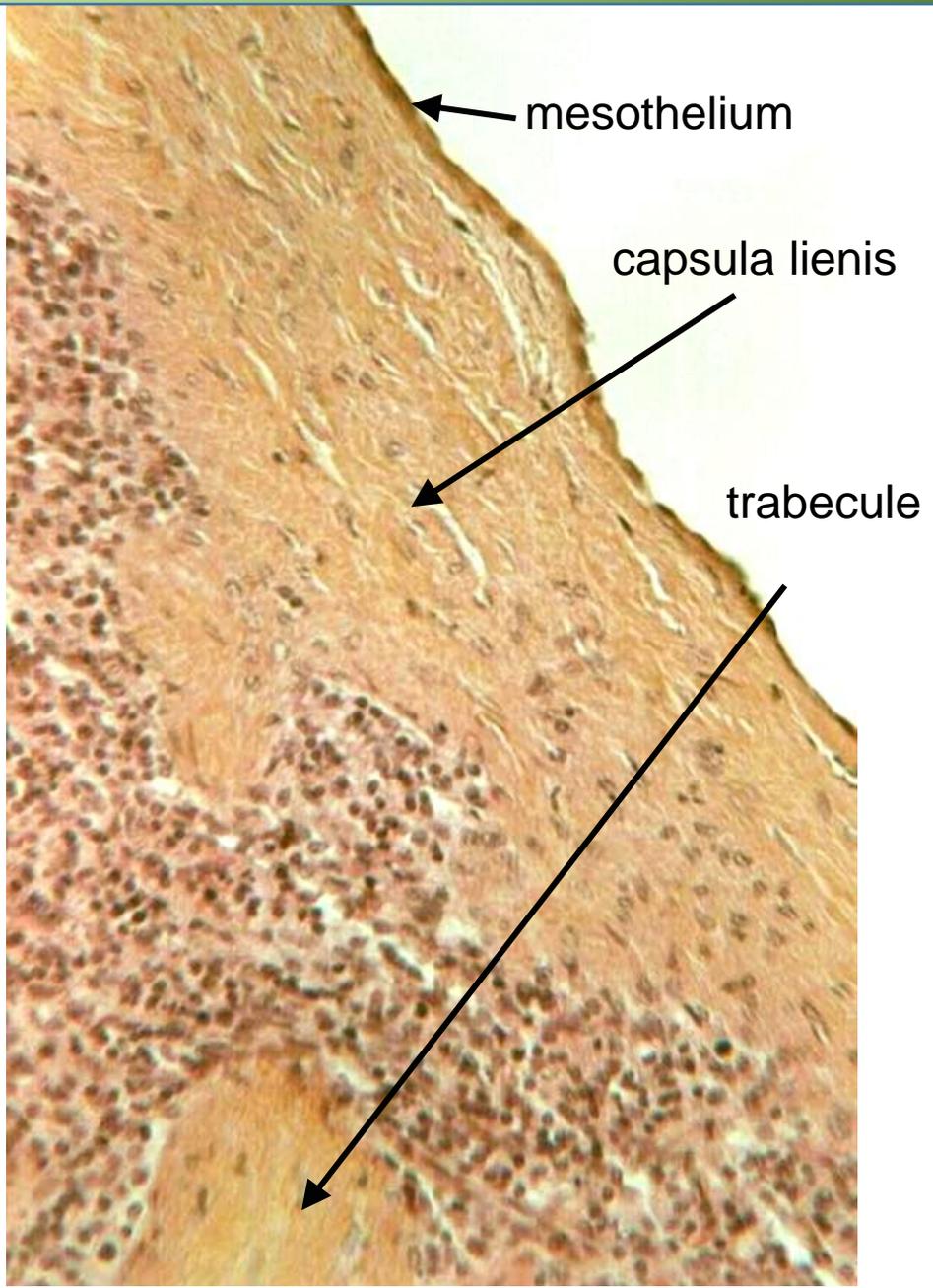

mesothelium

capsula lienis

trabecule

SPLEEN (LIEN)

White pulp

a. centralis



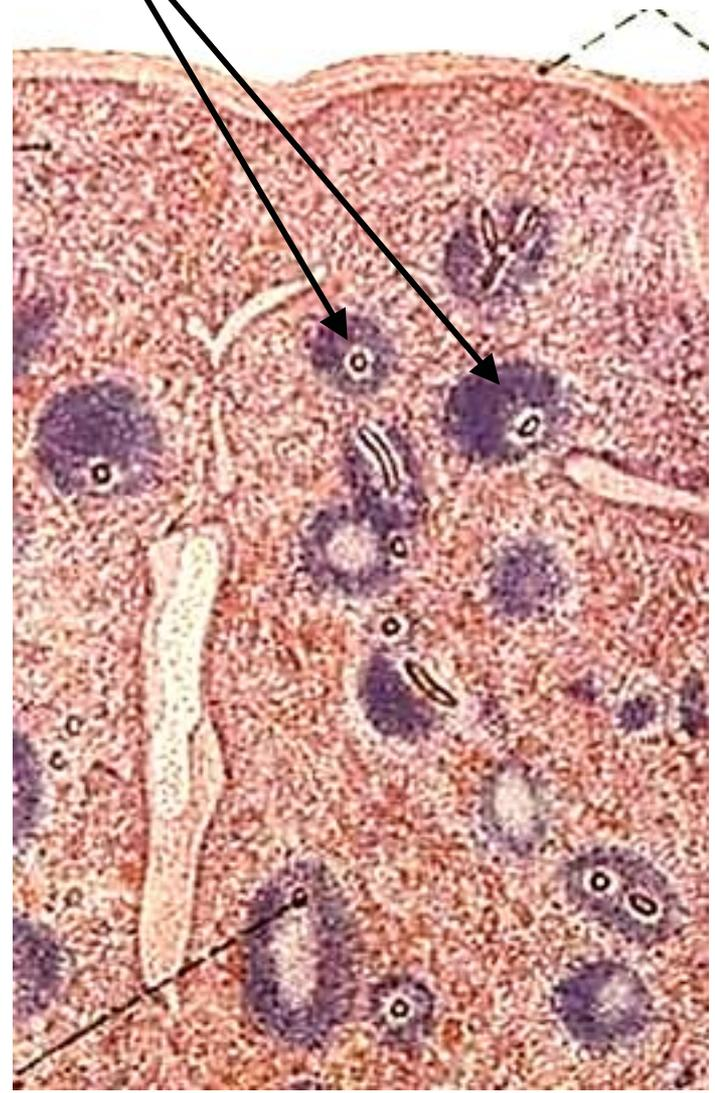

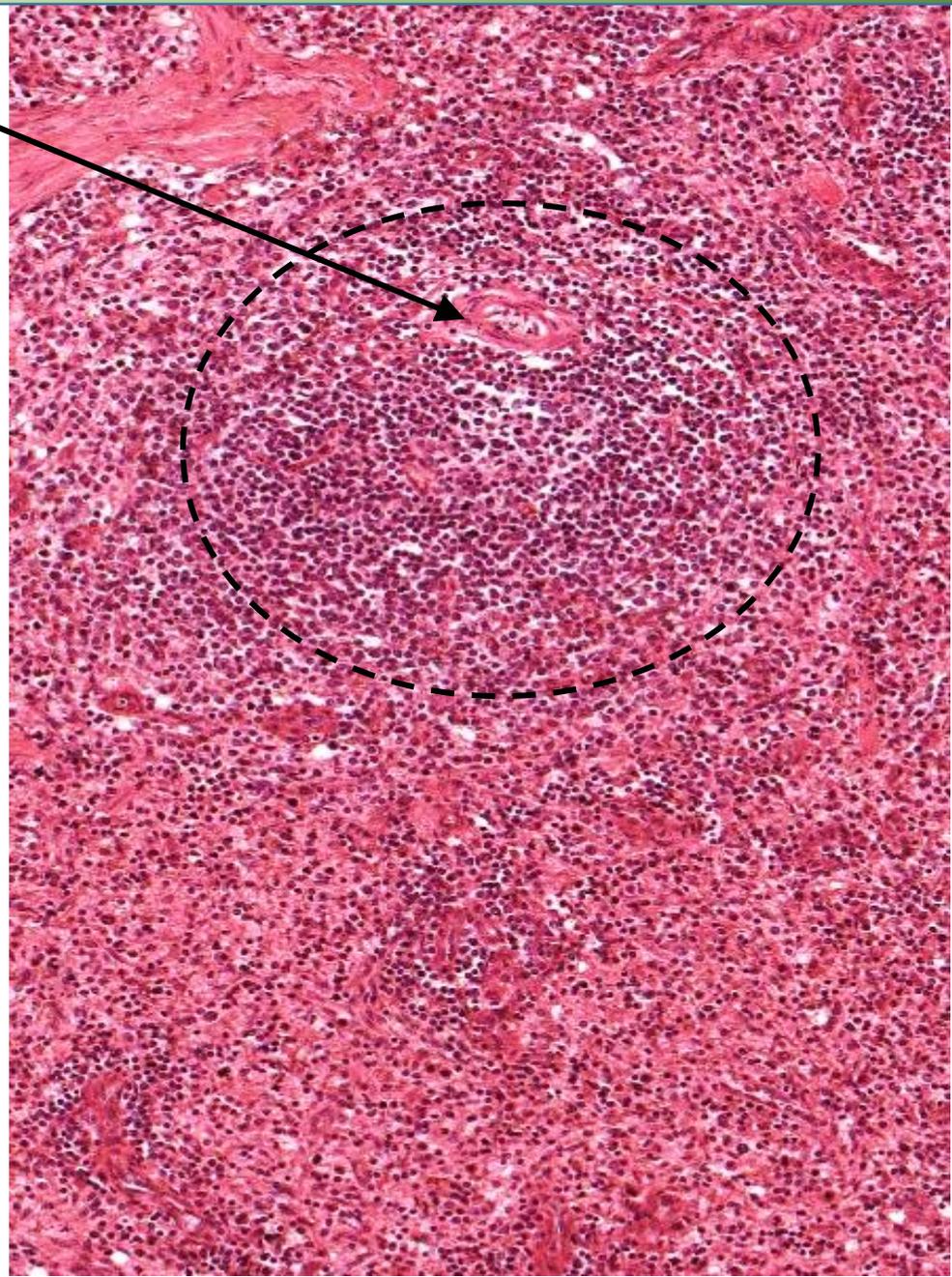

SPLEEN (LIEN)



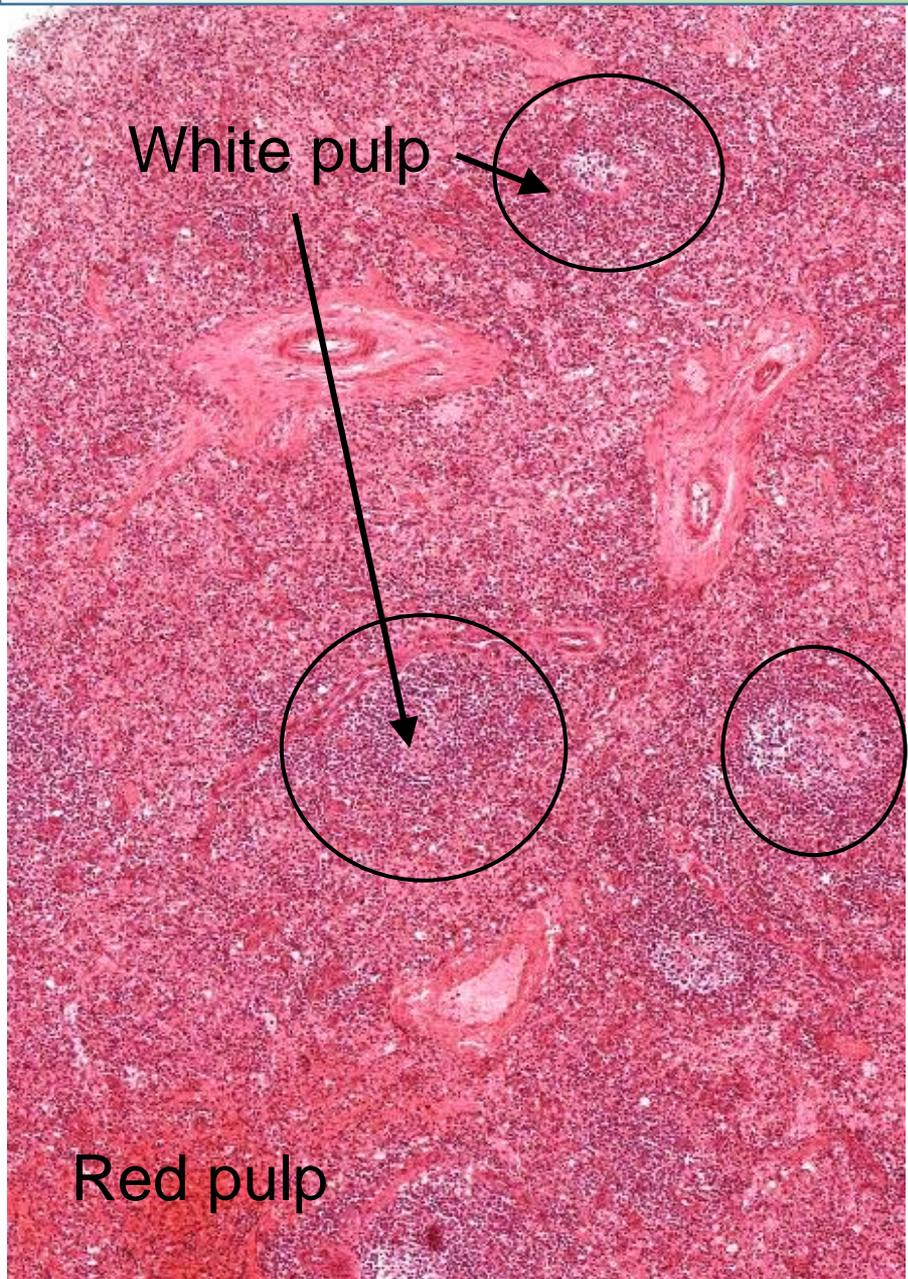

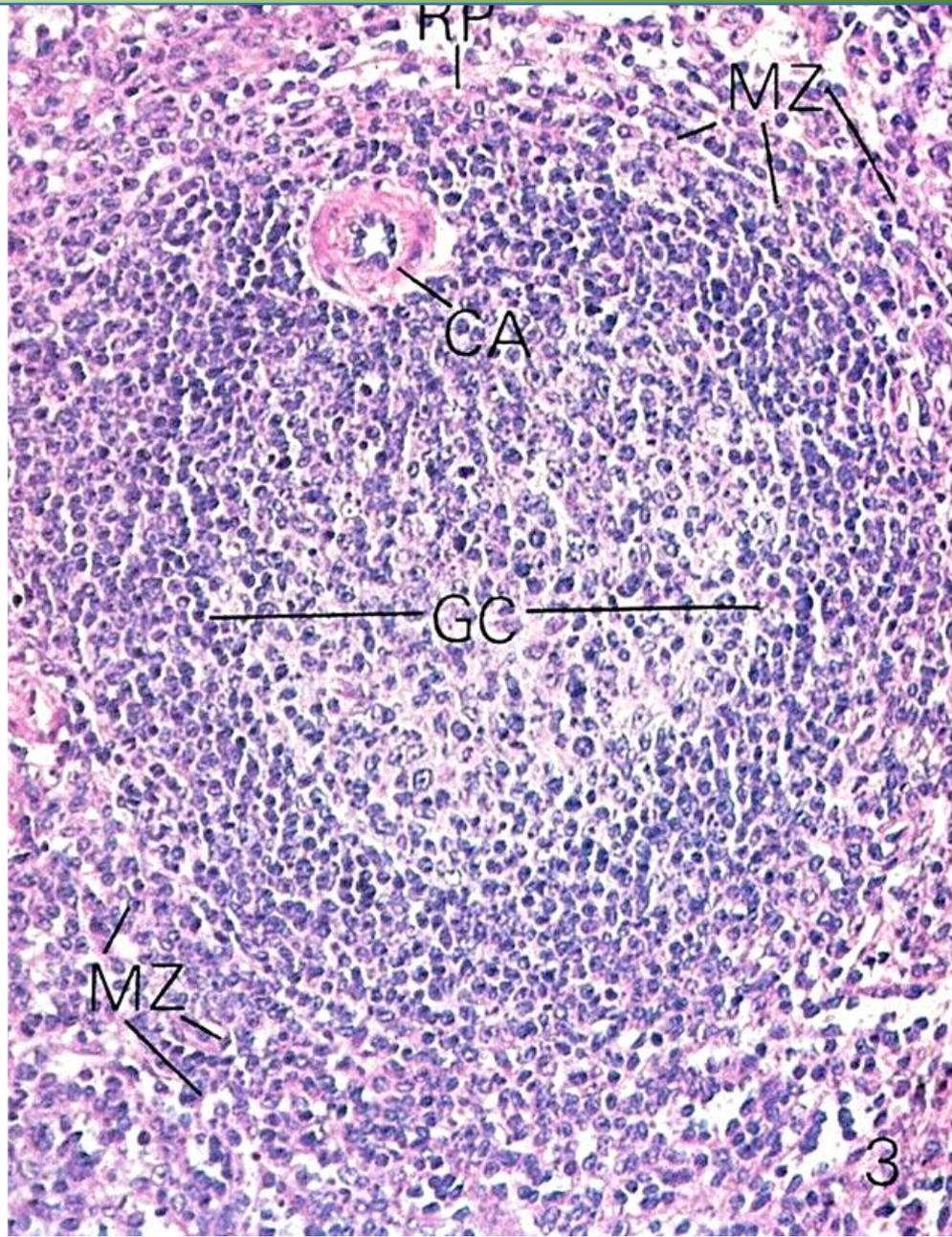

SPLEEN (LIEN)



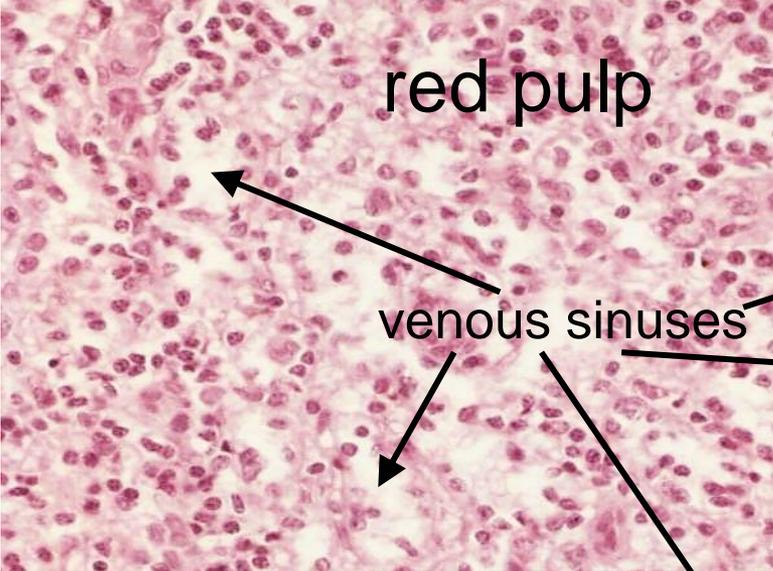

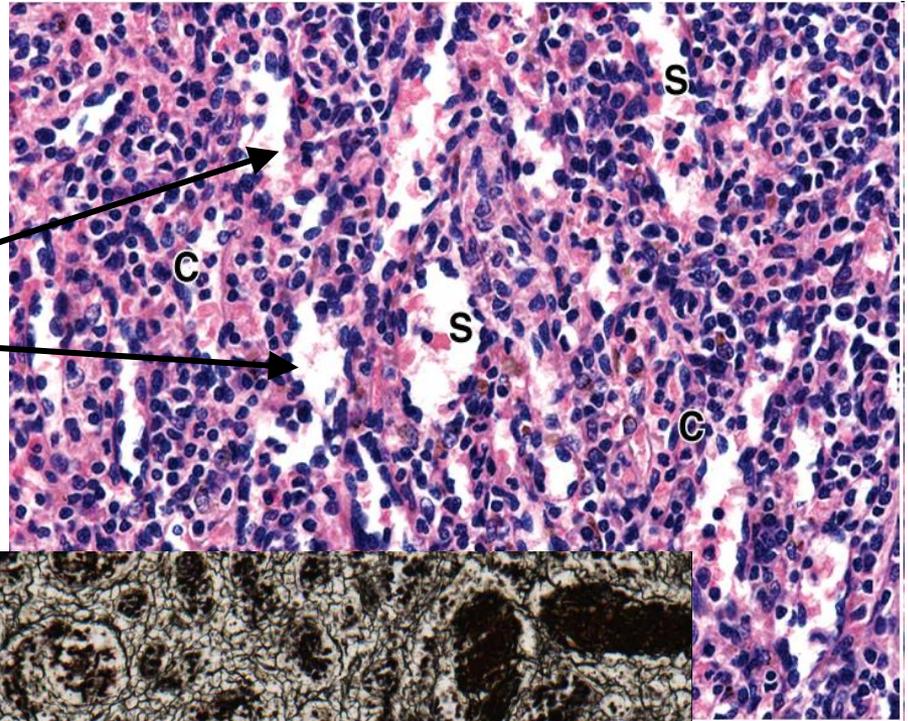

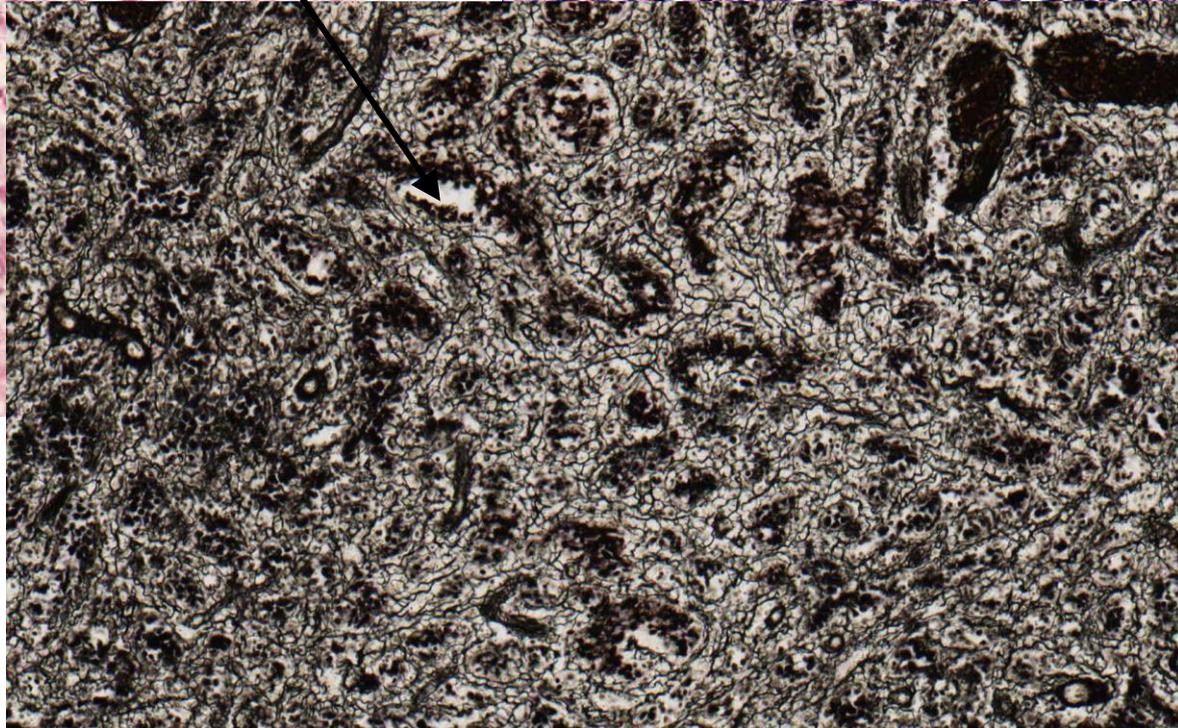

Mescher

SPLEEN (LIEN)

- Venous sinuses of red pulp
- Removal of abnormal erythrocytes



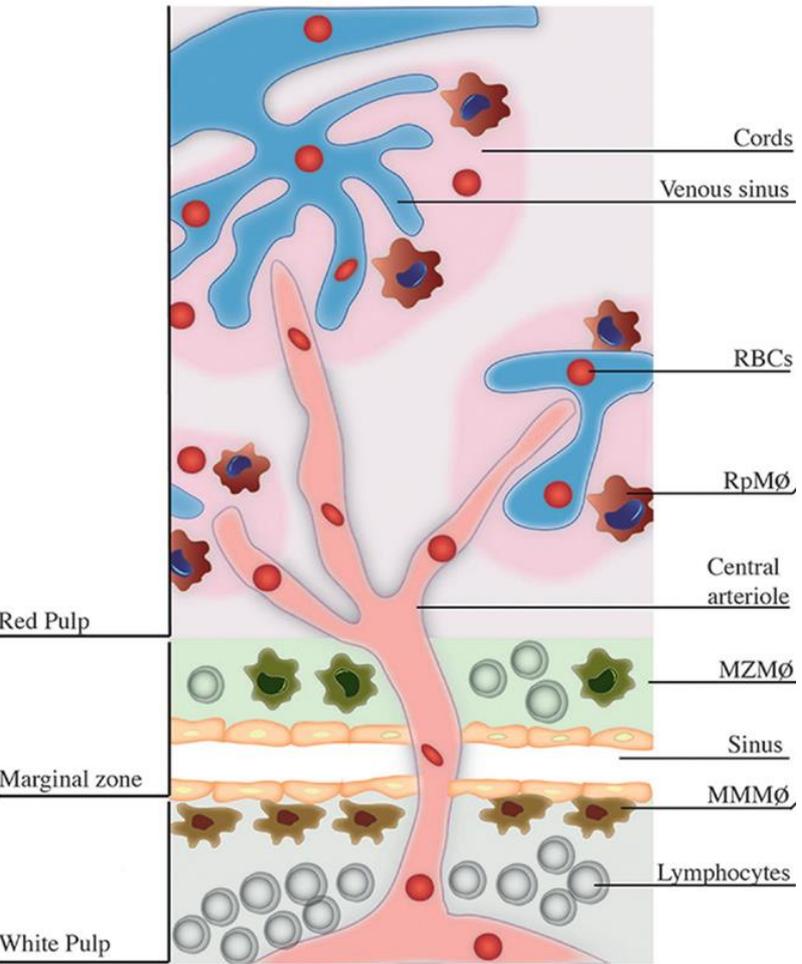

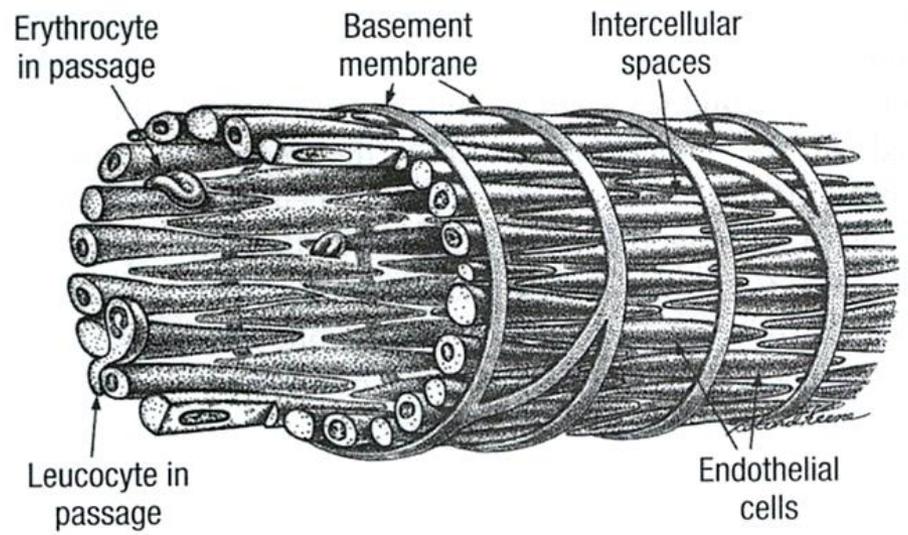

SPLEEN (LIEN)

- Venous sinuses of red pulp
- Removal of abnormal erythrocytes

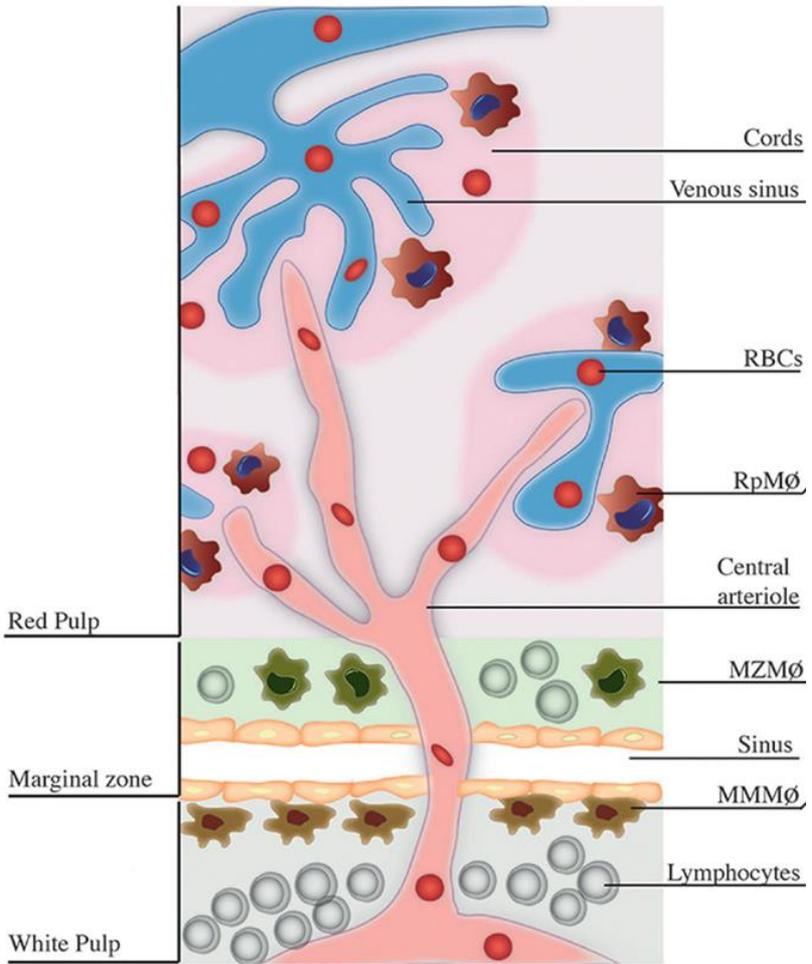

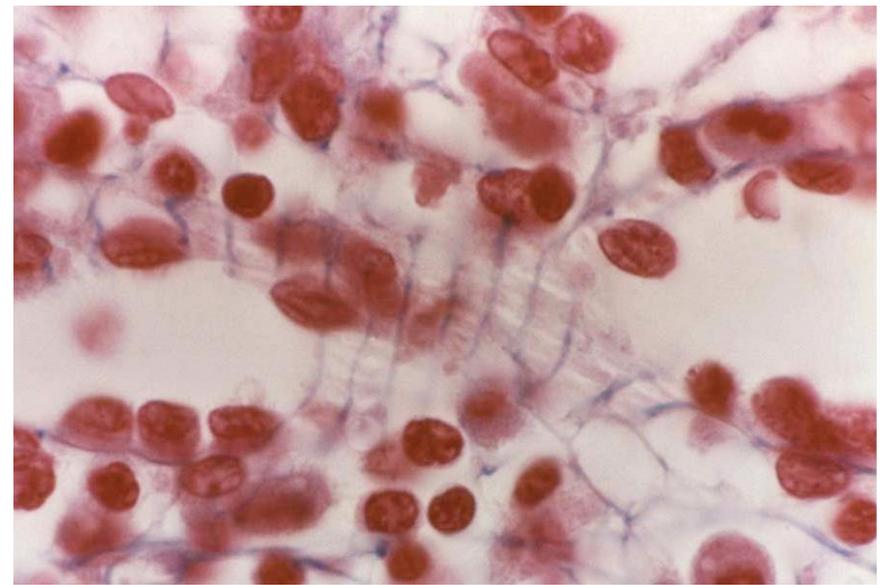

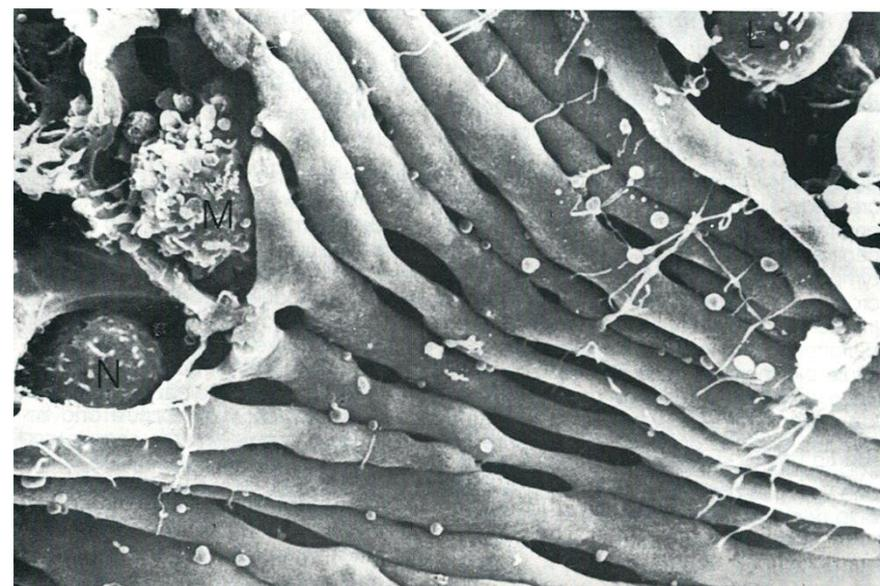

SPLEEN (LIEN)

Venous sinus

Reticular cell

Cells in circulation



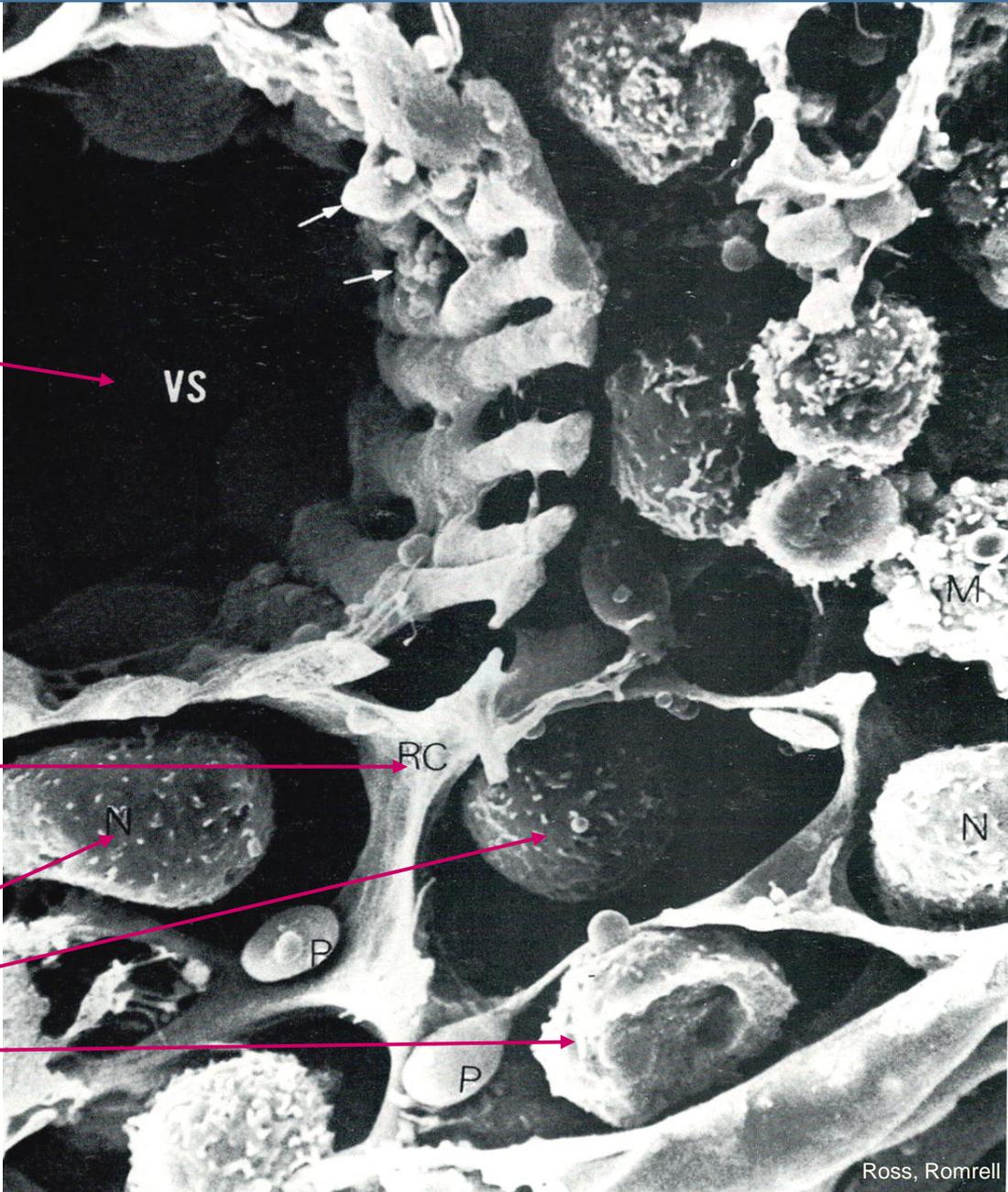

SPLEEN BLOOD CIRCULATION



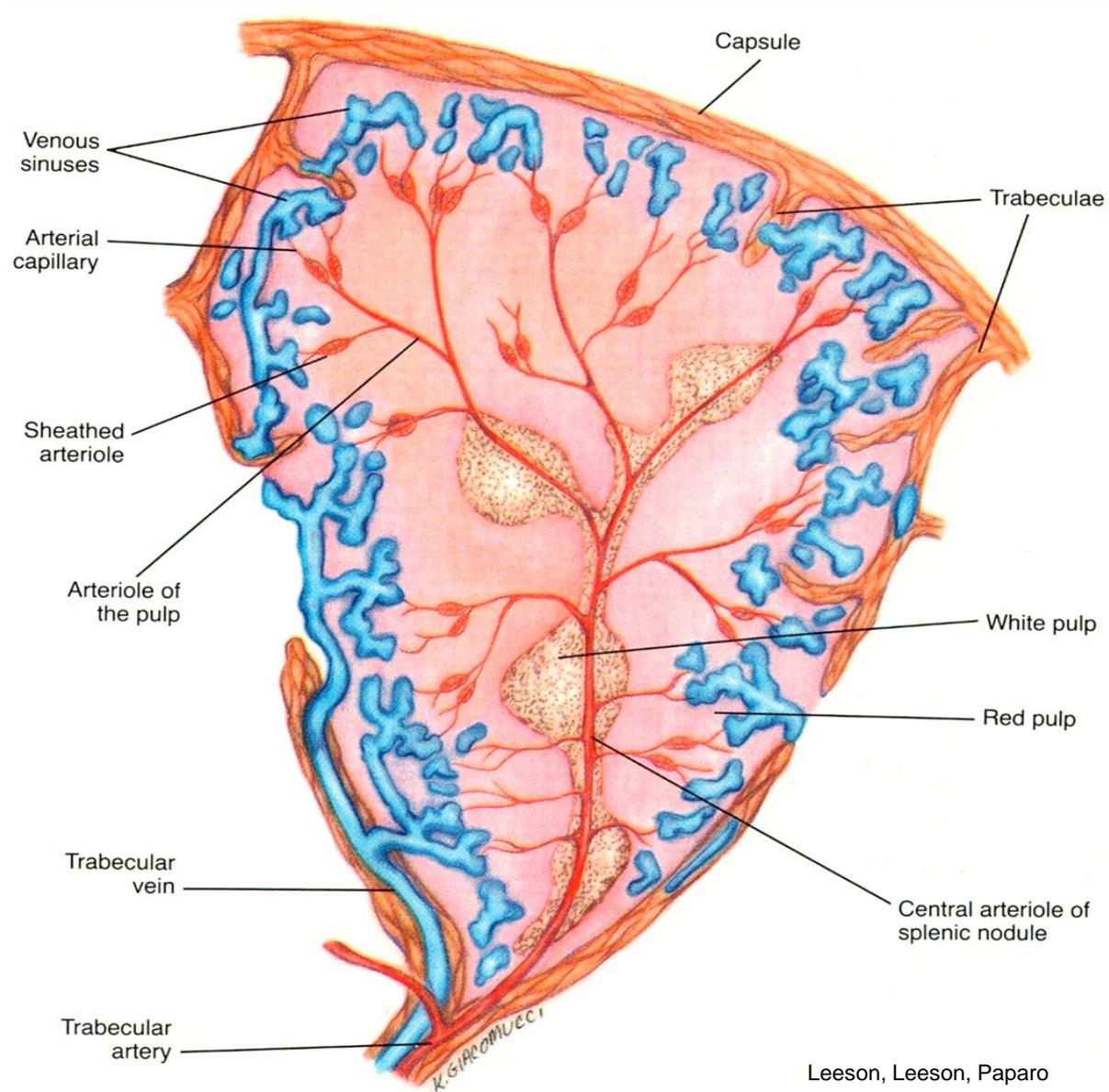

- a. lienalis
- aa. trabeculares
- aa. centrales
- arteriolae penicillatae
- (*arteriole of the pulp, sheathed arteriole*)
- venous sinuses
- veins of the pulp
- vv. trabeculares
- v. lienalis

SPLEEN – OPEN AND CLOSED CIRCULATION

Fawcett, Jensch



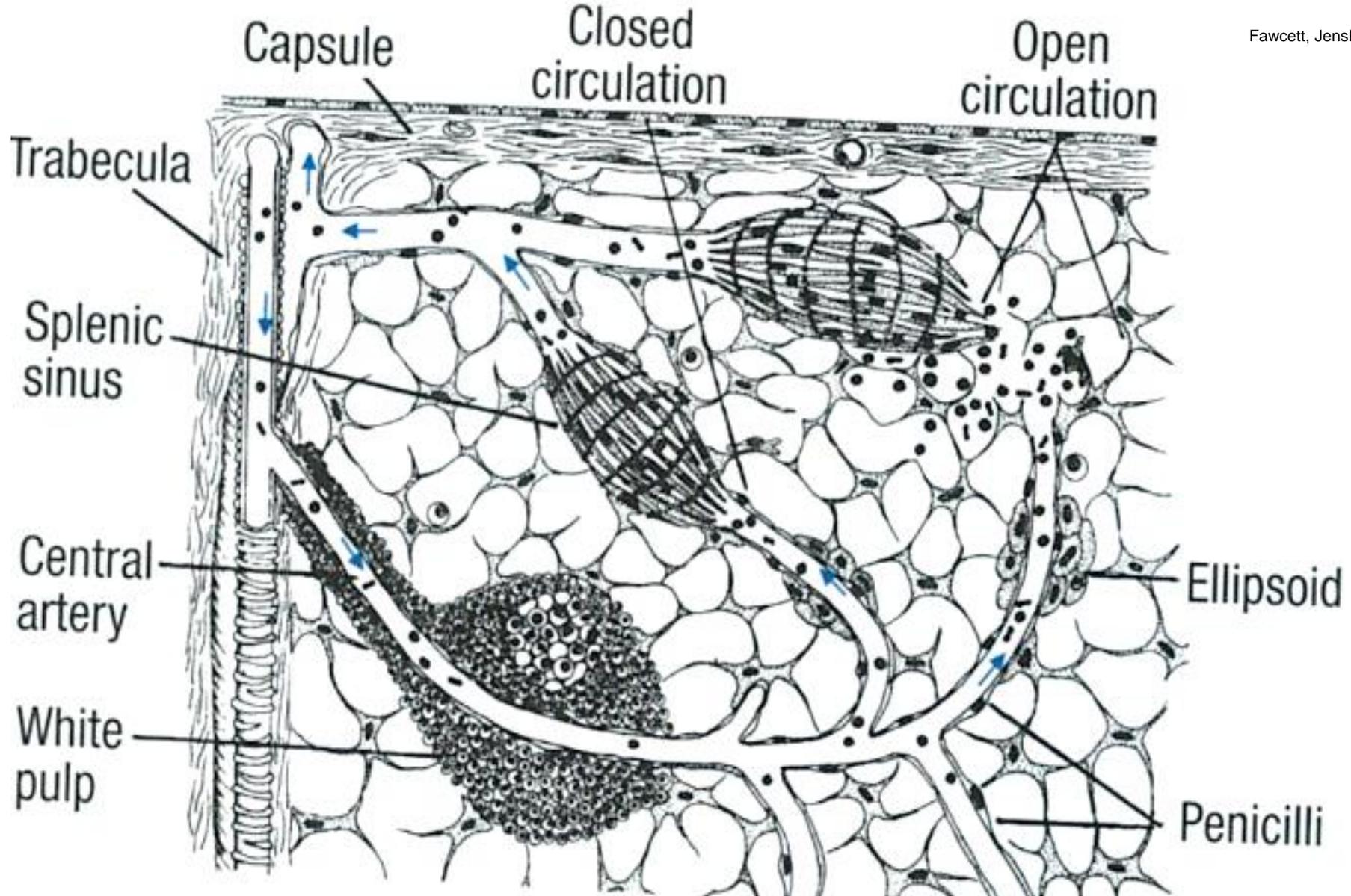

SPLEEN AND LYMPH NODE IN ANTIGEN RECOGNITION

Lymph node

Spleen

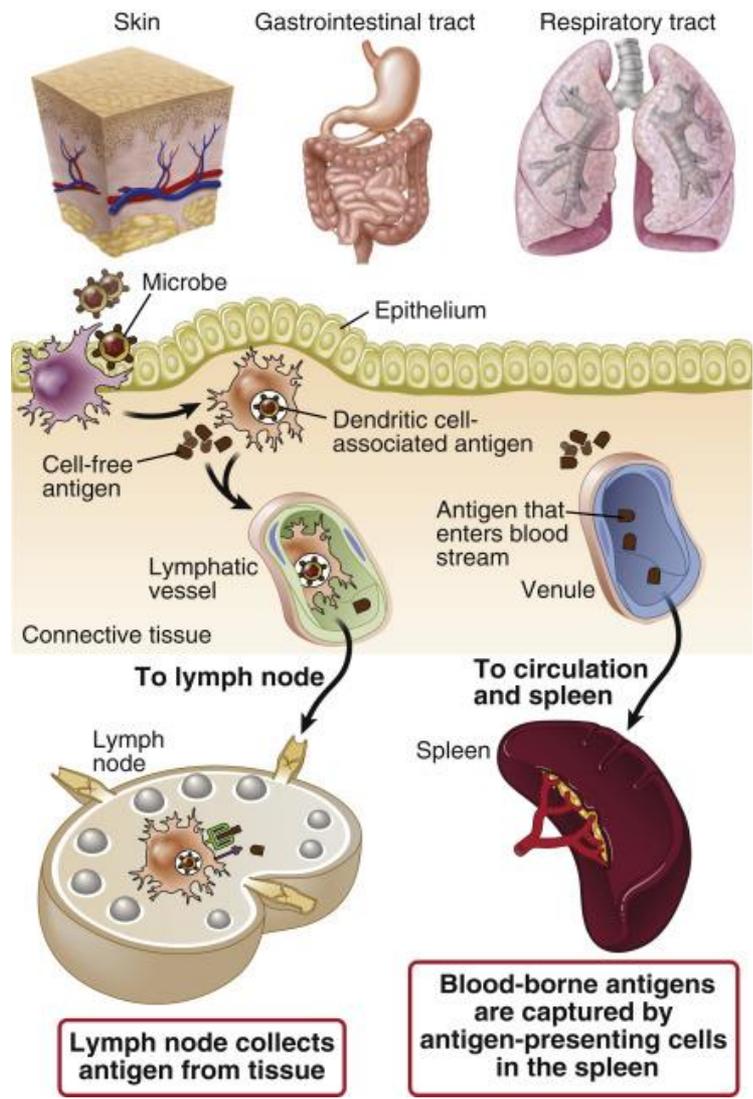

Lymph filter

Blood filter

THYMUS

- c.t. capsule
- parenchyma: cortex and medulla
- epithelial reticulum and T-cells
- Hassall bodies (corpuscles)



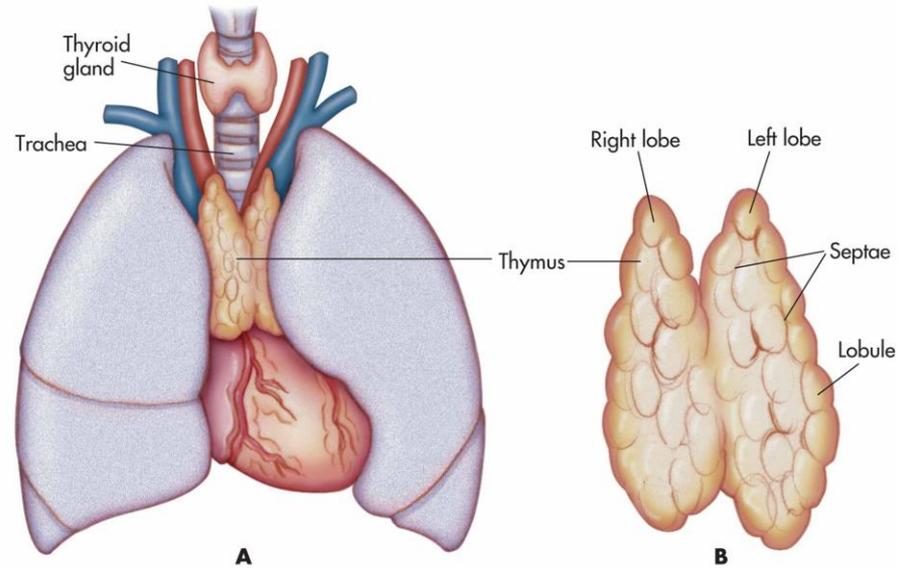

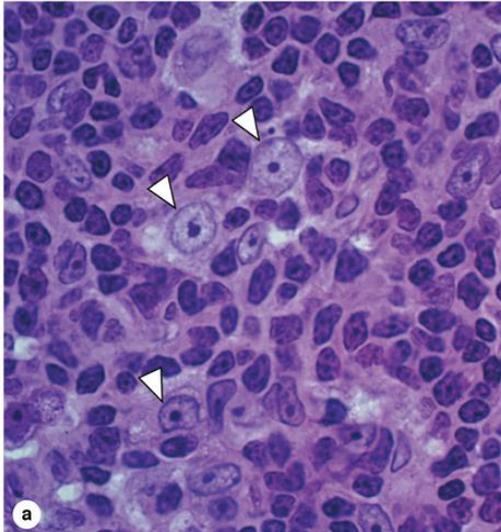

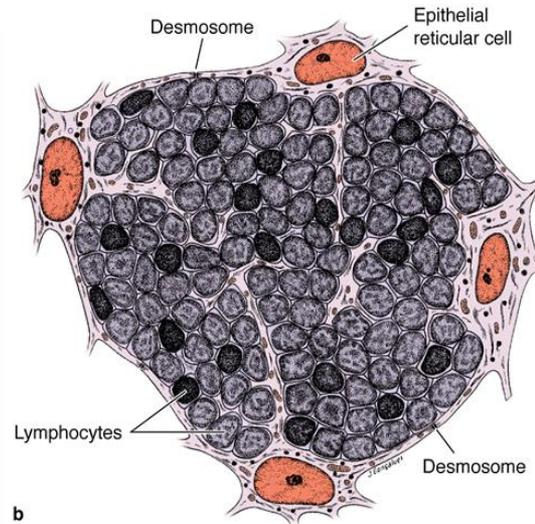

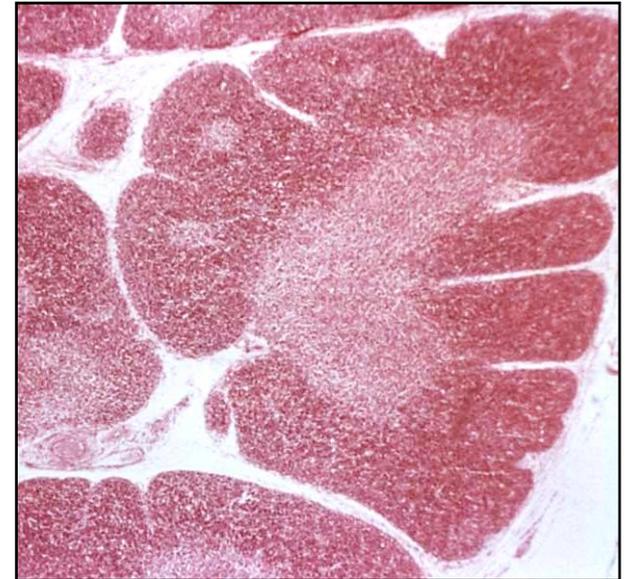

THYMUS (YOUNG)



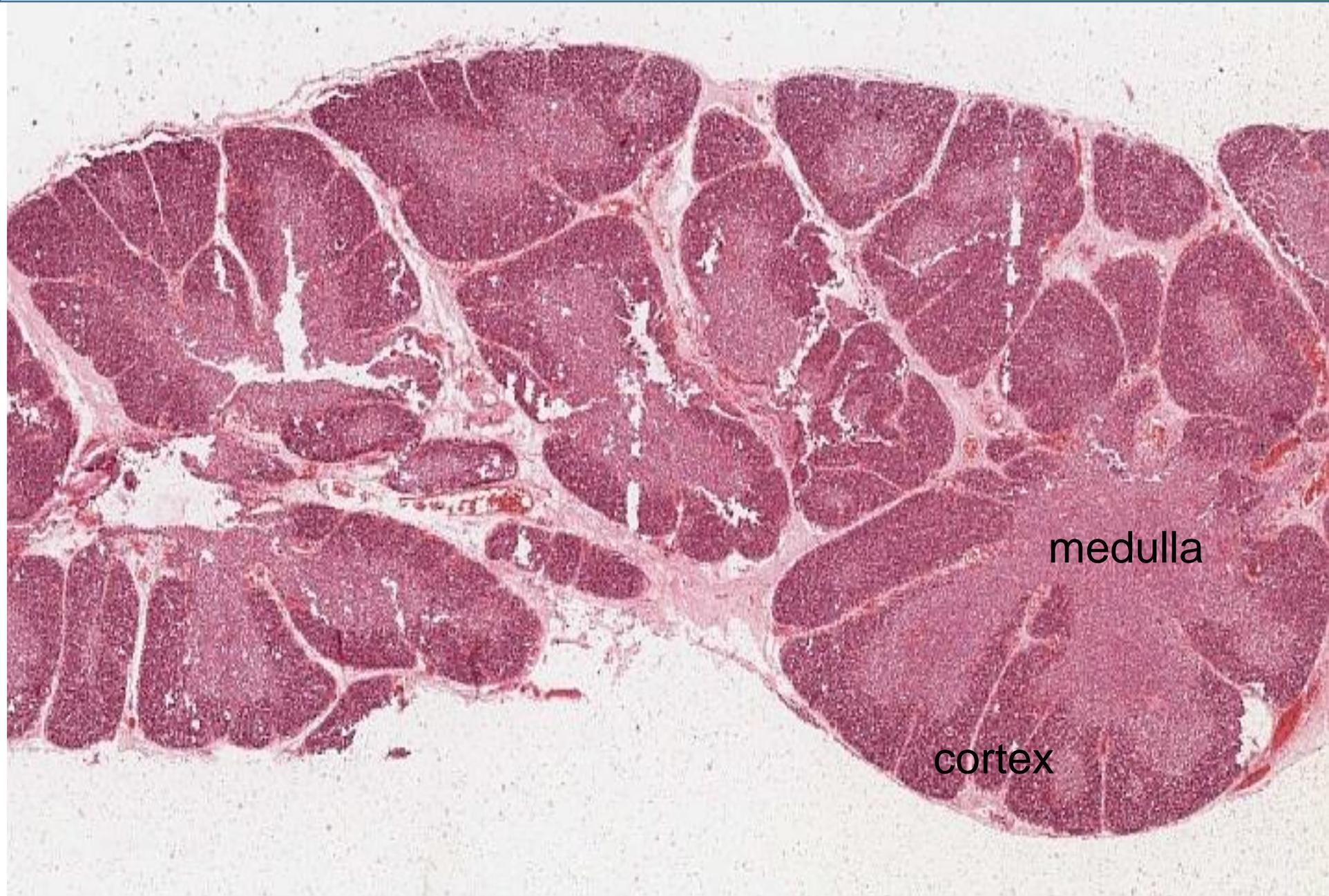

THYMUS (CORTEX)

Cortex:

- T-cell proliferation, acquisition of **immunocompetence**
- **positive selection** (functional TCR → survival)
- **hemato-thymic barrier** (endothelium + basal lamina + cell of cytoteticulum)
- prevents premature contact with antigens

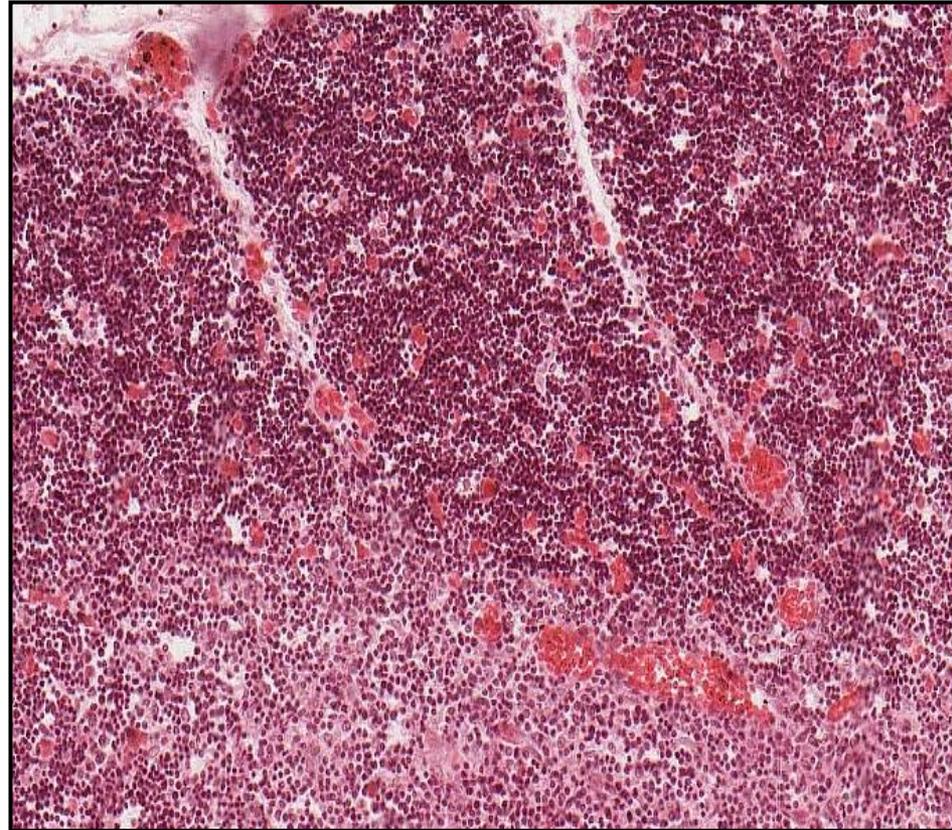

THYMUS (MEDULLA)

- negative selection – prevention of autoimmune reaction
- overall survival 2-3%
- cytotreticulum
- hemato-thymic barrier absent

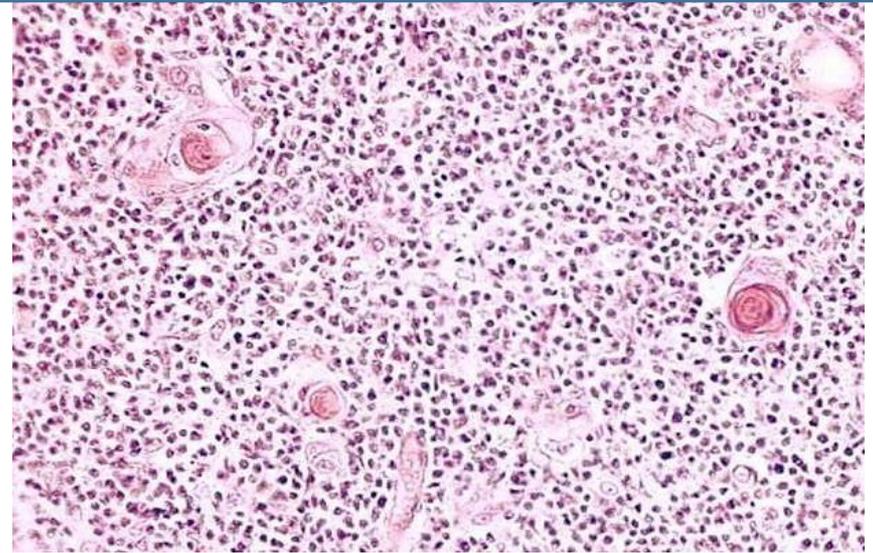

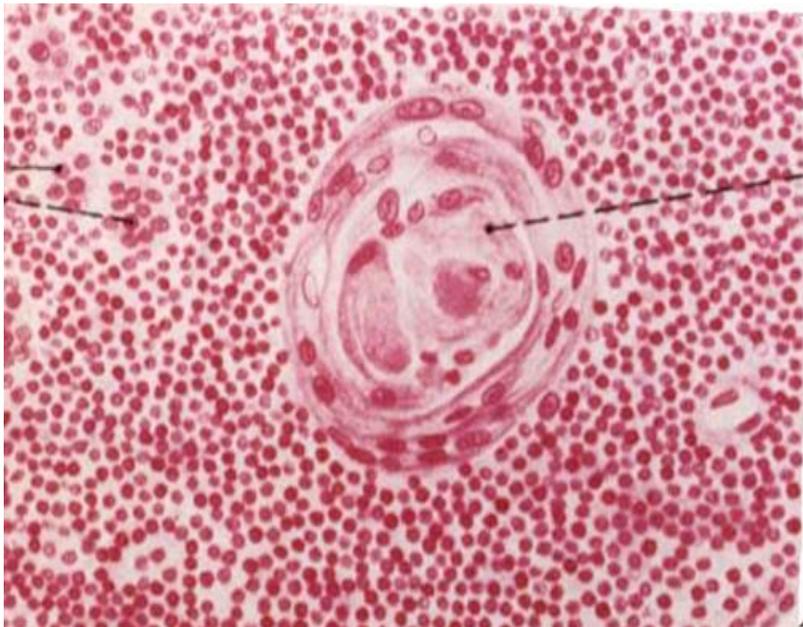

Hassal bodies in medulla

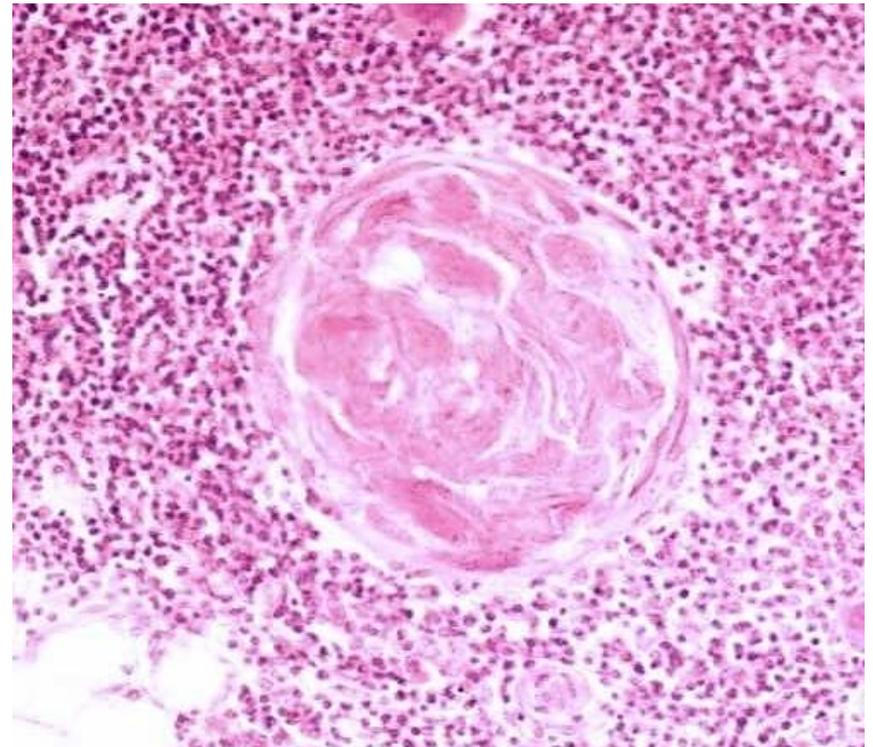

T-CELL SELECTION

- positive: CD4+ CD8+
- tissue-restricted antigens (TRAs)



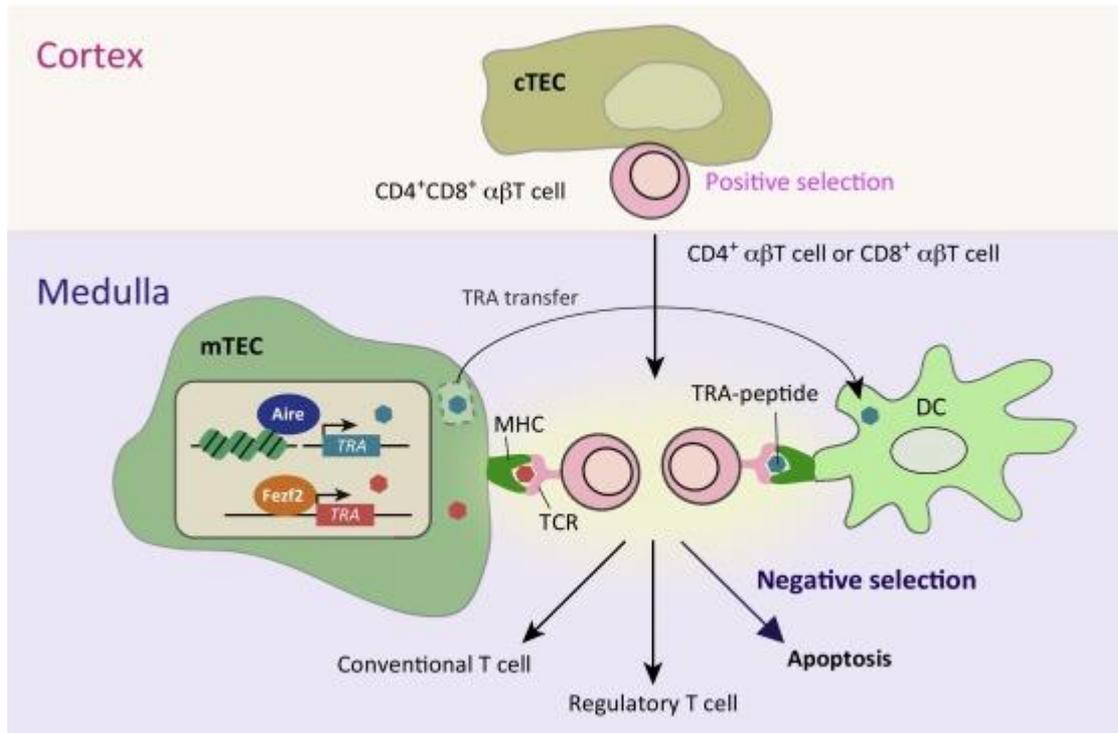

THYMUS (INVOLUTION)



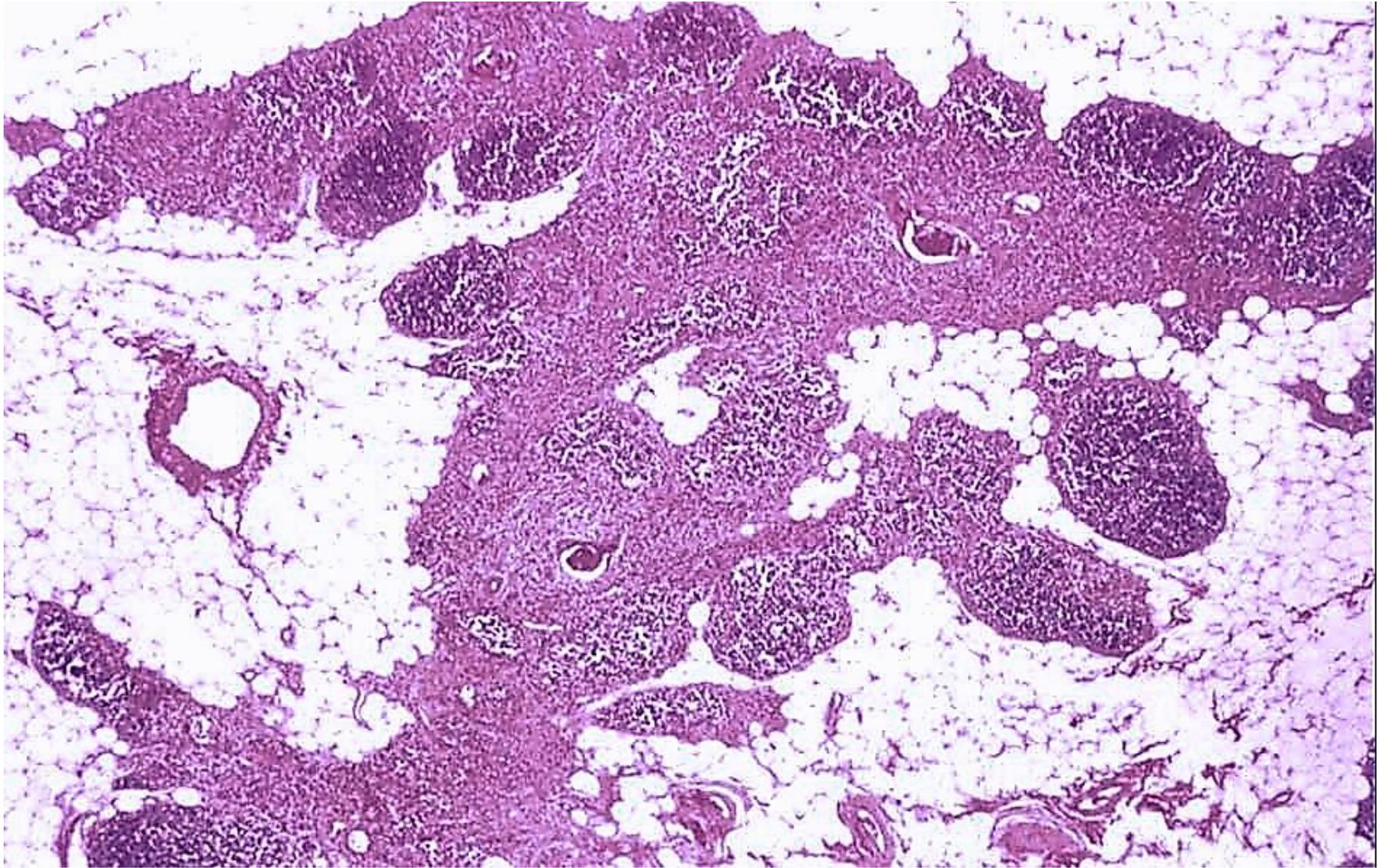

TONSILS

- incomplete encapsulation by connective tissue
- aggregations of lymphatic tissue (follicles) covered by epithelium of crypt
- crypts – deep and branched invaginations lined by epithelium
- reticulated epithelium

- **t. palatina** – stratified squamous e.
- **t. lingualis** – stratified squamous e.
- **t. pharyngea** – pseudostratified columnar e.
- **t. tubaria** – pseudostratified columnar e.



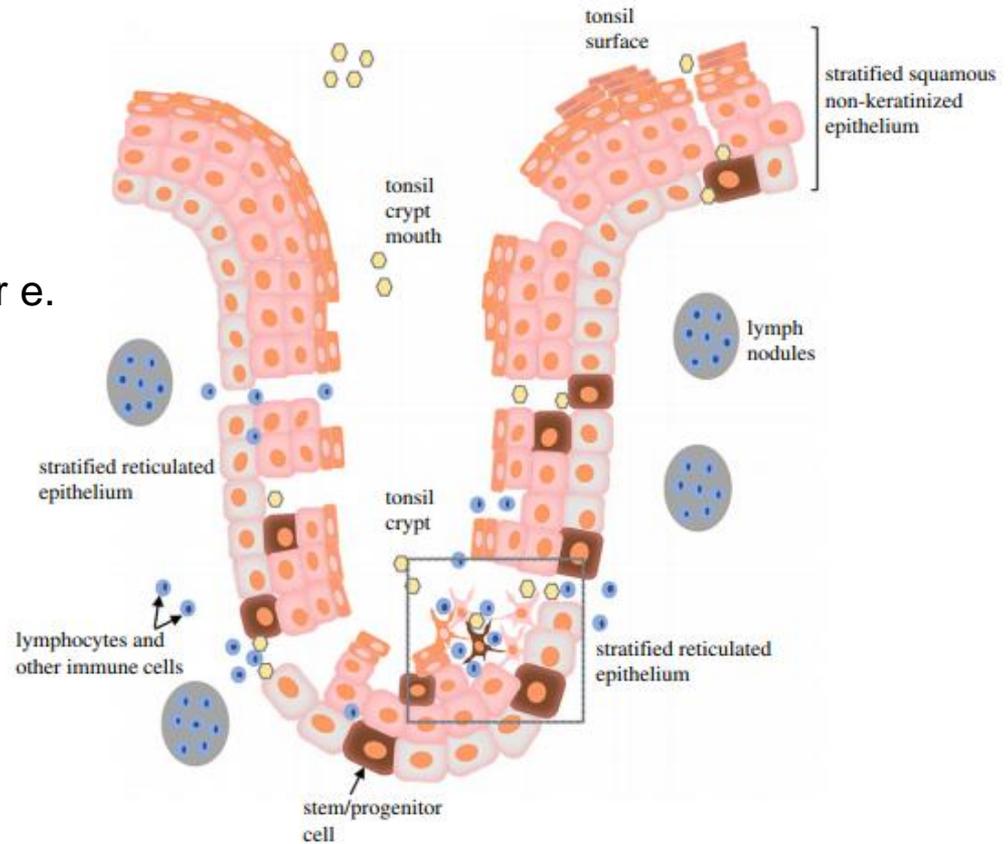

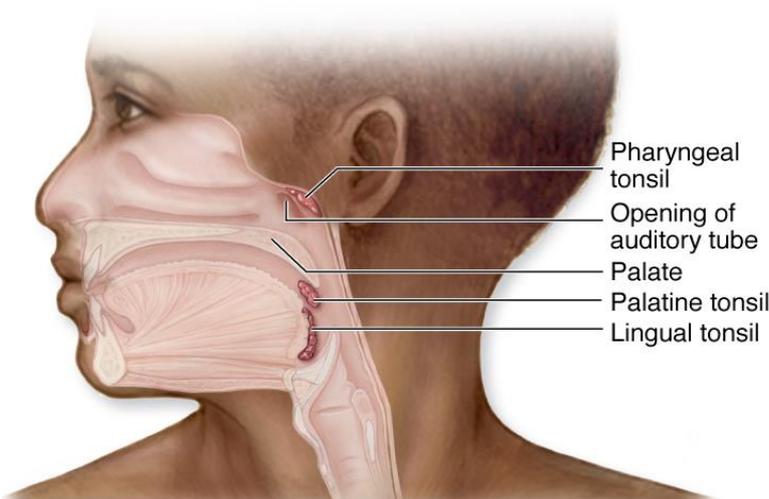

TONSILLA PALATINA



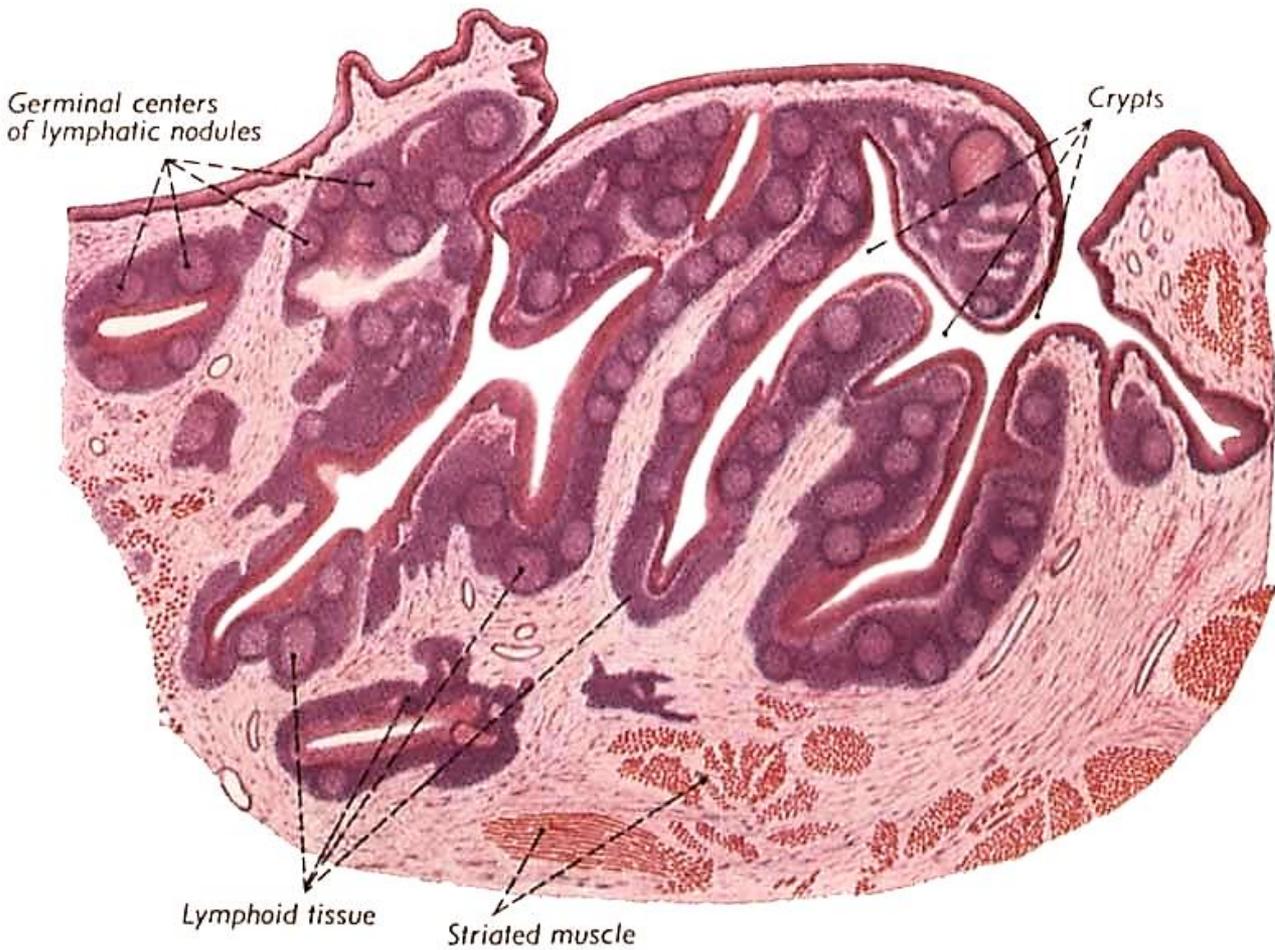

TONSILLA PALATINA



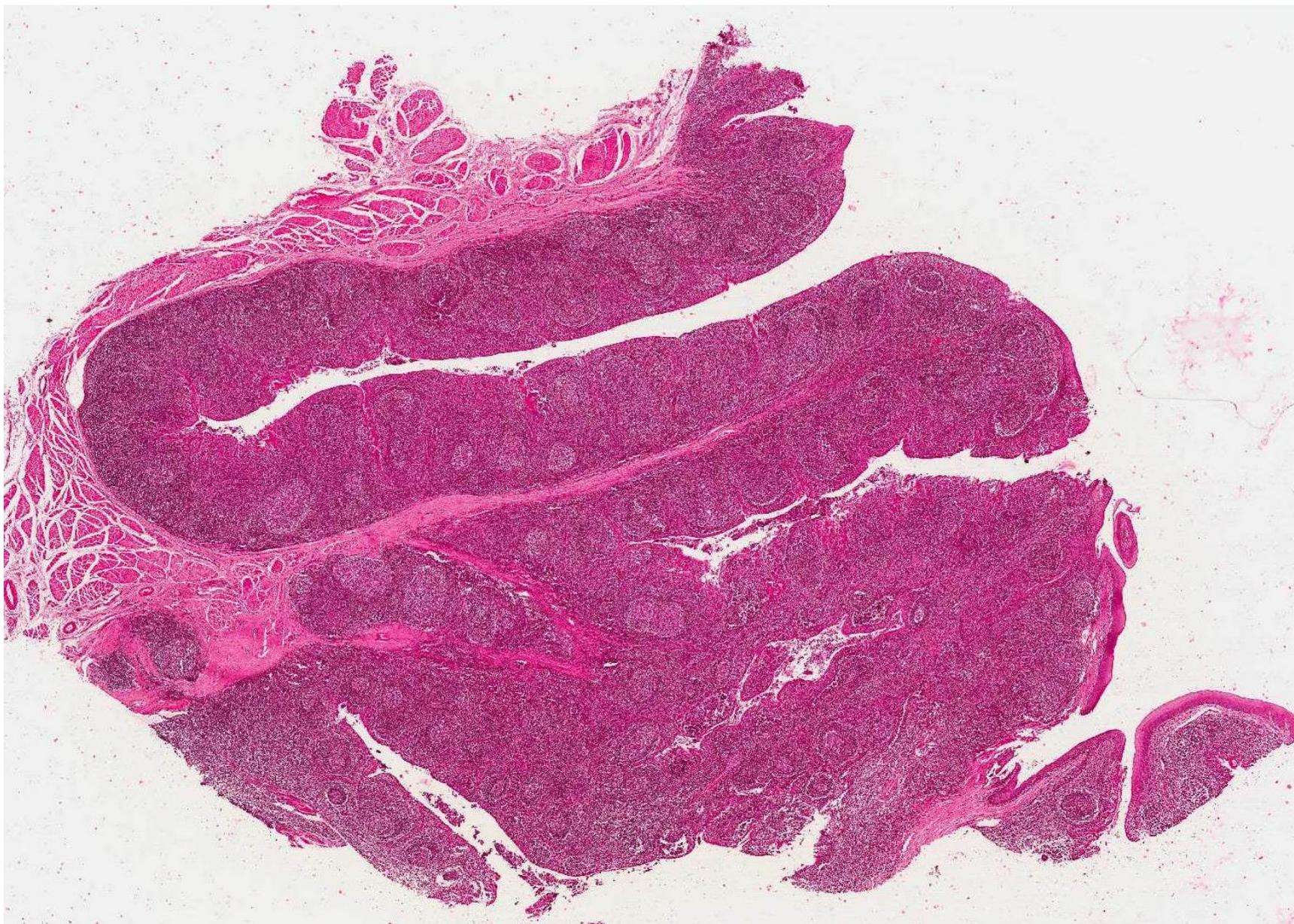

TONSILLA PALATINA



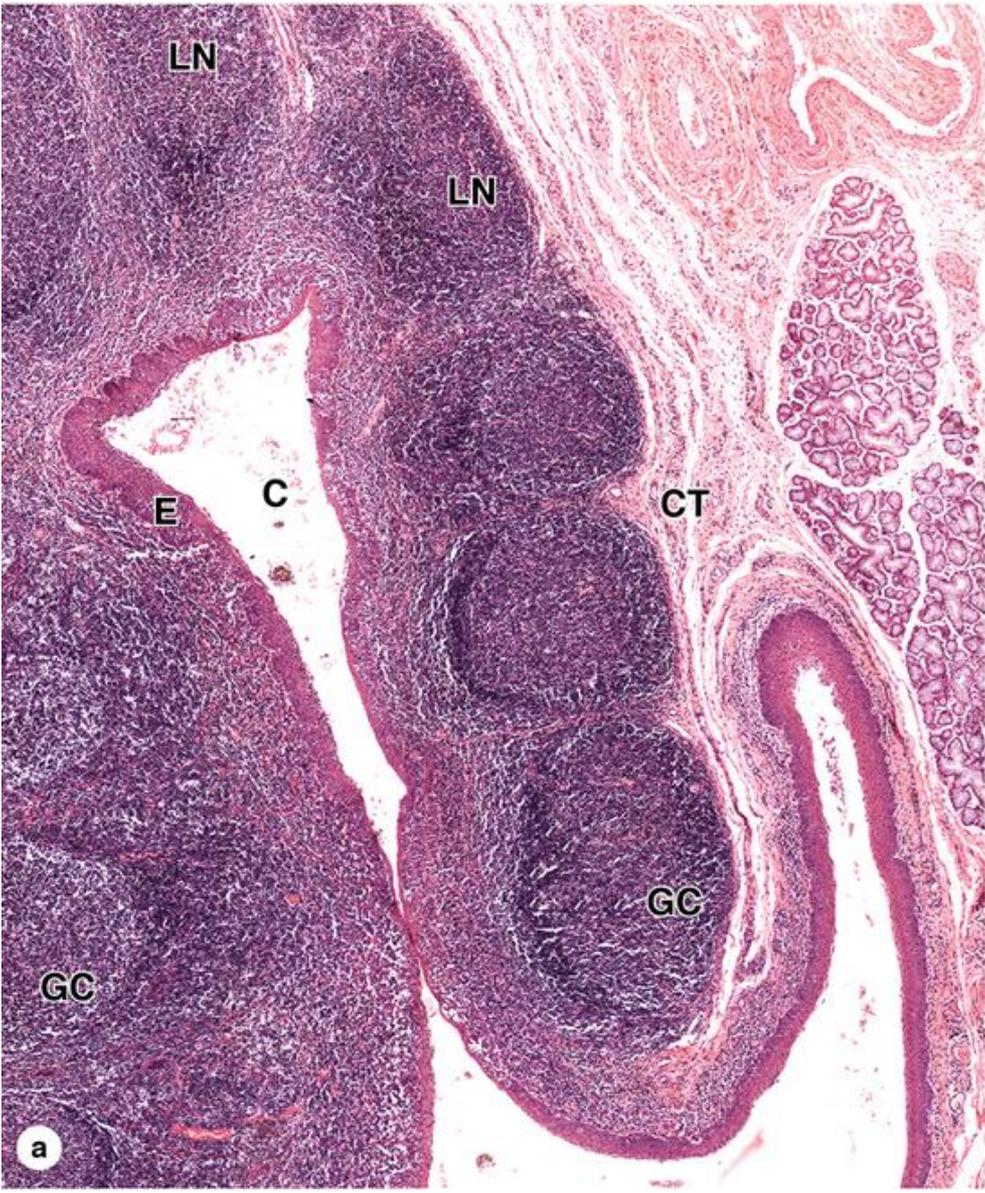

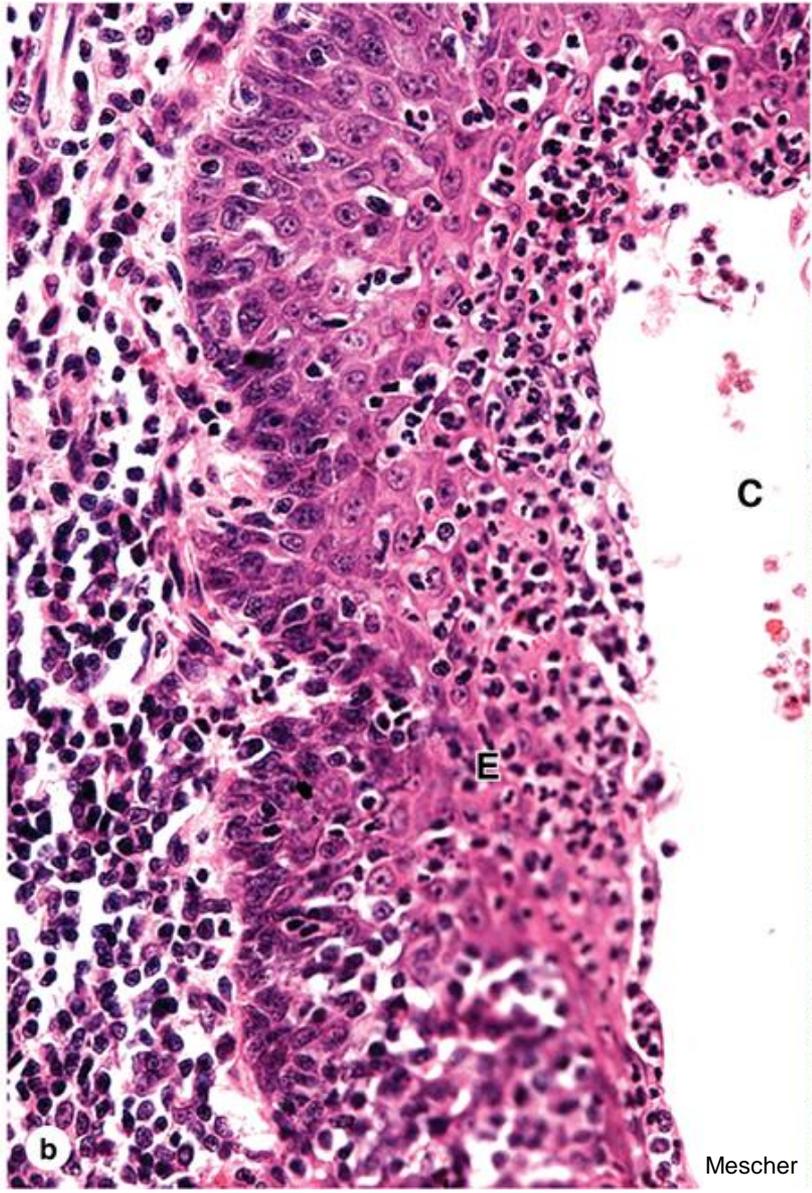

TONSILLA PALATINA

lymphatic follicle

reticulated epithelium



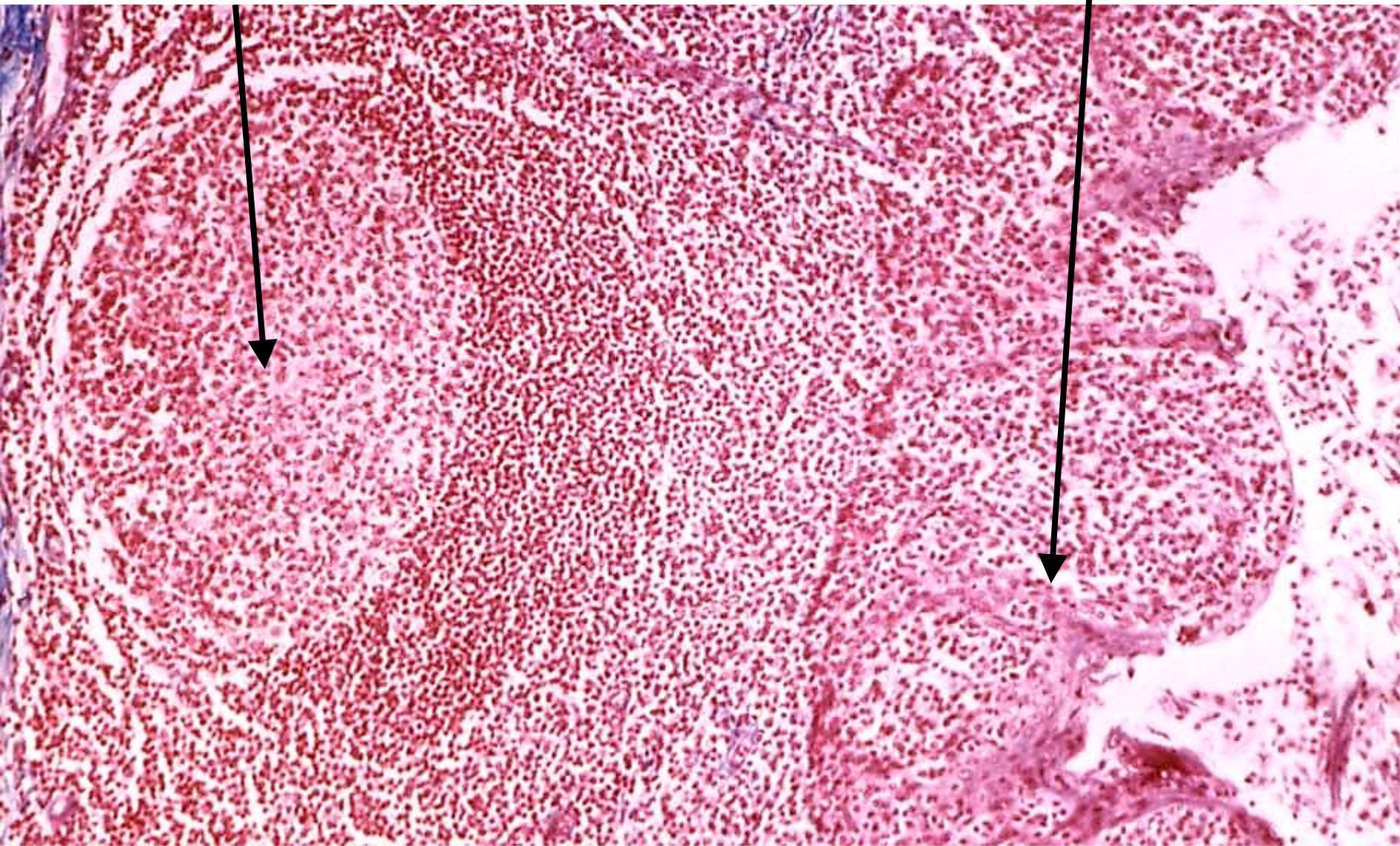

TONSILLA LINGUALIS



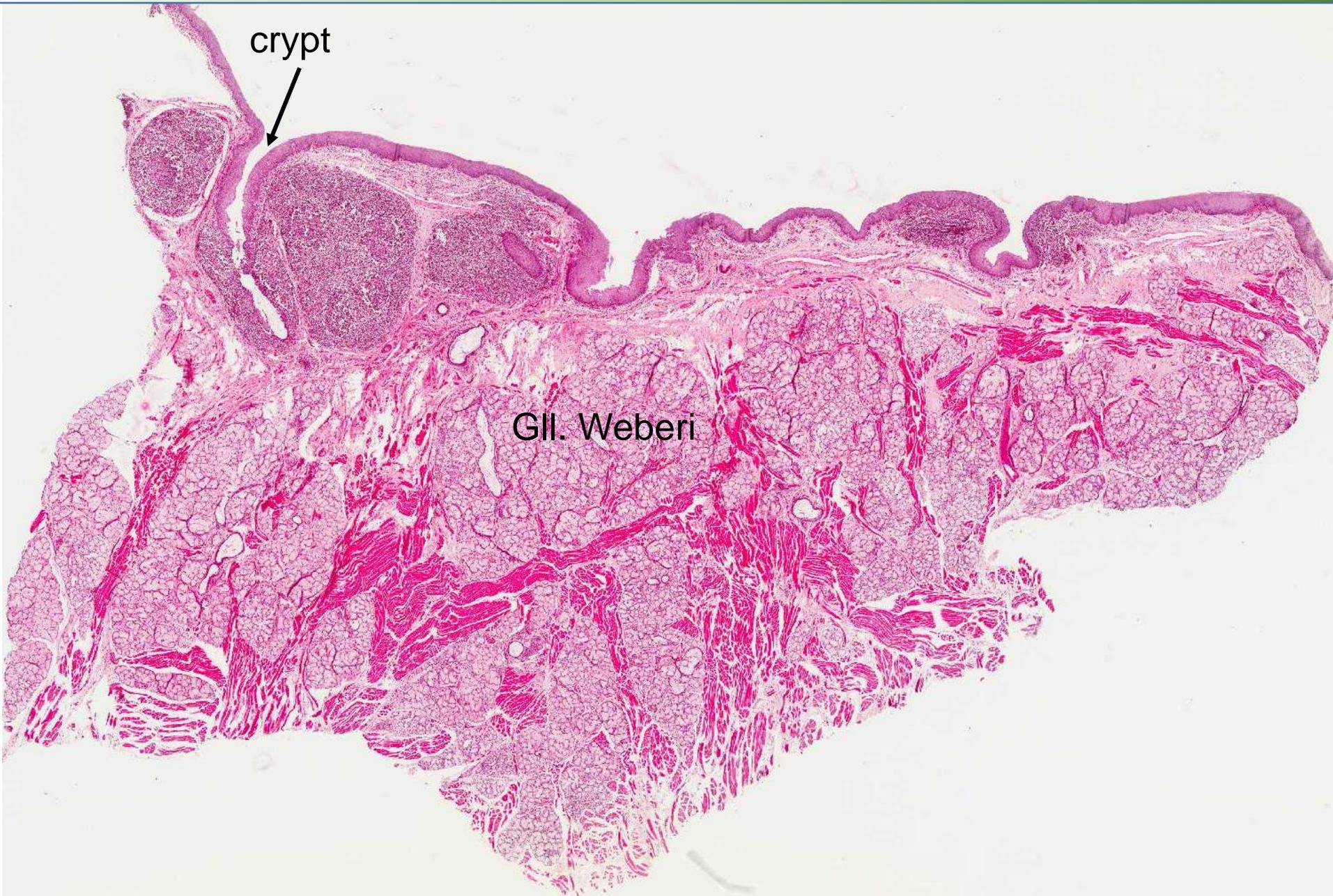

crypt

Gll. Weberi

TONSILLA LINGUALIS



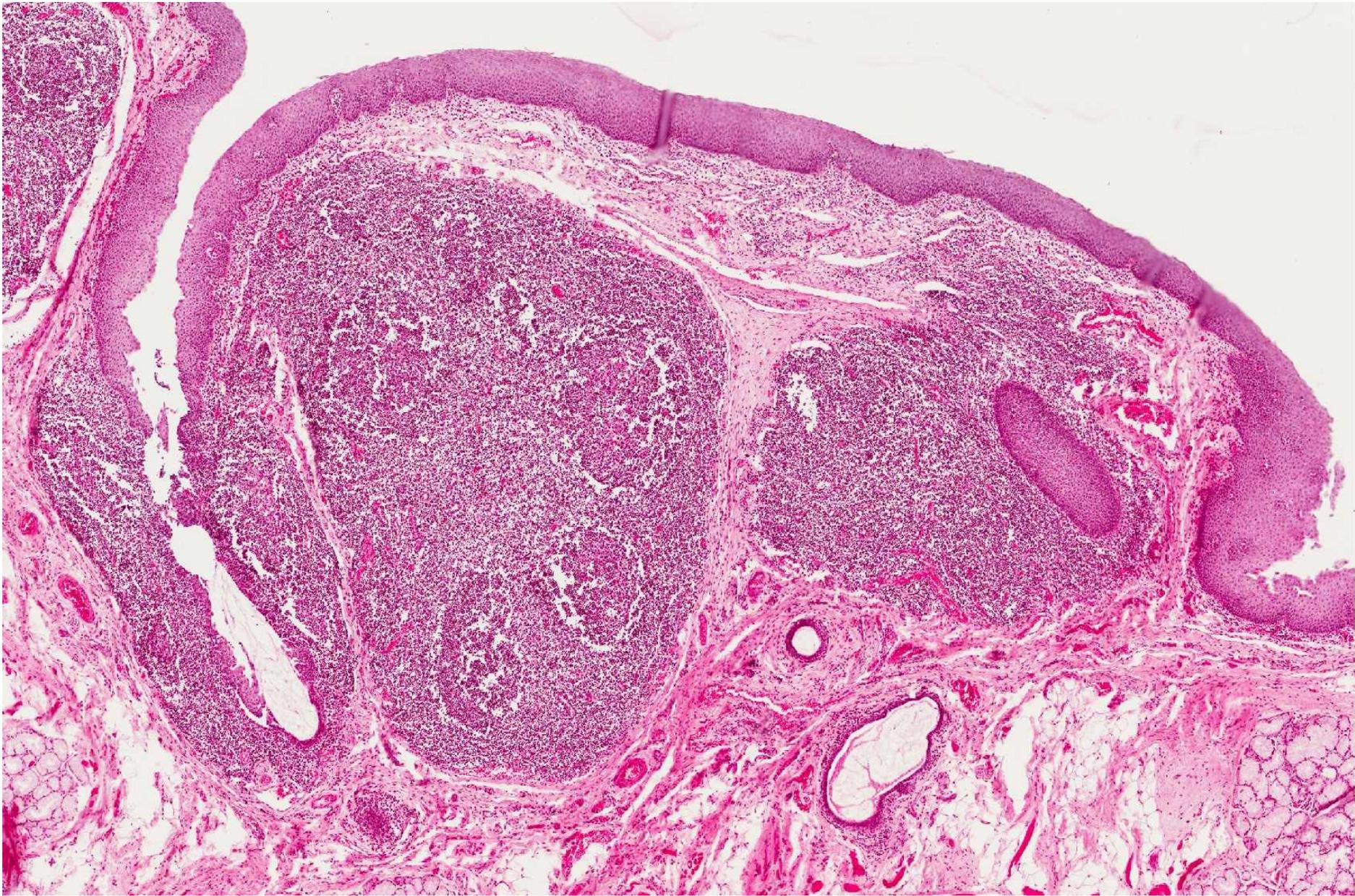

TONSILLA LINGUALIS



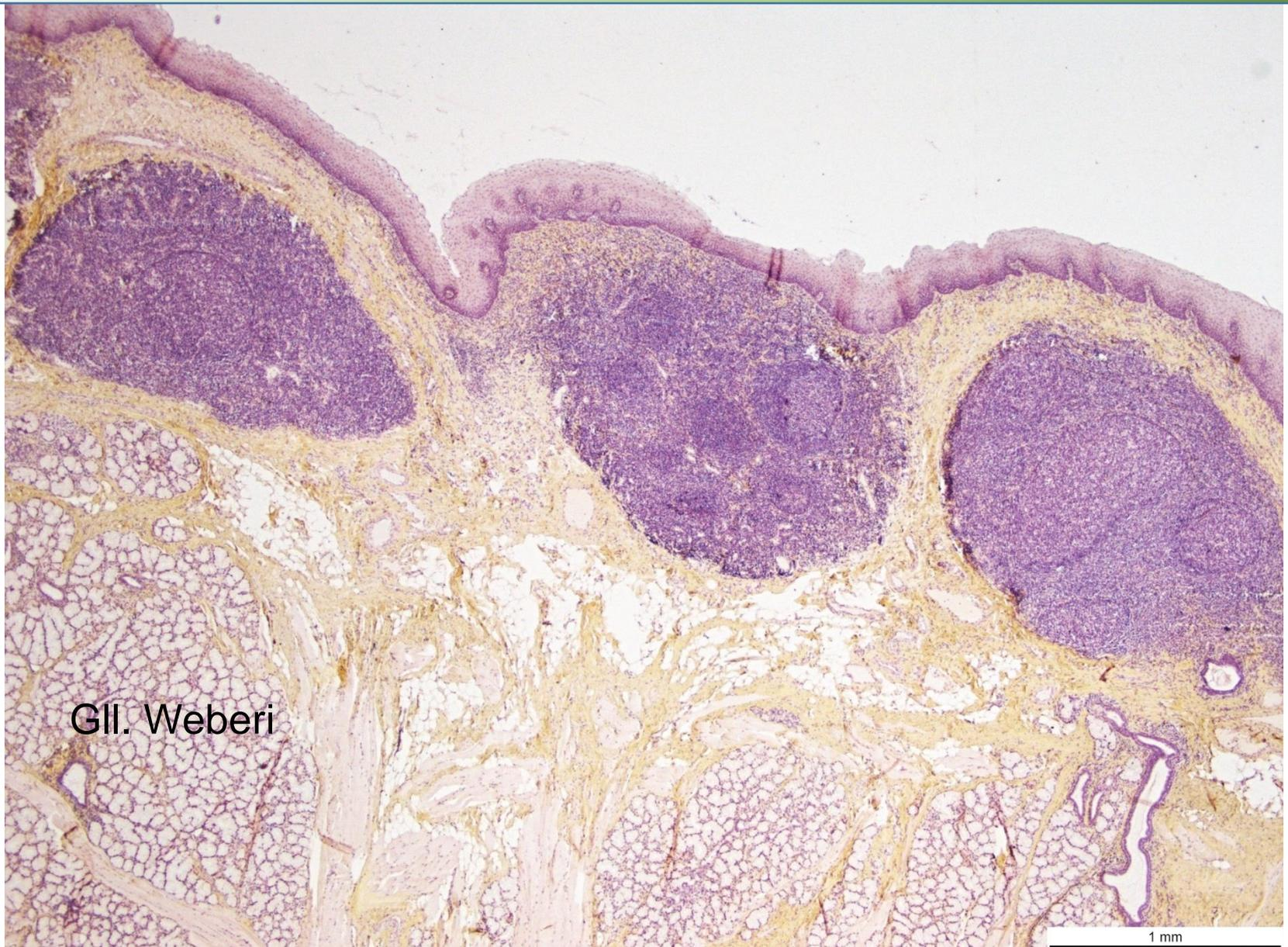

Gll. Weberi

1 mm

TONSILLA PHARYNGEA



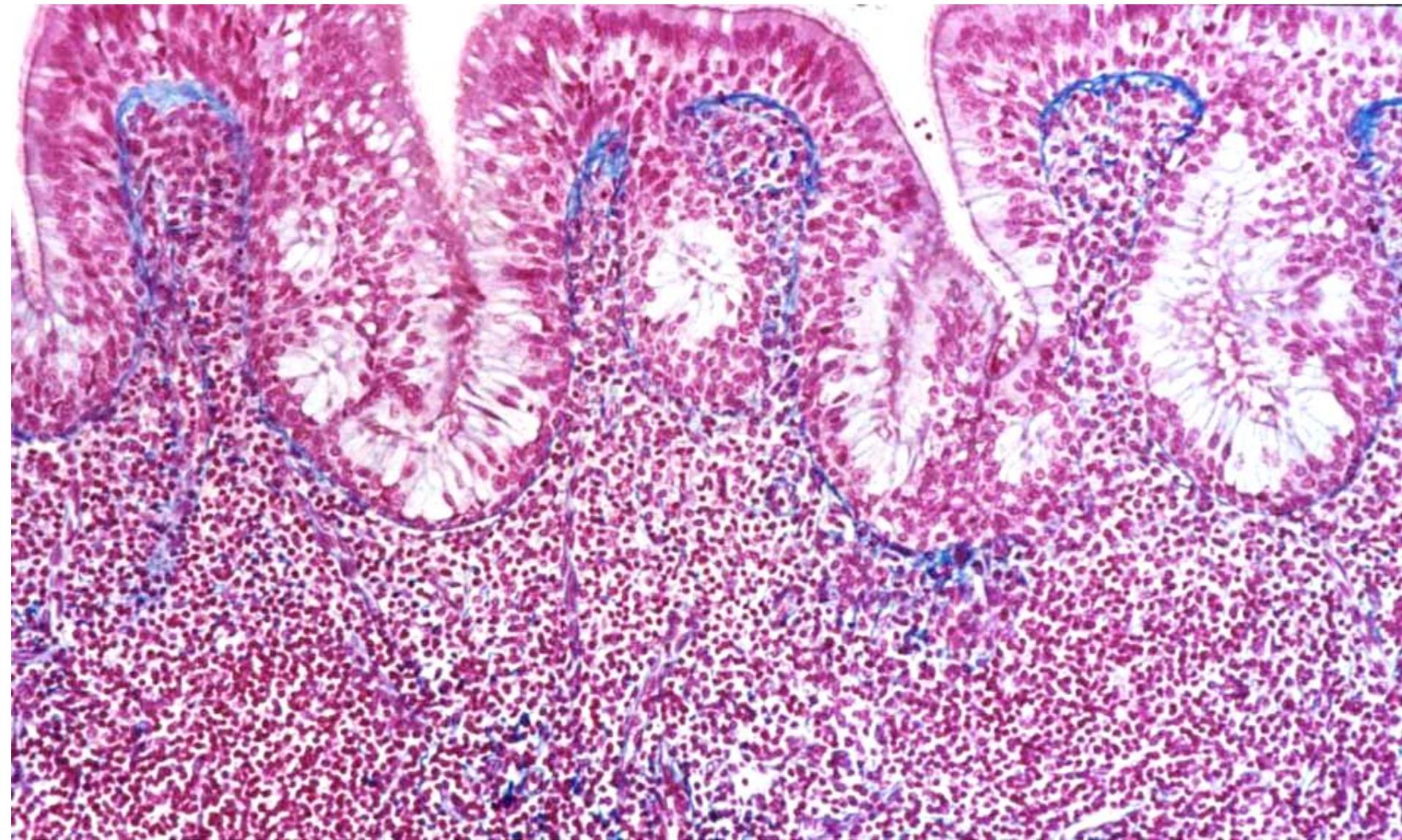

DEVELOPMENT OF LYMPHATIC SYSTEM

- Development starts at week 5
- Origin unclear, presumably from mesenchyme or as outgrowths of primitive endothelium



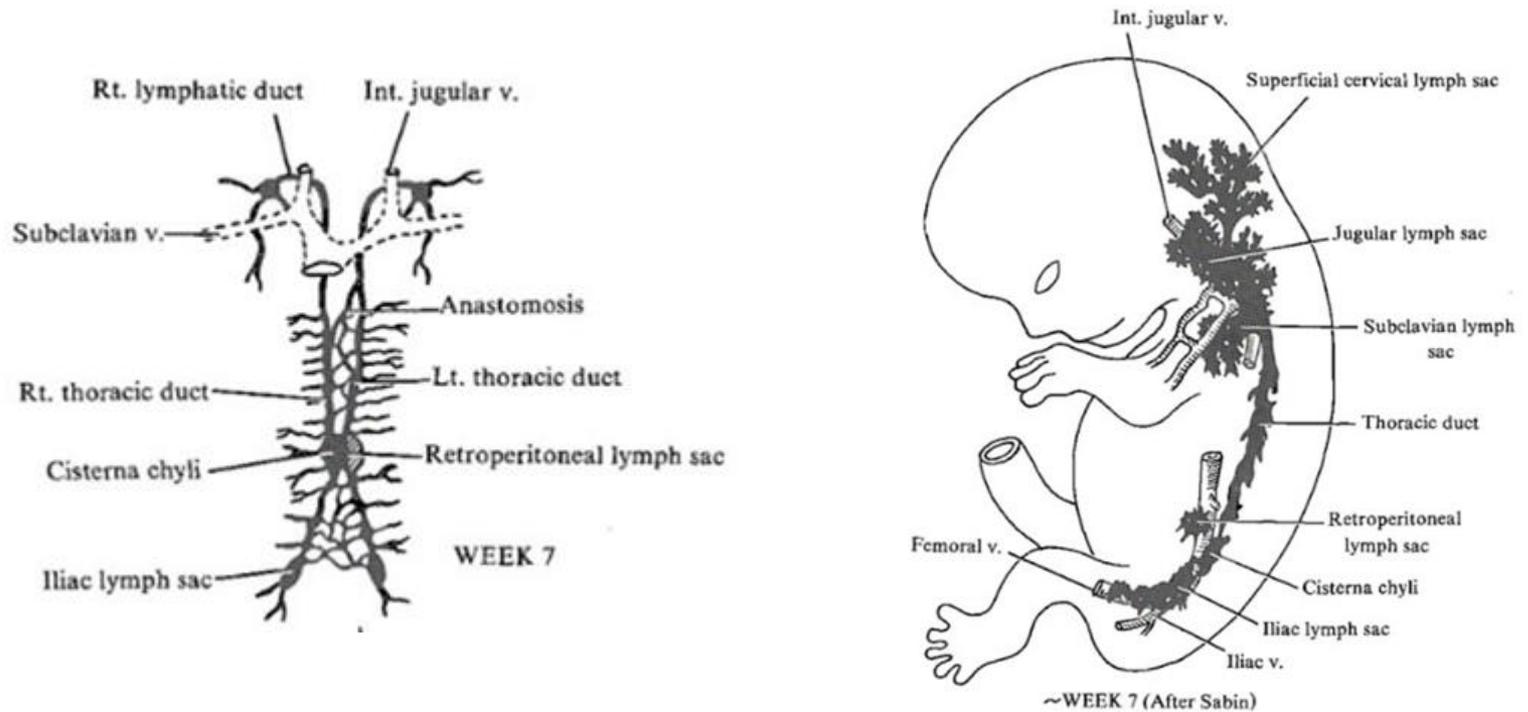

- **Week 6-9**, six primary lymph sacs from local dilatations
 1. **Two** jugular (junction of the subclavian veins with the v. precardinales (→ v. jugularis int.)
 2. **Two** iliac lymph sacs near the junction of the iliac veins with the v. postcardinales
 3. **Single** retroperitoneal lymph sac
 4. **Single** cisterna chyli dorsal to the retroperitoneal lymph sac

DEVELOPMENT OF LYMPHATIC SYSTEM

- **Lymph vessels grow from lymph sacs**
 - jugular: head, neck, thorax, upper limbs
 - iliac: trunk, lower limbs
 - retroperitoneal and cisterna chyli: intestine
- **Development of lymphatic ducts**
 - left and right thoracic duct connecting c. chyli and jugular sacs
 - anastomoses
 - D. thoracicus: caudal part of right thoracic duct, cranial part of left thoracic duct
 - D. lymphaticus dx.: cranial part of right thoracic duct



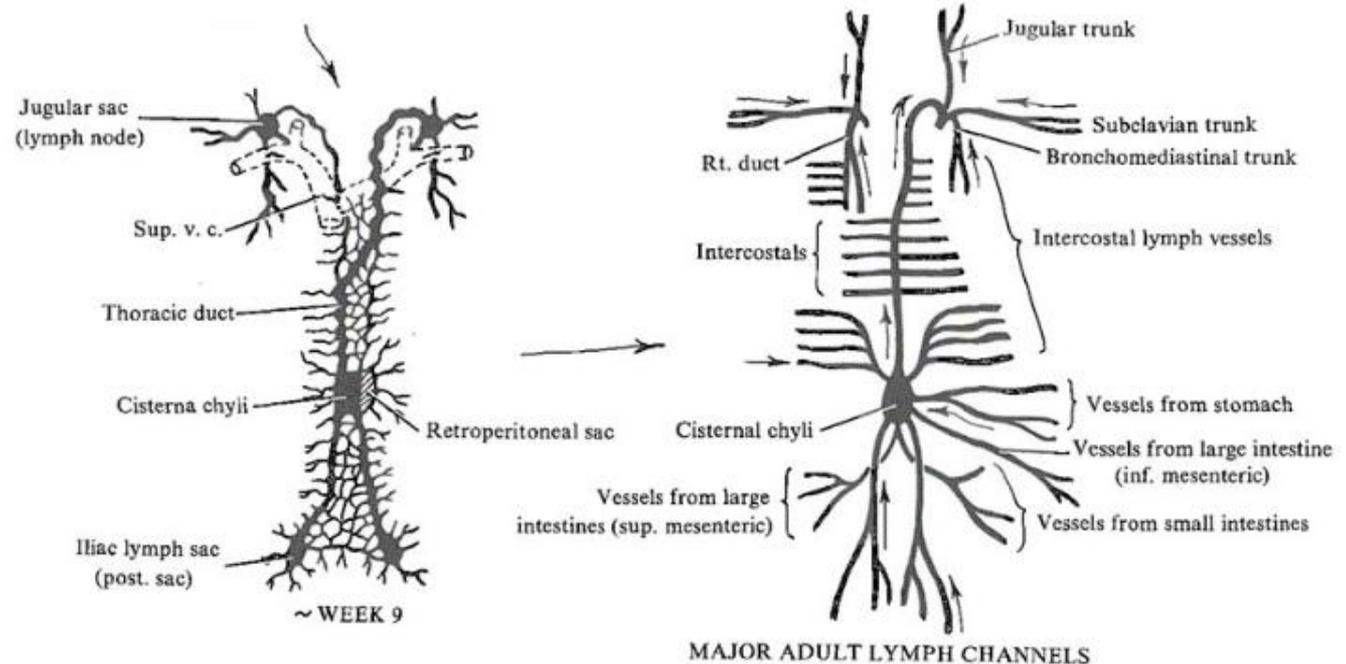

DEVELOPMENT OF LYMPHATIC SYSTEM

- **Development of lymph nodes**

- lymph sacs (except for c. chyli) are invaded by mesenchymal cells and constitute apparent clusters of lymph nodes
- B-cell compartments (follicles) develop around birth, lack germinative centers (naive)
- lymph nodes develop along lymph vessels by similar mechanism

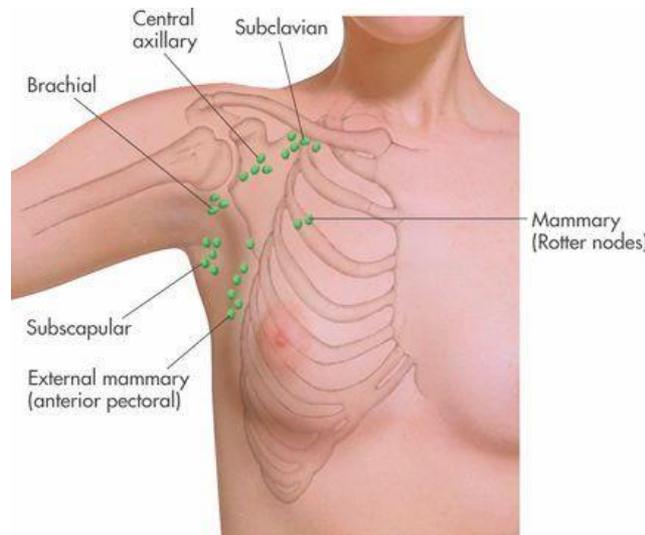

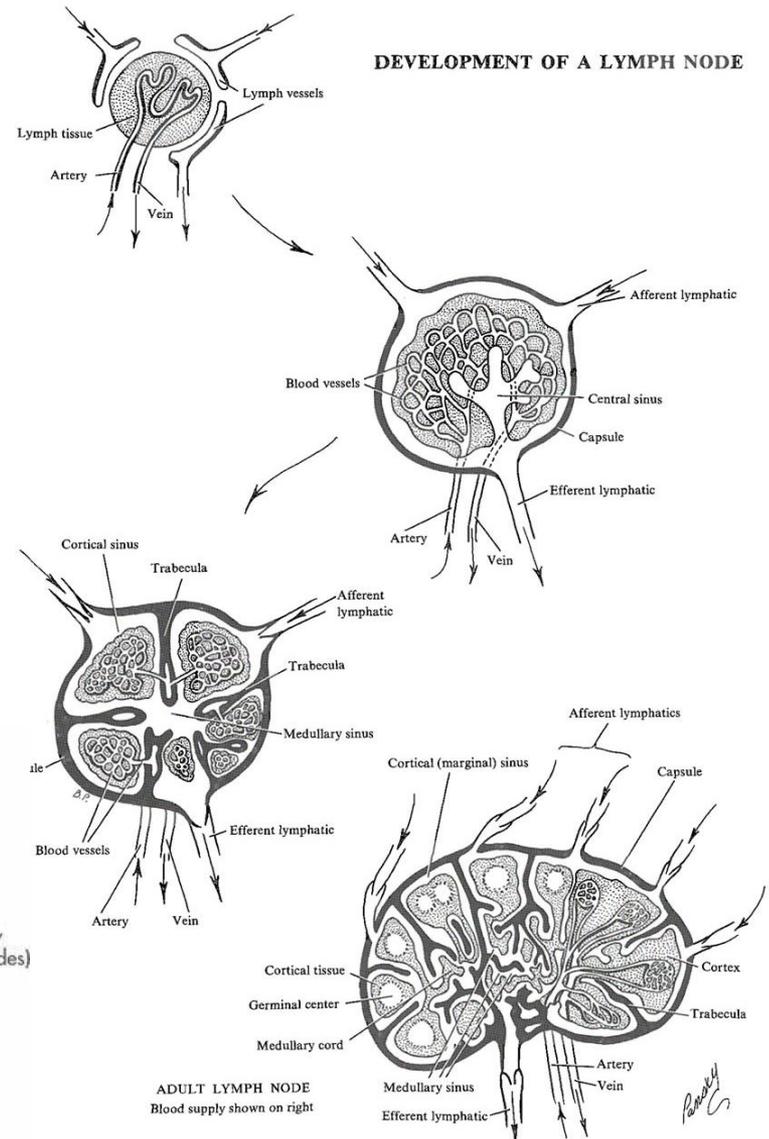

FIGURE 55. Development of a lymph node.

DEVELOPMENT OF TONSILS AND THYMUS

- **Tonsilla palatina**
 - second pharyngeal pouch (fossa)
- **Tonsilla pharyngea, tubaria and lingualis**
 - aggregation of lymph nodules in the nasopharyngs, by opening of tuba auditiva or lingual root
- **Thymus**
 - third pharyngeal pouch



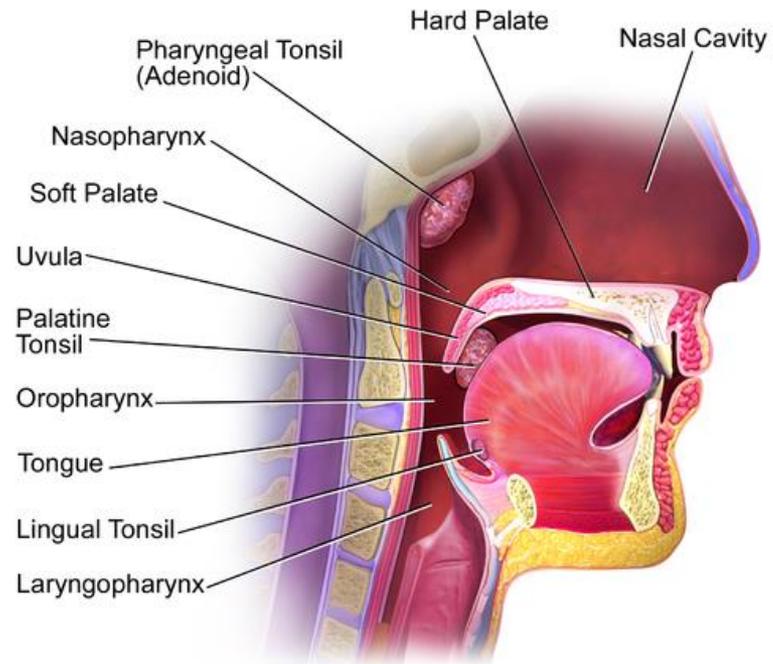

Tonsils and Throat

DEVELOPING TONSILS AND THYMUS GLAND



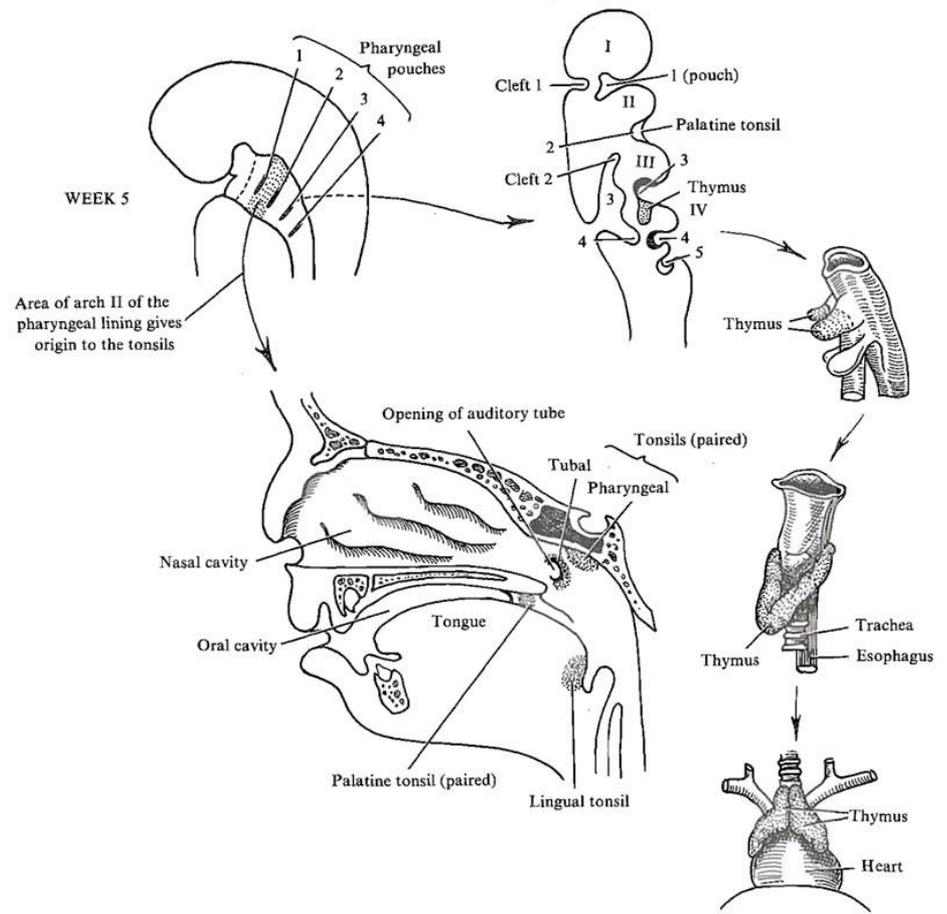

DEVELOPMENT OF THYMUS

- **Thymus**

- third pharyngeal pouch



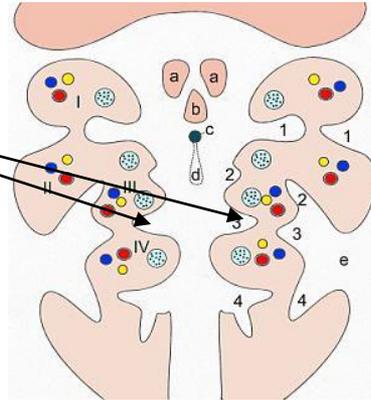

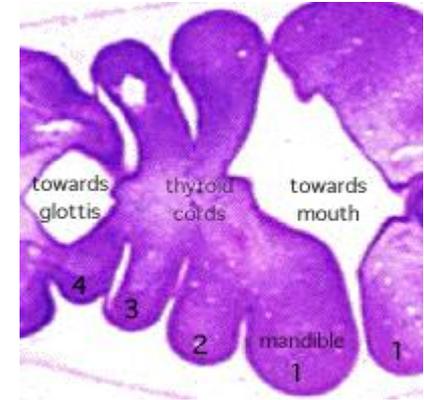

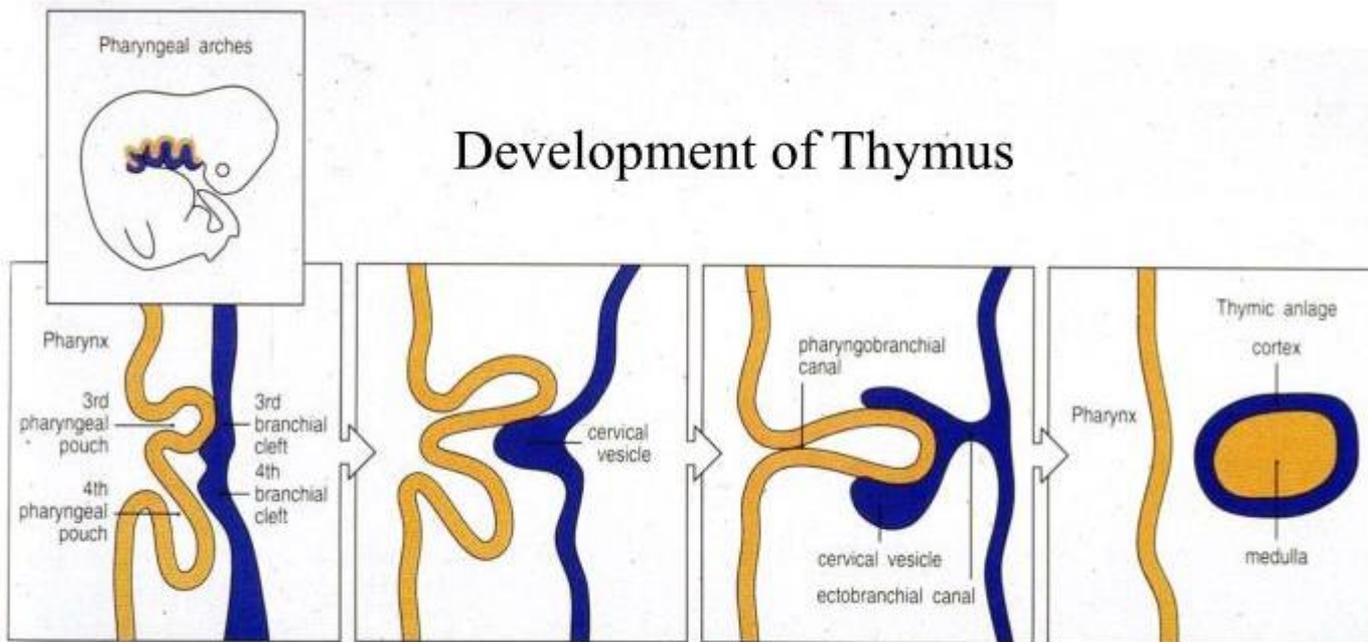

Bone marrow cells colonize thymic anlage in fetus

DEVELOPMENT OF THYMUS



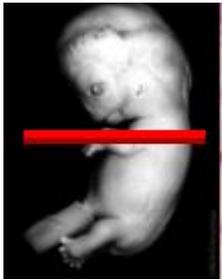

Week 8

Vertebral cartilage trachea sternum and ribs thymus esophagus



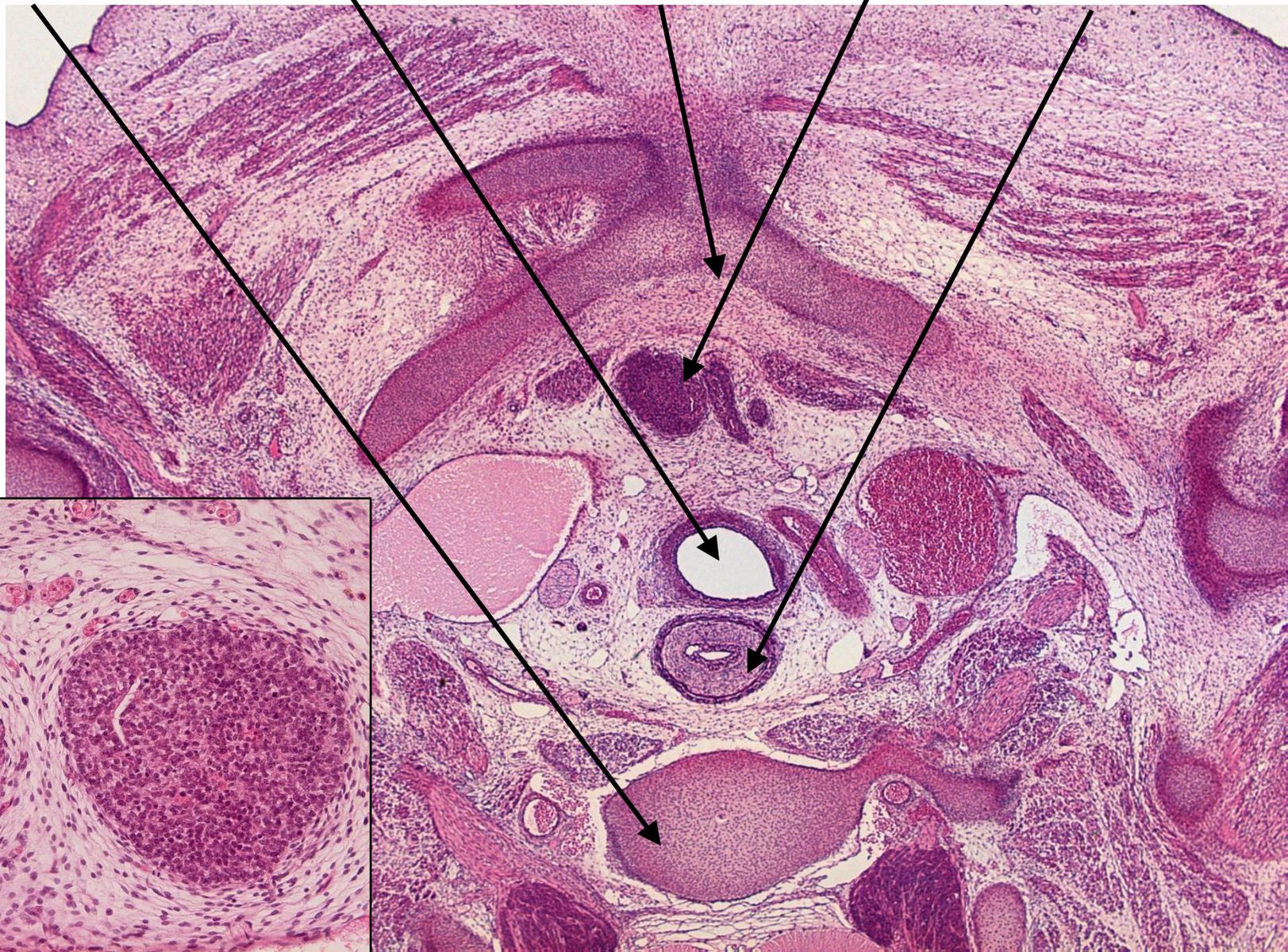

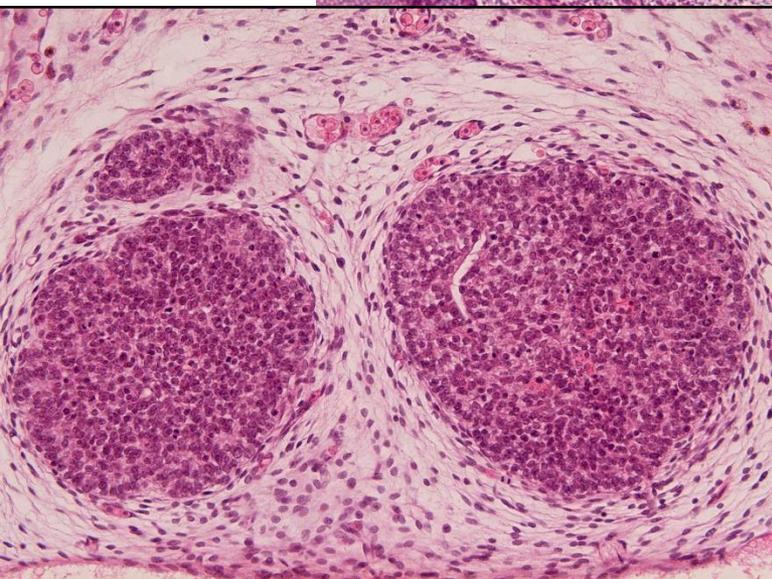

DEVELOPMENT OF SPLEEN

- Dorsal mesentery of stomach
- Mesodermal origin (coelomic epithelium)



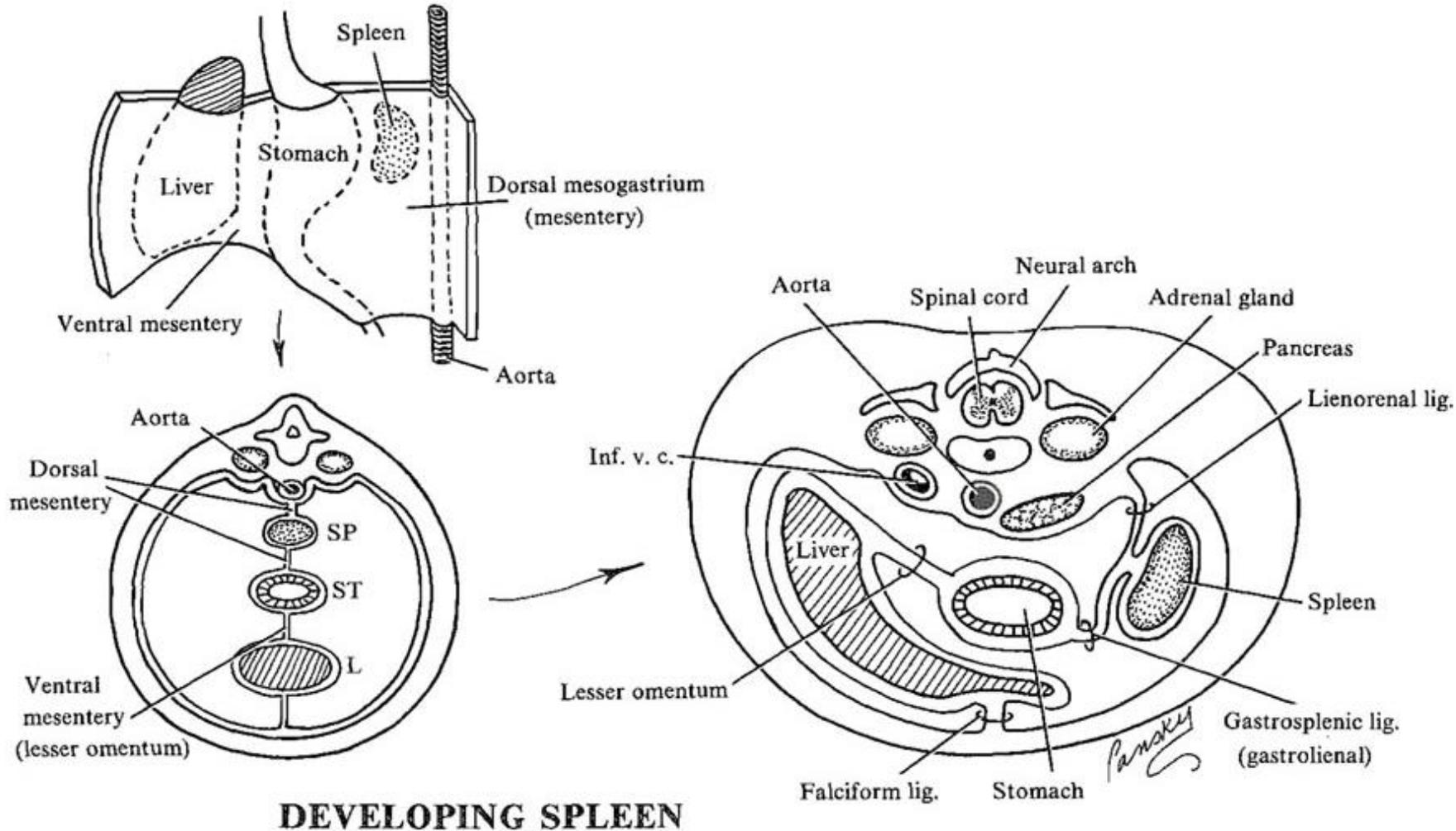

DEVELOPMENT OF SPLEEN

Spleen

Pancreas

Stomach

Liver

Week 8



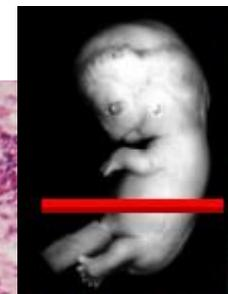

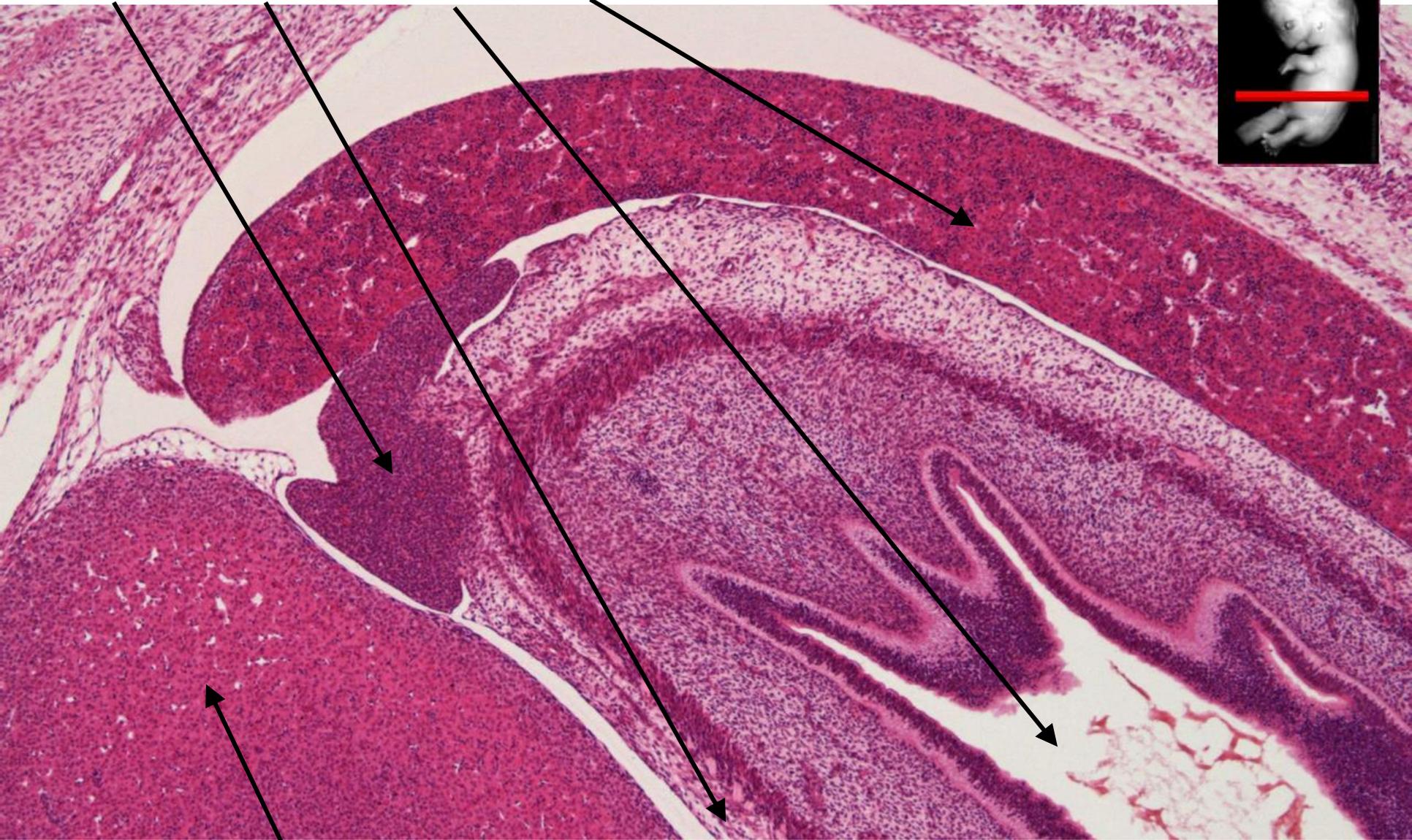

Gl. suprarenalis sin.

Thank you for attention

Questions? Comments?



pvanhara@med.muni.cz



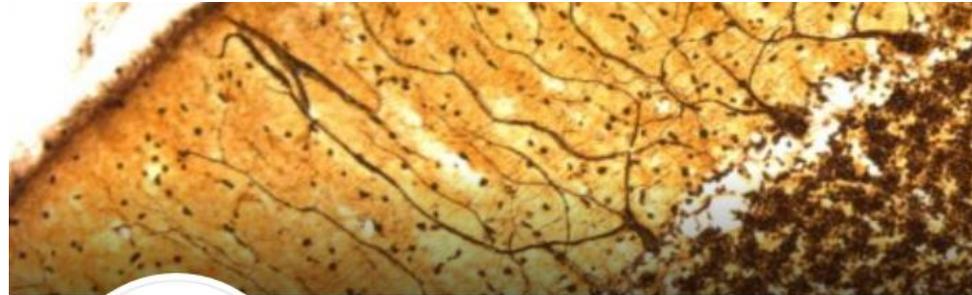

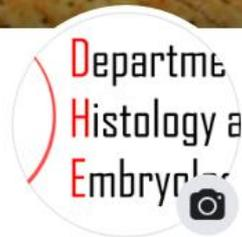

HistoKlub MED MUNI

@HistoKlubMEDMUNI · Vzdělávací web

Special thanks to CellCartoons.net

